



Modification of the Gastric Mucosal Microbiota by a Strain-Specific *Helicobacter pylori* Oncoprotein and Carcinogenic Histologic Phenotype

Jennifer M. Noto,^a Joseph P. Zackular,^{b,c} Matthew G. Varga,^{d,e} Alberto Delgado,^a Judith Romero-Gallo,^a Matthew B. Scholz,^f M. Blanca Piazuelo,^a Eric P. Skaar,^g Richard M. Peek, Jr.^{a,g}

^aDivision of Gastroenterology, Department of Medicine, Vanderbilt University Medical Center, Nashville, Tennessee, USA ^bDepartment of Pathology and Laboratory Medicine, University of Pennsylvania, Philadelphia, Pennsylvania, USA ^cChildren's Hospital of Philadelphia, Philadelphia, Pennsylvania, USA

^dDepartment of Epidemiology, University of North Carolina Gillings School of Global Public Health, Chapel Hill, North Carolina, USA ^eLineberger Comprehensive Cancer Center, Chapel Hill, North Carolina, USA

Vanderbilt Technologies for Advanced Genomics, Vanderbilt University Medical Center, Nashville, Tennessee, USA

9Department of Pathology, Microbiology and Immunology, Vanderbilt University Medical Center, Nashville, Tennessee, USA

ABSTRACT Helicobacter pylori is the strongest risk factor for gastric adenocarcinoma; however, most infected individuals never develop this malignancy. Strainspecific microbial factors, such as the oncoprotein CagA, as well as environmental conditions, such as iron deficiency, augment cancer risk. Importantly, dysbiosis of the gastric microbiota is also associated with gastric cancer. To investigate the combinatorial effects of these determinants in an in vivo model of gastric cancer, Mongolian gerbils were infected with the carcinogenic cag^+ H. pylori strain 7.13 or a 7.13 cagA isogenic mutant, and microbial DNA extracted from gastric tissue was analyzed by 16S rRNA sequencing. Infection with H. pylori significantly increased gastric inflammation and injury, decreased α -diversity, and altered microbial community structure in a caqA-dependent manner. The effect of iron deficiency on gastric microbial communities was also investigated within the context of infection. H. pyloriinduced injury was augmented under conditions of iron deficiency, but despite differences in gastric pathology, there were no significant differences in α - or β -diversity, phyla, or operational taxonomic unit (OTU) abundance among infected gerbils maintained on iron-replete or iron-depleted diets. However, when microbial composition was stratified based solely on the severity of histologic injury, significant differences in α - and β -diversity were present among gerbils harboring premalignant or malignant lesions compared to gerbils with gastritis alone. This study demonstrates that H. pylori decreases gastric microbial diversity and community structure in a cagA-dependent manner and that as carcinogenesis progresses, there are corresponding alterations in community structure that parallel the severity of disease.

IMPORTANCE Microbial communities are essential for the maintenance of human health, and when these communities are altered, hosts can become susceptible to inflammation and disease. Dysbiosis contributes to gastrointestinal cancers, and specific bacterial species are associated with this phenotype. This study uses a robust and reproducible animal model to demonstrate that *H. pylori* infection induces gastric dysbiosis in a *cagA*-dependent manner and further that dysbiosis and altered microbial community structure parallel the severity of *H. pylori*-induced gastric injury. Ultimately, such models of *H. pylori* infection and cancer that can effectively evaluate multiple determinants simultaneously may yield effective strategies for manipulating the gastric microbiota to prevent the development of gastric cancer.

Citation Noto JM, Zackular JP, Varga MG, Delgado A, Romero-Gallo J, Scholz MB, Piazuelo MB, Skaar EP, Peek RM, Jr. 2019. Modification of the gastric mucosal microbiota by a strain-specific *Helicobacter pylori* oncoprotein and carcinogenic histologic phenotype. mBio 10:e00955-19. https://doi .org/10.1128/mBio.00955-19.

Editor Victor J. Torres, New York University School of Medicine

Copyright © 2019 Noto et al. This is an openaccess article distributed under the terms of the Creative Commons Attribution 4.0 International license

Address correspondence to Richard M. Peek, Jr., richard.peek@vumc.org.

J.M.N. and J.P.Z. contributed equally to this work.

Received 15 April 2019 Accepted 17 April 2019 Published 28 May 2019

KEYWORDS CagA, *Helicobacter pylori*, gastric cancer, gastric microbiota, iron deficiency

astric adenocarcinoma is the third leading cause of cancer-related death worldlacksquare wide, resulting in more than 780,000 deaths annually (1). The strongest known risk factor for this disease is infection with the gastric pathogen Helicobacter pylori. However, despite worldwide colonization rates of greater than 50%, only 1 to 3% of H. pylori-infected individuals ever develop gastric cancer. Drivers of susceptibility to disease include H. pylori strain-specific virulence factors, environmental conditions, and host determinants. One microbial genetic element that significantly increases the risk for gastric cancer is the *cag* pathogenicity island, which encodes a bacterial type IV secretion system (T4SS) that translocates the effector protein CagA into host gastric epithelial cells. Transgenic mice that overexpress CagA develop gastric epithelial cell hyperproliferation and gastric adenocarcinoma (2), further implicating CagA as a bacterial oncoprotein. One environmental condition associated with increased gastric cancer risk is iron deficiency (3, 4), and we previously demonstrated that iron deficiency significantly augments *H. pylori*-induced inflammation and the development of gastric adenocarcinoma in vivo (5). In addition to these risk factors, the microbiota of the stomach may also influence carcinogenesis.

In the intestine, microbial communities are essential for the maintenance of human health (6), and when the communities are altered, hosts can become susceptible to invading pathogens, with consequential inflammation and carcinogenesis (7). Dysbiosis can drive the development of gastrointestinal cancers, and specific bacterial species contribute to this phenotype (8–14). In the stomach, advances in DNA sequencing and analytical methods have revealed a complex human gastric microbiota (15); thus, interactions between the microbial community of the stomach and *H. pylori* may affect gastric pathophysiology and modulate disease (16), but these relationships have yet to be thoroughly defined.

Mongolian gerbils are a useful model to study *H. pylori* infection and gastric carcinogenesis, as infection closely recapitulates human disease. However, little is known about the gerbil gastric microbiota, and no studies have yet assessed the contribution of CagA or iron deficiency to induction of dysbiosis of the gastric mucosal microbiota. Thus, to more fully define the gerbil gastric mucosal microbiota within the context of microbial and environmental risk factors for cancer, we investigated the roles of (i) CagA in gastric dysbiosis associated with *H. pylori* infection, (ii) dysbiosis associated with iron deficiency within the context of *H. pylori* infection, and (iii) dysbiosis associated with the severity of gastric lesions along the carcinogenesis cascade.

RESULTS

H. pylori colonizes the gastric epithelium of Mongolian gerbils and induces inflammation and injury in a cagA-dependent manner. Our previous studies demonstrated that infection of Mongolian gerbils with a carcinogenic cag^+ H. pylori strain, strain 7.13, recapitulates key features of H. pylori-induced gastric carcinogenesis in humans (5, 17). To define the gerbil gastric mucosal microbiota under homeostatic conditions and after infection with H. pylori in vivo, Mongolian gerbils were challenged with sterile brucella broth as an uninfected negative control (n = 12), wild-type cag⁺ carcinogenic H. pylori strain 7.13 (n = 13), or a 7.13 cagA isogenic mutant (n = 11). Gerbil gastric tissue was harvested 6 weeks postchallenge to assess H. pylori colonization, inflammation, and injury and composition of the gastric mucosal microbiota in vivo. All gerbils challenged with either the wild-type H. pylori strain 7.13 or the cagA isogenic mutant were successfully colonized as determined by either quantitative culture or the presence of H. pylori DNA detected by 16S rRNA sequencing. For gerbils challenged with the cagA isogenic mutant, in which H. pylori culture was successful (n = 5), colonization density levels were similar compared to animals infected with wild-type H. pylori strain 7.13 (n = 13) (Fig. 1A). However, some gerbils challenged with the cagA isogenic mutant (n = 6) were colonized as determined by the presence of H.

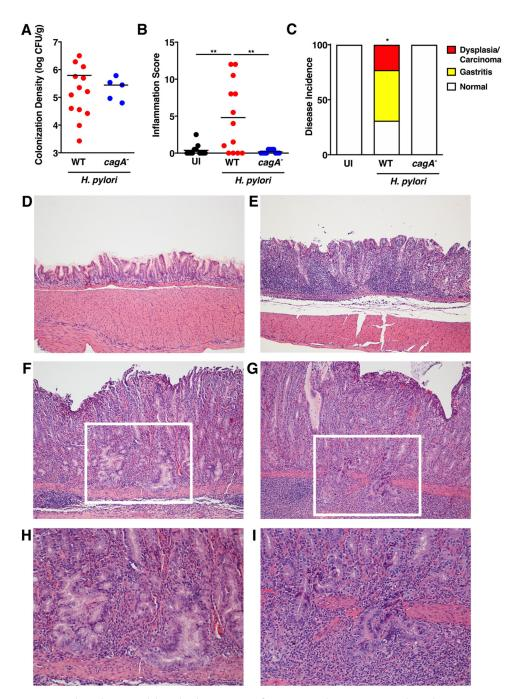

FIG 1 H. pylori colonizes gerbils and induces gastric inflammation and injury in a cagA-dependent manner. (A) Gastric tissue from uninfected gerbils (n = 12) or gerbils infected with wild-type (WT) H. pylori strain 7.13 (n = 13) or the 7.13 cagA isogenic mutant (n = 11) for 6 weeks was homogenized and plated on selective Trypticase soy agar plates with 5% sheep blood for isolation of H. pylori. Of the 11 gerbils challenged with the cagA isogenic mutant, CFU were detectable by quantitative culture in 5 animals. Plates were incubated for 3 to 5 days, and colonization density was determined and expressed as log CFU per gram of gastric tissue. Each data point represents colonization density from an individual animal. (B and C) Linear strips of gastric tissue, extending from the squamocolumnar junction to the proximal duodenum, were fixed in 10% neutral buffered formalin, embedded in paraffin, and stained with hematoxylin and eosin. (B and C) A pathologist, blind to the treatment groups, assessed indices of inflammation (B) and disease incidence (C). (B) The severity of acute and chronic inflammation was graded 0 to 3 (0 for no inflammation, 1 for mild, 2 for moderate, or 3 for marked inflammation) in both the gastric antrum and corpus. Each data point represents inflammation scores from an individual animal. For these analyses, both culture-positive and OTU-positive cagA mutant-infected gerbils were included. Values that are significantly different are indicated by bars and asterisks as follows: **, P < 0.001. (C) The incidence of gastric disease was also assessed, and the definitive histologic diagnosis represents the most severe lesion detected within the gastric tissue section. *, P = 0.005 for WT versus uninfected (UI) and cagA isogenic mutant. (D to G) Representative histologic images of normal gastric epithelium (D), gastritis (E), dysplasia (F), and adenocarcinoma

(Continued on next page)

pylori-specific sequences, but at levels below the limit of detection by quantitative culture. To assess the severity of inflammation, gastric tissue sections were stained with H&E and then scored for acute and chronic inflammation within the antrum and corpus of the stomach (Fig. 1B). Mongolian gerbils infected with wild-type *H. pylori* strain 7.13 exhibited a significant increase in gastric inflammation compared to uninfected animals (P < 0.005), but inflammation was attenuated following infection with the *cagA* isogenic mutant (Fig. 1B), confirming that *H. pylori*-induced inflammation in this model occurs in a *cagA*-dependent manner. Consistent with increased severity of inflammation, the incidence of gastric injury was detected only among gerbils infected with wild-type strain 7.13, whereby infection with this parental strain induced dysplasia and adenocarcinoma in 23% of gerbils (Fig. 1C to I), again indicating that *H. pylori*-induced gastric injury occurs in a *cagA*-dependent manner.

H. pylori significantly alters the composition of the gastric mucosal microbiota in a cagA-dependent manner. To next define potential dysbiosis induced by H. pylori infection and specifically the oncoprotein CagA in vivo, gastric tissue from uninfected gerbils or gerbils infected with wild-type *H. pylori cag*⁺ strain 7.13 or the *cagA* isogenic mutant was harvested in linear strips, extending from the squamocolumnar junction to the proximal duodenum, and then homogenized to facilitate assessment of the mucosal microbiota throughout the stomach. Microbial DNA was extracted from gastric tissue and subjected to 16S rRNA gene sequencing for gastric mucosal microbiota analyses. For these studies, all samples from gerbils infected with the cagA isogenic mutant (n = 11) were included. α -Diversity (relative species diversity) was first measured using the Shannon diversity metric (Fig. 2A). Infection with either wild-type H. pylori strain 7.13 (n = 13; P = 0.0004) or the cagA mutant (n = 11; P < 0.0001) significantly decreased α -diversity within the stomach compared to uninfected controls. β -Diversity was next measured using Yue and Clayton's measure of dissimilarity, which quantifies the ratio between α -diversity and regional diversity, yielding a more accurate assessment of microbial community structure. These findings revealed that the structure of the mucosal microbial community of uninfected gerbils (n = 12) is significantly different from gerbils infected with either wild-type *H. pylori* strain 7.13 (n = 13; P = 0.001) or the *caqA* isogenic mutant (n = 11; P < 0.001) (Fig. 2B). Further, microbial community structure of gerbils infected with wild-type H. pylori strain 7.13 was significantly different than the structure in gerbils infected with the cagA isogenic mutant (P = 0.006) (Fig. 2B), indicating that infection with *H. pylori* leads to alterations in the structure of the microbial community in a cagA-dependent manner. Importantly, despite differences in colonization burden among gerbils infected with the cagA isogenic mutant, significant differences in microbial community structure persisted regardless of colonization density levels, such that the microbial community of uninfected gerbils was significantly different from gerbils infected with the cagA isogenic mutant with detectable CFU (n = 5; P = 0.012) or without detectable CFU (n = 6; P = 0.001) (Fig. 2B). In addition, there were no significant differences in microbial community structure among gerbils infected with the cagA isogenic mutant with (n = 5) or without detectable CFU (n = 6) (P = 0.166) (Fig. 2B). Finally, the microbial community of gerbils infected with wild-type strain 7.13 (n = 13) was also significantly different from gerbils infected with the *cagA* isogenic mutant with (n = 5; P = 0.029) or without detectable CFU (n = 6; P = 0.031) (Fig. 2B). These data suggest that infection with the *cagA* isogenic mutant alters microbial community structure differently than wild-type H. pylori strain 7.13 in a manner that is not dependent upon colonization burden.

FIG 1 Legend (Continued)

(G) are shown at $\times 100$ magnification (D to G). (H and I) Representative histologic images of dysplasia (H) and adenocarcinoma (I) are also shown at $\times 200$ magnification and represent the area designated in the white boxes (F and G). Mann-Whitney U test and Fisher's exact tests were used to determine statistical significance between uninfected and *H. pylori* WT- and *cagA* mutant-infected groups.

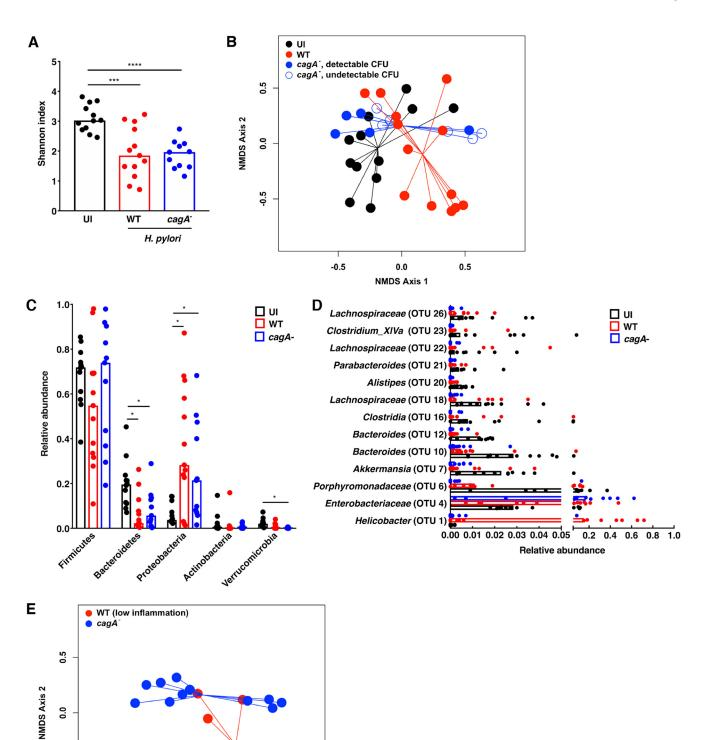

FIG 2 *H. pylori* infection alters the gastric mucosal microbiota in a *cagA*-dependent manner. Gastric tissue from uninfected (UI) gerbils (n = 12) or gerbils infected with wild-type (WT) *H. pylori* strain 7.13 (n = 13) or the 7.13 *cagA* isogenic mutant (n = 11) was harvested 6 weeks postchallenge in linear strips, extending from the squamocolumnar junction to the proximal duodenum, and then homogenized. Microbial DNA was extracted from gastric tissue and subjected to 16S rRNA gene sequencing. (A) α -Diversity of the gastric microbiota was measured by Shannon diversity metric. ***, P < 0.0005; ****, P < 0.0001.

-0.5

0.0

NMDS Axis 1

0.5

-0.5

To assess changes in the structure of the gastric microbial communities in greater depth, the relative abundance of phyla (Fig. 2C) and operational taxonomic units (OTUs) (Fig. 2D) were next ascertained. As expected, infection with either H. pylori strain resulted in a significant enrichment of *Proteobacteria* (P < 0.001), likely driven by *H*. pylori colonization, and concomitant significant decreases in Bacteroidetes (P < 0.01) compared to uninfected controls (Fig. 2C). We next assessed the relative abundance of OTUs among H. pylori-infected gerbils compared to uninfected gerbils and, as expected, found significant increases in *Helicobacter* OTUs (P = 0.001) (Fig. 2D). The lower levels of Helicobacter OTUs among gerbils infected with the caqA isogenic mutant are likely due to lower colonization burdens observed among these animals. In addition to Helicobacter, a significant increase in Enterobacteriaceae (P = 0.02) was also observed among H. pylori-infected gerbils (Fig. 2D). Decreases in specific OTUs were also observed following H. pylori infection, which included significant reductions in the relative abundance of Porphyromonadaceae (P < 0.04), Akkermansia (P < 0.006), Bacteroides (P < 0.003), and Lachnospiraceae (P < 0.02) (Fig. 2D). We next focused on the relative abundance of OTUs among gerbils infected with wild-type H. pylori 7.13 (n = 13) compared to gerbils infected with the *caqA* isogenic mutant (n = 11). Consistent with significant alterations in microbial community structure that occurred in a cagAdependent manner (Fig. 2B), gerbils infected with the cagA isogenic mutant exhibit significant decreases in Akkermansia (P = 0.005), Bacteroides (P < 0.04), and Lachnospiraceae (P = 0.03) compared to gerbils infected with the wild-type strain, again indicating that CagA exerts an important role in sculpting the composition of the H. pylori-colonized gastric microbiota (Fig. 2D).

Finally, since we demonstrated that infection with wild-type H. pylori strain 7.13 induced significantly higher levels of inflammation and injury compared to infection with the cagA isogenic mutant (Fig. 1B to I), we next compared the gastric microbiota of gerbils infected with wild-type H. pylori strain 7.13 (n = 7) that harbored relatively low levels of gastric inflammation (inflammation scores of 0 or 1) to gerbils infected with the *cagA* isogenic mutant (n = 11) to determine the potential role of inflammation in caqA-dependent gastric dysbiosis (Fig. 2E). β -Diversity among gerbils infected with the *caqA* isogenic mutant (n = 11) remained significantly different from either gerbils infected with wild-type H. pylori strain 7.13 that developed only minimal inflammation (n = 7; P = 0.041) (Fig. 2E) or gerbils infected with wild-type *H. pylori* strain 7.13 that developed high levels of inflammation (n = 6; P = 0.011; data not shown), suggesting that *caqA*-dependent gastric dysbiosis is not driven solely by the severity of gastric inflammation induced by H. pylori. Finally, there were no significant differences in β -diversity among gerbils infected with wild-type *H. pylori* strain 7.13 that developed low levels (n = 7) versus high levels (n = 6) of gastric inflammation (P = 0.567; data notshown).

Host iron levels fail to alter the diversity or composition of the gastric mucosal microbiota. Our previous studies demonstrated that use of an iron-depleted diet significantly augments *H. pylori*-induced gastric inflammation and accelerates carcinogenesis in gerbils (5). Thus, to define changes in the gerbil gastric microbiota and dysbiosis associated with iron deficiency in conjunction with *H. pylori* infection, we maintained gerbils on iron-depleted or iron-replete diets and then challenged gerbils with sterile brucella broth or wild-type *cag*⁺ carcinogenic *H. pylori* strain 7.13. Gerbil gastric tissue was harvested 6 weeks postchallenge to assess *H. pylori* colonization,

FIG 2 Legend (Continued)

(B) β -Diversity of the gastric microbiota was measured by Yue and Clayton's measure of dissimilarity and is shown in a nonmetric multidimensional scaling (NMDS) plot. Blue closed circles indicate *cagA* isogenic mutant with detectable CFU (n = 5), while blue open circles indicate *cagA* isogenic mutant without detectable CFU (n = 6). Uninfected versus infected with strain 7.13, P = 0.001; uninfected versus infected with *cagA* mutant, P < 0.001; infected with strain 7.13, versus infected with *cagA* mutant, P < 0.001; infected versus infected with *cagA* mutant, P < 0.001; infected versus infected with *cagA* mutant, P < 0.001; infected versus infected versus infected with *cagA* mutant, P < 0.001; infected versus infected versus infected with *cagA* mutant, P < 0.001; infected versus infected versus infected with *cagA* mutant, P < 0.001; infected versus inf

inflammation, and changes in composition of the gastric microbiota in vivo. All challenged gerbils were successfully colonized, and colonization density was similar among infected gerbils maintained on iron-depleted (n = 16) or iron-replete (n = 10) diets (Fig. 3A). Gerbils infected with wild-type H. pylori strain 7.13 exhibited a significant increase in gastric inflammation regardless of diet, but as expected, inflammation was significantly elevated among H. pylori-infected gerbils maintained on an iron-depleted diet (P = 0.05) (Fig. 3B). To independently assess gastric inflammation within gerbil gastric mucosa in a quantitative manner, immunohistochemistry was performed on gerbil gastric tissue sections. CD45 leukocyte common antigen was used as a marker of CD45⁺ myeloid and lymphoid cell populations. The levels of CD45 were significantly elevated among infected gerbils maintained on either iron-depleted or iron-replete diets compared to uninfected gerbils but were significantly higher among infected gerbils maintained on iron-depleted diets (P = 0.05) and, importantly, directly correlated with levels of gastric inflammation (P < 0.0001) (Fig. 3C, D, and L to N). Consistent with the increased severity of gastric inflammation, the incidence of gastric injury was augmented among H. pylori-infected gerbils maintained on iron-depleted diets (P = 0.05) (Fig. 3E to K). Specifically, the incidence of gastric dysplasia and adenocarcinoma increased from 60% among H. pylori-infected gerbils maintained on ironreplete diets to 93% among gerbils maintained on iron-depleted diets (Fig. 3E to K).

Despite differences in gastric inflammation and injury, there were no significant differences in α -diversity or β -diversity of the gastric microbiota between *H. pylori*-infected gerbils maintained on iron-depleted (n = 16) versus iron-replete (n = 10) diets (Fig. 4A and B). There were also no significant differences in the α - or β -diversity of the gastric microbiota among uninfected gerbils maintained on either iron-replete or iron-depleted diets (data not shown). Similarly, when the relative abundances of phyla (Fig. 4C) and OTUs (Fig. 4D) were assessed, there were no significant differences observed between *H. pylori*-infected gerbils maintained on iron-depleted versus iron-replete diets. Consistent with the previous data (Fig. 2), the gastric microbiota of *H. pylori*-infected gerbils maintained or iron-replete diets was dominated by *Proteobacteria* (Fig. 4C), which corresponded to enrichment of *Helicobacter* and *Enterobacteriaceae* OTUs (Fig. 4D) and *Firmicutes* (Fig. 4C), which corresponded to a predominance of *Lactobacillus* OTUs (Fig. 4D).

The degree of *H. pylori*-induced gastric injury significantly alters diversity and community structure of the gastric mucosal microbiota, independent of host iron status. Having observed no differences in microbial structure or composition of the gastric mucosal microbiota among *H. pylori*-infected gerbils maintained on iron-depleted versus iron-replete diets, we next postulated that dysbiosis in the gastric microbiota may instead be associated with the severity of injury that develops along the gastric carcinogenesis cascade during a 6-week infection. Samples were stratified based on histologic diagnosis, which ranged from normal to gastritis, dysplasia, and adenocarcinoma. Independent of iron status, α -diversity of the gastric microbiota significantly differed among *H. pylori*-infected gerbils harboring premalignant and malignant lesions (n = 16; P = 0.001) compared to *H. pylori*-infected gerbils with normal histology or gastritis alone (n = 10; Fig. 5A). β -Diversity also significantly differed among severity of histologic injury, whereby gerbils with normal gastric mucosa or gastritis alone (n = 10; P < 0.001) (Fig. 5B).

To more directly assess changes in the structure of the gastric microbial communities within the context of histologic injury, the relative abundance of phyla (Fig. 5C) and OTUs (Fig. 5D) were quantified. The relative abundance of *Proteobacteria* was significantly decreased in samples with gastric dysplasia or adenocarcinoma compared to samples with normal histology or gastritis alone (P = 0.001) (Fig. 5C), which was likely attributable to decreased abundance of *Helicobacter* OTUs (P < 0.00001) (Fig. 5D). As a result, the relative abundance of *Firmicutes* was significantly increased in samples with gastric dysplasia or adenocarcinoma compared to cases with normal histology or gastritis alone (P < 0.005) (Fig. 5C), which was attributable to increased abundance of

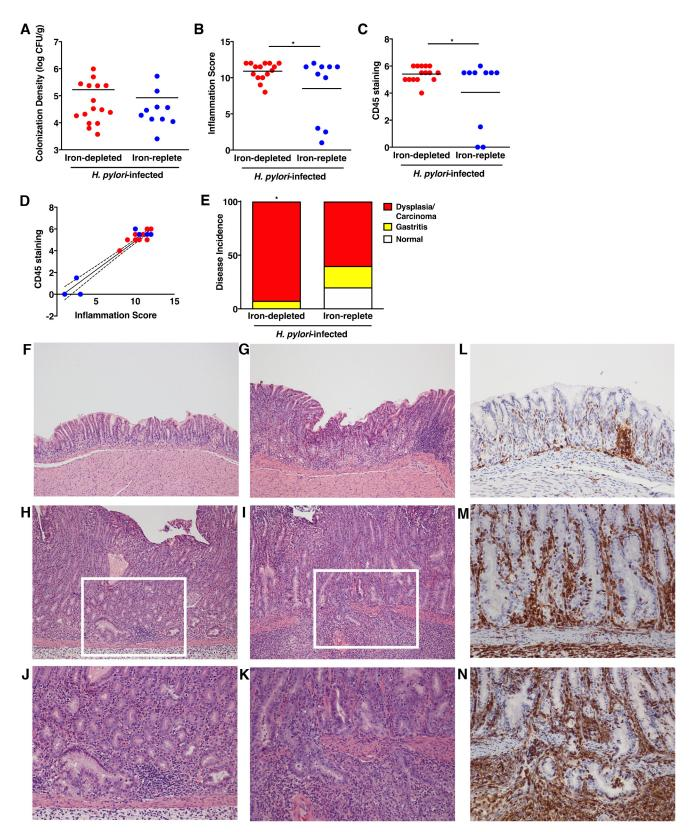

FIG 3 *H. pylori* colonizes gerbils independent of host iron status and induces inflammation and injury in an iron-dependent manner. (A) Gastric tissue from uninfected gerbils or gerbils infected with wild-type *H. pylori* strain 7.13 maintained on either iron-depleted (n = 16) or iron-replete (n = 10) diets was harvested 6 weeks postchallenge, homogenized, and plated on selective Trypticase soy agar plates with 5% sheep blood for isolation of *H. pylori*. The plates were incubated for 3 to 5 days, and colonization density was determined and expressed as log CFU per gram of gastric tissue. Each data point represents colonization density from an individual animal. (B to N) Linear strips of gastric tissue, extending from the squamocolumnar junction to the proximal duodenum, were fixed in 10% neutral buffered formalin, embedded in paraffin, and stained with hematoxylin and eosin or an antibody targeting CD45. A

Lactobacillus OTUs (P < 0.01) and *Enterobacteriaceae* OTUs (P = 0.01) (Fig. 5D). Collectively, these data demonstrate that *H. pylori* infection significantly decreases the diversity of the gastric mucosal microbiota in a *cagA*-dependent manner, and further, that as carcinogenesis progresses, there are corresponding alterations in microbial diversity and the structure of the microbial community within the stomach that parallel the severity of disease.

DISCUSSION

The human gastric microbiota is highly diverse, and colonization with *H. pylori* has been shown to modify this diversity (18–20). However, while studies have established that the gastric microbiota is significantly altered among patients during progression to gastric cancer, this has been reported to occur in different patterns (21–26). For example, Dicksved et al. observed no significant differences in the complexity of the gastric microbiota between patients with dyspepsia or gastric cancer (21), while Eun et al. demonstrated an increase in the diversity of the gastric microbiota in gastric cancer specimens compared to specimens with chronic gastritis (23). However, several other studies have demonstrated reduced microbial diversity in biopsy specimens from patients with gastric cancer compared to biopsy specimens from patients with chronic gastritis alone (22, 25, 26). A common theme for most of these studies is that the abundance of *Helicobacter* decreases as disease worsens (21–26), potentially allowing for greater microbial diversity.

Consistent with these studies, we also demonstrated a significant decrease in the presence of *Helicobacter* species with increasing severity of disease. In addition, we found increased microbial diversity among samples with gastric adenocarcinoma and consistent with Dicksved et al. (21) and Aviles-Jimenez et al. (22), we also found significant increases in Lactobacillus species among gastric tissue samples with adenocarcinoma. There are potential explanations for such different results. One explanation is that inherent differences exist between human populations and animal models. In addition, many previous studies specifically evaluated microbial populations from biopsy specimens targeting specific loci of gastric carcinoma or other disease states. The current work analyzed gastric mucosal microbiota from linear strips of the stomach, extending from the squamocolumnar junction to the proximal duodenum, which provides a much broader global assessment of the gastric microbial community. In addition to differences in populations and sampling of gastric tissue, the increase in microbial diversity observed in advanced stages of disease may also be due to atrophy that occurs during disease progression, which ultimately results in the loss of parietal cells and reductions in acid secretion (27). Increases in gastric pH provide a more hospitable gastric niche to sustain growth of diverse microbial species, which may contribute to the increase in diversity and community structure of the gastric microbiota.

Currently, little is known about the composition of the gerbil gastric microbiota; however, Sun et al. assessed alterations in the gerbil gastric microbiota before and after *H. pylori* infection and demonstrated that *Lactobacillus* was the dominant component of both uninfected and *H. pylori*-infected gerbil stomachs (28), which was also con-

FIG 3 Legend (Continued)

pathologist, blind to the treatment groups, assessed indices of inflammation (B), levels of CD45 staining (C), correlations between CD45 staining and inflammation (P < 0.0001) (D), and disease incidence (E). (B) Severity of acute and chronic inflammation was graded 0 to 3 (0 for no inflammation, 1 for mild, 2 for moderate, or 3 for marked inflammation) in both the gastric antrum and corpus. Each data point represents inflammation, inflammation, or histologic injury. (C) The extent of CD45 staining was graded 0 to 3 (0 for minimal staining, 1 for mild, 2 for moderate, or 3 for marked) in both the gastric antrum and corpus. Each data point represents inflammation, or histologic injury. (C) The extent of CD45 staining was graded 0 to 3 (0 for minimal staining, 1 for mild, 2 for moderate, or 3 for marked) in both the gastric antrum and corpus. Each data point represents scores from an individual animal. (D) The correlation between CD45 staining and gastric inflammation was determined (P < 0.0001). (E) The incidence of gastric disease was also assessed, and the definitive histologic diagnosis represents the most severe lesion detected within the gastric tissue section. *, P = 0.05, iron-depleted versus iron-replete. (F to 1) Representative histologic images of normal gastric epithelium (F), gastritis (G), dysplasia (H), and adenocarcinoma (I) are shown at ×100 magnification. (J and K) Representative histologic images of dysplasia (J) and adenocarcinoma (K) are also shown at ×200 magnification and represent the area designated in the white boxes in panels H and I. (L to N) Representative immunohistochemistry images of CD45 staining in gastritis (L), dysplasia (M), and adenocarcinoma (N) at ×200 magnification are shown. Mann-Whitney U test and Fisher's exact and linear regression tests were used to determine statistical significance between *H. pylori*-infected groups.

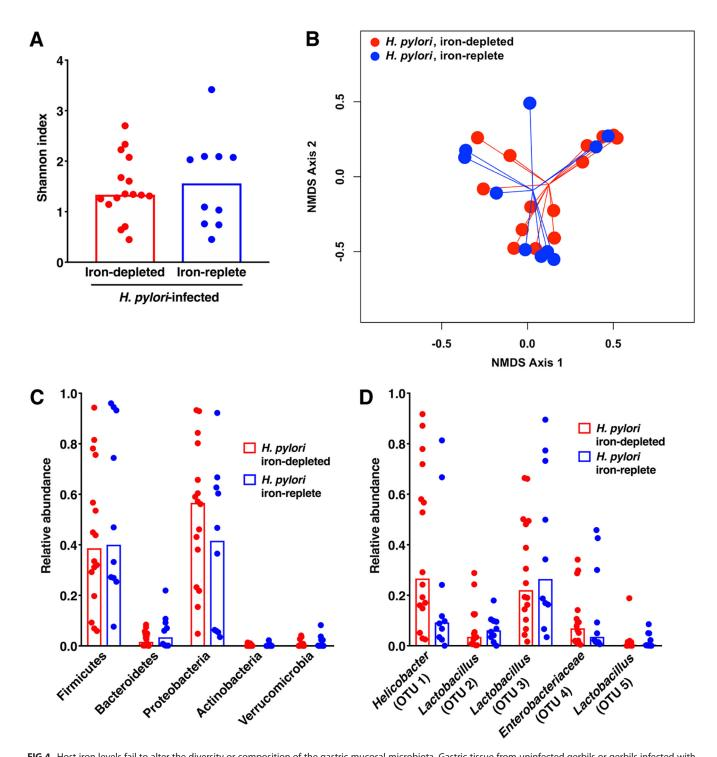

FIG 4 Host iron levels fail to alter the diversity or composition of the gastric mucosal microbiota. Gastric tissue from uninfected gerbils or gerbils infected with wild-type *H. pylori* strain 7.13 maintained on either iron-depleted (n = 16) or iron-replete (n = 10) diets was harvested 6 weeks postchallenge in linear strips, extending from the squamocolumnar junction to the proximal duodenum, and then homogenized. Microbial DNA was extracted from gastric tissue and subjected to 16S rRNA gene sequencing. (A) α -Diversity of the gastric microbiota was measured by Shannon diversity metric among *H. pylori*-infected gerbils maintained on either iron-depleted diets. (B) β -Diversity of the gastric microbiota was measured by Yue and Clayton's measure of dissimilarity and is shown in a nonmetric multidimensional scaling plot among *H. pylori*-infected gerbils maintained on either iron-depleted or iron-replete diets. (C) The relative abundance of phyla within in the gastric microbiota was determined among *H. pylori*-infected gerbils maintained on either iron-depleted or iron-replete diets. (D) Operational taxonomic units (OTUs) were measured by the LDA effect size (LEfSe) algorithm among *H. pylori*-infected gerbils maintained on either iron-depleted diets.

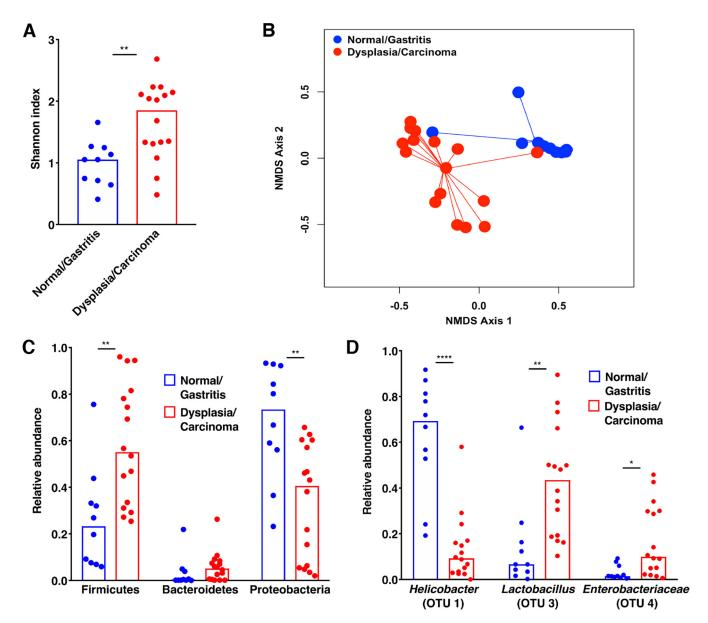

FIG 5 The severity of histologic gastric injury following *H. pylori* infection significantly alters the diversity and structure of gastric mucosal microbiota, independent of host iron status. Gastric tissue from uninfected gerbils or gerbils infected with wild-type *H. pylori* strain 7.13 maintained on either iron-depleted or iron-replete diets was harvested 6 weeks postchallenge in linear strips, extending from the squamocolumnar junction to the proximal duodenum, and then homogenized. Microbial DNA was extracted from gastric tissue and subjected to 16S rRNA gene sequencing. (A) α -Diversity of the gastric microbiota was measured by Shannon diversity metric among *H. pylori*-infected gerbils maintained on either iron-depleted or iron-replete diets and stratified based on the severity of histologic injury. (B) β -Diversity of the gastric microbiota was measured by Yue and Clayton's measure of dissimilarity and is shown in a nonmetric multidimensional scaling plot among *H. pylori*-infected gerbils maintained on either iron-depleted or iron-replete diets and stratified based on the severity of histologic injury. Normal/Gastritis (n = 10) versus Dysplasia/Carcinoma (n = 16), P < 0.001. (C) The relative abundance of phyla within the gastric microbiota was determined among *H. pylori*-infected gerbils maintained on either iron-deplete diets and stratified based on the severity of histologic injury. (D) The LDA effect size (LEfSe) algorithm was used to identify operational taxonomic units (OTUs) that were differentially abundant among *H. pylori*-infected gerbils maintained based on the severity of histologic injury. *, *P*, <0.01; **, *P* < 0.001; ****, *P* < 0.0001.

firmed by Zaman et al. (29). In another study of uninfected and *H. pylori*-infected gerbils, Osaki et al. also found an abundance of *Lactobacillus*, but also *Bifidobacterium*, *Clostridia*, and *Enterococcus* among both *H. pylori*-infected and uninfected gerbils; however, the abundance of *Bifidobacterium* and *Clostridia* were significantly lower among *H. pylori*-negative gerbils (30). Similar to these studies, we also observed an abundance of *Lactobacillus*, but other abundant OTUs were different and included *Enterobacteriaceae* and *Porphyromonadaceae*, among others.

We also sought to define the gerbil gastric microbiota within the context of both microbial and environmental risk factors for gastric cancer. Importantly, we found that that the H. pylori virulence factor CagA significantly contributes to gastric dysbiosis, while iron deficiency did not. Interestingly, the cagA-dependent alterations in the gastric microbiota occurred independent of the inflammatory response, suggesting that CagA per se directly affects microbial community structure. Ohnishi et al. demonstrated that transgenic mice overexpressing CagA alone develop significant gastric epithelial cell hyperproliferation and gastric adenocarcinoma (2); our studies have now demonstrated that in addition to the role of CagA facilitating H. pylori-induced injury, it also plays a major role in H. pylori-induced gastric dysbiosis. CagA plays a pivotal role in altering host cell signaling cascades within gastric epithelial cells, which may also sculpt the gastric microbiota. For example, CagA has been shown to activate NF-KB, which mediates downstream proinflammatory signaling responses important for inducing inflammation (31); however, H. pylori has been shown to induce beta-defensins in gastric epithelial cells in a cagA- and NF-κB-dependent manner (32-34). Defensin production may therefore contribute to the composition of the microbiota. Importantly, H. pylori has also been shown to induce reactive oxygen species and oxidative stress in a caqA-dependent manner (35, 36). We therefore speculate that aberrant inflammatory and potentially antimicrobial environments that arise within the context of infection by $caqA^+$ strains of *H. pylori* likely shape the diversity and community structure of gastric microbiota in a CagA-dependent manner. In addition to altering the inflammatory milieu, H. pylori has been shown to directly inhibit acid secretion by parietal cells in a T4SS-, CagA-, and NF-κB-dependent manner in vitro (37–39). In vivo, H. pylori infection also leads to the loss of parietal cells and increases in gastric pH within the Mongolian gerbil model (5, 40). It is therefore likely that increases in gastric pH engender a less hostile environment that facilitates the diversification of microbial species in this niche, which may contribute to the increased diversity and alterations in community structure of the gastric microbiota that occur in a CagA-dependent manner in this model.

There have been other in vivo models used to investigate H. pylori and the gastric microbiota. Inbred mice with defined genotypes are one commonly used model, and the ability of *H. pylori* to alter the gastric microbiota of mice is mediated by several factors, including the murine genetic background and source of the animals. Rolig et al. determined, using uninfected and infected C57BL/6 mice, that Firmicutes, Bacteroidetes, Proteobacteria, and Actinobacteria, were the most predominant phyla, with Firmicutes accounting for greater than 50% of the isolates (41), similar to what has been reported in the human stomach. In H. pylori-infected mice, the abundance of Firmicutes, Bacteroidetes, and Proteobacteria decreased, while certain subpopulations, including Helicobacter, Clostridia, and Verrucomicrobia increased (41). Interestingly, this study also demonstrated that despite equal levels of colonization with H. pylori, C57BL/6 mice from two independent vendors developed different intensities of H. pylori-induced inflammation and that these differences were mediated by the presence of different ratios of Lactobacillus species in the gastric microbiota (41). Thus, despite mice having identical genetic backgrounds, the commercial source can dramatically affect the composition of the gastric microbiota.

In terms of disease, recent studies of mice have provided evidence of a potential role of the non-*H. pylori* microbiota in *H. pylori*-induced gastric carcinogenesis. Specifically, the gastric microbiota was shown to accelerate and enhance the development of preneoplastic lesions and adenocarcinoma in transgenic INS-GAS mice, which are genetically predisposed to gastric cancer. Lofgren et al. demonstrated that INS-GAS mice harboring a complex microbiota spontaneously developed gastric cancer within 7 months, whereas the development of gastric cancer was markedly prolonged in germfree INS-GAS mice (42). Consistent with other studies, Lofgren et al. also observed a significant decrease in the overall diversity of microbiota following infection with *H. pylori* (42). These observations were studied in greater depth in an INS-GAS mono-associated *H. pylori* model, where the addition of only three species of commensal

bacteria (ASF356 *Clostridium* species, ASF361 *Lactobacillus murinus*, and ASF519 *Bacteroides* species) was sufficient to promote gastric neoplasia in *H. pylori*-infected INS-GAS mice to the same extent as observed in *H. pylori*-infected INS-GAS mice harboring a complex microbiota (43). Further supporting the importance of the gastric microbiota in disease, interventions with antibiotic therapy delayed the onset of gastric cancer in INS-GAS mice, regardless of the presence of *H. pylori* (44). Collectively, these results suggest that the *H. pylori* can act synergistically with a restricted gastric microbiota to promote gastric neoplasia.

In conclusion, despite differences among the various models and studies, the evidence that the microbiota is essential to promote health and prevent disease (6) and that dysbiosis contributes to host susceptibility to infection and disease (7) is strong. Although great advances have been made in understanding complex interactions between the gastric microbiota and *H. pylori* in the development of gastric inflammation and cancer, studies of these microbial populations in humanized animal models in the future may yield strategies for manipulating the gastric microbiota to prevent the development of gastric cancer.

MATERIALS AND METHODS

Helicobacter pylori culture. The wild-type carcinogenic $cagA^+$ H. pylori strain 7.13 and its cagA isogenic mutant were minimally passaged on Trypticase soy agar plates with 5% sheep blood (BD Biosciences) and then grown in brucella broth (BD Biosciences) supplemented with 10% fetal bovine serum (FBS) (Atlanta Biologicals) for 16 h at 37°C with 5% CO₂. The H. pylori 7.13 cagA isogenic mutant was grown on brucella broth agar (BD Biosciences) plates supplemented with kanamycin (Sigma-Aldrich) (20 μ g/ml) for selection prior to overnight cultures.

Mongolian gerbil model. Outbred male Mongolian gerbils were purchased from Charles River Laboratories and cohoused in the Vanderbilt University Animal Care Facilities until infection with *H. pylori* to control for cage effects. Gerbils were maintained on the standard rodent diet or modified diets (TestDiet AIN-93M [Purina Feed, LLC] that contained 0 ppm iron [iron-depleted; TestDiet 5TWD] or 250 ppm iron [iron-replete; TestDiet 5STQ]), as previously described (5). Gerbils were orogastrically challenged with sterile brucella broth as a negative control, wild-type *cag*⁺ *H. pylori* strain 7.13, or a 7.13 *cagA* isogenic mutant, and all gerbils were euthanized 6 weeks after challenge, as previously described (5). The Vanderbilt University Institutional Animal Care and Use Committee (IACUC) approved all experiments and procedures.

H. pylori quantitative culture. Linear strips of gastric tissue, extending from the squamocolumnar junction through the proximal duodenum, were harvested 6 weeks postchallenge and homogenized in sterile phosphate-buffered saline (PBS) (Corning). Following serial dilution, samples were plated on selective Trypticase soy agar (TSA) (Remel) plates with 5% sheep blood (Hemostat Lab) containing vancomycin (Sigma-Aldrich) (20 µg/ml), naldizic acid (Sigma-Aldrich) (10 µg/ml), bacitracin (Calbiochem) (30 µg/ml), and amphotericin B (Sigma-Aldrich) (2 µg/ml) for selection, isolation, and quantification of *H. pylori*. The plates were incubated for 3 to 5 days at 37° C with 5% CO₂. Colony counts were expressed as log CFU per gram of gastric tissue. For gerbils in which CFU was below the limit of detection, *H. pylori* colonization was determined by the presence of *H. pylori* DNA detected by 16S rRNA sequencing.

Histopathology. Linear strips of gastric tissue, extending from the squamocolumnar junction to the proximal duodenum, were harvested 6 weeks postchallenge and fixed in 10% neutral buffered formalin (Azer Scientific), embedded in paraffin, and stained with hematoxylin and eosin (H&E). A single pathologist (M. B. Piazuelo), blind to treatment groups, assessed and scored indices of inflammation and injury 6 weeks postchallenge. The severity of acute and chronic inflammation was graded on a scale from 0 to 3 (inflammation scored as follows: 0 for no inflammation, 1 for mild, 2 for moderate, or 3 for marked inflammation) in both the gastric antrum and corpus, leading to a maximum cumulative score of 12. The presence of gastric dysplasia and adenocarcinoma were also assessed, and the definitive histologic diagnosis represents the most severe lesion detected within the gastric tissue section.

Immunohistochemistry. Linear strips of gastric tissue, extending from the squamocolumnar junction to the proximal duodenum, were harvested 6 weeks postchallenge and fixed in 10% neutral buffered formalin (Azer Scientific), embedded in paraffin, and stained with an antibody targeting CD45 (leukocyte common antigen; Abcam) for detection of CD45⁺ myeloid and lymphoid cell populations. A single pathologist (M. B. Piazuelo), blind to treatment groups, assessed and scored CD45 staining on a scale from 0 to 3 (staining scored as follows: 0 for minimal staining, 1 for mild, 2 for moderate, or 3 for marked) in both the gastric antrum and corpus for a total maximal score of 6.

Microbial DNA extraction and 16S rRNA gene sequencing. Linear strips of gastric tissue, extending from the squamocolumnar junction to the proximal duodenum were harvested 6 weeks postchallenge and immediately frozen at -80° C. For analysis of the microbiota, gastric tissue samples were homogenized in PowerMag bead solution (MO BIO Laboratories) with 50 mM TCEP solution (Thermo Scientific). Microbial genomic DNA was extracted using the PowerSoil DNA isolation kit (MO BIO Laboratories), according to the manufacturer's instructions. Sterile water mock extractions were processed in parallel to gastric tissues to control for reagent contamination. The V4 region of the 16S rRNA gene from each sample was amplified and sequenced using the Illumina Sequencing platform within the

Vanderbilt Technologies for Advanced Genomics Laboratory. Sequences were curated using mothur software package (45), as previously described and performed (46). Sequences were aligned to the SILVA 16S rRNA sequence database (47), and chimeric sequences were identified by UCHIME (48) and removed. After curation, between 72 and 242,627 sequences (median, 9,774.5) with a median length of 253 bp were obtained. To minimize the impact of uneven sampling on downstream analyses, the number of sequences in each sample was rarefied to 1,000.

Gastric microbiota analyses. Sequences were clustered into OTUs based on a 3% distance cutoff calculated using the OptiClust algorithm. All sequences were classified using the RDP training set (version 16), and OTUs were assigned a classification based on the taxonomy that had the majority consensus of sequences within each OTU using a naive Bayesian classifier (49). α -Diversity was calculated using the Shannon diversity index, while β -diversity was calculated using the $\theta_{\rm YC}$ distance metric with OTU frequency data (50).

Statistical analyses. Statistical analyses were performed using GraphPad Prism and R. The Whitney U test and ANOVA test were used for comparison of *H. pylori* colonization and inflammation and Fisher's exact tests were used for disease incidence. Linear regression was used to determine correlation between CD45 staining and inflammation. Welch's *t* test was used for comparisons of continuous variables between two treatment groups. Analysis of molecular variance (AMOVA) was performed to determine significance between the community structures of different groups of samples based on θ_{vc} distance matrices (51). The biomarker discovery algorithm LEfSe (linear discriminant analysis [LDA] effect size) was gastric microbiota variation between dietary groups (52). Negative mock extractions were processed and analyzed together with all study samples, but we did not observe significant overlap with gastric tissue samples based on β -diversity metrics.

Data availability. FASTQ sequence data used in this study have been deposited to the Sequence Read Archive (SRA) at NCBI under the BioProject accession number PRJNA521338.

ACKNOWLEDGMENTS

We acknowledge the following funding sources through the National Institutes of Health: F32 Al120553 (J.P.Z.), K22 Al7220 (J.P.Z.), T32 CA057726 (M.G.V.), R01 Al101171 (E.P.S.), R01 Al069233 (E.P.S.), R01 Al069233 (E.P.S.), R01 Al138581 (E.P.S.), R01 CA077955 (R.M.P.), R01 DK058587 (R.M.P.), P30 DK058404 (R.M.P.), and P01 CA116087 (R.M.P.).

The funders had no role in study design, data collection and interpretation, or the decision to submit the work for publication.

REFERENCES

- Ferlay J, Soerjomataram I, Dikshit R, Eser S, Mathers C, Rebelo M, Parkin DM, Forman D, Bray F. 2015. Cancer incidence and mortality worldwide: sources, methods and major patterns in GLOBOCAN 2012. Int J Cancer 136:E359–E386. https://doi.org/10.1002/ijc.29210.
- Ohnishi N, Yuasa H, Tanaka S, Sawa H, Miura M, Matsui A, Higashi H, Musashi M, Iwabuchi K, Suzuki M, Yamada G, Azuma T, Hatakeyama M. 2008. Transgenic expression of *Helicobacter pylori* CagA induces gastrointestinal and hematopoietic neoplasms in mouse. Proc Natl Acad Sci U S A 105:1003–1008. https://doi.org/10.1073/pnas.0711183105.
- Akiba S, Neriishi K, Blot WJ, Kabuto M, Stevens RG, Kato H, Land CE. 1991. Serum ferritin and stomach cancer risk among a Japanese population. Cancer 67:1707–1712. https://doi.org/10.1002/1097-0142(19910315)67:6 <1707::AID-CNCR2820670638>3.0.CO;2-C.
- Nomura A, Chyou PH, Stemmermann GN. 1992. Association of serum ferritin levels with the risk of stomach cancer. Cancer Epidemiol Biomarkers Prev 1:547–550.
- Noto JM, Gaddy JA, Lee JY, Piazuelo MB, Friedman DB, Colvin DC, Romero-Gallo J, Suarez G, Loh J, Slaughter JC, Tan S, Morgan DR, Wilson KT, Bravo LE, Correa P, Cover TL, Amieva MR, Peek RM, Jr. 2013. Iron deficiency accelerates *Helicobacter pylori*-induced carcinogenesis in rodents and humans. J Clin Invest 123:479–492. https://doi.org/10.1172/ JCI64373.
- Human Microbiome Project Consortium. 2012. Structure, function and diversity of the healthy human microbiome. Nature 486:207–214. https://doi.org/10.1038/nature11234.
- Schwabe RF, Jobin C. 2013. The microbiome and cancer. Nat Rev Cancer 13:800–812. https://doi.org/10.1038/nrc3610.
- Zackular JP, Baxter NT, Iverson KD, Sadler WD, Petrosino JF, Chen GY, Schloss PD. 2013. The gut microbiome modulates colon tumorigenesis. mBio 4:e00692-13. https://doi.org/10.1128/mBio.00692-13.
- Zackular JP, Rogers MA, Ruffin MT, IV, Schloss PD. 2014. The human gut microbiome as a screening tool for colorectal cancer. Cancer Prev Res 7:1112–1121. https://doi.org/10.1158/1940-6207.CAPR-14-0129.

- Candela M, Turroni S, Biagi E, Carbonero F, Rampelli S, Fiorentini C, Brigidi P. 2014. Inflammation and colorectal cancer, when microbiotahost mutualism breaks. World J Gastroenterol 20:908–922. https://doi .org/10.3748/wjg.v20.i4.908.
- Sears CL, Garrett WS. 2014. Microbes, microbiota, and colon cancer. Cell Host Microbe 15:317–328. https://doi.org/10.1016/j.chom.2014.02.007.
- Wang LL, Yu XJ, Zhan SH, Jia SJ, Tian ZB, Dong QJ. 2014. Participation of microbiota in the development of gastric cancer. World J Gastroenterol 20:4948–4952. https://doi.org/10.3748/wjg.v20.i17.4948.
- Zackular JP, Baxter NT, Chen GY, Schloss PD. 2016. Manipulation of the gut microbiota reveals role in colon tumorigenesis. mSphere 1:e00001 -15. https://doi.org/10.1128/mSphere.00001-15.
- Yamamura K, Baba Y, Nakagawa S, Mima K, Miyake K, Nakamura K, Sawayama H, Kinoshita K, Ishimoto T, Iwatsuki M, Sakamoto Y, Yamashita Y, Yoshida N, Watanabe M, Baba H. 2016. Human microbiome *Fusobacterium nucleatum* in esophageal cancer tissue is associated with prognosis. Clin Cancer Res 22:5574–5581. https://doi.org/10.1158/1078-0432 .CCR-16-1786.
- Turnbaugh PJ, Ley RE, Hamady M, Fraser-Liggett CM, Knight R, Gordon JI. 2007. The human microbiome project. Nature 449:804–810. https:// doi.org/10.1038/nature06244.
- Noto JM, Peek RM, Jr. 2017. The gastric microbiome, its interaction with *Helicobacter pylori*, and its potential role in the progression to stomach cancer. PLoS Pathog 13:e1006573. https://doi.org/10.1371/journal.ppat .1006573.
- Franco AT, Israel DA, Washington MK, Krishna U, Fox JG, Rogers AB, Neish AS, Collier-Hyams L, Perez-Perez GI, Hatakeyama M, Whitehead R, Gaus K, O'Brien DP, Romero-Gallo J, Peek RM, Jr. 2005. Activation of beta-catenin by carcinogenic *Helicobacter pylori*. Proc Natl Acad Sci U S A 102:10646–10651. https://doi.org/10.1073/pnas.0504927102.
- Bik EM, Eckburg PB, Gill SR, Nelson KE, Purdom EA, Francois F, Perez-Perez G, Blaser MJ, Relman DA. 2006. Molecular analysis of the bacterial

mBio

microbiota in the human stomach. Proc Natl Acad Sci U S A 103:732–737. https://doi.org/10.1073/pnas.0506655103.

- Andersson AF, Lindberg M, Jakobsson H, Backhed F, Nyren P, Engstrand L. 2008. Comparative analysis of human gut microbiota by barcoded pyrosequencing. PLoS One 3:e2836. https://doi.org/10.1371/journal .pone.0002836.
- Maldonado-Contreras A, Goldfarb KC, Godoy-Vitorino F, Karaoz U, Contreras M, Blaser MJ, Brodie EL, Dominguez-Bello MG. 2011. Structure of the human gastric bacterial community in relation to *Helicobacter pylori* status. ISME J 5:574–579. https://doi.org/10.1038/ismej.2010.149.
- Dicksved J, Lindberg M, Rosenquist M, Enroth H, Jansson JK, Engstrand L. 2009. Molecular characterization of the stomach microbiota in patients with gastric cancer and in controls. J Med Microbiol 58:509–516. https://doi.org/10.1099/jmm.0.007302-0.
- 22. Aviles-Jimenez F, Vazquez-Jimenez F, Medrano-Guzman R, Mantilla A, Torres J. 2014. Stomach microbiota composition varies between patients with non-atrophic gastritis and patients with intestinal type of gastric cancer. Sci Rep 4:4202. https://doi.org/10.1038/srep04202.
- Eun CS, Kim BK, Han DS, Kim SY, Kim KM, Choi BY, Song KS, Kim YS, Kim JF. 2014. Differences in gastric mucosal microbiota profiling in patients with chronic gastritis, intestinal metaplasia, and gastric cancer using pyrosequencing methods. Helicobacter 19:407–416. https://doi.org/10 .1111/hel.12145.
- Wang L, Zhou J, Xin Y, Geng C, Tian Z, Yu X, Dong Q. 2016. Bacterial overgrowth and diversification of microbiota in gastric cancer. Eur J Gastroenterol Hepatol 28:261–266. https://doi.org/10.1097/MEG .000000000000542.
- Coker OO, Dai Z, Nie Y, Zhao G, Cao L, Nakatsu G, Wu WK, Wong SH, Chen Z, Sung JJY, Yu J. 2018. Mucosal microbiome dysbiosis in gastric carcinogenesis. Gut 67:1024–1032. https://doi.org/10.1136/gutjnl-2017 -314281.
- Ferreira RM, Pereira-Marques J, Pinto-Ribeiro I, Costa JL, Carneiro F, Machado JC, Figueiredo C. 2018. Gastric microbial community profiling reveals a dysbiotic cancer-associated microbiota. Gut 67:226–236. https://doi.org/10.1136/gutjnl-2017-314205.
- Calam J, Gibbons A, Healey ZV, Bliss P, Arebi N. 1997. How does *Helicobacter pylori* cause mucosal damage? Its effect on acid and gastrin physiology. Gastroenterology 113:S43–S49. https://doi.org/10 .1016/S0016-5085(97)80010-8.
- Sun YQ, Monstein HJ, Nilsson LE, Petersson F, Borch K. 2003. Profiling and identification of eubacteria in the stomach of Mongolian gerbils with and without *Helicobacter pylori* infection. Helicobacter 8:149–157. https://doi.org/10.1046/j.1523-5378.2003.00136.x.
- Zaman C, Osaki T, Hanawa T, Yonezawa H, Kurata S, Kamiya S. 2014. Analysis of the microbial ecology between *Helicobacter pylori* and the gastric microbiota of Mongolian gerbils. J Med Microbiol 63:129–137. https://doi.org/10.1099/jmm.0.061135-0.
- Osaki T, Matsuki T, Asahara T, Zaman C, Hanawa T, Yonezawa H, Kurata S, Woo TD, Nomoto K, Kamiya S. 2012. Comparative analysis of gastric bacterial microbiota in Mongolian gerbils after long-term infection with *Helicobacter pylori*. Microb Pathog 53:12–18. https://doi.org/10.1016/j .micpath.2012.03.008.
- Brandt S, Kwok T, Hartig R, Konig W, Backert S. 2005. NF-kappaB activation and potentiation of proinflammatory responses by the *Helicobacter pylori* CagA protein. Proc Natl Acad Sci U S A 102:9300–9305. https:// doi.org/10.1073/pnas.0409873102.
- 32. Wada A, Mori N, Oishi K, Hojo H, Nakahara Y, Hamanaka Y, Nagashima M, Sekine I, Ogushi K, Niidome T, Nagatake T, Moss J, Hirayama T. 1999. Induction of human beta-defensin-2 mRNA expression by *Helicobacter pylori* in human gastric cell line MKN45 cells on *cag* pathogenicity island. Biochem Biophys Res Commun 263:770–774. https://doi.org/10.1006/ bbrc.1999.1452.
- Wada A, Ogushi K, Kimura T, Hojo H, Mori N, Suzuki S, Kumatori A, Se M, Nakahara Y, Nakamura M, Moss J, Hirayama T. 2001. *Helicobacter pylori*mediated transcriptional regulation of the human beta-defensin 2 gene requires NF-kappaB. Cell Microbiol 3:115–123. https://doi.org/10.1046/j .1462-5822.2001.00096.x.
- Hamanaka Y, Nakashima M, Wada A, Ito M, Kurazono H, Hojo H, Nakahara Y, Kohno S, Hirayama T, Sekine I. 2001. Expression of human beta-defensin 2 (hBD-2) in *Helicobacter pylori* induced gastritis: antibacterial effect of hBD-2 against *Helicobacter pylori*. Gut 49:481–487. https://doi.org/10.1136/gut.49.4.481.
- Papa A, Danese S, Sgambato A, Ardito R, Zannoni G, Rinelli A, Vecchio FM, Gentiloni-Silveri N, Cittadini A, Gasbarrini G, Gasbarrini A. 2002. Role

of *Helicobacter pylori* CagA⁺ infection in determining oxidative DNA damage in gastric mucosa. Scand J Gastroenterol 37:409–413. https://doi.org/10.1080/003655202317316033.

- Bagchi D, McGinn TR, Ye X, Bagchi M, Krohn RL, Chatterjee A, Stohs SJ. 2002. *Helicobacter pylori*-induced oxidative stress and DNA damage in a primary culture of human gastric mucosal cells. Dig Dis Sci 47: 1405–1412. https://doi.org/10.1023/A:1015399204069.
- Gooz M, Hammond CE, Larsen K, Mukhin YV, Smolka AJ. 2000. Inhibition of human gastric H⁺-K⁺-ATPase alpha-subunit gene expression by *Helicobacter pylori*. Am J Physiol Gastrointest Liver Physiol 278:G981–G991. https://doi.org/10.1152/ajpgi.2000.278.6.G981.
- Saha A, Hammond CE, Trojanowska M, Smolka AJ. 2008. *Helicobacter pylori*-induced H,K-ATPase alpha-subunit gene repression is mediated by NF-kappaB p50 homodimer promoter binding. Am J Physiol Gastrointest Liver Physiol 294:G795–G807. https://doi.org/10.1152/ajpgi.00431.2007.
- Smolka AJ, Backert S. 2012. How *Helicobacter pylori* infection controls gastric acid secretion. J Gastroenterol 47:609–618. https://doi.org/10 .1007/s00535-012-0592-1.
- Gaddy JA, Radin JN, Loh JT, Zhang F, Washington MK, Peek RM, Jr, Algood HM, Cover TL. 2013. High dietary salt intake exacerbates *Helicobacter pylori*-induced gastric carcinogenesis. Infect Immun 81: 2258–2267. https://doi.org/10.1128/IAI.01271-12.
- Rolig AS, Cech C, Ahler E, Carter JE, Ottemann KM. 2013. The degree of *Helicobacter pylori*-triggered inflammation is manipulated by preinfec- tion host microbiota. Infect Immun 81:1382–1389. https://doi.org/10 .1128/IAI.00044-13.
- Lofgren JL, Whary MT, Ge Z, Muthupalani S, Taylor NS, Mobley M, Potter A, Varro A, Eibach D, Suerbaum S, Wang TC, Fox JG. 2011. Lack of commensal flora in *Helicobacter pylori*-infected INS-GAS mice reduces gastritis and delays intraepithelial neoplasia. Gastroenterology 140: 210–220. https://doi.org/10.1053/j.gastro.2010.09.048.
- Lertpiriyapong K, Whary MT, Muthupalani S, Lofgren JL, Gamazon ER, Feng Y, Ge Z, Wang TC, Fox JG. 2014. Gastric colonisation with a restricted commensal microbiota replicates the promotion of neoplastic lesions by diverse intestinal microbiota in the *Helicobacter pylori* INS-GAS mouse model of gastric carcinogenesis. Gut 63:54–63. https://doi.org/ 10.1136/gutjnl-2013-305178.
- 44. Lee CW, Rickman B, Rogers AB, Muthupalani S, Takaishi S, Yang P, Wang TC, Fox JG. 2009. Combination of sulindac and antimicrobial eradication of *Helicobacter pylori* prevents progression of gastric cancer in hyper-gastrinemic INS-GAS mice. Cancer Res 69:8166–8174. https://doi.org/10.1158/0008-5472.CAN-08-3856.
- 45. Schloss PD, Westcott SL, Ryabin T, Hall JR, Hartmann M, Hollister EB, Lesniewski RA, Oakley BB, Parks DH, Robinson CJ, Sahl JW, Stres B, Thallinger GG, Van Horn DJ, Weber CF. 2009. Introducing mothur: opensource, platform-independent, community-supported software for describing and comparing microbial communities. Appl Environ Microbiol 75:7537–7541. https://doi.org/10.1128/AEM.01541-09.
- Zackular JP, Moore JL, Jordan AT, Juttukonda LJ, Noto MJ, Nicholson MR, Crews JD, Semler MW, Zhang Y, Ware LB, Washington MK, Chazin WJ, Caprioli RM, Skaar EP. 2016. Dietary zinc alters the microbiota and decreases resistance to *Clostridium difficile* infection. Nat Med 22: 1330–1334. https://doi.org/10.1038/nm.4174.
- Pruesse E, Quast C, Knittel K, Fuchs BM, Ludwig W, Peplies J, Glockner FO. 2007. SILVA: a comprehensive online resource for quality checked and aligned ribosomal RNA sequence data compatible with ARB. Nucleic Acids Res 35:7188–7196. https://doi.org/10.1093/nar/gkm864.
- Edgar RC, Haas BJ, Clemente JC, Quince C, Knight R. 2011. UCHIME improves sensitivity and speed of chimera detection. Bioinformatics 27:2194–2200. https://doi.org/10.1093/bioinformatics/btr381.
- Wang Q, Garrity GM, Tiedje JM, Cole JR. 2007. Naive Bayesian classifier for rapid assignment of rRNA sequences into the new bacterial taxonomy. Appl Environ Microbiol 73:5261–5267. https://doi.org/10.1128/AEM .00062-07.
- Yue JC, Clayton MK. 2005. A similarity measure based on species proportions. Commun Stat Theory Methods 34:2123–2131. https://doi.org/ 10.1080/STA-200066418.
- Martin AP. 2002. Phylogenetic approaches for describing and comparing the diversity of microbial communities. Appl Environ Microbiol 68: 3673–3682. https://doi.org/10.1128/AEM.68.8.3673-3682.2002.
- Cutler DR, Edwards TC, Jr, Beard KH, Cutler A, Hess KT, Gibson J, Lawler JJ. 2007. Random forests for classification in ecology. Ecology 88: 2783–2792. https://doi.org/10.1890/07-0539.1.