



# Marginal calcification of thymoma: differences in the location of calcification indicate differences in the characteristics of thymomas

Rintaro Imazu<sup>1</sup>, Motoki Yano<sup>2</sup>, Yuka Kitagawa<sup>1</sup>, Ryotaro Katsuya<sup>1</sup>, Sawako Okamaoto<sup>1</sup>, Chihiro Furuta<sup>1</sup>, Yuta Kawasumi<sup>1</sup>, Naoki Ozeki<sup>1</sup>, Emiko Takahashi<sup>3</sup>, Takayuki Fukui<sup>1</sup>

<sup>1</sup>Division of Chest Surgery, Department of Surgery, Aichi Medical University, Nagakute, Japan; <sup>2</sup>Surgical Oncology Center, Oncology Center, Aichi Medical University Hospital, Nagakute, Japan; <sup>3</sup>Department of Surgical Pathology, Aichi Medical University Hospital, Nagakute, Japan

**Contributions:** (I) Conception and design: M Yano; (II) Administrative support: T Fukui; (III) Provision of study materials or patients: Y Kitagawa; (IV) Collection and assembly of data: C Furuta, R Katsuya, S Okamaoto, N Ozeki; (V) Data analysis and interpretation: R Imazu, E Takahashi; (VI) Manuscript writing: All authors; (VII) Final approval of manuscript: All authors.

**Correspondence to:** Motoki Yano, MD, PhD. Surgical Oncology Center, Oncology Center, Aichi Medical University Hospital, Nagakute, 1-1 Yazakokarimata, Nagakute 480-1195, Japan. Email: yano.motoki.369@aichi-med-u.ac.jp.

**Background:** Thymic epithelial tumors (TETs) are the most common tumors located in the anterior mediastinum. Calcification is sometimes observed in thymomas, especially in thymomas, and has been reported to be an indicator of the invasive behavior of thymomas. However, whether or not all calcification indicates invasive behavior is unclear. The present study therefore analyzed the location, size, and patterns of thymoma calcification and the relationships between calcification and clinicopathological factors and prognosis.

**Methods:** We conducted a retrospective study among 77 thymoma patients who underwent surgery between January 2012 and May 2022 and analyzed the relationship between the location of calcification and clinicopathological findings. The patients were categorized into three groups: those with inner calcification of the tumor (group I), those with marginal calcification (group M), and those without any calcification (group N).

**Results:** Calcification was identified in 13 thymomas (16.9%) in group I (n=8) and group M (n=5). Group M included significantly more low-risk thymomas than the other groups (P=0.030). In low-risk thymomas, especially type AB thymoma, marginal calcification was observed more frequently than in other lesions. There were significant differences in age (P=0.024) and Masako-Koga stage (P=0.020) among the groups. In group I, younger patients and patients with advanced-stage disease were included. There were no significant differences in the rates of recurrence or the recurrence-free period among the groups. However, recurrence was not recognized in any members of group M.

**Conclusions:** The location of calcification should be a point of focus in thymomas, and differences in the location of calcification indicate differences in the characteristics of thymomas.

**Keywords:** Calcification; thymoma; thymic epithelial tumor (TET)

Submitted Feb 01, 2023. Accepted for publication Jun 12, 2023. Published online Jun 29, 2023.

doi: 10.21037/jtd-23-164

View this article at: <https://dx.doi.org/10.21037/jtd-23-164>

## Introduction

Thymomas are the most common tumor of the anterior mediastinum. Surgical resection has been recommended as

the principal treatment, and the completeness of resection is considered to be the most important determinant of long-term survival in these patients (1-3).

Recently, an increased incidence of small-sized thymic

epithelial tumors (TETs) has been reported. The differential diagnosis of thymoma and thymic carcinoma in small-sized TETs has not been easy preoperatively (4,5). TETs have been classified by their pathological results into three subgroups with increasing grades of malignancy: low-risk thymoma [World Health Organization (WHO) histological classification A, AB and B1], high-risk thymoma (B2 and B3), and thymic carcinoma (6). It would be beneficial if the malignancy grade of TETs were possible using usual radiological examinations without a tumor biopsy.

Calcification is reported in 10–40% of thymomas (7–10). The incidence of calcification might differ according to the WHO histological classification. In type B thymomas in particular, calcification may be found more frequently than in other types (8). Interestingly, the pattern, size, and location of calcification vary among lesions. However, while the presence of calcification reportedly indicates the tumor invasiveness of thymomas or the stage, we are unsure of whether or not all types of calcification indicate an invasive behavior, as we have experienced noninvasive thymoma cases in which calcification was located at the marginal zone.

In the present retrospective study, 77 thymomas were reviewed for their location, size, and patterns of calcification to determine the relationships between clinicopathological factors and prognosis and calcification. We present this article in accordance with the STROBE reporting checklist (available at <https://jtd.amegroups.com/article/view/10.21037/jtd-23-164/rc>).

## Methods

A retrospective review of clinical and pathologic data from

all patients undergoing surgery for thymomas at Aichi Medical University Hospital was conducted between January 2012 and May 2022. The study was conducted in accordance with the Declaration of Helsinki (as revised in 2013). This study was approved by the Institutional Review Board (IRB) of Aichi Medical University Hospital (No. 2022-702). As opt-out consent procedures have been adapted and the details of the study were shown on the website of the institution, written informed consent was not obtained from the patients.

We included only operated cases pathologically diagnosed with thymoma based on surgically resected samples. Patients without surgical resection were not included in the present study. Preoperative computed tomography (CT) findings were examined in all patients, and the pattern, size, and location of calcification were determined by two radiologists who specialized in diagnosing mediastinal lesions. Calcification was categorized by its location into two groups: those with inner calcifications of the tumor (group I) and those with marginal calcification (group M). Of note, only calcification located clearly at the marginal zone of the tumor was defined as marginal calcification. In addition, cases with both obvious marginal calcification and inner calcification were included in group M. Cases in group I were further categorized by the size of calcification as stippled calcification (0.1–0.3 cm), nodular calcification (0.4–1.9 cm), and large calcification ( $\geq 2.0$  cm), while cases in group M were further categorized by the pattern of calcification as focal or multifocal stippled calcification, dot-lined calcification, and ring calcification. Cases without calcification were defined as group N.

Both the Masaoka-Koga staging system (1,11) and T factor of the tumor-node-metastasis (TNM) staging system (12) were used for staging thymomas in the present study. For all groups, the clinicopathological factors and prognosis were analyzed. For the prognosis, only the recurrence-free portion was evaluated, as the survival time after recurrence in thymoma cases is long, and the impact of death from other causes becomes too large to compensate for.

## Statistical analyses

The EZR software program was used to perform the statistical analyses (13). Values are presented as the mean  $\pm$  standard deviation (SD) and were analyzed by the nonpaired *t*-test and one-way analysis of variance with multiple comparisons. The Masaoka-Koga stages and T factor of the TNM staging system were analyzed by nonparametric

### Highlight box

#### Key findings

- Calcification of thymoma could be classified into inner calcification and marginal calcification. The differences in the location of calcification indicate differences in the characteristics of thymomas.

#### What is known and what is new?

- In low-risk thymomas, especially type AB thymoma, marginal calcification was observed more frequently than in other lesions.
- In group I, younger patients and patients with advanced-stage disease were included.

#### What is the implication, and what should change now?

- The location of calcification should be a point of focus in thymomas.



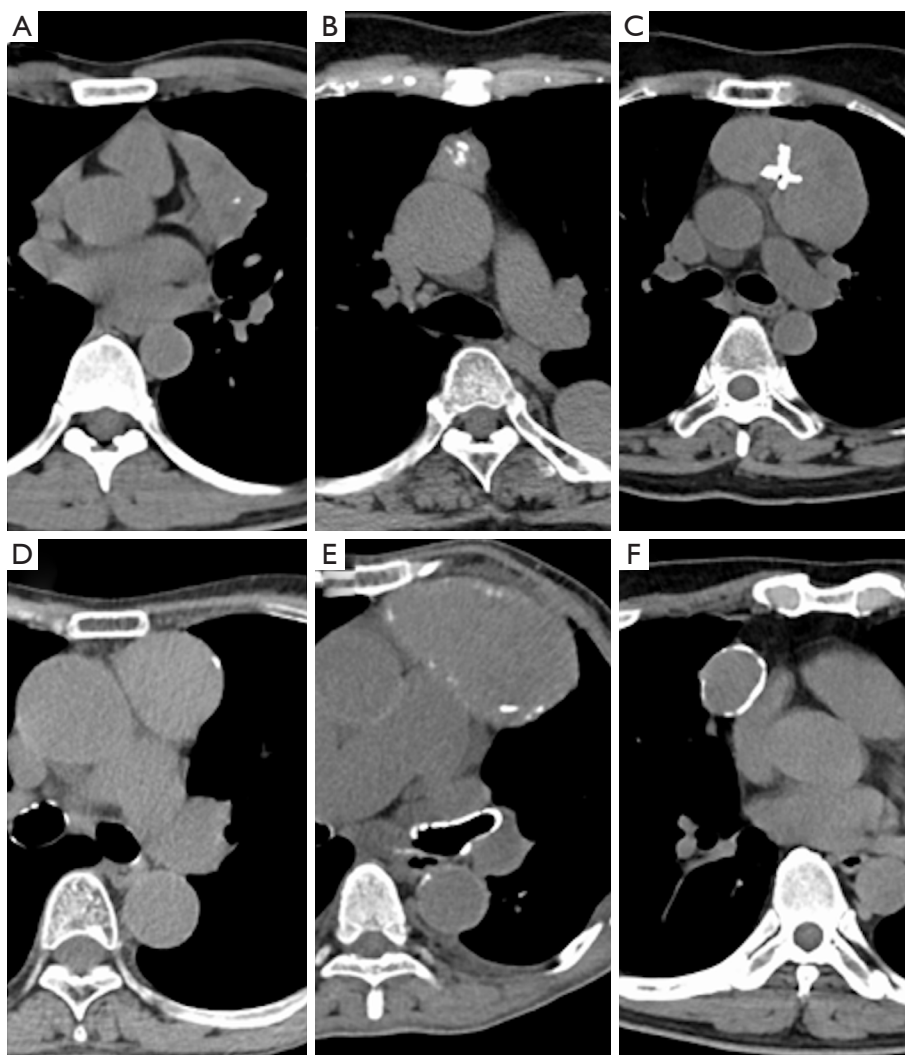

**Figure 1** CT findings of calcification. (A) Stippled calcification. (B) Nodular calcification. (C) Large calcification. The calcifications in (A-C) were classified into group I. (D) Stippled calcification. (E) Dot-lined calcification. (F) Ring calcification. The calcifications of (D-F) were classified into group M. Group I: those with inner calcification of the tumor. Group M: those with marginal calcification. CT, computed tomography.

analysis and pairwise comparisons using the Kruskal-Wallis test and Mann-Whitney U test. The significance of differences between categorized groups was evaluated using Pearson's  $\chi^2$  test. The survival analysis was performed by the Kaplan-Meier method and a univariate log-rank test. P values of  $<0.05$  were considered to indicate statistical significance.

## Results

### *Radiological characteristics of calcification*

Seventy-seven thymomas were reviewed to analyze the

presence of calcification and its pattern, size, and location. Calcification was recognized in 13 tumors (16.9%) that were categorized into groups I (n=8) and M (n=5). The typical figures of calcifications are shown in *Figure 1*. In group I, stippled calcification was recognized in two cases (*Figure 1A*), nodular calcification in five cases (*Figure 1B*), and large calcification in one case (*Figure 1C*). In group M, focal or multifocal calcification was recognized in three cases (*Figure 1D*), dot-lined calcification in one case (*Figure 1E*), and ring calcification in one case (*Figure 1F*).



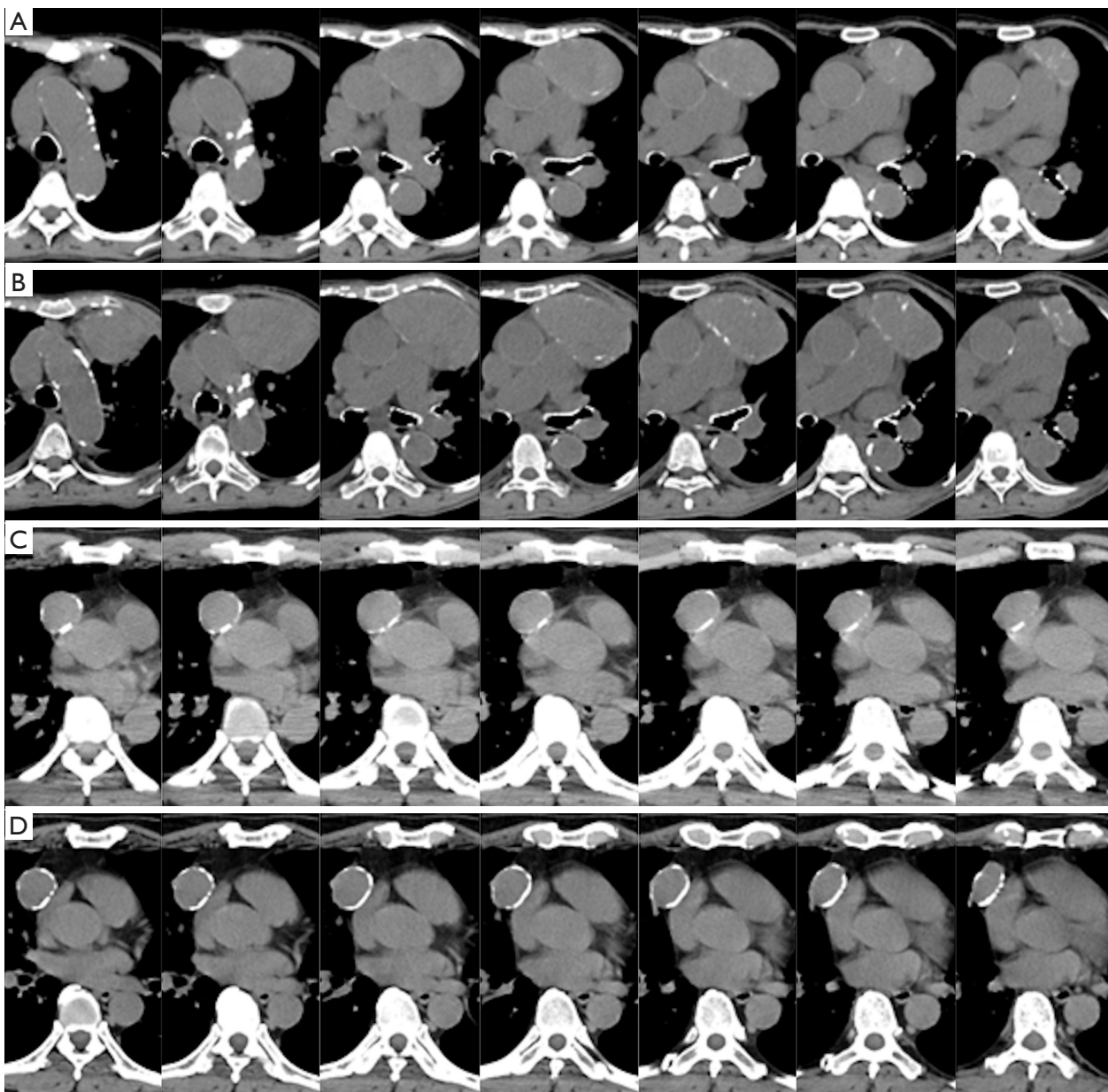

**Figure 2** CT findings of marginal calcification. (A) Case 1. Series of CT scans taken 2 years before the operation. (B) Case 1. A series of CT scans were taken immediately before the operation. (C) Case 2. Series of CT scans taken seven years before the operation. (D) Case 2. A series of CT scans were taken immediately before the operation. CT, computed tomography.

### Case presentation

#### Case 1 (Figures 1E,2A,2B)

A 71-year-old woman with dilated cardiomyopathy and chronic kidney disease requiring hemodialysis. Although an anterior mediastinal tumor had been noted 20 years ago, she had been followed up without surgical resection due to

comorbidities. Anti-AChR antibody was negative. Anemia appeared and progressed, and transfusion was repeated. She was diagnosed with pure red cell aplasia and referred to the Department of Thoracic Surgery. The maximum diameter of the tumor increased from 2.5 to 8.4 cm over 20 years. Marginal calcification was recognized on CT taken 2 years ago (Figure 2A), and the calcifications became clearer over

2 years (*Figure 2B*). Thoracoscopic thymectomy using the subxiphoid approach (14) was performed with an operation time of 190 min and blood loss of 10 g. The postoperative condition was excellent, and she was discharged on the fifth postoperative day. The pathological diagnosis was type AB thymoma with Masaoka-Koga stage I and T1aN0M0 TNM classification. She is alive without recurrence of thymoma at 17 months after the operation.

### Case 2 (*Figures 1F,2C,2D*)

A 65-year-old man underwent open abdominal surgery due to traffic trauma. At that time, an anterior mediastinal tumor had been pointed out incidentally by CT (*Figure 2C*). Following a 7-year follow-up period without enlargement of the tumor, he was referred to the Department of Thoracic Surgery (*Figure 2D*). The maximum diameter of the anterior mediastinal tumor was 3.0 cm. During this period, ring formation of calcification became more continuous, and calcification thickened partially. Anti-AChR antibody (3.6 nmol/dL) was positive, but symptoms of myasthenia gravis (MG) were not recognized. Thoracoscopic thymectomy using the subxiphoid approach was performed with an operation time of 104 min and 5 g of blood loss. The postoperative condition was excellent, and he was discharged on the third postoperative day. The pathological diagnosis was type AB thymoma with Masaoka-Koga stage I and T1aN0M0 TNM classification. He is alive without recurrence of thymoma at 16 months after the operation.

### Clinical and pathologic data (*Tables 1,2*)

There were 45 women and 32 men, with a mean age of 61 years old, ranging between 28 and 83 years old. The mean maximum tumor diameter (MD)  $\pm$  SD was 3.9 $\pm$ 2.0 cm. The pathological diagnoses of thymomas were type A (n=12), type AB (n=19), type B1 (n=10), type B2 (n=26), type B3 (n=7), and others (n=3), including micronodular thymoma with lymphoid stroma (n=2) and metaplastic thymoma (n=1). Seventeen of the 77 patients showed symptoms of MG. As with other autoimmune diseases, pure red cell aplasia, systemic lupus erythematosus (SLE), Issacs syndrome, and chronic thyroiditis were diagnosed in one non-MG patient each. Polymyositis and carditis were observed as complications in an MG patient. The Masaoka-Koga stages were I (n=42), II (n=28), III (n=4), and IVA (n=3). The T factors of the TNM classification were T1a (n=57), T1b (n=3), T2 (n=12), T3 (n=4), and T4 (n=1). There were no significant differences in any factors between cases with and

without calcification.

In the analysis among groups I, M, and N, there were significant differences in age (P=0.0097) and Masaoka-Koga stage (P=0.020). In group M, older patients and patients with early-stage disease accounted for the majority. In contrast, in group I, younger patients and patients with advanced-stage disease were included. There was no significant difference in the WHO classification among the groups (*Figure 3*). However, when thymomas were divided into low-risk thymomas (types A, AB, and B1) and high-risk thymomas (types B2 and B3), there was a significant difference among the groups (P=0.030), and in low-risk thymomas, especially type AB thymomas, marginal calcification was observed more frequently than in other types.

### The prognosis (*Figure 4*)

The average observation period was 42.9 (range, 0.1–133.0) months. There were 4 cases with recurrence and no deaths during the observation period. Only the Masaoka stage and TNM stage classification were prognostic factors for recurrence. There was no significant difference in the recurrence-free duration between the groups with and without calcification (P=0.667) (*Figure 4A*). There were also no significant differences in the recurrence-free duration between groups I, M, and N (P=0.759) (*Figure 4B*). There were many cases with a short observation period in all groups. However, recurrence has not been recognized in any cases of group M thus far.

### Pathological characteristics of calcification

In group I, multifocal and linear calcifications were identified in hyalinized stroma (*Figure 5A,5B*). These pathological photographs were of the case described in *Figure 1B*. In group M, linear calcification was identified in the thick capsule of the tumor (*Figure 5C,5D*). These pathological photographs were of the case described in *Figure 1F*.

### Discussion

In the present study, we were able to categorize the calcification of thymomas into inner calcification and marginal calcification based on the location of calcification. In addition, inner calcification was subclassified into stippled calcification, nodular calcification, and large calcification based on the maximum size of the calcification. Marginal calcification was similarly subclassified into focal

**Table 1** Characteristics of patients according to calcification

Characteristics	All cases	Calcification: + (n=13)/– (n=64)	P value
Age (years)	Range: 28–83 (mean: 61)	57/60	0.451
Gender	Female (n=45)	9/36	0.54
	Male (n=32)	4/28	
Maximal tumor diameter (cm)	3.9±2.0	Mean: 4.8/3.8	0.078
WHO pathological classification	A (n=12)	0/12	0.439
	AB (n=19)	5/14	
	B1 (n=10)	2/8	
	B2 (n=26)	5/21	
	B3 (n=7)	1/6	
	Others (n=3)	0/3	
MG	+ (n=17)	5/12	0.146
	– (n=60)	8/52	
Non-MG autoimmune disease	+ (n=5)	2/3	0.196
	– (n=72)	11/61	
Masaoka stage	I (n=42)	6/36	0.143
	II (n=28)	5/23	
	III (n=4)	0/4	
	IVA (n=3)	2/1	
	T factor	T1a (n=57)	
T1b (n=3)	0/3		
T2 (n=12)	2/10		
T3 (n=4)	1/3		
T4 (n=1)	1/0		
Cystic lesions	+ (n=6)	1/5	1
	– (n=71)	12/59	
Recurrence	+ (n=4)	1/3	0.531
	– (n=73)	12/61	
Recurrence-free period (months)	42.3±35.3	Mean: 45.2/41.7	0.746

Continuous values are presented as mean ± standard deviation. WHO, World Health Organization; MG, myasthenia gravis.

or multifocal calcification, dot-lined calcification, and ring calcification based on the calcification pattern. Of note, marginal calcification of TETs predicted low invasiveness of tumors and a low-risk pathology of thymoma, especially type AB thymoma. We were able to pathologically confirm the difference between inner calcification and marginal calcification. The presence of calcification in the thick

and firm capsule of the tumor in the marginal calcification group may therefore suggest a slow-growing tumor.

With the increasingly frequent performance of CT examinations, reports of the calcification of thymomas have been growing. The incidence of calcification ranges from 10–40% among thymomas (7–10). Tomiyama *et al.* reported a higher incidence of calcification in type B2 (61%) and B3

**Table 2** Characteristics of patients according to calcification categorized by its location

Characteristics	All cases	Calcification: group I (n=8)/group M (n=5)/group N (n=64)	P value
Age (years)	Range: 28–83 (mean: 61)	Mean: 48/71/60	0.0097 I vs. M: 0.0098 I vs. N: 0.053 M vs. N: 0.241
Gender	Female (n=45) Male (n=32)	6/3/36 2/2/28	0.733
Maximal tumor diameter (cm)	3.9±2.0 (cm)	Mean: 5.1/4.6/3.8	0.2
WHO pathological classification	A (n=12) AB (n=19) B1 (n=10) B2 (n=26) B3 (n=7) Others (n=3)	0/0/12 1/4/14 1/1/8 5/0/21 1/0/6 0/0/3	0.201
MG	+ (n=17) – (n=60)	4/1/12 4/4/52	0.132
Non-MG autoimmune disease	+ (n=5) – (n=72)	1/1/3 7/4/61	0.196
Masaoka stage	I (n=42) II (n=28) III (n=4) IVA (n=3)	2/4/36 4/1/23 0/0/4 2/0/1	0.020 I vs. M: 0.044 I vs. N: 0.034 M vs. N: 1.00
T factor	T1a (n=57) T1b (n=3) T2 (n=12) T3 (n=4) T4 (n=1)	4/5/48 0/0/3 2/0/10 1/0/3 1/0/0	0.236
Cystic lesions	+ (n=6) – (n=71)	1/0/5 7/5/59	0.684
Recurrence	+ (n=4) – (n=73)	1/0/3 7/5/61	0.53
Recurrence-free period (months)	42.3±35.3	Mean: 53.3/32.3/41.7	0.558

Continuous values are presented as the mean ± standard deviation. Group I: those with inner calcification of the tumor. Group M: those with marginal calcification. Group N: those without any calcification. WHO, World Health Organization; MG, myasthenia gravis.

thymomas (75%) (8) than in other types of thymoma and further found that invasive thymomas had a higher prevalence of foci of calcification than noninvasive thymomas (15). Yoshida *et al.* also reported that calcification in thymomas was more frequent in high-risk thymomas and those with an advanced Masaoka stage than in others (7), and the findings of Jeong *et al.* were consistent with this (low-risk thymoma, 10% *vs.* high-risk thymoma, 31%) (9). The presence of calcification in thymomas is now commonly considered to

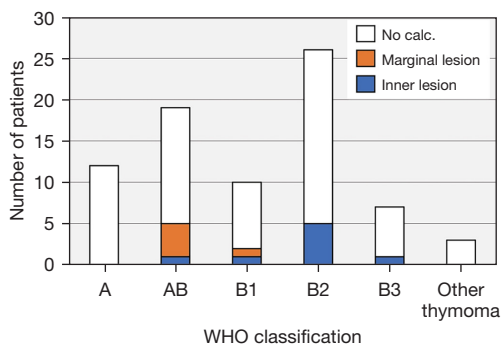

**Figure 3** WHO histological classifications and calcification. White column: no calcification. Orange column: marginal calcification. Blue column: inner calcification. While there was no significant difference among the histological groups, marginal calcification was observed more frequently in type AB thymomas than in nontype AB thymomas. Among the five major histological types of thymoma, there was a significant difference between low-risk thymoma (types A, AB, and B1) and high-risk thymoma (types B2 and B3) ( $P=0.017$ ). WHO, World Health Organization.

indicate tumor invasiveness and high-risk thymomas.

However, previous studies did not discuss the location of calcification. We experienced a case with dot-lined calcification (Figure 1E) and another case with ring calcification (Figure 1F) in group M. These cases initially inspired us to attempt the present study. We reviewed recent CT findings of thymomas and hypothesized the transition beginning from focal stippled calcification via multifocal stippled calcification, dot-lined calcification, to ring calcification and came to the conception of a group with marginal calcification. We also subclassified the cases with inner calcification based on the size of the calcification. We adopted 3 mm as the boundary between stippled calcification and nodular calcification, as reported by Yoshida *et al.* (7), and newly adapted a boundary of 2.0 cm to separate nodular calcification from large calcification. The validity of this subclassification is unclear.

Only a few cases involving ring calcification have been described. In the case reported by Yoshida *et al.*, the ring calcification was located at the marginal zone of the tumor, as in our case. However, in the case reported by Sano *et al.*, ring formation was incomplete, and it appeared that part of the tumor had been destroyed and overcame the calcification to infiltrate into the mediastinum (16). Siraj *et al.* reported a B3 thymoma case with ring calcification that seemed to be completely contained inside the tumor (17). Given these findings, the appearance of ring calcification may not necessarily indicate low invasiveness of a tumor or a low-risk pathology of thymoma. Whether the ring calcification is located at the marginal zone of the tumor may in fact be more important for indicating the low invasiveness of



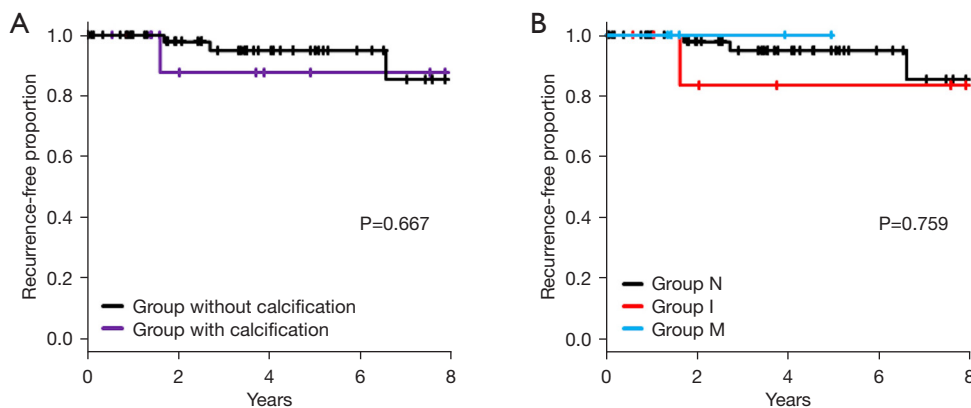

**Figure 4** Recurrence-free duration in the evaluated groups. (A) Groups with or without calcification. (B) Three groups I, M, and N. There was no significant difference between the groups. Group N: those without any calcification. Group I: those with inner calcification of the tumor. Group M: those with marginal calcification.





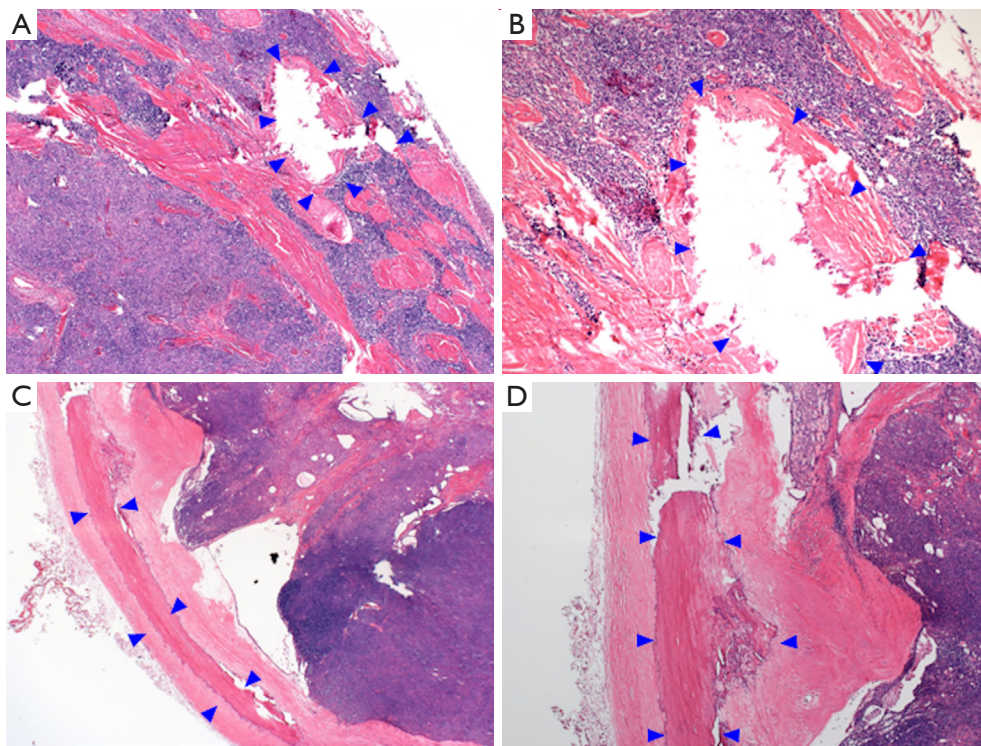

**Figure 5** Pathological characteristics of calcification using the hematoxylin and eosin stain. Blue arrowheads indicate locations of calcification. (A)  $\times 40$  and (B)  $\times 100$ : a case of group I (same case as in *Figure 1B*). (C)  $\times 40$  and (D)  $\times 80$ : a case of group M (same case as in *Figure 1F*). Group I: those with inner calcification of the tumor. Group M: those with marginal calcification.

tumors or a low-risk pathology in such cases.

In the present study, old patients were more common in group M than in the other groups. In our study setting, the patients with Masaoka stage IV disease were significantly younger (38 years old) than those with Masaoka stage I, II, and III disease (60, 61, and 60 years old, respectively;  $P=0.0036$ , 0.022, and 0.155, respectively). The lack of patients with Masaoka stage IV disease in group M may have led to the patients in this group being older than those in the other groups.

While the results of this study are encouraging, any conclusions should be tempered by the limitations. The single-institution setting, small number of cases, short observation period, and inclusion of only operated cases may limit the validity of the present results. We are planning our next study to involve multiple institutions with a large number of thymoma patients.

## Conclusions

We categorized thymoma cases based on the location of

calcification and indicated details of thymoma cases with calcifications. Differences in the location of calcification indicated differences in the characteristics of thymomas. Inner calcifications seemed to indicate more invasive characteristics than marginal calcifications. The location of calcification should therefore receive focus when evaluating thymomas.

## Acknowledgments

*Funding:* None.

## Footnote

*Reporting Checklist:* The authors have completed the STROBE reporting checklist. Available at <https://jtd.amegroups.com/article/view/10.21037/jtd-23-164/rc>

*Data Sharing Statement:* Available at <https://jtd.amegroups.com/article/view/10.21037/jtd-23-164/dss>

*Peer Review File:* Available at <https://jtd.amegroups.com/>

[article/view/10.21037/jtd-23-164/prf](https://doi.org/10.21037/jtd-23-164/prf)

**Conflicts of Interest:** All authors have completed the ICMJE uniform disclosure form (available at <https://jtd.amegroups.com/article/view/10.21037/jtd-23-164/coif>). The authors have no conflicts of interest to declare.

**Ethical Statement:** The authors are accountable for all aspects of the work in ensuring that questions related to the accuracy or integrity of any part of the work are appropriately investigated and resolved. The study was conducted in accordance with the Declaration of Helsinki (as revised in 2013). This study was approved by the Institutional Review Board of Aichi Medical University Hospital (No. 2022-702). As opt-out consent procedures have been adapted and the details of the study were shown on the website of the institution, written informed consent was not obtained from the patients.

**Open Access Statement:** This is an Open Access article distributed in accordance with the Creative Commons Attribution-NonCommercial-NoDerivs 4.0 International License (CC BY-NC-ND 4.0), which permits the non-commercial replication and distribution of the article with the strict proviso that no changes or edits are made and the original work is properly cited (including links to both the formal publication through the relevant DOI and the license). See: <https://creativecommons.org/licenses/by-nc-nd/4.0/>.

## References

- Masaoka A, Monden Y, Nakahara K, et al. Follow-up study of thymomas with special reference to their clinical stages. *Cancer* 1981;48:2485-92.
- Blumberg D, Port JL, Weksler B, et al. Thymoma: a multivariate analysis of factors predicting survival. *Ann Thorac Surg* 1995;60:908-13; discussion 914.
- Kondo K, Monden Y. Therapy for thymic epithelial tumors: a clinical study of 1,320 patients from Japan. *Ann Thorac Surg* 2003;76:878-84; discussion 884-5.
- Wright CD, Wain JC. Acute presentation of thymoma with infarction or hemorrhage. *Ann Thorac Surg* 2006;82:1901-4.
- Yano M, Sasaki H, Moriyama S, et al. Clinicopathological analysis of small-sized anterior mediastinal tumors. *Surg Today* 2014;44:1817-22.
- Chen G, Marx A, Chen WH, et al. New WHO histologic classification predicts prognosis of thymic epithelial tumors: a clinicopathologic study of 200 thymoma cases from China. *Cancer* 2002;95:420-9.
- Yoshida M, Kondo K, Miyamoto N, et al. Calcification in thymomas can predict invasiveness to surrounding organs. *Thorac Cancer* 2021;12:1857-63.
- Tomiyama N, Johkoh T, Mihara N, et al. Using the World Health Organization Classification of thymic epithelial neoplasms to describe CT findings. *AJR Am J Roentgenol* 2002;179:881-6.
- Jeong YJ, Lee KS, Kim J, et al. Does CT of thymic epithelial tumors enable us to differentiate histologic subtypes and predict prognosis? *AJR Am J Roentgenol* 2004;183:283-9.
- Jung KJ, Lee KS, Han J, et al. Malignant thymic epithelial tumors: CT-pathologic correlation. *AJR Am J Roentgenol* 2001;176:433-9.
- Koga K, Matsuno Y, Noguchi M, et al. A review of 79 thymomas: modification of staging system and reappraisal of conventional division into invasive and non-invasive thymoma. *Pathol Int* 1994;44:359-67.
- Detterbeck FC, Stratton K, Giroux D, et al. The IASLC/ITMIG Thymic Epithelial Tumors Staging Project: proposal for an evidence-based stage classification system for the forthcoming (8th) edition of the TNM classification of malignant tumors. *J Thorac Oncol* 2014;9:S65-72.
- Kanda Y. Investigation of the freely available easy-to-use software 'EZ R' for medical statistics. *Bone Marrow Transplant* 2013;48:452-8.
- Yano M, Moriyama S, Haneda H, et al. Thymectomy using the subxiphoid approach. *J Thorac Cardiovasc Surg* 2016;152:278-9.
- Tomiyama N, Müller NL, Ellis SJ, et al. Invasive and noninvasive thymoma: distinctive CT features. *J Comput Assist Tomogr* 2001;25:388-93.
- Sano A, Kawashima M. Thymoma with ring calcification. *Ann Thorac Surg* 2014;98:2202-4.
- Siraj F, Dhawan S, Jain D. Invasive thymoma with osseous metaplasia and cystic change in a case of myasthenia gravis: a rare presentation. *Gen Thorac Cardiovasc Surg* 2011;59:583-6.

**Cite this article as:** Imazu R, Yano M, Kitagawa Y, Katsuya R, Okamoto S, Furuta C, Kawasumi Y, Ozeki N, Takahashi E, Fukui T. Marginal calcification of thymoma: differences in the location of calcification indicate differences in the characteristics of thymomas. *J Thorac Dis* 2023;15(7):3741-3750. doi: 10.21037/jtd-23-164