

Pheochromocytoma Mimicking Acute Coronary Syndrome: A Case Report

Yanwei Cheng, Lijie Qin and Long Chen*

Department of Emergency, Henan Provincial People's Hospital, People's Hospital of Zhengzhou University, People's Hospital of Henan University, Zhengzhou, China

Pheochromocytoma is a rare catecholamine-secreting tumor with highly variable clinical presentations. We herein report a patient who presented to the emergency department with precordia pain, elevated myocardial enzymes, T-wave inversions on electrocardiogram and segmental ventricular wall motion abnormalities on echocardiography, which is normally managed as suspected acute coronary syndrome (ACS). However, the urgent coronary angiography showed normal coronary arteries. During his hospital stay, a sudden increase in blood pressure allowed us to suspect a pheochromocytoma, which was confirmed by elevated levels of catecholamines and by the finding of a right adrenal mass on magnetic resonance imaging. The tumor was successfully excised and the patient is now asymptomatic. This case illustrates that pheochromocytoma can present as a mimic of ACS but this is often difficult to diagnose at first glance and often misleads clinicians into making an incorrect diagnosis. In addition, clinicians should be familiar with clinical manifestations of pheochromocytoma, which can help raise clinical suspicion and facilitate the early diagnosis and treatment of pheochromocytoma.

Keywords: pheochromocytoma , catecholamine, acute coronary syndrome, electrocardiogram, case report

INTRODUCTION

Pheochromocytoma is a rare catecholamine-secreting neuroendocrine tumor that arises from chromaffin cells of the adrenal medulla or extra-adrenal paraganglia. Annually, only 2 to 9 per million of population are affected by pheochromocytoma (1). The clinical manifestations of pheochromocytoma varies widely, with fewer than 5% of patients presenting with the typical triad of symptoms consisting of headache, palpitations, and diaphoresis (2). Notably, when the paroxysmal excess release of catecholamines including norepinephrine and epinephrine into the circulation, pheochromocytoma can cause life-threatening cardiovascular complications and mimic acute coronary syndrome (ACS) *via* inducing severe vasoconstriction, coronary vasospasm, myocardial ischemia, injury, and necrosis (3), which often misleads clinicians, epically emergency physicians, into making an incorrect diagnosis.

Herein, we report the case of a 56-year-old male patient who presented with symptoms, elevated serum troponin, electrocardiographic and echocardiography changes suggestive of ACS that was ultimately diagnosed with pheochromocytoma.

OPEN ACCESS

Edited by:

Jose M Ramia, Hospital General Universitario de Alicante, Spain

Reviewed by:

Mariano Franco Campello, Hospital General Universitario de Alicante, Spain Ron Thomas Varghese, National Institutes of Health (NIH), United States

> *Correspondence: Long Chen 18234069506@139.com

Specialty section:

This article was submitted to Neuro-Oncology and Neurosurgical Oncology, a section of the journal Frontiers in Oncology

Received: 22 February 2022 Accepted: 22 March 2022 Published: 13 April 2022

Citation:

Cheng Y, Qin L and Chen L (2022) Pheochromocytoma Mimicking Acute Coronary Syndrome: A Case Report. Front. Oncol. 12:879714. doi: 10.3389/fonc.2022.879714

1

CASE PRESENTATION

This study adhered to the tenets of the Declaration of Helsinki. The patient provided written informed consent for the publication of any potentially identifiable images or data included in this case report.

A 56-year-old man was admitted to the emergency department with acute symptoms of precordia pain, chest tightness and diaphoresis for 1 hour. He had been experiencing these symptoms intermittently since the past 4 years but received no treatment. His medical history included hypertension diagnosed 3 years ago, with the highest recorded systolic pressure of 263 mmHg. He was taking angiotensinconverting enzyme inhibitor (ACEI) to lower his blood pressure (BP), however it was not stable, having frequent ups and downs. In addition, he had a longstanding history of smoking.

At presentation, physical examination revealed stable vital signs with body temperature of 36.6°C, respiratory rate of 16 bpm, heart rate (HR) of 96 bpm, BP of 134/87 mmHg, and normal heart and lung sounds on auscultation. Peripheral edema was also not found. Results of laboratory tests showed elevated troponin-I of 1.18 ng/mL (normal 0 - 0.5 ng/mL), elevated myoglobin (Myo) of 204 ng/ml (normal 0 - 107 ng/mL), and increased white blood cell count (WBC) of 19.1 × 10^9 /L (normal 3.5 - 9.5 × 10^9 /L) with 82.5% neutrophils (normal 40 - 75%) and normal C-reactive protein of 0.1 mg/mL (normal 0–10 mg/mL). Compared with the 12-lead electrocardiogram (ECG) of the last month, this ECG showed QT prolongation (QTc 446 ms) and T-wave inversions in leads I and V1 to V6 (**Figures 1A, B**). The

echocardiogram showed segmental wall motion abnormalities (hypokinesia of inter-ventricular septum, anterior wall, and apex), however left ventricular systolic contractility was preserved (ejection fraction 51%). The patient was highly suspected of acute non-ST segment elevation myocardial infarction (NSTEMI). An urgent coronary angiography (CAG) was performed. However, CAG showed no significant stenosis (**Figures 2A, B**). Next, the patient was transferred to the general ward for further examination and treatment.

On his third hospital day, we stumbled upon a significant BP fluctuation of up to 298/167 mmHg. A repeat ECG showed more obvious QT prolongation (QTc 497 ms) and T-wave inversions in the limb leads (I, II, III, AVL, AVR and AVF) and the chest leads (V1 to V6) (Figure 1C). In the context of the lack of findings during CAG, the fluctuating hypertension, together with the apparent ACS and increased WBC prompted the suspicion of pheochromocytoma, which was further supported by the markedly elevated plasma normetanephrine of 2195.91 pg/mL (normal < 90 pg/mL) and plasma metanephrine of 860.22 pg/mL (normal < 180 pg/mL). The magnetic resonance imaging (MRI) revealed a 68 x 61 mm mass in the right adrenal gland (Figure 3A). He underwent successful laparoscopic right adrenalectomy, and the pathological findings confirmed adrenal pheochromocytoma (Figures 3B, C). After the surgery, the patient was asymptomatic and his BP turned normal gradually. At the outpatient followup 1 year later, the postoperative echocardiogram showed resolution of all wall motion abnormalities. His postoperative ECG showed that QT prolongation and T-wave inversions disappeared (Figure 1D).

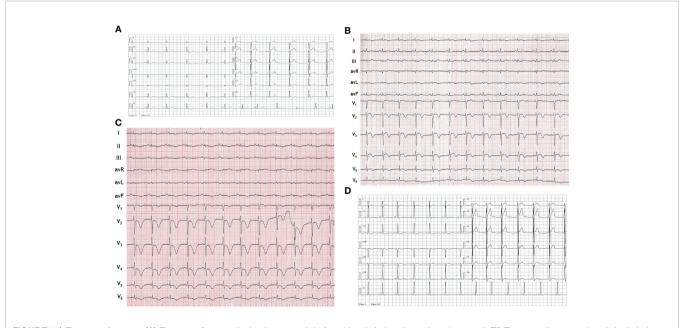

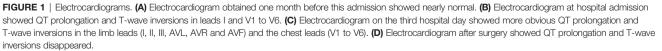

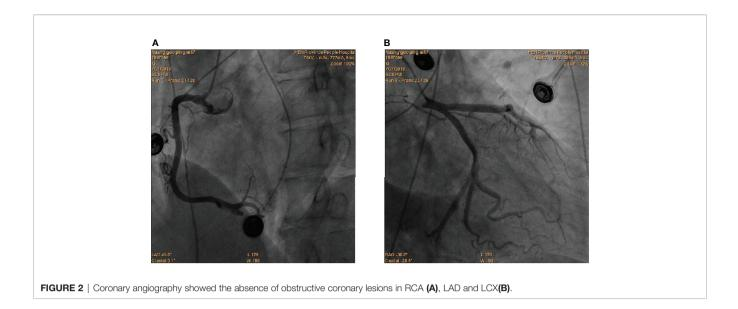

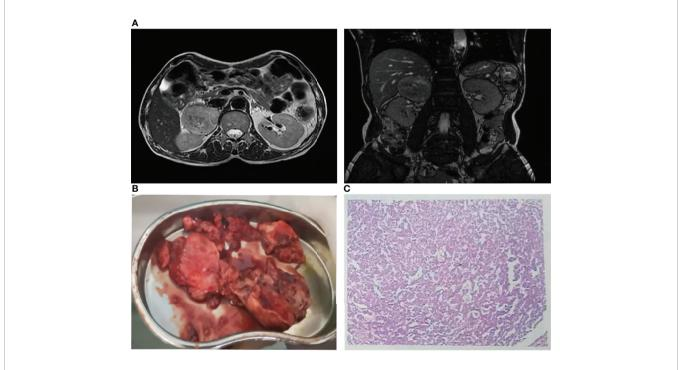

FIGURE 3 | (A) Magnetic resonance imaging demonstrated a 68 x 61 mm mass in the right adrenal gland. (B) Right adrenalectomy was performed to remove a huge pheochromocytoma. (C) Pathological examination showed pheochromocytoma.

DISCUSSION

Pheochromocytoma is a rare catecholamine-secreting tumor and is well recognized as "the great mimic" because it can present with a multitude of symptoms, such as hypertension, nausea, fever, flushing, sweating, anxiety, hyperglycaemia and weight loss, as well as arrhythmias, cardiomyopathy, heart failure (4, 5). There is a recently-growing body of literature on a minority of pheochromocytoma patients who present in occasionally ACS, which is bound to mislead physicians into making an incorrect diagnosis.

In the present case, the patient presented with precordia pain and had increased levels of myocardial injury markers, with T-wave inversions on ECG and segmental ventricular wall motion abnormalities on echocardiography. The patient was initially diagnosed with acute NSTEMI. However, CAG showed no acute occlusion of the coronary arteries. Fortunately, the pronounced fluctuation of BP provided us a hint of pheochromocytoma, in which the excess of catecholamine can cause chest discomfort due to an increase in myocardial oxygen consumption and cardiac afterload (6). In addition, high catecholamine levels can induce vasoconstriction of the coronary arteries resulting in elevated troponin level and ECG abnormalities in the absence of coronary occlusion (7). In contrast to ACS, the elevation of troponin level in pheochromocytoma is often mild (8). Limited cases had reported that ECG abnormalities in patients with pheochromocytoma showed ST-segment elevations and/or abnormal Q waves, as well as T-wave inversions and/or QT prolongation (9-12). The prolonged QT interval and T-wave inversions changes were also observed in this case. Previously, Ozyuncu et al. (13) reported the dynamic ECG changes that occurred daily after the pheochromocytoma attack. We also found that the QT prolongation and T-wave inversions on the second day of admission were more significant than that at arrival. These dynamic changes may be attributed to the dynamic changes of catecholamine levels after the initial pheochromocytoma attack.

Although pheochromocytoma can cause multiple cardiovascular complications, most of them are reversible after pheochromocytoma resection. In our case, the patient did not have the typical triad of pheochromocytoma but presented with ACS that caused abnormal changes in ECG and cardiac function. However, the abnormal changes in ECG and echocardiography caused by pheochromocytoma disappeared after tumor resection.

Previous study showed that catecholamine excess in pheochromocytoma was accompanied by an increase in inflammation markers, such as interleukin 6 (IL-6) (14, 15). As a mediator of inflammation, IL-6-induced leukocytosis has been reportedly present in pheochromocytoma. Wang et al. (16) presented a rare case of giant pheochromocytoma with leukemoid reaction. Our patient also showed a significant increase in WBC but normal CRP, which may be associated with pheochromocytoma rather than with concomitant infection.

REFERENCES

- Farrugia FA, Georgios M, Panagiotis T, Nikolaos Z, Anestis C, Dimitrios S, et al. Adrenal Incidentaloma or Epinephroma and Review of the Literature. Differential Diagnosis of Adrenal Incidentaloma. *Khirurgiia* (2016) 82 (3):120–8.
- Hodin R, Lubitz C, Phitayakorn R, Stephen A. Diagnosis and Management of Pheochromocytoma. *Curr Prob Surg* (2014) 51(4):151–87. doi: 10.1067/ j.cpsurg.2013.12.001
- Kumar A, Pappachan JM, Fernandez CJ. Catecholamine-Induced Cardiomyopathy: An Endocrinologist's Perspective. *Rev Cardiovasc Med* (2021) 22(4):1215–28. doi: 10.31083/j.rcm2204130
- Gu YW, Poste J, Kunal M, Schwarcz M, Weiss I. Cardiovascular Manifestations of Pheochromocytoma. *Cardiol Rev* (2017) 25(5):215–22. doi: 10.1097/CRD.00000000000141
- Reisch N, Peczkowska M, Januszewicz A, Neumann HP. Pheochromocytoma: Presentation, Diagnosis and Treatment. J Hypertens (2006) 24(12):2331–9. doi: 10.1097/01.hjh.0000251887.01885.54
- 6. Brown H, Goldberg PA, Selter JG, Cabin HS, Marieb NJ, Udelsman R, et al. Hemorrhagic Pheochromocytoma Associated With Systemic Corticosteroid Therapy and Presenting as Myocardial Infarction With

CONCLUSION

Pheochromocytoma can vary widely in the presentation and can mimic many other diseases, which can easily lead to a misdiagnosis. Here, we describe an uncommon presentation of pheochromocytoma mimicking ACS, and the cardiovascular complications are reversible after pheochromocytoma resection. However, this case reminds that clinicians should be familiar with clinical manifestations of pheochromocytoma and must consider pheochromocytoma in the differential diagnosis of patients presenting with ACS without coronary artery occlusion.

DATA AVAILABILITY STATEMENT

The original contributions presented in the study are included in the article/supplementary material. Further inquiries can be directed to the corresponding author.

ETHICS STATEMENT

The studies involving human participants were reviewed and approved by the Ethics Committee of Henan Provincial People's Hospital. The patients/participants provided their written informed consent to participate in this study. Written informed consent was obtained from the individual(s) for the publication of any potentially identifiable images or data included in this article.

AUTHOR CONTRIBUTIONS

LC was the patient's physician and collected the data for case presentation. YC conducted the literature search and prepared the first draft of the manuscript. LQ contributed with final manuscript drafting. All authors contributed to the article and approved the submitted version.

Severe Hypertension. J Clin Endocrinol Metab (2005) 90(1):563–9. doi: 10.1210/jc.2004-1077

- Prejbisz A, Lenders JW, Eisenhofer G, Januszewicz A. Cardiovascular Manifestations of Phaeochromocytoma. J Hypertens (2011) 29(11):2049–60. doi: 10.1097/HJH.0b013e32834a4ce9
- YH S, Falhammar H. Cardiovascular Manifestations and Complications of Pheochromocytomas and Paragangliomas. J Clin Med (2020) 9(8):2435 doi: 10.3390/jcm9082435
- Sanna GD, Talanas G, Fiore G, Canu A, Terrosu P. Pheochromocytoma Presenting as an Acute Coronary Syndrome Complicated by Acute Heart Failure: The Challenge of a Great Mimic. J Saudi Heart Assoc (2016) 28 (4):278–82. doi: 10.1016/j.jsha.2016.02.002
- Li SJ, Wang T, Wang L, Pang ZQ, Ma B, Li YW, et al. Ventricular Tachycardia and Resembling Acute Coronary Syndrome During Pheochromocytoma Crisis: A Case Report. *Medicine* (2016) 95(14):e3297. doi: 10.1097/ MD.000000000003297
- Lee TW, Lin KH, Chang CJ, Lew WH, Lee TI. Pheochromocytoma Mimicking Both Acute Coronary Syndrome and Sepsis: A Case Report. *Med Princ Pract* (2013) 22(4):405–7. doi: 10.1159/000343578
- 12. Menke-van der Houven van Oordt CW, Twickler TB, van Asperdt FG, Ackermans P, Timmers HJ, Hermus AR. Pheochromocytoma Mimicking

an Acute Myocardial Infarction. Neth Heart J (2007) 15(7-8):248-51. doi: 10.1007/BF03085991

- Ozyuncu N, Akturk S, Tan Kurklu TS, Erol C. Acute Coronary Syndrome-Like Presentation With Prolonged QT Interval: An Unusual Case of Pheochromocytoma. *BMJ Case Rep* (2016) 2016:bcr2016216142. doi: 10.1136/ bcr-2016-216142
- Cheng X, Zhang M, Xiao Y, Li H, Zhang Y, Ji Z. Interleukin-6-Producing Pheochromocytoma as a New Reason for Fever of Unknown Origin: A Retrospective Study. *Endocrine Pract* (2018) 24(6):507–11. doi: 10.4158/EP-2018-0048
- Zelinka T, Petrák O, Strauch B, Holaj R, Kvasnicka J, Mazoch J, et al. Elevated Inflammation Markers in Pheochromocytoma Compared to Other Forms of Hypertension. *Neuroimmunomodulation* (2007) 14(1):57–64. doi: 10.1159/000107289
- Wang Z, Cai Q, Li G, Jiang N, Niu Y. Giant Pheochromocytoma With Leukemoid Reaction: A Case Report. Urology (2017) 99:e17–9. doi: 10.1016/ j.urology.2016.08.021

Conflict of Interest: The authors declare that the research was conducted in the absence of any commercial or financial relationships that could be construed as a potential conflict of interest.

Publisher's Note: All claims expressed in this article are solely those of the authors and do not necessarily represent those of their affiliated organizations, or those of the publisher, the editors and the reviewers. Any product that may be evaluated in this article, or claim that may be made by its manufacturer, is not guaranteed or endorsed by the publisher.

Copyright © 2022 Cheng, Qin and Chen. This is an open-access article distributed under the terms of the Creative Commons Attribution License (CC BY). The use, distribution or reproduction in other forums is permitted, provided the original author(s) and the copyright owner(s) are credited and that the original publication in this journal is cited, in accordance with accepted academic practice. No use, distribution or reproduction is permitted which does not comply with these terms.