Hindawi BioMed Research International Volume 2018, Article ID 7919481, 5 pages https://doi.org/10.1155/2018/7919481

Research Article

Spermatogenesis Abnormalities following Hormonal Therapy in Transwomen

Sirachai Jindarak , ¹ Kasama Nilprapha, ¹ Taywin Atikankul, ² Apichai Angspatt, ¹ Pornthep Pungrasmi , ¹ Seree Iamphongsai, ¹ Pasu Promniyom, ¹ Poonpissamai Suwajo , ¹ Gennaro Selvaggi , ³ and Preecha Tiewtranon , ⁶

Correspondence should be addressed to Sirachai Jindarak; dr.sirachai@gmail.com

Received 24 October 2017; Revised 3 January 2018; Accepted 1 March 2018; Published 2 April 2018

Academic Editor: Takashi Yazawa

Copyright © 2018 Sirachai Jindarak et al. This is an open access article distributed under the Creative Commons Attribution License, which permits unrestricted use, distribution, and reproduction in any medium, provided the original work is properly cited.

Objective. To measure spermatogenesis abnormalities in transwomen at the time of sex reassignment surgery (SRS) and to analyze the association between hormonal therapy duration and infertility severity. Design. Retrospective study. Setting. University hospital. Patients. One-hundred seventy-three transwomen who underwent SRS from January 2000 to December 2015. Interventions. All orchidectomy specimens were retrospectively reviewed and classified. History of hormonal therapy duration was retrieved from medical records. $Main\ Outcome\ Measures$. Histological examinations of orchidectomy specimens were performed to assess spermatogenesis. Results. One-hundred seventy-three orchidectomy specimens were evaluated. Histological examinations showed maturation arrest in 36.4%, hypospermatogenesis in 26%, Sertoli cell-only syndrome in 20.2%, normal spermatogenesis in 11%, and seminiferous tubule hyalinization in 6.4% of the specimens. Spermatogenesis abnormality severity was not associated with the total therapy duration (P = 0.81) or patient age at the time of surgery (P = 0.88). Testicular volumes and sizes were associated with spermatogenesis abnormality severity (P = 0.001 and P = 0.026, right testicle and left testicle, resp.). Conclusion(s). Feminizing hormonal treatment leads to reductions in testicular germ cell levels. All transwomen should be warned about this consequence, and gamete preservation should be offered before starting hormonal treatment.

1. Introduction

The therapeutic approach to gender dysphoria consists of many treatment options, including psychological support and hormonal and surgical treatments [1]. The goal of hormonal therapy is to suppress endogenous hormone levels and to replace exogenous sex hormone levels with those of the desired gender. Using hormonal therapy may lead to adverse effects such as venous thromboembolism, hypertriglyceridemia, weight gain, and gallstones [2]. Therefore, hormonal therapy should be administered under the care of qualified health professionals such as endocrinologists.

For the best possible care, information regarding irreversible physical changes should be provided before the initiation of treatment [1]. Studies have shown that almost all Thai transsexuals self-medicate with hormonal therapy that includes hormones that are usually bought directly from the pharmacy without any prescription; therefore, transwomen are not warned about the loss of reproductive function [3, 4].

The objectives of this study were to identify spermatogenesis abnormalities in transwomen at the time of sex reassignment surgery (SRS) and to analyze the association between the level of infertility and duration of hormonal therapy.

¹Division of Plastic and Reconstructive Surgery, Department of Surgery, Faculty of Medicine, Chulalongkorn University, Bangkok, Thailand

²Division of Pathology, Faculty of Medicine, Chulalongkorn University, Bangkok, Thailand

³Department of Plastic Surgery, Institute of Clinical Sciences, Sahlgrenska Academy, University of Gothenburg, Sahlgrenska University Hospital, Gothenburg, Sweden

⁴Preecha Aesthetic Institute, Bangkok, Thailand

2 BioMed Research International

Classification of human spermatogenesis (H&E, ×400)

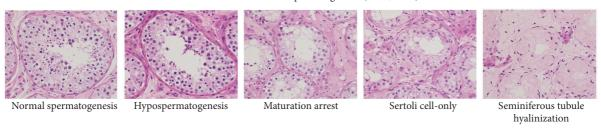

FIGURE 1: Classification of human spermatogenesis.

2. Materials and Methods

This study was approved by the Committee of Research Affairs, Faculty of Medicine, Chulalongkorn University (project number 081/59). All orchidectomy specimens obtained during SRS at King Chulalongkorn Memorial Hospital from January 2000 until December 2015 were retrospectively reviewed by an experienced pathologist. Clinical data such as age at the time of surgery, duration of hormonal therapy, and hormonal therapy type were retrieved from the medical records. Our practice requires all patients to discontinue hormonal treatment for 4 weeks prior to surgery.

Orchidectomy specimens were examined histologically under light microscopy. Slides were evaluated for seminiferous tubules, germ cells, Sertoli cells, basement membrane thickness, and other abnormalities. Then, specimens were classified histologically as follows (Figure 1) [8]:

- (i) *Normal testicular biopsy*: it is complete spermatogenesis during the entire biopsy and presence of normal intertubular tissue.
- (ii) *Hypospermatogenesis*: all stages of spermatogenesis are present but reduced to a varying degree. This includes a mixed pattern with some tubules showing Sertoli cells only or hyaline sclerosis, with other tubules containing complete spermatogenesis.
- (iii) *Maturation arrest*: it is complete arrest at a particular stage. This occurs most often at the spermatogonial or primary spermatocyte stage. If rare spermatids are present focally, then the lesion is classified as severe hypospermatogenesis rather than arrest.
- (iv) *Sertoli cell-only*: tubules contain only Sertoli cells and there is a complete absence of germ cells.
- (v) Seminiferous tubule hyalinization: it is thickening of the peritubular membranes due to fibrosis and basement membrane-like material and the absence of intratubular germ cells and Sertoli cells.

In some cases, right and left testicular biopsy results showed discordant patterns. Regarding the clinical implications for fertility, patients who had discordant patterns in their testicular biopsy results were classified according to the less abnormal category. The number and percentage of each spermatogenesis classification were calculated using IBM SPSS Statistics 22. Categorical variables were compared using

TABLE 1: Spermatogenesis classification of testicular specimens.

Classification	n	%
Normal spermatogenesis	19	11
Hypospermatogenesis	45	26
Maturation arrest	63	36.4
Sertoli cell-only syndrome	35	20.2
Seminiferous tubule hyalinization	11	6.4
Total	173	100

 χ^2 tests. One-way analysis of variance was used to compare continuous variables among these five histological groups. Kaplan-Meier curves were used to analyze the association of the duration of hormonal therapy and histological findings.

3. Results

A total of 173 transwomen underwent SRS at King Chulalongkorn Memorial Hospital between January 2000 and December 2015. The mean patient age on the day of the surgery was 26.09 ± 5.37 years. The mean testicular volume was 10.48 ± 7.46 ml in the right testicle and 9.89 ± 7.62 ml in the left testicle. The details of histopathological classification from the specimens are presented in Table 1. The most common abnormality was maturation arrest (63 patients; 36.4%). Normal spermatogenesis was found in 19 patients (11%). Three patients had discordant patterns as follows: normal and Sertoli cell-only, Sertoli cell-only and maturation arrest, and hypospermatogenesis and maturation arrest.

According to the available data, the mean duration of hormone use was 8.51 ± 4.67 years. The contraceptive pills used were Diane- 35° , Sucee $^{\circ}$, Yasmin $^{\circ}$, Androcur $^{\circ}$, Premarin $^{\circ}$, and Progynova $^{\circ}$; the contraceptive injection Progynon $^{\circ}$ was also used. Antiandrogens combined with estrogen were used for 18 patients (10.4%). Estrogen-only therapy was used for 38 patients (22%). Spironolactone and estrogen were used for one patient (0.6%). However, there were missing data regarding the types of hormones used for 57 patients (39%). The durations of hormonal treatments for each group are shown in Table 2. The mean ages between groups were not different (P = 0.88), and neither was the duration of hormonal exposure (P = 0.81). The Kaplan-Meier estimator in Figure 2 shows the duration of hormonal therapy that led to the absence of spermatozoa in testicular

BioMed Research International

	Normal Hypospermatogenesi		Maturation arrest	SCO	Seminiferous tubule hyalinization	
	n = 19	n = 45	n = 63	n = 35	n = 11	P
	(11%)	(26%)	(36.4%)	(20.2%)	(6.4%)	
Age	25.95 ± 3.98	26.04 ± 3.55	26.62 ± 6.62	25.49 ± 4.74	25.45 ± 7.76	0.88
Hormonal duration	9.40 ± 3.18	8.49 ± 3.99	8.09 ± 5.24	8.35 ± 3.88	10 ± 8.79	0.81
Testicular volume (ml	()					
Right	15.02 ± 2.50	12.14 ± 9.04	10.18 ± 6.07	7.43 ± 3.76	7.22 ± 3.50	0.001
Left	13.98 ± 10.0	10.38 ± 5.93	10.17 ± 9.06	7.21 ± 4.35	7.76 ± 5.16	0.026

TABLE 2: Different hormonal treatments sorted by spermatogenesis classification.

SCO, Sertoli cell-only.

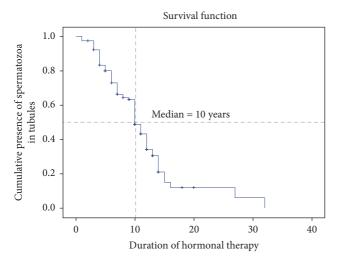

FIGURE 2: Kaplan-Meier curve shows the duration of hormonal therapy and the absence of spermatozoa in testicular tubules.

tubules (maturation arrest, Sertoli cell-only, and seminiferous tubule hyalinization). The mean duration was 10 years (95% confidence interval [CI], 9.03–10.97). The severity of abnormal spermatogenesis was directly associated with smaller volumes in both testes (P = 0.001 and P = 0.026).

4. Discussion

Although the number of scientific publications regarding the various treatments related to gender affirmation surgery is increasing, specific studies regarding spermatogenesis abnormalities following hormonal therapy in transwomen at the time of SRS are very limited, and the number of patients reported in these studies is very low [5, 6, 9, 10].

A case report of a transgender patient receiving estrogen showed a decreased amount of sperm in the semen after high-dose estrogen use for just 2 weeks [11]. Schneider et al. [6] examined the variations in spermatogenesis abnormalities in 46 testicular specimens from transwomen patients receiving the same antiandrogen and estrogen medications, as recommended by feminizing hormone guidelines, and their findings were similar to those of our study. However, in studies by Schneider et al. [6, 7], the proportion of those with normal (complete) spermatogenesis was higher than that of our

study (26% versus 11%). This may be due to early hormonal exposure for Thai transwomen. When comparing the mean patient ages, we found that Thai transwomen involved in those studies who had undergone surgery were younger (26 versus 42 years). The estimated age of hormone initiation in our study was 17.59 ± 4.52 years; however, these data were lacking in the German study [7].

In the present study, morphological changes following prolonged hormonal usage were found in Leydig cells, Sertoli cells, and spermatogonia. The abnormality most commonly found was maturation arrest (36.4%), followed by hypospermatogenesis (26%) and Sertoli cell-only syndrome (20.2%). Seminiferous tubule hyalinization, which has the worst reproductive prognosis, was found in only 6.4% of patients. Eleven percent of patients had normal spermatogenesis. Our patients discontinued hormonal treatment before surgery, which may have affected spermatogenesis to some degree. Regardless, the results resembled those of the study by Schulze [9]. Table 3 compares our findings with those of similar studies. When comparing groups with spermatozoa still in the tubules (normal and hypospermatogenesis groups combined versus other groups: 37% versus 63%), the results were close to those of a study performed in Singapore (focal or normal spermatogenesis, 3 patients; absent spermatogenesis, 7 patients) [5].

Decreased testicular volume appeared to be related to the severity of the spermatogenesis abnormality (Table 2), and smaller-than-normal testes were observed in Thai males with abnormalities in the same age groups (right: 10.48 ml versus 17.2 ml; left: 9.89 ml versus 17.2 ml) [12]. This result was similar to that of the study by Schneider et al. [7] in which the testicular weight decreased with the severity of spermatogenesis and was correlated with serum testosterone level.

The 2009 guidelines for endocrine treatment of transsexual people stated variable timing of male sexual dysfunction after starting hormonal treatment [2]. Currently, the microdissection testicular sperm extraction technique (micro-TESE) can retrieve sperm at hypospermatogenesis maturation arrest and from the Sertoli cell-only group, but the success rate is low [13–17]. Therefore, we advocate informing transsexual patients before the commencement of hormonal therapy.

	Studies			Spermatogenesis				
Year		N Countr	Country	Normal	Hypospermatogenesis	Maturation arrest	SCO	Seminiferous tubule hyalinization
1987	Thiagaraj et al. [5]	10	Singapore	← 30% →			← 70% →	
2013	Schneider et al. [6]	36	German	26%	28%	33%	11%	2%
2015	Schneider et al. [7]	108	German	24.07%	24.07%	35.17%	14.81%	1.85%
2017	Current study	173	Thailand	11%	26%	36.4%	20.2%	6.4%

TABLE 3: Comparison of spermatogenesis abnormalities in transsexual women in various studies.

SCO, Sertoli cell-only.

Because our study was retrospective, all patients were from Thailand, and patients were not followed by physicians during hormonal therapy. Data regarding hormonal usage were reported by patients; therefore, they might be somewhat inaccurate. To the best of our knowledge, this study is the largest series presenting spermatogenesis in a population of transwomen undergoing SRS following hormonal usage.

5. Conclusion

Feminizing hormonal treatment before SRS results in spermatogenesis abnormalities and loss of reproductive function. Maturation arrest was the most common abnormality encountered in our study (36.4%). Other abnormalities were hypospermatogenesis (26%) and Sertoli cell-only syndrome (20.2%). Normal spermatogenesis was present in only 11%. All transwomen should be advised about this adverse effect. Furthermore, cryopreservation of sperm before the initiation of hormonal treatment should be offered and discussed routinely.

Conflicts of Interest

The authors declare that there are no conflicts of interest regarding the publication of this article.

References

- [1] E. Coleman, W. Bockting, M. Botzer et al., "Standards of care for the health of transsexual, transgender, and gender-non-conforming people," *International Journal of Transgenderism*, vol. 13, version 7, no. 4, pp. 165–232, 2012.
- [2] W. C. Hembree, P. Cohen-Kettenis, H. A. Delemarre-Van De Waal et al., "Endocrine treatment of transsexual persons: An endocrine society clinical practice guideline," *The Journal of Clinical Endocrinology & Metabolism*, vol. 94, no. 9, pp. 3132–3154, 2009.
- [3] P. Chokrungvaranont, G. Selvaggi, S. Jindarak et al., "The development of sex reassignment surgery in Thailand: A social

- perspective," *The Scientific World Journal*, vol. 2014, Article ID 182981, 2014.
- [4] L. J. Gooren, T. Sungkaew, and E. J. Giltay, "Exploration of functional health, mental well-being and cross-sex hormone use in a sample of Thai male-to-female transgendered persons (kathoeys)," Asian Journal of Andrology, vol. 15, no. 2, pp. 280– 285, 2013.
- [5] D. Thiagaraj, R. Gunasegaram, A. Loganath, K. L. Peh, S. R. Kottegoda, and S. S. Ratnam, "Histopathology of the testes from male transsexuals on oestrogen therapy," *Annals, Academy of Medicine, Singapore*, vol. 16, no. 2, pp. 347-348, 1987.
- [6] F. Schneider, N. Kossack, J. Wistuba, S. Schlatt, and S. Kliesch, "In-depth characterization of human testicular tissue from patients suffering from gender identity disorder (GID) undergoing sex-reassignment surgery (SRS)," Fertility and Sterility, vol. 100, no. 3, pp. S67–S68, 2013.
- [7] F. Schneider, N. Neuhaus, J. Wistuba et al., "Testicular Functions and Clinical Characterization of Patients with Gender Dysphoria (GD) Undergoing Sex Reassignment Surgery (SRS)," *The Journal of Sexual Medicine*, vol. 12, no. 11, pp. 2190–2200, 2015.
- [8] L. A. Cerilli, W. Kuang, and D. Rogers, "A practical approach to testicular biopsy interpretation for male infertility," *Arch Pathol Lab Med*, vol. 134, no. 8, pp. 1197–1204, 2010.
- [9] C. Schulze, "Response of the human testis to long-term estrogen treatment: Morphology of Sertoli cells, Leydig cells and spermatogonial stem cells," *Cell and Tissue Research*, vol. 251, no. 1, pp. 31–43, 1988.
- [10] G. I. Kozlov, S. Kalinchenko, and B. Slonimskii, "[Spermatogenesis disorders in transsexual patients," *Probl Endokrinol (Mosk)*, vol. 40, no. 3, pp. 28-29, 1994.
- [11] H. Lubbert, I. Leo-Rossberg, and J. Hammerstein, "Effects of ethinyl estradiol on semen quality and various hormonal parameters in a eugonadal male," *Fertility and Sterility*, vol. 58, no. 3, pp. 603–608, 1992.
- [12] A. Aribarg, W. Kenkeerati, V. Vorapaiboonsak, S. Leepipatpaiboon, and T. M. M. Farley, "Testicular volume, semen profile and serum hormone levels in fertile Thai males," *International Journal of Andrology*, vol. 9, no. 3, pp. 170–180, 1986.
- [13] B. Bar-Shira Maymon, L. Yogev, H. Yavetz et al., "Spermatogonial proliferation patterns in men with azoospermia of different etiologies," *Fertility and Sterility*, vol. 80, no. 5, pp. 1175–1180, 2003.

BioMed Research International 5

[14] J. W. Weedin, R. C. Bennett, D. M. Fenig, D. J. Lamb, and L. I. Lipshultz, "Early versus late maturation arrest: Reproductive outcomes of testicular failure," *The Journal of Urology*, vol. 186, no. 2, pp. 621–626, 2011.

- [15] J. Weedin, D. Fenig, J. Mills, and L. Lipshultz, "Early versus late maturation arrest: incidence and clinical significance in testicular failure," *Fertility and Sterility*, vol. 90, p. S317, 2008.
- [16] L.-M. Su, G. D. Palermo, M. Goldstein, L. L. Veeck, Z. Rosenwaks, and P. N. Schlegel, "Testicular sperm extraction with intracytoplasmic sperm injection for nonobstructive azoospermia: Testicular histology can predict success of sperm retrieval," *The Journal of Urology*, vol. 161, no. 1, pp. 112–116, 1999.
- [17] K. Lin, M. Sammel, R. Ramaswamy, and P. Schlegel, "Sertoli cellonly pattern (SCO) does not always cause elevated FSH: impact on sperm retrieval results in non-obstructive azoospermia (NOA)," Fertility and Sterility, vol. 90, p. S97, 2008.