RESEARCH

Open Access



Effects of soybean meal fermented by *L. plantarum, B. subtilis* and *S. cerevisieae* on growth, immune function and intestinal morphology in weaned piglets

Jiajia Zhu², Mingxing Gao², Ruili Zhang², Zhuojian Sun², Chunmei Wang², Fenfang Yang², Tingting Huang², Shaoqi Qu², Li Zhao², Yuwen Li² and Zhihui Hao^{1*}

Abstract

Background: The present study compared the effects of soybean meal fermented by three different probiotics organisms with non-fermented soybean meal on growth performance, serum parameters, immune chemistry and intestinal morphology in weaned piglets.

Methods: One hundred and forty-four 35-day old crossbred (*Duroc* \times *Landrace* \times *Yorkshire*) piglets were randomly allocated into four different dietary treatments (n = 36 per group) containing 0, 5, 10 and 15% fermented soybean meal.

Results: The piglets fed fermented soybean meal showed an increase (p < 0.05) in average daily weight gain and a reduction in feed consumption (p < 0.05). The piglets fed 10 and 15% fermented soybean meal showed the greatest growth improvement with higher levels of serum alkaline phosphatase and total serum proteins. Serum urea nitrogen in the experimental group was significantly lower than control whereas serum IgG, IgM and IgA levels were all significantly higher. Moreover, villus height in the duodenum, jejunum, and ileum was significantly higher (p < 0.05) and the crypt depth was significantly lower (p < 0.05). The levels of the autophagy factor LC3B in piglets showed a downward trend in the jejunum and ileum compared to control.

Conclusions: Fermented soybean meal could significantly improve the growth, immune function and intestinal health in weaned piglets, and the best effective benefits showed in 10% FSBM group.

Keywords: Fermented soybean meal, Growth performance, Immune function, Serum parameters, Intestinal morphology, Piglets

Background

Newborn piglets have a very limited ability to digest feed and have immune systems lacking inherent disease resistance until 5 or 6-weeks of age [1]. Weaning stress is often accompanied by diarrhea, infection or even death due to lack of necessary immune function during a piglets life [2]. Antibiotics are used as feed additives for weaning piglets to reduce diarrhea and improve growth

*Correspondence: abplab@126.com

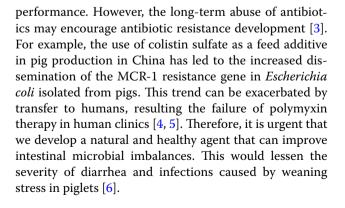

© The Author(s) 2017. This article is distributed under the terms of the Creative Commons Attribution 4.0 International License (http://creativecommons.org/licenses/by/4.0/), which permits unrestricted use, distribution, and reproduction in any medium, provided you give appropriate credit to the original author(s) and the source, provide a link to the Creative Commons license, and indicate if changes were made. The Creative Commons Public Domain Dedication waiver (http://creativecommons.org/ publicdomain/zero/1.0/) applies to the data made available in this article, unless otherwise stated.



¹ College of Veterinary Medicine, China Agricultural University, Beijing, People's Republic of China

Full list of author information is available at the end of the article

Probiotics are alternatives to in-feed antibiotics because they are successful in improving livestock production, efficiency and welfare [7]. Probiotic feeds have shown positive effects on piglets intestinal microbiota, increasing immunoreactivity while reducing diarrhea [8]. The administration of living microbial preparations are one part of probiotic treatments. However, another more effective pathway is microbial fermentation of feed. Microbial fermentation is a successful and effective way to remove anti-nutritional factors from feeds [9-11]. Experimentally, fermented soybeans have shown beneficial effects in the control of diarrhea in E. coli-challenged weaned piglets [12, 13]. This treatment improved intestinal morphology and digestive enzyme activities [14] and facilitated digestibility [15] caused by the elimination of glycinin, β-conglycinin, soybean trypsin inhibitor and flatulence-producing oligosaccharides in soybean meal [16].

Autophagy is a lysosomal degradation pathway that is essential for survival, differentiation, development and homeostasis [17]. A failure in autophagy is associated with a variety of diseases including the cellular immune responses caused by pathogenic microorganisms [18]. Autophagy is also a major intracellular pathway for the degradation and recycling of long-lived proteins and entire organelles. The LC3 proteins (MAP1-LC3s) are structural proteins of autophagosomal membranes [19]. ATG genes are regulators of autophagy and LC3B and ATG8F participate in autophagosome formation [20, 21].

The ideal situation would be to select probiotics for feed that would both improve soybean meal quality and enhance resistance to weaning stress by bolstering the intestinal microbiota. The use of a combination of *Lactobacillus plantarum*, *Bacillus subtilis* and *Saccharomyces cerevisiae* to generate a fermented soybean meal (FSBM) in weaned piglets has not been previously reported and a mixed probiotics fermented SBM might show some different effects on piglets. Therefore, the objective of this study was to evaluate the effects of mixed probiotics in FSBM on the growth performance, serum parameters, immune characteristics, intestinal morphology and autophagy of intestinal tissues in weaned piglets.

Methods

Materials

SBM was obtained from Qingdao Bohai Agricultural Development Company; *L. plantarum B. subtilis* and *S. cerevisiae* were obtained from the Mongolian Agricultural University, Shandong Academy of Agricultural Sciences and our laboratory. Anti-MAP1LC3B antibody was purchased from Biological Engineering (Shanghai).

FSBM preparation

L. plantarum was grown in de Man, Rogosa and Sharpe (MRS) medium and *B. subtilis* in Luria–Bertani medium

at 37 °C. *S. cerevisiae* was grown in yeast extract-peptonedextrose (YPD) medium at 30 °C. Fermentation was initiated by soaking SBM in distilled water to a achieve 30% moisture content. Water-soaked SBM and inoculated with a 10% mixture of equal cell numbers of *L. plantarum*, *B. subtilis* and *S. cerevisiae* to achieve 10⁸ cfu/g in SBM. SBM mixtures were anaerobically solid-state fermented at 37 °C for 48 h using a previously published protocol [22, 23]. FSBM was dried at 50 °C to a moisture content of 10%. Crude protein, KOH protein solubility of FSBM were determined by official methods of analysis [24]. Glycinin, β-conglycinin and trypsin inhibitor in FSBM were tested using a commercial kit (Dragontech Ark Biological Engineering Technology Center, Beijing, China) (Table 1).

Animals and experimental design

A total of 144 crossbred (*Duroc* \times *Landrace* \times *Yorkshire*) piglets were weaned at 35 days and randomly allotted to four treatment and feed diets containing 15% SBM as control; 10% SBM and 5% FSBM as test diet 1; 5% SBM and 10% FSBM as test diet 2; and 15% FSBM as test diet 3. All diets were supplemented with minerals and vitamins to meet or exceed the requirements for piglets (Table 2) [NRC (National Academy of Sciences-National Research Council) 1998], using minor modifications of previous studies [25, 26]. Piglets were fed the diets for 35 days and were given ad libitum access to granular feed and water. Six piglets of each treatment were selected randomly to humanly sacrifice for sample collection. Piglets were weighed on days 35 and 70 after weaning, and feed intake was recorded. The average daily gain (ADG), average daily feed intake (ADFI) and feed: gain ratio (FGR) was calculated from these data.

Sample collection

After treatment, blood samples were collected via the anterior vena cava and centrifuged at 3000 rpm for 10 min at 4 °C and kept at - 80 °C until use [27]. An

Table 1 Compositions of soybean meal (SBM) and fermented SBM (FSBM)

ltom	SBM	FSBM	
Item	SBIN	FSBIVI	
Crude protein (%) ^c	$43.03\pm0.39^{\rm b}$	48.74 ± 0.02^{a}	
KOH protein solubility (%)	88.89 ± 0.91^{a}	76.83 ± 1.25^{b}	
TCA soluble protein (%)	1.21 ± 0.06^{b}	12.06 ± 0.08^{a}	
Glycinin (mg/g) ^c	150.22 ± 0.08^{a}	26.98 ± 1.33^{b}	
β-conglycinin (mg/g) ^c	123.20 ± 1.49^{a}	36.13 ± 0.69^{b}	
Trypsin inhibitor (mg/g) ^c	11.16 ± 0.4^{a}	0.33 ± 0.02^{b}	
Stachyose (%)	5.79 ± 0.087^{a}	0.00 ^b	
Raffinose (%)	1.81 ± 0.16^{a}	0.00 ^b	

 $^{a, b}$ Means within rows with different letters differed significantly (p < 0.05)

 $^{\rm c}\,$ On a dry matter basis

Table 2 Composition of the experimental basal diet

Ingredient, as fed (%)	Control	5% FSBM	10% FSBM	15% FSBM
Corn	60	60	60	60
SBM	15	10	5	0
FSBM	0	5	10	15
Expanded soybean	7	7	7	7
Fishmeal	8	8	8	8
Calcium hydroxide	3.0	3.0	3.0	3.0
Limestone	2.0	2.0	2.0	2.0
Salt	0.35	0.35	0.35	0.35
Fat powder	3	3	3	3
Premix ^a	1.65	1.65	1.65	1.65
Total	100	100	100	100

^a Supplied the following (mg/kg): Fe, 20; Cu, 10; Zn, 100; Se, 0.3; Ca, 60; vitamin A, 10,000 IU; vitamin E, 70 mg; vitamin D3, 1500 IU; vitamin K, 0.8 mg; vitamin B1, 2 mg; vitamin B2, 4 mg; Vitamin B6, 5 mg

additional 5 mL blood sample from each animal was stored at 4 $^{\circ}$ C for the determination of blood cell content. Intestinal tissues were isolated rapidly and stored in 10% formalin for morphological examination.

Histological and morphological observations and quantitative analysis

Standard histological procedures were performed as previously described [7] [28]. Briefly, longitudinal sections of duodenum, jejunum and ileum tissues (3 cm obtained from the proximal duodenum, middle jejunum and proximal ileum) were collected and flushed using physiological saline to remove the gut contents. The tissues were fixed in 4% phosphate-buffered formaldehyde (pH 7.2) and embedded in paraffin.

Each intestinal section was treated with paraffin and cross-sectioned with a microtome and stained with hematoxylin and eosin. The villus height and crypt depth were determined according to previous methods [29]. Briefly, two cross sections (duodenum, jejunum and ileum) of each sample were prepared on a slide for morphometric analysis. Ten complete crypt-villus units were randomly selected from each sample and morphometric measurements were performed using an Olympus CKX41 microscope equipped with a digital camera (Olympus, Tokyo, Japan) and JD801 morphological analysis software.

Serum biochemical parameters

Serum biochemical parameters of samples were evaluated for alkaline phosphatase (ALP), aspartate transaminase (AST), urea nitrogen (UN), glucose (GLU), total protein [30], albumin (ALB), globulin (GLO), calcium (Ca), phosphate (P), using an automatic biochemical analyzer (7180ISE, Japan Hitachi High-Tech, Japan).

Determination of immune characteristics

The numbers of leukocytes, lymphocytes and lymphocyte ratios in the blood were determined using an automated blood cell analyzer (XT-2000iv, Simeon, Kang, Japan). Serum immunoglobulin A (IgA), IgM and IgG were determined with a commercial ELISA kit (Nanjing Jiancheng Bioengineering Institute, China).

Expression of LC3B on jejunum and ileum

LC3B (microtubule-associated protein 1 light chain 3B) was detected by semi-quantitative assessment of immunohistochemistry (IHC) experiments. IHC staining was performed as previously described [21]. Our aim was to observe the expression level of LC3B in the jejunum and ileum comparing FSBM groups with control. Briefly, paraffin samples of jejunum and ileum were deparaffinized and rehydrated with a graded alcohol series and heated for antigen retrieval in sodium citrate. All slides were incubated with anti-MAP1LC3B antibody at a 1:100 dilution overnight at 4 °C. The brown granules in the cytoplasm or in nuclei were regarded as positives [31].

Statistical analysis

All results are presented as mean \pm standard deviation (SD). GraphPad 5.0 was used figures. Statistical analyses were performed using SPSS V 16.0 (SPSS Inc., Chicago, USA) and the differences between groups were compared with one-way ANOVA followed by Dunnett's multiple comparison procedure. A *p* < 0.05 was regarded as statistically significant.

Results

Effect of FSBM diets on the growth performance and serum indicators in weaned piglets

Compared to the SBM group, the average daily gain of piglets fed 5 and 10% FSBM diets significantly increased by 36 and 32%, respectively (Fig. 1). Piglets given 15% FSBM had about half of these increases (18%). In the FSBM groups there were proportional feed gain ratio decreases by 11.27% compared with piglets fed control diet (Fig. 1). The final weights of piglets fed dietary FSBM were also higher than controls. The 5% FSBM (p < 0.01), 10% FSBM (p < 0.01) and 15% FSBM groups (p < 0.05) all showed significant increases. Importantly, the diarrhea rate significantly decreased in FSBM groups (p < 0.05). The correlation analysis between ADG, FGR and diarrhea demonstrated that ADG was negatively correlated with FGR (p = 0.002) and diarrhea (p = 0.003) (Additional file 1: Table S1).

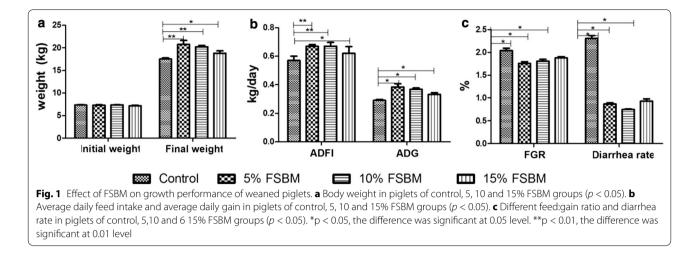

We found no significant differences in serum aspartate transaminase, total Ca or total p in the FSBM containing diets compared to controls. Piglets fed FSBM had higher levels of alkaline phosphatase, total protein, albumin and total globulins compared to piglets fed control diet, and the above parameters were increased by 7.84, 11.05, 9.6 and 12.90% respectively. The levels of serum glucose in piglets fed 10 and 15% FSBM increased by 17.78% although piglets fed 5% FSBM did not differ from controls. In FSBM containing diets, the levels of serum urea nitrogen were reduced by 20% and these levels were significantly lower than controls (Fig. 2).

Immune characteristics

Piglets fed FSBM diets had significantly higher IgA, IgG and IgM levels compared to the control diet. There were no significant differences in the IgA levels among piglets fed FSBM. However, the 15% FSBM diet showed elevated IgG levels compared to piglets fed 5 and 10% FSBM. IgM levels were higher in the latter two groups compared to piglets fed 5% FSBM (Fig. 3).

The numbers of white blood cells and lymphocytes as well as lymphocyte ratios were increased in FSBM groups. In groups fed FSBM, white blood cells were increased by 25.7, 51.5 and 70.2% in the three FSBM groups and lymphocytes increased by 18.6, 28.3 and 41.7%, respectively (Fig. 3). However, we found no significant differences in the numbers of white blood cells among piglets fed FSBM (Fig. 3). In contrast, piglets fed a 5% FSBM diet showed the lowest number of lymphocytes and piglets fed 15% FSBM had the highest (Fig. 3).

Intestinal morphology

Piglets fed FSBM displayed a greater villus height in the duodenum, jejunum and ileum compared to piglets fed control diet (Fig. 4). However, there were no significant

differences between piglets that were fed FSBM. The crypt depth was greater in the duodenum and jejunum in control piglets. The villus/crypt ratio in all three intestinal regions were significantly greater than control values. Piglets fed FSBM had long, round, regular and tapering villi. Shorter, disordered and broader villi were apparent in piglets fed control diets (Fig. 4).

Expression of LC3B was decreased in FSBM

LC3B is a marker of autophagic activity and we found larger and denser brown areas in the photomicrographs of the controls indicating higher LC3B expression. There was a lower expression of LC3B in the ileum compared with the jejunum (compare Fig. 5a with b). There was no difference between FSBM groups in the ileum and jejunum (Fig. 5).

Discussion

Stress is the most severe situation facing piglets during weaning and is often accompanied by harsh diarrhea [32]. Piglets may react to stressful conditions by activating physiological mechanisms to maintain homeostasis and in doing so, productivity may be compromised [33]. Currently, antibiotic resistance in piglets and the effects of stress indicate that new feed additives are needed as antibiotic replacements to treat diarrhea and the lackluster growth performance in piglets [7, 34]. In the current study, fermented soybean meal was tested as a unique technology that removes anti-nutritional factors and lessens weaning stress.

The significant increases in ADG, F:G ratio and ADFI in FSBM groups compared with controls reflected the enhanced feed utilization efficiency and improved growth performance that were similar with previous studies [35]. We found that the ADG indexes were correlated with significant improvements in F:G rates and lower rates of

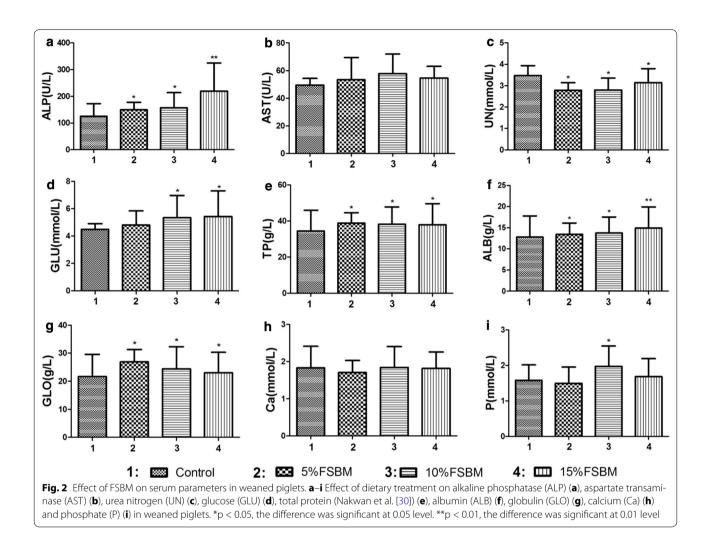

diarrhea. Trypsin inhibitor content and antigenic protein content was reduced to 0.33 and 20%, respectively. Stachyose and raffinose were completely absent in FSBM. The lactic acid and nutrient digestibility increased 3.75 and 7.5% respectively, and was consistent with previous reports [35, 36].

Piglets fed FSBM had increases an average daily weight gain of 3.2% and a feed gain ratio 11.3%. These values were much higher than the 1.44 and 5.56% values, respectively, previously reported [25]. However, the average daily weight gain of piglets fed 15% FSBM was lower than that of piglets fed 5 and 10% FSBM and was most likely due to excessive lactic acid in the feed. This would affect feed palatability leading to a decrease in average daily feed intake.

Diarrhea in piglets fed FSBM were decreased and the ALP, TP, ALB and GLU indexes increased, consistent with previous studies [37, 38]. ALP affects fat absorption, hydrolysis of monophosphate esters and transcellular solute transport [39]. These directly correlate with

digestive and absorptive functions in the intestinal tract [40]. Interestingly, serum urea decreased in FSBM diets compared to control. This indicated that the fermentation process altered nitrogen distribution within the feed [41]. However, overall serum parameters and growth performance were consistent with each other.

In previous studies, serum immune factors including lower IgG levels and increased IgA and IgM were observed [42] [43]. We found that IgG levels increased by 93.78%. Serum IgG concentrations reflect an animal's systemic immune status [32]. The level of white blood cells, lymphocytes, IgA and IgM were also increased by 14.32, 49.57, 69.7 and 54.8%, respectively, in our study. Lymphocyte proliferation is an important phase in the immune response of an animal and a proliferative response is antigen specific [44]. Piglet immunity is significantly reduced if β -conglycinin is not adequately inactivated during fermentation [45, 46]. Our results indicated an improvement of immune function in piglets that directly

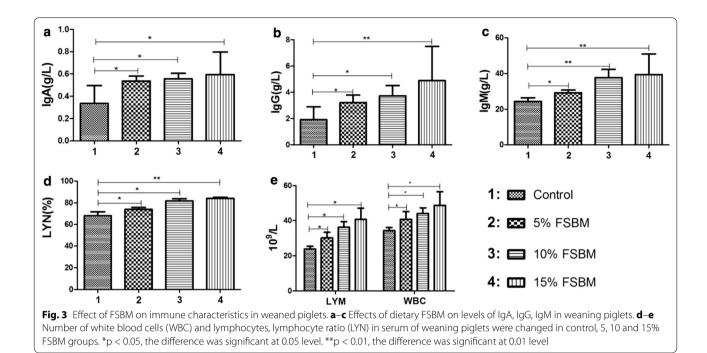

correlated with reductions of glycinin (81.89%) and β -conglycinin (70.67%) in FSBM.

Intestinal morphology reflected in villus height and crypt depth plays an essential role in nutrient absorption as well as providing a protective barrier. The facility of nutrient transport is closely related to the depth and width of villi as well as crypt depth [47]. Our study demonstrated that piglets fed FSBM had a significant increase in villi height in the duodenum, jejunum and ileum and a decrease in crypt depth compared to pigs fed SBM alone. Therefore, the ratio of villus height to crypt depth (V:C) for each of the intestinal segments increased.

We also found a negative correlation between trypsin inhibitor levels in SBM and villus height in weaning piglets [48]. SBM fermentation reduces anti-nutritional factors and therefore improves trypsin and chymotrypsin activities [49]. Our data suggests that FSBM lessens intestinal barrier injury and associated piglet diarrhea caused by weaning stress. This conclusion is consistent with other reports [2]. Accordingly, we can imagine that the expression of the autophagy related proteins might be changed in the intestinal tract [2].

LC3B expression is an indicator of an upregulation of autophagic activity. Our results indicated the piglets fed FSBM had a lower level of LC3B than that in controls both in the jejunum and ileum and there was no difference between FSBM groups. LC3B expression was higher in the jejunum than in the ileum, but the sample differences were not statistically significant. These findings indicated that the expression of LC3B in intestinal tract was changed by feeding piglets FSBM and suggested that LC3B might play a role in digestion and absorption. The decreased expression of LC3B in our experimental groups may mean less stimulation and more nutrition was supplied by FSBM to the intestinal tract. FSBM made piglets healthier than SBM but the effect on LC3B expression was subtle. This was consistent with reports that autophagy provides a survival advantage to cells with a long-time nutritional deprivation or other stresses [50]. The expression of LC3B in our results was much lower than found in vascular invasion or tumors [21]. Our piglets were all healthy without evidence of cancer. However, the differences in the results between jejunum and ileum are still unclear and need more study.

In the present study, we found an improvement in intestinal morphology that was consistent with the quality of FSBM compound probiotics. The FSBM diets showed a decreased incidence of diarrhea during weaning and improved growth performance, blood biochemical parameters, immune function and intestinal

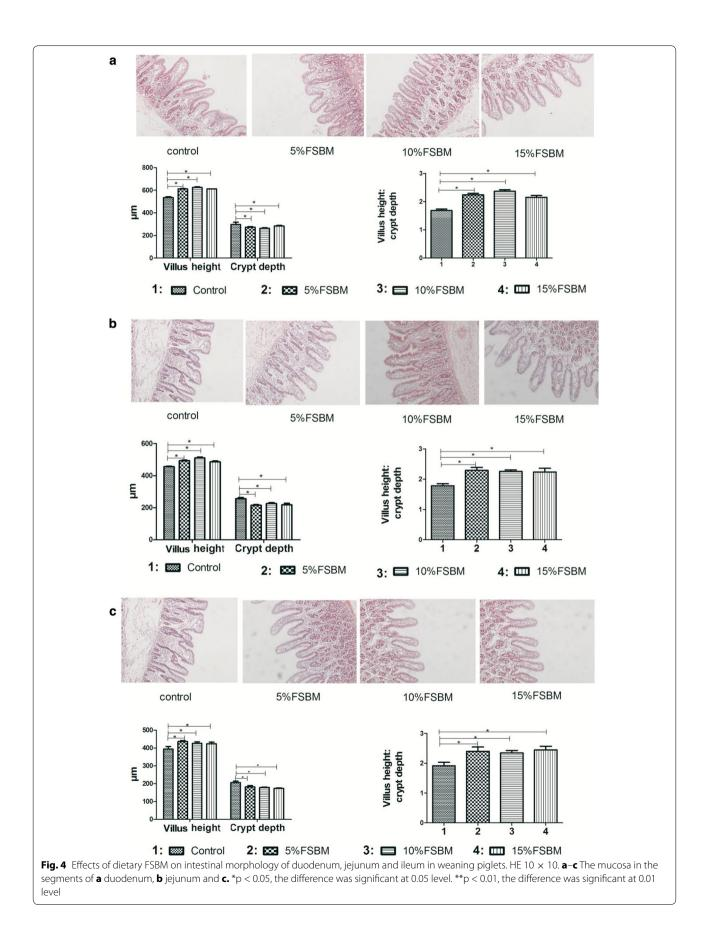

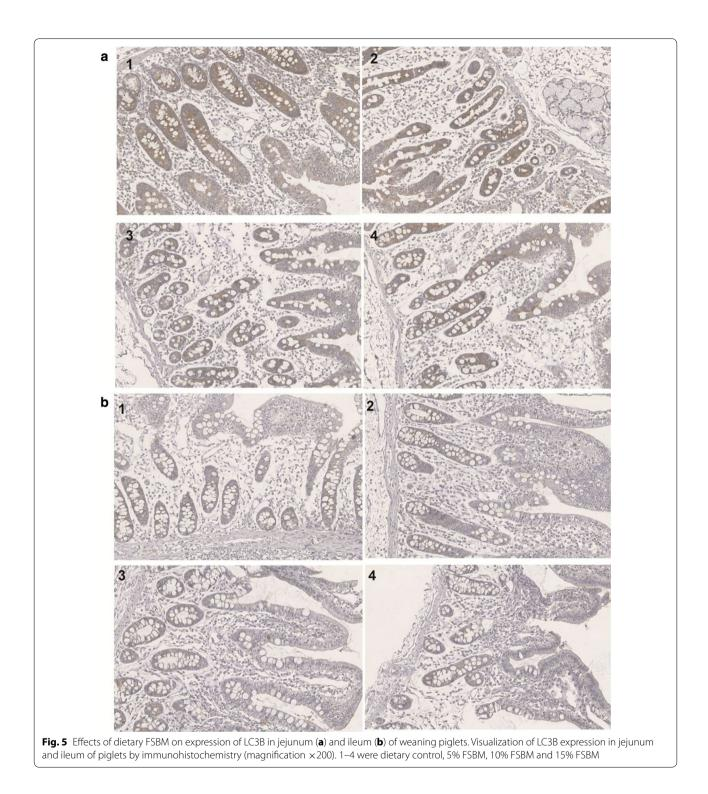

morphology of piglets. Autophagic activity of LC3B also reflected a healthy state. Overall, SBM fermentation improved digestion and nutrient utilization and a 10% FSBM supplement provided the greatest benefit.

Additional file

Additional file 1: Table S1. Correlations of ADG, FGR and Diarrhea.

Authors' contributions

ZH, MG, JZ, RZ and LZ conceived and designed the experiments; MG, JZ performed the experiments; TH and CW assisted in some procedures. MG and FY analyzed the data; RZ contributed reagents, materials and data analysis tools; MG and ZH wrote and revised the paper; ZH made the primary contributions to the experiments. All authors read and approved the final manuscript.

Author details

¹ College of Veterinary Medicine, China Agricultural University, Beijing, People's Republic of China. ² Agricultural Bio-pharmaceutical Laboratory, Qingdao Agricultural University, Qingdao 266109, China.

Acknowledgements

We gratefully acknowledge financial support from the Applied Basic Research Mutual Foundation of Qingdao (NO. 14-2-4-22-jch), the National Natural Science Foundation of China (NO. 31402256) and the International Advanced Agricultural Science and Technology Foundation of China (NO. 2016-X28).

Competing interests

The authors declare that they have no competing interests.

Ethical approval

This study was approved by the Qingdao Agricultural University Animal Experiment Committee and the animals were maintained in accordance with Qingdao Agricultural University guidelines for the care and use of laboratory animals.

Informed consent

Informed consent was obtained from all individual participants included in the study.

Publisher's Note

Springer Nature remains neutral with regard to jurisdictional claims in published maps and institutional affiliations.

Received: 1 July 2017 Accepted: 2 November 2017 Published online: 09 November 2017

References

- Weiner ML, Ferguson HE, Thorsrud BA, Nelson KG, Blakemore WR, Zeigler B, Cameron MJ, Brant A, Cochrane L, Pellerin M, Mahadevan B. An infant formula toxicity and toxicokinetic feeding study on carrageenan in preweaning piglets with special attention to the immune system and gastrointestinal tract. Food Chem Toxicol. 2015;77:120–31.
- Han M, Song P, Huang C, Rezaei A, Farrar S, Brown MA, Ma X. Dietary grape seed proanthocyanidins (GSPs) improve weaned intestinal microbiota and mucosal barrier using a piglet model. Oncotarget. 2016;7(49):80313–26.
- Xu YG, Yu H, Zhang L, Liu M, Qiao XY, Cui W, Jiang YP, Wang L, Li YJ, Tang LJ. Probiotic properties of genetically engineered *Lactobacillus plantarum* producing porcine lactoferrin used as feed additive for piglets. Process Biochem. 2016;51:719–24.
- Irrgang A, Roschanski N, Tenhagen BA, Grobbel M, Skladnikiewicz-Ziemer T, Thomas K, Roesler U, Kasbohrer A. Prevalence of mcr-1 in *E. coli* from livestock and food in Germany, 2010–2015. PLoS ONE. 2016;11:e0159863.

- Anjum MF, Duggett NA, AbuOun M, Randall L, Nunez-Garcia J, Ellis RJ, Rogers J, Horton R, Brena C, Williamson S, et al. Colistin resistance in Salmonella and Escherichia coli isolates from a pig farm in Great Britain. J Antimicrob Chemother. 2016;71:2306–13.
- 6. Campbell JM, Crenshaw JD, Polo J. The biological stress of early weaned piglets. J Anim Sci Biotechnol. 2013;4(1):19.
- Wang Y, Wu Y, Wang B, Cao X, Fu A, Li Y, Li W. Effects of probiotic Bacillus as a substitute for antibiotics on antioxidant capacity and intestinal autophagy of piglets. AMB Express. 2017;7(1):52.
- Scharek-Tedin L, Kreuzer-Redmer S, Twardziok SO, Siepert B, Klopfleisch R, Tedin K, Zentek J, Pieper R. Probiotic treatment decreases the number of CD14-expressing cells in porcine milk which correlates with several intestinal immune parameters in the piglets. Front Immunol. 2015;6:108.
- Roubos-van den Hil PJ, Nout MJ, Beumer RR, Van Der Meulen J, Zwietering MH. Fermented soya bean (tempe) extracts reduce adhesion of enterotoxigenic *Escherichia coli* to intestinal epithelial cells. J Appl Microbiol. 2009;106:1013–21.
- Chi CH, Cho SJ. Improvement of bioactivity of soybean meal by solidstate fermentation with *Bacillus amyloliquefaciens* versus *Lactobacillus* spp. and *Saccharomyces cerevisiae*. LWT-Food Sci Technol. 2016;68:619–25.
- Roh SG, Carroll JA, Kim SW. Effects of fermented soybean meal on innate immunity-related gene expressions in nursery pigs acutely challenged with lipopolysaccharides. Anim Sci J. 2015;86:508–16.
- Kiers JL, Meijer JC, Nout MJR, Rombouts FM, Nabuurs MJA, Meulen JVD. Effect of fermented soya beans on diarrhoea and feed efficiency in weaned piglets. J Appl Microbiol. 2003;95:545–52.
- Pluske JR, Pethick DW, Hopwood DE, Hampson DJ. Nutritional influences on some major enteric bacterial diseases of pig. Nutr Res Rev. 2002;15:333–71.
- Feng J, Liu X, Xu ZR, Lu YP, Liu YY. Effect of fermented soybean meal on intestinal morphology and digestive enzyme activities in weaned piglets. Dig Dis Sci. 2007;52:1845–50.
- Kiers JL, Nout RM, Rombouts FM. In vitro digestibility of processed and fermented soya bean, cowpea and maize. J Sci Food Agric. 2000;80:1325–31.
- 16. Bajpai S, Sharma A, Nath Gupta M. Removal and recovery of antinutritional factors from soybean flour. Food Chem. 2005;89:497–501.
- 17. Levine B, Kroemer G. Autophagy in the pathogenesis of disease. Cell. 2008;132:27–42.
- Virgin HW, Levine B. Autophagy genes in immunity. Nat Immunol. 2009;10:461–70.
- Srinivasula SM, Koukourakis MI, Kalamida D, Giatromanolaki A, Zois CE, Sivridis E, Pouliliou S, Mitrakas A, Gatter KC, Harris AL. Autophagosome proteins LC3A, LC3B and LC3C have distinct subcellular distribution kinetics and expression in cancer cell lines. PLoS ONE. 2015;10:e0137675.
- Mai S, Muster B, Bereiter-Hahn J, Jendrach M. Autophagy proteins LC3B, ATG5 and ATG12 participate in quality control after mitochondrial damage and influence lifespan. Autophagy. 2014;8:47–62.
- Wu D-H, Jia C-C, Chen J, Lin Z-X, Ruan D-Y, Li X, Lin Q, Min D, Ma X-K, Wan X-B, et al. Autophagic LC3B overexpression correlates with malignant progression and predicts a poor prognosis in hepatocellular carcinoma. Tumor Biology. 2014;35:12225–33.
- Kee-Jong Hong C-HL, Kim Sung Woo. Aspergillus oryzae GB-107 fermentation improves nutritional quality of food soybeans and feed soybean meal. J Med Food. 2004;7:430–5.
- Barampama Z, Simard RE. Effects of soaking, cooking and fermentation on composition, in vitro starch digestibility and nutritive value of common beans. Plant Food Hum Nutr. 1995;48:349–65.
- 24. Kavanagh F. Official methods of analysis of the AOAC, 13th ed. Edited by WILLIAM HORWITZ. The Association of Official Analytical Chemists, 1111 N. 19th St., Arlington, VA 22209. J Pharm Sci (US). 1981;70:1.
- Feng J, Liu X, Xu ZR, Lu YP, Liu YY. The effect of Aspergillus oryzae fermented soybean meal on growth performance, digestibility of dietary components and activities of intestinal enzymes in weaned piglets. Anim Feed Sci Tech. 2007;134:295–303.
- Yuan ZH, Wang JP, Zhang KY, Ding XM, Bai SP, Zeng QF, Xuan Y, Su ZW. Effect of vanadium and tea polyphenols on intestinal morphology, microflora and short-chain fatty acid profile of laying hens. Biol Trace Elem Res. 2016;174:419–27.
- 27. Cho JH, Min BJ, Chen YJ, Yoo JS, Wang Q, Kim JD, Kim IH. Evaluation of FSP (fermented soy protein) to replace soybean meal in weaned pigs: growth

performance, blood urea nitrogen and total protein concentrations in serum and nutrient digestibility. Asian Australas J Anim. 2007;20:1874–9.

- Wang X, Geng F, Wu J, Kou Y, Xu S, Sun Z, Feng S, Ma L, Luo Y. Effects of beta-conglycinin on growth performance, immunoglobulins and intestinal mucosal morphology in piglets. Arch Anim Nutr. 2014;68:186–95.
- 29. Wu G, Meier SA, Knabe DA. Dietary glutamine supplementation prevents jejunal atrophy in weaned pigs. J Nutr. 1996;126:2578–84.
- Nakwan N, Lertpichaluk P, Chokephaibulkit K, Villani P, Regazzi M, Imberti R. Pulmonary and systemic pharmacokinetics of colistin following a single dose of nebulized colistimethate in mechanically ventilated neonates. Pediatr Infect Dis J. 2015;34:961–3.
- Ma SS, Henry CE, Llamosas E, Higgins R, Daniels B, Hesson LB, Hawkins NJ, Ward RL, Ford CE. Validation of specificity of antibodies for immunohistochemistry: the case of ROR2. Virchows Arch. 2017;470:99–108.
- 32. Machado-Neto R, Graves CN, Curtis SE. Immunoglobulins in piglets from sows heat-stressed prepartum. J Anim Sci. 1987;65:11.
- Khafipour E, Munyaka PM, Nyachoti CM, Krause DO, Rodriguez-Lecompte JC. Effect of crowding stress and *Escherichia coli* K88+ challenge in nursery pigs supplemented with anti-*Escherichia coli* K88+ probiotics. J Anim Sci. 2014;92:2017–29.
- Bedford A, Li Z, Li M, Ji S, Liu W, Huai Y, de Lange CF, Li J. Epidermal growth factor-expressing *Lactococcus lactis* enhances growth performance of early-weaned pigs fed diets devoid of blood plasma. J Anima Sci. 2012;90:3.
- Yuan L, Chang J, Yin Q, Lu M, Di Y, Wang P, Wang Z, Wang E, Lu F. Fermented soybean meal improves the growth performance, nutrient digestibility, and microbial flora in piglets. Anim Nutr. 2017;3:19–24.
- 36. Kim SW, van Heugten E, Ji F, Lee CH, Mateo RD. Fermented soybean meal as a vegetable protein source for nursery pigs: I. Effects on growth performance of nursery pigs. J Anim Sci. 2009;88:214–24.
- Chiang G, Lu W, Piao X, Hu J, Gong L, Thacker P. Effects of feeding solidstate fermented rapeseed meal on performance, nutrient digestibility, intestinal ecology and intestinal morphology of broiler chickens. Asian Australas J Anim. 2010;23(2):263–71.
- Shi C, He J, Wang J, Yu J, Yu B, Mao X, Zheng P, Huang Z, Chen D. Effects of *Aspergillus niger* fermented rapeseed meal on nutrient digestibility, growth performance and serum parameters in growing pigs. Anim Sci J. 2016;87:557–63.
- Yang HS, Xiong X, Li JZ, Yin YL. Effects of chito-oligosaccharide on intestinal mucosal amino acid profiles and alkaline phosphatase activities, and serum biochemical variables in weaned piglets. Livest Sci. 2016;190:141–6.

- 40. Kattesh HG, Brown ME, Masincupp FB, Schneider JF. Protein-bound and unbound forms of plasma cortisol in piglets after castration at seven or
- 14 days of age. Res Vet Sci. 1996;61:4.
 Cho JH, MIn BJ, Chen YJ, Yoo JS, Wang Q, Kim JD, Kim IH. Evaluation of FSP (fermented soy protein) to replace soybean meal in weaned pigs: growth performance, blood urea nitrogen and total protein concentrations in serum and nutrient digestibility. Asian Australas J Anim. 2007;20:7.
- 42. Blecha F, Kelley KW. Effects of cold and weaning stressors on the antibody-mediated immune response of pigs. Anim Sci J. 1981;53(2):439–86.
- Sgp J. Serum proteins and some biochemical parameters in broiler chickens fed with raw and treated bitter vetch (*Vicia ervilia*) seeds. Pak J Biol Sci. 2007;10:5.
- 44. Liu X, Feng J, Xu Z, Lu Y, Liu Y. The effects of fermented soybean meal on growth performance and immune characteristics in weaned piglets. Turk J Vet Anim Sci. 2007;31(5):341–5.
- 45. Gizzarelli F, Corinti S, Barletta B, Iacovacci P, Brunetto B, Butteroni C, Afferni C, Onori R, Miraglia M, Panzini G, et al. Evaluation of allergenicity of genetically modified soybean protein extract in a murine model of oral allergen-specific sensitization. Clin Exp Allergy. 2006;36(2):238–48.
- Wang X, Geng F, Wu J, Kou Y, Xu S, Sun Z, Feng S, Ma L, Luo Y. Effects of beta-conglycinin on growth performance, immunoglobulins and intestinal mucosal morphology in piglets. Arch Anim Nutr. 2014;68(3):186–95.
- Hedemann MS, Højsgaard S, Jensen BB. Small intestinal morphology and activity of intestinal peptidases in piglets around weaning. J Anim Physiol Anim Nutr. 2003;87(1–2):32–41.
- Zarkadas LN, Wiseman J. Erratum to: influence of processing of full fat soya beans included in diets for piglets II. Digestibility and intestinal morphology [Animal Feed Science and Technology (2005) 118: 121–137]. Anim Feed Sci Technol. 2005;118(1):353.
- Seo SH, Cho SJ. Changes in allergenic and antinutritional protein profiles of soybean meal during solid-state fermentation with *Bacillus subtilis*. LWT-Food Sci Technol. 2016;70:208–12.
- Eisenberg-Lerner A, Bialik S, Simon HU, Kimchi A. Life and death partners: apoptosis, autophagy and the cross-talk between them. Cell Death Differ. 2009;16:966–75.

Submit your next manuscript to BioMed Central and we will help you at every step:

- We accept pre-submission inquiries
- Our selector tool helps you to find the most relevant journal
- We provide round the clock customer support
- Convenient online submission
- Thorough peer review
- Inclusion in PubMed and all major indexing services
- Submit your manuscript at www.biomedcentral.com/submit

• Maximum visibility for your research



Page 10 of 10

