

Anatomic Variations of Pancreaticobiliary Union

Fadil Sherifi^{1,2*}, Sadi Bexheti¹, Zaim Gashi², Ismet Bajraktari³, Jeton Shatri^{1,4}, Ali Lahu⁵

¹Institute of Anatomy, Medical Faculty, University of Prishtina, Prishtina, Kosovo; ²Clinic of Gastroenterology with Hepatology, University Clinical Centre of Kosovo, Prishtina, Kosovo; ³Medical University "Resonance", Prishtina, Kosovo; ⁴Clinic of Radiology, University Clinical Centre of Kosovo, Prishtina, Kosovo; ⁵University "Fama", Prishtina, Kosovo

Abstract

Citation: Sherifi F, Bexheti S, Gashi Z, Bajraktari I, Shatri J, Lahu A. Anatomic Variations of Pancreaticobiliary Union. Open Access Maced J Med Sci. 2018 Jun 20; 6(6):988-991. https://doi.org/10.3889/oamjms.2018.196

Keywords: Diethylnitrosamine; Hepatocellular carcinoma; Renin-angiotensin system; Survival analysis

*Correspondence: Fadil Sherifi. Institute of Anatomy, Medical Faculty, University of Prishtina, Prishtina, Kosovo; Clinic of Gastroenterology with Hepatology, University Clinical Centre of Kosovo, Prishtina, Kosovo. E-mail: drfsh038@gmail.com

Received: 09-Feb-2018; Revised: 21-May-2018; Accepted: 22-May-2018; Online first: 08-Jun-2018

Copyright: © 2018 Fadil Sherifi, Sadi Bexheti, Zaim Gashi, Ismet Bajraktari, Jeton Shatri, Ali Lahu. This is an open-access article distributed under the terms of the Creative Commons Artibution-NonCommercial 4.0 International License (CC BY-NC 4.0)

Funding: This research did not receive any financial support

Competing Interests: The authors have declared that no competing interests exist

AIM: This study was designated to evaluate the frequency of anatomic variations of the pancreaticobiliary union.

MATERIALS AND METHODS: Our research was observational, comparative and analytical. The investigation was conducted from January 2016-May 2017. This study included 63 patients from Clinic of Gastroenterology and Hepatology – Prishtina, assessed pancreaticobiliary union with Magnetic Resonance cholangiopancreatography.

RESULTS: Union of the common bile duct and the major pancreas was biliary-pancreatic type The angle between common bile duct and the major pancreas duct had different sizes average 35.6°. We did not distinguish significant statistical significance in the size of the pancreaticobiliary angle. In men, the union angle was from the average 36.9°, while in females was average 34.3°. No correlation between the age and size of the angle between common bile duct and the major pancreas duct.

CONCLUSIONS: The union of the common bile duct and the major pancreas duct was in most cases B-P Type. The common channel and angle between common bile duct and the major pancreas duct were normal in most cases.

Introduction

Normally, the major pancreatic duct and the common bile duct open into the second part of the duodenum alone or after joining as a common channel. The length of the common channel ranges from 1-12 mm normally, with a mean of about 4-5 mm [1].

The junction of the common bile duct and pancreatic duct is crucial for sphincteric control of bile and pancreatic juice drainage, with bidirectional regurgitation occurring if the union is above Oddi's sphincter. An abnormal pancreaticobiliary junction is a junction of the common bile duct and the main pancreatic duct outside the wall of the duodenum that forms a long common channel (< 8 mm) [2].

According to the type of biliary duct and main pancreatic duct joining the duodenal wall, the joining was classified into three categories: V type, B-P type and P-B type. The V type is the pancreatic duct and biliary duct joining the duodenal wall without a common channel; the B-P type is the biliary duct draining into the pancreatic duct and forming a common channel, and the P-B type is the pancreatic duct draining into the biliary duct and forming a common channel. Studies have revealed that the P-B type was equal to an acute angle and the B-P type was equal to a right angle [3] [4]. In 2015, the Committee on Diagnostic Criteria of the Japanese Study Group on Pancreaticobiliary Maljunction (PBM) proposed a classification of PBM into four types: (A) stenotic type, (B) non-stenotic type, (C) dilated channel type, and (D) complex type [5].

According to Kimura, the mode of the abnormal pancreaticobiliary junction can be classified into 2 types: type I in which the main pancreatic duct enters the common bile duct and type II in which the common bile duct enters the pancreatic duct [6].

The frequency of anomalous arrangement of the pancreaticobiliary duct (AUPBD) varies from 1.5-3.2% [7].

The anatomy of the distal ends of the common bile duct and the main pancreatic duct has received attention because of its importance in pancreaticobiliary diseases. The two ducts open in the duodenum either separately or via a common channel [8].

The junction of the common bile duct and pancreatic duct is crucial for sphincteric control of bile and pancreatic juice drainage, with bidirectional regurgitation occurring if the union is above Oddi's sphincter. An abnormal pancreaticobiliary junction is a junction of the common bile duct and the main pancreatic duct outside the wall of the duodenum that forms a long common channel (< 8 mm) [2].

Magnetic resonance cholangiopancreatography (MRCP), which is widely used in the clinic, is a noninvasive and multidirectional imaging technology that can also clearly display the anatomical structure of the pancreaticobiliary duct system [9].

This study aimed to evaluate the frequency of anatomic variations of pancreaticobiliary union presented by the magnetic resonance cholangiopancreatography (MRCP). The most specific purpose was to assess the variations by tips, angle and relations with gender and age groups.

Material and Methods

Our research was observational, comparative and analytical. Regarding time, it was retrospective research. The investigation was conducted in January 2016-May 2017. This study included hospitalised and outpatient patients in Clinic of Gastroenterology and Hepatology, University Clinical Center of Kosovo. The examinations were carried out using the Siemens Type of MRCP in patients at Private Hospital "Aloka" in Prishtina and Clinic of Radiology, University Clinical Center of Kosovo. In this study, 63 (32 males and 31 females) were included. Patients were assessed pancreaticobiliary Union with MRCP (Magnetic Resonance cholangiopancreatography). The data was presented with tables.

Mann-Whitney, One Way ANOVA and Kruskal-Wallis tests were used.

Results

The union of the common bile duct and the major pancreas duct in 31.7% of the cases was B-P Type (biliary pancreatic). The most common women were P-B Type with 12.9% of cases compared with 3.1% males (Table 1).

Table 1: The Union of the common bile duct and the major pancreas duct by sex

	M			F	Total		
Types of PB Union	N	%	Ν	%	Ν	%	
Separated or "duodenal" Type	10	31.3	8	25.8	18	28.6	
B-P (biliarypancreatic) Type	11	34.4	9	29.0	20	31.7	
P-B (pancreaticobiliary) Type	1	3.1	4	12.9	5	7.9	
Pathology that deform PB Union	9	28.1	10	32.3	19	30.2	
Artefacts	1	3.1	-	-	1	1.6	
Total	32	100.0	31	100.0	63	100.0	

At age 20-29 in 100.0% of cases, union common bile duct and the major pancreas was "duodenal type" (separated), while age over 70 years in 50.0% of cases was B-P type. The angle between common bile duct and the major pancreas duct had different sizes from 4° to 90° average 35.6° (SD ± 21.1°).

 Table 2: The union common bile duct and the major pancreas duct by age

	Age by years													
	2	20-29	3	0-39	4	0-49	5	0-59	6	60-69		70+	Т	otal
Types of PB Union	Ν	%	Ν	%	Ν	%	Ν	%	Ν	%	Ν	%	Ν	%
Separated (V) or														
"duodenal" Type B-P	4	100.0	1	12.5	3	27.3	4	26.7	3	33.3	3	18.8	18	28.6
(biliarypancreatic)														
Type P-B	-	-	2	25.0	3	27.3	5	33.3	2	22.2	8	50.0	20	31.7
(pancreaticobiliary)														
Туре	-	-	-	-	2	18.2	1	6.7	1	11.1	1	6.3	5	7.9
Pathology that														
deform PB Union	-	-	5	62.5	2	18.2	5	33.3	3	33.3	4	25.0	19	30.2
Artefacts	-	-	-	-	1	9.1	-	-	-	-	-	-	1	1.6
Total	4	100.0	8	100.0	11	100.0	15	100.0	9	100.0	16	100.0	63	100.0

With the Mann-Whitney test, we did not distinguish significant statistical significance in the size of the PB angle. Based in gender (P = 0.633) in men the PB was from 5° to 61° with the average 36.9° , while the females from 4° to 90°, with the average 34.3° (Table 3).

Table 3: The angle between common bile duct and the major pancreas duct by sex

	S	_	
Size of PB angle	Μ	F	Total
N	32	31	63
Mean value	36.9°	34.3°	35.6°
SD	19.1°	23.8°	21.1°
Min	5°	4°	4°
Max	61°	90°	90°
Mann-Whitney test	P = (0.633	

a)

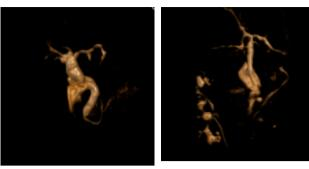

b)

c)

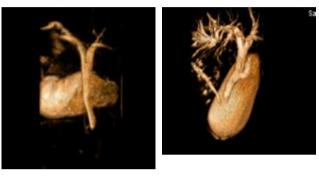

d)

e)

f)

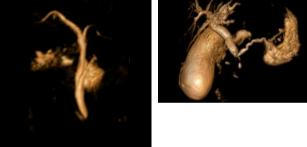

Figure 1: PB images of MRCP. a) Common bile duct joined main pancreatic duct (B-P Type); b) Common bile duct and major pancreatic duct are separated (V Type), narrow-angle between ducts is presented; c) Major pancreatic duct joined common bile duct (P-B Type); d) Common bile duct and major pancreatic duct are separated (V Type); e) Image shows narrow-angle between ducts; B-P Type is presented; f) Image presented right angle between ducts duct (V type)

We did not find any correlation between the age and size of the angle between common bile duct and the major pancreas duct (P = 0.782), (Table 4).

Table 4: The angle between common bile duct and the major pancreas duct by age

			Age by	/ years			
Size of PB angle	20-29	30-39	40-49	50-59	60-69	70+	Total
Ν	4	8	11	15	9	16	63
Mean value	32.0°	61.5°	31.0°	43.4°	4.5°	32.2°	35.6°
SD	3.5°	2.3°	15.6°	15.8°	0.7°	14.9°	21.1°
Min.	29.0°	48.0°	15.0°	21.0°	4.0°	11.0°	4.0°
Max.	35.0°	63.0°	52.0°	61.0°	5.0°	58.0°	63.0°
Kruskal Wallis Test			K =1.32,	P = 0.782			

The common channel in one case was 15 mm. In other cases, it was 3-12 mm (Table 5).

Table 5: Size of common channel (between common bile duct and major pancreatic duct)

Common channel (PB)	М	F	Total
N	12	13	25
Min (mm)	3	12	3
Max (mm)	10	15	15
Mean value (mm)	4	5	4.5

Discussion

The union of the common bile duct and the major pancreas duct in 31.7% of the cases was B-P Type (biliary pancreatic). The most common women were P-B Type with 12.9% of cases compared with 3.1% males.

At age 20-29 in 100.0% of cases, the union common bile duct and the major pancreas duct was "duodenal" or separated type, while the age over 70 years in 50.0% of cases was type B-P. The common channel in one case was 15 mm. In other cases, it was 3-12 mm. On MRCP, the length of the common channel was calculated to be 15 mm or longer in nine (82%) of 11 patients with anomalous PBJ. In patients with normal PBJ, MRCP identified PBJ with the channel measuring 0 mm in length [10]. The types of the anomalous pancreaticobiliary ductal union as determined on MR cholangiopancreatography (type A, n = 2; type B, n = 7; type C, n = 3) were concordant with those of intraoperative cholangiography in 11 of 12 patients. In five of eight patients with choledochal cyst (type Ia, n = 1; type IVa, n = 5; type IVb, n = 2) in whom MR cholangiopancreatography could not depict anomalous pancreaticobiliary ductal union, anomalous pancreaticobiliary ductal union was documented on intraoperative cholangiography that was performed after choledochal cyst resection [11].

The frequency of AUPBD varies from 1.5-3.2%. Its diagnosis needs a high index of suspicion and carefully performed investigations. Komi et al., in their new classification described 51 cases of AUPBD. Of these, 35.5% were Type I, 21.6% were Type II, and 43.1% were type III. Type III was sub-divided into three types (A, B and C). Type C is further divided into three sub-types (1, 2 and 3) [7].

The angle between common bile duct and the major pancreas duct had different sizes from 4° to 90° average 35.6° (SD \pm 21.1°). With the Mann-Whitney test, we did not distinguish significant statistical significance in the size of the PB angle. Based in gender (P = 0.633) in men the PB was from 5° to 61° with the average 36.9°, while the females from 4° to 90°, with the average 34.3°.

The APJ (anomalous pancreaticobiliary junction) in group A was smaller than in group B ($51.45^{\circ} \pm 13.51^{\circ} vs 65.76^{\circ} \pm 15.61^{\circ}$, P < 0.05). According to the type of biliary duct and main pancreatic duct joining the duodenal wall, the

prevalence of acute pancreatitis in the V type and in the B-P type was higher than in the P-B type (12/17 vs. 10/29, or 18/26 vs. 10/29, respectively, all P < 0.05), whereas there was no significant difference in the prevalence of acute pancreatitis between the V type and B-P type (P > 0.05). The APJ were 59.32° ± 20.04°, 60.22° ± 11.06°, 57.13° ± 17.27°, respectively in V type, B-P type and P-B type joining of the main pancreatic duct (P > 0.05) [12]. We did not find any correlation between the age and size of the angle between common bile duct and the major pancreas duct (P = 0.782).

Misra and his colleagues reported that a common channel with a mean length of 4.7 ± 2.5 mm (range, 1.6 to 18.4mm) was present in 64 (63%) of 102 normal endoscopic retrograde cholangiopancreatography films [2]. The reported frequency of abnormal pancreaticobiliary junction ranged from 1.5% to 3.2% in different ethnic populations [13].

Wang et al. found an abnormal pancreaticobiliary junction in 59 (3.4%) of 1752 subjects undergoing endoscopic retrograde cholangiopancreatography [14]. In 1973, Babbitt et al. proposed abnormal pancreaticobiliary junction as the aetiology of choledochal cyst [15].

Kimura et al., studied 65 patients with the abnormal pancreaticobiliary junction and found that 49 (75.4%) had choledochal cyst alone, 11 (16.9%) had gallbladder cancer alone, and 5 (7.7%) had both choledochal cyst and gallbladder cancer [6].

These findings were confirmed by Wang et al., who found that 62.5% (5 of 8) of patients with gallbladder cancer and 33.3% (9 of 27) of patients with common bile duct cancer had an abnormal pancreaticobiliary junction [14].

AUPBD though is a well described uncommon, and often unrecognised, the cause of acute pancreatitis, especially in young patients. It has also been associated with gallbladder carcinoma. In one study, anomalous ductal union occurred in 16.7% of the patients with gallbladder carcinoma in comparison with an incidence of 2.8% among 641 consecutive patients with various hepatobiliary and pancreatic diseases. Gallbladder carcinoma occurred in 24.6% of the 65 cases of the anomalous ductal union in comparison with a 1.9% incidence of this cancer among 635 consecutive patients similarly studied and found to have a normal ductal union [2].

In conclusion, the union of the common bile duct and the major pancreas duct was B-P Type. The common channel was normal in most cases. The angle between common bile duct and the major pancreas duct had different size. We did not distinguish significant statistical significance in the size of the PB angle. PB angle on average in men was 36.9°, while in females 34.3°. No correlation between the age and size of the angle between common bile duct and the major pancreas duct.

References

1. Misra SP, Dwivedi M. Pancreaticobiliary ductal union. Gut. 1990; 31(10):1144-1149. <u>https://doi.org/10.1136/gut.31.10.1144</u>

2. Misra SP, Gulati P, Thorat VK, Vij JC, Anand BS. Pancreaticobiliary ductal union in biliary diseases. An endoscopic retrograde cholangiopancreatographic study. Gastroenterology. 1989; 96:907–912. <u>https://doi.org/10.1016/S0016-5085(89)80095-2</u>

3. Todani T, Watanabe Y, Fujii T, Uemura S. Anomalous arrangement of the pancreaticobiliary ductal system in patients with a choledochal cyst. Am J Surg. 1984; 147:672-6. https://doi.org/10.1016/0002-9610(84)90139-9

4. Yamauchi S, Koga A, Matsumoto S, Tanaka M, Nakayama F. Anomalous junction of pancreaticobiliary duct without congenital choledochal cyst: a possible risk factor for gallbladder cancer. Am J Gastroenterol. 1987; 82:20-4. PMid:3799576

5. Urushihara N, Hamada Y, Kamisawa T, Fujii H, Koshinaga T, Morotomi Y, Saito T, Itoi T, Kaneko K, Fukuzawa H, Ando H. Classification of pancreaticobiliary maljunction and clinical features in children. Journal of hepato-biliary-pancreatic sciences. 2017; 2017.

6. Kimura K, Ohto M, Saisho H, Unozawa T, Tsuchiya Y, Morita M, Ebara M, Matsutani S, Okuda K. Association of gallbladder carcinoma and anomalous pancreaticobiliary ductal union. Gastroenterology. 1985; 89:1258–1265. https://doi.org/10.1016/0016-5085(85)90641-9

7. Komi N. New classification of anomalous arrangement of the pancreaticobiliary duct (APBD) in the choledochal cyst; a proposal of new Komi's classification of APBD. J Jpn Pancr Soc. 1991; 6: 234-43.

8. Hansson K. Experimental and clinical studies in aetiologic role of bile reflux in acute pancreatitis. Acta Chir Scand. 1967; 375(Suppl): 1-102.

9. Kamisawa T, Tu Y, Egawa N, Tsuruta K, Okamoto A, Kamata N. MRCP of congenital pancreaticobiliary malformation. Abdom Imaging. 2007; 32:129-33. <u>https://doi.org/10.1007/s00261-006-9005-3</u> PMid:16680507

10. Sugiyama M, Baba M, Atomi Y, Hanaoka H, Mizutani Y, Hachiya J. Diagnosis of anomalous pancreaticobiliary junction: value of magnetic resonance cholangiopancreatography. Surgery. 1998; 123(4):391-7. <u>https://doi.org/10.1016/S0039-6060(98)70159-</u>X

11. Kim MJ, Han SJ, Yoon CS, Kim JH, Oh JT, Chung KS, Yoo HS. Using MR cholangiopancreatography to reveal anomalous pancreaticobiliary ductal union in infants and children with choledochal cysts. American Journal of Roentgenology. 2002; 179(1):209-14. <u>https://doi.org/10.2214/ajr.179.1.1790209</u> PMid:12076938

12. Liu N, Huang XH, Zhang XM, Dong GL, Jing ZL, Gao CL, Tang MY. The angle of pancreaticobiliary junction correlates with acute pancreatitis: a magnetic resonance cholangiopancreatography study. Quant Imaging Med Surg. 2015; 5(3):401-406. PMid:26029643 PMCid:PMC4426105

13. Kinoshita H, Nagata E, Hirohashi K, Sakai K, Kobayashi Y. Carcinoma of the gallbladder with an anomalous connection between the choledochus and the pancreatic duct. Report of 10 cases and review of the literature in Japan. Cancer. 1984; 54:762–769. <u>https://doi.org/10.1002/1097-0142(1984)54:4<762::AID-CNCR2820540429>3.0.CO;2-K</u>

14. Wang HP, Wu MS, Lin CC, Chang LY, Kao AW, Wang HH, Lin JT. Pancreaticobiliary diseases associated with anomalous pancreaticobiliary ductal union. Gastrointest Endosc. 1998; 48:184–189. https://doi.org/10.1016/S0016-5107(98)70161-0

15. Babbitt DP, Starshak RJ, Clemett AR. Choledochal cyst: a concept of etiology. Am J Roentgenol Radium Ther Nucl Med. 1973; 119:57–62. <u>https://doi.org/10.2214/ajr.119.1.57</u> PMid:4744730