Indian J Med Res 152 (Supplement), November 2020, pp 191-192 DOI: 10.4103/ijmr.IJMR_2304_19



Abject health concern in elderly: Cutaneous metastasis of malignant melanoma of anal canal

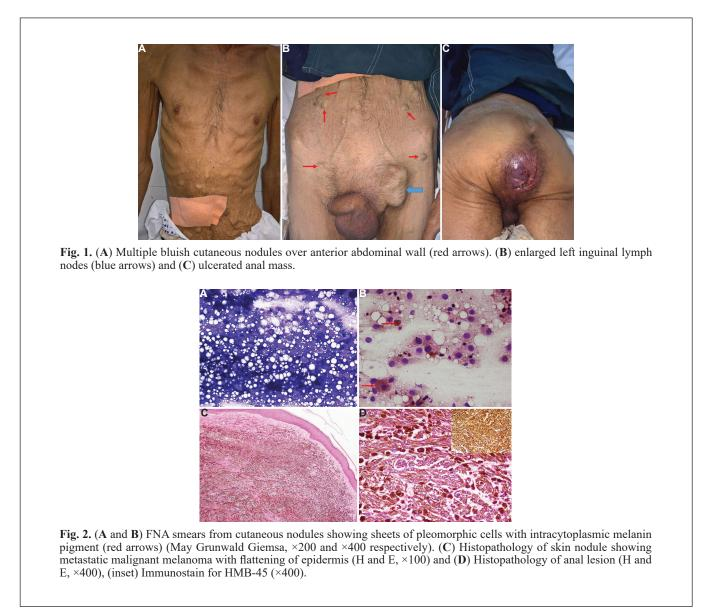

A 76 yr old emaciated male[†] presented to department of Surgery, University College of Medical Sciences and Guru Teg Bahadur Hospital, Delhi, India, in December 2016, with multiple distinctly bluish to blackish, non-pulsatile, firm-to-hard nodules ranging in size from 0.4 to 1.2 cm over anterior abdominal

[†]Patient's consent obtained to publish clinical information and images.

^{© 2021} Indian Journal of Medical Research, published by Wolters Kluwer - Medknow for Director-General, Indian Council of Medical Research

wall and back and left inguinal lymphadenopathy for past six months (Fig. 1A and B). Angiosarcoma of the skin and cutaneous metastasis was suspected clinically. Fine-needle aspiration cytology of cutaneous lesions and lymph node demonstrated highly pigmented pleomorphic cells suspicious of malignant melanoma (Fig. 2A and B). On probing the patient embarrassingly admitted to having large foul-smelling anal ulcerated mass lesion (Fig. 1C) for the past three years. Histologic findings of the biopsy of cutaneous lesions and anal mass showed strong immunopositivity for human melanoma black (HMB)-45, confirming diagnosis of malignant melanoma with cutaneous metastasis (Fig. 2C and D and inset). The advanced tumour stage precluded surgical intervention, so the family opted for no treatment in view of grim prognosis.

Acknowledgment: Authors acknowledge Dr Sanjay Gupta, department of Surgery, UCMS & GTB Hospital, Delhi, for referring the patient.

Conflicts of Interest: None

Divya Aggarwal¹ & Neelam Wadhwa^{2,*} Department of Pathology, ¹Postgraduate Institute of Medical Education & Research, Chandigarh 160 012 & ²University College of Medical Sciences & Guru Teg Bahadur Hospital, Delhi University, Delhi 110 095, India **For correspondence:* drneelam428@yahoo.co.in

Received November 20, 2019