Check for updates

OPEN ACCESS

EDITED BY Chen Liang, Peking University Third Hospital, China

REVIEWED BY Zhicheng Hu, The First Affiliated Hospital of Sun Yat-sen University, China Hong Duan, Sichuan University, Chengdu, China

*CORRESPONDENCE Da Zhong dr_zhongda@126.com Pengfei Lei leipengfei@zju.edu.cn

 $^{\dagger}\mbox{These}$ authors have contributed equally to this work

SPECIALTY SECTION

This article was submitted to Orthopedic Surgery, a section of the journal Frontiers in Surgery

RECEIVED 11 June 2022 ACCEPTED 27 July 2022 PUBLISHED 11 August 2022

CITATION

Su S, Wang C, Gao F, Hu Y, Zhong D and Lei P (2022) A waterproof, low-cost dressing system reduces postoperative wound dressing changes in primary total hip arthroplasty: An efficacy study.

Front. Surg. 9:966874. doi: 10.3389/fsurg.2022.966874

COPYRIGHT

© 2022 Su, Wang, Gao, Hu, Zhong and Lei. This is an open-access article distributed under the terms of the Creative Commons Attribution License (CC BY). The use, distribution or reproduction in other forums is permitted, provided the original author(s) and the copyright owner(s) are credited and that the original publication in this journal is cited, in accordance with accepted academic practice. No use, distribution or reproduction is permitted which does not comply with these terms.

A waterproof, low-cost dressing system reduces postoperative wound dressing changes in primary total hip arthroplasty: An efficacy study

Shilong Su^{1,2}, Chenggong Wang¹, Fawei Gao¹, Yihe Hu^{1,3,4}, Da Zhong^{1,5†*} and Pengfei Lei^{1,3,4†*}

¹Department of Orthopedics, Xiangya Hospital, Central South University, Changsha, China, ²Department of Orthopedics, Peking University Third Hospital, Haidian, Beijing, China, ³Department of Orthopedics, The First Affiliated Hospital, College of Medicine, Zhejiang University, Hangzhou, China, ⁴Hunan Engineering Research Center of Biomedical Metal and Ceramic Implants, Xiangya Hospital, Central South University, Changsha, China, ⁵Hunan key laboratary of aging biology, Xiangya Hospital, Central South University, Changsha, China

Backgrounds: Postoperative wound complication is a major risk factor for the development of Periprosthetic joint infection. We innovatively invented a new dressing system to reduce the occurrence of postoperative wound complications and improve the quality of life of patients after total hip arthroplasty.

Methods: A total of 120 patients who underwent primary unilateral total hip arthroplasty were enrolled in this study. The data collected included the number of dressing changes, costs of the dressings, postoperative hospital stay, The Visual Analogue Scale (VAS) score, The Harris Hip Score (HHS), ASEPSIS score, The Stony Brook Scar Evaluation Scale (SBSES), wound complications, the frequency of showers and satisfaction. Data were statistically analyzed.

Results: The average number of dressing changes was 0.74 ± 0.46 , while the average postoperative hospital stay was 3.67 ± 0.97 days. The average cost of the new dressings throughout a treatment cycle was 57.42 ± 15.18 dollars. The VAS score decreased from 5.63 ± 1.09 before the operation to 0.88 ± 0.54 one month after the operation. The HHS score increased from 70.18 ± 7.84 before the operation to 80.36 ± 4.08 one month after the operation. The results of the four indexes of the ASEPSIS score were all 0. The SBSES score was 3.55 ± 0.61 at two weeks after the operation, and 4.38 ± 0.71 at one month after the operation. No wound complications were recorded until one month after the operation when the satisfaction rate was $92.53 \pm 3.62\%$.

Conclusion: In this study, we have invented a new dressing system for surgical wounds after total hip arthroplasty and confirmed its efficacy.

Chinese Clinical Trial Registry: ChiCTR2000033822, Registered 13/ June/2020

KEYWORDS

dressing, dressing changes, hip arthroplasty, waterproof, efficacy

Abbreviations

PJI, Periprosthetic joint infection; VAS, Visual Analogue Scale; HHS, Harris Hip Score; SBSES, Stony Brook Scar Evaluation Scale; iNPWT, incision Negative Pressure Wound Therapy; ERAS, Enhanced Recovery After Surgery.

Introduction

Total hip arthroplasty is one of the most common orthopedic procedures, and as the population ages, the incidence increases every year. Studies report that among patients undergoing total hip arthroplasty, the incidence of periprosthetic joint infection (PJI) ranges between 0.59% and 2% (1, 2). PJI is the most serious complication of joint replacement (3), which causes physical, emotional, and economic losses to patients, hospitals, and the health care system (4). Numerous risk factors for PJI are reported in the literature, including superficial wound complications (5, 6), indicating that proper wound care is essential for the prevention of PJI. Currently, the traditional dressing using aseptic gauze and plastic tape is used after orthopedic surgery. In some cases, wound complications such as erythema and blisters have been observed, resulting in an increased risk of wound pain and infection. Therefore, the traditional gauze dressing is not an ideal dressing for hip arthroplasty.

Calcium alginate dressing, as a new type of wound dressing, can effectively control exudation, thus prolonging the dressing change time (7). Besides, it forms a gel and keeps the wound moist, and can also release calcium ions to promote hemostasis and inhibit bacterial growth (8). Studies have shown that moist wounds heal faster and have less pain (9). Thus, calcium alginate dressing has good application prospects. Currently, calcium alginate dressings are often used in combination with gauze dressings. However, this cannot overcome the shortcomings of gauze dressings, and also limits the advantages of calcium alginate dressings, such as prolonging the time of dressing change.

To solve this clinical problem, we innovatively used IV3000 film and calcium alginate dressing in surgical incision management of patients undergoing hip arthroplasty. IV3000 film is a kind of dressing film for intravenous catheterization, with high moisture permeability (10), good waterproof performance, inhibits bacterial colonization (11), has good skin adhesion, no friction with the skin, and almost no pain at removal (12). The combined use of the two not only makes use of the advantages of a calcium alginate dressing, but also makes use of the characteristics of IV3000 film.

This clinical trial was designed to confirm the clinical efficacy of the new dressing system. The trial was evaluated by recording the number of postoperative dressing changes, postoperative hospitalization days and medical costs, wound complications and healing, functional recovery and quality of life of patients, the frequency of showers and self-evaluation of patients' satisfaction.

Patients and methods

The study was conducted according to the Declaration of Helsinki principles (as revised in 2013) and approved by The

Medical Ethics Committee of Xiangya Hospital of Central South University and written informed consent was obtained from all the patients. The study was registered at www.chictr. org.cn (ChiCTR2000033822, Registered 13/ June/2020).

The inclusion criteria of patients were as follows: 1. Aged 18 to 85 years old, 2. osteoarthritis and osteonecrosis of the femoral head were diagnosed by physical examination and imaging data, 3. The patient was to undergo primary unilateral total hip arthroplasty. Patients who previously had joint surgery on any hip joint, have obvious scars on any hip joint, suffer from skin diseases such as psoriasis, eczema, or dermatitis, and those who cannot complete regular follow-up were excluded from the study.

Between June 20, 2020, and November 20, 2020, a total of 120 patients were enrolled in the study. There were 59 males and 61 females, with a median age of 57.17 ± 12.86 years old (range 21–75 years old). The demographic characteristics were shown in **Table 1**. All the operations were performed by an experienced joint surgeon. The operation was performed using a standard posterolateral approach and the prostheses were all biological.

Application of the new dressing system

Prophylactic antibiotic cefoxitin was routinely used 30 min before the operation. The standard three-layer continuous suture method was used in all patients during the operation. The articular capsule was sutured continuously with 2# absorbable knot-free unidirectional barb suture (Quill, New Surgical Specialties Corporation, York, USA), subcutaneous tissue was sutured with 0# absorbable knot-free bi-directional barb suture (Quill, Surgical Specialties Corporation, New York, USA), and intradermal was sutured with 3-0 absorbable knot-free bi-directional barb suture (Quill, Surgical Specialties Corporation, New York, USA). The usage of the new dressing system: 1. After the surgical incision was sutured, 10 cm of skin around the incision was

TABLE 1 Demographic characteristics of the patients.

Characteristics	Subjects $(n = 120)$
Age, year	
Median age	57.17 ± 12.86
Range	21-75
Age distribution, year, No (%)	
18-50	12 (10%)
50-70	102 (85%)
70-85	6 (5%)
Gender	
Males	59 (49.17%)
Females	61 (50.83%)

thoroughly de-iodinated with 75% alcohol (Figure 1A). 2. The calcium alginate dressing (Algisite M, Smith & Nephew, London, UK) was folded into three layers in the direction of the long axis and properly cut to a length range slightly longer than the surgical incision of 1 cm at both ends (Figures 1B,C). 3. based on the length of the incision, three to four IV3000 films (Smith&Nephew, London, UK) were selected and applied in the direction from the distal end to the proximal end of the limb (Figure 1D). The two ends of the film were slightly longer than the incision by about 4 cm, and the latter film was overlapped and the previous one was about one cm (Figures 1E-G). There were no air bubbles between the films and the skin, and they stuck closely to the skin (Figure 1H). After the operation, all patients adopted the same nursing measures: routine application of prophylactic antibiotic cefoxitin for three days, and subcutaneous injection of enoxaparin sodium 4000IU to prevent deep venous thrombosis. Patients with the new dressing system did not need to change their dressings if there was no obvious large amount of exudation, no scratches, or crimps, and two weeks after the operation, the dressing would be removed. Patients were able to shower normally after the operation (Figure 1I).

Data collection

Data were collected in four parts: the number of dressing changes and cost of dressings, pain and function scores, wound scores and complications, and shower frequency and satisfaction.

The number of dressing changes and cost of dressings

Patients were discharged only when they met stringent standards, including the ability to perform independent personal care, walk at least 70 meters on crutches, get in and out of bed and get up from chairs, and were managed with oral pain relief (13). The postoperative hospital stay was also recorded and calculated as the whole day, and the part less than one day was considered as one day. After discharge, the patients were assigned to a chat group to take photos and upload and evaluate the dressing under the guidance of the medical staff. Two weeks after the operation, all patients were not covered with a dressing, the wound was wiped with 75%

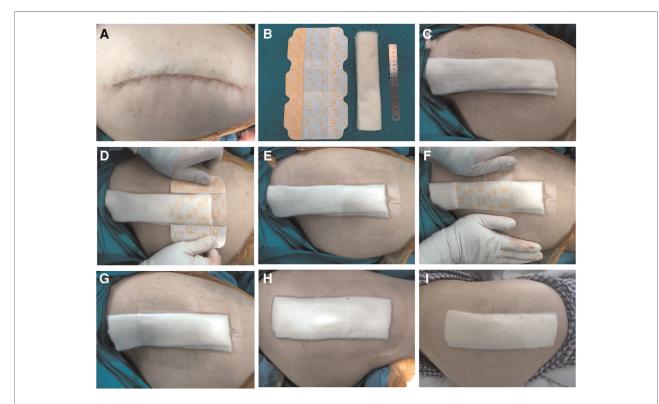

FIGURE 1

(A) The wound was sutured and deiodized. (B) Folded calcium alginate dressing and three IV3000 films. (C) Cut the calcium alginate dressing to both ends slightly longer than the incision 1 cm. (D–H) According to the length of the incision, three IV3000 films were selected and applied in the order from the distal end to the proximal end of the limb. The two ends of the film were slightly longer than the incision about 4 cm, and the latter film was overlapped and the previous one was about 1 cm. There are no air bubbles between the films, and the skin and stick closely to the skin. (I) After the patient took a bath according to his own habits, the dressing was not affected.

alcohol three times a day for three days, and the total number of dressing changes were recorded. Besides, the medical expenses incurred by patients using the new dressings were recorded to understand the average cost of the new dressings throughout the treatment cycle.

Pain and function score

The Visual Analogue Scale (VAS) score, The Harris Hip Score (HHS) were used to record the pain and function of patients, and to evaluate the perioperative changes. VAS score (14) is a one-dimensional measurement of pain intensity, which is widely used in different adult populations. The VAS score was used to record pain and is a horizontal line of fixed length, 100 mm. The end is defined as the limit of pain to be measured, from left (0) to right (10). HHS (15) was developed to evaluate the results of hip surgery and to evaluate various hip disabilities and treatments in the adult population. HHS assesses pain, function, deformity, and range of activity and each project has a unique digital scale. The highest score for HHS is 100. The higher the HHS, the less the dysfunction. The time point of the evaluation was recorded within one week before the operation, and one month after the operation.

Wound score and complications

ASEPSIS score is a commonly used wound assessment score (16), which consists of an objective wound assessment section, a section on wound treatment, and a section on the consequences of infection. The objective wound assessment part of the ASEPSIS score (17) was used in the current study because the intentions were to only evaluate the clinical appearance of the wound. SBSES score, proposed by Singer et al in 2007 (18), is a wound evaluation scale used to measure the cosmetic effect of a wound, including the width, height, color, suture marks, and overall view of the scar. The score of each index is 0 or 1, and the total score is calculated, ranging from 0 (worst) to 5 (best). The ASEPSIS score and the SBSES score were recorded at seven days and one month after the operation. Follow-up was based on the photos taken or on-site observation records. At the same time, the wound complications of the patients in each period were recorded and photographed within one month after the operation.

Shower frequency and satisfaction

A questionnaire was developed to conduct the shower frequency and satisfaction survey (Table 2). One month after the operation, the patients filled the questionnaire based on their actual situation. The questionnaire recorded patients' TABLE 2 Questionnaire record table.

10

satisfaction based on eight parameters, including their comfort with dressings, ability to take a shower, pain treatment, doctor visits, hospital stay, number of dressing changes, hospitalization costs, and satisfaction with the overall experience. The parameters were all measured in numerical terms, with a score of 0 to 10, and a maximum score of 80.

Data were collected by one of the researchers who was not directly involved in either the experimental design or surgery. All quantitative data were expressed as mean ± standard deviation. A paired t-test was used to compare the two groups. P < 0.05, was considered to be statistically significant. SPSS25.0 software (SPSS, USA) was used to perform statistical analysis.

Results

The number of dressing changes and cost of dressings

The average number of dressing changes was 0.74 ± 0.46 , and the average postoperative hospital stay was 3.67 ± 0.97 days. The application of the new dressing system required an average of one calcium alginate dressing and three IV3000 films, and the calculated cost of one dressing change was 33 dollars. The average cost of the new dressings throughout a treatment cycle was 57.42 ± 15.18 dollars.

Pain and function score

VAS, and HHS were used to record the pain, and function of the patients, and the evaluation time was set within seven days before the operation, and one month after the operation. The VAS score decreased from 5.63 ± 1.09 before the operation to 0.88 ± 0.54 one month after the operation. The HHS score increased from 70.18 ± 7.84 before the operation to 80.36 ± 4.08 one month after the operation (Table 3).

TABLE 3 The score results of VAS, HHS.

Variable	Preoperative	One month postoperatively	P value
VAS	5.63 ± 1.09	0.88 ± 0.54	< 0.001
HHS	70.18 ± 7.84	80.36 ± 4.08	< 0.001

VAS, Visual Analogue Scale; HHS, The Harris Hip Score.

TABLE 4 The score results of the ASEPSIS and SBSES.

	Two weeks postoperatively	One month postoperatively	P value
ASEPSIS			
Serous discharge	0	0	1.000
Erythema	0	0	1.000
Purulent discharge	0	0	1.000
Wound defect	0	0	1.000
SBSES			
Width	0.69 ± 0.46	0.81 ± 0.40	0.057
Height	0.88 ± 0.33	0.90 ± 0.30	0.640
Color	0.06 ± 0.24	0.69 ± 0.46	< 0.001
Suture marks	1.00 ± 0.00	1.00 ± 0.00	1.000
The overall view	0.95 ± 0.22	1.00 ± 0.00	0.025
Total score	3.55 ± 0.61	4.38 ± 0.71	< 0.001

SBSES, Stony Brook Scar Evaluation Scale.

Wound score and complications

During the use of the new dressing system, normal bathing did not affect the dressing, and the waterproof performance was good. The results of serous discharge, erythema, purulent discharge, and wound defect defined by the ASEPSIS score were all 0 (**Table 4**). The SBSES score was 3.55 ± 0.61 at two weeks after the operation and 4.38 ± 0.71 at one month after the operation (**Table 4**). The wound appearance gradually improved with the prolongation of recovery time. No wound complications were recorded until one month after the operation. The wounds healed well and the patients described their scars as comfortable and satisfactory in appearance (**Figure 2**).

Shower frequency and satisfaction

According to the questionnaire results, the patient's shower frequency was shown in **Table 5**, 10 patients (8.33%) did not take showers because they were afraid of getting wound infections. Most patients (95/120, 79.17%) took showers once per day. And the satisfaction score was 73.86 ± 2.81 , the full score was 80, and the satisfaction rate was $92.53 \pm 3.62\%$.

Discussion

PJI is a serious complication of joint replacement surgery and causes serious medical and economic burden to patients and society. Previous studies (5, 6, 9, 19) show that complications of the surgical wound are a major risk factor for PJI, thus, the management of surgical wounds is very important. Considering the particularity of the wound after hip arthroplasty, a combination of the gauze and adhesive tape, which is widely used in our hospital is not appropriate. First, the absorption effect of the exudate by the gauze dressing is not good, and it is easy to soak, and this increases the frequency of dressing change. These are all risk factors for wound infection. Second, gauze dressings often adhere to the wound after wetting, causing skin damage and pain during wound dressing change. Third, the surface of the gauze dressing is rough and inelastic, and multi-layer coverage can cause bloated wounds. During postoperative hip movement rehabilitation exercise, this may cause obstacles and constant friction which also causes blisters. Fourth, gauze dressings are usually not waterproof, therefore, patients are likely to experience difficulties in having a normal bath and skin cleaning after the operation.

To overcome the shortcomings of using gauze dressings, numerous new dressings have emerged. As new dressings for primary joint replacement wounds, incision negative pressure wound therapy (iNPWT) (20, 21) and silverimpregnated occlusive dressings have been widely recognized for their advantages in reducing the incidence of wound complications and peri-prosthetic infection. The literature also reported their advantages over traditional wound dressings in terms of times of dressing change, postoperative hospital stay and cost-effectiveness. In terms of the number of dressing changes, the average number of dressing changes in the iNPWT group was 2.5 (20) and that in the silver-impregnated occlusive dressings group was 1.3 (22); However, the average number of dressing changes in our new dressing system was 0.74, which significantly reduced the number of dressing changes. Some scholars (23) have reported that if the dressing is not often disturbed, the risk of infection is reduced, and the wound dressing maintains the wound near the core body temperature, which helps the healing process. The new dressing system is simple and portable, does not cause pain when changing the dressings, has a beautiful appearance, and has elastic changes with flexion and extension during postoperative exercise, which does not hinder rehabilitation activities. The studies (20, 22) reported that the average postoperative hospital stay was 3.8 days for the iNPWT, 6.3 days for the silver-impregnated occlusive dressings and 3.7 days for our new dressing system. These new dressings significantly shorten the postoperative hospital stay, which is also in line with the requirements of the concept of

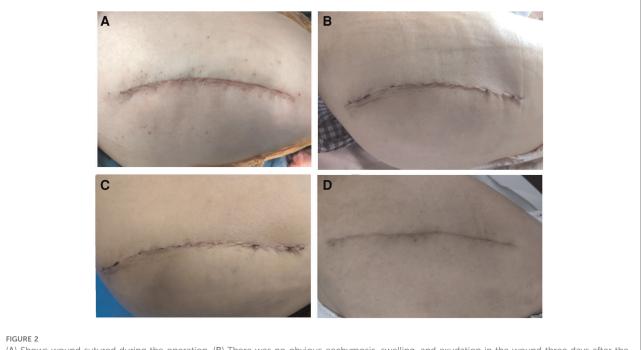

(A) Shows wound sutured during the operation. (B) There was no obvious ecchymosis, swelling, and exudation in the wound three days after the operation. (C) The wound healed completely two weeks after the operation. (D) One month after the operation, the wound of the patient showed that the scar was smooth, consistent with the color of the surrounding skin, and the overall appearance was satisfactory.

TABLE 5 The results of the shower frequency.

No shower 10	8.33%
Twice per day 5	4.17%
Once per day 95	79.17%
Every 2 days 7	5.83%
Every 3 days 2	1.67%
Every 4 days 1	0.83%

enhanced recovery after surgery (ERAS): short hospitalization days, quick postoperative recovery.

As for the cost of dressings that we are more concerned about, the high cost of some new dressings is a major obstacle to their wide application. In the iNPWT group, the average dressing cost in the 7-day treatment cycle was 125 pounds. The silver-impregnated occlusive dressings can cost up to 38.05 dollars for a single change (24). The average cost of our new dressing system throughout a treatment cycle was 57.42 ± 15.18 dollars, which is lower compared with that of other new dressings and is comparable to the traditional gauze dressings. More importantly, taking advantage of the waterproof and breathable properties of the IV3000 film, patients can take a shower normally after the operation, which is of great significance. This is the advantage that other dressings do not have at present. Patients are required to prepare the skin regularly and take a shower the day before the operation, which significantly reduces the risk of bacterial infection in the skin around the surgical incision. Similarly, it is also important to take a shower and wash the skin after the operation, which cannot be achieved with gauze dressing but is achieved with the new dressing system. Normal shower after the operation not only cleans the skin around the wound, reduces bacterial colonization, reduces the risk of wound infection, but also improves the quality of life of patients after the operation, and patient satisfaction.

ASEPSIS score and SBSES score were used to evaluate wound healing and possible wound complications. The results showed that there were no wound complications one month after the operation, and the wound healed well based on the objective score of the wound. The SBSES scored highly in the evaluation of the appearance of the wound, and the patients reported the satisfactory appearance of the wound scar. The satisfaction survey showed that the patients' satisfaction rate was more than 90%, indicating that the new dressing system can provide a good experience for patients.

In this study, the results confirm the clinical efficacy of the new dressing system for the wound after total hip arthroplasty. The new dressing system has various advantages, including a reduced number of dressing changes, waterproof and of low cost. However, these advantages need to be verified using a larger sample size in clinical randomized controlled trials which are underway.

Conclusion

In this study, we have invented a new dressing system for surgical wounds after total hip arthroplasty and confirmed its efficacy.

Data availability statement

The original contributions presented in the study are included in the article/Suplementary Material, further inquiries can be directed to the corresponding author/s.

Ethics statement

Written informed consent was obtained from the individual(s) for the publication of any potentially identifiable images or data included in this article.

Author contributions

DZ and PFL conceived the original ideas of this manuscript. SLS, and FWG executed the follow-up examination and materials collection. DZ, CGW, YHH and PFL read the examination results, participated in the surgical and medical treatment. SLS prepared the figures. PFL and SLS prepared

References

1. Adeli B, Parvizi J. Strategies for the prevention of periprosthetic joint infection. J Bone Joint Surg Br. (2012) 94(11 Suppl A):42-6. doi: 10.1302/0301-620X.94B11.30833

2. Bozic KJ, Ong K, Lau E, Berry DJ, Vail TP, Kurtz SM, et al. Estimating risk in Medicare patients with THA: an electronic risk calculator for periprosthetic joint infection and mortality. *Clin Orthop Relat Res.* (2013) 471(2):574–83. doi: 10. 1007/s11999-012-2605-z

3. Jafari SM, Coyle C, Mortazavi SM, Sharkey PF, Parvizi J. Revision hip arthroplasty: infection is the most common cause of failure. *Clin Orthop Relat Res.* (2010) 468(8):2046–51. doi: 10.1007/s11999-010-1251-6

4. Kurtz SM, Lau E, Watson H, Schmier JK, Parvizi J. Economic burden of periprosthetic joint infection in the United States. J Arthroplasty. (2012) 27(8 Suppl):61–5. doi: 10.1016/j.arth.2012.02.022

5. Pulido L, Ghanem E, Joshi A, Purtill JJ, Parvizi J. Periprosthetic joint infection: the incidence, timing, and predisposing factors. *Clin Orthop Relat Res.* (2008) 466(7):1710–5. doi: 10.1007/s11999-008-0209-4

6. Della Valle C, Parvizi J, Bauer TW, Dicesare PE, Evans RP, Segreti J, et al. Diagnosis of periprosthetic joint infections of the hip and knee. J Am Acad Orthop Surg. (2010) 18(12):760-70. doi: 10.5435/00124635-201012000-00006

7. Alsharabasy AM, Moghannem SA, El-Mazny WN. Physical preparation of alginate/chitosan polyelectrolyte complexes for biomedical applications. *J Biomater Appl.* (2016) 30(7):1071–9. doi: 10.1177/0885328215613886

8. Sood A, Granick MS, Tomaselli NL. Wound dressings and comparative effectiveness data. *Adv Wound Care (New Rochelle).* (2014) 3(8):511–29. doi: 10. 1089/wound.2012.0401

the manuscript. All authors contributed to the article and approved the submitted version.

Funding

This study was supported by National Natural Sciences Foundation of China (Grant No. 81974360 and 81902308) and the Innovation Foundation of National Orthopedics and Sports Rehabilitation Clinical Medicine Research Center (Grant No. 2021-NCRC-CXJJ-PY-37).

Conflict of interest

The authors declare that the research was conducted in the absence of any commercial or financial relationships that could be construed as a potential conflict of interest.

Publisher's note

All claims expressed in this article are solely those of the authors and do not necessarily represent those of their affiliated organizations, or those of the publisher, the editors and the reviewers. Any product that may be evaluated in this article, or claim that may be made by its manufacturer, is not guaranteed or endorsed by the publisher.

9. Cai J, Karam JA, Parvizi J, Smith EB, Sharkey PF. Aquacel surgical dressing reduces the rate of acute PJI following total joint arthroplasty: a case-control study. *J Arthroplasty.* (2014) 29(6):1098–100. doi: 10.1016/j.arth.2013.11.012

10. Lin YS, Chen J, Li Q, Pan KP. Moisture vapor transmission rates of various transparent dressings at different temperatures and humidities. *Chin Med J (Engl)*. (2009) 122(8):927–30. doi: 10.3760/cma.j.issn.0366-6999.2009.08.009

11. Kawamura H, Takahashi N, Takahashi M, Taketomi A. Differences in microorganism growth on various dressings used to cover injection sites: inspection of the risk of catheter-related bloodstream infections caused by Gram-negative bacilli. *Surg Today.* (2014) 44(12):2339–44. doi: 10.1007/s00595-014-0935-z

12. Ha NB, Chang AC, Sullivan JS, Leonello DT. Non-operative management of fingertip injuries with an intravenous dressing. *J Wound Care.* (2015) 24(6):276–9. doi: 10.12968/jowc.2015.24.6.276

13. Husted H, Troelsen A, Otte KS, Kristensen BB, Holm G, Kehlet H. Fasttrack surgery for bilateral total knee replacement. *J Bone Joint Surg Br.* (2011) 93(3):351-6. doi: 10.1302/0301-620X.93B3.25296

14. Aun C, Lam YM, Collett B. Evaluation of the use of visual analogue scale in Chinese patients. *Pain.* (1986) 25(2):215–21. doi: 10.1016/0304-3959(86)90095-3

15. Harris WH. Traumatic arthritis of the hip after dislocation and acetabular fractures: treatment by mold arthroplasty. An end-result study using a new method of result evaluation. *J Bone Joint Surg Am.* (1969) 51(4):737–55. doi: 10.2106/00004623-196951040-00012

16. Wilson AP, Gibbons C, Reeves BC, Hodgson B, Liu M, Plummer D, et al. Surgical wound infection as a performance indicator: agreement of common definitions of wound infection in 4773 patients. *Br Med J.* (2004) 329 (7468):720. doi: 10.1136/bmj.38232.646227.DE

17. Wilson AP, Treasure T, Sturridge MF, Gruneberg RN. A scoring method (ASEPSIS) for postoperative wound infections for use in clinical trials of antibiotic prophylaxis. *Lancet.* (1986) 1(8476):311–3. doi: 10.1016/s0140-6736 (86)90838-x

18. Singer AJ, Arora B, Dagum A, Valentine S, Hollander JE. Development and validation of a novel scar evaluation scale. *Plast Reconstr Surg.* (2007) 120 (7):1892–7. doi: 10.1097/01.prs.0000287275.15511.10

19. Kurtz SM, Lau E, Schmier J, Ong KL, Zhao K, Parvizi J. Infection burden for hip and knee arthroplasty in the United States. *J Arthroplasty.* (2008) 23 (7):984–91. doi: 10.1016/j.arth.2007.10.017

20. Karlakki SL, Hamad AK, Whittall C, Graham NM, Banerjee RD, Kuiper JH. Incisional negative pressure wound therapy dressings (iNPWTd) in routine primary hip and knee arthroplasties: A randomised controlled trial. *Bone Joint Res.* (2016) 5(8):328–37. doi: 10.1302/2046-3758.58.BJR-2016-0022.R1

21. Keeney JA, Cook JL, Clawson SW, Aggarwal A, Stannard JP. Incisional negative pressure wound therapy devices improve short-term wound

complications, but not long-term infection rate following hip and knee arthroplasty. J Arthroplasty. (2019) 34(4):723–8. doi: 10.1016/j.arth.2018.12.008

22. Higuera-Rueda CA, Emara AK, Nieves-Malloure Y, Klika AK, Cooper HJ, Cross MB, et al. The effectiveness of closed-incision negative-pressure therapy versus silver-impregnated dressings in mitigating surgical site complications in high-risk patients after revision knee arthroplasty: The PROMISES randomized controlled trial. *J Arthroplasty.* (2021) 36(7S):S295–302. doi: 10.1016/j.arth.2021. 02.076

23. Gromov K, Troelsen A, Raaschou S, Sandhold H, Nielsen CS, Kehlet H, et al. Tissue adhesive for wound closure reduces immediate postoperative wound dressing changes after primary TKA: A randomized controlled study in simultaneous bilateral TKA. *Clin Orthop Relat Res.* (2019) 477(9):2032–8. doi: 10.1097/CORR.00000000000637

24. Toppo AJ, Pagani NR, Moverman MA, Puzzitiello RN, Menendez ME, Kavolus JJ. The cost-effectiveness of silver-impregnated occlusive dressings for infection prevention after total joint arthroplasty. *J Arthroplasty.* (2021) 36 (5):1753–7. doi: 10.1016/j.arth.2020.11.017