

# Anti-IgLON5 disease: a novel topic beyond neuroimmunology

Yi-ZongHeng Zhang<sup>1, #</sup>, You Ni<sup>1, #</sup>, Yi-Ning Gao<sup>1, #</sup>, Ding-Ding Shen<sup>1, 2</sup>, Lu He<sup>1</sup>, Dou Yin<sup>1</sup>, Huan-Yu Meng<sup>1</sup>, Qin-Ming Zhou<sup>1, \*</sup>, Ji Hu<sup>2, 3, 4, \*</sup>, Sheng Chen<sup>1, 2, \*</sup>

#### https://doi.org/10.4103/1673-5374.355742

Date of submission: June 27, 2022

Date of decision: July 23, 2022

Date of acceptance: August 22, 2022

Date of web publication: October 10, 2022

#### From the Contents

Introduction	1017
Literature Search Strategy	1017
The Structure and Function of IgLON5	1017
Current Knowledge of Anti-IgLON5 Disease: Clinical Features, Diagnosis, and Treatment	1018
Research Progress on the Pathogenicity of the IgLON5 Antibody	1019
Anti-IgLON5 Antibody as a 'Culprit' Antibody: the Link between Neuroimmunology and Neurodegeneration	1019
Perspective: Challenges and Future Directions	1020

#### Abstract

Anti-IgLON5 disease is a recently defined autoimmune disorder of the nervous system associated with autoantibodies against IgLON5. Given its broad clinical spectrum and extremely complex pathogenesis, as well as difficulties in its early diagnosis and treatment, anti-IgLON5 disease has become the subject of considerable research attention in the field of neuroimmunology. Anti-IgLON5 disease has characteristics of both autoimmunity and neurodegeneration due to the unique activity of the anti-IgLON5 antibody. Neuropathologic examination revealed the presence of a tauopathy preferentially affecting the hypothalamus and brainstem tegmentum, potentially broadening our understanding of tauopathies. In contrast to that seen with other autoimmune encephalitis-related antibodies, basic studies have demonstrated that IgLON5 antibody-induced neuronal damage and degeneration are irreversible, indicative of a potential link between autoimmunity and neurodegeneration in anti-IgLON5 disease to better understand this complicated disorder.

**Key Words:** anti-IgLON5 disease; autoimmune encephalitis; human leukocyte antigen; IgG4related diseases; IgLON5 antibody; IgLONs; immunotherapy; inflammation; neurodegeneration; neuroimmunology; tauopathy

#### Introduction

Anti-IgLON5 disease is a rare autoimmune neurological disorder associated with autoantibodies against the IgLON5 protein. In 2014, Sabater et al. reported six patients presenting with IgLON5 antibodies, unique rapid eye movement and non-rapid eye movement sleep disorders, and tau deposition. A growing number of cases have since been reported and have revealed the heterogeneity of the disease. Most patients experience chronic onset and no gender differences have been identified (Grüter et al., 2022). Patients may present with sleep disorders, bulbar syndrome, gait instability, cognitive impairment, and movement disorders (Sabater et al., 2014). The human leukocyte antigen (HLA)-DRB1\*10:01-DQB1\*05:01 haplotype is strongly associated with the disease susceptibility (Gaig et al., 2019).

Tau deposits mainly involving the hypothalamus and brainstem tegmentum have been found in several patients (Sabater et al., 2014; Gelpi et al., 2016), hinting at a correlation between autoimmunity and neurodegeneration in this disease. Basic studies have investigated the long-term effects of the anti-IgLON5 antibody, which may include inflammation and neuronal damage (Sabater et al., 2016; Ni et al., 2022a). Disruption of the blood-brain barrier and intrathecal lymphocytosis have also been identified, confirming the importance of autoimmunity (Strippel et al., 2022). Additionally, the anti-IgLON5 antibody seems to play a central role in this disease, implying that neurodegeneration in anti-IgLON5 disease may be a consequence of autoimmunity.

Reviews focusing on anti-IgLON5 disease are scarce and mostly concerned with clinical manifestations. Herein, we review published clinical and basic research on anti-IgLON5 disease, mainly focusing on newly discovered features, including clinical and imaging features, diagnostic clues, and treatment prognosis. We also analyze the unique tauopathy and experiments relating to anti-IgLON5 disease aiming to understand its pathogenesis and discuss the challenges and directions for future study.

#### Literature Search Strategy

In this review, PubMed was searched for articles published until June 2022. The following keywords were used for the literature search: IgLON5, anti-IgLON5 disease, IgLON5 antibody, IgLON, IgG4-related diseases, tauopathy, neurodegeneration, and inflammation. Only publications in English were screened.

#### The Structure and Function of IgLON5

IgLON5 is a cell adhesion molecule belonging to the IgLON family. Members of this family are characterized by an N-terminal signal peptide, three Iglike domains, and a glycosylphosphatidylinositol (GPI) anchor (Vanaveski et al., 2017). The IgLON family comprises five members, namely, opioid binding protein/cell adhesion molecule (OPCML), neurotrimin (NTM), limbic system associated membrane protein (LSAMP), neural growth regulator 1 (NEGR1), and IgLON family member 5 (IgLON5). IgLONs form homo- or heterodimers both in cis (on the same membrane) and in trans (between cells) (Reed et al., 2004; Vanaveski et al., 2017; Venkannagari et al., 2020). Ranaivoson et al. (2019) and Venkananagari et al. (2020) analyzed the crystal structure of IgLONs and identified several possible configurations (**Figure 1**). IgLONs participate in neural development and neural circuit formation (Karis et al., 2018), and may also be involved in tumor inhibition, depression, and obesity (Karis et al., 2018).

In humans, IgLON5 proteins are mainly expressed in the brain and testis. In the brain, the highest IgLON5 protein levels are found in the cerebellum. Meanwhile, IgLON5 transcripts are distributed in a wide variety of tissues, but particularly in the brain, retina, and testis (https://www.proteinatlas.org/). However, the distribution of IgLON5 transcripts in mice differs from that in humans (Vanaveski et al., 2017), with mice displaying the highest IgLON5 RNA expression in the thalamus and pons. IgLON5 transcripts are also abundantly present in mouse skeletal muscle but are absent in the liver (Vanaveski et al., 2017).

<sup>1</sup>Department of Neurology & Institute of Neurology, Ruijin Hospital, Affiliated with Shanghai Jiao Tong University School of Medicine, Shanghai, China; <sup>2</sup>Co-Innovation Center of Neuroregeneration, Nantong University, Nantong, Jiangsu Province, China; <sup>3</sup>School of Life Science and Technology, ShanghaiTech University, Shanghai, China; <sup>4</sup>Shanghai Key Laboratory of Psychotic Disorders, Shanghai Mental Health Center, Shanghai, China

\*Correspondence to: Sheng Chen, MD, PhD, mztcs@163.com; Ji Hu, PhD, huji@shanghaitech.edu.cn; Qin-Ming Zhou, MD, PhD, zqmm2005@163.com.

http://orcid.org/0000-0001-7428-7153 (Sheng Chen); http://orcid.org/0000-0001-7930-2316 (Ji Hu) #These authors contributed equally to this work.

Funding: This work was supported by Shanghai Shuguang Plan Project, No. 18SG15, Shanghai Outstanding Young Scholars Project, Shanghai Talent Development Project, No. 2019044, Clinical Research Plan of SHDC, No. SHDC 2020CR2027B (all to SC).

How to cite this article: Zhang YZH, Ni Y, Gao YN, Shen DD, He L, Yin D, Meng HY, Zhou QM, Hu J, Chen S (2023) Anti-IgLON5 disease: a novel topic beyond neuroimmunology. Neural Regen Res 18(5):1017-1022.



The function of IgLON5 remains mostly obscure. Lim et al. (2021) demonstrated that IgLON5 regulates the adhesion and differentiation of myoblasts and promotes myogenesis and regeneration. Interestingly, the authors reported that the antibody-mediated inhibition of IgLON5 in myoblasts led to a compensatory increase in IgLON5 mRNA and protein expression levels. Additionally, IgLON5 transcript levels were found to be markedly lower in the dorsolateral prefrontal cortex of schizophrenic patients who committed suicide than in those who did not, suggestive of a potential role for IgLON5 in central nervous systems development and regulation (Karis et al., 2018). IgLON5 levels may also be negatively correlated with the prognosis of colon cancer (Chen et al., 2021) and positively associated with limonin-mediated cardiac repair after myocardial infarction (Xiong et al., 2021). More studies on the role of anti-IgLON5 disease are needed to reveal the functions of IgLON5, the last member of the IgLON family to be identified.

#### Current Knowledge of Anti-IgLON5 Disease: Clinical Features, Diagnosis, and Treatment Clinical features and imaging characteristics

Several cases of anti-IgLON5 disease have been reported since its discovery and they display significant heterogeneity. Relevant clinical studies performed from 2014 to 2022 are summarized in **Additional Table 1**. Previous reviews have fully described the core clinical phenotypes, which include sleep disorders, bulbar syndrome, gait instability, and cognitive impairment (Madetko et al., 2022). Dysautonomia, oculomotor abnormalities, and neuropsychiatric symptoms are also frequently reported (Grüter et al., 2022), as are movement disorders, with 87% (63/72) of patients having at least one type of dyskinesia (Gaig et al., 2021).

The range of symptoms has gradually expanded as more patients are identified. One patient with tau deposition, mainly in the cerebellum, displayed obvious symptoms associated with cerebellar dysfunction, such as intention tremors and nystagmus (Schöberl et al., 2018). Peripheral neuropathy has also been observed in several patients (Honorat et al., 2017; Hansen et al., 2020; Macher et al., 2021), implying that the effects of anti-IgLON5 antibodies may extend to the peripheral nervous system. Some patients had paresthesia, which manifested as tongue neuralgia (Haitao et al., 2016), peripheral facial paralysis (Schröder et al., 2016), and cold intolerance (Morales-Briceño et al., 2018; Aslam and Shill, 2020). Some cases may present as motor neuron disease. For instance, Tao et al. (2018) described a patient who displayed progressive dysphagia and limb weakness with muscle atrophy. Electromyography showed extensive denervation in limb and thoracic paraspinal muscles. Epilepsy has also been observed in patients with anti-IgLON5 disease, although only rarely. One case series identified electrographic seizures without clinical manifestation in one patient (Honorat et al., 2017); however, only a few cases of epilepsy have been described since then (Macher et al., 2018, 2021; Montagna et al., 2018; Chen et al., 2020; Stoyanov et al., 2021; Fu et al., 2022; Ni et al., 2022b; Wang et al., 2022). Recently, Fu et al. (2022) found signs of inflammation in the hippocampus of a patient who experienced seizures as the main symptom suggesting inflammation-induced hyperexcitability. Ni et al. (2022b) identified some unusual manifestations, such as "dancing belly and restless legs syndrome". Takotsubo cardiomyopathy, a fatal condition, was observed in one patient during stridor (Montojo et al., 2016). Another case reported the occurrence of pop music hallucinations, which had never been observed before (Stoyanov et al., 2021).

New cases can provide novel insights into the occurrence and development of the disease. A few patients demonstrated influenza-like illnesses and exhibited headache, fever, and vomiting (Chen et al., 2020; Swayne et al., 2021; Wang et al., 2021). Both the Epstein-Barr virus (Ni et al., 2022b) and the herpes virus (Wang et al., 2022) have been reported in patients with anti-IgLON5 disease. A few patients also had other autoimmune diseases, such as vitiligo, Hashimoto's thyroiditis, and connective tissue disease (Haitao et al., 2017; Honorat et al., 2017; Ni et al., 2022b; Grüter et al., 2022). Notably, a 2-year-old boy with Langerhans cell histiocytosis showed IgLON5 antibodies in serum (Ye et al., 2021). He was the youngest patient reported. Furthermore, the IgLON5 antibody was found to coexist with other antibodies, such as LGI1 (Honorat et al., 2017; Ni et al., 2022b), GAD65 (Honorat et al., 2017), gamma-aminobutyric acid type B receptor (Chung et al., 2019), amphiphysin (Grüter et al., 2022), and MOG (Ni et al., 2022b), indicative of B-lymphocyte dysfunction. The role of these coexisting antibodies in anti-IgLON5 disease pathogenesis requires further study. Importantly, diagnosis should be carefully managed because it is difficult to determine the primary 'culprit' antibody.

Gaig et al. (2021) documented that 76% (55/76) of patients with anti-IgLONS disease had some form of chronic manifestation (> 4 months) while another clinical study reported that approximately 28% (15/53) of patients had acute to subacute manifestations ( $\leq$  4 weeks) (Grüter et al., 2022). Subacute manifestations are associated with inflammation-related changes in the crebrospinal fluid (CSF) and are regarded as part of the early period of the disease (Grüter et al., 2022). Pathologies previously described by Gelpi et al. (2016) included a lack of inflammation and the presence of p-tau deposition mainly in the hypothalamus and brainstem tegmentum; however, subsequent cases did not involve tauopathy (Montagna et al., 2018; Morales-Briceño et al., 2018). The differences in clinical features and pathological changes highlight the heterogeneous nature of this disorder.

Patients with anti-IgLON5 disease can display diverse magnetic resonance imaging (MRI) changes. In one study, 12.5% (9/72) patients had distinct

alterations on MRI (Tagliapietra et al., 2021). Brain atrophy (Gaig et al., 2017; Honorat et al., 2017; Macher et al., 2021), T2 hyperintensity (Macher et al., 2018; Ramanan et al., 2018; Wang et al., 2022), and white matter changes (Honorat et al., 2017; Macher et al., 2021; Ni et al., 2022; Videnovic et al., 2022) and white matter changes (Honorat et al., 2017; Macher et al., 2021; Ni et al., 2022; Videnovic et al., 2022) and white matter changes (Honorat et al., 2017; Macher et al., 2021; Ni et al., 2022; Videnovic et al., 2022) and white matter changes (Honorat et al., 2017; Macher et al., 2021; Ni et al., 2022; Videnovic et al., 2022) and white matter changes (Honorat et al., 2022; Videnovic et al. 2022) have all been observed, in addition to other signs (Additional Table 1) mainly involving the hippocampus, brainstem, white matter, cerebellum, and cortex. Recently, "high-convexity tight sulci" (defined as the compression of sulci at the vertex, enlarged CSF spaces in the Sylvian fissure, and ventriculomegaly) on MRI. a marker of CSF dynamics problems, was reported in one patient (Urso et al. 2022) Hyperperfusion was also seen in the high-convexity area on single-photon emission computed tomography and arterial spin labeling-MRI, which may reflect the increased gray matter density of the convexity (Urso et al., 2022). Additionally, single-photon emission computed tomography imaging using dopamine transporter radioligands showed decreased ligand uptake mostly in the striatum (Montojo et al., 2016; Fuseya et al., 2020; González-Ávila et al., 2021), suggesting that the dopaminergic pathway had had been affected (González-Ávila et al., 2021). Meanwhile, on <sup>18</sup>F-FDG positron emission tomography scans, some patients displayed hypermetabolism in the basal ganglia (Haitao et al., 2016, 2017; Zhang et al., 2016; Morales-Briceño et al., 2018; Ni et al., 2022b), cerebellum (Haitao et al., 2016; Zhang et al., 2016), brainstem (Morales-Briceño et al., 2018), and other areas (Haitao et al., 2017; Wang et al., 2022). White matter and left temporal lobe hypometabolism has also been observed in some patients (Ni et al., 2022b).

#### Diagnosis

At present, anti-IgLON5 disease diagnosis is mainly based on clinical manifestations and the detection of IgLON5 antibodies in serum and/or CSF of patients. The most common symptoms at diagnosis are sleep disorders, bulbar syndrome, movement disorders, cognitive impairment, oculomotor abnormalities, and dysautonomia. Most patients have IgLON5 antibodies in both serum and CSF, which can help confirm diagnosis (Grüter et al., 2022). The serum antibody titer increases with disease duration and decreases after long-term immunotherapy. IgG4 is the most commonly identified subtype, followed by IgG1 and IgG2 (Gaig et al., 2017; Grüter et al., 2022).

Other tests may be helpful for diagnosis. Recently, signs of inflammation in the CSF or on MRI have been reported in some patients (Montagna et al., 2018; Hansen et al., 2020; Grüter et al., 2022; Strippel et al., 2022), and may be a predictor of the initial stage of anti-IgLON5 disease. Meanwhile, HLA genotyping may represent a means of identifying susceptible patients. The HLA-DRB1\*10:01 and HLA-DQB1\*05:01 alleles are highly present in patients with anti-IgLON5 disease (Sabater et al., 2014), with HLA-DRB1\*10:01 confirmed as having a stronger correlation with the disease than HLA-DQB1\*05:01 (Gaig et al., 2017). Employing prediction algorithms, Gaig et al. (2019) determined a strong binding affinity between the IgLON5 peptide and HLA-DRB1 molecules. They also found that patients carrying HLA-DRB1\*10:01 were more prone to sleep abnormalities, medulla oblongata dysfunction, and autonomic dysfunction; however, cognitive impairment was associated with being HLA-DRB1\*10:01-negative. In contrast, Grüter et al. (2022) did not report finding the same associations, except for the link between sleep disorders and the HLA-DRB1\*10:01 and HLA-DQB1\*05:01 alleles. Notably, they also observed younger ages in both HLA-DRB1\*10:01 and HLA-DQB1\*05:01 carriers than HLA-DRB1\*non-10:01 and HLA-DQB1\*non-05:01 carriers, and anti-IgLON5 IgG titers were higher in patients with HLA-DRB1\*10:01 than in those with HLA-DRB1\*non-10:01. This evidence links genotype and phenotype, providing guidance for the diagnosis and treatment of anti-lgLON5 disease.

Regarding pathology, the detection of hyperphosphorylated tau protein can serve as important evidence in anti-IgLON5 disease diagnosis. Gelpi et al. (2016) proposed the establishment of levels of certainty-definite, probable, and possible—as criteria for the diagnosis of anti-IgLON5-related tauopathy. The levels of certainty are mainly based on pathology, autoantibody, HLA genotype/clinical history. Although these criteria are helpful for diagnosis, they have limitations. Evidence from both clinical and basic studies has shown that tau deposition occurs in the late stages of anti-IgLON5 disease; however, not all patients can be diagnosed at this stage, which may result in pathological changes going undetected.

The mortality rate is higher for anti-IgLON5 disease than for other types of autoimmune encephalitis (AE) (Sabater et al., 2014), particularly in patients with respiratory disorders. It can be inferred from existing cases that laryngeal spasm (Tagliapietra et al., 2021), respiratory failure (Honorat et al., 2017), central hypoventilation (Grüter et al., 2022), aspiration pneumonia (Högl et al., 2015), and cardiac complications (Cagnin et al., 2017; Gaig et al., 2017; Grüter et al., 2022) are the most likely causes of death. Extra care must be taken when treating patients with these symptoms.

#### Treatment progress

The prognosis for patients with anti-IgLON5 disease, even with treatment, is assumed to be poor (Sabater et al., 2014; Gaig et al., 2017). Nevertheless, recent studies have suggested that patients may benefit from immunotherapy, although whether immunotherapy can improve the long-term prognosis of the disease remains unknown (Grüter et al., 2022). The main treatment consists of first- and second-line immunotherapy as well as symptomatic therapies. First-line therapy is the treatment of choice and comprises steroids, intravenous immunoglobulin, and plasmapheresis (Tagliapietra et al., 2021). The response rate to first-line therapy, such as rituximab, cyclophosphamide, azathioprine, and mycophenolate mofetil, was 63% (17/27) (Fu et al., 2022).

## Review

Moreover, one study revealed that 52.9% (27/51) patients had relapse-like exacerbations during the course of the disease (Grüter et al., 2022). Among these, 41% (11/27) showed improvement after first-line therapy. In the same study, long-term immunotherapy, including first- and second-line therapy, was found to be effective in 75% (27/36) patients. In general, immunotherapy seems to be more effective than was previously thought and can be effective in half of the patients. Long-term use may benefit an even greater number of patients.

Factors other than drug selection may also affect prognosis. Patients who develop anti-IgLON5 disease and already have a chronic disease were reported to be more likely to relapse or deteriorate due to late discovery, while those with acute and subacute attacks were typically diagnosed earlier (Grüter et al., 2022). Patients with cognitive impairment and atypical phenotypes showed better outcomes than those with typical symptoms such as sleep and bulbar disorders (Cabezudo-García et al., 2020). Early treatment is crucial for patients (Grüter et al., 2020; Pi et al., 2021). Grüter et al. (2022) identified that the initiation of short-term, first-line treatment within 1 year of onset, were predictors of clinical improvement; moreover, a low serum level of neurofilament light chain before treatment was found to be correlated with a better prognosis.

The presence of inflammation may be indicative of early-stage disease and its identification is likely to be associated with better outcomes (Montagna et al., 2018; Cabezudo-García et al., 2020; Hansen et al., 2020). Grüter et al. (2022) reported that 37.3% (19/51) patients exhibited inflammation-related changes in the CSF, while the CSF cell count was negatively correlated with disease duration. Approximately 8.1% (4/49) of patients had IgLON5 antibodies only in serum (Tagliapietra et al., 2021; Wang et al., 2021). Several studies reported poor outcomes in patients with IgG4 subtype predominance (Högl et al., 2015; Simabukuro et al., 2015; Haitao et al., 2017; Ni et al., 2022b). However, this effect seemed to be associated with HLA-DRB1\*10:01 negativity, which is related to better outcomes (Gaig et al., 2019; Werner et al., 2021). Additional studies are needed to clarify the relationship between antibody subtypes, genotypes, and prognosis.

A recent study revealed an increase in B cell numbers and the presence of plasma cells in the CSF of patients with IgLONS disease. Patients with plasma cells in the CSF responded well to rituximab (Strippel et al., 2022). This observation explains the key role of B cells and antibodies in the pathogenesis of the disease and confirms the effectiveness of anti-B cell drugs. In addition, anti-B cell drugs, such as rituximab, have been confirmed to be effective in treating IgG4-related diseases (Dalakas, 2021, 2022) and, thus, may be a better choice for treatment. Additional strategies may be developed once the underlying mechanisms have been determined.

## Research Progress on the Pathogenicity of the IgLON5 Antibody

## Auto-IgLON5 antibody-related tauopathy: Broadening our understanding of tauopathies

Anti-IgLON5 disease has been associated with tau deposition since its discovery. Sabater et al. (2014) were the first to report tau deposition in patients with anti-IgLON5 disease in 2014. Neuropathological examination revealed p-tau deposition mainly in the hypothalamus and brainstem tegmentum. Gelpi et al. (2016) proposed the concept of anti-IgLON5 disease-related tauopathy and summarized its possible pathological features, including neuronal loss, gliosis, and lack of inflammatory infiltration. Consistent with the pathological analysis, a few patients had increased tau and p-tau levels in the CSF (Brüggemann et al., 2016; Vetter et al., 2018; Logmin et al., 2019; Grüter et al., 2022).

However some patients do not exhibit the above typical pathology. One patient showed tau deposition mainly involving the cerebellum (Schöberl et al., 2018). Notably, this patient had inflammation in the leptomeningeal area (Schöberl et al., 2018). Another patient showed tau deposition primarily in the hippocampus as well as inflammation-related changes, such as lymphocyte infiltration and microglia activation (Erro et al., 2019). Interestingly, one case reported TDP-43 aggregation, in addition to tau deposition, in various microglial populations, which suggested the possibility of microglial-induced neuronal damage (Cagnin et al., 2017). In these patients, tauopathy was accompanied by inflammation or an abnormal immune microenvironment. Furthermore, in two patients, biopsy results showed no evidence of tau deposition (Montagna et al., 2018; Morales-Briceño et al., 2018). One of these patients had severe white matter lesions with increased macrophage and lymphocyte infiltration (Montagna et al., 2018), while the other showed infiltration of histiocytes and lymphocytes, increased numbers of microglia, microglial activation, and edema (Morales-Briceño et al., 2018). These patients had immune and inflammatory activation in the brain, but no evidence of tauopathy. Combined with the finding of increased B cell numbers in the CSF, these observations suggest that inflammation may independently dominate the disease in the early stages. These distinct pathological manifestations highlight the need for clinicians and researchers to carefully consider the correlation between autoimmunity, inflammation, and neurodegeneration in the treatment of anti-IgLON5 disease.

Anti-IgLON5 disease-related tauopathy may involve a novel neurodegenerative disease process that differs from that of traditional tauopathies. Tau isoforms

NEURAL REGENERATION RESEARCH www.nrronline.org



and deposition sites in anti-IgLON5 disease are different from those in other traditional tauopathies, such as Alzheimer's disease (AD), progressive supranuclear palsy, and corticobasal degeneration (Arendt et al., 2016). The tau isoforms identified in anti-IgLON5 disease to date include three-repeat (3R) and four-repeat (4R) isoforms (Gelpi et al., 2016). These are mainly found in neurons, and only seldom in glia and white matter (Gelpi et al., 2016). Moreover, the complex pathology of this disorder makes it difficult to classify it as a traditional tauopathy. More work is needed to determine the connection between tau and anti-IgLON5 antibodies. The neuropathological findings since 2014 are summarized in **Table 1**.

## Anti-IgLON5 Antibody as a 'Culprit' Antibody: the Link between Neuroimmunology and Neurodegeneration

Because anti-IgLON5 disease was only recently described, research relating to this condition is still limited. However, important insights and information can still be obtained from related studies.

#### In vitro experiments

Sabater et al. (2014) detected IgLON5 antibodies and tau deposition in patients with anti-IgLON5 disease. They further demonstrated that the IgG1 subtype, which targets the Ig-like domain 2 of IgLON5, induced the time-dependent, irreversible internalization of IgLON5 in rat hippocampal neurons (Sabater et al., 2016). Two studies have provided evidence for neurodegeneration in vitro. Landa et al. (2020) revealed that the IgLON5 antibody disrupted the cytoskeleton in rat hippocampal neurons, resulting in dystrophic axons and axon swelling after 3 weeks. They also discovered an increased concentration of neurofilament light chain in CSF, which is a marker of axonal damage. One clinical study reported that a correlation may exist between high serum concentrations of neurofilament light chain and the risk of death (Grüter et al., 2022). Although this study demonstrated damage to the cytoskeleton, which has a close association with tau protein (Mietelska-Porowska et al., 2014), p-tau deposition was not observed. Ryding et al. (2021) demonstrated that anti-IgLON5 antibodies induced p-tau accumulation in differentiated human neural stem cells and further reported that the proportion of p-tau-positive neurons was increased, while synaptic structure and function were disrupted. Additionally, increased neuronal death was observed after 21 days of exposure to anti-lgLON5 antibodies compared with exposure to control IgG (Ryding et al., 2021). Finally, the authors found that neurodegeneration was accompanied by a continuous reduction in IgLON5 concentrations (Ryding et al., 2021). Combined, these studies confirmed that anti-IgLON5 antibodies can directly damage nerve cells.

#### In vivo experiments

A pilot study in mice confirmed p-tau deposition in vivo (Alvente et al., 2022). Humanized transgenic hTau mice and C57BL/6J wild-type (WT) mice, which served as controls, were infused intracerebroventricularly with human IgLON5 antibody or control antibody for 14 days. Neuropathological examination showed p-tau deposition in the hippocampal CA4 region, mossy fibers, and posterior periependymal areas in both WT and transgenic mice. Furthermore, a longer ventilatory period during sleep and a shorter inter-lick interval during wakefulness were observed in IgLON5 antibody-treated mice with no additional differences in sleep, respiration, or motor function. These results were suggestive of an increase in airway resistance and possible behavioral stress following the infusion of the IgLON5 antibody. Ni et al. (2022a) revealed long-term cognitive impairment and anxiety-like behavior in mice infused with anti-IgLON5 antibodies. They established two models of anti-IgLON5 disease using C57BL/6 mice—stereotactic injection in the hippocampal CA1 region and ventricular cannula embedment-and noted that cognition-related neural circuits and synaptic homeostasis were both disrupted, which could explain the behavioral results.

The most recent study has provided clues regarding the dual effects of the IgLON5 antibody (Ni et al., 2022a). First, the IgLON5 antibody was found to exert long-term pathogenic effects in vivo. The authors reported the extended binding between anti-IgLON5 antibodies from patients and the mouse brain (Ni et al., 2022a), which was consistent with the findings of Sabater et al. (2016). Three other studies also directly revealed the neuronal damage and degeneration induced by the IgLON5 antibody, thereby consolidating the linkage between the antibody and neurodegeneration. Secondly, IgLON5 antibodies may induce brain inflammation. Neuroinflammation was observed in vivo, and included the gradual activation of microglia and astrocytes, as well as an increase in the relative mRNA expression levels of several inflammatory factors, including TGF-β, CCL5, and CXCL13 (Ni et al., 2022a). Inflammationrelated changes in the CSF and pathological findings have also been reported in several cases. These observations indicate that the IgLON5 antibody can affect neurons both directly and indirectly by inducing inflammation. Ni et al. (2022a) reported neuronal loss and morphological changes on day 30 after IgLON5 antibody injection in the presence of both antibody and inflammation. Nevertheless, the function of the IgLON5 antibody is still largely unknown, and the crucial pathways involved in how IgLON5 antibodies promote neuronal damage remain to be determined. The possible mechanisms underlying the pathophysiology of anti-IgLON5 disease based on current knowledge are depicted in Figure 2. We hypothesize that the deposition of tau protein seen in some of the patients was the result of the long-term effect of the IgLON5 antibody.



## NEURAL REGENERATION RESEARCH www.nrronline.org

-			
DO	1/1	0	\A/
Re	VI	С	vv
_		_	

Reference	Patient	Age (yr)	Sex	Neuropathology	Autopsy/biopsy/PET
Sabater et al., 2014	1	53	Male	P-tau deposition mainly involving the hypothalamus and brainstem tegmentum.	Autopsy
	2	76	Female		
Gelpi et al., 2016	3	53	Male	Tau pathology with predominant involvement of the hypothalamus and brainstem tegmentum,	Autopsy
	4	76	Female	with a rostrocaudal gradient of severity to include the upper cervical cord.	
	5	54	Female		
	6#	77	Female		
	7#	48	Male		
	8#	49	Male		
Cagnin et al., 2017	9	69	Female	Tau deposition in the nucleus basalis, amygdala, hypothalamus, hippocampus, and locus coeruleus. TDP-43 aggregation in various microglial populations.	Autopsy
Montagna et al., 2018	10	75	Female	Extensive white matter destruction and the presence of numerous macrophages and lymphocytosis. No tau deposition.	Biopsy
Morales-Briceño et al., 2018	11	49	Male	Frontal cortex: meningeal thickening, lymphocyte and microglia infiltration, edema, gliosis. Cerebellum: edema, gliosis, and loss of Purkinje cells. No tau deposition.	Biopsy
Schöberl et al., 2018	12	70	Female	Tau-PET: increased tau deposition in the cerebellar hemispheres and midline, upper and lower brainstem. TSPO-PET: microglia activation in the leptomeninges	PET
Erro et al., 2019	13	71	Male	Few perivascular CD8 <sup>+</sup> T cell infiltrates and increased microglial activation in the posterior hypothalamus, amygdala, hippocampus, and brainstem. P-tau deposition consistent with AD, no p-tau found in the brainstem.	Autopsy

#: IgLON5 antibody test was not done. Patients 3 and 4 are the same as the patients 1 and 2, respectively. AD: Alzheimer's disease; CSF: cerebrospinal fluid; PET: positron emission tomography; TSPO: translocator protein.

#### Presynaptic membrane

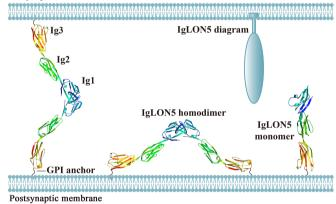

Figure 1 | The crystal structure and possible configurations of IgLON5. The possible trans-dimers (between cells), cis-dimers (homodimers or heterodimers within the same membrane), and monomers in the synaptic cleft. Adapted from Venkannagari et al. (2020). The crystal structures of the IgLON5 monomer and homodimer were downloaded from Protein Data Bank Japan (PDBj) (https://pdbj.org/). GPI: Glycosylphosphatidylinositol.

#### **Perspective: Challenges and Future Directions**

Anti-IgLON5 disease was only recently described; accordingly, several important questions regarding this condition remain to be answered.

First, what is the definite cause of anti-IgLON5 disease? Abnormal immunity, viral infection, tumor, and genetic susceptibility are all possible etiologies. Some patients exhibited vitiligo (Haitao et al., 2017) or renal oncocytoma (Ramana et al., 2018) before disease onset. Also, it is known that the skin and adrenal glands express IgLON5 RNA. Meanwhile, the Epstein-Barr virus (Ni et al., 2022b) and herpes virus (Wang et al., 2022) have been detected in some patients, and either virus could induce cross-reactions. HLA-DRB1 was proposed to present sequences in the signal peptide and Ig-like domain 2 of IgLON5 to CD4<sup>+</sup> T cells and induce antibody production (Gaig et al., 2019). Furthermore, some patients display fasciculation (Wenninger, 2017) and cardiac symptoms (Montojo et al., 2016). Given that IgLON5 was reported to be present in skeletal muscle and myocardium, it should also be clarified whether organs outside the central nervous system can be directly targeted.

Second, what are the differences between the IgG1 and IgG4 subtypes? Current evidence only explains the effect of internalization of the IgG1 subtype in anti-IgLON5 disease. The IgG1 antibody is bivalent and Fc-dependent, which causes cross-linking between antigens and the complement cascade in other diseases, such as anti-NMDAR autoimmune encephalitis (Hughes et al., 2010) and neuromyelitis optica spectrum disorder (Duan et al., 2019). It seems that the IgG4 subtype mainly disrupts protein-protein interactions because of the univalent nature of Fab-arm exchange, which affects signal transduction and cell adhesion (Koneczny, 2020). IgG4-mediated autoimmune diseases

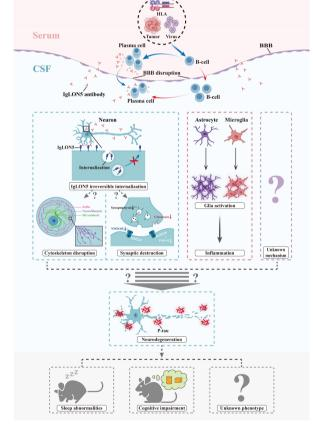

## Figure 2 | The possible mechanisms underlying the pathophysiology of anti-IgLON5 disease.

HLA genotypes, viruses, and tumors are the probable triggers of anti-IgLON5 disease in clinical cases; these may induce B cell immunity. B cells may differentiate into plasma cells and produce IgLON5 antibodies in the peripheral blood. Moreover, lymphocytes may infiltrate the central nervous systems through the disrupted BBB. Peripheral infiltration or intrathecal synthesis of IgLON5 antibodies can further cause neuronal damage via two or more possible mechanisms. These include the irreversible internalization of IgLON5 and the induction of inflammation in the microenvironment, such as glia activation. The internalization of IgLON5 may lead to the disruption of the cytoskeleton and synapses through unknown mechanisms. Finally, the resulting neuronal damage may be the cause of the neurodegeneration and p-tau deposition observed during pathological examination. In addition to the already identified pathways, there may be other as yet unknown mechanisms that could lead to neurodegeneration. BBB: Blood-brain barrier; CSF: cerebrospinal fluid; HLA: human leukocyte antigen.

### Review

NEURAL REGENERATION RESEARCH www.nrronline.org



are insidious and fatal (Perugino and Stone, 2020). These characteristics are highly consistent with anti-IgLON5 disease, suggesting the important role of IgG4. As both subtypes are present simultaneously in patients, it should be further clarified whether these subtypes exert dominant or synergistic effects in this disease.

Third, which pathways mediate the effects of the antibodies on neurodegeneration? As discussed above, the IgLON5 antibody acts in concert with IgLON5 to initiate the neurodegenerative process. However, the specific signaling pathways involved need to be further explored. IgLON5 antibodies may exist in the body for extended periods due to genetic abnormality, thereby exerting long-term effects on neurons. In addition, inflammation has been observed *in vivo* and may be another cause of neuronal damage. Appropriate animal models must be established, such as those relating to active immunity, to better explore the natural processes of the disease.

Finally, how can the diagnosis and treatment of anti-IgLON5 disease be improved? Given the complex phenotypes and potentially poor long-term outcomes, early diagnosis and treatment are needed to improve patient survival and prognosis. As the IgLON5 antibody may cause irreversible damage to neurons, exploring new strategies in addition to traditional immunotherapy, such as small-molecule targeted therapy (requires further study of antibody structure), as well as developing neuroprotective therapy, will be important for the future treatment of this disease.

**Author contributions:** YZHZ, YN and YNG were responsible for the literature review and writing of the manuscript. DDS, LH, DY, HYM, QMZ, JH, and SC helped with editing and modifying the manuscript. SC designed this manuscript. All the authors approved the final version of the manuscript. **Conflicts of interest:** There are no conflicts of interest.

**Availability of data and materials:** All data generated or analyzed during this study are included in this published article and its supplementary information files.

**Open access statement:** This is an open access journal, and articles are distributed under the terms of the Creative Commons AttributionNonCommercial-ShareAlike 4.0 License, which allows others to remix, tweak, and build upon the work non-commercially, as long as appropriate credit is given and the new creations are licensed under the identical terms.

#### Additional file:

**Additional Table 1:** Clinical research of anti-IgLON5 disease from 2014 to 2022.

#### References

- Alvente S, Matteoli G, Molina-Porcel L, Landa J, Alba M, Bastianini S, Berteotti C, Graus F, Lo Martire V, Sabater L, Zoccoli G, Silvani A (2022) Pilot study of the effects of chronic intracerebroventricular infusion of human anti-IgLON5 disease antibodies in mice. Cells 11:1024.
- Arendt T, Stieler JT, Holzer M (2016) Tau and tauopathies. Brain Res Bull 126(Pt 3):238-292.
- Aslam S, Shill H (2020) Chorea in IgLON5-mediated autoimmune encephalitis. Mov Disord Clin Pract 7(Suppl 3):S83-84.
- Brüggemann N, Wandinger KP, Gaig C, Sprenger A, Junghanns K, Helmchen C, Münchau A (2016) Dystonia, lower limb stiffness, and upward gaze palsy in a patient with IgLON5 antibodies. Mov Disord 31:762-764.
- Cabezudo-García P, Mena-Vázquez N, Estivill Torrús G, Serrano-Castro P (2020) Response to immunotherapy in anti-IgLON5 disease: A systematic review. Acta Neurol Scand 141:263-270.
- Cagnin A, Mariotto S, Fiorini M, Gaule M, Bonetto N, Tagliapietra M, Buratti E, Zanusso G, Ferrari S, Monaco S (2017) Microglial and neuronal TDP-43 pathology in anti-IgLON5related tauopathy. J Alzheimers Dis 59:13-20.
- Chen H, Wu J, Irani SR (2020) Distinctive magnetic resonance imaging findings in IgLON5 antibody disease. JAMA Neurol 77:125-126.
- Chen W, Huang J, Xiong J, Fu P, Chen C, Liu Y, Li Z, Jie Z, Cao Y (2021) Identification of a tumor microenvironment-related gene signature indicative of disease prognosis and treatment response in colon cancer. Oxid Med Cell Longev 2021:6290261.
- Chung HY, Wickel J, Voss A, Ceanga M, Sell J, Witte OW, Geis C (2019) Autoimmune encephalitis with anti-IgLON5 and anti-GABAB-receptor antibodies: A case report. Medicine (Baltimore) 98:e15706.
- Dalakas MC (2021) IgG4-mediated neurologic autoimmunities: understanding the pathogenicity of IgG4, ineffectiveness of IVIg, and long-lasting benefits of anti-B cell therapies. Neurol Neuroimmunol Neuroinflamm 9:e1116.

- Dalakas MC (2022) Autoimmune neurological disorders with IgG4 antibodies: a distinct disease spectrum with unique IgG4 functions responding to anti-B cell therapies. Neurotherapeutics 19:741-752.
- Duan T, Smith AJ, Verkman AS (2019) Complement-independent bystander injury in AQP4-IgG seropositive neuromyelitis optica produced by antibody-dependent cellular cytotoxicity. Acta Neuropathol Commun 7:112.
- Erro ME, Sabater L, Martínez L, Herrera M, Ostolaza A, García de Gurtubay I, Tuñón T, Graus F, Gelpi E (2019) Anti-IGLON5 disease: A new case without neuropathologic evidence of brainstem tauopathy. Neurol Neuroimmunol Neuroinflamm 7:e651.
- Fu Y, Zou X, Liu L (2022) Epileptic seizures and right-sided hippocampal swelling as presenting symptoms of anti-IgLON5 disease: a case report and systematic review of the literature. Front Neurol 13:800298.
- Fuseya K, Kimura A, Yoshikura N, Yamada M, Hayashi Y, Shimohata T (2020) Corticobasal syndrome in a patient with anti-IgLON5 antibodies. Mov Disord Clin Pract 7:557-559.
- Gaig C, Graus F, Compta Y, Högl B, Bataller L, Brüggemann N, Giordana C, Heidbreder A, Kotschet K, Lewerenz J, Macher S, Martí MJ, Montojo T, Pérez-Pérez J, Puertas I, Seitz C, Simabukuro M, Téllez N, Wandinger KP, Iranzo A, et al. (2017) Clinical manifestations of the anti-IgLON5 disease. Neurology 88:1736-1743.
- Gaig C, Ercilla G, Daura X, Ezquerra M, Fernández-Santiago R, Palou E, Sabater L,
  Höftberger R, Heidbreder A, Högl B, Iranzo A, Santamaria J, Dalmau J, Graus F (2019)
  HLA and microtubule-associated protein tau H1 haplotype associations in anti-IgLON5
  disease. Neurol Neuroimmunol Neuroinflamm 6:e605.
- Gaig C, Compta Y, Heidbreder A, Marti MJ, Titulaer MJ, Crijnen Y, Högl B, Lewerenz J, Erro ME, Garcia-Monco JC, Nigro P, Tambasco N, Patalong-Ogiewa M, Erdler M, Macher S, Berger-Sieczkowski E, Höftberger R, Geis C, Hutterer M, Milán-Tomás A, et al. (2021) Frequency and characterization of movement disorders in anti-IgLON5 disease. Neurology 97:e1367-1381.
- Gelpi E, Höftberger R, Graus F, Ling H, Holton JL, Dawson T, Popovic M, Pretnar-Oblak J, Högl B, Schmutzhard E, Poewe W, Ricken G, Santamaria J, Dalmau J, Budka H, Revesz T, Kovacs GG (2016) Neuropathological criteria of anti-IgLON5-related tauopathy. Acta Neuropathol 132:531-543.
- González-Ávila C, Casado L, Muro García I, Villacieros-Álvarez J, Vivancos J, Quintas S (2021) Altered ioflupane single-photon emission computed tomography in anti-IgLON5 disease: A new case mimicking probable progressive supranuclear palsy and review of the literature. Eur J Neurol 28:1392-1395.
- Grüter T, Behrendt V, Bien CI, Gold R, Ayzenberg I (2020) Early immunotherapy is highly effective in IgG1/IgG4 positive IgLON5 disease. J Neurol 267:2151-2153.
- Grüter T, Möllers FE, Tietz A, Dargvainiene J, Melzer N, Heidbreder A, Strippel C, Kraft A, Höftberger R, Schöberl F, Thaler FS, Wickel J, Chung HY, Seifert F, Tschernatsch M, Nagel M, Lewerenz J, Jarius S, Wildemann BC, de Azevedo L, et al. (2022) Clinical, serological and genetic predictors of response to immunotherapy in anti-IgLON5 disease. Brain:awac090.
- Haitao R, Yingmai Y, Yan H, Fei H, Xia L, Honglin H, Chaiyan L, Stöcker W, Liying C, Hongzhi G (2016) Chorea and parkinsonism associated with autoantibodies to IgLON5 and responsive to immunotherapy. J Neuroimmunol 300:9-10.
- Haitao R, Huiqin L, Tao Q, Xunzhe Y, Xiaoqiu S, Wei L, Jiewen Z, Liying C, Hongzhi G (2017) Autoimmune encephalitis associated with vitiligo? J Neuroimmunol 310:14-16.
- Hansen N, Hirschel S, Stöcker W, Manig A, Falk HS, Ernst M, Vukovich R, Zerr I, Wiltfang J, Bartels C (2020) Figural memory impairment in conjunction with neuropsychiatric symptoms in IgLON5 antibody-associated autoimmune encephalitis. Front Psychiatry 11:576.
- Högl B, Heidbreder A, Santamaria J, Graus F, Poewe W (2015) IgLON5 autoimmunity and abnormal behaviours during sleep. Lancet 385:1590.
- Honorat JA, Komorowski L, Josephs KA, Fechner K, St Louis EK, Hinson SR, Lederer S, Kumar N, Gadoth A, Lennon VA, Pittock SJ, McKeon A (2017) IgLON5 antibody: Neurological accompaniments and outcomes in 20 patients. Neurol Neuroimmunol Neuroinflamm 4:e385.
- Hughes EG, Peng X, Gleichman AJ, Lai M, Zhou L, Tsou R, Parsons TD, Lynch DR, Dalmau J, Balice-Gordon RJ (2010) Cellular and synaptic mechanisms of anti-NMDA receptor encephalitis. J Neurosci 30:5866-5875.
- Karis K, Eskla KL, Kaare M, Täht K, Tuusov J, Visnapuu T, Innos J, Jayaram M, Timmusk T, Weickert CS, Väli M, Vasar E, Philips MA (2018) Altered expression profile of IgLON family of neural cell adhesion molecules in the dorsolateral prefrontal cortex of schizophrenic patients. Front Mol Neurosci 11:8.



#### NEURAL REGENERATION RESEARCH www.nrronline.org

- Koneczny, I. (2020). Update on IgG4-mediated autoimmune diseases: New insights and new family members. Autoimmunity Reviews 19: 102646.
- Landa J, Gaig C, Plagumà J, Saiz A, Antonell A, Sanchez-Valle R, Dalmau J, Graus F, Sabater L (2020) Effects of IgLON5 antibodies on neuronal cytoskeleton: a link between autoimmunity and neurodegeneration. Ann Neurol 88:1023-1027.
- Lim JH, Beg MMA, Ahmad K, Shaikh S, Ahmad SS, Chun HJ, Choi D, Lee WJ, Jin JO, Kim J, Jan AT, Lee EJ, Choi I (2021) IgLON5 regulates the adhesion and differentiation of myoblasts. Cells 10:417.
- Logmin K, Moldovan AS, Elben S, Schnitzler A, Groiss SJ (2019) Intravenous immunoglobulins as first-line therapy for IgLON5 encephalopathy. J Neurol 266:1031-1033.
- Macher S, Zimprich F, De Simoni D, Höftberger R, Rommer PS (2018) Management of autoimmune encephalitis: an observational monocentric study of 38 patients. Front Immunol 9:2708.
- Macher S, Milenkovic I, Zrzavy T, Höftberger R, Seidel S, Berger-Sieczkowski E, Berger T, Rommer PS, Wiest G (2021) Ocular motor abnormalities in anti-IgLON5 disease. Front Immunol 12:753856.
- Madetko N, Marzec W, Kowalska A, Przewodowska D, Alster P, Koziorowski D (2022) Anti-IgLON5 disease - The current state of knowledge and further perspectives. Front Immunol 13:852215.
- Mietelska-Porowska A, Wasik U, Goras M, Filipek A, Niewiadomska G (2014) Tau protein modifications and interactions: their role in function and dysfunction. Int J Mol Sci 15:4671-4713.
- Montagna M, Amir R, De Volder I, Lammens M, Huyskens J, Willekens B (2018) IgLON5associated encephalitis with atypical brain magnetic resonance imaging and cerebrospinal fluid changes. Front Neurol 9:329.
- Montojo T, Piren V, Benkhadra F, Codreanu A, Diederich NJ (2016) Gaze palsy, sleep and gait disorder, as well as Tako-Tsubo syndrome in a patient with IgLON5 antibodies. Mov Disord Clin Pract 4:441-443.
- Morales-Briceño H, Cruse B, Fois AF, Lin MW, Jiang J, Banerjee D, Grunstein R, Varikatt W, Rodriguez M, Shepherd C, Fung VSC (2018) IgLON5-mediated neurodegeneration is a differential diagnosis of CNS Whipple disease. Neurology 90:1113-1115.
- Ni Y, Feng Y, Shen D, Chen M, Zhu X, Zhou Q, Gao Y, Liu J, Zhang Q, Shen Y, Peng L, Zeng Z, Yin D, Hu J, Chen S (2022a) Anti-IgLON5 antibodies cause progressive behavioral and neuropathological changes in mice. J Neuroinflammation 19:140.
- Ni Y, Shen D, Zhang Y, Song Y, Gao Y, Zhou Q, He L, Yin D, Wang Y, Song F, Chen M, Lian Y, Chen Y, Zhao X, Zhang X, Chen X, Wang Y, Zhang L, Mo N, Lv D, Liu J, Mao Z, Peng L, Chen S (2022b) Expanding the clinical spectrum of anti-IgLON5 disease: A multicenter retrospective study. Eur J Neurol 29:267-276.
- Perugino CA, Stone JH (2020) IgG4-related disease: an update on pathophysiology and implications for clinical care. Nat Rev Rheumatol 16:702-714.
- Pi Y, Zhang LL, Li JC (2021) Anti-IgLON5 disease with distinctive brain MRI findings responding to immunotherapy: A case report. Medicine (Baltimore) 100:e24384.
- Ramanan VK, Crum BA, McKeon A (2018) Subacute encephalitis with recovery in IgLON5 autoimmunity. Neurol Neuroimmunol Neuroinflamm 5:e485.
- Ranaivoson FM, Turk LS, Ozgul S, Kakehi S, von Daake S, Lopez N, Trobiani L, De Jaco A, Denissova N, Demeler B, Özkan E, Montelione GT, Comoletti D (2019) A proteomic screen of neuronal cell-surface molecules reveals IgLONs as structurally conserved interaction modules at the synapse. Structure 27:893-906.e9.
- Reed J, McNamee C, Rackstraw S, Jenkins J, Moss D (2004) Diglons are heterodimeric proteins composed of IgLON subunits, and Diglon-CO inhibits neurite outgrowth from cerebellar granule cells. J Cell Sci 117(Pt 17):3961-3973.
- Ryding M, Gamre M, Nissen MS, Nilsson AC, Okarmus J, Poulsen AAE, Meyer M, Blaabjerg M (2021) Neurodegeneration induced by anti-IgLON5 antibodies studied in induced pluripotent stem cell-derived human neurons. Cells 10:837.
- Sabater L, Gaig C, Gelpi E, Bataller L, Lewerenz J, Torres-Vega E, Contreras A, Giometto B, Compta Y, Embid C, Vilaseca I, Iranzo A, Santamaría J, Dalmau J, Graus F (2014) A novel non-rapid-eye movement and rapid-eye-movement parasomnia with sleep breathing disorder associated with antibodies to IgLON5: a case series, characterisation of the antigen, and post-mortem study. Lancet Neurol 13:575-586.
- Sabater L, Planagumà J, Dalmau J, Graus F (2016) Cellular investigations with human antibodies associated with the anti-IgLON5 syndrome. J Neuroinflammation 13:226.

- Schöberl F, Levin J, Remi J, Goldschagg N, Eren O, Okamura N, Unterrainer M, Rominger A, Albert N, Brendel M (2018) IgLON5: A case with predominant cerebellar tau deposits and leptomeningeal inflammation. Neurology 91:180-182.
- Schröder JB, Melzer N, Ruck T, Heidbreder A, Kleffner I, Dittrich R, Muhle P, Warnecke T, Dziewas R (2016) Isolated dysphagia as initial sign of anti-IgLON5 syndrome. Neurol Neuroimmunol Neuroinflamm 4:e302.
- Simabukuro MM, Sabater L, Adoni T, Cury RG, Haddad MS, Moreira CH, Oliveira L, Boaventura M, Alves RC, Azevedo Soster L, Nitrini R, Gaig C, Santamaria J, Dalmau J, Graus F (2015) Sleep disorder, chorea, and dementia associated with IgLON5 antibodies. Neurol Neuroimmunol Neuroinflamm 2:e136.
- Stoyanov A, McDougall A, Urriola N (2021) Musical hallucinations: a rare and atypical presentation of anti-IgLON5 disease responsive to immunosuppressive therapy. BMJ Case Rep 14:e236963.
- Strippel C, Heidbreder A, Schulte-Mecklenbeck A, Korn L, Warnecke T, Melzer N, Wiendl H, Pawlowski M, Gross CC, Kovac S (2022) Increased intrathecal B and plasma cells in patients with anti-IgLON5 disease: a case series. Neurol Neuroimmunol Neuroinflamm 9:e1137.
- Swayne A, Warren N, Prain K, Gillis D, O'Gorman C, Tsang BK, Muller C, Broadley S, Adam RJ, McCombe P, Wong RC, Blum S (2021) An Australian state-based cohort study of autoimmune encephalitis cases detailing clinical presentation, investigation results, and response to therapy. Front Neurol 12:607773.
- Tagliapietra M, Frasson E, Cardellini D, Mariotto S, Ferrari S, Zanusso G, Plebani M, Monaco S (2021) Hypothalamic-bulbar MRI hyperintensity in anti-IgLON5 disease with serum-restricted antibodies: a case report and systematic review of literature. J Alzheimers Dis 79:683-691.
- Tao QQ, Wei Q, Song SJ, Yin XZ (2018) Motor neuron disease-like phenotype associated with anti-IgLON5 disease. CNS Neurosci Ther 24:1305-1308.
- Urso D, De Blasi R, Anastasia A, Gnoni V, Rizzo V, Nigro S, Tafuri B, Iacolucci CM, Zecca C, Dell'Abate MT, Andreetta F, Logroscino G (2022) Neuroimaging findings in a patient with anti-IgLON5 disease: cerebrospinal fluid dynamics abnormalities. Diagnostics (Basel) 12:849.
- Vanaveski T, Singh K, Narvik J, Eskla KL, Visnapuu T, Heinla I, Jayaram M, Innos J, Lilleväli K, Philips MA, Vasar E (2017) Promoter-specific expression and genomic structure of IgLON family genes in mouse. Front Neurosci 11:38.
- Venkannagari H, Kasper JM, Misra A, Rush SA, Fan S, Lee H, Sun H, Seshadrinathan S, Machius M, Hommel JD, Rudenko G (2020) Highly conserved molecular features in IgLONs contrast their distinct structural and biological outcomes. J Mol Biol 432:5287-5303.
- Vetter E, Olmes DG, Linker R, Seifert F (2018) Teaching video Neurolmages: Facial myokymia and myorhythmia in anti-IgLON5 disease: The bitten lip. Neurology 91:e1659.
- Videnovic A, Babu S, Zhao B, Reda HM, Linnoila JJ (2022) Case 1-2022: A 67-year-old man with motor neuron disease and odd behaviors during sleep. N Engl J Med 386:173-180.
- Wang Y, Wu X, Lu B (2021) Improvement in mild anti-IgLON5 encephalopathy without immunotherapy: a case report. BMC Neurol 21:120.
- Wang Y, Li R, Sun X, Liao J, Li J, Xia H, Peng L, Qiu W, Shu Y (2022) Anti-IgLON5 encephalopathy with concomitant herpes virus encephalitis. Neuroimmunomodulation:1-5.
- Wenninger S (2017) Expanding the clinical spectrum of IgLON5-syndrome. J Neuromuscul Dis 4:337-339.
- Werner J, Jelcic I, Schwarz EI, Probst-Müller E, Nilsson J, Schwizer B, Bloch KE, Lutterotti A, Jung HH, Schreiner B (2021) Anti-IgLON5 disease: a new bulbar-onset motor neuron mimic syndrome. Neurol Neuroimmunol Neuroinflamm 8:e962.
- Xiong W, Feng S, Wang H, Qing S, Yang Y, Zhao Y, Zeng Z, Gong J (2021) Identification of candidate genes and pathways in limonin-mediated cardiac repair after myocardial infarction. Biomed Pharmacother 142:112088.
- Ye F, Fan C, Peng M, Liu S, Yu Y, Yang L (2021) Anti-IgLON5 disease in a pediatric patient with Langerhans cell histiocytosis. Clin Chim Acta 521:212-214.
- Zhang W, Niu N, Cui R (2016) Serial 18F-FDG PET/CT findings in a patient with IgLON5 encephalopathy. Clin Nucl Med 41:787-788.

C-Editor: Zhao M, S-Editor: Li CH; L-Editors: Li CH, Song LP; T-Editor: Jia Y

Additional Table 1 Clinical research of anti-IgLON5 disease from 2014 to 2022

Ac	dditional Tabl	e 1 Clinical researc	ch of anti-IgLO	N5 disease fro	om 2014 to	o 2022									
Study	Patient info	rmation	Clinical pres	sentation					Antibody	CSF	MRI	Neuropathology	Treatment	Outcome	HLA
	Age (yr)	Sex (Male/Female)	Typical synd	Iromes				Atypical symptoms	Serum/CSF						DRB1*1001/
			S	В	G	С	М								DQB1*0501
abater et al., 2014	59 (52-76)	3/5	8/8	8/8	5/8	2/8	5/8	Oculomotor disroders(5/8), dysautonomia(7/8)	+/+(5/8) +/NK(3/8)	N(8/8)	N(8/8)	tau deposition in the tegmentum and hypothalamus(2/8)	Steroids(1/8), IVIg(1/8), steroids+CTX(3/8), steroids+IVIg+CTX(1/8), steroids+RTX(1/8), steroids+IVIg+RTX(1/8)	Not improved(2/8), not improved+deceased(5/8), improved+deceased(1/8)	+/+(4/4)
igl et al., 2015	54	0/1	+	+				Mild bilateral ptosis, mild broadbased gait	+/+	NK	NK	NK	CPAP, modafinil, laterofixation of left vocal cord	Partially improved deceased	+/+
mabukuro et al., 15	71	0/1	+		+	+	+	Oculomotor disorders, depression	+/+	Mild pleocytosis, increased protein	N	NK	CPAP, haloperidol, IVIg, RTX	Not improved	+/+
rüggemann et al., 016	64	1/0	+		+	+	+	Oculomotor disorders, dysautonomia	+/-	Mild increase of total tau and p-tau	N	NK	BiPAP, steroids, IVIg, RTX, baclofen	Partially improved deceased	+/+
iitao et al., 2016	64	0/1	+		+	+	+	Burning pain of buccal cavity and tongue	+/+	Increased protein	N	NK	Levodopa, benserazide, IVIg, MMF	Substantially improved	_/+
ontojo et al., 2016	70	0/1	+	+	+			Oculomotor disorders, dysautonomia	+/NK	NK	mesencephalic atrophy	NK	IVIg	Stable deceased	NK
onello et al., 2017	45	1/0	+	+	+	+		Neck pain, depression, weight gain	+/+	Pleocytosis, increased protein	N	NK	Prednisolone, IVIg, plasmapheresis, CTX	Substantially improved	+/+
iig et al., 2017	64.5 (46-83)	10/12	22/22	20/22	16/22	9/22	14/22	Oculomotor disorders(13/22), dysautonomia(14/22)	+/+(14/16) +/-(2/16)	pleocytosis(6/20), increased protein(10/20) OB(+)(1/14)	Mild brainstem , atrophy(3/22), bilateral hippocampal atrophy(1/22)	NK	Methylprednisolone(13/20), IVIg(11/20), RTX(9/20), plasmapheresis(6/20), CTX(5/20)	Partially improved(2/20), not improved(18/20), deceased(13/22)	+/+(13/15)
itao et al., 2017	61	1/0	+	+			+	Vitiligo, paroxysm unconsciousness, visual hallucinations	+/+	N	NK	NK	IVIg, prednisone, MMF	Partially improved	+/+
norat et al., 2017	62 (46–75)	9/11	12/20	12/20	14/20	6/20	13/20	Oculomotor disorders(8/20), neuropsychiatric disorders(8/20), dysautonomia(9/20), electrographic seizures (1/20), peripheral neuropathy(8/20)	+/+(7/20) +/NK(12/20) NK/+(1/20)	Increased protein(5/8)	Leukoariotic changes(6/20), cerebral atrophy(6/20), cerebellar atrophy(2/20)	NK	CPAP(3/20), steroids(3/20), steroids+AZA(1/20), steroids+MMF(1/20), steroids+CTX+AZA(1/20), steroids+plasmapheresis(1/20), Ster+IVIg+MMF+RTX(1/20), IVIg+plasmapheresis (1/20), plasmapheresis(1/20)	Substantially improved (2/10) partially improved (5/10) initially improved with subsequent worsening(1/10) not improved(1/10) not improved+deceased(1/10) deceased(3/20)	NK
hröder et al., 2016	77	0/1	+	+				Right-sided ptosis, peripheral facial palsy, weight loss	+/NK	NK	N	NK	Tracheotomy, methylprednisolone, steroids, plasmapheresis	Substantially improved deceased	NK
nninger, 2017	58	1/0	+	+			+	1 57 8	+/+	N	N	NK	Prednisolone, physiotherapy	Partially improved deceased	NK
acher et al., 2018	71 (64-76)	0/3		+		+	+	Vertigo, seizure	+/+(3/3)	Increased protein(3/3)	T2 abnormalities in hippocampal (1/3), T2 abnormalities in globus pallidus bilateral (1/3)	NK	Steroids, IVIg, immunoadsorption, RTX, AZA, CTX	One patient diagnosed after 7 years of bilateral vocal cord palsy had improved	NK
ntagna et al., 8	75	0/1				+	+	Neuropsychiatric disorders, fever, seizure	+/+	Mildly increased protein, OB(+)	Spotty enhancement in the right temporal and frontal lobes, focal leptomeningeal enhancement and edema	severe white matter destruction with many macrophages and lymphocytosis. <b>no tau deposition</b>	Steroids, plasmapheresis, levetiracetam, AZA	Substantially improved	+/+
rales-Briceño et 2018	49	1/0	+	+		+	+	Cold intolerance, hypersalivation	+/+	N	N	frontal cortex: meningeal thickening, lymphocyte and microglia infiltration, edema, gliosis. cerebellum: edema, gliosis, loss of Purkinje cells. no tau deposition	Plasmapheresis, IVIg, RTX	NK	+/+
oreno-Estébanez al., 2018	65	1/0	+	+	+		+	Emotional lability	+/+	Pleocytosis	Paramagnetic deposits in the basal ganglia, substantia nigra, red nucleus	NK	Tetrabenazine, quetiapine, trazodone, CPAP, methylprednisolone, RTX	Partially improved	+/+
amanan et al.,	73	1/0	+	+	+			Constipation, confusion,	+/+	Increased protein,	Subtle T2 hyperintensities in	NIK	Outside hospital: antimicrobials,	Rapidly improved	NK

www.nrronline.org



#### NEURAL REGENERATION RESERACH

														Seration Ref	p-
2018								emotional lability headache, chills, fever, renal		pleocytosis	hypothalamus		antiepileptics, dexamethasone Mayo Clinic: supportive care		
Schöberl et al., 2018	70	0/1	+		+		+	oncocytoma Oculomotor disorders, cerebellar symptoms, depression	+/+	Pleocytosis, increased protein	N	<b>tau-PET:</b> increased tau deposits in cerebellar hemispheres and midline, upper and lower brainstem. <b>TSPO-PET:</b> microglia activation in leptomeninges	Steroids, AZA	Partially improved	NK
Tao et al., 2018	57	1/0	+	+			+	Limb weakness, muscle atrophy	+/+	Ν	Ν	NK	Mechanical ventilation, prednisolone, IVIg, plasmapheresis	Not improved	+/+
Vetter et al., 2018	79	0/1	+	+			+		+/+	Intrathecal antibody synthesis, elevated tau and p-tau	N	NK	NK	NK	NK
Bhatia and Singh, 2020	58	1/0	+	+	+	+	+	Cerebellar symptoms	+/NK	NK	T2 hyperintensities in bilateral ventricles	NK	CPAP, ropirinole, BiPAP	Partially improved	+/+ HLA-DR*14
Brunetti et al., 2019	69	1/0	+		+	+		Dysautonomia	+/+	NK	Ν	NK	Tracheotomy, IVIg, prednisolone, AZA	Substantially improved	+/+
Chen et al., 2020	40+	0/1	+					Psychobehavioral disorders, headache, fever, vomit, generalized seizures	+/NK	Increased protein	Reduced diffusion in bilateral dorsal midbrain, deep cerebellar white matter, superior cerebellar peduncles, superior cerebellar decussation, ventrolateral thalamus	NK	Paroxetine, buspirone, methylprednisolone, plasmapheresis	Partially improved deceased	+/+
Chung et al., 2019	58	1/0	+	+	+	+	+	Psychobehavioral disorders, weight loss	+/+ (IgLON5) +/- (GABA <sub>B</sub> R)	NK	Ν	NK	Methylprednisolone, plasmapheresis, CTX	Partially improved	+/+
Gaig et al., 2019	63 (42-81)	17/18	Parasomina(18/ 35), sleep breathing disorder(27/35)	25/35	21/35	21/35	chorea(5/35), ataxia(1/35), stiff-person(1/35)	Oculomotor disorders(18/35), dysautonomia(16/35)	NK	NK	NK	NK	NK	Substantially improved(5/19)	+/+(20/35), -/+(7/35) MAPT H1(22/27)
Logmin et al., 2019	56	1/0	+			+	+	Oculomotor disorders	+/+	Increased protein, increased p-tau	Macroadenoma of the pituitary gland	NK	Tiapride, corticosteroids, IVIg	Substantially improved	_/+
Nissen and Blaabjerg, 2019	61	1/0	+	+	+	+	+	Oculomotor disorders	+/+	Mild pleocytosis	T2 hyperintensities in white matter of brainstem	NK	CPAP, steroids, plasmapheresis, RTX, tracheotomy	Partially improved	+/+
Aslam and Shill, 2020	58	1/0	+	+		+	+	Anxiety, dysautonomia, cold intolerance, headache	Positive (details were unknown)	Ν	Ν	NK	IVIg, steroids, CTX, olanzapine, tetrabenazine, plasmapheresis, RTX	Worsening	NK
Erro et al., 2019	71	1/0	+	+	+	+	+	Weight loss	+/+	Ν	N	few perivascular CD8+ T-cell and microglial activation in posterior hypothalamus, amygdala, hippocampus, brainstem; <b>pTau deposition consistent with</b> <b>AD, no pTau in brainstem</b>	IVIg	Not improved deceased	+/+
Fuseya et al., 2020	78	0/1	+		+		+	Cortical sensory deficit	+/-	NK	CORTICAl atrophy mainly in right parietal lobe	NK	Methylprednisolone, IVIg	Partially improved	-/+ HLA-DRB1*01:0
Grüter et al., 2020	82	0/1	+	+	+		+	Dysesthesia, dysautonomia, right-side ptosis	+/NK	NK	Ν	NK	IVIg	Complete recovery	_/+
Hansen et al., 2020	65	1/0	+	+		+	+	Axonal neuropathy	+/+	Pleocytosis, mildly increased phosphorylatedTau-18 1, BBB disturbance	Right-side frontal subcortical lesions, unspecific periventricular white-matter lesions, mild global atrophy		Methylprednisolone	Partially improved	NK
Peeters et al., 2020	65	0/1	+	+	+	+	+		+/NK	Ν	Ν	NK	Steroids, plasmapheresis, RTX	Worsening	+/+
-	37.5(33-48)		Isolated chronic i	insomnia d					+/NK(4/4)	NK	NK	NK	NK	NK	NK
Asioli et al., 2021	68	0/1	+		+	+	+	Fragmented ocular pursuit, apathy, depression	+/+	Mild pleocytosis	Calcification in bilateral pallidal nuclei	NK	Pramipexole, IVIg, plasmapheresis	Not Improved deceased	+/+
Chen and Vasani,	70	1/0	+	+					+/NK	N	Ν	NK	Methylprednisolone, tracheostomy	Substantially improved	NK



#### NEURAL REGENERATION RESERACH

																NK CPAP		reration	
El Shazly et al., 2021	67	0/1	+		+	+		Stroke, depression, diabetes mellitus type 1	+/+	Ν	N	NK	CPAP, gastric bypass surgery, methylprednisolone, IVIg, plasmapheresis, AZA	Partially improved	NK				
Gaig et al., 2021	62 (42-91)	40/32	63/72	53/72	52/72	38/72	27/72	Neuromuscular(10/72), oculomotor disorders(45/72), dysautonomia(38/72)	+/+(52/72) +/-(6/72) +/NK(14/72)	Pleocytosis(17/63), increased protein(29/63), OB(+)(5/28)	brainstem atrophy(6/70), cerebellar atrophy(3/70), other abnormalities(3/70)	NK	Immunotherapy(55/72)	Sustained improvement of movement disorders(7/55)	+/+(35/36) +/-(1/36)				
González-Ávila et al., 2021	66	1/0	+	+	+	+	+	Oculomotor disorders, diabetes mellitus type 2	NK/+	Ν	frontal atrophy	NK	NK	NK	NK				
Helmchen et al., 2021	74	0/1			+		+	Bilateral vestibulopathy, tingling and paresthesia in lower legs, broad-based gait	+/+	NK	N	NK	Doxycycline, IVIg, RTX	NK	+/+				
Liu et al., 2021	62	1/0	+				+		+/+	NK	N	NK	Carbamazepine, escitalopram, prednisolone, tacrolimus	Substantially improved	NK				
Macher et al., 2021	72(64-77) (3/4)	1/3	4/4	3/4	1/4	4/4	3/4	Oculomotor disorders(4/4), dysautonomia(2/4), polyneuropathy(3/4), seizure(1/4), vertigo(1/4)	+/+(3/4)	Mild pleocytosis(1/4), slightly increased protein(4/4)	Bilateral hippocampal atrophy(1/4), leukoencephalopathy(2/4), ischemic area thalamus(1/4)	NK	Steroids, IVIg, plasmapheresis(3/4); AZA, RTX, CTX(2/4)	Stable(2/4) deceased(1/4)	NK				
Park et al., 2021	84	0/1	+	+	+	+	+	Oculomotor disorders, psychobehavioral disorders, dysautonomia	NK/+	N	Left temporal meningioma, persistent leptomeningeal enhancement in cerebellum and upper cervical spinal cord	NK	Warfarin, sertraline, hydrocodone, acetaminophen ( <b>refused</b> steroid and immunosuppressive therapy given the risks)	Worsening	NK				
Pi et al., 2021	37	1/0		+	+			Left abducent paralysis	+/-	OB(+)	Diffusion restriction in left tegmentum of midbrain and occipital horn of right lateral ventricle	NK	Steroids, IVIg, MMF	Complete recovery	HLA-DRB1*11:01, *15:01 HLA-DQB1*03:01, *06:02				
Shambrook et al., 2021	59	0/1	+	+		+	+	Oculomotor disorders, psychobehavioral disorders, cerebellar symptoms, weight loss	+/+	N	N	NK	Clonazepam, steroids, plasmapheresis, RTX, CTX, neuroleptics	Substantially improved	NK				
Stoyanov et al., 2021	50	1/0						Visual hallucinations, musical hallucinations of mainstream popular music, speech difficulties, headache, seizures	+/NK	NK	Right temporal lobe changes	NK	Anticonvulsants, AZA, prednisone	Complete recovery	NK				
Swayne et al., 2021	70	NK	+	+			+	Speech disturbance, dysautonomia, flu-like illness	+/+	Increased protein	NK	NK	IVIg, RTX	Partially improved	NK				
Tagliapietra et al., 2021	65	0/1	+	+		+	+	Oculomotor disorders, constipation, cough, fatigue, headache, diabetes mellitus type 2	+/-	Increased protein	T2-hypeintense in brainstem tegmentum from open medulla oblongata to the caudal pons and hypothalamus	NK	IVIg, prednisone, AZA, tracheostomy	Partially improved	DQB1*05 DQA1*01:01, *01:02 DRB1*01, *15 MAPT H1				
Villacieros-Álvarez et al., 2021	74	0/1	+	+	+			Oculomotor disorders	+/+	Ν	Ν	NK	Methylprednisolone, IVIg	Partially improved	_/+				
Wang et al., 2021	62	1/0	+			+	+	Psychobehavioral disorders, dysautonomia, fever, headache	+/-	Increased pressure, increased protein, pleocytosis	N	NK	Cefoxitin sodium, oseltamivir, acyclovir, mannitol ( <b>no immunotherapy</b> )	Rapidly improved	+/+				
Werner et al., 2021	70 (52-77)	5/0	4/5	5/5	2/5	2/5	4/5	Dysautonomia(4/5)	+/+(2/5) +/-(2/5) +/NK(1/5)	mild-to-moderate increased protein(5/5)	N(5/5)	NK	CPAP+ BiPAP (2/5), CPAP+ASV(2/5), mercaptopurine(1/5), methylprednisolone(3/5), IVIg (1/5), plasmapheresis(4/5), RTX(4/5)	Partially improved(2/5), not improved(3/5)	+/+(3/5) <b>Patient 1:</b> DQB1*05:01, DRB1*01:01, DRB1*04:04 <b>Patient 3:</b> DRB1*03: 01				

www.nrronline.org



	NEURAL RE	EGENERATION	N RESERACH											ww.nrronline.org	Ronch
/e et al., 2021	2	1/0	+				+	Langerhans cell histiocytosis, nystagmus	+/-	N	Enhancement of the meninges and spinal cord	NK	Chemotherapy, immunotherapy	NK	-/-
Grüter et al., 2022	63.8±10.3 (40-82)	32/21	27/53	29/53	21/53	15/53	Neuromuscular hyperexcitability (18/53), hyperkinetic(11/53), hypokinetic(5/53)	Psychobehavioral disorders(9/53), dysautonomia(19/53)	+/+(43/53) +/-(6/53) +/NK(3/53) -/+(1/53)	Pleocytosis(17/51), OB(+)(6/47), blood-CSF-barrier dysfunction(21/46), increased protein(24/51), increased total-tau(1/25), increased p-tau(3/20), decreased A $\beta_{1.42}$ (2/27), decreased A $\beta_{1.42/1.40}$ (1/16)	NK	NK	First-line short-term immunotherapy(27/53), long-term immunotherapy(36/53)	Improved after short-term therapy(11/27), stable after long-term therapy(27/36), deceased (10/53)	+/+(22/44) -/+(10/44) -/-(10/44) +/-(1/44) +/NK(1/44)
Ni et al., 2022	60 (33-73)	7/6	8/13	4/13	4/13	7/13	6/13	Diplopia(2/13), psychobehavioral disorders (7/13), dysautonomia(4/13), seizure(1/13), signs of infection(2/13)	+/+(6/13), +/-(6/13), -/+(1/13)	Increased protein(5/10), pleocytosis(2/10)	Brain atrophy(2/13), white matter lesions(2/13), diffuse leukoencephalopathy(1/13), focal swelling in right frontal cortex(1/13), bilateral lesions in hippocampus(1/13)	NK	Steroids+IVIg(5/10), IVIg(2/10), steroid(2/10), IVIg+CTX+MMF(1/10), antiviral+immunotherapy(1/10)	Responded well(4/10), responded poorly(6/10)	+/+(4/7) -/-(3/7)
Videnovic et al., 2022	67	1/0	+	+	+	+	+	Dysautonomia, diabetes mellitus type 2	+/NK	NK		NK	Melatonin, trazodone, riluzole, CPAP, modafinil, methylprednisolone, IVIg, RTX	Partially improved	NK
Strippel et al., 2022	2 68 (49-81)	M+F= 11	8/11	9/11		7/11	2/11	Oculomotor disorders(7/11), neuropathy(2/11), neuroendocrine tumor(1/11)	+/+(8/11) +/NK(3/11)	Increased protein, pleocytosis(3/10), Blood-CSF-barrier impairment(6/10), OB(+)(1/10), increased intrathecal B cells and plasma cells		NK	Methylprednisolone(11/11), plasmapheresis(9/11), AZA(1/11), RTX(4/11), immunoadsorption(3/11)	Stable(patients with increased CSF plasma cells, treated with RTX)(4/11)	NK
Wang et al., 2022	51	1/0	+			+		Fever, coma, seizure, psychobehavioral disorders	NK/+	Increased protein, pleocytosis	T2 hyperintensities in left temporal lobe and hippocampus	NK	Acyclovir, IVIg, methylprednisolone, antiepileptic	Partially improved	+/+
Bhatti, 2022	75	0/1	+		+		+	Oculomotor disorders	+/NK	NK		NK	Botulinum toxin, IVIg	NK	NK
Cao et al., 2022	77	1/0	+	+	+	+	+	Oculomotor disorders	+/+	Pleocytosis, increased protein		NK	Plasmapheresis, steroids, AZA	Not improved deceased	NK
Fu et al., 2022	61	0/1	+			+		Epileptic seizures, acute ischemic stroke	+/+	N	Abnormal signals and increased volume of the right hippocampus and a few unspecific periventricular white matter lesions	NK	Intravenous thrombolysis, IVIg, levetiracetam, RTX	Complete recovery	-/+
Urso et al., 2022	63	1/0	+	+	+		+	Dysautonomia, oculomotor disorders	+/+	N		NK	NK	NK	NK

ASV: Adaptive servo-venti; AZA: azathioprine; B: bulbar syndrome; BBB: blood brain barrier; BiPAP: bilevel positive airway pressure; C: cognitive impairment; CPAP: continuous positive airway pressure; CSF: cerebrospinal fluid; CTX: cyclophosphamide; G: gait instability; HLA: human leukocyte antigen; IgLON5: immunoglobulin-like cell adhesion

molecule 5; IVIg: intravenous immunoglobulin; M: movement disorders; MMF: mycophenolate mofetil; N: normal; NK: not known; OB: oligoclonal band; PEG: percutaneous endoscopic gastrostomy; RTX: rituximab; S: sleep disorders.

#### **References:**

Aghelan Z, Karima S, Ghadami MR, Khazaie H, Bahrehmand F, Vaisi-Raygani A, Abtahi SH, Khodarahmi R (2022) IgLON5 autoimmunity tested positive in patients with isolated chronic insomnia disease. Clin Exp Immunol 207:237-240. Asioli GM, Calandra-Buonaura G, Mastrangelo V, Pierangeli G, Gaig C, Santamaria J, Cortelli P, Provini F (2021) Persistence of Facio-skeletal myorhythmia during sleep in anti-IgLON5 disease. Mov Disord Clin Pract 8:460-463.

Aslam S, Shill H (2020) Chorea in IgLON5-mediated autoimmune encephalitis. Mov Disord Clin Pract 7(Suppl 3):S83-84.

Bhatia M, Singh Y (2020) Anti IgLON5 disease - first case report from India. Sleep Med 67:215-216.

Bhatti MT(2022) Bilateral horizontal gaze palsy due to Anti-IgLON5 disease. Am J Ophthalmol Case Rep 27:101574.

Bonello M, Jacob A, Ellul MA, Barker E, Parker R, Jefferson S, Alusi S (2017) IgLON5 disease responsive to immunotherapy. Neurol Neuroinflamm 4:e383.

Brüggemann N, Wandinger KP, Gaig C, Sprenger A, Junghanns K, Helmchen C, Münchau A (2016) Dystonia, lower limb stiffness, and upward gaze palsy in a patient with IgLON5 antibodies. Mov Disord 31:762-764.

Brunetti V, Della Marca G, Spagni G, Iorio R (2019) Immunotherapy improves sleep and cognitive impairment in anti-IgLON5 encephalopathy. Neurol Neuroinflamm 6:e577.

Cao TQ, Harris GR, Lineback CM, Sokol LL, Mencacci N, Opal P (2022) Clinical reasoning: a 77-year-old man with involuntary movements, sleep changes, falls, bulbar symptoms, and cognitive complaints. Neurology 99:26-30.

Chen H, Wu J, Irani SR (2020) Distinctive Magnetic Resonance Imaging Findings in IgLON5 Antibody Disease. JAMA Neurol 77:125-126.

Chen J, Vasani S (2021) A novel presentation of the acute airway: Anti-IgLON5 disease. Laryngoscope 131:E724-726.

Chung HY, Wickel J, Voss A, Ceanga M, Sell J, Witte OW, Geis C (2019) Autoimmune encephalitis with anti-IgLON5 and anti-GABAB-receptor antibodies: A case report. Medicine (Baltimore) 98:e15706.

El Shazly J, Juenemann M, Gerriets T, Tschernatsch M (2021) Case report: neuropsychological findings in IgLON5 antibody disorder. Front Neurol 12:632497.

Erro ME, Sabater L, Martínez L, Herrera M, Ostolaza A, García de Gurtubay I, Tuñón T, Graus F, Gelpi E (2019) Anti-IGLON5 disease: A new case without neuropathologic evidence of brainstem tauopathy. Neuroinflamm 7:e651

Fu Y, Zou X, Liu L (2022) Epileptic seizures and right-sided hippocampal swelling as presenting symptoms of anti-IgLON5 disease: a case report and systematic review of the literature. Front Neurol 13:800298.

Fuseya K, Kimura A, Yoshikura N, Yamada M, Hayashi Y, Shimohata T (2020) Corticobasal syndrome in a patient with anti-IgLON5 antibodies. Mov Disord Clin Pract 7:557-559.

Gaig C, Compta Y, Heidbreder A, Marti MJ, Titulaer MJ, Crijnen Y, Högl B, Lewerenz J, Erro ME, Garcia-Monco JC, Nigro P, Tambasco N, Patalong-Ogiewa M, Erdler M, Malcher S, Berger-Sieczkowski E, Höftberger R, Geis C, Hutterer M, Milán-Tomás A, et al. (2021) Frequency and characterization of movement disorders in anti-IgLON5 disease. Neurology 97:e1367-1381.

Gaig C, Ercilla G, Daura X, Ezquerra M, Fernández-Santiago R, Palou E, Sabater L, Höftberger R, Heidbreder A, Högl B, Iranzo A, Santamaria J, Dalmau J, Graus F (2019) HLA and microtubule-associated protein tau H1 haplotype associations in anti-IgLON5 disease. Neurol Neuroinflamm 6:e605. Gaig C, Graus F, Compta Y, Högl B, Bataller L, Brüggemann N, Giordana C, Heidbreder A, Kotschet K, Lewerenz J, Macher S, Martí MJ, Montojo T, Pérez-Pérez J, Puertas I, Seitz C, Simabukuro M, Téllez N, Wandinger KP, Iranzo A, et al. (2017) Clinical manifestations of the anti-IgLON5 disease. Neurology 88:1736-1743. González-Ávila C, Casado L, Muro García I, Villacieros-Álvarez J, Vivancos J, Quintas S (2021) Altered ioflupane single-photon emission computed tomography in anti-IgLON5 disease: A new case mimicking probable progressive supranuclear palsy and review of the literature. Eur J Neurol 28:1392-1395. Grüter T, Behrendt V, Bien CI, Gold R, Ayzenberg I (2020) Early immunotherapy is highly effective in IgG1/IgG4 positive IgLON5 disease. J Neurol 267:2151-2153.

Grüter T, Möllers FE, Tietz A, Dargvainiene J, Melzer N, Heidbreder A, Strippel C, Kraft A, Höftberger R, Schöberl F, Thaler FS, Wickel J, Chung HY, Seifert F, Tschernatsch M, Nagel M, Lewerenz J, Jarius S, Wildemann BC, de Azevedo L, et al. (2022) Clinical, serological and genetic predictors of response to immunotherapy in anti-IgLON5 disease. Brain:awac090

Haitao R, Huiqin L, Tao Q, Xunzhe Y, Xiaoqiu S, Wei L, Jiewen Z, Liying C, Hongzhi G (2017) Autoimmune encephalitis associated with vitiligo? J Neuroimmunol 310:14-16.

Haitao R, Yingmai Y, Yan H, Fei H, Xia L, Honglin H, Chaiyan L, Stöcker W, Liying C, Hongzhi G (2016) Chorea and parkinsonism associated with autoantibodies to IgLON5 and responsive to immunotherapy. J Neuroimmunol 300:9-10.

Hansen N, Hirschel S, Stöcker W, Manig A, Falk HS, Ernst M, Vukovich R, Zerr I, Wiltfang J, Bartels C (2020) Figural memory impairment in conjunction with neuropsychiatric symptoms in IgLON5 antibody-associated autoimmune encephalitis. Front Psychiatry 11:576. Helmchen C, Wandinger KP, Steffen A, Münte TF, Brüggemann N (2021) Bilateral vestibulopathy in anti-IgLON5 disease. J Neurol 268:1114-1116.

Högl B, Heidbreder A, Santamaria J, Graus F, Poewe W (2015) IgLON5 autoimmunity and abnormal behaviours during sleep. Lancet 385:1590.

Honorat JA, Komorowski L, Josephs KA, Fechner K, St Louis EK, Hinson SR, Lederer S, Kumar N, Gadoth A, Lennon VA, Pittock SJ, McKeon A (2017) IgLON5 antibody: Neurological accompaniments and outcomes in 20 patients. Neurol Neuroinflamm 4:e385. Liu C, Ji S, Bi Z, Shang K, Gao H, Bu B (2021) Tacrolimus as a therapeutic option in patients with acquired neuromyotonia. J Neuroimmunol 355:577569.

Logmin K, Moldovan AS, Elben S, Schnitzler A, Groiss SJ (2019) Intravenous immunoglobulins as first-line therapy for IgLON5 encephalopathy. J Neurol 266:1031-1033.

Macher S, Zimprich F, De Simoni D, Höftberger R, Rommer PS (2018) Management of autoimmune encephalitis: an observational monocentric study of 38 patients. Front Immunol 9:2708.

Macher S, Milenkovic I, Zrzavy T, Höftberger R, Seidel S, Berger-Sieczkowski E, Berger T, Rommer PS, Wiest G (2021) Ocular motor abnormalities in anti-IgLON5 disease. Front Immunol 12:753856.

Montagna M, Amir R, De Volder I, Lammens M, Huyskens J, Willekens B (2018) IgLON5-associated encephalitis with atypical brain magnetic resonance imaging and cerebrospinal fluid changes. Front Neurol 9:329.

Montojo T, Piren V, Benkhadra F, Codreanu A, Diederich NJ (2016) Gaze palsy, sleep and gait disorder, as well as Tako-Tsubo syndrome in a patient with IgLON5 antibodies. Mov Disord Clin Pract 4:441-443.

Morales-Briceño H, Cruse B, Fois AF, Lin MW, Jiang J, Banerjee D, Grunstein R, Varikatt W, Rodriguez M, Shepherd C, Fung VSC (2018) IgLON5-mediated neurodegeneration is a differential diagnosis of CNS Whipple disease. Neurology 90:1113-1115. Moreno-Estébanez A, Garcia-Ormaechea M, Tijero B, Fernández-Valle T, Gómez-Esteban JC, Berganzo K (2018) Anti-IgLON5 Disease Responsive to Immunotherapy: A Case Report with an Abnormal MRI. Mov Disord Clin Pract. 2018 Nov 8;5(6):653-656.

Ni Y, Shen D, Zhang Y, Song Y, Gao Y, Zhou Q, He L, Yin D, Wang Y, Song F, Chen M, Lian Y, Chen Y, Zhao X, Zhang X, Chen X, Wang Y, Zhang L, Mo N, Lv D, Liu J, Mao Z, Peng L, Chen S (2022) Expanding the clinical spectrum of anti-IgLON5 disease: A multicenter retrospective study. Eur J Neurol 29:267-276. Nissen MS, Blaabjerg M (2019) Anti-IgLON5 disease: a case with 11-year clinical course and review of the literature. Front Neurol 10:1056.

Park S, Doan J, Sheikh I, Sheikh AA (2021) IgLON 5 antibody syndrome: isolated case of a patient with indolent disease progression and unusual MRI findings. Cureus 13:e13386.

Peeters I, Wiels W, De Raedt S, Flamez A (2020) Unusual Head Movements in Anti-IgLON5 Disease. Mov Disord Clin Pract 7:708-709.

Pi Y, Zhang LL, Li JC (2021) Anti-IgLON5 disease with distinctive brain MRI findings responding to immunotherapy: A case report. Medicine (Baltimore) 100:e24384.

Ramanan VK, Crum BA, McKeon A (2018) Subacute encephalitis with recovery in IgLON5 autoimmunity. Neurol Neuroimmunol Neuroinflamm 5:e485.

Sabater L, Gaig C, Gelpi E, Bataller L, Lewerenz J, Torres-Vega E, Contreras A, Giometto B, Compta Y, Embid C, Vilaseca I, Iranzo A, Santamaría J, Dalmau J, Graus F (2014) A novel non-rapid-eye movement and rapid-eye-movement parasomnia with sleep breathing disorder associated with antibodies to IgLON5: a case series, characterisation of the

antigen, and post-mortem study. Lancet Neurol 13:575-586



#### NEURAL REGENERATION RESERACH

Schöberl F, Levin J, Remi J, Goldschagg N, Eren O, Okamura N, Unterrainer M, Rominger A, Albert N, Brendel M (2018) IgLON5: A case with predominant cerebellar tau deposits and leptomeningeal inflammation. Neurology 91:180-182.

Schröder JB, Melzer N, Ruck T, Heidbreder A, Kleffner I, Dittrich R, Muhle P, Warnecke T, Dziewas R (2016) Isolated dysphagia as initial sign of anti-IgLON5 syndrome. Neuroin Neuroinflamm 4:e302.

Shambrook P, Hesters A, Marois C, Zemba D, Servan J, Gaymard B, Pico F, Delorme C, Lubetzki C, Arnulf I, Psimaras D, Honnorat J, Gales A, Méneret A (2021) Delayed Benefit From Aggressive Immunotherapy in Waxing and Waning Anti-IgLON5 Disease. Neurol Neuroinflamm 8:e1009.

Simabukuro MM, Sabater L, Adoni T, Cury RG, Haddad MS, Moreira CH, Oliveira L, Boaventura M, Alves RC, Azevedo Soster L, Nitrini R, Gaig C, Santamaria J, Dalmau J, Graus F (2015) Sleep disorder, chorea, and dementia associated with IgLON5 antibodies. Neurol Neuroinflamm 2:e136. Stoyanov A, McDougall A, Urriola N (2021) Musical hallucinations: a rare and atypical presentation of anti-IgLON5 disease responsive to immunosuppressive therapy. BMJ Case Rep 14:e236963.

Strippel C, Heidbreder A, Schulte-Mecklenbeck A, Korn L, Warnecke T, Melzer N, Wiendl H, Pawlowski M, Gross CC, Kovac S (2022) Increased intrathecal B and plasma cells in patients with anti-IgLON5 disease: a case series. Neuroi Neuroinflamm 9:e1137. Swayne A, Warren N, Prain K, Gillis D, O'Gorman C, Tsang BK, Muller C, Broadley S, Adam RJ, McCombe P, Wong RC, Blum S (2021) An Australian state-based cohort study of autoimmune encephalitis cases detailing clinical presentation, investigation results, and response to therapy. Front Neurol 12:607773. Tagliapietra M, Frasson E, Cardellini D, Mariotto S, Ferrari S, Zanusso G, Plebani M, Monaco S (2021) Hypothalamic-bulbar MRI hyperintensity in anti-IgLON5 disease with serum-restricted antibodies: a case report and systematic review of literature. J Alzheimers Dis 79:683-691. Tao QQ, Wei Q, Song SJ, Yin XZ (2018) Motor neuron disease-like phenotype associated with anti-IgLON5 disease. CNS Neurosci Ther 24:1305-1308.

Urso D, De Blasi R, Anastasia A, Gnoni V, Rizzo V, Nigro S, Tafuri B, Iacolucci CM, Zecca C, Dell'Abate MT, Andreetta F, Logroscino G (2022) Neuroimaging findings in a patient with anti-IgLON5 disease: cerebrospinal fluid dynamics abnormalities. Diagnostics (Basel) 12:849.

Vetter E, Olmes DG, Linker R, Seifert F (2018) Teaching video NeuroImages: Facial myokymia and myorhythmia in anti-IgLON5 disease: The bitten lip. Neurology 91:e1659.

Videnovic A, Babu S, Zhao B, Reda HM, Linnoila JJ (2022) Case 1-2022: A 67-year-old man with motor neuron disease and odd behaviors during sleep. N Engl J Med 386:173-180.

Villacieros-Álvarez J, Ordás CM, Torres-Gaona G, Díez-Barrio A, Prieto-Jurczynska C, Gaig C (2021) Teaching Video NeuroImages: Anti-IgLON5 Disease: A Long-Course Presentation With a Response to Immunotherapy. Neurology 96:e2901-2902.

Wang Y, Wu X, Lu B (2021) Improvement in mild anti-IgLON5 encephalopathy without immunotherapy: a case report. BMC Neurol 21:120.

Wang Y, Li R, Sun X, Liao J, Li J, Xia H, Peng L, Qiu W, Shu Y (2022) Anti-IgLON5 encephalopathy with concomitant herpes virus encephalitis. Neuroimmunomodulation:1-5.

Wenninger S (2017) Expanding the clinical spectrum of IgLON5-syndrome. J Neuromuscul Dis 4:337-339.

Werner J, Jelcic I, Schwarz EI, Probst-Müller E, Nilsson J, Schwizer B, Bloch KE, Lutterotti A, Jung HH, Schreiner B (2021) Anti-IgLON5 disease: a new bulbar-onset motor neuron mimic syndrome. Neuroinflamm 8:e962

Ye F, Fan C, Peng M, Liu S, Yu Y, Yang L (2021) Anti-IgLON5 disease in a pediatric patient with Langerhans cell histiocytosis. Clin Chim Acta 521:212-214

www.nrronline.or

