

# Pipeline Embolization Device for Large/Giant or Fusiform Aneurysms: An Initial Multi-Center Experience in Korea

Byung Moon Kim, MD<sup>1</sup>, Yong Sam Shin, MD<sup>2</sup>, Min Woo Baik, MD<sup>3</sup>, Deok Hee Lee, MD<sup>4</sup>, Pyoung Jeon, MD,<sup>5</sup> Seung Kug Baik, MD<sup>6</sup>, Tae Hong Lee, MD<sup>7</sup>, Dong-Hoon Kang, MD<sup>8</sup>, Sang-il Suh, MD<sup>9</sup>, Jun Soo Byun, MD<sup>10</sup>, Jin-Young Jung, MD<sup>11</sup>, Kihun Kwon, MD<sup>12</sup>, Dong Joon Kim, MD<sup>1</sup>, Keun Young Park, MD,<sup>14</sup> Bum-soo Kim, MD,<sup>13</sup> Jung Cheol Park, MD<sup>15</sup>, Seong Rim Kim, MD<sup>3</sup>, Young Woo Kim, MD<sup>3</sup>, Hoon Kim, MD<sup>3</sup>, Kyungil Jo, MD<sup>16</sup>, Chang Hyo Yoon, MD<sup>17</sup>, Young Soo Kim, MD<sup>17</sup>

Purpose: The purpose of this study was to assess the safety and early outcomes of the Pipeline device for large/giant or fusiform aneurysms.

- Materials and Methods: The Pipeline was implanted in a total of 45 patients (mean age, 58 years; M:F=10:35) with 47 large/giant or fusiform aneurysms. We retrospectively evaluated the characteristics of the treated aneurysms, the periprocedural events, morbidity and mortality, and the early outcomes after Pipeline implantation.
- **Results:** The aneurysms were located in the internal carotid artery (ICA) cavernous segment (n=25), ICA intradural segment (n=11), vertebrobasilar trunk (n=8), and middle cerebral artery (n=3). Procedure-related events occurred in 18 cases, consisting of incomplete expansion (n=8), shorten-

Departments of 'Radiology and '\*Neurosurgery, Severance Hospital, Yonsei University College of Medicine, Seoul, Korea

Departments of <sup>2</sup>Neurosurgery and <sup>13</sup>Radiology, Seoul St' Mary's Hospital, The Catholic University of Korea, Seoul, Korea

<sup>3</sup>Department of Neurosurgery, Bucheon St. Mary's Hospital, The Catholic University of Korea, Gyeonggi-do, Korea

Departments of <sup>4</sup>Radiology and <sup>15</sup>Neurosurgery, Asan Medical Center, University of Ulsan, Seoul, Korea

Departments of <sup>6</sup>Radiology and <sup>16</sup>Neurosurgery, Samsung Medical Center, Sungkyunkwan University School of Medicine, Seoul, Korea Departments of <sup>6</sup>Radiology and <sup>17</sup>Neurosurgery, Pusan National University Yangsan Hospital, Pusan National University, Yangsan, Korea

Departments of "Radiology and "Neurosurgery, Pusan National University Yangsan Hospital, Pusan National University, "Department of Radiology, Pusan National University Hospital, Pusan National University, Busan, Korea

<sup>a</sup>Department of Radiology, Korea University Guro Hospital, Korea University College of Medicine, Seoul, Korea

<sup>10</sup>Department of Radiology, Korea University Guro Hospital, Korea University College of Medicine, 3

<sup>10</sup>Department of Radiology, Chung-Ang University Hospital, Seoul, Korea

<sup>11</sup>Department of Neurosurgery, Dong-Eui Medical Center, Busan, Korea

<sup>&</sup>lt;sup>a</sup>Department of Neurosurgery, Kyungpook National University Hospital, Kyungpook National University, Daegu, Korea

<sup>&</sup>lt;sup>12</sup>Department of Neurosurgery, Sejong General Hospital, Gyeonggi-do, Korea

Received January 11, 2016; accepted after revision January 27, 2016.

**Correspondence to:** Byung Moon Kim, MD, PhD, Department of Radiology, Severance Hospital, Yonsei University College of Medicine, 50-1 Yonsei-ro, Seodaemun-gu, Seoul 03722, Korea.

Tel. 82.2.2228.7400 Fax. 82.2.393.3035 E-mail: bmoon21@hanmail.net

This is an Open Access article distributed under the terms of the Creative Commons Attribution Non-Commercial License (http://creativecommons.org/licenses/by-nc/3.0) which permits unrestricted non-commercial use, distribution, and reproduction in any medium, provided the original work is properly cited.

ing-migration (n=5), transient occlusion of a jailed branch (n=3), and in-stent thrombosis (n=2). Treatment-related morbidity occurred in two patients, but without mortality. Both patients had modified Rankin scale (mRS) scores of 2, but had an improved mRS score of 0 at 1-month follow-up. Of the 19 patients presenting with mass effect, 16 improved but three showed no changes in their presenting symptoms. All patients had excellent outcomes (mRS, 0 or 1) during the follow-up period (median, 6 months; range, 2–30 months). Vascular imaging follow-up (n=31, 65.9%; median, 3 months, range, 1–25 months) showed complete or near occlusion of the aneurysm in 24 patients (77.4%) and decreased sac size in seven patients (22.6%).

**Conclusion:** In this initial multicenter study in Korea, the Pipeline seemed to be safe and effective for large/giant or fusiform aneurysms. However, a learning period may be required to alleviate device-related events.

Key Words: Pipeline; Flow diverter; Aneurysm

Endovascular coiling is currently a standard treatment for intracranial aneurysms. However, coiling still has a higher recurrence rate as compared with clipping, especially in large or giant aneurysms [1]. Strategies to overcome this drawback include the development of various kinds of surface-modified coils or liquid embolic agents [2, 3]. However, such attempts have failed or have shown limited efficacy [1–3]. The Pipeline (Covidien, Irvine, CA, USA) is the first stentlike endoluminal device that has shown promising results for the treatment of large/giant, fusiform, or uncoilable complex aneurysms [4–10]. However, the Pipeline was not launched in Korea until November 2014.

In this study, we report the periprocedural complications, morbidity and mortality, and early clinical and angiographic outcomes after the implantation of the Pipeline for unruptured large/giant ( $\geq 15$  mm in size) or fusiform aneurysms from an early multicenter experience in Korea.

# **MATERIALS AND METHODS**

#### Patients

The Pipeline was implanted in 45 patients with 47 unruptured large/giant or fusiform aneurysms in 12 hospitals in Korea between November 2012 and March 2015. Except for exceptional uses for proctorship purposes, the majority of the Pipeline implants were performed after November 2014, when reimbursement for the Pipeline was allowed. The procedure was conducted with the assistance of the proctors, who had worked in at least 20 Pipeline implantations, until the operator completed at least 5 cases. By the end of the study period, one operator completed  $\geq 10$  cases, two operators completed 5–9 cases, seven operators completed 2–4 cases, and five operators completed 1 case.

#### **Pipeline implantation**

All procedures were performed under general anesthesia. All patients received dual antiplatelet premedication (aspirin 100–325 mg and clopidogrel 300 mg) for at least five days. For all patients, antiplatelet resistance was tested before treatment, and antiplatelet medication was adjusted as recommended by proctors in cases where drug resistance was detected. For large or giant aneurysms with mass effect or with a possible increased risk of delayed rupture, steroid loading was given orally and tapered as previously described [9].

After a 6F shuttle (Cook) or  $a \ge 6F$  guiding catheter (Envoy, Coddman Neurovascular, CA, USA) was placed in the relevant cervical carotid or vertebral artery, a 0.027-inch Marksman catheter (Covidien, Irvine, CA, USA) was advanced over a 0.014-inch guidewire across the aneurysm neck. In cases where catheter navigation across the aneurysm neck into a parent artery branch distal to the aneurysm was difficult, an exchange technique was applied using a 0.010-inch microcatheter and a 300-cm length exchangeable wire (Transend, Stryker). Next, a Pipeline that matched the largest diameter of the parent artery was introduced and implanted so that it was fully covering the aneurysm neck.

#### **Outcome measure**

We retrospectively evaluated the presenting

symptoms, aneurysm characteristics (type, location, dome and neck sizes, and the presence of an intrasaccular thrombus), the periprocedural events, treatment-related morbidity and mortality, and early clinical and radiological outcomes after Pipeline implantation. Treatment-related morbidity was defined as any neurological deterioration unrelated to preexisting cranial nerve signs due to the aneurysm's mass effect. Clinical outcome was evaluated according to the modified Rankin scale score (mRS) where mRS 0 indicates no symptoms and mRS 6 indicates death. The aneurysm's occlusion at follow-up vascular imaging (catheter angiography or CT angiography) was categorized as complete or near-complete occlusion (aneurysm occlusion > 90%), decreased sac size (30%) < aneurysm occlusion < 90%), or no change (aneurysm occlusion < 30%). In addition, the change in the size of the treated aneurysms, including the thrombosed

Table 1. The Characteristics of Patients and Aneurysms

Number of patients (aneurysms)	45 (47)	
Age	58 years (35 - 80 years)	
Male: Female	10:35	
Presentation (n=45)		
Incidental	13 (28.9%)	
Cranial nerve palsy $\pm$ headache	18 (40.0%)	
TIA/stroke $\pm$ headache	4 (8.9%)	
Chronic headache	6 (13.3%)	
Recurrent aneurysm	2 (4.4%)*	
Stem compression	1 (2.2%)	
Seizure	1 (2.2%)	
Aneurysm location (n=47)		
Internal carotid artery, cavernous se	egment 25 (53.2%)	
Internal carotid artery, intradural segment 11 (23.4%)		
Vertebrobasilar artery trunk	8 (14.9%)	
Middle cerebral artery	3 (6.4%)	
Aneurysm shape (n=47)		
Saccular	37 (78.7%)	
Fusiform	10 (21.3%)	
Sac size, mean $\pm$ SD	$20.8~\pm 6.1~\text{mm}$	
Neck size, mean $\pm SD$	11.9 $\pm$ 4.7 mm	
Intra-aneurysmal thrombus	24 (51.1%)	

\*One aneurysm was treated with coiling and the other with clipping.

portion, was assessed in cross-sectional follow-up CT or MR images. The institutional review boards of the participating institutions approved this retrospective study and waived patient informed consent based on the study design.

## RESULTS

The characteristics of the patients and aneurysms are summarized in Table 1. In two cases of giant intradural aneurysms, several coils were inserted into the sac to more rapidly induce thrombosis. In one case, a stent graft (Jostent graft, Abbott Vascular Devices) was adjunctively used to anchor the Pipeline to the proximal portion of the parent artery because the diameter of the proximal portion was  $\geq 5.5$  mm, while the largest Pipeline has a size of 5 mm.

The device-related events and periprocedural complications are summarized in Table 2. Specifically, incomplete expansion of Pipeline was detected in 13 cases, of which 11 eventually required balloon angioplasty for full expansion of the Pipeline. In-stent thrombosis occurred in two cases, which caused side branch occlusion but completely resolved with intraarterial Glycoprotein IIb/IIIa inhibitor (Tirofiban, 05–1.0 mg) infusion. Another case showed a sluggish flow into the MCA branch but was not treated. The patient had a subclinical infarction in the MCA territory.

Treatment-related morbidity occurred in two patients (4.4%) but without mortality. One patient had a minor embolic infarction in the MCA territory. The other patient had an anterior thalamoperforator infarction due to the retained delivery wire of Pipeline in the posterior communicating artery. Both patients had modified Rankin scale (mRS) scores of 2 after the treatment but had an improved mRS score of 0 at 1-month follow-up.

Of the 18 patients presenting with cranial nerve defects, 15 showed improvements in their presenting symptoms but three patients showed no change. In the 15 patients with improvement, presenting symptoms were initially aggravated 1–3 days posttreatment but improved over 3–8 weeks after Pipeline implantation. The only patient with evidence of brainstem compression also slowly improved in presenting symptoms over three weeks after treatment. All patients had excellent outcomes (mRS, 0 or 1) during the follow-up period with a median of six months (range, 2–30 months).

Vascular imaging follow-up with catheter or CT angiography was available in 31 aneurysms (65.9%) for a median of three months (range, 1–25 months). Vascular imaging follow-up showed complete or near-

complete occlusion in 24 patients (77.4%) and decreased sac size in seven patients (22.6%). Asymptomatic in-stent stenosis was detected in one case at the 6-month follow-up angiography, which markedly improved at the 12-month follow-up angiography (Fig. 1). Cross-sectional imaging follow-up at  $\geq$ 1 month with CT or MR was available in 35 aneurysms (74.5%) for a median of three months (range, 1–25 months). The treated aneurysms, including the thrombosed portions, disappeared in five patients (14.3%) (Fig. 2), showed a decreased size in 24 patients (68.6%), and showed no change in six patients (17.1%). In the six cases without changes in the sizes of the

Table 2. Procedural Events and Treatment-Related Morbidity

thrombosed aneurysm, the latest follow-up crosssectional images were obtained one to three months after Pipeline implantation. The vascular and crosssectional imaging results on follow-up are detailed in Table 3.

### DISCUSSION

In the treatment of cerebral aneurysms, coiling is known to have a higher recurrence rate than clipping, especially in large or giant aneurysms [1]. Although a variety of strategies have been attempted to overcome this drawback, they have failed or have shown limited

Number of Pipelines used (n=47), mean	1.2
N=1	37 (78.7%)
N=2	9 (19.1%)
N=3	1 (2.1%)
Adjunctive device (n=47)	3 (6.4%)
Coil	2 (4.3%)
Stent graft	1 (2.1%)
Ballooning required post-Pipeline	11 (23.4%)
Device-related events (n=47)	18 (38.3%)
Incomplete expansion	13 (27.6%)
Shortening-migration	5 (10.6%)
In-stent thrombosis	2 (4.3%): resolution with Glycoprotein IIb/IIIa inhibitor in both cases> no symptoms
Sluggish or occlusion of jailed branch	3 (6.4%): 2 cases were associated with in-stent thrombosis —> resolved after IIb/IIIa inhibitor in both cases —> no symptoms no treatment in1 case —> subclinical infarction
Treatment-related morbidity	2 (4.4%), mRS 2 due to ischemic stroke in both cases —> mRS 0 at 1 month in both cases
Treatment-related mortality	0

Table 3. Follow-up Imaging Outcomes after Pipeline Implantation

Follow-up vascular imaging evaluated (n=47)	29 (64.7%)
Complete or near-complete occlusion (n=22, 75.9%)	1-3 months (n=14), 6 months (n=4), 12-24 months (n=4)
Decreased sac size (n=7, 24.1%)	1-3 months (n=7)
Follow-up cross-sectional imaging evaluated (n=47)	35 (74.5%)*
Aneurysm disappearance (n=5, 14.3%)	6 month (n=4), 12-24 months (n=1)
Decreased size (n=24, 68.6%)	1-3 month (n=9), 6 months (n=11), 12-24 months (n=4)
No change (n=6, 17.1%)	1-3 month (n=6)

\*Evaluation of the change in the treated aneurysm size, including the thrombosed portion on follow-up CT or MR.

efficacy [1–3]. Furthermore, even with stent assistance, coiling is very difficult to perform and especially risky in blister-like, dissecting, or fusiform aneurysms [11–13]. The use of single or multiple overlapping stents has helped, to a certain extent, prevent recurrence and treat uncoilable aneurysms [1, 11–19]. It has also been suggested that overlapping stents could further improve aneurysm healing due to the reinforced flow-diverting effects of increasing the metal density covering the aneurysm neck [16–19].

The Pipeline, a stent-like endoluminal device with high metal density, was invented for the treatment of aneurysms by flow diversion without coiling, and has been shown to have promising results for the durable occlusion of large or giant aneurysms [4–10]. After the introduction of the Pipeline, other flow-diverting devices have been invented and applied to the treatment of aneurysms [19-22]. According to one recent metaanalysis, the complete aneurysmal occlusion rate was 76% overall and 80% for small aneurysms, 74% for large aneurysms, and 76% for giant aneurysms. The procedure-related morbidity and mortality rates were 5% and 4%, respectively. The rate of postoperative subarachnoid hemorrhage was 3% and the rate of intraparenchymal hemorrhage was 3%. The perforator infarction rate was 3%, with significantly lower odds of perforator infarction among patients with aneurysms of the anterior circulation as compared with those of the posterior circulation [23]. Although the risks of procedure-related morbidity and mortality are not negligible, the treatment of intracranial aneurysms with flow-diverters is feasible and effective with high

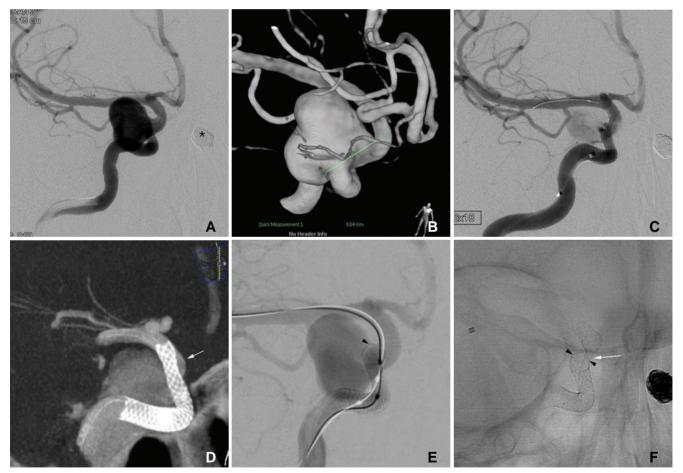

Fig. 1. A 51-year-old woman with bilateral distal internal carotid artery aneurysms.

**A**, **B**. Frontal projection and 3-D reconstruction images show a large aneurysm at the intradural para-ophthalmic segment of the right internal carotid artery. The asterisk indicates a coil-embolized aneurysm at the left distal internal carotid artery. The asterisk indicates the coil embolized aneurysm of left internal carotid artery. **C**. Angiogram after Pipeline implantation shows markedly decreased flow into the aneurysm sac. **D**. A flat-panel CT image shows incomplete expansion of the distal portion of the Pipeline resulting in poor wall apposition (arrow). **E**. After ballooning for wall apposition of the Pipeline, the distal end (arrowhead) of the pipeline was partially herniated into the aneurysm sac, resulting in alleviation of the flow diversion effect. **F**. A spot image after the second Pipeline implantation in a telescopic manner. Note the waist of the second Pipeline at the distal end (arrowhead) of the first Pipeline, which partially herniated into the sac.

Continued

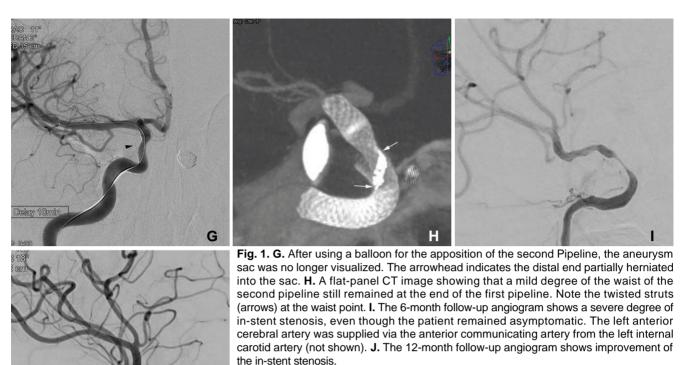

complete occlusion rates, especially considering the fact that flow-diverters have mainly been used for the treatment of aneurysms that are large/giant in size, uncoilable, or have failed prior treatment [23].

In this study, the Pipeline, the first flow diverter introduced in Korea, showed an approximately 77% complete or near-complete occlusion rate for large/giant or fusiform aneurysms in this multicenter study, although the median follow-up duration was only three months. In the study duration, there have been no cases of intracranial hemorrhage after Pipeline implantation, either related or unrelated to the treated aneurysms. The treatment-related morbidity was 4.4% (n=2, mRS, 2 in both cases), without any cases of disabling morbidity or mortality. Several factors might have affected these morbidity and mortality rates, which are lower than those reported in the literature. For one, operators could prepare for the known complications of Pipeline implantation by reading previous reports. For example, steroids were given for cases involving giant aneurysms, which have a high risk of delayed aneurysm rupture or an aggravation of the

mass effect, as previously described [9]. According to previous reports, the risk of rupture in Pipeline-treated aneurysms increases with aneurysm size [9]. In addition, antiplatelet premedication was modified according to tests for drug resistance, as recommended by the proctors. Finally, in almost all of the cases, the procedure was performed with assistance from experienced proctors. These proctors could decrease treatment-related morbidity by advising operators on how to avoid and manage device-related events. Despite these factors that may have reduced morbidity and mortality, the considerable incidence of devicerelated events is notable. The most common devicerelated event was associated with deployment difficulties, such as incomplete expansion and shorteningmigration, especially in tortuous parent arteries, which required ballooning post-Pipeline and even additional Pipeline implantations in a few cases (Fig. 1). This is likely because the Pipeline is mainly composed of a Co-Cr alloy strand that has less self-expanding force than nitinol alloy. Another explanation is that the technique for Pipeline implantation is quite different

#### Byung Moon Kim, et al.

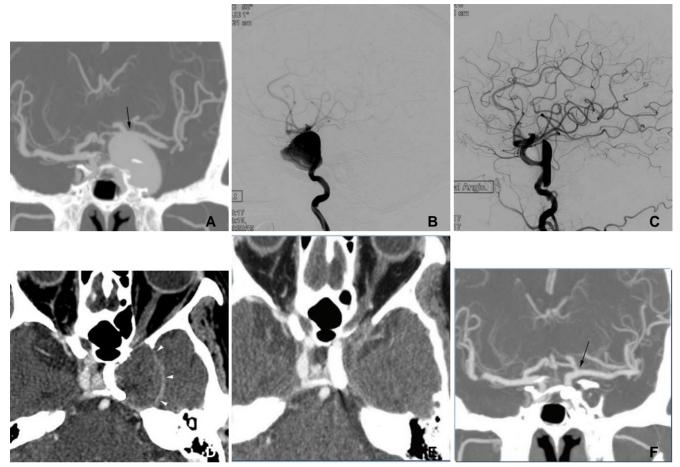

**Fig. 2.** A 67-year-old woman presenting with third and sixth cranial nerve palsies and a recently aggravated intractable headache. **A.** The coronal MIP reconstruction image of the CT angiogram shows a giant aneurysm at the left internal carotid artery, cavernous segment. Note that the left distal internal carotid and middle cerebral arteries were tented (arrow) due to mass effect from the aneurysm. **B.** A lateral projection angiogram shows a giant aneurysm at the left internal carotid, cavernous segment. **C.** Final control angiogram after the pipeline implantation shows marked flow diversion with contrast material stagnation in the aneurysm sac. **D.** A source image of the 3-month follow-up CT angiogram shows that the aneurysm was completely thrombosed. The bulging contour of the left cavernous sinus (arrowheads) remained due to the thrombosed aneurysm. **E, F.** The source (**E**) and coronal MIP reconstruction (**F**) images of the 6-month follow-up CT angiogram show that the thrombosed aneurysm disappeared and that the left internal carotid artery was patent. Note that the left distal internal carotid and middle cerebral arteries were normal-positioned without tenting (arrow).

from the technique currently used with neurovascular stents that are made by the laser-cutting of a nitinol tube. The operators tended to have little or no experience in the use of the Pipeline.

This study has several limitations. The number of included cases was relatively small. In addition, followup was not completed in all cases and the follow-up period was not long enough. We also did not compare the Pipeline with stent-assisted coiling in the treatment of large or giant aneurysms. Despite these limitations, this report was intended to offer early results from an initial multicenter experience with the Pipeline device. The results of this report can offer future users of flow diverters in Korea with helpful information for improving outcomes. Future studies on flow-diverters should focus on aneurysms that are  $\geq 10$  mm in size, ruptured blood blister-like or dissecting, recurrent, and uncoilable.

## CONCLUSIONS

In this initial multicenter experience in Korea, the Pipeline seemed to be safe and effective for large/giant or fusiform aneurysm. However, a learning period may be required to reduce device-related events, which can potentially lead to treatment-related morbidity.

#### References

1. Crobeddu E, Lanzino G, Kallmes DF, Cloft HJ. Review of 2

#### Pipeline Embolization Device for Large/Giant or Fusiform Aneurysms

decades of aneurysm-recurrence literature, part 1: reducing recurrence after endovascular coiling. *AJNR Am J Neuroradiol* 2013;34:266-270

- 2. White PM, Raymond J. Endovascular coiling of cerebral aneurysms using "bioactive" or coated-coil technologies: a systematic review of the literature. *AJNR Am J Neuroradiol* 2009;30:219-226
- Molyneux AJ, Cekirge S, Saatci I, Gál G. Cerebral Aneurysm Multicenter European Onyx (CAMEO) trial: results of a prospective observational study in 20 European centers. *AJNR Am J Neuroradiol* 2004;25:39-51
- 4. Kallmes DF, Ding YH, Dai D, Kadirvel R, Lewis DA, Cloft HJ. A second-generation, endoluminal, flow-disrupting device for treatment of saccular aneurysm. *AJNR Am J Neuroradiol* 2009;30:1153-1158
- 5. Lylyk P, Miranda C, Ceratto R, Ferrario A, Scrivano E, Luna HR, et al. Curative endovascular reconstruction of cerebral aneurysms with the pipeline embolization device: the Buenos Aires experience. *Neurosurgery* 2009;64:632-642
- Lubicz B, Collignon L, Raphaeli G, Pruvo JP, Bruneau M, De Witte O, et al. Flow-diverter stent for the endovascular treatment of intracranial aneurysms: a prospective study in 29 patients with 34 aneurysms. *Stroke* 2010;41:2247-2253
- 7. Yu SC, Kwok CK, Cheng PW, Chan KY, Lau SS, Lui WM, et al. Intracranial aneurysms: midterm outcome of pipeline embolization device--a prospective study in 143 patients with 178 aneurysms. *Radiology* 2012;265:893-901
- 8. Becske T, Kallmes DF, Saatci I, McDougall CG, Szikora I, Lanzino G, et al. Pipeline for uncoilable or failed aneurysms: results from a multicenter clinical trial. *Radiology* 2013;267:858-868
- Saatci I, Yavuz K, Ozer C, Geyik S, Cekirge HS. Treatment of intracranial aneurysms using the pipeline flow-diverter device: a single-center experience with long-term follow-up results. *AJNR Am J Neuroradiol* 2012;33:1436-1446
- 10. Chiu AH, Cheung AK, Wenderoth JD, De Villiers L, Rice H, Phatouros CC, et al. Long-term follow-up results following elective treatment of unruptured intracranial aneurysms with the pipeline embolization device. *AJNR Am J Neuroradiol* 2015 May [Epub ahead of print]
- Lee BH, Kim BM, Park MS, Park SI, Chung EC, Suh SH, et al. Reconstructive endovascular treatment of ruptured blood blisterlike aneurysms of the internal carotid artery. *J Neurosurg* 2009;110:431-436
- 12. Suh SH, Kim BM, Park SI, Kim DI, Shin YS, Kim EJ, et al. Stent-

assisted coil embolization followed by a stent-within-a-stent technique for ruptured dissecting aneurysms of the intracranial vertebrobasilar artery. *J Neurosurg* 2009;111:48-52

- Jeon P, Kim BM, Kim DI, Park SI, Kim KH, Kim DJ, et al. Reconstructive endovascular treatment of fusiform or ultrawideneck circumferential aneurysms with multiple overlatpping enterprise stents and coiling. *AJNR Am J Neuroradiol* 2012;33: 965-971
- 14. Piotin M, Blanc R, Sepelle L, Mounayer C, Piantino R, Schmidt PJ, et al. Stent-assisted coiling of intracranial aneurysms: clinical and angiographic results in 216 consecutive patients. *Stroke* 2010;41:110-115
- Chalouhi N, Jabbour P, Singhal S, Drueding R, Starke RM, Dalyai RT, et al. Stent-assisted coiling of intracranial aneurysms: predictors of complications, recanalization, and outcome in 508 cases. *Stroke* 2013;44:1348-1353
- 16. Kim BM, Kim DJ, Kim DI. Stent application for the treatment of cerebral aneurysms. *Neurointervention* 2011;6:53-70
- 17. Park SI, Kim BM, Kim DI, Shin YS, Suh SH, Chung EC, et al. Clinical and angiographic follow-up of stent-only therapy for acute intracranial vertebrobasilar dissecting aneurysms. *AJNR Am J Neuroradiol* 2009;30:1351-1356
- Kim BM, Shin YS, Kim SH, Suh SH, Ihn YK, Kim DI, et al. Incidence and risk factors of recurrence after endovascular treatment of intracranial veretebrobasilar dissecting aneurysms. *Stroke* 2011;42:2425-2430
- Lim YC, Kim BM, Suh SH, Jeon P, Kim SH, Ihn YK, et al. Reconsctructive treatment of ruptured blood blister-like aneurysms with stent and coil. *Neurosurgery* 2013;73:480-488
- 20. Tahtinen OI, Manninen HI, Vanninen RL, Seppanen J, Niskakangas T, Rinne J, et al. The silk flow-diverting stent in the endovascular treatment of complex intracranial aneurysms: technical aspects and midterm results in 24 consecutive patients. *Neurosurgery* 2012;70:617-623
- 21. De Vries J, Boogaarts J, Van Norden A, Wakhloo AK. New generation of Low Diverter (surpass) for unruptured intracranial aneurysms: a prospective single-center study in 37 patients. *Stroke* 2013;44:1567-1577
- 22. Möhlenbruch MA, Herweh C, Jestaedt L, Stampfl S, Schönenberger S, Ringleb PA, et al. The FRED flow-diverter stent for intracranial aneurysms: clinical study to assess safety and efficacy. *AJNR Am J Neuroradiol* 2015;36:1155-1161
- 23. Brinjikji W, Murad MH, Lanzino G, Cloft HJ, Kallmes DF. Endovascular treatment of intracranial aneurysms with flow diverters: a meta-analysis. *Stroke* 2013;44:442-447