

Research

Open Access

Lymphangiosis carcinomatosa in squamous cell carcinomas of larynx and hypopharynx – value of conventional evaluation and additional immunohistochemical staining of D2-40

Hans-Ullrich Völker*¹, Matthias Scheich², Isabell Nowack²,
Alexandra Metzger¹, Imme Haubitz¹, Bernhard Puppe¹, Rudolf Hagen²,
Hans-Konrad Müller-Hermelink¹ and Christiane Völter²

Address: ¹Institute of Pathology, University of Würzburg, Germany and ²Dept. of Otorhinolaryngology, University of Würzburg, Germany

Email: Hans-Ullrich Völker* - ullrich.voelker@mail.uni-wuerzburg.de; Matthias Scheich - matthias.scheich@gmx.de;
Isabell Nowack - i.nowack@web.de; Alexandra Metzger - alexandra.metzger@gmx.de; Imme Haubitz - imme.haubitz@gmx.de;
Bernhard Puppe - bernhard.puppe@uni-wuerzburg.de; Rudolf Hagen - rudolf.hagen@uni-wuerzburg.de; Hans-Konrad Müller-Hermelink - path062@uni-wuerzburg.de; Christiane Völter - Voelter_C@klinik.uni-wuerzburg.de

* Corresponding author

Published: 4 March 2009

Received: 12 November 2008

World Journal of Surgical Oncology 2009, 7:25 doi:10.1186/1477-7819-7-25

Accepted: 4 March 2009

This article is available from: <http://www.wjso.com/content/7/1/25>

© 2009 Völker et al; licensee BioMed Central Ltd.

This is an Open Access article distributed under the terms of the Creative Commons Attribution License (<http://creativecommons.org/licenses/by/2.0>), which permits unrestricted use, distribution, and reproduction in any medium, provided the original work is properly cited.

Abstract

Background: Recent studies revealed a predictive value of lymphatic vessel invasion (LI) for the nodal metastasizing and poor prognosis in malignant tumors at different sites. The monoclonal antibody D2-40 (podoplanin) stains specifically endothelial cells of lymphatic vessels and improves the search for LI. However, the importance of this immunohistochemical staining was not investigated in squamous cell carcinomas (SCC) of larynx and hypopharynx.

Aim: This study was performed to compare the diagnostic potential of conventional and immunohistochemical determination of LI in SCC of larynx and hypopharynx with special respect to the predictive value for nodal metastasizing and prognosis.

Methods: 119 SCCs of the larynx (n = 70) respectively hypopharynx (n = 49) were investigated. The lymphatic vessel invasion was assessed by conventional method (HE stain) and immunohistochemical staining with an antibody against D2-40 (DAKO, Germany). Immunohistochemistry was performed in accordance with manufacturer's protocol. LI was searched microscopically in a standardized magnification (×200) in serial sections of tumor samples (1 section per cm tumor diameter).

Results: The immunohistochemical investigation did not show significant advantages for the prediction of regional nodal metastases. Despite a low sensitivity (< 50%) in both methods, the specificity can reach 80%. The negative predictive value in both methods seems acceptable (up to 80%), whereas the positive predictive value is not higher than 64%. Cases with LI detected either conventionally or immunohistochemically did not show a significant shorter survival than cases with L0. However, a non-significant shorter survival was found. Only in SCC of hypopharynx, a combination of both methods revealed patients with a significant worse prognosis.

Conclusion: The status of lymphatic vessel invasion should be documented in standardized tumor reports. A benefit of an additional immunohistochemical investigation was not found, for the daily routine HE-stain seems sufficient.

Background

Squamous cell carcinomas (SCC) are the most common malignant tumors of the larynx and hypopharynx. The tumor morphology does not differ at both sites, but a different behavior in nodal metastasizing is well known. Whereas glottic laryngeal SCC metastasize late and in a lower number, SCC of hypopharynx may develop metastases early in the course of disease. Own investigations revealed metastases in up to 41% of a series of glottic SCC and up to 92% of carcinomas of hypopharynx (tumor stages > pT1) [1]. Apart from statistical considerations, tumors at both sites can either metastasize in an early stage or be free of metastases even in advanced stages.

The extent of surgery regarding the neck dissection (ND) depends on the clinical stage of nodal involvement. A problem are occult nodal metastases or micrometastases. Up to 30% of cN0 cases show metastases in histological investigations [2].

A better prediction of metastatic potential could influence therapeutical approaches – in cases with low risk extended surgery with (complete) neck dissection could be avoided and replaced e.g. by local clinical controls [3].

Some efforts have been undertaken for finding predictive parameters, up to now without substantive success [1]. In particular parameters obtainable in the routine histomorphological investigation seem attractive. One point of interest is the importance of lymphatic vessel invasion (L1 according with the TNM classification of UICC). From a mechanistical point of view, it could be an important condition for development of nodal metastases. A higher degree of lymphangiogenesis and lymphatic vessel density is associated with increasing frequency of nodal metastases [4-7]. But the lymphatic vessel density is difficult to graduate in the daily work, whereas the assessment of lymphatic vessel invasion is more easy. However, most of recently published studies have not found a significant correlation of conventional determination of L1 in HE-stain (hematoxylin-eosin) with nodal metastasizing. Currently, for some malignant tumors (e.g. breast carcinoma, carcinoma of uterine cervix, or esophageal carcinoma) a significant relation between L1 and N+ was reported using immunohistochemical methods for the assessment of L1 [8-10].

The monoclonal antibody D2-40 (podoplanin) recognizes a fixation-resistant O-linked sialoglycoprotein epitope on lymphatic endothelium. Endothelial cells of blood vessels remain negative in this staining [11,12]. To our knowledge, no study is published, which investigated the value of an additional immunohistochemical analysis looking for lymphatic vessel invasion in SCC of the larynx or hypopharynx.

Therefore, we performed this study to evaluate the diagnostic value of immunohistochemistry in the assessment of lymphatic vessel invasion in SCC of larynx and hypopharynx with special respect to predict the risk of nodal metastases and individual prognosis.

Materials and methods

119 cases (between 1996 up to 2002, follow up at least 5 years) with 70 SCC of glottic larynx and 49 SCC of hypopharynx were determined. Complete clinical data of all patients were available. Table 1 shows the distribution of cases and main clinical characteristics, Figure 1 indicates the distribution of cases in several tumor stages accordingly to TNM classification for malignant tumors of UICC. All patients included in this study were treated by complete laryngectomy with ND, with exception of laryngeal pT1 tumors, in which metastasizing was excluded by clinical investigations (e.g. ultrasound). The latter were treated by local tumor excision (hemilaryngectomy). Apart from these cases, all others received a postoperative radiotherapy.

Only cases with well preserved tumor specimen (no autolysis, well formalin-fixed, no mechanical or thermal alterations) were included. One tumor sample per cm tumor diameter was investigated.

For standard staining and immunohistochemistry serially prepared sections were examined. In large tumors, especially areas of the lateral and deep tumor borders (front of invasion) were investigated.

The histomorphological diagnoses of SCC and its grading was reevaluated by an experienced pathologist. The resected lymph nodes were also reevaluated.

Immunohistochemistry was performed in a standard procedure of daily routine. Briefly, sections (2–5 µm) for immunohistochemistry were air-dried overnight (at least 12 hours), dewaxed, rehydrated in descending concentrations of ethanol before being heated for antigen unmasking in 10 mM citric acid (pH 5.5) for five minutes. After rinsing with distilled water, slides were washed in phosphate buffered saline (PBS). For staining, the ADVANCE kit (DAKO, Germany) was used in accordance to the manufacturer's protocol. The antibody for D2-40 (clone D2-40, DAKO, Germany) was used in a dilution of 1:800.

All slides were determined microscopically with standardized magnification (×200). Only undoubted lymphatic vessel invasion was assessed positive (L1) in conventional (HE) stain. This means, L1 was diagnosed in cases with tumor embolism in morphologically clear lymphatic vessels with identifiable endothels and thin vessel wall, an example is given in Figure 2a. For immunohistochemical

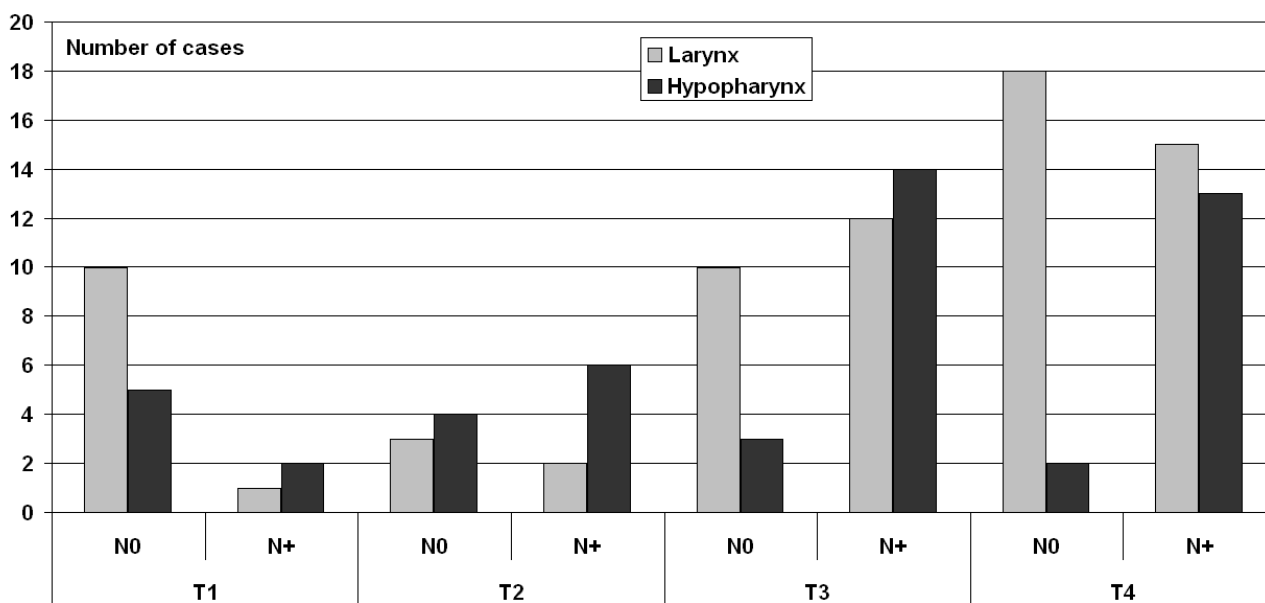

Figure 1
Distribution of cases in different tumor stages.

analysis of L1, all samples contained an internal positive control of staining in tumor-free lymphatic vessels (Figure 2b). Tumor thrombembolism in vessels with stained endothelium in immunoperoxidase was the criterion for L1 in immunohistochemical analysis (Figure 2c, d). The number or location of invaded vessels was not respected, because the biological value of differences between one or more invaded vessels remains unclear and a cut-off is not definable. The different density of lymphatic vessels in larynx and hypopharynx was not considered, but cases without peritumorous lymphatic vessels were excluded before

starting the study. Definite invading of non-lymphatic vessels (tumorembolism with fibrinous reaction, broad muscular wall of the vessel, or negativity in immunoperoxidase (Figure 2d, e)) were excluded.

For survival analysis, the overall survival was considered. The disease-free survival was not respected. Only synchronous nodal metastases at time of primary diagnosis were included as N+. Distant metastases (e.g. lung, liver) out of regional lymph nodes were not considered, because their

Table 1: Main characteristics of cases included in the study.

	Larynx n = 70	Hypopharynx n = 49
Median Age [Years]	62.2 (45–85)	57.2 (38–75)*
Male:Female	66:4	43:6
Median tumor size [cm]	2.5 (0.6–5.2)	3.4 (1.0–6.5)*
Grading (G1/G2/G3)	5/43/22	1/25/23
Median number of investigated lymph nodes	30.4 (4–76)	31.5 (5–82)
N0/N+	30/40 (43% N+)	35/14 (71% N+)*
Median number of nodal metastases in N+	2 (1–25)	3 (1–17)

* P < 0.05

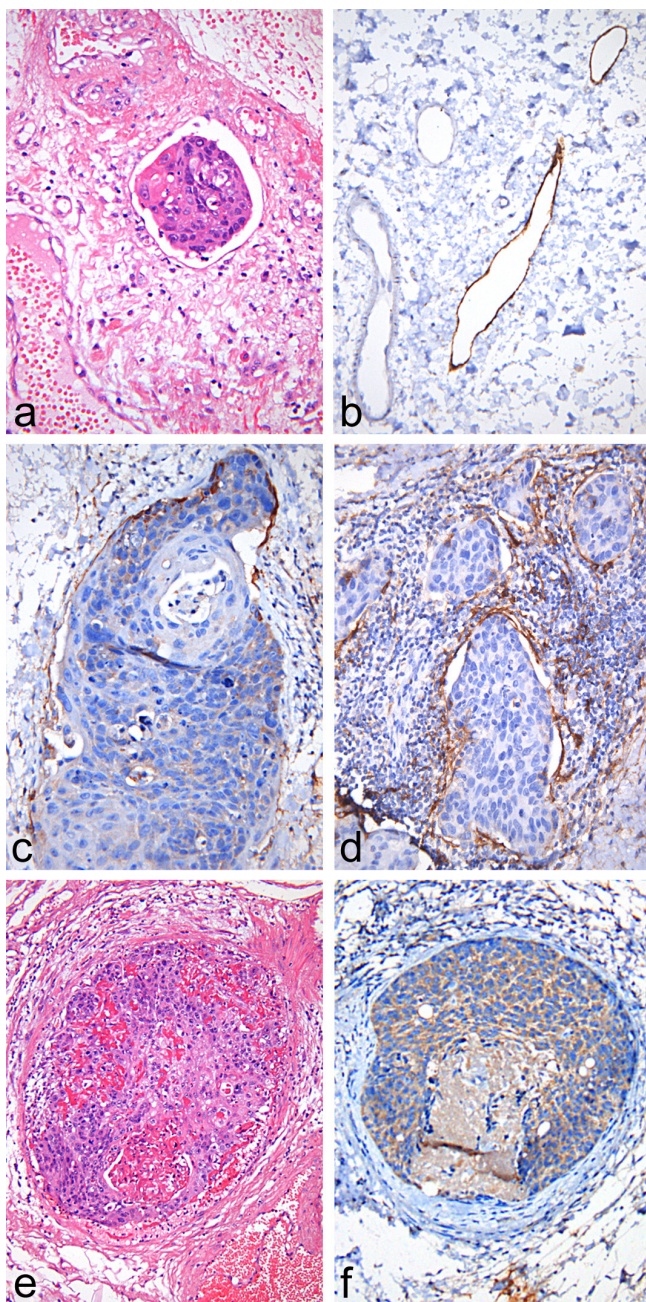

Figure 2
a) Lymphangiosis carcinomatosa in conventional staining (HE ×400); b) Specific reaction in lymphatic vessel endothelium (right) and no reaction in a blood capillary (left) (D2-40 ×400); c) and d) Different types of lymphatic vessel invasion: in c) single larger vessel, in d) some small vessels surrounded by inflammatory response (D2-40 ×400); e) tumor thrombembolism in a blood vessel (note: erythrocytes) (HE ×400) – f) negative for D2-40 (D2-40 ×400).

appearance is rather a result of invasion of blood vessels than lymphatic vessels.

L-status L0/L1 (with both methods) was correlated with nodal involvement, stage and size of the tumor, and survival. Sensitivity and specificity were calculated. Data were processed by Microsoft Excel and SPSS for descriptive statistical values, Student's t-test, Chi-square test, U-test by Mann-Whitney, or log rank test. Data were analyzed for both separated groups (larynx, hypopharynx) and overall.

Results

Tumor size ($P < 0.001$), tumor stage T (larynx $P < 0.001$; hypopharynx $P < 0.05$), and grading G (larynx $P < 0.001$; hypopharynx $P < 0.05$) were significant higher in metastasized SCC at both anatomic sites.

Overall ($n = 119$), 37.8% of tumors showed L1 within the conventional assessment, and 35.3% using the immunohistochemical method. 50.4% showed L1 either conventionally or immunohistochemically. In 32.7% a discrepancy regarding L1 status was found between both methods, 26.3% of L1 cases in immunohistochemistry were conventionally negative (L0). The reliability for non-conformance was kappa = 0.27.

The results in the different groups are indicated in table 2. The sensitivity and specificity of L1 regarding the predictive value of nodal metastasizing was low (Figure 3).

The correlation of L1 and nodal involvement revealed a significant better correlation between L1 (conventionally or immunohistochemically) with N+ in cases with more than one nodal metastasis ($P < 0.05$). The other results are given in table 3.

In survival analysis, parameters apart from L-status showed a significant shorter survival with increasing tumor stage T ($P = 0.038$) and N+ ($P = 0.0048$, also significant in multivariate analysis). The L-status (L0/L1) did not influence the survival significantly, even though a lymphatic vessel invasion was accompanied by a shorter survival (figure 4). However, the results were better for hypopharyngeal SCC, the combination of both methods showed significant differences between L0 and L1 ($P = 0.049$, log rank test), independent of nodal status.

Discussion

This study was performed to assess the predictive value for nodal metastasizing of lymphatic vessel invasion (L1) using the conventional and immunohistochemical method in squamous cell carcinomas (SCC) of larynx and hypopharynx. The used antibody D2-40 (podoplanin) recognizes specifically endothelium of lymphatic vessels, whereas blood vessels remain negative [12,13].

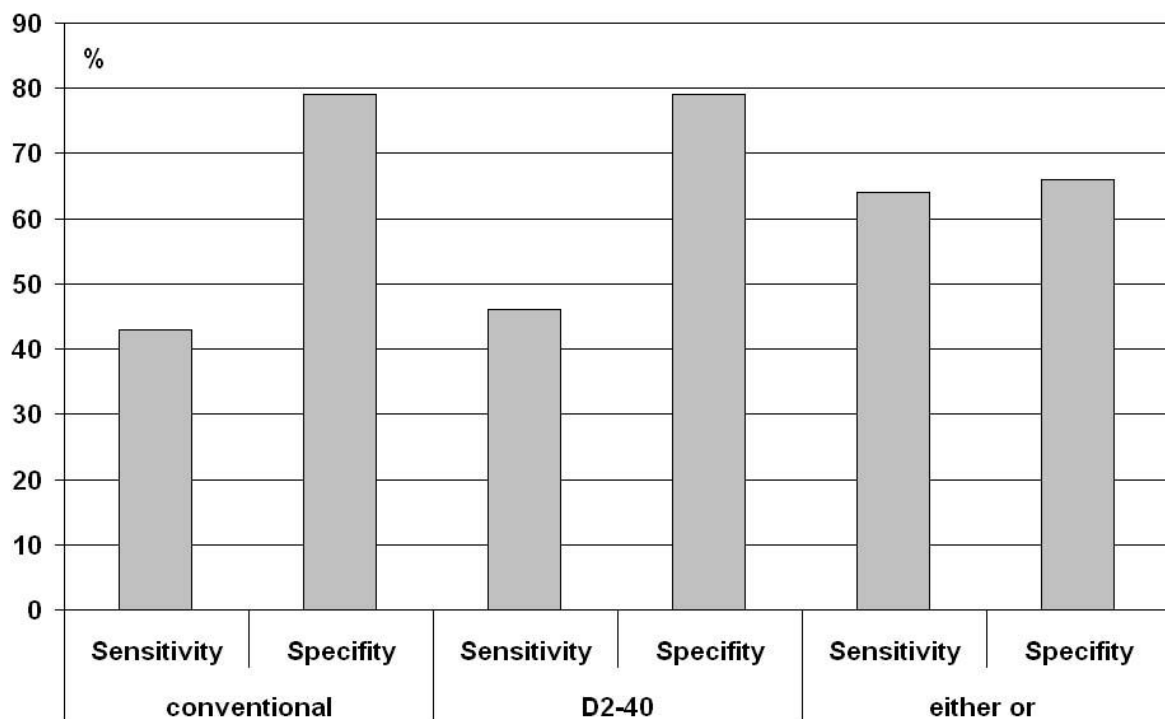

Figure 3
Sensitivity and specificity of the different methods for evaluation of lymphatic vessel invasion concerning the status of nodal metastasizing.

With the background of unknown individual potential for metastasizing, this study confirmed data of conventional assessment of L1, which argues against a significant predictive value of this investigation [1]. However, apart from metastases greater than 2 mm, micrometastases are possible. Different authors have described a prognostic impact of detecting micrometastases [14]. We did not search for micrometastasis < 1 mm with immunohistochemical methods (e.g. Pan-Keratin AE1/3) in this study, but small metastases with 1–2 mm were found in single cases and staged as N+. Nevertheless, the importance of L1 for the development of micrometastasis < 1 mm should be evaluated in further studies.

The negative predictive value reached up to 80%, whereas a positive prediction is not possible. The reason is the discrepancy between the development of lymphatic vessel invasion in nodal negative cases, which may develop the metastases later in the course of disease.

The decision between lymphatic and blood vessel invasion shows a high interobserver variability, because the morphological discrimination between small lymphatic and blood vessels is difficult. The question was, whether the immunohistochemical detection of lymphatic vessels can improve the predictive value of this investigation. However, the specificity and sensitivity was not better with support of immunohistochemical staining. This results did not confirm the reported advantages of D2-40 staining in other tumors [8,15,16]. Another item is the importance of lymphatic vessel density [4,5,7,17], whose investigation was not the aim of this study. Some authors found a higher potential for metastasizing in tumors with increased density of lymphatic vessels, however, the measurement of vessel density does not seem practicable in the daily routine.

The immunohistochemical investigation seems at first appearance a convenient and reliable method. Some cases negative in conventional investigation showed L1 in immunohistochemistry. However, several cases positive

Table 2: Results of assessment of L-status conventionally and immunohistochemically in both groups.

		Larynx (n = 70)		Hypopharynx (n = 49)		P (Chi-square)
		n	%	n	%	
conventional	negative	51	72.86%	29	59.18%	0.12
	positive	19	27.14%	20	40.82%	
D2-40	negative	45	64.29%	32	65.31%	0.91
	positive	25	35.71%	17	34.69%	
either or	negative	36	51.43%	23	46.94%	0.63
	positive	34	48.57%	26	53.06%	
discrepancy	no	46	65.71%	34	69.39%	0.67
	yes	24	34.29%	15	30.61%	
D2-40	positive in conventionally L0	15	21.43%	6	12.24%	0.19

for L1 conventionally became negative in immunohistochemistry. One reason could be the fragile endothelial layer in lymphatic vessels, which can be destroyed by thrombembolism of tumor cells. The presence of the endothelium is needed for the success of this analysis. Another reason is, that the conventional assessment cannot distinguish between lymphatic and blood vessels (apart from cases with typical pictures of blood vessel invasion, e.g. embolism with degenerated erythrocytes and fibrin precipitation). In these cases, a positive result of L1 could be false positive and the correct classification would be V1 (venous invasion). With regard of this point, the immunohistochemical assessment has some advantages,

however, they are not important for the predictive potential of this investigation.

Our investigations were not suitable to explain, why laryngeal carcinomas show a lower potential for nodal metastasizing (including advanced tumor stages) than hypopharyngeal SCC.

Conclusion – clinical applicability

It seems not possible to predict the nodal metastasizing of laryngeal or hypopharyngeal SCCs with the status of lymphatic vessel invasion. The immunohistochemical detection is not helpful in the daily routine. Nodal metastasizing was not found in 33% of tumors showing L1 defined from the results of either methods. The value is higher than that from the results of only one examination, standard or immunohistochemical staining. From these results, both methods together have little value for the prediction of N+. However, the negative predictive value is acceptable.

Recommendations regarding the necessity of neck dissection (ND) in cN0 cases are difficult, however, in borderline cases the (modified) ND should be performed in tumors with L1. In L0 cases with no other clinical arguments for ND, the renouncement of ND flanked by regular clinical controls seems acceptable.

Despite the not-significant shorter survival of patients with L1 in comparison with patients with L0, the status of lymphatic vessel invasion (L0/L1) should mandatory be

Table 3: L-status and nodal involvement. Positive and negative predictive values.

		N0		N+		P (Chi-square)
		n	%	n	%	
conventional	L0	43	79.63%	37	56.92%	0.0077
	L1	11	20.37%	28	43.08%	
D2-40	L0	42	77.78%	35	53.85%	0.0059
	L1	12	22.22%	30	46.15%	
either or	L0	36	66.67%	23	35.38%	0.00061
	L1	18	33.33%	42	64.62%	

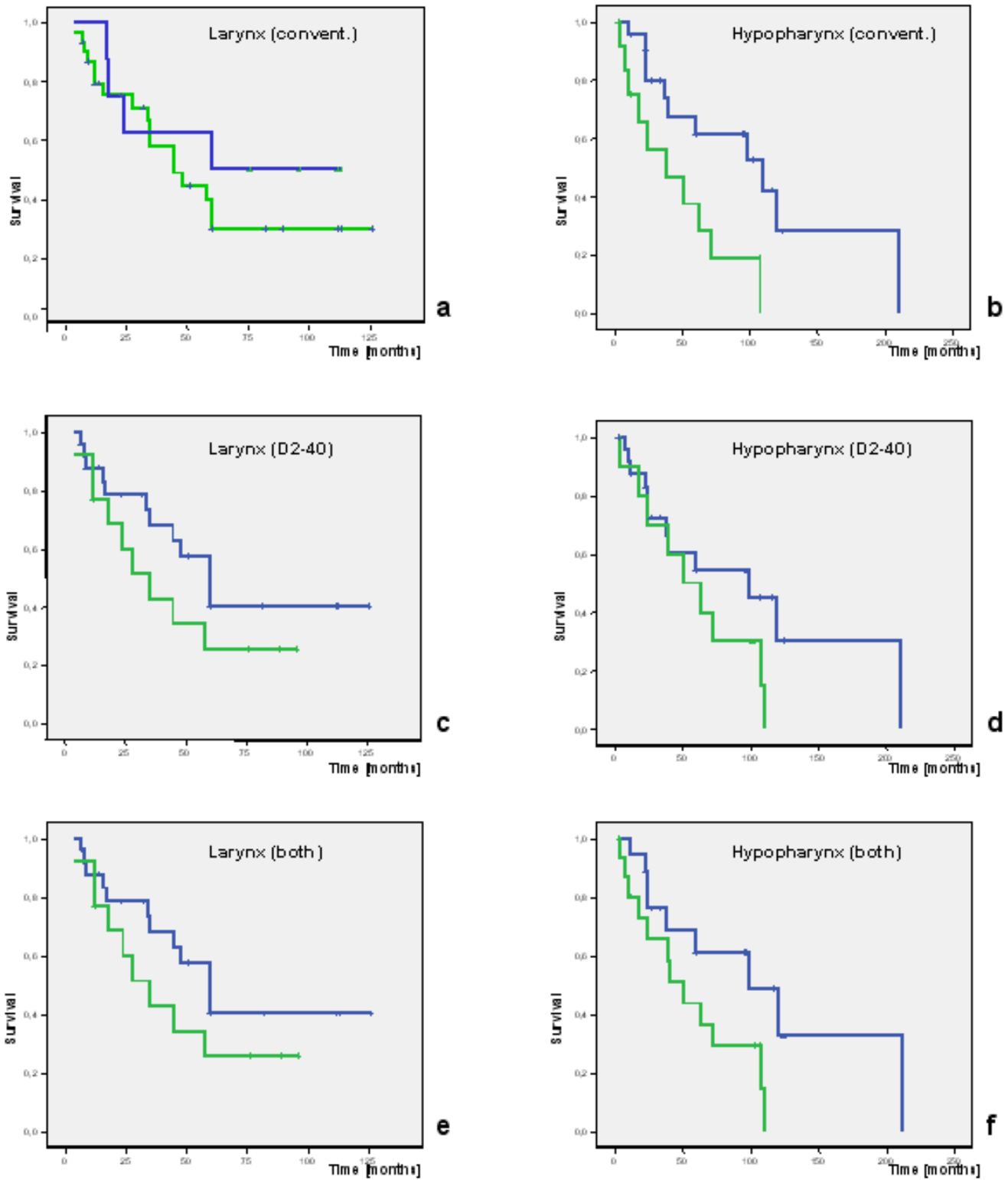

Figure 4
Survival (Kaplan-Meier) for SCC with L0 (blue) and L1 (green) for the different methods of investigation: a) + b) conventional; P = 0.4 resp. P = 0.01. c) + d) D2-40 immunohistochemistry; P = 0.3 resp. P = 0.17 e) + f) both methods together; P = 0.2 resp. P = 0.049 (log rank).

reported in histopathological diagnoses for a standardized tumor documentation.

Competing interests

The authors declare that they have no competing interests.

Authors' contributions

HUV was involved in the idea, histopathology, evaluation of staining, manuscript. IN was involved in the evaluation of staining, results. MS, RH, CV were involved in clinical data and details, discussion. IH, BP were involved in statistical evaluation, results. HKMH, AM were involved in histopathology, discussion.

Acknowledgements

We thank Petra Stempfle for excellent technical assistance, and Erwin Schmitt for his support processing the figures.

References

1. Volker HU, Scheich M, Volter C, Schmidt M, Baier G: **[Predictors of nodal metastasizing in laryngeal squamous cell carcinomas as decision support for neck dissection: comprehensive analysis of literature.]**. *Laryngorhinootologie* 2008, **87**:392-398.
2. Buckley JG, MacLennan K: **Cervical node metastases in laryngeal and hypopharyngeal cancer: a prospective analysis of prevalence and distribution.** *Head Neck* 2000, **22**:380-385.
3. Hagen R: **[Laryngeal cancer treatment concept in metastases]**. *Hno* 1997, **45**:512-518.
4. Franchi A, Gallo O, Massi D, Baroni G, Santucci M: **Tumor lymphangiogenesis in head and neck squamous cell carcinoma: a morphometric study with clinical correlations.** *Cancer* 2004, **101**:973-978.
5. Audet N, Beasley NJ, MacMillan C, Jackson DG, Gullane PJ, Kamel-Reid S: **Lymphatic vessel density, nodal metastases, and prognosis in patients with head and neck cancer.** *Arch Otolaryngol Head Neck Surg* 2005, **131**:1065-1070.
6. Miyahara M, Tanuma J, Sugihara K, Semba I: **Tumor lymphangiogenesis correlates with lymph node metastasis and clinicopathologic parameters in oral squamous cell carcinoma.** *Cancer* 2007, **110**:1287-1294.
7. Longatto Filho A, Oliveira TG, Pinheiro C, de Carvalho MB, Curioni OA, Mercante AM, Schmitt FC, Gattas GJ: **How useful is the assessment of lymphatic vascular density in oral carcinoma prognosis?** *World J Surg Oncol* 2007, **5**:140.
8. Tomita N, Matsumoto T, Hayashi T, Arakawa A, Sonoue H, Kajiyama Y, Tsurumaru M: **Lymphatic invasion according to D2-40 immunostaining is a strong predictor of nodal metastasis in superficial squamous cell carcinoma of the esophagus: algorithm for risk of nodal metastasis based on lymphatic invasion.** *Pathol Int* 2008, **58**:282-287.
9. Laser J, Cangiarella J, Singh B, Melamed J, Chiriboga L, Yee H, Darvishian F: **Invasive lobular carcinoma of the breast: role of endothelial lymphatic marker D2-40.** *Ann Clin Lab Sci* 2008, **38**:99-104.
10. Urabe A, Matsumoto T, Kimura M, Sonoue H, Kinoshita K: **Grading system of lymphatic invasion according to D2-40 immunostaining is useful for the prediction of nodal metastasis in squamous cell carcinoma of the uterine cervix.** *Histopathology* 2006, **49**:493-497.
11. Evangelou E, Kyzas PA, Trikalinos TA: **Comparison of the diagnostic accuracy of lymphatic endothelium markers: Bayesian approach.** *Mod Pathol* 2005, **18**:1490-1497.
12. Kahn HJ, Marks A: **A new monoclonal antibody, D2-40, for detection of lymphatic invasion in primary tumors.** *Lab Invest* 2002, **82**:1255-1257.
13. Kahn HJ, Bailey D, Marks A: **Monoclonal antibody D2-40, a new marker of lymphatic endothelium, reacts with Kaposi's sarcoma and a subset of angiosarcomas.** *Mod Pathol* 2002, **15**:434-440.
14. Devaney KO, Rinaldo A, Ferlito A: **Micrometastases in cervical lymph nodes from patients with squamous carcinoma of the head and neck: should they be actively sought? Maybe.** *Am J Otolaryngol* 2007, **28**:271-274.
15. Arnaout-Alkarain A, Kahn HJ, Narod SA, Sun PA, Marks AN: **Significance of lymph vessel invasion identified by the endothelial lymphatic marker D2-40 in node negative breast cancer.** *Mod Pathol* 2007, **20**:183-191.
16. Niakosari F, Kahn HJ, McCreedy D, Ghazarian D, Rotstein LE, Marks A, Kiss A, From L: **Lymphatic invasion identified by monoclonal antibody D2-40, younger age, and ulceration: predictors of sentinel lymph node involvement in primary cutaneous melanoma.** *Arch Dermatol* 2008, **144**:462-467.
17. Krecicki T, Dus D, Kozlak J, Tarnawski W, Jelen M, Zaleska-Krecicka M, Szkudlarek T: **Quantitative evaluation of angiogenesis in laryngeal cancer by digital image measurement of the vessel density.** *Auris Nasus Larynx* 2002, **29**:271-276.

Publish with **BioMed Central** and every scientist can read your work free of charge

"BioMed Central will be the most significant development for disseminating the results of biomedical research in our lifetime."

Sir Paul Nurse, Cancer Research UK

Your research papers will be:

- available free of charge to the entire biomedical community
- peer reviewed and published immediately upon acceptance
- cited in PubMed and archived on PubMed Central
- yours — you keep the copyright

Submit your manuscript here:
http://www.biomedcentral.com/info/publishing_adv.asp

