

British Journal of Cancer (2013) 109, 387–394 | doi: 10.1038/bjc.2013.355

Keywords: colorectal neoplasms; neoplasm metastasis; FOXO3 protein; tissue microarray analysis

FOXO3 expression during colorectal cancer progression: biomarker potential reflects a tumour suppressor role

M D Bullock^{*,1,3}, A Bruce^{1,3}, R Sreekumar¹, N Curtis¹, T Cheung¹, I Reading², J N Primrose¹, C Ottensmeier¹, G K Packham¹, G Thomas¹ and A H Mirnezami¹

¹Cancer Research UK Centre, University of Southampton, Somers Cancer Sciences Building, Southampton General Hospital, University Hospital Southampton, Tremona Road, Southampton SO16 6YD, UK and ²NIHR Research Design Service, University Hospital Southampton, Tremona Road, Southampton SO16 6YD, UK

Background: In previous studies, the Forkhead/winged-helix-box-class-O3 (FOXO3) transcription factor has displayed both tumour suppressive and metastasis-promoting properties. To clarify its role in human colorectal cancer (CRC) progression, we examined *in vivo* FOXO3 expression at key points of the metastatic cascade.

Methods: Formalin-fixed paraffin-embedded resection specimens from normal colon, adenomas, primary CRC specimens of different pathological stage and CRC specimens with matched liver metastases were used to generate three separate custom-designed tissue microarray (TMA) representations of metastatic progression. Triplicate cores, immunostained for FOXO3 were scored semiquantitatively by two investigators.

Results: The FOXO3 expression is significantly reduced in CRC specimens compared with normal tissue, and progressive FOXO3 downregulation is associated with advancing pathological stage. In addition, recurrent stage I/II primary tumours show a significantly lower FOXO3 expression compared with stage-matched non-recurrent tumours. When stratified according to high and low FOXO3 expression, mean disease-free survival in the low-expressing group was 28 months (95% CI 15.8–50.6) compared with 64 months (95% CI 52.9–75.4) in the high-expressing group.

Conclusion: We have demonstrated an association between low FOXO3 expression and CRC progression *in vivo* using purposedesigned TMAs. Forkhead/winged-helix-box-class-O3 may represent a novel biomarker of nodal and distant disease spread with clinical utility in CRC.

Forkhead box (FOX) proteins are an evolutionarily conserved family of transcription factors characterised by the presence of 'Forkhead-box' DNA-binding domains. In cancer, the FOXO subfamily controls diverse genetic pathways and are considered tumour suppressor genes, as combined somatic deletion in mice of individual subfamily members, FOXO1, FOXO3 and FOXO4 initiates a progressive cancer-prone condition characterised by thymic lymphoma and haemangioma development (Myatt and Lam, 2007; Paik *et al*, 2007). However, recent data suggest that in the context of high nuclear β -catenin expression, FOXO3 may also

have a pro-metastatic role promoting tumour progression in colorectal cancer (CRC) through co-regulation of metastasis relevant genes (Tenbaum *et al*, 2012).

Nevertheless, *in vitro* the tumour suppressive actions of the FOXO family are well described: FOXO3 regulates tumour suppressor genes involved in apoptosis (Brunet *et al*, 1999; Dijkers *et al*, 2000a; Modur *et al*, 2002), DNA damage repair (Tran *et al*, 2002), cell cycle regulation (Medema *et al*, 2000; Dijkers *et al*, 2000b; Stahl *et al*, 2002) and protection from oxidative stress (Nemoto and Finkel, 2002). Phosphorylation by

Received 18 February 2013; revised 17 March 2013; accepted 22 March 2013; published online 4 July 2013

© 2013 Cancer Research UK. All rights reserved 0007 – 0920/13

^{*}Correspondence: Dr MD Bullock; E-mail: m.bullock@soton.ac.uk ³These authors contributed equally to this work.

AKT inhibits FOXO transcriptional functions contributing to cell survival, proliferation and growth, and aberrant activation of the AKT/PI3K pathway of which FOXO3 is an important component drives colorectal pathogenesis (Sasaki *et al*, 2000; Itoh *et al*, 2002; Khaleghpour *et al*, 2004).

However, FOXO3 expression *in vivo* is less well characterised and as a consequence, the clinical significance of FOXO proteins during CRC progression remains unclear.

To address this issue, we developed three distinct customdesigned TMAs to allow evaluation of FOXO3 expression from several different and clinically relevant perspectives. First, to assess FOXO3 expression in different stages of CRC, we arrayed normal colorectal mucosa, adenomas, and early- and late-stage primary CRC tissue. Second, to examine the expression of FOXO3 between primary and metastatic lesions, we arrayed primary tumour tissue and matched (synchronous and metachronous) liver metastases. Third, to evaluate any potential contribution of FOXO3 as a marker of micrometastases, we arrayed early-stage (I/II) tumours with or without subsequent disease recurrence.

Our results show FOXO3 expression is reduced in CRC specimens of progressive pathological stage. Furthermore, FOXO3 expression is reduced in stage I/II (node negative) tumour specimens from patients who subsequently develop metastases compared with patients who remain metastasis free. These findings add to a body of evidence that suggests that FOXO proteins act as tumour suppressors in CRC, and that dysregulation and loss of FOXO3 is a consistent step in progression to metastasis.

MATERIALS AND METHODS

Patient cohort selection. Three TMAs were generated using formalin-fixed specimens from 164 primary tumours, 58 matched liver metastases and 10 samples of normal colonic tissue from patients who underwent resections for CRC at the Southampton General Hospital between 2004 and 2011. Only patients for whom blood, frozen and formalin-fixed tumour tissue were available alongside adequate histopathological, pre-, intra- and post-operative clinical information were used for construction of TMAs. All patients provided written informed consent and ethical approval was obtained (REC B07/H0504/125). Pathological verification of Coloproctology of Great Britain and Ireland guidelines on the management of CRC.

Tissue microarray 1 examined FOXO3 expression in advancing CRC disease stage and comprised 20 benign specimens, 20 early-stage (I/II) specimens and 20 late-stage (III/IV) specimens selected at random from an archive of 400 non-mucinous tumours. TMA2 compared all available paired primary CRC specimens and liver metastases (n = 58), and TMA3 compared patients with stage I/II CRC, with no significant histological or clinical features of biologically aggressive disease but who subsequently developed metastases within 5 years with carefully matched patients who remained metastasis free (n = 33 vs 33).

Tissue microarray construction. Haematoxylin and eosin-stained slides from each tissue block were reviewed by a senior consultant pathologist (GJT), together with pathological reports to select triplicate areas of representative adenocarcinoma in colon and liver resections, adenoma and normal colonic mucosa. Tissue microarrays were constructed using a semiautomatic array machine (ALPHELYS MiniCore 3, Plaisir, France) using a 1-mm core punch, annealed at 40 °C.

Immunohistochemical staining. Tissue microarray sections were immunostained using a primary rabbit polyclonal FOXO3 antibody (Cell Signalling Technology #9467; Danvers, MA, USA) pre-optimised by our group for use with paraffin-embedded specimens, using tonsilar tissue as a positive control. Specificity of staining was confirmed by western blotting of high- and lowexpressing tumour cell lines, as well as FOXO3 overexpression and knockdown studies. Sections were deparaffinised and rehydrated through graded alcohols. Endogenous peroxidase activity was blocked using 0.5% hydrogen peroxide in methanol for 10 min, and antigen retrieval was performed using pressure cooker treatment for 2 min in 0.01 M citrate buffer (pH 6.0) at 13 lbs pressure. Sections were first incubated with avidin and biotin solutions, blocking

non-specific antibody binding. Each step was preceded by three Tris-buffered saline (TBS) washes. Sections were incubated in culture medium for 20 min, directly followed by overnight incubation at 4 °C with FOXO3-specific rabbit polyclonal-antibody (1:100 dilution). Sections received three TBS washes before secondary DAKO-biotinylated swine anti-rabbit antibody (Glostrup, UK) (1:400 dilution) was applied for 30 min. Following further TBS washes, sections were incubated in streptavidin biotinperoxidase complexes (Vectastain ABC Vector laboratories, Burlingame, CA, USA) diluted in TBS at 1:75 concentration for 30 min. After further TBS washes and application of the staining substrate diaminobenzidinesubstrate (Biogenex, Fremont, CA, USA) for 5 min, specimens were washed and counter-stained in Harris's haematoxylin before being dehydrated through graded ethanols. Sections were cleared in Clearene (Leica Microsystems, Wetzlar, Germany) and mounted with Pertex mounting medium (Leica Microsystems) and cover slips. Positive controls and negative controls were included on each staining run.

Immunohistochemical scoring. All analyses were conducted within the three distinct TMAs. Inter-TMA comparisons were not conducted.

The FOXO3 expression in tumour epithelial cells and surrounding peri-tumoural stroma was assessed by two investigators (GJT and AHM) blinded to the clinical data and to the other investigator's score. Each core was semiquantitatively scored on a scale of 1–4 corresponding to staining intensity and percentage of cells with positive nuclear staining: (1) low/negative staining <5%

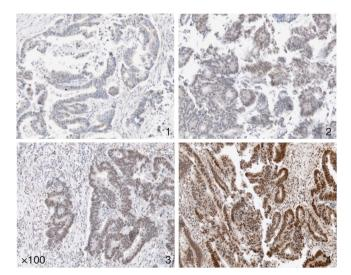

Figure 1. Immunohistochemistry for the purpose of FOXO3 quantitation. Tissue microarray sections immunostained with primary FOXO3 antibody. FOXO3 expression was measured semiquantitatively on a scale of 1–4 corresponding to staining intensity and percentage of cells with positive nuclear staining: (1) low/negative staining <5% positivity; (2) focal/patchy staining 5–25% positivity; (3) moderate staining 25–50% positivity and (4) strong staining >50% positivity.

positivity; (2) focal/patchy staining 5-25% cell positivity; (3) moderate staining 25-50% positive and (4) strong staining > 50% positivity (Figure 1). Three cores were evaluated from each tumour. Scoring was calculated from the mean of the two independently conducted readings. Concordance between readings was 90%, confirming interobserver repeatability of the scoring method. In the 10% of cases where scoring was non-concordant, a consensus score was agreed on further review.

Statistical analysis. Analysis of clinicopathological patient data was performed using a combination of independent *t*-tests, Mann–Whitney U, χ^2 - and Fisher's exact tests.

The FOXO3 expression scores were analysed using the SPSS Statistics-19 (IBM-USA, Armonk, NY, USA) software package and expressed as mean ± s.e.m. Statistical significance was assessed using independent t-tests for independent data and paired t-tests for primary colorectal and matched metastatic liver tissue.

Disease-free survival and cancer-specific survival were analysed using Kaplan-Meier survival curves with log-rank tests for significance. Recurrence was defined by positive radiological imaging (CT, MRI or PET) and/or biopsy information. Deaths from other causes were censored.

The ROC curve analysis was used to evaluate the sensitivity and specificity of FOXO3 as a prognostic tool.

The threshold level of significance was set to 0.05 for all statistical tests in this study.

RESULTS

This study addresses two important clinical questions. First, whether expression of FOXO3, a gene with potent in vitro tumour-suppressing properties, correlates in vivo with CRC phenotype, and second whether FOXO3 expression has the potential as a prognostic or even diagnostic biomarker of CRC recurrence. Tissue microarray 1 and TMA2 were designed to address the first question, and TMA3 was designed to address the second question.

A total of 164 patients with CRC who underwent colonic resection were included in this study. Clinical and histopatho lological data for these patients are summarised in Tables 1-3. Specimens containing adenomatous polyp were obtained from a further 10 patients. Normal colorectal tissue was obtained from 10 patients from synchronous uninvolved segments of the CRC resection specimens. Sections of liver metastases (29 synchronous/ 29 metachronous), obtained from 58 patients, were mounted side by side in TMA2.

Expression of FOXO3 in benign and malignant disease and in CRC specimens of progressive pathological stage. Baseline demographical and tumour characteristics for TMA1 are summarised in Table 1.

A pattern of decreasing FOXO3 expression was observed with advancing disease stage, mirroring the transition from normal colorectal epithelium to benign adenoma and from stage I/II (node negative) CRC to stage III/IV (metastatic) disease.

The mean FOXO3 expression score in stage I/II CRC specimens was 3.083, compared with 1.586 in stage III/IV disease, representing a highly significant difference in means of 1.497 (t-test, P = 0.001; Figure 2). This suggests that FOXO3 expression in vivo is generally downregulated rather than induced in tumours that have acquired the capacity to metastasise.

Forkhead/winged-helix-box-class-O3 expression in primary and metastatic CRC. The FOXO3 expression was low both in primary CRC specimens (1.920 ± 0.068) and matched liver metastases (1.640 ± 0.074) compared with benign tissue.

Table 1. Tissue microarray (TMA) 1 tumours of progressive pathological stade

stage			
Baseline and tumour characteristics	Stage I/II	Stage III/IV	P -value
Age, years at diagnosis (mean + s.d.)	70.5 (12.7)	66.1 (15.2)	0.331ª
Gender (m : f) absolute numbers	12:8	13:7	0.774 ^b
ASA grade			0.723 ^b
Fit	6	7	
Relevant disease	11	10	
Restrictive disease	2	3	
Life-threatening disease Tumour site	1	0	0.568 ^b
			0.568-
Caecum Ascending colon	4	1 1	
Transverse colon	1	1	
Descending colon/	6	9	
sigmoid colon			
Rectosigmoid colon	0	1	
Rectum	6	7	
Surgical setting			1.000°
Elective	20	19	
Emergency	0	1	
Histopathological data			0.060ª
Maximum tumour	47.8(19.6)	37.1(14.1)	
diameter (mm) Mean (s.d.)			
T stage			0.617°
T2	6	5	
T3	8	11	
Τ4	6	4	
N stage			
NO	20	0	
N1	0	13	
N2	0	7	
M stage			0.487°
MO	20	18	
M1	0	2	0.4245
Extramural vascular invasion	3	5	0.434°
Involved CRM	0	3	0.200°
Tumour perforation	2	2	1.000°
Adjuvant therapy			
Neoadjuvant	1	0	1.000 ^c
chemotherapy			
Neoadjuvant radiotherapy	1	1	1.000°
Adjuvant chemotherapy	5	18	
Adjuvant radiotherapy Median follow-up,	1 52 (33.3–70.6)	4 60 (56.5–63.5)	0.130 ^d
months (95% CI)	52 (55.5-70.0)	00 (30.3–03.3)	0.130
Abbreviation: ASA = American CRM = Circumferential resection		siologists; CI = confi	idence interval;

^aIndependent *t*-test.

 \mathbf{b}_{γ^2} -test.

^cFisher's exact test. ^dLog-rank (Mantle–Cox's) test.

The overall mean FOXO3 expression score was higher in primary CRC tissue than in matched liver metastases, with a small but significant difference of 0.2803 (paired t-test, P < 0.003). Table 2. Tissue microarray (TMA) 2 primary tumour with paired liver metastases

Baseline and tumour characteristics	Synchronous metastasis group	Metachronous metastasis group	P -value
Age, years at diagnosis (mean + s.d.)	65.0(11.1)	63.6(9.1)	0.531ª
Gender (m : f) absolute numbers	19:10	22:7	0.387 ^b
Tumour site			0.426 ^b
Caecum Ascending colon	4	3 2	
Transverse colon Descending colon/ sigmoid colon	3 6	1 9	
Rectosigmoid colon Rectum	5 7	5 9	
Surgical setting			0.490 ^b
Elective Emergency Data unavailable	23 6	20 8 1	
Histopathological d	ata	1	
Maximum tumour diameter (mm) mean	28.09	26.82	0.772 ^c
T stage/N stage			0.301 ^b
T0/Tx T2 T3 T4 N0 N1 N2	1 0 21 7 7 17 5	0 3 17 9 10 13 6	
Extramural vascular invasion	10	12	0.516 ^b
Involved CRM	3	1	0.612 ^d
Tumour perforation	3	4	1.000 ^d
Neoadjuvant therapy	14	9	0.104 ^b
Median follow-up, months (95% CI)	43 (18.6–67.4)	59 (36.9–81.0)	0.064 ^e
Abbreviation: $CI = confiden$ ^a Independent <i>t</i> -test. ^b χ^2 -test.	ice interval.		

•Mann–Whitney *U*–test.

^dFisher's exact test.

^eLog-rank (Mantle–Cox's) test.

Although no significant differences were observed between synchronous metastasis and matched primary tumours, FOXO3 expression in metachronous metastases was significantly lower than that in primary CRC tissue, with a difference of 0.492 (paired *t*-test, P < 0.001; Figure 3).

Other than metastatic status, no differences were identified in any clinicopathological or tumour parameter (Table 2). This highlights the potential application of FOXO3 as a marker of micrometastatic disease, with utility in the identification of subclinical metastases.

Forkhead/winged-helix-box-class-O3 role as predictive biomarker in early-stage (I/II) CRC. The median follow-up period in

Table 3. Tissue microarray (TMA) 3 stage I/II tumours with and without subsequent metastatic progression

Baseline and tumour characteristics	Recurrence group	No recurrence group	P -value			
Age, years at diagnosis (mean + s.d.)	75.0 (10.9)	71.9 (10.5)	0.252ª			
Gender (m : f) absolute numbers	26:7	23:10	0.394 ^b			
Tumour site			0.381 ^b			
Caecum Ascending colon Transverse colon Descending colon/ sigmoid colon Rectosigmoid colon Rectum Synchronous tumour Stoma	2 2 6 10 2 10 - 1	4 5 4 10 2 7 1				
Surgical setting			0.792 ^b			
Elective Emergency	23 10	22 11				
Histopathological d	ata					
Maximum tumour diameter (mm) Mean (s.d.)	47.7(23.9)	46.0(18.8)	0.316ª			
T stage			0.531 ^b			
T2 T3 T4	1 22 10	3 19 11				
N stage						
N0 N1 N2	33 0 0	33 0 0				
AJCC stage, 5th edition			0.238°			
Stage I Stage II	1 32	3 30				
Extramural vascular invasion	6	1	0.105°			
Tumour perforation	3	5	0.708°			
Adjuvant therapy						
Neoadjuvant chemotherapy	4	2	0.672°			
Neoadjuvant radiotherapy	6	2	0.258°			
Adjuvant chemotherapy	8	5	0.537 ^b			
Adjuvant radiotherapy	3	2	1.000°			
Median follow-up, months (95% Cl)	62 (51.0—72.4)	71 (59.6—82.4)	0.282 ^d			
Abbreviations: AJCC = Amo ^a Independent t-test. ^b χ^2 -test. ^c Fisher's exact test. ^d	erican Joint Committe	e on Cancer; CI=con	fidence interval.			

d_{Log-rank} (Mantle–Cox's) test.

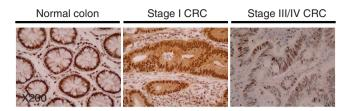

Figure 2. Representative CRC tissue sections immunostained for FOXO3 at \times 200 magnification. Brown DAB chromagen nuclear staining is seen most prominently in normal colon tissue with a weaker staining observed in stage I CRC tissue. The most notable change is observed between stage I and stage III/IV CRC, as low intensity staining is seen in only a small number of epithelial nuclei in stage III/IV disease.

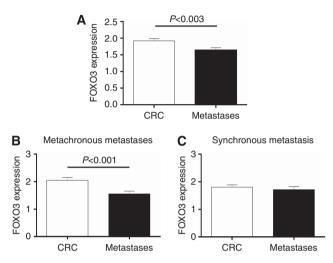

Figure 3. FOXO3 expression in primary CRC specimens and paired liver metastases. (A) Primary CRC specimens demonstrate marginally higher mean FOXO3 expression scores (1.920 ± 0.068) than paired liver metastases (1.640 ± 0.074), representing a mean difference of 0.2803 (P < 0.003). (B) CRC and paired metachronous liver metastasis. The difference in mean FOXO3 score between primary tumour and paired metachronous liver metastasis is 0.492. Although this difference is modest, it is highly statistically significant (P-value < 0.001). (C) CRC and paired synchronous liver metastasis. The difference in mean FOXO3 expression score between primary tumour and paired synchronous liver metastasis.

recurrence and non-recurrence groups was 62 and 71 months, respectively. Both groups were well matched with no significant differences in demographics, histopathological parameters, tumour stage or location (Table 3).

Immunohistochemical analysis of primary CRCs revealed that the mean FOXO3 expression in patients with subsequent metastatic recurrence was significantly lower (2.33 ± 0.13) than that in the non-recurrence group $(3.15 \pm 0.11; t-\text{test}, P < 0.0001)$, equating to a mean difference of 0.82 (Figure 4A).

Stratification of tumours into high (>2) and low (<2) FOXO3 expression revealed that low FOXO3 expression was associated with mean disease-free survival of 28 months (95% CI 15.8–50.6) compared with 64 months (95% CI 52.9–75.4) with high FOXO3 expression (log-rank test, P = 0.001; Figure 4A). Approximately 87.5% (14 out of 16) of patients in the low FOXO3 expression group experienced recurrence within 5 years compared with 38% (19 out of 50) in the high FOXO3 expression group.

Higher cancer-specific mortality (62.5%) and shorter cancerspecific survival (47 months) was observed in the low FOXO3 group compared with the high FOXO3 expression group (32% cancer-specific mortality and 73.8-month cancer-specific survival). Analysis for potential clinicopathological confounders identified no statistical differences between FOXO3 groupings, except that patients in the low FOXO3 group more frequently received neoadjuvant radiotherapy (Table 4).

Given this pattern of more frequent and earlier recurrence associated with tumours expressing low levels of FOXO3, we sought to quantify the predictive value of FOXO3 in terms of recurrence risk in the early-stage CRC. Using ROC curve analysis, a threshold of 2.75 for predicting 3 year recurrences was selected, achieving positive and negative predictive values of 63.3% and 68.8% coupled with sensitivity and specificity values of 65.5% and 66.7%, respectively (Figure 4B and C).

This evidence suggests that FOXO3 has biomarker potential and may prove useful in assisting the identification of patients at an elevated risk of developing metastases. This would represent an important clinical development, as currently there are no effective prognostic markers of disease recurrence in stage II CRC.

DISCUSSION

FOXO3 and CRC progression. Recent work by Tenbaum *et al* (2012) highlights a previously unidentified role of FOXO3 in the promotion, rather than suppression of CRC metastasis, observed when high FOXO3 expression is found in conjunction with high intranuclear β -catenin expression Their data suggest that the physical association of FOXO3 and β -catenin within colorectal cell nuclei impairs FOXO3-induced apoptosis and cell cycle arrest, and promotes expression of an alternative gene-set involved in cytoskeletal remodelling, cell shape and mobility. Induction of both exogenous FOXO3 and β -catenin in HT29 and DLD1 CRC cell lines was associated with relocation of E-cadherin from normal epithelial cell-to-cell contacts to cytoplasmic aggregates, loss of epithelial organisation and increased cell scattering.

An association between high FOXO3, metastases and poor prognosis in cancer had previously been described (Storz *et al*, 2009; Chen *et al*, 2010); however, the consensus view based on accumulated *in vitro* evidence was that FOXO transcription factors have a tumour-suppressing role.

Forkhead/winged-helix-box-class-O3 regulates the expression of a cluster of genes that encode tumour suppressor proteins involved in cell cycle regulation ($p27^{Kip1}$,Cyclin D1, Cyclin D2, p130; Medema *et al*, 2000; Dijkers *et al*, 2000b; Schmidt *et al*, 2002; Stahl *et al*, 2002; Kops *et al*, 2002b), apoptosis (Bim, Fas L, TRAIL; Brunet *et al*, 1999; Dijkers *et al*, 2000a; Modur *et al*, 2002), DNA damage repair (GADD45a; Tran *et al*, 2002) and protection from oxidative stress (MnSOD, catalase; Nemoto and Finkel, 2002; Kops *et al*, 2002a). Furthermore, FOXO proteins have been shown in several cancer types to mediate the cellular response to traditional chemotherapeutic agents and EGFR-targeted monoclonal antibodies (Real *et al*, 2005; Gomes *et al*, 2008; Yang and Hung, 2009).

In CRC, suppression of FOXO3 by activated AKT is an important mechanism by which the EGFR signalling pathway, through impaired expression of the cell cycle inhibitor $p27^{kip1}$, stimulates proliferation in normal and transformed colonic epithelium (Qi *et al*, 2011). Recent studies also link FOXO3 activity to the induction of G1 cell cycle arrest through an alternative, cMyc-dependent, microRNA-34b/34c-mediated pathway (Kress *et al*, 2011), and low FOXO3 expression in CRC has been shown to increase resistance to chemotherapy (Fernández de Mattos *et al*, 2008).

To inform the ongoing debate concerning the biological impact of FOXO proteins, we constructed three separate customdesigned TMA representations of CRC progression to examine FOXO3 expression *in vivo*. Our data demonstrates a metastatic

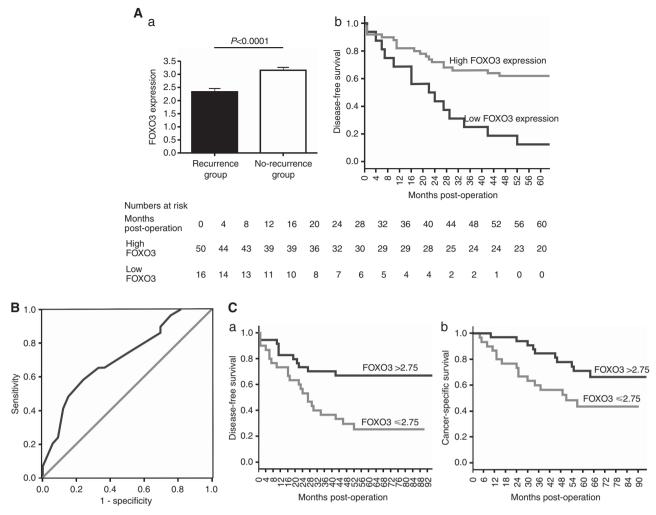

Figure 4. (A) Tissue microarray 3: FOXO3 expression in stage I/II CRC specimens with and without metastatic recurrence within 5 years. (a) Mean FOXO3 expression score in the recurrence group and non-recurrence group is 2.33 ± 0.13 and 3.15 ± 0.11 , respectively, representing a mean difference of 0.82. (b) Kaplan–Meier curve of 5 years disease-free survival (DFS) for TMA3. Patients were stratified according to FOXO3 expression score (low FOXO3 expression ≤ 2 and high FOXO3 expression > 2). Mean DFS in the low expression group was 28 months (95% CI 15.8–40.6) compared with 64 months (95% CI 52.9–75.4) in the high expression group. (B) Analysis of ROC curve using FOXO3 expression as a predictive test of future recurrence in stage I/II CRC. Area under the curve = 0.714 (95% CI 0.586–0.842) P = 0.004. The optimal cut-off threshold for FOXO3 expression as a predictive test of future recurrence in stage I/II CRC was determined as 2.75 (low vs high FOXO3 expression), which as a test for recurrence within 3 years is associated with a sensitivity of 65.5%, specificity of 66.7%, positive predictive value of 63.3% (19 out of 30) and negative predictive value of 68.8% (22 out of 32). (C) Kaplan–Meier analysis based on the optimal cut-off threshold for FOXO3 expression of 2.75. (a) The 5-year mean DFS was 38.1 months (95% CI 26.3–50.1) in the low FOXO3 expression group and 69.6 months (95% CI 56.7–82.6) in the high FOXO3 expression group. Log-rank P = 0.003. (b) The 5-year CSS was 54 months (95% CI 54.1–77.5) in the low FOXO3 expression group and 77 months (95% CI 41.7–87.2) in the high FOXO3 expression group. Log-rank test, P = 0.024.

predisposition associated with reduced nuclear FOXO3 expression. We found that FOXO3 was significantly downregulated in metastatic CRC compared with non-metastatic disease, and low expression was associated with poor prognosis, findings that are consistent with a tumour suppressor role.

The analysis of Tenbaum *et al* (2012) contends that the tumour suppressor activity of FOXO3 is subverted by β -catenin in the nucleus; that is to say elevated nuclear β -catenin and FOXO3 in combination are associated with a metastatic predisposition.

This apparent inconsistency between studies may be explained by contrasting methodology. Whereas Tenbaum *et al* (2012) examined nuclear-only expression of FOXO3 and defined high and low FOXO3 expression relative to group-mean FOXO3 expression, in the present study FOXO3 expression was quantified using absolute, predefined criteria, based on conventional immuno histochemistry techniques used routinely by pathological departments dealing with CRC. Importantly, in our study, we applied this methodology not only to identify that FOXO3 expression is suppressed in late-stage *vs* early-stage CRC but also to validate these findings in metastasis *vs* primary tumour tissue and in stage II tumours with and without subsequent metastatic progression.

Stage I/II CRC: FOXO3 as a potential biomarker for predicting future tumour recurrence. Disease recurrence remains a substantial problem in stage I/II CRC, as 20–25% of patients following surgery with curative intent develop metastases within 5 years (Manfredi *et al*, 2006). There is strong evidence to support the routine use of adjuvant chemotherapy in stage III (node positive) disease; however, in stage II CRC, treatment is recommended only for patients judged to be at high risk of recurrence based on a number of loosely defined clinical and pathological parameters (Baddi and Benson, 2005). A significant minority of patients with stage II CRC who might therefore benefit

Table 4. Stage I/II tumours characterised by low (<2) or high (>2) FOXO3 expression

Baseline and tumour characteristics	Low FOXO3	High FOXO3	P -value
Age, years at diagnosis	74.8 (11.6)	73.1 (10.6)	0.598ª
(mean + s.d.)			
Gender (m : f) absolute numbers	13:3	35:15	0.379 ^b
Tumour site			0.272 ^b
Caecum	0	6	
Ascending colon	2	5	
Transverse colon	2	8	
Descending colon/sigmoid colon	3	17	
Rectosigmoid colon	2	2	
Rectum	7	10	
Synchronous tumour	—	1	
Stoma	—	1	
Surgical setting			0.955 ^b
Elective	11	34	
Emergency	5	16	
Histopathological data			
Maximum tumour diameter (mm)	45(20.3)	47.5(21.8)	0.688ª
Mean (s.d.)			
T stage			0.489 ^b
T2	0	4	
Т3	11	30	
Τ4	5	16	
AJCC stage, 5th edition			1.000°
Stage I	0	3	
Stage II	16	47	
Extramural vascular invasion	1	6	0.671 ^c
Tumour perforation	3	5	0.390°
Adjuvant therapy			
Neoadjuvant chemotherapy	3	3	0.148°
Neoadjuvant radiotherapy	5	3	0.017°
Adjuvant chemotherapy	5	8	0.276 ^c
Adjuvant radiotherapy	1	4	1.000°
Recurrence	14/16	19/50	
Mean DFS, months (s.d.)	28.2(6.3)	64.2(5.7)	0.0001 ^d
Mortality	10/16	16/50	0.011 ^d
Mean postoperative survival,	47.0(8.6)	73.8(4.3)	
months (s.d.)	+7.0(0.0)	/ 0.0(4.0)	

Abbreviations: DFS = disease-free survival; FOXO3 = Forkhead/winged-helix-box-class-O3. ^aIndependent t-test.

 \mathbf{b}_{χ^2} -test.

^cFisher's exact test.

^dLog-rank (Mantle–Cox's) test.

from selective chemotherapy are suboptimally managed, highlighting the utility of robust biomarkers of tumour recurrence in this context.

Results from the present study demonstrate a strong correlation in stage I/II tumours between low FOXO3 expression and short disease-free survival (low expression = 28 months compared with high expression = 64 months) and cancer-specific survival (low expression = 47 months; high expression = 73.8 months). Rigorous examination for potential confounding factors was conducted but no other statistically significant differences were identified between the high and low FOXO3 expression groups.

As a predictive biomarker of CRC recurrence in stage II disease, FOXO3 is associated with 66% and 67% sensitivity and specificity,

Carefully designed tissue microarrays create an ideal platform for biomarker discovery as their design allows direct comparisons of protein expression to be drawn between recurrence and matched non-recurrence groups. In this way, we were able to demonstrate that patients with stage I/II CRC with no significant histological or clinical features of biologically aggressive disease but who subsequently developed colorectal metastases could be reliably identified at the point of surgery based on FOXO3 expression in the CRC resection specimen.

Correlating FOXO3 expression with other clinical and pathological variables, such as K-Ras, B-Raf and β -catenin status, may enhance the sensitivity and specificity of the TMA-based approach in future.

Study limitations. This study represents a retrospective observational study examining the expression of a single protein and was not designed to produce a definitive biomarker capable of use in isolation in CRC. However, to date, our work represents the most detailed analysis of the key tumour suppressor FOXO3 in CRC and will inform the development of future prospective studies, powered to determine the utility of FOXO3 as a clinical tool.

CONCLUSION

Our findings support a tumour-suppressing role of FOXO3 in CRC with low FOXO3 expression correlating in particular with more advanced disease stage and shorter disease-free survival. The use of multiple, purpose-designed TMAs also enabled identification of FOXO3 as a potential biomarker of nodal and micrometastatic disease, with clinical applications aiding the early identification of 'at-risk' node-negative CRC patients who might benefit from selective adjuvant therapy.

ACKNOWLEDGEMENTS

This work is supported by Medical Research Council project funding to MDB. AHM is supported by grant funding from Wessex Medical Research and Cancer Research UK/RCS (England; C28503/A10013).

CONFLICT OF INTEREST

The authors declare no conflict of interest.

REFERENCES

- Baddi L, Benson 3rd A (2005) Adjuvant therapy in stage II colon cancer: current approaches. *Oncologist* **10**(5): 325–331.
- Brunet A, Bonni A, Zigmond MJ, Lin MZ, Juo P, Hu LS, Anderson MJ, Arden KC, Blenis J, Greenberg ME (1999) Akt promotes cell survival by phosphorylating and inhibiting a Forkhead transcription factor. *Cell* 96(6): 857–868.
- Chen J, Gomes AR, Monteiro LJ, Wong SY, Wu LH, Ng TT, Karadedou CT, Millour J, Ip YC, Cheung YN, Sunters A, Chan KY, Lam EW, Khoo US

(2010) Constitutively nuclear FOXO3a localization predicts poor survival and promotes Akt phosphorylation in breast cancer. *PLoS One* 5(8): e12293.

- Dijkers PF, Medema RH, Lammers JW, Koenderman L, Coffer PJ (2000a) Expression of the pro-apoptotic Bcl-2 family member Bim is regulated by the forkhead transcription factor FKHR-L1. *Curr Biol* **10**(19): 1201–1204.
- Dijkers PF, Medema RH, Pals C, Banerji L, Thomas NS, Lam EW, Burgering BM, Raaijmakers JA, Lammers JW, Koenderman L, Coffer PJ (2000b) Forkhead transcription factor FKHR-L1 modulates cytokinedependent transcriptional regulation of p27(KIP1). *Mol Cell Biol* 20(24): 9138–9148.
- Fernández de Mattos S, Villalonga P, Clardy J, Lam EW (2008) FOXO3a mediates the cytotoxic effects of cisplatin in colon cancer cells. *Mol Cancer Ther* **7**(10): 3237–3246.
- Gomes AR, Brosens JJ, Lam EW (2008) Resist or die: FOXO transcription factors determine the cellular response to chemotherapy. *Cell Cycle* 7(20): 3133–3136.
- Itoh N, Semba S, Ito M, Takeda H, Kawata S, Yamakawa M (2002) Phosphorylation of Akt/PKB is required for suppression of cancer cell apoptosis and tumor progression in human colorectal carcinoma. *Cancer* 94(12): 3127–3134.
- Khaleghpour K, Li Y, Banville D, Yu Z, Shen SH (2004) Involvement of the PI 3-kinase signaling pathway in progression of colon adenocarcinoma. *Carcinogenesis* 25(2): 241–248.
- Kops GJ, Dansen TB, Polderman PE, Saarloos I, Wirtz KW, Coffer PJ, Huang TT, Bos JL, Medema RH, Burgering BM (2002a) Forkhead transcription factor FOXO3a protects quiescent cells from oxidative stress. *Nature* **419**(6904): 316–321.
- Kops GJ, Medema RH, Glassford J, Essers MA, Dijkers PF, Coffer PJ, Lam EW, Burgering BM (2002b) Control of cell cycle exit and entry by protein kinase B-regulated forkhead transcription factors. *Mol Cell Biol* 22(7): 2025–2036.
- Kress TR, Cannell IG, Brenkman AB, Samans B, Gaestel M, Roepman P, Burgering BM, Bushell M, Rosenwald A, Eilers M (2011) The MK5/PRAK kinase and Myc form a negative feedback loop that is disrupted during colorectal tumorigenesis. *Mol Cell* **41**(4): 445–457.
- Manfredi S, Bouvier AM, Lepage C, Hatem C, Dancourt V, Faivre J (2006) Incidence and patterns of recurrence after resection for cure of colonic cancer in a well defined population. *Br J Surg* 93(9): 1115–1122.
- Medema RH, Kops GJ, Bos JL, Burgering BM (2000) AFX-like Forkhead transcription factors mediate cell-cycle regulation by Ras and PKB through p27kip1. *Nature* 404(6779): 782–787.
- Modur V, Nagarajan R, Evers BM, Milbrandt J (2002) FOXO proteins regulate tumor necrosis factor-related apoptosis inducing ligand expression.
 Implications for PTEN mutation in prostate cancer. J Biol Chem 277(49): 47928–47937.
- Myatt SS, Lam EW (2007) The emerging roles of forkhead box (Fox) proteins in cancer. *Nat Rev Cancer* 7(11): 847–859.

- Nemoto S, Finkel T (2002) Redox regulation of forkhead proteins through a p66shc-dependent signaling pathway. *Science* **295**(5564): 2450–2452.
- Paik JH, Kollipara R, Chu G, Ji H, Xiao Y, Ding Z, Miao L, Tothova Z, Horner JW, Carrasco DR, Jiang S, Gilliland DG, Chin L, Wong WH, Castrillon DH, DePinho RA (2007) FoxOs are lineage-restricted redundant tumor suppressors and regulate endothelial cell homeostasis. *Cell* 128(2): 309–323.
- Qi W, Weber CR, Wasland K, Roy H, Wali R, Joshi S, Savkovic SD (2011) Tumor suppressor FOXO3 mediates signals from the EGF receptor to regulate proliferation of colonic cells. Am J Physiol Gastrointest Liver Physiol 300(2): G264–G272.
- Real PJ, Benito A, Cuevas J, Berciano MT, de Juan A, Coffer P, Gomez-Roman J, Lafarga M, Lopez-Vega JM, Fernandez-Luna JL (2005) Blockade of epidermal growth factor receptors chemosensitizes breast cancer cells through up-regulation of Bnip3L. *Cancer Res* 65(18): 8151–8157.
- Sasaki T, Irie-Sasaki J, Horie Y, Bachmaier K, Fata JE, Li M, Suzuki A, Bouchard D, Ho A, Redston M, Gallinger S, Khokha R, Mak TW, Hawkins PT, Stephens L, Scherer SW, Tsao M, Penninger JM (2000) Colorectal carcinomas in mice lacking the catalytic subunit of PI(3)K gamma. *Nature* **406**(6798): 897–902.
- Schmidt M, Fernandez de Mattos S, van der Horst A, Klompmaker R, Kops GJ, Lam EW, Burgering BM, Medema RH (2002) Cell cycle inhibition by FoxO forkhead transcription factors involves downregulation of cyclin D. *Mol Cell Biol* 22(22): 7842–7852.
- Stahl M, Dijkers PF, Kops GJ, Lens SM, Coffer PJ, Burgering BM, Medema RH (2002) The forkhead transcription factor FoxO regulates transcription of p27Kip1 and Bim in response to IL-2. J Immunol 168(10): 5024–5031.
- Storz P, Döppler H, Copland JA, Simpson KJ, Toker A (2009) FOXO3a promotes tumor cell invasion through the induction of matrix metalloproteinases. *Mol Cell Biol* 29(18): 4906–4917.
- Tenbaum SP, Ordóñez-Morán P, Puig I, Chicote I, Arqués O, Landolfi S, Fernández Y, Herance JR, Gispert JD, Mendizabal L, Aguilar S, Ramón y Cajal S, Schwartz S, Vivancos A, Espín E, Rojas S, Baselga J, Tabernero J, Muñoz A, Palmer HG (2012) β-catenin confers resistance to PI3K and AKT inhibitors and subverts FOXO3a to promote metastasis in colon cancer. *Nat Med* **18**(6): 892–901.
- Tran H, Brunet A, Grenier JM, Datta SR, Fornace AJ, DiStefano PS, Chiang LW, Greenberg ME (2002) DNA repair pathway stimulated by the forkhead transcription factor FOXO3a through the Gadd45 protein. *Science* **296**(5567): 530–534.
- Yang JY, Hung MC (2009) A new fork for clinical application: targeting forkhead transcription factors in cancer. *Clin Cancer Res* 15(3): 752–757.

This work is published under the standard license to publish agreement. After 12 months the work will become freely available and the license terms will switch to a Creative Commons Attribution-NonCommercial-Share Alike 3.0 Unported License.