The role of neuronavigation and intraoperative ultrasonography in distal middle cerebral artery aneurysm

Mehmet R. Onen, MD, Evren Yuvruk, MD, Sait Naderi, MD, Nihat Egemen, MD.

Middle cerebral artery aneurysms can be classified as proximal, bifurcation or distal type according to the location. Distal middle cerebral artery aneurysms originate from the distal or peripheral branches of the middle cerebral artery.¹ Distal middle cerebral artery aneurysms are generally seen in head trauma, vasculitis, atherosclerosis, neoplastic emboli or bacterial infections related to endocarditis. These generally have a saccular structure and dissecting aneurysms are rarely seen.¹

Unlike to aneurysms located in the proximal part of middle cerebral artery, which exposure is relatively easy, exposure of aneurysm in distal parts of artery is difficult. This requires some navigation techniques to find aneurysm. Neuronavigation, intra-operative digital subtraction angiography, doppler ultrasonography or 3D intra-operative ultrasonography are among the previously reported techniques used for exposure of these aneurysms.²⁻³ Some of these techniques may require additional craniotomies. In this article, a patient with distal middle cerebral aneurysm where intraoperative navigation was used is presented

A 30-year old female was admitted to our clinic because of severe headaches. There was no neurological deficit, except for neck stiffness. On the cranial computerize tomography, Fisher Grade 2 subarachnoid bleeding was observed in the right temporal region. She was admitted to our clinic and on the computerize tomography, angiography, and digital subtraction angiography examinations, a wide-necked saccular aneurysm was determined, 8x5.5x5 mm in size, in the right middle cerebral artery M3 segment oriented superomedially (Figure 1a). On the 8th day of bleeding, she was admitted for surgery under elective conditions. The postoperative neurological examination was normal and on the 7th day the patient was discharged. The preoperative cranial computerize tomography images were loaded onto the navigation system (Figure 1b). With the patient in a supine position on the table, a Mayfield skull clamp compatible with navigation was applied to the patient's head. With the craniotomy localization to be taken within the sylvian fissure, a right-side frontotemporoparietal craniotomy was applied compatible with the point identified with the navigation. Before making the dural incision, the localization of the aneurysm was confirmed with navigation by examining the ultrasound intra-operatively. The dura was opened by focusing on the aneurysm in such a manner as to allow sylvian dissection when necessary. By applying distal sylvian dissection under navigation guidance, the aneurysm was reached. The areas of subarachnoid bleeding around the aneurysm were cleaned and the arachnoid adhesions were opened. After visualization of the aneurysm in the proximal middle cerebral artery M3 segment, it was clipped with an appropriate sized Yashargil aneurysm clip (Figures 1c). Postoperative period was uneventful and the patient was discharged on seventh postoperative day.

Middle cerebral artery aneurysms are seen most often in the M1-M2 bifurcation, depending on hemodynamic and congenital factors. middle cerebral artery aneurysms located in the M2-M3 bifurcation or the peripheral branches are named Distal middle cerebral artery aneurysms¹ and these comprise 1.1%-5% of all middle cerebral artery aneurysms.¹ The most extensive patient series on this subject have been 10 cases in a study by Calvacante et al¹ and 9 cases in a study by Horiuchi et al² Distal middle cerebral artery is most often in the sylvian cistern over the cisternal branches of the middle cerebral artery. Occasionally they may be seen over the perforating or penetrating branches,^{1,2}

In series reported in literature, ruptured and unruptured rates have shown a difference.^{3,4} The vast majority of aneurysms that are determined are saccular aneurysms and smaller than 10mm. Distal middle cerebral artery aneurysms are seen together with other aneurysms at a very high rate (74%).^{1,2} In the case presented here, the aneurysm was of saccular structure and smaller than 10 mm. On the digital subtraction angiography examination, no other aneurysm was determined. Just as for other aneurysms, digital subtraction angiography is the gold standard for the visualization of distal middle cerebral artery aneurysms. However, computerize tomography angiography in these cases will be useful during the intervention to visualize the location and distance from the cortex of the aneurysm.⁵ Intra-operative navigation, 3D computerize tomography angiography or digital subtraction angiography reconstruction renders possible the detailed evaluation of the middle cerebral artery in the sylvian fissure.³⁻⁵

The localization of the aneurysm is the indicator in the determination of microsurgical strategies for distal middle cerebral artery aneurysms. Proximal middle cerebral artery aneurysms and distal middle cerebral artery aneurysms located in the M2 or M2-M3 junction

doi: 10.17712/nsj.2018.3.20180059



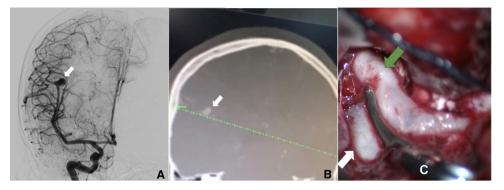

Figure 1 - Shows a) the anterior-posterior digital subtraction angiography images show aneurysm on the M3 segment of middle cerebral artery (white arrows), b) intraoperative neuronavigation computerize tomography image, and Yasargil clip has been applied across the neck of the aneurysm (white arrow) on c) the distal middle cerebral artery aneurysms (green arrow).

can be reached with a standard sylvian approach.^{1,2} However, aneurysms with a more distal location need to be reached more distally from the sylvian fissure.¹⁻⁵

Generally, in cases of distal middle cerebral artery aneurysms, a temporal craniotomy is used with the patient in a lateral position (park bench position). In these aneurysms, as bone markers with computerize tomography angiography are of less guidance in determining the localization of the aneurysm, neuronavigation, intra-operative digital subtraction angiography, doppler ultrasonography or 3D intraoperative ultrasonography are used.3-5 In the current case, the patient was in a supine position and by placing a Mayfield skull clamp compatible with navigation on the patient's head, then turning the patient's head 10°-15° to the left, a pterional craniotomy was performed extending temporally. Before opening the dura, localization was confirmed with navigation with the use of intra-operative USG.

Newly-developed 3D navigation systems have been reported to provide significant advantages in aneurysm surgery.^{4,5} Neuronavigation provides the opportunity to be able to apply minimally invasive methods in cerebral aneurysm surgery.⁵ With the use of navigation systems, it is possible to reach the aneurysm more quickly while creating less damage to the cortex. Kim TS et al⁴ used neuronavigation in 12 distal anterior cerebral artery aneurysms and reported safe surgical applications with real-time imaging, a smaller craniotomy and no complications. In the determination of distal middle cerebral artery which have developed intracerebral hematoma following rupture, neuronavigation has been reported to provide a significant advantage.^{4,5}

In a study by Kil et al⁵ neuronavigation-guided surgery was applied to 32 patients with non-bleeding anterior circulation aneurysm and it was reported that the operating time and the postoperative length of stay in hospital were significantly shortened. At the same time, cosmetic results were also reported to be better. In the current case, operating time was significantly shortened and by reaching the aneurysm with minimal distal sylvian dissection, unnecessary retraction and cortex damage was avoided.

The disadvantages of neuronavigation have been reported to be that the postoperative infection risk could be increased, and that changes occurring in the aneurysm localization after draining of cerebralspinal-fluid or intracerebral hematoma could disrupt the planning. Another negative factor is the significant increase in the cost of surgery.^{4,5} However, when the risk-cost comparison is made, in operations with a high degree of surgical difficulty, it must not be forgotten that surgical success has been significantly increased. By allowing swift and safe access to the pathology, the risks of cortical and vascular injuries can be minimized.³⁻⁵ To prevent errors in neuronavigation associated with potential changes in aneurysm localization following draining of cerebral-spinal-fluid or hematoma, confirmation with intra-operative ultrasonography imaging reduces the risk to a minimum.

In conclusion, neuronavigation allows a minimally invasive approach in distal middle cerebral artery aneurysms aneurysms especially those of small size and can be a preferred auxiliary method as it reduces surgical risk by minimizing cortical damage and saves a significant amount of time in the surgical procedure.

Received 3rd January 2018. Accepted 27th March 2018.

From the Department of Neurosurgery, Healthy Science University, Umraniye Teaching and Research Hospital, Istanbul, Turkey. Address correspondence and reprint requests to: Dr. Mehmet R. Onen, Department of Neurosurgery, Healty Science University, Umraniye Teaching and Research Hospital, Istanbul, Turkey. Email: mresid@gmail.com

References

- 1. Calvacante T, Derrey S, Curey S, Langlois O, Fréger P, Gérardin E, et al. Distal middle cerebral artery aneurysm: A proposition of microsurgical management. *Neurochirurgie* 2013; 59: 121-127.
- Horiuchi T, Tanaka Y, Takasawa H, Murata T, Yako T, Hongo K. Ruptured distal middle cerebral artery aneurysm. *J Neurosurg* 2004; 100: 384-388.
- Lee SH, Bang JS. Distal Middle Cerebral Artery M4 Aneurysm Surgery Using Navigation-CT Angiography. J Korean Neurosurg Soc 2007; 42: 478-480.
- Kim TS, Joo SP, Lee JK, Jung S, Kim JH, Kim SH, et al. Neuronavigation-assisted surgery for distal anterior cerebral artery aneurysm. *Minim Invasive Neurosurg* 2007; 50: 77-81.
- Kil JS, Kim DW, Kang SD. Navigation-guided keyhole approach for unruptured intracranial aneurysms. *Korean J Cerebrovasc Surg* 2011; 13: 244-248

