# Combining Anterior Cruciate Ligament Reconstruction With Lateral Extra-Articular Procedures in Skeletally Immature Patients Is Safe and Associated With a Low Failure Rate



Constant Foissey, M.D., Mathieu Thaunat, M.D., Etienne Caron, M.D., Ibrahim Haidar, M.D., Thais Dutra Vieira, M.D., Lucas Gomes, M.D., Benjamin Freychet, M.D., Bertrand Sonnery-Cottet, M.D., and Jean-Marie Fayard, M.D.

Purpose: To analyze the rates of graft ruptures and growth disorders, the level of return to sport, and the clinical results of 2 lateral extra-articular procedures in growing children. **Methods:** This study was a retrospective, single-center study of patients undergoing anterior cruciate ligament (ACL) surgery combined with 2 different lateral extra-articular procedures (anatomic reconstruction with a gracilis graft or modified Lemaire technique with a strip of fascia lata). The measurements of side-to-side anterior laxity and pivot shift were performed preoperatively and at the last follow-up. The sports level and the complications rate were assessed. The minimal clinically important differences (MCID) and patient acceptable symptoms state threshold scores were calculated. **Results:** Thirty-nine patients (40 ACLs) were included (20 anatomic and 20 modified Lemaire) at an average follow-up of 57 months  $\pm$  10 [42-74]. One patient (2.5%) was lost to follow-up. The mean age at surgery was  $13.8 \pm 1.4$  years old [9.8; 16.5]. One graft failure was reported (2.6% [0.06-13.5]) at 35.6 months after surgery. Two cases (5.4%) of femoral overgrowth were observed, and one of them required distal femoral epiphysiodesis. Ninety-two percent of the patients returned to sports. At the final follow-up, side-to-side anterior laxity was significantly improved, and no residual pivot shift was recorded in 95% of patients. Eighty-nine percent of the patients presented a Pedi-International Knee Documentation Committee score greater than the MCID postoperatively, and 77% presented a Lysholm score greater than the MCID. Conclusions: This series of ACL reconstructions combined with 2 different lateral extra-articular procedures in skeletally immature patients demonstrated promising findings. The low rate of observed complications, including graft rupture and growth disturbance, is encouraging, but the small study population and lack of comparative group precludes reliable conclusions. Level of Evidence: IV, therapeutic case series.

 $T^{he}$  management of anterior cruciate ligament (ACL) ruptures in skeletally immature patients has

Received December 3, 2021; accepted August 1, 2022.

https://doi.org/10.1016/j.asmr.2022.08.002

been undergoing rapid development since the early 2000s. Historically, in the absence of anatomical reconstruction techniques and because of the risk of secondary growth disorders, nonsurgical treatments were favored. These treatments were based on an adapted rehabilitation program and modification or restriction of the patient's sporting activities.<sup>1-3</sup> However, failures of nonoperative management, with meniscus and cartilage consequences,<sup>4-6</sup> the desire to return to sports, the increasing incidence of ACL ruptures in children,<sup>7-12</sup> and the development of pediatric surgical procedures are at the origin of the increase in surgical treatment of ACL reconstruction.<sup>13</sup> Nevertheless, the conclusions of the meta-analysis by Ramski et al.<sup>14</sup> favored early surgical management in children. ACL reconstruction in young patients remains linked to a high rate of graft failure<sup>15-17</sup> and to potential growth disorders<sup>18,19</sup>: being a child has been described as a major risk factor for graft failure in comparison with an

From the Centre Orthopédique Santy, Lyon; and Hôpital Privé Jean Mermoz, Ramsay-Générale de Santé, Lyon, France.

The authors report the following potential conflicts of interest or sources of funding: M.T. and B.S.-C. report personal fees from Arthrex during the conduct of the study and outside the submitted work. J.-M.F. reports nonfinancial support from Arthrex, New Clip Technics, and X Nov, outside the submitted work. DRE Ramsay Santé funds the studies as the Centre Orthopédique Santy. Full ICMJE author disclosure forms are available for this article online, as supplementary material.

Address correspondence to Thais Dutra Vieira, M.D., Centre Orthopédique Santy, 24 avenue Paul Santy, 69008 Lyon, France. E-mail: thaisdutravieira@ hotmail.com

<sup>© 2022</sup> THE AUTHORS. Published by Elsevier Inc. on behalf of the Arthroscopy Association of North America. This is an open access article under the CC BY-NC-ND license (http://creativecommons.org/licenses/by-nc-nd/4.0/). 2666-061X/211681

adult population in a large cohort of 5,479 patients (18.0% [pediatric <20 years old] vs 9.2% [adults 20-29 years old] and 7.1% [adults 30-39 years old]; P < .0001 at 5 years postoperatively).<sup>20</sup>

Additionally, persistent poor rotational control is reported in 17% to 30% of patients who undergo ACL surgery.<sup>21,22</sup> The existence of the anterolateral ligament (ALL) was mentioned by Paul Segond in 1879,<sup>23,24</sup> which he defined at that time as "a pearly fibrous strip" on the anterolateral portion of the capsule. It was then updated in 2013 by Claes et al.<sup>25</sup> ALL tears in association with ACL tears have been reported by several authors.<sup>26,27</sup> The role of the ALL has now been demonstrated in rotational control of the knee,<sup>21,28</sup> and its reconstruction during ACL surgery has shown its effectiveness in adults<sup>29,30</sup> by significantly reducing the rate of iterative rupture.<sup>31,32</sup> Few studies have analyzed the results of ACL reconstruction associated with anterolateral procedures in children.33-37 Kocher et al.<sup>36</sup> published an article in 2018 with encouraging results over a short-term follow-up with excellent functional outcomes, minimal risk of growth disturbance (0%), and a low graft rupture rate (6.6%).

The purposes of this study were to analyze the rates of graft ruptures and growth disorders, the level of return to sport, and the clinical results of 2 lateral extraarticular procedures in growing children. Our hypothesis was that combined ACL and lateral extra-articular procedure would provide good clinical results and low failure and complications rates.

# Methods

Institutional review board approval (COS-RGDS-2021-04-001) was granted for this study, and all of the participants provided valid consent to participate.

# Patients

This study was a single-center retrospective study undertaken between April 2014 and December 2016. The inclusion criteria were as follows: any child with growth potential (bone age younger than 13.5 years old for girls and younger than 15.5 years old for boys) who underwent a surgical technique combining ACL and lateral extra-articular procedure. In our institution, all patients younger than 25 years old undergo a lateral extra-articular procedure when an ACL reconstruction is performed. The exclusion criteria were the absence of follow-up until skeletal maturity bone age >13.5 for girls and 15.5 for boys or fusion of the proximal tibial or distal femoral epiphyseal growth plate on preoperative radiographs, previous knee injury, and multiligamenteous injuries

## **Operating Methods**

Expert surgeons were involved (M.T., B.S.C. and J.M.F.). Two different surgical techniques were

performed, chosen according to the preference of the surgeon (Fig 1). These surgical procedures were based on a vertical transphyseal tibial tunnel and a physealsparing femoral tunnel using an outside-in technique on both side without any fluoroscopy. Entry point on the lateral side of the femur was located slightly posterior and proximal to the lateral epicondyle to match with the natural insertion of the ALL.<sup>38</sup> Hamstrings were left pediculated on the tibia so that no extra fixation were used at this level. The target diameter of the tunnels was  $\leq 9$  mm. ACL graft was fixed at  $25^{\circ}$  of flexion, anterolateral procedure was fixed in full extension. The first method (method A) consisted in ACL reconstruction with a tripled semitendinosus (ST) and 1 strand of gracilis graft and ALL reconstruction using a gracilis graft: the ACL graft was composed of 3 strands of ST and one strand of gracilis; femoral fixation was provided by a screw; a double bundle of gracilis was used to reconstruct the ALL, the anterior tunnel was positioned slightly posterior to Gerdy's tubercle and the posterior tunnel was placed midway between Gerdy's tubercle and the fibular head. The second method (method B) consisted in ACL reconstruction with a tripled ST graft fixed on the femur with a button through a blind tunnel performed with a retrodrill device; anterolateral procedure, inspired by the modified Lemaire technique,<sup>39</sup> was performed using a strip of fascia lata left pediculaled on Gerdy's tubercle passed medially to the lateral collateral ligament and fixed on the femoral side using the wires of the button.

# **Evaluation Methods**

All the patients and all measurements were assessed by experimented orthopaedic surgeons (C.F., E.C., I.H. and L.G.). Preoperatively, anthropometric data, range of motion, evaluation of anterior laxity with the Lachman test, a measurement of side-to-side anterior laxity at 30° of flexion with the Rolimeter (Aircast Europa, Neubeuern, Germany), and an analysis of the pivot shift were recorded. Sports activity level was quantified using the Tegner score.<sup>40</sup> ACL rupture was confirmed by magnetic resonance imaging. In addition, standard anteroposterior and lateral radiographic views, as well as wrist radiographs, were performed to confirm the residual growth potential.<sup>41</sup> Intraoperatively, cruciate ligament, cartilage and meniscus status, and their various treatments were clearly noted on the operative report.

Patients were reviewed with a minimum of 3.5 years of follow-up. At the last follow-up, complete clinical assessment was performed again. Physical activity was evaluated by the Tegner score, and subjective evaluation of the knee was conducted using the Lysholm score<sup>42</sup> and the Pedi International Knee Documentation Committee (Pedi-IKDC) score.<sup>43,44</sup> Postoperative complications also were noted, as well as subsequent

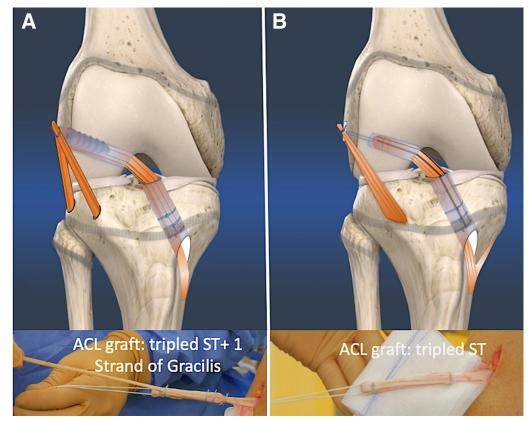

**Fig 1.** Operative technique. Common points: tunnel diameter  $\leq 9$  mm; tibial tunnel = transphyseal; femoral tunnel = intraepiphyseal, no screw in the tibial tunnel. (A) ST/G + G (right knee): ST and G are left pediculated on the tibia. The ACL graft is composed of 3 strands of ST and one strand of G. Femoral fixation is provided by a screw. A double bundle of G is used to reconstruct the ALL, the anterior tunnel is positioned slightly posterior to Gerdy's tubercle, and the posterior tunnel is placed midway between Gerdy's tubercle and the fibular head. (B) ST + FL (right knee): ST is left pediculated on the tibia. The ACL graft is composed of tripled strands of ST. All of the inside femoral sockets were performed, and the graft was fixed with a button. Lateral extra-articular procedure was performed using the fascia lata left pediculated on Gerdy's tubercule and fixed on the femoral side using the wires of the button. (ACL, anterior cruciate ligament; ALL, anterolateral ligament; FL, fascia lata; G, gracilis; ST, semitendinosus.)

trauma. Leg length discrepancy was evaluated clinically by measuring the intermalleolar gap with the patient in the supine position.<sup>45</sup> In the case of clinical suspicion, growth disorders were confirmed using an EOS proto $col^{46}$  (EOS Imaging, Paris, France); the length of the lower limb was the sum of the measurements of the femur and the tibia (with femoral length = from the top of the intercondylar notch to the center of the femoral head and tibial length = from the distal tibial articular surface to the center of the tibial spine).<sup>47</sup> The search for axis disorders of the lower limbs was performed in the same manner.

Two patients could not be clinically reassessed but were interviewed by telephone and answered the various questionnaires sent by e-mail following the telephone interview. One patient who sustained a bilateral ACL rupture during the same trauma was excluded from side-to-side anterior laxity measurements and from the evaluation of growth disorders.

# **Statistical Analysis**

Quantitative variables are expressed as the mean, standard deviation, median, minimum and maximum.

 Table 1. MCID Threshold Scores

Score	MCID
Pedi-IKDC	9.25
Lysholm	12.85
KOOS Symptoms	9.30
KOOS Pain	8.60
KOOS Daily Living	8.10
KOOS Sport	16.25
KOOS Quality of life	14.60

The MCID is calculated with the distributionbased method using half the standard deviation for each delta between preoperative and postoperative outcomes.

KOOS, Knee Injury and Osteoarthritis Outcome Score; MCID, Minimally Clinically Important Difference; Pedi-IKDC, Pedi International Knee Documentation Committee.

Table 2.	PASS	Threshold	Scores	
----------	------	-----------	--------	--

PROMs	PASS	Sensibility (%)	Specificity (%)	AUC
Pedi-IKDC	66.17	66.7	100.0	0.84
Lysholm	86	100.0	88.9	0.96
KOOS Symptoms	45.68	66.7	97.2	0.86
KOOS Pain	88.89	100.0	91.7	0.96
KOOS Daily Living	77.22	66.7	97.2	0.88
KOOS Sport	80	100.0	66.7	0.89
KOOS Quality of Life	75	100.0	80.6	0.93

AUC, area under the curve; KOOS, Knee Injury and Osteoarthritis Outcome Score; PASS, patient acceptable symptoms state; Pedi-IKDC, Pedi International Knee Documentation Committee; PROMs, patientreported outcome measures.

Qualitative variables are expressed as the number and frequency. The exact binomial confidence interval was given for the frequencies of ACL rerupture after surgery. Comparisons between preoperative and post-operative factors were analyzed with the Student *t* test for matched data for normally distributed variables and the Wilcoxon test for nonnormally distributed variables for qualitative data. For quantitative data, the McNemar test for binary data and the Bhapkar test for nominal qualitative data with more than 2 classes were used. The factors associated with the resumption of sports at a lower level after the operation were explored by multinomial logistic regression. Significancy was set at P < .05.

# Calculation of Minimal Clinically Important Differences (MCID) and Patient Acceptable Symptoms State (PASS) Threshold Scores

MCIDs were calculated via the distribution-based method using half the standard deviation for each delta between preoperative and postoperative outcomes (Table 1). The PASS was calculated using an anchor-based method. PASS values were defined via receiver operating characteristic curve analysis. Using the Youden index, the optimal cutoff to maximize sensitivity and specificity for each outcome score was identified. The area under the curve (AUC) was calculated to assess reliability. An AUC value of 0.7 to 0.8 was considered acceptable, and an AUC value greater than 0.8 was considered excellent (Table 2).

# Results

Thirty-nine patients (40 knees) were included with a mean follow-up of 57  $\pm$  10 months (42-74 months). Twenty knees (50%, 20/40) each sustained different operating methods. One knee from method A (2.5%, 1/40) was lost to follow-up and excluded from the post-operative analysis. Five patients (13.2%, 5/38) had a contralateral ACL rupture. Demographic data are summarized in Table 3. The causes of primary injury were 1 road traffic accident (2.5% 1/40), 17 traumas during pivot sports (42.5%, 17/40), and 22 traumas during contact—pivot sports (55%, 22/40). The mean time between accident and surgery was 6.8  $\pm$  8.4 months (0.2; 40.9) (median = 4.3 months); 3 patients (7.5%, 3/40) underwent surgery more than 2 years after the injury.

Twenty-two knees (55%, 22/40) had associated meniscal lesions (10/40 [25%] of the medial meniscus and 13/40 [32.5%] of the lateral meniscus). One knee (2.5%, 1/40) had a lesion of both menisci. Among the medial meniscal lesions, 8 (80%, 8/10) were menisco-capsular lesions.

All medial meniscocapsular lesions were repaired using an all inside suture hook.<sup>48</sup> One failure of medial meniscocapsular repair was recorded (12.5%, 1/8). The patient underwent reoperation at 16.5 months for revision suturing. The 2 other medial meniscal tears were treated by partial meniscectomy (25%, 2/8).

Concerning the lateral meniscus, 9 tears (69%, 9/13) were repaired with an all-inside suture, <sup>49</sup> 3 tears (23%, 3/13) were treated with a partial meniscectomy, and 1 stable tear (8%, 1/13) was left in place. One suture required revision surgery at 44.1 months for partial menisectomy. One (2.5%, 1/40) International Cartilage Repair Society grade 2 cartilage lesion of the medial condyle was recorded.<sup>39</sup>

Clinical and functional results are reported in Table 4. At the last follow-up, anterior and rotational control was significantly improved: the mean side-to-side anterior laxity was 1.7 mm  $\pm$  1.6 (-2-5), 95% of patients had no pivot shift, and no patients complained of rotational instability. Pedi-IKDC, Knee Injury and Osteoarthritis Outcome Score (KOOS), and Lysholm scores were significantly improved. Eighty-nine percent of the patients presented a Pedi-IKDC greater than the

Table 3. Demographic Preoperative Data

	Total $(n = 40)$	Method A (n=20)	Method B (n=20)	P value (A vs B)
Sex (% male)	32 (80%)	14 (70%)	18 (90%)	0.24
Injured side (% left)	23 (58%)	12 (60%)	11 (55%)	1
Average age, y	$13.8 \pm 1.4$ [9.8-16.5]	$13.6 \pm 1.7 \ [9.8-16.5]$	$14 \pm 1.2$ [10.9-16.1]	.35
Average height, cm	$165 \pm 12$ [138-186]	$162 \pm 12$ [141-183]	$167 \pm 11$ [138-186]	.22
Average weight, kg	54 ± 11 [30-85]	51 ± 11 [32-72]	56 ± 12 [30-85]	.07
Average BMI	$19.6 \pm 2.6  [15.1-27.8]$	$19.2 \pm 2.6  [15.1-26.4]$	$20 \pm 2.7$ [15.6-27.8]	.28

BMI, body mass index.

#### Table 4. Comparison of Pre- and Postoperative Data

	Preoperative Data $(n = 39)$	Postoperative Data $(n = 39)$	P Value
Clinical			
examination			
Lachman test			
Hard	1 (3%)	36 (92%)	
Soft	37 (94%)	1 (3%)	<.001
Delayed hard	1 (3%)	2 (5%)	
Pivot shift	. ( )	( )	
0	1 (3%)	37 (95%)	
Glide	7 (18%)	2 (5%)	
++	13 (33%)	0	.04
+++	14 (36%)	0	
Nontestable	4 (10%)	0	
Differential anterior	1 (10 /0)	Ũ	
laxity, mm			
Mean $\pm$ SD	$6.9 \pm 1.2$ [4-10]	$1.7 \pm 1.6$ [-2 to 5]	< 0001
[min-max]	$0.7 \pm 1.2$ [4-10]	1.7 ± 1.0 [ 2 t0 7]	<.0001
Median	7.0	2.0	
Clinical score	7.0	2.0	
Pedi-IKDC (/100)			
Mean $\pm$ SD	50   14 [22 02]	$90 \pm 0.1001$	
	58 ± 14 [33-93]	$89 \pm 9 [66-100]$	
[min-max]	50	02	. 0001
Median	59	93	<.0001
$\geq$ MCID		35 (89%)	
≥PASS		37 (95%)	
KOOS symptom (/100)			
Mean $\pm$ SD [min-max]	81 ± 13 [50-100]	91 ± 14 [36-100]	
Median	82	96	<.0001
>MCID	01	21 (53%)	10001
>PASS		33 (85%)	
KOOS pain (/100)		<i>(02 /0)</i>	
Mean $\pm$ SD	$80 \pm 15$ [39-100]	95 ± 10 [56-100]	
[min-max]	00 ± 15 [57 100]	)) ± 10 [)0 100]	
Median	81	100	<.0001
>MCID	01	25 (64%)	10001
>PASS		34 (87%)	
KOOS daily living		51 (67 /6)	
(/100) Maan   5D	22   12 [E/ 100]	$07 \pm (172, 100)$	
Mean $\pm$ SD	88 ± 13 [56-100]	97 ± 6 [72-100]	
[min-max] Modian	00	100	< 0001
Median	90	100	<.0001
$\geq$ MCID		17 (44%)	
≥PASS		38 (97%)	
KOOS sports (/100)			
Mean $\pm$ SD	$47 \pm 24 \ [0-95]$	85 ± 18 [25-100]	
[min-max]			
Median	45	95	<.0001
$\geq$ MCID		28 (71%)	
$\geq$ PASS		27 (69%)	
KOOS quality of life (/100)			
Mean $\pm$ SD [min-max]	35 ± 24 [0-100]	88 ± 16 [35-100]	
	21	04	< 0001
Median	31	94	<.0001
≥MCID		35 (90%)	
≥PASS		33 (85%)	
Lysholm (/100)			
Mean $\pm$ SD [min-max]	70 ± 15 [40-100]	92 ± 15 [13-100]	
Median	71	95	<.0001

#### Table 4. Continued

	Preoperative Data $(n = 39)$	Postoperative Data $(n = 39)$	P Value
≥MCID		30 (77%)	
$\geq$ PASS		33 (85%)	
Tegner (/10)			
Mean $\pm$ SD	$7.2 \pm 1$ [4-10]	$6.8 \pm 1.8$ [3-10]	
[min-max]			
Median	7.0	7.0	.06

MCID, Minimally Clinically Important Difference; Pedi-IKDC, Pedi International Knee Documentation Committee; PASS, patient acceptable symptoms state; SD, standard deviation.

MCID postoperatively, and 77% presented a Lysholm greater than the MCID (Table 4).

Ninety-two percent (35/38) of the patients returned to sports. Fifteen patients (39%, 15/38) did not return to their initial Tegner level, and 23 (61%, 23/38) returned to an identical or better Tegner level. Among the 15 patients who did not return to their initial Tegner level, 6 (40%, 6/15) had a graft injury or a rupture of the contralateral ACL. There were no predictive factor influencing the return to sports among all those studied (sex, body mass index, preoperative Tegner, meniscal lesion, graft rupture, or contralateral ACL rupture), although having a contralateral ACL rupture or graft rupture was at the edge of significance (P = .05) (Table 5).

Six knees required reoperation (15.4%, 6/39): 1 ACL graft rupture (2.6% [0.06-13.5], 1/39) at the 32.9 months of follow-up, 2 cases for meniscal suture failure (5.3%, 2/38), 2 cases for anterior arthrofibrosis (5.3%, 2/38), and 1 for contralateral epiphysiodesis (2.6%, 1/ 38). Reoperations occurred at a mean 29 months  $\pm$  19 (3; 44). No infection was recorded.

Two cases (5.4%, 2/37) of growth disorders were recorded, one of 1 cm measured clinically but not

Table 5. Multinomial	Logistic Regression:	Parameters
Influencing Return to	Sport	

Tegner Score			
	Postoperative < Pretrauma	Postoperative ≥ Pretrauma	
	(n = 15)	(n = 32)	P Value
Male	11 (73%)	19 (83%)	.62
BMI	$20 \pm 3$ [17-28]	19 ± 2 [15-22]	.37
Preoperative Tegner (/10)	7 ± 1 [6-10]	7 ± 1 [4-10]	.71
Meniscal lesion	8 (53%)	13 (57%)	.94
Graft rupture or contralateral ACL rupture	6 (40%)	0	.05

ACL, anterior cruciate ligament; BMI, body mass index.

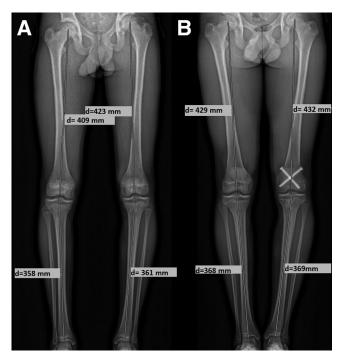

**Fig 2.** Management of the overgrowth of 1.82 cm). (A) EOS radiography showing overgrowth prevailing on the left femur. (B) EOS radiography after distal left femoral epiphysiodesis with 2 screws at the last follow-up showing good recovery of the length. (d, distance.)

perceived by the patient and the second one of 1.8 cm identified clinically and confirmed on the EOS because it was perceived by the patient. In both cases, the operated side was longer than the healthy side without frontal or sagittal deformity. The case of overgrowth of 1.8 cm required surgical epiphysiodesis on the other knee at 40 months postoperatively allowing correction of the deformity (Fig 2). The other patient was treated functionally with foot ortheses. Both patients reported good functional results (PEDI-IKDC= 97.7 for the patient reoperated, 86.21 for the patient with foot orthesis) and stabilized their sports level (Tegner = 8 and 7, respectively) at the last follow-up. All complications are presented according to the 2 subgroups (method A or B) in Table 6.

# Discussion

The most important findings of our study are that combined ACL reconstruction associated with the lateral extra-articular procedure in skeletally immature patients is associated with a low graft rupture rate, and it provides good functional outcomes and a low clinically detectable growth disturbance rate over a medium-term follow-up (mean = 4.8 years).

ACL reconstruction associated with the lateral extraarticular procedure in our series was associated with a low graft rupture rate. Table 7<sup>33-37,50-56</sup> compares our results with those in the literature. Similar series with lateral extra-articular procedure in the pediatric population reported graft failure rates from 0% to 6.6% with similar follow-up.<sup>33-36</sup> Only Willimon et al.<sup>37</sup> reported up to 14% failure with the lateral extra-articular procedure, but the surgical technique included a nonanatomical tibial tunnel. In contrast, a series of isolated ACL reconstructions was associated with greater failure rates, with an average graft rupture rate ranging from 7.1% to 24.6%. These results echo those obtained in the adult population. In 2017, Sonnery-Cottet et al.<sup>31</sup> found graft failure rates of 10.77% for hamstring tendon grafts in isolated ACL reconstruction, 16.77% for bone-patellar tendon-bone grafts, and 4.13% for combined ACL and ALL reconstruction grafts at a mean follow-up of 38.4 months.

The absence of recurrence of ACL injuries may appear to be protective of the knee; however, several studies have raised concerns about the risk of overconstraints induced by anterolateral procedures, particularly when performed in a nonanatomical manner such as during the Lemaire procedure.<sup>57,58</sup> Then caution should be applied when using such a technique in a pediatric population, only a very long-term study, as was already performed in adults,<sup>59</sup> will be able to tell us whether this benefit comes at the expense of an increased risk of osteoarthritis in the external compartment.

The addition of lateral extra-articular procedure was not done at the expense of clinical results. In the literature, the combination has led to good-to-excellent clinical outcomes<sup>33-36</sup> comparable with classical methods<sup>50-53,55,56,60</sup> regarding the mean scores (Table 7) and regarding MCID and PASS. The MCIDs presented in this study showed an excellent

Table 6. Complication Rate According to the Subgroup: Method A (ST+G) or Method B (ST+FL)

Complications	Total $(n = 39)$	Method A $(n = 19)$	Method B $(n = 20)$	P Value (A vs B)
Graft failure	1 (2.6%)	0	1 (5%)	1
Meniscal suture failure	2 (5.1%)	1 (5.3%)	1 (5%)	1
Arthrofibrosis	2 (5.1%)	1 (5.3%)	1 (5%)	1
Growth disorders	2 (5.1%)	1 (5.3%)	1 (5%)	1
With contralateral epiphysiodesis	1 (2.6%)	1 (5.3%)	0	1

FL, fascia lata; G, gracilis; ST, semitendinosus.

	Mean	Lateral Extra-		Femoral Fixation					
	Follow-up,	Articular	Surgical	(F) and Tibial	Graft	Mean	Mean	Mean	Growth
Study	У	Procedure	Technique	Fixation (T)	Rupture	Tegner	Lysholm	IKDC	Disorder
Current study,	4.8	Yes	ST + FL	F: Intraepiphyseal	2.5%	6.8	90	88	5.4%
n = 39			ST/G + G	T: transphyseal					
Lanzetti et al.,	8	Yes	ST/G + G	F: over the top	4.8%	8	94.8	94.8	4.8%
$2020^{33}$ n = 42				T: Intraepiphyseal					
Wilson et al.,	3.2	Yes	ST/G + FL	F: transphyseal	5.3%	NA	NA	91.2	5.5%
$2019^{34}$ n = 61				T: transphyseal					
Roberti di Sarsina	4.5	Yes	ST/G + G	F: over the top	0%	7	100	NA	15%
et al., 2019, <sup>35</sup>				T: Intraepiphyseal					
n = 20									
Kocher et al.,	6.2	Yes	Mac FL	F: over the top	6.6%	7.8	93.4	93.3	0%
$2018^{36}$ n = 137				T: extraosseous					
Willimon et al.,	3	Yes	Mac FL	F: over the top	14%	8	95	96.5	0%
$2015^{37}$ n = 22	_			T: extraosseous					
Fourman et al.,	5	No	ST/G allograft	F: Intraepiphyseal	13.2%	NA	NA	91.3	26.5%
2021 <sup>50</sup>	2.2	N	NY 4	T: Intraepiphyseal	14.20/		N7.4	NY 4	NY 4
Nagai et al., 2020, <sup>51</sup>	2.2	No	NA	F: Over the top	14.3%	NA	NA	NA	NA
n = 35		N	0710	T: transphyseal	24 (0)		N7.4	NY 4	NY 4
Astur et al., 2018, $^{60}$ n = 46	Minimum	No	ST/G	F: transphyseal	24.6%	NA	NA	NA	NA
n = 46 Razi et al., 2019, <sup>52</sup>	0.5	N	CT all a sure for	T: transphyseal	NT A	NT A	NT A	05	2 20/
n = 31 n = 31	6	No	ST allograft	F: Intraepiphyseal T: transphyseal	NA	NA	NA	85	3.2%
II = 31 SFA prospective,	2	No	Multicenter	Multicenter	9%	7.8	93	92	NA
$2018^{54}$ n = 100	2	NO	Municenter	Municemei	9 70	7.0	73	92	NA
(multicenter)									
Dekker et al.,	4	No	ST/G	F: Intraepiphyseal +	19%	NA	NA	NA	NA
$2017^{55}$ n = 112		110	BPTB	transphyseal	1 / /0	1111	1111	1111	
2017, 11-112			DIID	T: transphyseal					
Schmale et al	4	No	4ST	F: transphyseal	13.8%	7	NA	NA	0%
$2014^{56}$ n = 29	-		Allograft	T: transphyseal	- 200 /0				2 /0
			- moBrant						

Table 7. Literature Review of ACL Lesions in Children With Open Physis According to Lateral Extra-Articular Procedure

4ST, quadruple-bundle semitendinosus; ACL, anterior cruciate ligament; BPTB, bone-patellar tendon-bone; FL, fascia lata; G, gracilis; IKDC, International Knee Documentation Committee; NA, not available; ST, semitendinosus.

improvement in the scores most affected by ACL rupture (Pedi-IKDC, KOOS sport, KOOS quality of life and Lysholm). Scores with a low percentage of MCID were those least impacted by the trauma and had excellent PASS (KOOS symptom, KOOS pain, KOOS daily living).

Growth disorders are among the specific complications of ACL surgery in children. The fear of inducing length inequalities or lower-limb axis anomalies of iatrogenic origin has long been a hindrance to surgery.<sup>14,61</sup> In the literature, 3 types of growth disorders have been described.<sup>18</sup> Type A corresponds to growth arrest by epiphysiodesis or by injury to the perichondral ferrule. Type B corresponds to an acceleration of growth of the operated limb, and type C corresponds to slowing of growth by the tenodesis effect, leading to axis disorders of the lower limb. In 2016, Collins et al.<sup>62</sup> performed a meta-analysis of growth disorders after ACL reconstruction in children with growth potential. This meta-analysis analyzing 21 studies (n = 313)found 12.5% growth disorders of all types, including 3.5% type A, 5.8% type B, and 5.1% type C.

In our study, we found that a 5.4% rate of growth disorders, all of which were type B on the femur. This complication is related to local hypervascularization and stimulation of the open physis,<sup>18</sup> which could be caused by the proximity of the tunnel with the physis despite our physeal-sparing method on the femur (Fig 3) None of those 2 growth disorders could be attributed to the anterolateral procedure, as this procedure did not necessitate an extra or a wider femoral tunnel and none of those disturbances were observed on the tibia. The lack of repercussions on the tibia is not a surprise for method B, which did not create any extra tunnel and for method A, in which tunnels are strictly intraepiphyseal. None of the studies presented in Table 7 reported any growth disturbances linked to the anterolateral procedure.

A recent systematic review attempted to evaluate the benefit of the physeal-sparing technique over the transphyseal technique and showed no differences in terms of the incidence of growth disturbances or in terms of graft survivorship.<sup>63</sup> Regarding the 2 overgrowths, the patient who underwent reoperation for

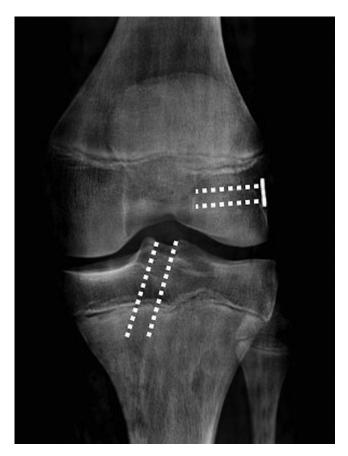

**Fig 3.** Relationship between the physis and the tunnels: a postoperative radiograph of method B (left knee).

epiphysiodesis of the limb obtained very satisfactory results, providing an additional argument in favor of careful monitoring of the growth of young patients.

The creation of a transphyseal tunnel with a diameter less than 9 mm could partly explain the absence of type A complications, as according to Gicquel et al.<sup>64</sup> Our main concern in preoperative care was the risk of teno-epiphysiodesis with genu valgus deformity as described by Kocher et al.<sup>61</sup> due to the fusion of the lateral distal femoral physis. We did not find this complication in our series, suggesting that none of the growth disorders were linked to the tenodesis effect of lateral extra-articular procedure.

For sports practice, we found no significant decrease in the median patients' sporting level. Even though it may seem satisfactory, this result must be interpreted within the age category studied, which naturally tends to improve its Tegner level in the absence of a particular trauma. Indeed, when examining the findings more closely, 39% did not return to their former Tegner level. A large part of this result could be explained by injury to the graft or of the contralateral AC (Table 5). In addition, the high rate of injury of the contralateral knee (13.2%) is a good indicator of the return to sports and is comparable here to the review performed by Magnussen et al.<sup>65</sup> (12.5%). In 2017, Hamrin Senorski et al.<sup>66</sup> found that rupture of the ACL in children with growth potential was an important turning point in their sporting practice and a major obstacle to the practice of sports at an elite level. Indeed, several studies have found results similar to ours and agreed to fix the return to the preinjury level in approximately two-thirds of the patients.<sup>54,67,68</sup> There are multiple reasons for the decrease in sporting level: fear of reliving the initial trauma, rupture of the contralateral ACL, entry into higher education, failure in high-level courses, and an uncomfortable knee at high intensity.<sup>67,68</sup>

Malatray et al.<sup>69</sup> in 2018 advised a systematic inspection through the intercondylar notch to diagnose ramp lesions in ACL-deficient knees. With this technique, they found a 23% rate of such knees in a pediatric population. This result was verified more recently by Sonnery-Cottet et al.<sup>70</sup> and Bernardini et al.,<sup>71</sup> who found respectively a prevalence of 23.9% and 28% of those lesions, very similar to our series (20%). This outcome finally echoes the overall prevalence in the adult population that was evaluated at 23.9% in the largest series evaluating incidence of ramp lesions<sup>72</sup> and 21.9% in a systematic review.<sup>64</sup>

## Limitations

There are some limitations to our study, and the retrospective nature of the study itself is the first limitation. The absence of a previous protocol is the other limit of our study. Thus, the Tanner score was not reported in preoperative care, but all of the patients were evaluated with radiography assessing the physis and bone age. Also, we did not have any systematic orthostatic anteroposterior radiographs of the lower limbs to detect growth disorders. They were only detected clinically, and some of them may have been missed. One of the main limitations of this study is the lack of a control group; we unfortunately could not have a control group because in our institution we usually perform lateral extra-articular procedure in all patients younger than 25 years of age, which is why we chose to present our results within those of the literature.

Two different lateral extra- articular procedures have been used, which increase the heterogeneity of the series. In addition, the small population size limits the ability to draw strong conclusions about rates of complications including graft rupture, and larger studies are needed to determine this.

#### Conclusions

This series of ACL reconstructions combined with 2 different lateral extra-articular procedures in skeletally immature patients demonstrated promising findings. The low rate of observed complications, including graft rupture and growth disturbance, is encouraging, but

the small study population and lack of comparative group precludes reliable conclusions.

# References

- 1. Mohtadi N, Grant J. Managing anterior cruciate ligament deficiency in the skeletally immature individual: A systematic review of the literature. *Clin J Sport Med* 2006;16: 457-464.
- 2. Aichroth PM, Patel DV, Zorrilla P. The natural history and treatment of rupture of the anterior cruciate ligament in children and adolescents. A prospective review. *J Bone Joint Surg Br* 2002;84:38-41.
- **3.** Moksnes H, Engebretsen L, Risberg MA. Management of anterior cruciate ligament injuries in skeletally immature individuals. *J Orthop Sports Phys Ther* 2012;42:172-183.
- **4.** Mizuta H, Kubota K, Shiraishi M, Otsuka Y, Nagamoto N, Takagi K. The conservative treatment of complete tears of the anterior cruciate ligament in skeletally immature patients. *J Bone Joint Surg Br* 1995;77:890-894.
- 5. Moksnes H, Engebretsen L, Risberg MA. Prevalence and incidence of new meniscus and cartilage injuries after a nonoperative treatment algorithm for ACL tears in skeletally immature children: A prospective MRI study. *Am J Sports Med* 2013;41:1771-1779.
- **6.** James EW, Dawkins BJ, Schachne JM, et al. Early operative versus delayed operative versus nonoperative treatment of pediatric and adolescent anterior cruciate ligament injuries: A systematic review and meta-analysis. *Am J Sports Med* 2021;49:4008-4017.
- 7. Shea KG, Pfeiffer R, Wang JH, Curtin M, Apel PJ. Anterior cruciate ligament injury in pediatric and adolescent soccer players: An analysis of insurance data. *J Pediatr Orthop* 2004;24:623-628.
- **8.** Parkkari J, Pasanen K, Mattila VM, Kannus P, Rimpelä A. The risk for a cruciate ligament injury of the knee in adolescents and young adults: A population-based cohort study of 46 500 people with a 9 year follow-up. *Br J Sports Med* 2008;42:422-426.
- **9.** Maffulli N, Del Buono A. Anterior cruciate ligament tears in children. *Surgeon* 2013;11:59-62.
- Stracciolini A, Casciano R, Levey Friedman H, Meehan WP, Micheli LJ. Pediatric sports injuries: An age comparison of children versus adolescents. *Am J Sports Med* 2013;41:1922-1929.
- 11. Morgan MD, Salmon LJ, Waller A, Roe JP, Pinczewski LA. Fifteen-year survival of endoscopic anterior cruciate ligament reconstruction in patients aged 18 years and younger. *Am J Sports Med* 2016;44:384-392.
- Shea KG, Grimm NL, Ewing CK, Aoki SK. Youth sports anterior cruciate ligament and knee injury epidemiology: Who is getting injured? In what sports? When? *Clin Sports Med* 2011;30:691-706.
- **13.** Dodwell ER, Lamont LE, Green DW, Pan TJ, Marx RG, Lyman S. 20 years of pediatric anterior cruciate ligament reconstruction in New York State. *Am J Sports Med* 2014;42:675-680.
- 14. Ramski DE, Kanj WW, Franklin CC, Baldwin KD, Ganley TJ. Anterior cruciate ligament tears in children and adolescents: A meta-analysis of nonoperative versus

operative treatment. *Am J Sports Med* 2014;42(11): 2769-2776.

- **15.** Andernord D, Desai N, Björnsson H, Ylander M, Karlsson J, Samuelsson K. Patient predictors of early revision surgery after anterior cruciate ligament reconstruction: A cohort study of 16,930 patients with 2-year follow-up. *Am J Sports Med* 2015;43:121-127.
- **16.** Webster KE, Feller JA. Exploring the high reinjury rate in younger patients undergoing anterior cruciate ligament reconstruction. *Am J Sports Med* 2016;44:2827-2832.
- 17. Hansson F, Moström EB, Forssblad M, Stålman A, Janarv PM. Long-term evaluation of pediatric ACL reconstruction: High risk of further surgery but a restrictive postoperative management was related to a lower revision rate. *Arch Orthop Trauma Surg* 2022;142: 1951-1961.
- **18.** Chotel F, Henry J, Seil R, Chouteau J, Moyen B, Bérard J. Growth disturbances without growth arrest after ACL reconstruction in children. *Knee Surg Sports Traumatol Arthrosc* 2010;18:1496-1500.
- **19.** Ardern CL, Ekås GR, Grindem H, et al. 2018 International Olympic Committee consensus statement on prevention, diagnosis and management of paediatric anterior cruciate ligament (ACL) injuries. *Br J Sports Med* 2018;52:422-438.
- 20. Lemme NJ, Yang DS, Barrow B, O'Donnell R, Daniels AH, Cruz AI. Risk factors for failure after anterior cruciate ligament reconstruction in a pediatric population: A prediction algorithm. Orthop J Sports Med 2021;9: 2325967121991165.
- **21.** Sonnery-Cottet B, Lutz C, Daggett M, et al. The involvement of the anterolateral ligament in rotational control of the knee. *Am J Sports Med* 2016;44:1209-1214.
- **22.** Samuelsen BT, Webster KE, Johnson NR, Hewett TE, Krych AJ. Hamstring autograft versus patellar tendon autograft for ACL reconstruction: Is there a difference in graft failure rate? A meta-analysis of 47,613 patients. *Clin Orthop Relat Res* 2017;475:2459-2468.
- **23.** Segond P. *Recherches Cliniques et Expérimentales Sur Les Épanchements Sanguins Du Genou Par Entorse*. Paris: Aux Bureaux du progrès médical, 1879.
- 24. Murgier J, Devitt BM, Sevre J, Feller JA, Cavaignac E. The origin of the knee anterolateral ligament discovery: A translation of Segond's original work with commentary. *Arthroscopy* 2019;35:684-690.
- **25.** Claes S, Vereecke E, Maes M, Victor J, Verdonk P, Bellemans J. Anatomy of the anterolateral ligament of the knee. *J Anat* 2013;223:321-328.
- **26.** Ferretti A, Monaco E, Fabbri M, Maestri B, De Carli A. Prevalence and classification of injuries of anterolateral complex in acute anterior cruciate ligament tears. *Arthroscopy* 2017;33:147-154.
- 27. Song Y, Yang JH, Choi WR, Lee JK. Magnetic resonance imaging-based prevalence of anterolateral ligament abnormalities and associated injuries in knees with acute anterior cruciate ligament injury. *J Knee Surg* 2019;32: 866-871.
- 28. Lutz C, Sonnery-Cottet B, Niglis L, Freychet B, Clavert P, Imbert P. Behavior of the anterolateral structures of the knee during internal rotation. *Orthop Traumatol Surg Res* 2015;101:523-528.

- 29. Sonnery-Cottet B, Vieira TD, Ouanezar H. Anterolateral ligament of the knee: Diagnosis, indications, technique, outcomes. *Arthroscopy* 2019;35:302-303.
- **30.** Littlefield CP, Belk JW, Houck DA, et al. The anterolateral ligament of the knee: An updated systematic review of anatomy, biomechanics, and clinical outcomes. *Arthroscopy* 2021;37:1654-1666.
- **31.** Sonnery-Cottet B, Saithna A, Cavalier M, et al. Anterolateral ligament reconstruction is associated with significantly reduced ACL graft rupture rates at a minimum follow-up of 2 years: A prospective comparative study of 502 patients from the SANTI study group. *Am J Sports Med* 2017;45:1547-1557.
- **32.** Sonnery-Cottet B, Haidar I, Rayes J, et al. Long-term graft rupture rates after combined ACL and anterolateral ligament reconstruction versus isolated ACL reconstruction: A matched-pair analysis from the SANTI study group. *Am J Sports Med* 2021;49:2889-2897.
- **33.** Lanzetti RM, Pace V, Ciompi A, et al. Over the top anterior cruciate ligament reconstruction in patients with open physes: A long-term follow-up study. *Int Orthop* 2020;44:771-778.
- 34. Wilson PL, Wyatt CW, Wagner KJ, Boes N, Sabatino MJ, Ellis HB. Combined transphyseal and lateral extraarticular pediatric anterior cruciate ligament reconstruction: A novel technique to reduce ACL reinjury while allowing for growth. *Am J Sports Med* 2019;47:3356-3364.
- **35.** Roberti di Sarsina T, Macchiarola L, Signorelli C, et al. Anterior cruciate ligament reconstruction with an allepiphyseal "over-the-top" technique is safe and shows low rate of failure in skeletally immature athletes. *Knee Surg Sports Traumatol Arthrosc* 2019;27:498-506.
- **36.** Kocher MS, Heyworth BE, Fabricant PD, Tepolt FA, Micheli LJ. Outcomes of physeal-sparing ACL reconstruction with iliotibial band autograft in skeletally immature prepubescent children. *J Bone Joint Surg Am* 2018;100:1087-1094.
- **37.** Willimon SC, Jones CR, Herzog MM, May KH, Leake MJ, Busch MT. Micheli Anterior cruciate ligament reconstruction in skeletally immature youths: A retrospective case series with a mean 3-year follow-up. *Am J Sports Med* 2015;43:2974-2981.
- **38.** Sonnery-Cottet B, Daggett M, Helito CP, Fayard JM, Thaunat M. Combined anterior cruciate ligament and anterolateral ligament reconstruction. *Arthrosc Tech* 2016;5:e1253-e1259.
- **39.** Muller B, Willinge GJA, Zijl JAC. Minimally invasive modified Lemaire tenodesis. *Arthrosc Tech* 2021;10: e29-e36.
- **40.** Tegner Y, Lysholm J. Rating systems in the evaluation of knee ligament injuries. *Clin Orthop Relat Res* 1985;198: 43-49.
- **41.** Greulich WW, Pyle SI. *Radiographic atlas of skeletal development of the hand and wrist*. Stanford, CA: Stanford University Press, 1959.
- **42.** Lysholm J, Gillquist J. Evaluation of knee ligament surgery results with special emphasis on use of a scoring scale. *Am J Sports Med* 1982;10:150-154.
- **43.** Kocher MS, Smith JT, Iversen MD, et al. Reliability, validity, and responsiveness of a modified International Knee Documentation Committee Subjective Knee Form

(Pedi-IKDC) in children with knee disorders. *Am J Sports Med* 2011;39:933-939.

- **44.** Nasreddine AY, Connell PL, Kalish LA, et al. The Pediatric International Knee Documentation Committee (Pedi-IKDC) Subjective Knee Evaluation Form: Normative data. *Am J Sports Med* 2017;45:527-534.
- **45.** Terry MA, Winell JJ, Green DW, et al. Measurement variance in limb length discrepancy: Clinical and radiographic assessment of interobserver and intraobserver variability. *J Pediatr Orthop* 2005;25:197-201.
- **46.** Lecoanet P, Vargas M, Pallaro J, Thelen T, Ribes C, Fabre T. Leg length discrepancy after total hip arthroplasty: Can leg length be satisfactorily controlled via anterior approach without a traction table? Evaluation in 56 patients with EOS 3D. *Orthop Traumatol Surg Res* 2018;104:1143-1148.
- **47.** Clavé A, Maurer DG, Nagra NS, Fazilleau F, Lefèvre C, Stindel E. Reproducibility of length measurements of the lower limb by using EOS<sup>™</sup>. *Musculoskelet Surg* 2018;102: 165-171.
- **48.** Thaunat M, Jan N, Fayard JM, et al. Repair of meniscal ramp lesions through a posteromedial portal during anterior cruciate ligament reconstruction: Outcome study with a minimum 2-year follow-up. *Arthroscopy* 2016;32: 2269-2277.
- **49.** Foissey C, Thaunat M, Fayard JM. All-inside double-sided suture repair for longitudinal meniscal tears. *Arthrosc Tech* 2021;10:e2043-e2048.
- **50.** Fourman MS, Hassan SG, Roach JW, Grudziak JS. Anatomic all-epiphyseal ACL reconstruction with "inside-out" femoral tunnel placement in immature patients yields high return to sport rates and functional outcome scores a minimum of 24 months after reconstruction. *Knee Surg Sports Traumatol Arthrosc* 2021;29: 4251-4260.
- **51.** Nagai K, Rothrauff BB, Li RT, Fu FH. Over-the-top ACL reconstruction restores anterior and rotatory knee laxity in skeletally immature individuals and revision settings. *Knee Surg Sports Traumatol Arthrosc* 2020;28:538-543.
- **52.** Razi M, Moradi A, Safarcherati A, et al. Allograft or autograft in skeletally immature anterior cruciate ligament reconstruction: A prospective evaluation using both partial and complete transphyseal techniques. *J Orthop Surg Res* 2019;14:85.
- **53.** Longo UG, Ciuffreda M, Casciaro C, et al. Anterior cruciate ligament reconstruction in skeletally immature patients: A systematic review. *Bone Joint J* 2017;99-B: 1053-1060.
- 54. Geffroy L, Lefevre N, Thevenin-Lemoine C, et al. Return to sport and re-tears after anterior cruciate ligament reconstruction in children and adolescents. *Orthop Traumatol Surg Res* 2018;104:S183-S188.
- **55.** Dekker TJ, Godin JA, Dale KM, Garrett WE, Taylor DC, Riboh JC. Return to sport after pediatric anterior cruciate ligament reconstruction and its effect on subsequent anterior cruciate ligament injury. *J Bone Joint Surg Am* 2017;99:897-904.
- **56.** Schmale GA, Kweon C, Larson RV, Bompadre V. High satisfaction yet decreased activity 4 years after transphyseal ACL reconstruction. *Clin Orthop Relat Res* 2014;472:2168-2174.

- **57.** Neri T, Dabirrahmani D, Beach A, et al. Different anterolateral procedures have variable impact on knee kinematics and stability when performed in combination with anterior cruciate ligament reconstruction. *J ISAKOS* 2021;6:74-81.
- 58. Ahn JH, Koh IJ, McGarry MH, Patel NA, Lin CC, Lee TQ. Double-bundle anterior cruciate ligament reconstruction with lateral extra-articular tenodesis is effective in restoring knee stability in a chronic, complex anterior cruciate ligament-injured knee model: A cadaveric biomechanical study. *Arthroscopy* 2021;37:2220-2234.
- **59.** Castoldi M, Magnussen RA, Gunst S, et al. A randomized controlled trial of bone-patellar tendon-bone anterior cruciate ligament reconstruction with and without lateral extra-articular tenodesis: 19-year clinical and radiological follow-up. *Am J Sports Med* 2020;48:1665-1672.
- **60.** Astur DC, Cachoeira CM, da Silva Vieira T, Debieux P, Kaleka CC, Cohen M. Increased incidence of anterior cruciate ligament revision surgery in paediatric verses adult population. *Knee Surg Sports Traumatol Arthrosc* 2018;26:1362-1366.
- **61.** Kocher MS, Saxon HS, Hovis WD, Hawkins RJ. Management and complications of anterior cruciate ligament injuries in skeletally immature patients: Survey of the Herodicus Society and The ACL Study Group. *J Pediatr Orthop* 2002;22:452-457.
- **62.** Collins MJ, Arns TA, Leroux T, et al. Growth abnormalities following anterior cruciate ligament reconstruction in the skeletally immature patient: A systematic review. *Arthroscopy* 2016;32:1714-1723.
- **63.** Pierce TP, Issa K, Festa A, Scillia AJ, McInerney VK. Pediatric anterior cruciate ligament reconstruction: A systematic review of transphyseal versus physeal-sparing techniques. *Am J Sports Med* 2017;45:488-494.
- 64. Gicquel P, Geffroy L, Robert H, et al. MRI assessment of growth disturbances after ACL reconstruction in children with open growth plates—Prospective multicenter study of 100 patients. *Orthop Traumatol Surg Res* 2018;104: S175-S181.

- **65.** Magnussen RA, Meschbach NT, Kaeding CC, Wright RW, Spindler KP. ACL Graft and contralateral ACL tear risk within ten years following reconstruction: A systematic review. *JBJS Rev* 2015;3(1).
- **66.** Hamrin Senorski E, Seil R, Svantesson E, et al. "I never made it to the pros..." Return to sport and becoming an elite athlete after pediatric and adolescent anterior cruciate ligament injury Current evidence and future directions. *Knee Surg Sports Traumatol Arthrosc* 2018;26: 1011-1018.
- **67.** Webster KE, Feller JA, Whitehead TS, Myer GD, Merory PB. Return to sport in the younger patient with anterior cruciate ligament reconstruction. *Orthop J Sports Med* 2017;5:2325967117703399.
- **68.** Kamath GV, Murphy T, Creighton RA, Viradia N, Taft TN, Spang JT. Anterior Cruciate ligament injury, return to play, and reinjury in the elite collegiate athlete: Analysis of an NCAA Division I cohort. *Am J Sports Med* 2014;42: 1638-1643.
- **69.** Malatray M, Raux S, Peltier A, Pfirrmann C, Seil R, Chotel F. Ramp lesions in ACL deficient knees in children and adolescent population: A high prevalence confirmed in intercondylar and posteromedial exploration. *Knee Surg Sports Traumatol Arthrosc* 2018;26:1074-1079.
- **70.** Sonnery-Cottet B, Praz C, Rosenstiel N, et al. Epidemiological evaluation of meniscal ramp lesions in 3214 anterior cruciate ligament—injured knees from the SANTI Study Group database: A risk factor analysis and study of secondary meniscectomy rates following 769 ramp repairs. *Am J Sports Med* 2018;46:3189-3197.
- Bernardini I, N'Dele D, Faruch Bilfeld M, et al. Prevalence and detection of meniscal ramp lesions in pediatric anterior cruciate ligament-deficient knees. *Am J Sports Med* 2021;49:1822-1826.
- 72. Kunze KN, Wright-Chisem J, Polce EM, DePhillipo NN, LaPrade RF, Chahla J. Risk factors for ramp lesions of the medial meniscus: A systematic review and meta-analysis. *Am J Sports Med* 2021;49:3749-3757.