IMAGE OF THE MONTH



A case of COVID-19 lung infection first detected by [18F]FDG PET-CT

H. Amini ¹ · G. Divband ¹ · Z. Montahaei ¹ · T. Dehghani ¹ · H. Kaviani ^{1,2} · Z. Adinehpour ¹ · R. Akbarian Aghdam ^{1,3} · A. Rezaee ¹ · R. Vali ⁴

Received: 18 March 2020 / Accepted: 7 April 2020 / Published online: 25 April 2020 © Springer-Verlag GmbH Germany, part of Springer Nature 2020

An 82-year-old man with a history of the adenocarcinoma of colon who had undergone sigmoidectomy followed by adjuvant chemotherapy 8 years ago presented with fatigue and myalgia for 10 days. On laboratory work-up, mildly elevated carcinoembryonic antigen (CEA = 9.8 ng/mL, normal range up to 5 ng/mL) was detected. Total colonoscopy showed no remarkable finding. The patient was therefore referred to our institute to obtain an [18F]FDG PET-CT scan for evaluation of recurrence. [18F]FDG PET-CT scan was performed per institutional standard protocol. On [18F]FDG PET-CT scan (a, MIP image), no hypermetabolic focus was detected in the pelvic or abdominal areas to suggest a malignant focus; physiologic activity was seen in the bowel (black arrow). There were, however, foci of moderate to severely increased FDG activity with an SUVmax of 8.6 (SUVmax ranging from 1.5 to 8.6 in the left lung and 1.2 to 8.3 in the right lung) in both lungs (a, MIP image; b-d, axial fused PET-CT; red arrows) corresponding to the multiple peripheral bilateral pulmonary patchy ground-glass opacities on CT (e-g, axial CT; green arrows) with hypermetabolic mediastinal lymph nodes (SUVmax of 4.5). Despite lack of typical symptoms of coronavirus disease 2019 (COVID-19) infection, the morphological pattern on computed tomography was highly suggestive of

a COVID-19 infection, given the recent outbreak of this novel coronavirus globally [1].

The patient was admitted and received supportive care. Four days later, the suspicion of coronavirus 2 (SARS-CoV-2) lung infections was confirmed by polymerase chain reaction showing COVID-19. Increased FDG activity has been recently reported in COVID-19 pulmonary infection [2, 3]. However, in this case, the patient did not have any specific symptoms to suggest a COVID-19 infection. With the pandemic status of COVID-19, it is not unexpected that patients with cancers who are referred for [18F]FDG PET-CT have already been exposed to or contacted this virus. Therefore, nuclear medicine centers should follow institutional screening processes and should follow their jurisdictional safety recommendations when scanning any potentially infected COVID-19 patients (https:// www.who.int/publications-detail/coronavirus-disease-(covid-19)-outbreak-rights-roles-and-responsibilities-of-healthworkers-including-key-considerations-for-occupational-safetyand-health, https://www.eanm.org/covid19-info-centre/). Additionally, Front-line staff should familiarize themselves with the pattern of COVID-19 infection on CT images to quickly identify infected patients in order to efficiently manage their care, and to ensure the safety of clinical staff, and the public.

This article is part of the Topical Collection on Image of the month

R. Vali reza.vali@sickkids.ca

- ¹ Khatam PET-CT Center, Khatam Hospital, Tehran, Iran
- Department of Oral and Maxillofacial Radiology, Tehran University of Medical Sciences, Tehran, Iran
- Department of Nuclear Medicine, Imam Hosein Hospital, Shahid Beheshti, University of Medical Sciences, Tehran, Iran
- ⁴ The Hospital for Sick Children, Toronto, ON M3B 1S5, Canada



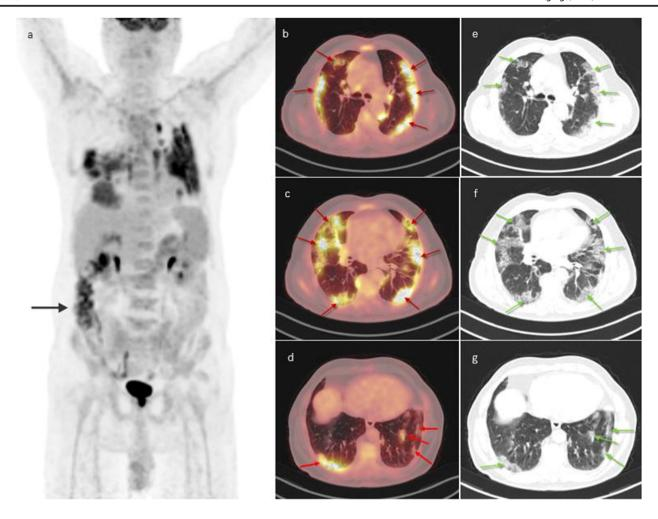

Compliance with ethical standards

Conflict of interest The authors declare that they have no conflicts of interest.

Informed consent Informed consent was obtained from the participant for publication of this case report.

References

 Li Y, Xia L. Coronavirus disease 2019 (COVID-19): role of chest CT in diagnosis and management. Am J Roentgenol. 1–7. https://doi. org/10.2214/AJR.20.22954.

- Qin C, Liu F, Yen T, et al. 18F-FDG PET/CT findings of COVID-19: a series of four highly suspected cases. Eur J Nucl Med Mol Imaging. 2020;47:1281–6. https://doi.org/10.1007/s00259-020-04734-w.
- Zou S, Zhu X. FDG PET/CT of COVID-19. Images in Radiology. Published Online: Mar 6 2020 https://doi.org/10.1148/radiol. 2020200770.

Publisher's note Springer Nature remains neutral with regard to jurisdictional claims in published maps and institutional affiliations.

