

Programmed Death 1 (PD-1) and PD-1 Ligand (PD-L1) Expression in Chronic Apical Periodontitis

- D Ronan Jacques Rezende DELGADO, D Claudia Ramos PINHEIRO, D Thaís Helena GASPAROTO,
- 💿 Carla Renata SIPERT, 💿 Ivaldo Gomes de MORAES†, 💿 Roberto Brandão GARCIA,
- D Clóvis Monteiro BRAMANTE, D Norberti BERNARDINELI, D Celso Kenji NISHIYAMA,
- 🔟 João Santana da SILVA, 🔟 Sérgio Aparecido TORRES, 🕩 Gustavo Pompermaier GARLET,

Ana Paula CAMPANELLI

ABSTRACT

Objective: This study aimed to examine programmed death protein 1 (PD-1) and programmed death ligand 1 (PD-L1) expression on leukocytes from chronic apical periodontitis, and to determine the levels of cytokines in the apical periodontitis lesions.

Methods: Leukocytes from healthy gingival tissue (n=16) and chronic apical periodontitis (n=10) were evaluated using flow cytometry. The PD-1 and PDL-1 expressions were evaluated using flow cytometry. The cytokine levels were evaluated by enzyme-linked immunosorbent assay. Data were analyzed using one-way ANOVA. The statistical significance level was set at P<0.05.

Results: Results showed that the apical periodontitis lesions are more infiltrated by PD-1⁺ and PDL1⁺ lymphocytes than the control samples. In addition, the PDL-1 expression was detected on macrophages in the apical periodontitis lesions, and was significantly higher compared to leukocytes from healthy gingival tissue. The IFN- γ , TGF- β , IL-10, and TNF- α levels were significantly higher in the apical periodontitis lesions compared to control samples.

Conclusion: The PD-1, PD-L1, and CTLA-4 molecules are evident in apical periodontitis, and can be an important immune checkpoint in chronic periapical periodontitis.

Keywords: Chronic periapical periodontitis, cytokines, lymphocytes, PD-1, PDL-1

HIGHLIGHTS

- Chronic inflammatory immune response leads to exhaustion or depletion of effector T cells.
- Recent studies have suggested that engagement of PD-1 with their ligands, PD-L1 and PD-L2, im-pairs effector T-cell function resulting in an exhaus-tion phenotype.
- The correlation between co-inhibitory receptors and T-cell exhaustion in chronic apical periodontitis has not been described.
- PD-1 and PD-L1 are expressed at higher levels by CD4⁺T cells during chronic apical periodontitis.
- PD-1 signals may have an inhibitory effect on T-cell activation during chronic apical periodontitis.

INTRODUCTION

Root canal infection occurs because of tissue necrosis caused by the inflammatory response of the pulp to invading bacteria fromcaries or dental trauma (1). Infection is controlled by adaptive immune response, and unbalanced immune response is described as an important determinant in the disease outcome (2). Chronic infections in general are difficult to overcome because long inflammatory immune response leads to exhaustion or depletion of effector T cells (3). Failure to eliminate the pathogen results in loss of effector functions by T cells, such as reduced proliferative potential

and cytokine secretion [i.e. interleukin (IL) 2, tumor-necrosis factor (TNF), and interferon gamma (IFN- γ)] (4). T-cell exhaustion has been described in many experimental models of disease and in humans with chronic infections or cancer (4). The most well defined feature of exhausted T cells is their expression of multiple co-inhibitory receptors, which in turn highly correlates with their degree of unresponsiveness (5). Co-inhibitory molecules associated with exhausted T cells include programmed death protein 1 (PD-1), TIM3, CTLA-4, BTLA, CD160, LAG3, and 2B4 (5).

Please cite this article as: Delgado RJR, Pinheiro CR, Gasparoto TH, Sipert CR, Moraes IG (†Deceased June 20, 2018), Garcia RB, Bramante CM, Bernardineli N, Nishiyama CK, Silva JS, Torres SA, Garlet GP, Campanelli AP. Programmed Death 1 (PD-1) and PD-1 Ligand (PD-L1) Expression in Chronic Apical Periodontitis. Eur Endod J 2019; 4: 3-8

From the Department of Biological Sciences (A.P.C. 🖂 apcampan@ usp.br, R.J.R.D., C.R.P., T.H.G., S.A.T., G.P.G.), Bauru School of Dentistry, University of São Paulo, Bauru, Brazil; Department of Restorative Dentistry (C.R.S.), Discipline of Endodontics, Dental School, University of São Paulo, São Paulo, SP, Brazil; Department of Operative Dentistry (I.G.M.), Endodontics and Dental Materials, Bauru School of Dentistry, University of São Paulo, Bauru, Brazil; Department of Endodontics Division (C.K.N.), Scientific Coordinator of Endodontics Specialty, Dentistry Postgraduate Center, CPO Uningá, Bauru, Sao Paulo, Brazil; Department of Biochemistry and Immunology (J.S.S.), School of Medicine of Ribeirão Preto-University of São Paulo, Ribeirão Preto, SP, Brazil

Received 04 September 2018, last revision received 20 October 2018, accepted 26 November 2018

Published online: 05 February 2019DOI 10.14744/eej.2018.46330

PD-1 is a negative regulator of T-cell activation (6), and is a characteristic marker of exhausted T cells during chronic infections (4, 7). Blockade of PD-1 has been suggested as an approach to enhance T-cell responses and control viral infections (8, 9). PD-1 is expressed on CD4⁺ T cells, CD8⁺ T cells, natural killer T cells, B cells, and activated monocytes. It negatively regulates T-cell receptor signals (10). PD-1 interacts with the B7H1 (programmed death ligand 1, PD-L1) and B7-DC (programmed death ligand 2, PD-L2) (3, 5, 10). PD-L1 is expressed by APCs, and its expression is upregulated by IFN-y, IL-12, GM-CSF, and IL-4 (3, 5, 10). Upon engagement by its ligand (PD-L1) or PDL-2), the PD-1 signals lead to the inhibition of T-cell proliferation and downregulation of cytokine production (3, 5, 10). The PD-1 pathways play an important role in T-cell exhaustion during HIV infection (9). Blocking the PD-1 signaling during animal models improves survival (11). The PD-1 signaling has a critical role in limiting the effectiveness of antigen-specific T cells during other persisting infections and cancer (12). However, the correlation between PD-1 signals and T-cell exhaustion in lesions from patients with chronic apical periodontitis has not been described.

Considering apical periodontitis as a long-lasting inflammatory disease, it seems reasonable to hypothesize the mechanisms involved with occurrence of exhausted T lymphocytes at such lesions. The purpose of this study was to analyze the potential participation of PD-1 in the development of human chronic apical periodontitis. Our hypothesis was that bacterial persistence and chronic pulp infection is facilitated by exhaustion of T cells that express the inhibitory receptor PD-1.

MATERIALS AND METHODS

Patients with apical periodontitis and healthy volunteers

This study was approved by the Institutional Review Boards at the University of São Paulo (School of Dentistry of Bauru). Written informed consent regarding the use of specimens was given by all volunteers. All studies were performed in accordance with the relevant guidelines and regulations. Sixteen patients with chronic apical periodontitis (six men and ten women; age range 41-69 years, mean age=58.42±2.25 years) participated in the study. Radiographic examination was per-formed to evaluate the presence of periapical pathology (13). Samples were collected from patients referred to the Endodon-tics Clinic of School of Dentistry of Bauru (FOB/USP) and Post-graduate Endodontics Clinic of CPO Uningá Bauru/ Brazil for root canal therapy. Medically compromised patients (i.e. those using systemic antibiotics, anti-inflammatory drugs, and hor-mone therapy) and patients with preexisting conditions such as periodontal disease, and pregnant or lactating women were excluded from the study. At the time of surgery, one part of the tissue sample was sent to histopathological analysis, and the other part was sent to isolation of leukocytes and super-natant collection. The samples from 16 lesions were diagnosed as cysts (n=4) and granulomas (n=12). Samples of healthy periodontal tissues were used as control samples and taken from patients undergoing procedures unrelated to periodontal dis-ease, such as the extraction of premolars for orthodontic rea-sons (n=10, five men and five women; age range 27-60 years).

Isolation of leukocytes

To characterize the leukocytes present in the lesion site, the samples of periodontal tissue collected from patients were incubated with 50 μ g/mL collagenase (Boehringer Ingelheim Chemicals, São Paulo, Brazil) at 37°C for 60 min. One cycle of cellular dissociation were performed for 4 min using a Medimachine (BD Biosciences, CA, USA). The tissue homogenates were briefly centrifuged, and the cell suspension was passed through a 30 μ m cell strainer using the plunger from a 2 ml syringe (BD Bioscience). All cell counts were determined using a Neubauer chamber. Dead cells were excluded on the basis of trypan blue staining (14).

Flow cytometry analysis

Single cell suspensions isolated from human periodontal tissue were used for flow cytometry analysis. Cells were stained with surface antibodies (eBiosciences, San Diego, CA, USA) as previously described (14). Fixed cell suspensions were collected using FACSCalibur flow cytometer (BD Immunocytometry Systems, Franklin Lakes, NJ). Data were analyzed using CellQuest software (BD Biosciences).

ELISA

IFN- γ , TGF- β , and IL-10 were determined in whole periodontal tissue homogenates using a standardized sandwich ELISA technique, according to the manufacturer's instructions (BD Pharmingen Corp., San Diego, CA).

Statistical analysis

All results were expressed as mean±SEM. One-way ANOVA was used for statistical analysis of all experiments to determine the difference between the apical periodontitis lesions and healthy samples (controls). Data analysis was performed using the GraphPad Prism 5 software (GraphPad Software, Inc, La Jolla, CA, USA). All values were considered significantly different at P<0.05.

RESULTS

Phenotypic characterization of leukocytes in the gingival tissue from patients with chronic apical periodontitis

Flow cytometry examination showed higher leukocytes numbers isolated from the apical periodontitis lesions when compared with healthy control gingival tissue (Fig. 1a). Analysis of apical periodontitis tissue confirmed that most leukocyte cells (75.3%) were CD3⁺ T cells. Among CD3⁺ cells, the proportion of CD4⁺ T cells was higher in the apical periodontitis lesions compared to control samples (Fig. 1b). Results showed similar frequencies of CD8⁺ T cells, B cells (CD19⁺), and macrophages (CD14+) in the lesions of apical periodontitis and control samples (Fig. 1b). Frequencies of CD4⁺ T cells expressing CD45RO, CD25, and CTLA-4 were significantly higher in the apical periodontitis lesions than in cells from the control samples (Fig. 2a). In addition, only CD8⁺ CTLA-4 frequencies were significantly higher in the chronic apical periodontitis lesions compared to cells from control samples (Fig. 2b). Interestingly, the CD28 expression was lower in CD8⁺ T cells from chronic apical periodontitis. Our data indicate that apical periodontitis leads to higher amounts of infiltrating leukocytes in tissue, especially

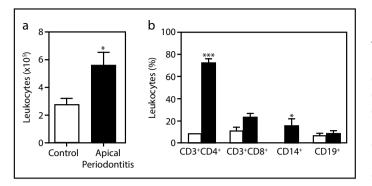

Figure 1. Apical periodontitisis associated within creased immune cell infiltration in lesions. The frequencies of total leukocytes, macrophages, and B and T cells were determined using immunostaining and FACS analysis. (a) The absolute number of leukocytes isolated of the control tissue (n=10, open bar) and apical periodontal lesions (n=10, closed bar). (b) Bars show the frequencies of T cells (CD3⁺ CD4⁺ and CD3⁺ CD8⁺), B lymphocytes (CD19⁺), or macrophages (CD14⁺) isolated of apical lesions. Data are mean±SEM. *P<0.05, ***P<0.001

CD4⁺ T cells, compared to healthy tissues. Isolated lymphocytes from apical periodontitis displayed activated phenotype in the collected samples.

PD-1 expression in leukocytes from patients with apical periodontitis

To investigate the possible participation of costimulatory molecules in T-cell exhaustion, we evaluated the expression of PD-1 in leukocytes isolated from healthy and chronic apical periodontitis tissues. In freshly isolated CD4⁺ T cells, the expression of PD-1 was significantly higher (P<0.01) than in leukocytes from healthy gingival tissue (Fig. 3c). The percentage of CD8⁺PD-1⁺ T cells was higher in apical lesions than in healthy tissues (Fig. 3c). PD-L1 is a major co-inhibitory molecule identified on stromal cells of lymphoid and non-lymphoid organs (3). When we analyzed the PDL-1 expression, the results show higher frequencies of T cells and macrophages expressed PDL-1 in apical periodontitis samples (Fig. 3d). Moreover, macrophages showed higher PDL-1 expression than other immune cells analyzed.

Cytokines were increased in chronic apical periodontitis

Chronic infections support the induction of terminally differentiated T cells that shows reduced capacity to produce cytokine (15). The identification of cytokines profiles in chronic periapical periodontitis could provide clues that specific mediators are involved in the development of this chronic infec-

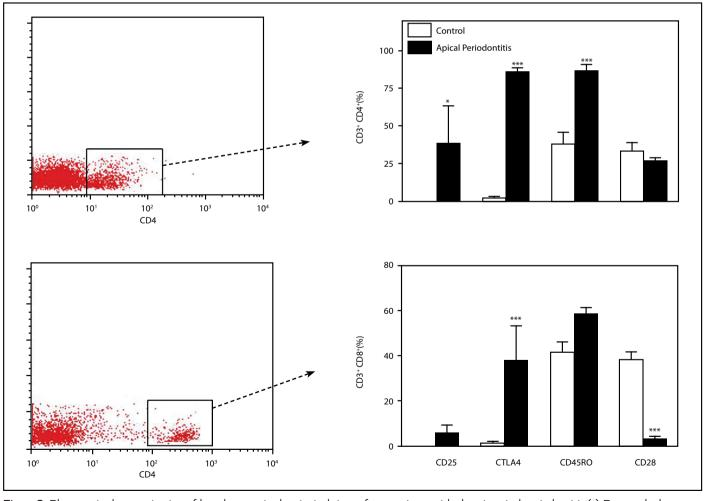

Figure 2. Phenotypic characterization of lymphocytes in the gingival tissue from patients with chronic apical periodontitis.(a) Bar graph shows expression of CD25, CTLA-4, CD45RO, and CD28 in CD4⁺ T lymphocytes, and histogram shows gated CD4⁺ T cells isolated of apical lesions. (b) Bar graph shows expression of CD25, CTLA-4, CD45RO, and CD28 in CD28 in CD8⁺ T lymphocytes, and histogram shows gated CD8⁺T cells isolated of apical defined of apical lesions. (b) Bar graph shows expression of CD25, CTLA-4, CD45RO, and CD28 in CD8⁺ T lymphocytes, and histogram shows gated CD8⁺T cells isolated of apical defined of apical lesions. Data are mean \pm SEM. *P<0.001; ***P<0.001

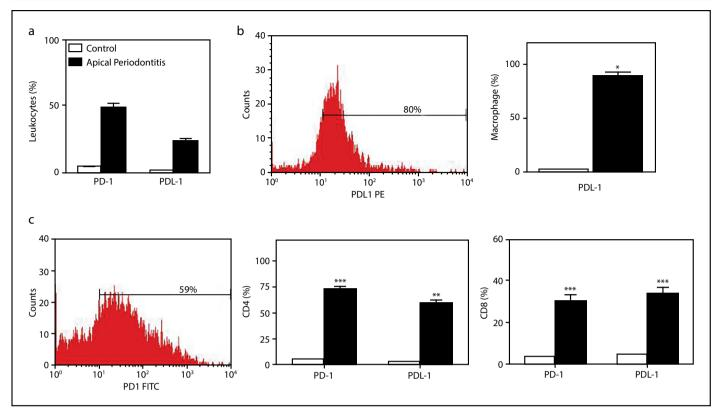

Figure 3. Apical periodontitisis associated with increased PD-1 expression in $CD4^+$ lymphocytes. (a) Bar graph shows expression of PD-1 and PD-L1 in total leukocytes isolated from lesions. (b) Bar graph shows expression of PD-L1 in macrophages, and histogram shows PD-L1 expression in gated macrophages isolated from chronic apical periodontitis. Data are mean ±SEM. P<0.05, **P<0.01; ***P<0.001

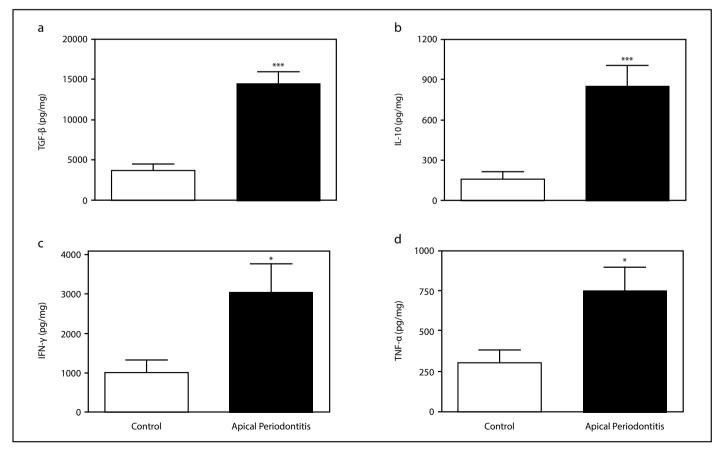

Figure 4. Cytokinesin chronic apical periodontitis. The IFN- γ , TNF- α , IL-10, and TGF- β levels were measured in supernatants of gingival samples using the ELISA assay. Data are mean±SEM. P<0.05, **P<0.001

tion. Thus, we chose to determine the levels of cytokines in the apical periodontitis lesions. IL-10, IFN- γ , TNF- α , and TGF- β were detectable in the chronic apical periodontitis lesions, and the amount of TGF- β was significantly higher compared to the control (Fig. 4).

DISCUSSION

Apical periodontitis is an immune response to the bacterial content of infected root canals (1, 16, 17). These inflammatory lesions are infiltrates of lymphocytes, monocytes, macrophages, plasma cells, and mast cells. Among the mononuclear cells found in these tissues, lymphocytes are known as the prevailing cell type (16), especially T cells (17). It has been suggested that most T lymphocytes found in apical lesions are resting (18), which could be a result of the chronicity of persistent infection as apical periodontitis. The protective effector function of T cells may be compromised by inhibitory receptors such as CTLA-4 and PD-L1 (3, 5). Here, this study demonstrated that PD-1 and PD-L1 are expressed at higher levels by CD4⁺ T cells during chronic apical periodontitis.

Alterations within the T-cell repertoire are present during the apical periodontitis progression (19). The absolute CD4⁺ and CD8⁺ T cell numbers are increased during disease progression (20), although the relatively higher increase in the CD4⁺ subset may be observed (17). In accordance with these findings, we reported here the preferential accumulation of T CD4+ in the apical periodontitis lesions. CD4 T cells play critical roles in mediating adaptive immunity to a variety of pathogens (21). However, higher numbers of CD4⁺ T cells can result in exacerbated inflammation during chronic infections, suggesting that enhanced CD4⁺ T cell responses should be sought carefully (22). Because the presence of T cells has been associated with the apical periodontitis lesions progression and chronicity (23), our data suggest the major infiltration of these cells in the apical periodontitis lesions may be related to the exacerbated inflammation and chronicity.

T-cell exhaustion is a state of dysfunction that commonly occurs during chronic infections due to the persistence of inflammation (6). Based on the current view, the exhausted phenotype of T cells in human apical lesions was investigated. Almost half of the leukocytes found on apical lesions expressed PD-1, whereas PD-L1 was detected on one-fifth of cells. However, not only T lymphocytes but also macrophages express PD-L1. In line with our results, in patients with chronic periodontitis, T cells expressed significantly higher levels of PD-1 either upon isolation or after culture with antigens (24). Recent studies revealed that the engagement of PD-1 with their ligands, PD-L1 and PD-L2, impairs effector T-cell function such as proliferation, cytotoxic activity, and cytokine production, resulting in an exhaustion phenotype that has been observed in different chronic infections, including cancer and HIV infection (9, 25, 26). This study demonstrated that PD-1 and PD-L1 are expressed at higher levels by CD4⁺ T cells during chronic apical periodontitis. In the context of inhibitory molecules, a range of additional molecules such as CD25 and CTLA-4 are also upregulated on T cells in apical periodontitis, and may contribute to the phenomenon. When CTLA4 is upregulated, CD28 expression is subsequently downregulated by endocytosis (5). In fact, our results showed that higher frequencies of CD8⁺ T cells do not express CD28. Similar phenotypes can be observed in T cells upon long-term exposure to tumor antigen (5). However, the mechanisms involved with the upregulation of inhibitory receptors by effector T cells during chronic apical infections have yet to be investigated. Cytokines play a key role in the pathogenesis periapical lesions. Cytokines from T helper 1 profile (IFN- γ and TNF- α) have been associated with lesion progression, whereas T helper 2 cytokines (IL-4, IL-10, and TGF- β) are described to attenuate the tissue damage (27). In this study, lesion supernatant showed increased levels of either anti-inflammatory TGF-β and IL-10 and modest amounts of proinflammatory IFN- γ and TNF-α. Although we did not observe a direct effect of the PD-1-PD-L1 pathway in this study, it is notable that IFN-y, as a proinflammatory cytokine, could be induced even in the presence of higher PD-L1 expression by lymphocytes in chronic apical periodontitis. IFN-y can also upregulate molecules that impair T-cell responses by interfering with metabolic pathways (28). Studies have suggested the ex-istence of a correlation between the PD-1-PD-L1 pathway and the production of IL-10 (29). CTLA-4 binding may lead to TGF- β production (30). These data might explain the high levels of TGF- β in apical granulomas and radicular cysts (31). The pres-ence of exhausted CTLA4+ lymphocytes might be due to the upregulation of TGF- β apical periodontitis. PD1/ PDL1 signals induced high levels of IL-10 production that in turn inhibited the function of CD4⁺ T cells (32). The IL-10-mediated inhibition of CD4⁺ T cell effector function was shown in chronic LCMV in-fection in mice (29). It should also be considered that in this context, not only lymphocytes but other leucocytes such as plasma cells and macrophages as well as resident cells such as endothelial cells and fibroblasts would be involved in cytokine production, which in turn proliferate because of chronic inflammatory processes (33, 34). However, because the anti-genic source remains in contact with living tissues during apical periodontitis, it is reasonable to suggest that proinflam-matory cytokine production will remain high because of the continuous exposure to bacterial products along the existence of the apical disease.

Limitations of these data include the small sample size of 16 patients. Furthermore, while data regarding costimulatory molecules expression were obtained from the apical periodontitis lesions, and this allowed us to compare correlation with T cells unresponsiveness, we could not observe a direct effect of the PD-1–PD-L1 pathway. Even with the above-mentioned limitation, our results demonstrate that PD-1 and CTLA-4, which are associated with T-cell exhaustion, are expressed in higher levels in chronic periapical periodontitis. This confirms our hypothesis that exhausted T lymphocytes are present in the apical periodontitis lesions.

CONCLUSION

This study showed that PD-1, PD-L1, and CTLA-4 molecules are detected in the apical periodontitis lesions and can be an important immune checkpoint in chronic periapical periodontitis. The contribution of costimulatory molecules to the immunopathogenesis of chronic apical periodontitis needs to be be investigated further.

Disclosures

Conflict of interest: The authors declare that they have no conflicts of interest.

Ethics Committee Approval: CAAE number: #02084712.7.0000.5417

Financial Disclosure: This work was supported by Fundação de Amparo à Pesquisa do Estado de São Paulo (FAPESP) [grant number 2008/09973-3]; Coordenação de Aperfeiçoamento de Pessoal de Nível Superior (CAPES, scholarship to R.J.R., and C.R.P.), and Conselho Nacional de Desenvolvimento Científico e Tecnológico (CNPq, scholarship to J.S.S., G.P.G, and A.P.C.).

Authorship contributions: Concept – A.P.C., J.S.S., G.P.G.; Design – A.P.C., G.P.G, I.G.M., R.B.G., C.M.B., N.B., C.K.N., S.A.T.; Supervision – A.P.C.; Fundings - A.P.C., G.P.G, J.S.S., I.G.M., R.B.G., C.M.B., N.B., C.K.N., S.A.T.; Materials - A.P.C., J.S.S., I.G.M., R.B.G., C.M.B., N.B., C.K.N., S.A.T.; Data collection &/or processing – R.J.R.D., C.R.P., T.H.G.; Analysis and/or interpretation – R.J.R.D., C.R.P., T.H.G., C.R.S.; Literature search – R.J.R.D., C.R.P., C.R.S.; Writing – R.J.R.D., C.R.P., T.H.G., C.R.S.; Critical Review – R.J.R.D., C.R.P., C.R.S., A.P.C.

REFERENCES

- Kakehashi S, Stanley HR, Fitzgerald RJ. The effects of surgical exposures of dental pulps in germ-free and conventional laboratory rats. Oral Surg Oral Med Oral Pathol 1965;20:340–9.
- Cotti E, Schirru E, Acquas E, Usai P. An overview on biologic medications and their possible role in apical periodontitis. J Endod 2014; 40(12):1902–11.
- Wherry EJ, Kurachi M. Molecular and cellular insights into T cell exhaustion. Nat Rev Immunol 2015; 15(8):486–99.
- Pauken KE, Wherry EJ. Overcoming T cell exhaustion in infection and cancer. Trends Immunol 2015; 36(4):265–76.
- Chen L, Flies DB. Molecular mechanisms of T cell co-stimulation and coinhibition. Nat Rev Immunol 2013; 13(4):227–42.
- Blank C, Mackensen A. Contribution of the PD-L1/PD-1 pathway to T-cell exhaustion: an update on implications for chronic infections and tumor evasion. Cancer Immunol Immunother 2007; 56(5):739–45.
- Barber DL, Wherry EJ, Masopust D, Zhu B, Allison JP, Sharpe AH, et al. Restoring function in exhausted CD8 T cells during chronic viral infection. Nature 2006; 439(7077):682–7.
- Freeman GJ, Long AJ, Iwai Y, Bourque K, Chernova T, Nishimura H, et al. Engagement of the PD-1 immunoinhibitory receptor by a novel B7 family member leads to negative regulation of lymphocyte activation. J Exp Med 2000; 192(7):1027–34.
- Trautmann L, Janbazian L, Chomont N, Said EA, Gimmig S, Bessette B, et al. Upregulation of PD-1 expression on HIV-specific CD8+ T cells leads to reversible immune dysfunction. Nat Med 2006; 12(10):1198–202.
- Lin DY, Tanaka Y, Iwasaki M, Gittis AG, Su HP, Mikami B, et al. The PD-1/ PDL1 complex resembles the antigen-binding Fv domains of antibodies and T cell receptors. Proc Natl Acad Sci U S A 2008; 105(8):3011–6.
- 11. Velu V, Titanji K, Zhu B, Husain S, Pladevega A, Lai L, et al. Enhancing SIV-specific immunity in vivo by PD-1 blockade. Nature 2009; 458(7235):206–10.
- 12. Riella LV, Paterson AM, Sharpe AH, Chandraker A. Role of the PD-1 pathway in the immune response. Am J Transplant 2012; 12(10):2575–87.
- Bornstein MM, Lauber R, Sendi P, von Arx T. Comparison of periapical radiography and limited cone-beam computed tomography in mandibular molars for analysis of anatomical landmarks before apical surgery. J Endod 2011; 37(2):151–7.
- Gasparoto TH, de Souza Malaspina TS, Benevides L, de Melo EJ Jr, Costa MR, Damante JH, et al. Patients with oral squamous cell carcinoma are characterized by increased frequency of suppressive regulatory T cells in the blood and tumor microenvironment. Cancer Immunol Immunother 2010; 59(6):819–28.

- 15. Speiser DE, Utzschneider DT, Oberle SG, Münz C, Romero P, Zehn D. T cell differentiation in chronic infection and cancer: functional adaptation or exhaustion? Nat Rev Immunol 2014; 14(11):768–74.
- Nilsen R, Johannessen AC, Skaug N, Matre R. In situ characterization of mononuclear cells in human dental periapical inflammatory lesions using monoclonal antibodies. Oral Surg Oral Med Oral Pathol 1984; 58(2):160–5.
- 17. Stashenko P, Yu SM, Wang CY. Kinetics of immune cell and bone resorptive responses to endodontic infections. J Endod 1992; 18(9):422–6.
- Piattelli A, Artese L, Rosini S, Quaranta M, Musiani P. Immune cells in periapical granuloma: morphological and immunohistochemical characterization. J Endod 1991; 17(1):26–9.
- 19. Sol MA, Tkaczuk J, Voigt JJ, Durand M, Sixou M, Maurette A, et al. Characterization of lymphocyte subpopulations in periapical lesions by flow cytometry. Oral Microbiol Immunol 1998; 13(4):253–8.
- Kawashima N, Okiji T, Kosaka T, Suda H. Kinetics of macrophages and lymphoid cells during the development of experimentally induced periapical lesions in rat molars: a quantitative immunohistochemical study. J Endod 1996; 22(6):311–6.
- 21. Zhu J, Yamane H, Paul WE. Differentiation of effector CD4T cell populations (*). Annu Rev Immunol 2010;28:445–89.
- Wang YH, Voo KS, Liu B, Chen CY, Uygungil B, Spoede W, et al. A novel subset of CD4(+) T(H)2 memory/effector cells that produce inflammatory IL-17 cytokine and promote the exacerbation of chronic allergic asthma. J Exp Med 2010; 207(11):2479–91.
- Tani-Ishii N, Wang CY, Stashenko P. Immunolocalization of bone-resorptive cytokines in rat pulp and periapical lesions following surgical pulp exposure. Oral Microbiol Immunol 1995; 10(4):213–9.
- Belai EB, de Oliveira CE, Gasparoto TH, Ramos RN, Torres SA, Garlet GP, et al. PD-1 blockage delays murine squamous cell carcinoma development. Carcinogenesis 2014; 35(2):424–31.
- Malaspina TS, Gasparoto TH, Costa MR, de Melo EF Jr, Ikoma MR, Damante JH, et al. Enhanced programmed death 1 (PD-1) and PD-1 ligand (PD-L1) expression in patients with actinic cheilitis and oral squamous cell carcinoma. Cancer Immunol Immunother 2011; 60(7):965–74.
- Figueira EA, de Rezende ML, Torres SA, Garlet GP, Lara VS, Santos CF, et al. Inhibitory signals mediated by programmed death-1 are involved with Tcell function in chronic periodontitis. J Periodontol 2009; 80(11):1833–44.
- 27. Kim PS, Ahmed R. Features of responding T cells in cancer and chronic infection. Curr Opin Immunol 2010; 22(2):223–30.
- Garlet GP. Destructive and protective roles of cytokines in periodontitis: are-appraisal from host defense and tissue destruction viewpoints. J Dent Res 2010; 89(12):1349–63.
- Dubey C, Croft M, Swain SL. Naive and effector CD4 T cells differ in their requirements for T cell receptor versus costimulatory signals. J Immunol 1996; 157(8):3280–9.
- Brooks DG, Trifilo MJ, Edelmann KH, Teyton L, McGavern DB, Oldstone MB. Interleukin-10 determines viral clearance or persistence in vivo. Nat Med 2006; 12(11):1301–9.
- Chen W, Jin W, Wahl SM. Engagement of cytotoxic T lymphocyteassociated antigen 4 (CTLA-4) induces transforming growth factor beta (TGFbeta) production by murine CD4(+) T cells. J Exp Med 1998; 188(10):1849–57.
- 32. Andrade AL, Nonaka CF, Gordón-Núñez MA, Freitas Rde A, Galvão HC. Immunoexpression of interleukin 17, transforming growth factor β1, and forkhead box P3 in periapical granulomas, radicular cysts, and residual radicular cysts. J Endod 2013; 39(8):990–4.
- Dong H, Zhu G, Tamada K, Chen L. B7-H1, a third member of the B7 family, co-stimulates T-cell proliferation and interleukin-10 secretion. Nat Med 1999; 5(12):1365–9.
- Trowbridge HO. Immunological aspects of chronic inflammation and repair. J Endod 1990; 16(2):54–61.