

CASE REPORT

Rectal colonic mural hematoma following enema for constipation while on therapeutic anticoagulation

Rebecca M. Rentea^{1,*} and Charles H. Fehring²¹Department of Surgery, Children's Mercy Hospital, Kansas City, MO 64108, USA and ²Department of Surgery, Medical College of Wisconsin, Milwaukee, WI, USA

*Correspondence address. Department of Surgery, Children's Mercy Hospital, 2401 Gillham Road, Kansas City, MO 64108, USA.
Tel: +1-816-234-6885; Fax: +1-816-983-6885; Email: rrenteacm@cmh.edu

Abstract

Causes of colonic and recto-sigmoid hematomas are multifactorial. Patients can present with a combination of dropping hemoglobin, bowel obstruction and perforation. Computed tomography imaging can provide clues to a diagnosis of intramural hematoma. We present a case of rectal hematoma and a review of current management literature. A 72-year-old male on therapeutic anticoagulation for a pulmonary embolism, was administered an enema resulting in severe abdominal pain unresponsive to blood transfusion. A sigmoid colectomy with end colostomy was performed. Although rare, colonic and recto-sigmoid hematomas should be considered as a possible diagnosis for adults with abdominal pain on anticoagulant therapy.

INTRODUCTION

Older adults with abdominal pain have a six- to eight-fold increase in mortality compared to younger patients [1, 2]. Intramural colonic hematomas manifest rarely as complications following blunt traumas or accompanying diseases with bleeding tendency.

CASE REPORT

A 72-year-old male with cerebral palsy was admitted following development of symptomatic pulmonary embolism for the initiation of therapeutic anticoagulation including Heparin drip and oral Coumadin. Prior to initiation of therapeutic anticoagulation, he had a computed tomography (CT) scan angiogram of his chest, abdomen and pelvis. A pulmonary embolism and large stool burden were noted on the CT scan and tap water enemas were initiated following the start of the Heparin drip and Coumadin initiation (Fig. 1A–C). The following day the patient developed new onset abdominal pain and distention. A complete

blood count demonstrated an acute drop in hemoglobin from 12 to 6, partial thromboplastin time 100 and international normalized ratio was 3.5. The patient was transfused 2 units packed red blood cells, but his hemoglobin did not increase. On exam there was also some new mucoid blood drainage and abdominal tenderness with distension. A repeat CT scan angiogram demonstrated a 15 × 6 × 3 cm abdominal intramural hematoma (Fig. 1D, E). Bedside proctoscopy revealed a dusky rectum with dark swollen mucosa at 20 cm. Given the increasing abdominal pain and concern for perforation as well as lack of response to blood products, an exploratory laparotomy was performed. At laparotomy a 30 × 15 cm abdominal recto-sigmoid hematoma was discovered distending the previously capacious bowel wall without perforation (Fig. 2). Large clamps were used to transect the distal bowel at the recto-sigmoid junction and the area of transection was oversewn. An end colostomy was created using normal sigmoid colon. Pathologic analysis revealed colonic wall ischemia and hemorrhage (Fig. 3). It is likely that dilated colon allowed for a large amount of hematoma to accumulate. The patient recovered

Received: October 13, 2016. Accepted: January 3, 2017

Published by Oxford University Press and JSCR Publishing Ltd. All rights reserved. © The Author 2017.

This is an Open Access article distributed under the terms of the Creative Commons Attribution Non-Commercial License (<http://creativecommons.org/licenses/by-nc/4.0/>), which permits non-commercial re-use, distribution, and reproduction in any medium, provided the original work is properly cited. For commercial re-use, please contact journals.permissions@oup.com

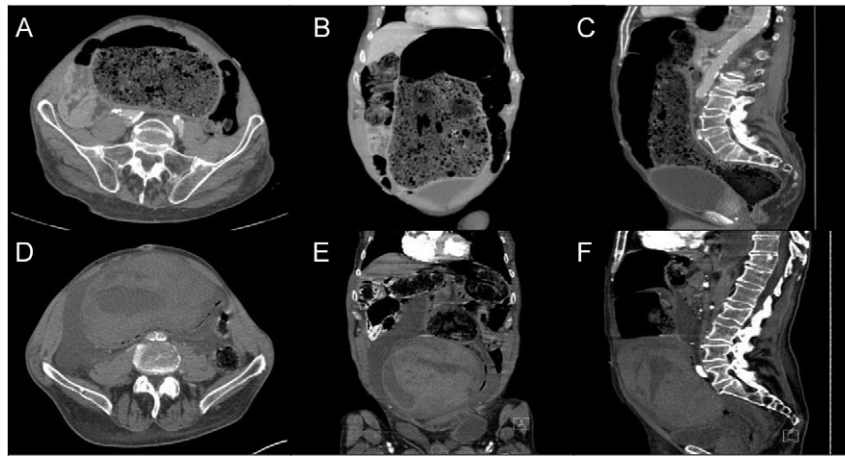

Figure 1: CT – Abdomen and Pelvis with intravenous contrast. Admission imaging demonstrating large colonic stool burden in the axial (A), coronal (B) and sagittal orientation (C). CT abdomen and pelvis following enema demonstrating large colonic wall hematoma axial (D), coronal (E) and sagittal orientation (F).

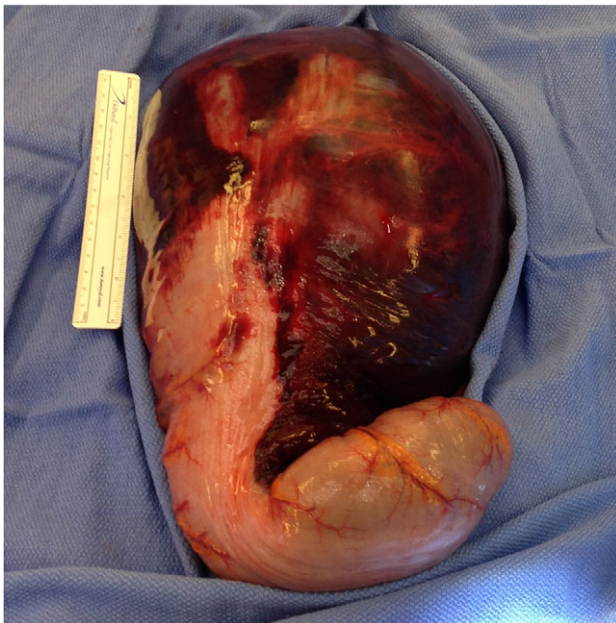

Figure 2: Intraoperative photograph of the large intramural hematoma of the sigmoid colon descending into the recto-sigmoid junction.

post-operatively and was discharged following return of bowel function. Following the operation on postoperative Day 1 coagulation was resumed without any additional issues.

DISCUSSION

Intramural hematomas of the alimentary tract are uncommon, occurring most frequently in the setting of blunt abdominal trauma (duodenum most common, colon least common), and in 15–36% are spontaneous in patients with underlying hematologic disease or on anticoagulant therapy [3]. Large hematomas are usually found in the submucosal layer where microvascular structures reside [4].

Hemorrhagic complications while on therapeutic anticoagulation are well recognized. The incidence of all bleeding complications during anticoagulation therapy ranges from 5 to 48%, but

gastrointestinal hemorrhage occurs in only 2 to 4% of patients [5]. Small bowel hematoma has an incidence of 1 case per 2500 anticoagulated patients per year, while large bowel hematomas have an even lower incidence in the literature [6]. Gastrointestinal complications following anticoagulation can present with bleeding into the intestinal lumen, usually related to some underlying mucosal abnormality [7], retroperitoneal hemorrhage or bleeding into intra-abdominal organs; less common are intramural hematomas.

Rectal hematoma and subsequent perforation have been described in patients following enemas and radiographic contrast enemas [8] due to both instrumentation and hydrostatic pressure [9]. One study demonstrated that the incidence of iatrogenic large bowel perforations ranges from 0.1 to 0.9% following colonoscopy and barium enemas. The differential diagnosis of abdominal pain for a patient on anticoagulation is broad including rectus sheath hematoma, retroperitoneal hematoma, intestinal/mesenteric hematoma, bleeding diverticula and rectal trauma from enema or foreign object.

The use of CT as the first imaging modality in the evaluation of patients with acute abdominal complaints especially in the elderly population [10]. CT characteristics of colonic hematoma include circumferential wall thickening, intramural hyperdensity, luminal narrowing and intestinal obstruction. Additional adjuncts for diagnosis consist of rigid proctoscopy which demonstrate colonic intramural hematomas as round shaped, dark reddish submucosal masses often obstructing the luminal space.

For patients with intramural hematomas treatment decisions depend on the symptoms and clinical findings. Conservative management includes removing the anticoagulation therapy, correcting coagulopathy, intestinal decompression and avoiding oral intake while awaiting spontaneous resorption of the hematoma [11]. However only 30% of colonic hematomas respond to conservative management. The challenge is to distinguish patients with self-limiting intramural hematoma from those with more severe pathology. Conventional physical exam signs are inadequate to distinguish more ill patients as even a simple hematoma may also present with high fevers, leukocytosis and rebound tenderness.

If the intramural hematoma causes obstruction or if the cause of the bowel obstruction is unknown, surgical intervention for colonic hematoma is warranted. Drainage of the hematoma may

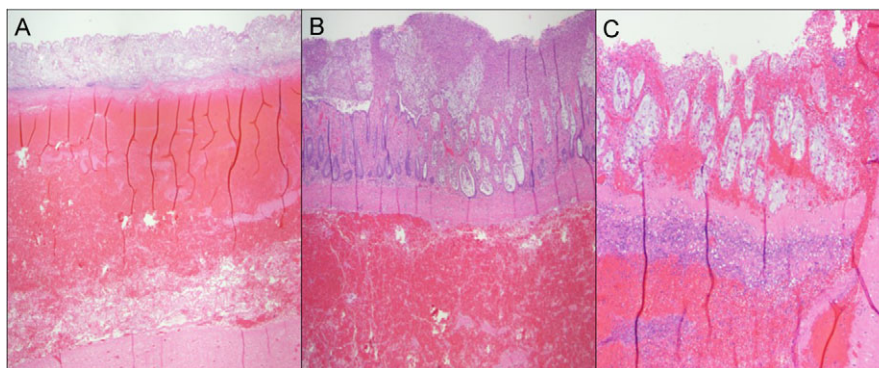

Figure 3: Pathologic colonic cross section. (A) Hemorrhagic infarction of the sigmoid colon. (B) Ischemic bowel with pseudomembrane formation. (C) Ischemic bowel with hemorrhage and pseudomembrane formation.

increase the risk of serious infection as it introduces bacteria to a previously sterile hematoma.

A review of the literature demonstrates a shift in the management of colonic hematomas over the past 50 years. Cases prior to 1969 were most commonly treated with surgical intervention [12]. However, following 2010 they were managed more frequently conservatively [13].

Treatment of colonic hematomas depends on symptoms and clinical findings [11, 14]. Overall bowel obstruction in a patient on anticoagulation with acute abdominal pain results in operative exploration in 67% (42 of 51 patients). For those reasons we recommend laparotomy for those who fail to improve 24–36 hours [15]. Indications for immediate surgical intervention include active and persistent intra-abdominal bleeding, intestinal wall ischemia with or without bowel perforation and peritonitis [16]. Surgical treatment consists of bowel resection with primary anastomosis with or without diverting colostomy. Many case series and reports have demonstrated that patients with distal colonic hematomas required diverting colostomies 80% of the time [17].

Procedural alternatives to surgical intervention have been described in case reports and series. Endoscopic drainage requires colonic wall viability [18] but could result in relief of the ‘tamponade effect’ of the hematoma [19]. Selective mesenteric embolization can be performed in patients with an active blush into the colonic wall with an 85% success rate, and an overall 20% of complication as a result of the procedure.

Recto-sigmoid hematomas should be considered as a diagnosis for a patient with a dropping hemoglobin and abdominal pain in the setting of an enema on therapeutic anticoagulation. Characteristic clinical and imaging findings may aid in making a timely diagnosis. There is an increasing role for conservative management. If obvious signs of clinical deterioration such as free air and failure to respond to correction of coagulation are identified, then operative intervention should commence.

ACKNOWLEDGEMENTS

We would like to thank Department of Surgery (Nicholas Meyer, M.D.) for operative assistance, the Department of Radiology (Robert Lyons, M.D.) imaging interpretation and the Department of Pathology (Joseph A. Novak, M.D.) for the histologic slides at Columbia St. Mary’s Hospital in Milwaukee, WI.

CONFLICT OF INTEREST STATEMENT

The authors declare that there is no conflict of interests regarding the publication of this paper.

REFERENCES

- Hustey FM, Meldon SW, Banet GA, Gerson LW, Blanda M, Lewis LM. The use of abdominal computed tomography in older ED patients with acute abdominal pain. *Am J Emerg Med* 2005;23:259–65.
- Lewis LM, Banet GA, Blanda M, Hustey FM, Meldon SW, Gerson LW. Etiology and clinical course of abdominal pain in senior patients: a prospective, multicenter study. *J Gerontol A Biol Sci Med Sci* 2005;60:1071–6.
- Hughes CE III, Conn J Jr, Sherman JO. Intramural hematoma of the gastrointestinal tract. *Am J Surg* 1977;133:276–9.
- Yin WY, Gueng MK, Huang SM, Chen HT, Chang TM. Acute colonic intramural hematoma due to blunt abdominal trauma. *Int Surg* 2000;85:51–4.
- Levine MN, Raskob G, Hirsh J. Hemorrhagic complications of long-term anticoagulant therapy. *Chest* 1989;95:26s–36s.
- Bettler S, Montani S, Bachmann F. [Incidence of intramural digestive system hematoma in anticoagulation. Epidemiologic study and clinical aspects of 59 cases observed in Switzerland (1970–1975)]. *Schweiz Med Wochenschr* 1983;113:630–6.
- Carey RJ. Warfarin-induced rectal bleeding as clue to colon cancer. *Lancet* 1984;1:505–6.
- Fry RD, Shemesh EI, Kodner IJ, Fleshman JW, Timmcke AE. Perforation of the rectum and sigmoid colon during barium-enema examination. Management and prevention. *Dis Colon Rectum* 1989;32:759–64.
- Paran H, Butnaru G, Neufeld D, Magen A, Freund U. Enema-induced perforation of the rectum in chronically constipated patients. *Dis Colon Rectum* 1999;42:1609–12.
- Gayer G, Zissin R, Apter S, Oscadchy A, Hertz M. Perforations of the rectosigmoid colon induced by cleansing enema: CT findings in 14 patients. *Abdom Imaging* 2002;27:453–7.
- Zangan SM, Youssefzadah DK. Occlusive intraluminal hematoma. *Pediatr Radiol* 2004;34:564–6.
- Calenoff L, Lounsbury F. Intramural hematoma of the sigmoid. *Am J Roentgenol Radium Ther Nucl Med* 1969;107:170–4.
- Kwon K, Cheung DY, Seo Y, Kim SB, Bae KN, Kim HJ, et al. Supportive management resolved a colonic intramural

- hematoma in an anticoagulant user. *Intern Med* 2014;**53**:1505–9.
14. Babu ED, Axisa B, Taghizadeh AK, Delicata RJ. Acute spontaneous haematoma of the rectum. *Int J Clin Pract* 2001;**55**:66–7.
 15. Euhus DM, Hiatt JR. Management of the acute abdomen complicating oral anticoagulation therapy. *Am Surg* 1990;**56**:581–6.
 16. Rogano AA, Caronna R, Russillo CG, Meniconi RL, Casciani E, Coniglio D, et al. Spontaneous intramural hematoma of rectum in a patient on anticoagulant therapy: case report and review of literature. *Ann Ital Chir* 2013;**84**:585–8.
 17. Chaiteerakij R, Treeprasertsuk S, Mahachai V, Kullavanijaya P. Anticoagulant-induced intramural intestinal hematoma: report of three cases and literature review. *J Med Assoc Thai* 2008;**91**:1285–90.
 18. Kwon CI, Ko KH, Kim HY, Hong SP, Hwang SG, Park PW, et al. Bowel obstruction caused by an intramural duodenal hematoma: a case report of endoscopic incision and drainage. *J Korean Med Sci* 2009;**24**:179–83.
 19. Chen YM, Davis M, Ott DJ. Traumatic rectal hematoma following anal rape. *Ann Emerg Med* 1986;**15**:850–2.