

REVIEW ARTICLE

Open Access

Headache associated with cough: a review

Ann Cordenier¹, Willem De Hertogh², Jacques De Keyser^{1,3} and Jan Versijpt^{1,4*}

Abstract

Headache only triggered by coughing is a rather uncommon condition. The aim of the present review is to present an overview of the diagnosis, clinical characteristics, pathophysiology and treatment of both primary and symptomatic cough headache and discuss other relevant headache disorders affected by coughing. The diagnosis of primary cough headache is made when headache is brought on and occurs only in association with coughing, straining or a Valsalva manoeuvre and in the absence of any abnormalities on neuro-imaging. In case an underlying pathology is identified as a cause of the headache, the diagnosis of symptomatic cough headache is made. The vast majority of these patients present with a Chiari malformation type I. Other frequently reported causes include miscellaneous posterior fossa pathology, carotid or vertebrobasilar disease and cerebral aneurysms. Consequently, diagnostic neuroimaging is key in the diagnosis of cough-related headache and guides treatment. Besides primary and symptomatic cough headache, several other both primary and secondary headache disorders exist where coughing acts as a trigger or aggravator of headache symptomatology.

Keywords: Cough, Headache, Diagnosis, Treatment

Review

Cough triggering headache is an uncommon finding. It is characterized as headache triggered by rapid increases in intra-abdominal pressure, caused by coughing, sneezing or straining. The life-time prevalence of cough headache is estimated to be 1% [1]. The prevalence in a headache clinic varies from 0.4% to 1.2% [2,3].

Cough headache can be further subdivided into *primary* and *symptomatic cough headache*. It has first been described in medical literature in 1932 by Tinel [4]. Initially, cough headache was considered as an alarm symptom, until both Symonds and Rooke reported cases of *benign cough headache*, now known as *primary cough headache* [5,6]. Up till now, about 400 cases of primary and 300 cases of symptomatic cough headache have been described in literature. In addition to previous reviews on primary cough headache [7], we review the etiology, clinical features and treatment strategies for both primary as well as symptomatic cough headache and shed light on some pathophysiological mechanisms. Moreover, other

both primary and secondary headache disorders which are triggered or aggravated by coughing are described.

Methods

Search strategy and selection of articles

The MEDLINE database was searched between 1950 up till 2011, using the MeSH terms “cough”, “headache”, and “Valsalva manoeuvre”. The search was limited to English studies in humans. Articles were included when dealing with diagnostics or therapy of cough-related headache in adults. Articles were excluded when ‘headache’ and ‘cough’ were mentioned as symptoms of other medical conditions (e.g. cold, hypertension, non-specific health symptoms, related to surgical procedures such as stereotactic surgery, or related to substances). Case series and single cases were included. Bibliographies of selected articles were screened for additional relevant articles.

Cough headache

Primary cough headache

In 1956, Symonds was the first to describe primary cough headache as a separate disease entity. He described 27 cases of headache provoked by Valsalva maneuvers like coughing, sneezing, straining, laughing or stooping [5]. In 21 of these patients, no intracranial lesion by means of computed tomography could be demonstrated. Later, a

* Correspondence: jan.versijpt@uzbrussel.be

¹Headache Clinic, Department of Neurology, Universitair Ziekenhuis Brussel, Brussel, Belgium

⁴Department of Neurology, Universitair Ziekenhuis Brussel, Laarbeeklaan 101, 1090, Brussel, Belgium

Full list of author information is available at the end of the article

Table 1 Major characteristics of published series on primary cough headache

First author, Year [Reference]	Nr of Cases	Patient characteristics		Headache characteristics						
		M/F ratio	Mean age	Intensity & type	Other triggers	Duration	Location	Frequency	Persistence	Associated features
Symonds, 1956 [5]	21	18/3	55	severe bursting	Valsalva maneuver, head rotation	2'-10'	bilateral	-	18 months- 3 years	-
Pascual, 1996 [13]	13	10/3	67	moderate to severe sharp, stabbing	Valsalva manoeuvre	seconds to less than 30'	bilateral (92%) unilateral (8%)	one to several daily	2-24 months	none
Ozge, 2005 [9]	20	13/7	45	moderate to severe sharp, stabbing	not mentioned or no other triggers?	1-30'	bilateral (90%) unilateral (10%)	10 days/month	-	nausea (5%) dizziness (10%)
Pascual, 2008 [11]	28	10/18	60	electrical, explosive, pressing or having a mixed nature	sudden postural movements, weight lifting, laughing and defecating	seconds to more than 1'	unilateral (50%) bilateral (39%) occipito- suboccipital (11%)	-	1-42 months	dizziness (14%)
Chen, 2009 [3]	74	54/20	61	mild to severe explosive, dull, pulsatile	straining at stool and bending down	1" - 2 hours	bilateral (67%) unilateral (33%)	-	6-24 months	nausea (10%) vomiting (1%) photophobia (5%) phonophobia (11%)

series of 93 patients with 'benign exertional headache' was described by Rooke in 1968. He did not make a difference between cough headache and headache provoked by physical exercise [6].

Primary cough headache, previously also called *benign cough headache* [7] or *Valsalva-manoeuvre headache*, is currently defined by the International Headache Society (IHS) as a headache, precipitated by coughing or straining in the absence of any intracranial disorder lasting up to 30 minutes [8].

Diagnostic criteria for primary cough headache (group 4.2 - International classification of headache disorders, 2nd edition, 2004)

- A. Headache fulfilling criteria B and C
- B. Sudden onset, lasting from one second to 30 minutes
- C. Brought on by and occurring only in association with coughing, straining and/or Valsalva manoeuvre
- D. Not attributed to another disorder

Table 1 gives an overview of the published case series of primary cough headache.

Primary cough headache is usually bilateral but can be unilateral and has a moderate to severe intensity where the type of pain varies. According to Özge et al., pain was mostly located in the frontotemporal regions but even toothache as the presenting symptom has been described [9,10]. It most often affects men, however, Pascual et al. reported on 28 patients with primary cough headache, of which 18 were women [11]. It usually affects subjects over the age of 40. According to the currently available criteria, the headache should last from one second to 30 minutes, but headaches of a longer lasting duration have been reported. For instance, Chen et al. published a series of 74 primary cough headache patients where the median headache duration was indeed 30 seconds, but in a minority of patients the headache lasted up to 2 hours [3]. Nausea, vomiting,

photo- and phonophobia are uncommon [12]. Besides cough, headache was also triggered by other Valsalva maneuvers in most of the studies, but never by physical exercise.

Symptomatic cough headache

Underlying etiologies are present in approximately 40% of the cases and are mostly related to Chiari type I malformation. In general, patients with symptomatic cough headache differ from patients with primary cough headache in the fact that they tend to have more associated symptoms, depending on the underlying abnormality. Additional headache triggers, higher pain intensities and diverse headache durations and locations are generally reported. The major causes of symptomatic cough headache are shown in Figure 1. The most common causes are, after Chiari type I malformation, miscellaneous posterior fossa lesions. Other causes include obstructive hydrocephalus and spontaneous low cerebrospinal fluid pressure (CSF).

All of the 17 patients (10 men) with symptomatic cough headache reported by Pascual et al. had a Chiari type I malformation. In contrast to patients with primary cough headache, they all had occipital or suboccipital headache. Pain was described as bursting, stabbing, dull, or lancinating. Headache durations ranged from seconds to several weeks. Besides cough, headache could be provoked by laughing, weight lifting or acute body or head postural changes. All patients also developed one or more posterior fossa symptoms, however, not all from the start [13].

More recently, Pascual et al. reported on forty patients (12 men) with symptomatic cough headache. Thirty-two patients had a Chiari type I malformation. Eight patients had a structural lesion in the posterior fossa: 3 arachnoid cysts, 2 dermoid tumours, 2 meningiomas and 1 os odontoideum. Headache was localized occipito-suboccipital. The nature of the pain was described as pressing, explosive, electrical or having a mixed nature. Duration ranged from seconds to more than one minute. Postural movements, laughing and defecation could also trigger the headache. Thirty-three patients had posterior fossa symptomatology like dizziness, unsteadiness, facial and upper limb numbness, vertigo and syncope [11].

Chen et al. reported on nine symptomatic cough headache patients. The headache profile was similar as in their primary cough headache patient group being mostly bilateral and rarely with associated symptoms. The duration of the headache ranged from 10 seconds to 30 minutes. In this group, headache could be triggered not only by cough, but also by exertion, straining at stool and lifting heavy objects. As underlying causes they found 4 patients with an obstructive hydrocephalus, two patients with a Chiari malformation type I, one patient with a subdural



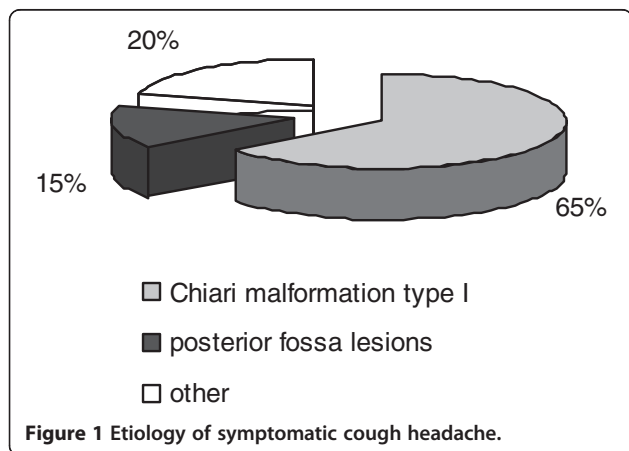

hematoma, one with multiple brain metastases and one with an acute sphenoid sinusitis [3].

Nuti et al. and Evans et al. both described a patient who presented with cough headache due to spontaneous low CSF pressure [14-16]. Mokri also described two patients with headache provoked by cough and Valsalva maneuvers caused by a spontaneous CSF leak [17]. One case of pneumocephalus and pneumococcal meningitis presenting with cough headache was also reported [18]. Eross et al. reported on a case of a 66-year old patient with cough headache where magnetic resonance imaging revealed a posterior fossa mass, associated with obstructive hydrocephalus [19]. Two case reports even mention cough headache as the presenting symptom of carotid artery disease [20,21]. Finally, Smith and Messing report on one case of cough headache associated with a non-ruptured cerebral aneurysm [22].

Pathophysiology

The pathophysiology of primary cough headache is not well understood, but various hypotheses have been formulated. It seems likely that it is associated with an increased intracranial pressure caused by coughing, this due to an increase in the intra-thoracic and intra-abdominal pressure subsequently leading to an increase in the central venous pressure. A recent study showed a transverse or jugular vein stenosis by means of MR venography in 5 out of 7 patients with primary cough headache, although the debate continues as to whether this stenosis is a primary or secondary process related to raised intracranial pressure [23]. Patients might also have a lower threshold for pain associated with the increase in intracranial pressure caused by coughing [24]. Raskin further hypothesized about the location of hypersensitive pressure receptors on the venous vessel walls [24]. Wang on the other hand proposed that cough headache was caused by CSF hypervolemia, which would lead to an increase in intracranial pressure during coughing [25]. Wolff thought that cough headache was related to a systemic infection, which would alter the vascular tone in the cranial vessels [26]. Finally, Chen et al. found that patients with primary cough headache

had a more crowded posterior cranial fossa. This might lead to a relative obstruction of CSF flow, which can contribute to an increase in intracranial pressure during coughing [27].

An increase in intracranial pressure is also believed to be the underlying mechanism of symptomatic cough headache, although the exact mechanism is unknown. In patients with a Chiari malformation type I, this seems to be caused by the sagging of the cerebellar tonsils below the foramen magnum [28,29]. Indeed, Williams described two patients with cough headache and a tonsillar herniation where a difference in pressure between the ventricles and the lumbar subarachnoid space after performing a Valsalva manoeuvre was demonstrated [28]. This *craniospinal pressure dissociation* displaces the tonsils further into the foramen magnum and pain by coughing could therefore be caused by compression or tracking on pain-sensitive structures in the arachnoid space or blood vessels surrounding the tonsils. This mechanism is supported by the fact that, after surgery, both the *craniospinal pressure dissociation* and cough headache disappear. Moreover, Pascual et al. found that headache correlated with the degree of tonsillar descent [30], although this was not supported by the findings of Sansur et al. They also did not find a *craniospinal pressure dissociation* and postulated that headache was associated with a sudden increase of intracranial pressure, caused by obstruction of free CSF flow in the subarachnoid space [29].

Treatment

Although no long term studies exist on the natural evolution of cough headache, it seems that most of the primary cough headache patients remit spontaneously after maximum 4 years, however, patients with a disease duration of 12 years and more have been described [5]. Because of the short duration, there is usually no need for an acute treatment. However, since symptoms can be quite debilitating, a preventive treatment strategy should be considered in most if not all patients. Treatment options for primary cough headache are outlined in Table 2. Apart from one small double-blind, placebo-controlled

Table 2 Reported treatments for primary cough headache

Product [Reference]	Recommended daily dose	Most common side effects
Indomethacin [3]	50-150 mg	peptic ulcers, dyspepsia, edema, hyperkalemia, hyponatremia, hypertension
Topiramate [33]	50-100 mg	cognitive deficits, paresthesia, anorexia
Methysergide [9,34,35]	2 mg	pleuritis, pericarditis, retroperitoneal fibrosis
Acetazolamide [25]	375-2200 mg	paresthesia, parageusia, kidney stones, dehydration, headache, metabolic acidosis
Propranolol [35]	120 mg	hypotension, bradycardia
Naproxen [37]	550-1100 mg	gastrointestinal complaints
Metoclopramide [38]	10 mg intravenous bolus	restlessness, drowsiness, dizziness, fatigue, and focal dystonia

crossover study with indomethacin in a dose of 50 mg tid, no large randomized trials have been performed [31]. General consensus exists that the treatment of choice for primary cough headache is indeed indomethacin, however with varying daily doses, treatment durations and treatment effects with a general response rate of approximately 73% [3]. Several studies found that daily doses ranging from 25–150 mg usually are effective [3,9,11,13,31]. In one study a daily dose up to 250 mg was required [24]. In the series published by Chen et al., less than half of the patients experienced a complete relief where another one third had a partial response [3]. No consensus exists on treatment duration. In the series of Pascual et al., treatment was required for a maximum period of 5 months and in the series published by Chen et al., nearly every patient with a good initial response was pain-free within 6 months after initiation of indomethacin, however, recurrences occurred in a few patients after a minimum interval of 6 months [3,11].

The mechanism by which indomethacin is effective is not fully understood, but indomethacin decreases intracranial pressure which could be the possible mechanism of action [32]. This could also explain why some studies found benefit in treating cough headache with acetazolamide [25] and lumbar punctures [3,24], both known to decrease intracranial pressure. The latter even had a fairly good response rate with 8 out of 10 patients improved in the series published by Chen et al. [3].

Besides indomethacin, beneficial effects of topiramate [33], methysergide [9,34], propranolol [35,36], naproxen [37] and intravenous metoclopramide have been reported [38] in smaller case series.

Patients with symptomatic cough headache usually require a tailor-based surgical treatment. Suboccipital craniectomy, whether or not combined with a C1-C3 laminectomy, relieves cough headache in the majority of patients with a Chiari malformation type I [11,13]. Of interest is the fact that, although not consistently, a response rate to indomethacin of approximately 38% has been described in several symptomatic cough headache patients [3,11,39].

Other relevant headache disorders, potentially triggered or aggravated by coughing

Next to primary and symptomatic headache, several other both primary and secondary headache disorders exist where coughing is a known trigger for headache symptomatology or where headache can be aggravated by coughing (Table 3). These should therefore be considered in the differential diagnosis.

Headache attributed to intracranial hypertension, idiopathic or secondary

Headache attributed to intracranial hypertension, idiopathic or secondary, is a non-pulsating headache which usually occurs daily and has a moderate intensity. It can worsen by coughing or other Valsalva manoeuvres. It is often accompanied with other abnormalities like papilledema, visual field defects or a sixth nerve palsy [40,41].

Post-ictal headache

Post-ictal headache is a tension-type headache or, in a patient with migraine, a migraine headache, appearing

Table 3 Primary and secondary headache disorders provoked or aggravated by coughing

Disorder	Headache quality	Cough as trigger	(Other) triggers	Cough as aggravator	(Other) aggravators
Primary cough headache	sharp/stabbing	++	Valsalva	NA	NA
Symptomatic cough headache	mixed nature	++	Valsalva	NA	NA
Idiopathic intracranial hypertension	non-pulsating	+	Valsalva	+	Valsalva and postural changes
Headache attributed to intracranial hypertension	non-pulsating	+	Valsalva	+	Valsalva
Postictal headache	pressing/pulsating	-	seizure	+	bending and sudden head movements
Headache attributed to Chiari malformation	mixed nature	+	Valsalva	+	NA
High altitude headache	dull/pressing	-	> 2500 m	+	exertion, movement, straining and bending
Migraine	pulsating	-	see text	+	bending forward, exercise, ...
Tension type headache	pressing	-	see text	+	fatigue, stress, ...
Cluster headache	piercing	+	alcohol	NA	NA

NA: not applicable.

after a partial or generalised epileptic seizure [42]. One study of 51 patients with post-ictal headache found that in half of the patients headache could be aggravated by coughing, bending and sudden head movements [43].

High-altitude headache

High-altitude headache can appear after an ascent to an altitude above 2500 m. Typical features are onset within 24 hours of reaching a certain height with the appearance of a usually bilateral and dull headache with a duration of less than one day [12,44]. Headache can be aggravated by exertion, movement, straining, coughing or bending [45].

Migraine

Migraine is mostly a unilateral headache with a pulsating quality. It is usually associated with nausea and/or photophobia and phonophobia. Physical activity is a well-known aggravating factor [46]. Spierings et al. investigated 38 patients with migraine and reported that patients identified Valsalva-related manoeuvres like straining (87%), bending over (84%) and coughing/sneezing (53%) as aggravating or triggering factors. Other reported triggers or aggravating factors were physical activity, stress, fatigue, reading, driving, lack of sleep, specific foods/drinks, alcohol, not eating on time, smoke, smell, light, noise, menstruation and weather changes [47]. A clear distinction however between factors being a trigger or an aggravator was not made.

Tension-type headache

Tension-type headache is considered to be a bilateral pressing headache. As a rule, it is not aggravated by physical activity [48]. Spierings et al. found that tension-type headache could be aggravated by Valsalva-related manoeuvres with 41% of the patients experiencing worsening with straining, 35% with bending over and 29% with coughing or sneezing [47].

Cluster headache

Cluster headache is characterised by attacks of a severe, unilateral, orbital, supraorbital or temporal pain, lasting for 15 to 180 minutes. These attacks are associated with ipsilateral conjunctival injection, lacrimation, nasal congestion, rhinorrhea, miosis, ptosis or eyelid edema [49]. Precipitating factors of cluster headache include alcohol, histamine and sublingual nitroglycerine [50,51]. Cases of Valsalva-induced cluster headache are described in which the cluster attacks were only triggered by Valsalva manoeuvres including coughing, sneezing or straining, not by physical exercise [52,53].

Conclusions

In general, headache triggered by coughing is an unusual clinical symptom which deserves specific attention. The

present review describes the clinical characteristics and treatment options of primary and symptomatic cough headache. In addition, various headache disorders which can be aggravated or triggered by coughing were listed. The present overview can guide clinicians in their diagnostic and therapeutic process.

Competing interests

The authors declare that they have no competing interests.

Authors' contributions

AC drafted the manuscript. WDH, JDK and JV provided essential comments to finalize the manuscript. All authors read and approved the final manuscript.

Acknowledgements

Willem De Hertogh is partially supported by a research grant from the UZ Brussel Willy Gepts Fund (2009).

Author details

¹Headache Clinic, Department of Neurology, Universitair Ziekenhuis Brussel, Brussel, Belgium. ²Department of Rehabilitation Sciences and Physiotherapy, Faculty of Medicine and Health Sciences, University of Antwerp, Antwerp, Belgium. ³Department of Neurology, University Medical Center Groningen, Groningen, The Netherlands. ⁴Department of Neurology, Universitair Ziekenhuis Brussel, Laarbeeklaan 101, 1090, Brussel, Belgium.

Received: 11 February 2013 Accepted: 2 May 2013

Published: 20 May 2013

References

1. Rasmussen BK, Olesen J (1992) Symptomatic and nonsymptomatic headaches in a general population. *Neurology* 42(6):1225–1231
2. Pascual J (2005) Primary cough headache. *Curr Pain Headache Rep* 9(4):272–276
3. Chen PK, Fuh JL, Wang SJ (2009) Cough headache: a study of 83 consecutive patients. *Cephalalgia* 29(10):1079–1085
4. Tinel J (1932) La Céphalée à l'effort. Syndrome de distension douloureuse des veines intracrâniennes. *Méd (Paris)* 13:113–118
5. Symonds C (1956) Cough headache. *Brain* 79(4):557–568
6. Rooke ED (1968) Benign exertional headache. *Med Clin North America* 52(4):801–808
7. Boes CJ, Matharu MS, Goadsby PJ (2002) Benign cough headache. *Cephalalgia* 22(10):772–779
8. IHS (2004) The International Classification of Headache Disorders: 2nd edition. *Cephalalgia* 24(Suppl 1):9–160
9. Ozge C, Atis S, Ozge A, Nass Duce M, Saracoglu M, Saritas E (2005) Cough headache: frequency, characteristics and the relationship with the characteristics of cough. *Eur J Pain (London, England)* 9(4):383–388
10. Moncada E, Graff-Radford SB (1993) Cough headache presenting as a toothache: a case report. *Headache* 33(5):240–243
11. Pascual J, Gonzalez-Mandly A, Martin R, Oterino A (2008) Headaches precipitated by cough, prolonged exercise or sexual activity: a prospective etiological and clinical study. *J Headache Pain* 9(5):259–266
12. Olesen J, Goadsby PJ, Ramadan NM, Tfelt-Hansen P, Welch KMA (2006) *The Headaches*, 3rd edn. Lippincott Williams and Wilkins, New York
13. Pascual J, Iglesias F, Oterino A, Vazquez-Barquero A, Berciano J (1996) Cough, exertional, and sexual headaches: an analysis of 72 benign and symptomatic cases. *Neurology* 46(6):1520–1524
14. Nuti A, Baldacci F, Lucetti C, Dolciotti C, Cipriani G, Bonuccelli U (2010) A case of idiopathic low CSF pressure headache presenting as cough headache. *Neurol Sci* 31(6):789–791
15. Evans RW, Boes CJ (2005) Spontaneous low cerebrospinal fluid pressure syndrome can mimic primary cough headache. *Headache* 45(4):374–377
16. Ferrante T, Latte L, Abrignani G, Russo M, Manzoni GC, Torelli P (2012) Cough headache secondary to spontaneous intracranial hypotension complicated by cerebral venous thrombosis. *Neurol Sci* 33(2):429–433
17. Mokri B (2002) Spontaneous CSF leaks mimicking benign exertional headaches. *Cephalalgia* 22(10):780–783

18. Jacome DE, Stamm MA (2004) Malignant cough headache. *Headache* 44(3):259–261
19. Eross EJ, Swanson JW, Krauss WE, Parisi JE (2002) A rare cause of cough headache in an adult. *Headache* 42(5):382
20. Rivera M, del Real MA, Teruel JL, Gobernado JM, Ortuno J (1991) Carotid artery disease presenting as cough headache in a patient on haemodialysis. *Postgrad Med J* 67(789):702
21. Britton TC, Guiloff RJ (1988) Carotid artery disease presenting as cough headache. *Lancet* 1(8599):1406–1407
22. Smith WS, Messing RO (1993) Cerebral aneurysm presenting as cough headache. *Headache* 33(4):203–204
23. Donnet A, Valade D, Houdart E, Lanteri-Minet M, Raffaelli C, Demarquay G, Hermier M, Guegan-Massardier E, Gerardin E, Geraud G, Cognard C, Levrier O, Lehmann P (2012) Primary cough headache, primary exertional headache, and primary headache associated with sexual activity: a clinical and radiological study. *Neuroradiology* 55(3):297–305
24. Raskin NH (1995) The cough headache syndrome: treatment. *Neurology* 45(9):1784
25. Wang SJ, Fuh JL, Lu SR (2000) Benign cough headache is responsive to acetazolamide. *Neurology* 55(1):149–150
26. Wolff HG (1963) Pain-sensitive structures within the cranial cavity. In: *Headache and other pain*, 2nd edn. Oxford University Press, New York, pp 53–95
27. Chen YY, Lirng JF, Fuh JL, Chang FC, Cheng HC, Wang SJ (2004) Primary cough headache is associated with posterior fossa crowdedness: a morphometric MRI study. *Cephalalgia* 24(9):694–699
28. Williams B (1980) Cough headache due to craniospinal pressure dissociation. *Arch Neurol* 37(4):226–230
29. Sansur CA, Heiss JD, DeVroom HL, Eskioglu E, Ennis R, Oldfield EH (2003) Pathophysiology of headache associated with cough in patients with Chiari I malformation. *J Neurosurg* 98(3):453–458
30. Pascual J, Oterino A, Berciano J (1992) Headache in type I Chiari malformation. *Neurology* 42(8):1519–1521
31. Mathew NT (1981) Indomethacin responsive headache syndromes. *Headache* 21(4):147–150
32. Slavik RS, Rhoney DH (1999) Indomethacin: a review of its cerebral blood flow effects and potential use for controlling intracranial pressure in traumatic brain injury patients. *Neurol Res* 21(5):491–499
33. Medrano V, Mallada J, Sempere AP, Fernandez S, Piqueras L (2005) Primary cough headache responsive to topiramate. *Cephalalgia* 25(8):627–628
34. Bahra A, Goadsby PJ (1998) Cough headache responsive to methysergide. *Cephalalgia* 18(7):495–496
35. Calandre L, Hernandez-Lain A, Lopez-Valdes E (1996) Benign Valsalva's maneuver-related headache: an MRI study of six cases. *Headache* 36(4):251–253
36. Buzzi MG, Formisano R, Colonnese C, Pierelli F (2003) Chiari-associated exertional, cough, and sneeze headache responsive to medical therapy. *Headache* 43(4):404–406
37. Mateo I, Pascual J (1999) Coexistence of chronic paroxysmal hemicrania and benign cough headache. *Headache* 39(6):437–438
38. Gupta VK (2007) Metoclopramide aborts cough-induced headache and ameliorates cough—a pilot study. *Int J Clin Pract* 61(2):345–348
39. Ertsey C, Jelencsik I (2000) Cough headache associated with Chiari type-I malformation: responsiveness to indomethacin. *Cephalalgia* 20(5):518–520
40. Ramadan NM (1996) Headache caused by raised intracranial pressure and intracranial hypotension. *Curr Opin Neurol* 9(3):214–218
41. Ball AK, Clarke CE (2006) Idiopathic intracranial hypertension. *Lancet Neurol* 5(5):433–442
42. Belcastro V, Striano P, Kasteleijn-Nolst Trenite DG, Villa MP, Parisi P (2011) Migralepsy, hemicrania epileptica, post-ictal headache and "ictal epileptic headache": a proposal for terminology and classification revision. *J Headache Pain* 12(3):289–294
43. Schon F, Blau JN (1987) Post-epileptic headache and migraine. *J Neurol Neurosurg Psychiatry* 50(9):1148–1152
44. Queiroz LP, Rapoport AM (2007) High-altitude headache. *Curr Pain Headache Rep* 11(4):293–296
45. Silber E, Sonnenberg P, Collier DJ, Pollard AJ, Murdoch DR, Goadsby PJ (2003) Clinical features of headache at altitude: a prospective study. *Neurology* 60(7):1167–1171
46. Elrington G (2002) Migraine: diagnosis and management. *J Neurol Neurosurg Psychiatry* 72(Suppl 2):ii10–ii15
47. Spierings EL, Ranke AH, Honkoop PC (2001) Precipitating and aggravating factors of migraine versus tension-type headache. *Headache* 41(6):554–558
48. Loder E, Rizzoli P (2008) Tension-type headache. *BMJ Clin Res Ed* 336(7635):88–92
49. Halker R, Vargas B, Dodick DW (2010) Cluster headache: diagnosis and treatment. *Semin Neurol* 30(2):175–185
50. Klimek A (1978) Effect of alcohol on headaches in chronic form of Horton's cephalalgia. *Neurol Neurochir Pol* 12(1):115–116
51. Ekblom K (1968) Nitroglycerin as a provocative agent in cluster headache. *Arch Neurol* 19(5):487–493
52. McGeeney BE (2006) Valsalva-induced cluster headache. *J Headache Pain* 7(6):416–418
53. Ko J, Rozen TD (2002) Valsalva-induced cluster: a new subtype of cluster headache. *Headache* 42(4):301–302

doi:10.1186/1129-2377-14-42

Cite this article as: Cordenier et al.: Headache associated with cough: a review. *The Journal of Headache and Pain* 2013 **14**:42.

Submit your manuscript to a SpringerOpen® journal and benefit from:

- Convenient online submission
- Rigorous peer review
- Immediate publication on acceptance
- Open access: articles freely available online
- High visibility within the field
- Retaining the copyright to your article

Submit your next manuscript at ► springeropen.com