



Oral Spermine Supplementation in Gestated Rabbit: A Study on Villi Height of Immature Intestines

Riana Pauline Tamba* and Yefta Moenadjat

Faculty of Medicine, Department of Surgery Cipto Mangunkusumo General Hospital, Universitas Indonesia, Jakarta, Indonesia

Introduction: Immature intestines are the major problem in prematurity. Postnatal oral spermine has been shown in studies to improve intestinal maturation in rats and piglets. This study aimed to find out the efficacy of spermine in rabbits during gestation.

Method: An experimental study was done in an unblinded, randomized manner on

CESS those treated with and without spermine administration. A morphological examination of hematoxylin–eosin-stained villi was performed under a light microscope with a focus on villi height. Data were subjected to analysis.

OPEN ACCESS

Edited by: Gunadi,

Gunadi, Gadjah Mada University, Indonesia

Reviewed by:

Nick Zavras, University General Hospital Attikon, Greece Sanja Miodrag Sindjic Antunovic, University of Belgrade, Serbia Supangat Supangat, University of Jember, Indonesia

> *Correspondence: Riana Pauline Tamba rianatamba@gmail.com

Specialty section:

This article was submitted to Pediatric Surgery, a section of the journal Frontiers in Surgery

Received: 07 June 2021 Accepted: 09 August 2021 Published: 09 September 2021

Citation:

Tamba RP and Moenadjat Y (2021) Oral Spermine Supplementation in Gestated Rabbit: A Study on Villi Height of Immature Intestines. Front. Surg. 8:721560. doi: 10.3389/fsurg.2021.721560 **Results:** The median of the spermine-treated group was found to be higher at 24, 26, and 28 days than the non-spermine group, but was not significantly different.

Conclusion: Oral spermine supplementation during gestation might improve intestinal villi height in immature rabbit intestines.

Keywords: spermine, rabbit, gestation, immature intestines, villi height

INTRODUCTION

Premature birth was associated with a high risk of developing gut-derived infection and intestinal immaturity, as well as a 50% risk of death (1). According to one study, 90% of neonatal deaths were caused by gut-derived infections associated with intestinal immaturity (1). Thus, intestinal immaturity is a major problem in premature infants (2). In the term neonate, intestinal maturity is found in the first 3 weeks of life. However, premature babies' maturity takes longer, although there is no clear definition. The various anatomical and physiological structures of the cells/tissues constructing the digestive tract are not fully developed yet in immaturity. The epithelium of fetuses has not yet developed into the adults' type of epithelium, which is found in four types: enterocytes, entero(neuro)-endocrine, goblet cells, and Paneth cells, and no mucosal integrity assembling the epithelial lining. Likewise, microfold cells (M cells) and Peyer patches, lymphoid tissue in the lamina propria as gut-associated lymphoid tissue, play a role in inducing the defense system, in addition to the insufficient mucus layer (3, 4). Lamina muscularis, which plays a role in propulsion, is also found to be insufficient. Oral intake, including breastfeeding, is frequently delayed in this condition because it may be followed by severe effects associated with propulsion (3). On the other hand, the homeostasis of commensal bacteria, which is influenced by oral intake, has not been achieved. In contrast, commensal bacteria are known to induce maturity and gastrointestinal mucosa's natural defense system as well (4-7).

1

In addition, mucin insufficiency, and mucosal permeability that is not achieved due to unassembled integrity of epithelial lining, allow bacterial translocation. Thus, immaturity of the gastrointestinal leads to sepsis, which is fatal (3). Besides sepsis, the clinical entity associated with intestinal immaturity in preterm neonates is necrotizing enterocolitis (NEC), which is also fatal (8, 9). The immature intestine reacts to molecular patterns of colonizing bacteria and endogenous inflammatory stimuli by mounting excessive inflammation, a hallmark of NEC, due to developmental immaturity in the innate immune response gene (3).

Studies focused on gastrointestinal immaturity have shown a positive effect of oral spermine administration followed by intestinal maturation in mice (10-13) and piglets (14, 15). Polyamines (spermine, spermidine) are ubiquitous lowmolecular-weight polycationic compounds that play an essential role in cell proliferation, growth, and differentiation in various cells/tissues (16, 17). In the digestive tract, spermine is known to interact with the constituent proteins of the intestinal barrier and play an essential role in wound healing and the immune system (13, 15, 18). The role of spermine was the interplay of molecules resembling epithelial junctions of the intestinal mucosa and associated cytoskeleton molecules responsible for providing an intestinal barrier. These studies showed achievement of intestinal maturity following postnatal spermine administration with different parameters. The morphological parameters investigated were villi height and crypt depth (19). Another study focused on biochemically showing the permeability and expression of junctional proteins, cytokines, etc (20, 21). However, spermine administration's efficacy during gestation is yet unknown. Therefore, this study focused on spermine administration during gestation to determine the efficacy of postnatal maturation in premature newborns, focused on the height of intestinal villi. It was hypothesized that the maturity level of newborns soon after delivery is achieved, but not a mature level in the first 3 weeks of a newborn's life.

MATERIALS AND METHODS

An experimental study was carried out on 3 kg weighted New Zealand White adult female rabbits (Oryctolagus cuniculus) prepared for a study by The Animal Lab, Ciawi, Bogor. Twenty-four rabbits were enrolled in the study. They were fed with standard DM20 pellets, bred, and handled with care during gestation. These rabbits were assigned in an unblinded, randomized manner to those treated with spermine administration and non-spermine administration. The subjects were randomly selected and set in the treatment and control groups, respectively. Spermine of 20 mg per kg body weight once daily was supplemented with food during the gestation period. The dose was set based on a previous study by Peulen et al., converted to a rabbit dose using a human equivalent dose conversion (22). In this study, the crew fed one rabbit and waited for it to finish its food before moving on to the next rabbit to ensure all rabbits ate the whole portion of their meal. Feeding was

	TABLE 1	Ileal villi height in spermine	and non-spermine treated	groups.
--	---------	--------------------------------	--------------------------	---------

	Villi height (μm)	Spermine (µm) Median (min–max)	Non–spermine (μm) Median (min–max)	p-value
Control	380	-	-	
24 days	-	143 (68–207)	117 (74–135)	0.344
26 days	-	108 (78–115)	95 (72–138)	1.000
28 days	-	138 (137–139)	92.5 (60–164)	0.355

proceeded with close monitoring to assure these animals take the food completely, which was given once daily.

The prematurity was established at various times, namely 24, 26, and 28 days of gestation, which represents the third trimester of pregnancy in humans, 28–38 weeks. These prematurely born fetuses were enrolled in a parallel assigned, non-masking randomized manner. The gestation was terminated by Cesarean section. The Cesarean section was carried out with ketamine of 10–40 mg per kg body weight and xylazine 3–5 mg per kg body weight, intramuscularly. Fifty fetuses of these rabbits were prematurely born. Furthermore, laparotomy was carried out on the newborn under ketamine per kg body weight and 1.5 mg of xylazine per kg body weight. A sample of terminal ileum measuring 5–6 cm was taken as the specimen for the study. Following laparotomy, the newborns were sacrificed according to the regulations in the animal lab. The control group referred to those normally delivered.

The specimens were stained with hematoxylin–eosin and examined under a light microscope (OptiLab Advance, Miconos) at 10 times objective magnification to determine villi height. The height of the villi of a fetus of a 14-days-old fetus was used as the control (23). Data was subjected to analysis using the ANOVA test. This study was approved by the Committee of Ethics, Faculty of Medicine, University of Indonesia with reference number 18-03-0249. The study was registered on ClinicalTrials.gov (No. NCT04004091).

RESULTS

Of the spermine-treated group, seven specimens were 24 days, four specimens were 26 days, and two specimens were 28 days. Of the non-spermine group, four specimens were 24 days, three specimens were 26 days, and four specimens were 28 days. The mean of villi height in 24–, 26–, and 28-days spermine groups was $100 \,\mu\text{m} + 23.5$, $135 \,\mu\text{m} + 39.142$, and $138 \,\mu\text{m} + 1.0$, respectively. While the mean of villi height in non-spermine groups of 24–, 26–, and 28 days were $100.33 \,\mu\text{m} + 14.88$, $102.25 \,\mu\text{m} + 36.75$, and $106.28 \,\mu\text{m} + 1.0$, respectively. The distribution was not the normal one, median (min–max) was used for statistical analysis purposes (**Table 1**, **Figures 1**, **2**). The difference was not significantly different with *p* values of 24–, 26–, and 28 days were 0.344, 1.000, and 0.355, respectively.

DISCUSSION

This study is the first investigation focused on the immature ileum of premature rabbits. Unlike the previous studies on mice

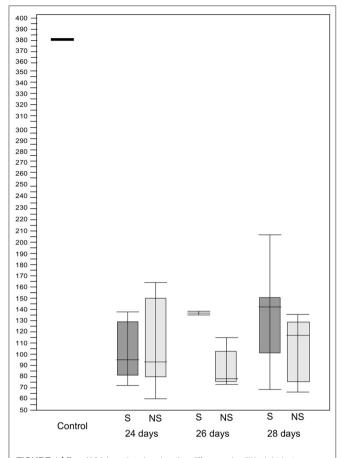

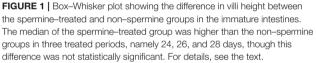

and piglets, focusing on intestinal maturation after oral spermine administration in the postnatal period, the present study had a different approach. Firstly, this experiment was carried out on rabbits. There were references directly comparing rat and human intestinal epithelial cells, but to date, there are fewer studies carried out on rabbits, particularly those focused on spermine. Although rat intestines' morphology closely resembles humans' intestines, rabbit intestines resemble pH 7.5 as in humans, and the microflora in the intestines is similar to humans (24). For this reason, we use rabbits for study. Overall, rabbits are phylogenetically closer to primates and have a more diverse genetic background than inbred and outbred rodent strains (25). This makes the model a better overall approximation of humans, mimicking human genetic diversity more accurately (26).

Secondly, the treatment, i.e., spermine supplemented food, was given during the gestation period, and the outcome was observed in the intestine of the premature newborn rabbit. Previous studies have shown the efficacy of oral spermine supplementation in intestinal maturation. Maturation is a complex process that may be explained differently, namely, morphologically, and biochemically. Morphologically, the villi height of the crypt represents the parameters observed using a conventional hematoxylin-eosin-stained specimen. However, Goblet cells, Paneth cells, and M cells require a particular staining method. Another aspect is the absorptive parameter, representing the barrier integrity and intestinal permeability using fluorescence and other biochemical properties, such as the expression of some molecules that build the epithelial junctions.

To date, those studies have been carried out on mice and piglets. Because no other parameters exist for rabbits, this study concentrated on villi height and crypt depth as parameters; they are simple, feasible, and reliable for representing maturation. Maturation is the development of cells' individual characteristics through growth, while growth is a physical and quantifiable process in development, which is measurable. Studies have shown that DNA methylation, for instance, shows that maturation represents the development of fetal cells into well–developed (matured) cells (27). Somehow, development is closely related to morphogenesis.

The study by Sabater-Molina et al. showed that the mucosa's polyamine concentration is followed by deepening of the intestinal crypt but is not significantly associated with the mucosa's concentration (14). The study by Peulen et al. empowered the statement (28). Furthermore, Peulen's study showed that the maturation is associated with microflora that synthesized the mucosa's polyamine and uptake by the stem cells in the crypts (29). The regulation, as well as the utilization, is then associated with average growth and development. In rabbits, the crypts can be seen as an invagination of a villi base in the duodenum of a 1-day-old rabbit. Villi, goblet cells, and other glands develop later at the end of gestation. Primitive villi could be seen in the first 21 postnatal days, much higher in 22 days, resembling a cylindric shape in the first 28 days. The villi height increased within days in both the spermine-treated and nonspermine groups, according to the study (30). However, intestinal structure development starts earlier in humans in the first trimester of gestation, and maturation is achieved during delivery (30). The maturation remains, and the maturation remains in process. Thus, insignificancy in the analysis is not a big issue as maturation refers to a dynamic process.

Despite the controversy, most studies have shown the efficacy of oral supplementation, referring to close contact with the mucosa—particularly intestinal villi—associated with an increase in villi height (4, 31), as in this present study. The unanswered question was the influence of spermine supplementation during gestation as the aim of the study. The present study was not designed to determine the evidence regarding polyamines, both maternal and fetal or placental. The reason is that there was sufficient information regarding the ability to cross the placenta barrier (32–34).

In summary, we found that oral supplementation in gestated rabbits showed increased intestinal villi height in the premature rabbit's ileum, achieving a mature newborn's height. Still, the achievement was not mature intestines because, in a mature newborn, intestinal maturation is achieved within the first 3 weeks of life. In other words, Spermine improves intestinal maturity intrauterine—although this finding is not significant.

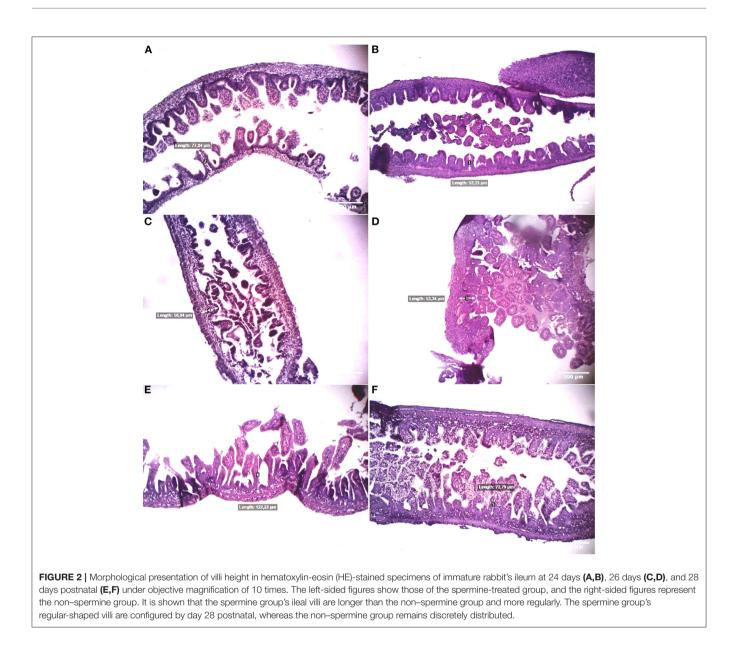

However, there are limitations to the study. Firstly, the small sample size concerned the 3Rs regulations on using experimental animals. Secondly, the problem of broodstock led to finding samples with appropriate gestation periods and, consequently, different samples in each group. Thirdly, the unanswered question regarding the influence of spermine on intrauterine needs to be elaborated further through an investigation into epithelial molecular junctions.

CONCLUSION

During gestation, oral spermine supplementation might improve intestinal maturity of intestinal villi in immature rabbits, as indicated by an increase in height.

DATA AVAILABILITY STATEMENT

The raw data supporting the conclusions of this article will be made available by the authors, without undue reservation.

ETHICS STATEMENT

The animal study was reviewed and approved by Committee of Ethics, Faculty of Medicine, University of Indonesia.

AUTHOR CONTRIBUTIONS

RT designed the study and performed the experiments. YM analyzed the data. RT and YM wrote the manuscript. Both authors contributed to the article and approved the submitted version.

REFERENCES

- Collins A, Weitkamp JH, Wynn JL. Why are preterm newborns at increased risk of infection? Arch Dis Child - Fetal Neonatal Ed. (2018) 103:391– 4. doi: 10.1136/archdischild-2017-313595
- WHO. Born Too Soon. The global action report on preterm birth 2012. World Heal Organ. (2012) 29:283–7. doi: 10.1055/s-0031-1295659
- Shi HN, Walker WA. Development and physiology of the intestinal mucosal defense. In: Mestecky J, Russell MW, Cheroutre H, Strober W, Kelsall BL, Lambrecht BN, editors. *Mucosal Immunology.* (2015) 4:9– 29. doi: 10.1016/B978-0-12-415847-4.00002-1
- Weström B, Arévalo Sureda E, Pierzynowska K, Pierzynowski SG, Pérez-Cano FJ. The immature gut barrier and its importance in establishing immunity in newborn mammals. *Front Immunol.* (2020) 11:1153. doi: 10.3389/fimmu.2020.01153
- Gleeson M, Cripps AW. Development of mucosal immunity in the first year of life and relationship to sudden infant death syndrome. *FEMS Immunol Med Microbiol.* (2004) 42:21–33. doi: 10.1016/j.femsim.2004.06.012
- Moore RE, Townsend SD. Temporal development of the infant gut microbiome. Open Biol. (2019) 9:2–7. doi: 10.1098/rsob190128
- Hill DR, Huang S, Nagy MS, Yadagiri VK, Fields C, Mukherjee D, et al. Bacterial colonization stimulates a complex physiological response in the immature human intestinal epithelium. *Elife.* (2017) 4:e29132. doi: 10.7554/eLife.29132
- Lee JH. An update on necrotizing enterocolitis: pathogenesis and preventive strategies. *Korean J Pediatr*. (2011) 54:368–72. doi: 10.3345/kjp.2011.54.9.368
- Ma B, Mccomb E, Gajer P, Yang H, Humphrys M, Okogbule-Wonodi AC, et al. Microbial biomarkers of intestinal barrier maturation in preterm infants. *Front Microbiol.* (2018) 9:2755. doi: 10.3389/fmicb.2018.02755
- Buts JP, De Keyser N, Kolanowski J, Sokal E, Van Hoof F. Maturation of villus and crypt cell functions in rat small intestine - Role of dietary polyamines. *Dig Dis Sci.* (1993) 38:1091–8. doi: 10.1007/BF01295726
- Wild GE, Daly AS, Sauriol N, Bennett G. Effect of exogenously administered polyamine on the structural maturation and enzyme ontogeny of the postnatal rat intestine. *Biol Neonate*. (1993) 63:246–57. doi: 10.1159/000243938
- Ter Steege JCA, Buurman WA, Forget PP. Spermine induces maturation of the immature intestinal immune system in neonatal mice. J Pediatr Gastroenterol Nutr. (1997) 25:332–40. doi: 10.1097/00005176-199709000-00017
- Dufour C, Dandrifosse G, Forget P, Vermesse F, Romain N, Lepoint P. Spermine and spermidine induce intestinal maturation in the rat. *Gastroenterology*. (1988) 95:112–6. doi: 10.1016/0016-5085(88)90298-3
- Sabater-Molina M, Larqué E, Torrella F, Plaza J, Lozano T, Muñoz A, et al. Effects of dietary polyamines at physiologic doses in early-weaned piglets. *Nutrition*. (2009) 25:940–6. doi: 10.1016/j.nut.2009.01.017
- Van Wettere WHEJ, Willson NL, Pain SJ, Forder REA. Effect of oral polyamine supplementation pre-weaning on piglet growth and intestinal characteristics. *Animal.* (2016) 10:1655–9. doi: 10.1017/S1751731116000446
- Jänne J, Pösö H, Raina A. Polyamines in rapid growth and cancer. BBA Rev Cancer. (1978) 473:241–93. doi: 10.1016/0304-419X(78)90015-X
- Porter CW, Ganis B, Dworaczyk D, Weiser MM. Polyamines and biosynthetic enzymes in the rat intestinal mucosa and the influence of methylglyoxalbis(guanylhydrazone). *Cancer Res.* (1980) 40:2330–5.
- Chen J, Li X, Bai Z, Fang F, Hua J, Li Y, et al. Association of fluid accumulation with clinical outcomes in critically ill children with severe sepsis. *PLoS ONE*. (2016) 5:e0160093. doi: 10.1371/journal.pone.0160093
- Muñoz-Esparza NC, Latorre-Moratalla ML, Comas-Basté O, Toro-Funes N, Veciana-Nogués MT, Vidal-Carou MC. Polyamines in food. *Front Nutr.* (2019) 6:108. doi: 10.3389/fnut.2019.00108
- Fang T, Jia G, Zhao H, Chen X, Tang J, Wang J, et al. Effects of spermine supplementation on the morphology, digestive enzyme activities, and antioxidant capacity of intestine in weaning rats. *Anim Nutr.* (2016) 2:370–5. doi: 10.1016/j.aninu.2016.09.002

- Liu G, Mo W, Cao W, Wu X, Jia G, Zhao H, et al. Effects of spermine on ileal physical barrier, antioxidant capacity, metabolic profile and large intestinal bacteria in piglets. *RSC Adv.* (2020) 10:26709–16. doi: 10.1039/c9ra10406b
- Peulen O, Dandrifosse G. Spermine-induced maturation in wistar rat intestine: a cytokine-dependent mechanism. J Pediatr Gastroenterol Nutr. (2004) 38:524–32. doi: 10.1097/00005176-200405000-00012
- Yu B, Chiou PWS. The morphological changes of intestinal mucosa in growing rabbits. *Lab Anim.* (1997) 31:254– 63. doi: 10.1258/002367797780596301
- Hatton GB, Yadav V, Basit AW, Merchant HA. Animal farm: considerations in animal gastrointestinal physiology and relevance to drug delivery in humans. *J Pharm Sci.* (2015) 104:2747–76. doi: 10.1002/jps.24365
- Graur D, Duret L, Gouyt M. Phylogenetic position of the order lagomorpha (rabbits, hares and allies). *Nature*. (1996) 379:333–5. doi: 10.1038/379333a0
- Den Hondt M, Vanaudenaerde BM, Delaere P, Vranckx JJ. Twenty years of experience with the rabbit model, a versatile model for tracheal transplantation research. *Plast Aesthetic Res.* (2016) 3:223. doi: 10.20517/2347-9264.2015.117
- Soda K. Spermine and gene methylation: a mechanism of lifespan extension induced by polyamine-rich diet. *Amino Acids*. (2020) 52:213– 24. doi: 10.1007/s00726-019-02733-2
- Peulen O, Gharbi M, Powroznik B, Dandrifosse G. Differential effect of dietary spermine on alkaline phosphatase activity in jejunum and ileum of unweaned rats. *Biochimie*. (2004) 86:487–93. doi: 10.1016/j.biochi.2004.06.002
- 29. Peulen O, Deloyer P, Grandfils C, Loret S, Dandrifosse G. Intestinal maturation induced by spermine in young animals. *Livest Prod Sci.* (2000) 66:109–20. doi: 10.1016/S0301-6226(00)00218-9
- Dutta S, Sengupta P. Rabbits and men: relating their ages. J Basic Clin Physiol Pharmacol. (2018) 29:427–35. doi: 10.1515/jbcpp-2018-0002
- 31. Arévalo Sureda E, Weström B, Pierzynowski SG, Prykhodko O. Maturation of the intestinal epithelial barrier in neonatal rats coincides with decreased FcRn expression, replacement of vacuolated enterocytes and changed Blimp-1 expression. *PLoS ONE.* (2016) 11:e0164775. doi: 10.1371/journal.pone.0164775
- Bell AW, Ehrhardt RA. Regulation of placental nutrient transport and implications for fetal growth. *Nutr Res Rev.* (2002) 15:211– 30. doi: 10.1079/nrr200239
- 33. Lopez-Garcia C, Lopez-Contreras AJ, Cremades A, Castells MT, Peñafiel R. Transcriptomic analysis of polyamine-related genes and polyamine levels in placenta, yolk sac and fetus during the second half of mouse pregnancy. *Placenta*. (2009) 30:241–9. doi: 10.1016/j.placenta.2008.12.004
- Vaughan OR, Fowden AL. Placental metabolism: substrate requirements and the response to stress. *Reprod Domest Anim.* (2016) 51:25–35. doi: 10.1111/rda.12797

Conflict of Interest: The authors declare that the research was conducted in the absence of any commercial or financial relationships that could be construed as a potential conflict of interest.

Publisher's Note: All claims expressed in this article are solely those of the authors and do not necessarily represent those of their affiliated organizations, or those of the publisher, the editors and the reviewers. Any product that may be evaluated in this article, or claim that may be made by its manufacturer, is not guaranteed or endorsed by the publisher.

Copyright © 2021 Tamba and Moenadjat. This is an open-access article distributed under the terms of the Creative Commons Attribution License (CC BY). The use, distribution or reproduction in other forums is permitted, provided the original author(s) and the copyright owner(s) are credited and that the original publication in this journal is cited, in accordance with accepted academic practice. No use, distribution or reproduction is permitted which does not comply with these terms.