Prognostic Role of Tumor Budding in Carcinoma Tongue: A Systemic Review and Meta-Analysis

Uday Karjol 1 , Pavan Jonnada 1 , Vinitha Annavarjula 2 , Sushma Cherukuru 3 , Ajay Chandranath 1 , Ali Anwar 1

1. Surgical Oncology, Kidwai Memorial Institute of Oncology, Bangalore, IND 2. Oral and Maxillofacial Surgery, Surgical Oncology, Kidwai Memorial Institute of Oncology, Bangalore, IND 3. Pathology, AmPath Laboratories, Hyderabad, IND

Corresponding author: Pavan Jonnada, pavan.j.1903@gmail.com

Abstract

Introduction

Tumor budding is defined as a cluster of cells that invade the stroma. This has recently been studied to be associated with lymph node metastasis (LNM) and poor overall survival (OS) rate. The reliability and reproducibility of this histopathological feature make it a valid prognostic indicator in tongue carcinomas, which often have an unpredictable prognosis. The objective of this study was to group the studies that elucidate the prognostic role of tumor budding in tongue cancers.

Methods

A systematic database search was performed in MEDLINE, Embase, and Google Scholar for relevant studies that reported tumor budding in tongue cancer. The relevant articles were independently screened by two authors for selection and data extraction. As a result, a list of such studies, clinical trials, and references, published in English up to March 2020, was obtained, and a total of 1448 patients in nine studies were included in this meta-analysis. Statistical analysis was conducted using RevMan software 5.3 (The Nordic Cochrane Centre, Cochrane Collaboration, Copenhagen).

Results

A higher tumor budding score was significantly correlated with LNM (hazard ratio (HR): 3.07; 95% confidence interval (CI): 2.08-4.52; p \leq .00001) and poor OS (HR: 2.40; 95% CI: 1.84-3.14; p \leq .00001) in tongue cancer.

Conclusions

Our present study demonstrates that tumor budding is an independent predictor of LNM and OS in tongue cancer. Tumor budding should be considered a parameter in future oncological staging systems.

Categories: Pathology, General Surgery, Oncology **Keywords:** oral cancer, tumor budding, tongue cancer, survival, lymph node metastasis

Introduction

How to cite this article

Karjol U, Jonnada P, Annavarjula V, et al. (July 21, 2020) Prognostic Role of Tumor Budding in Carcinoma Tongue: A Systemic Review and Meta-Analysis. Cureus 12(7): e9316. DOI 10.7759/cureus.9316

Received 07/11/2020 Review began 07/11/2020 Review ended 07/12/2020 Published 07/21/2020

© Copyright 2020

Karjol et al. This is an open access article distributed under the terms of the Creative Commons Attribution License CC-BY 4.0., which permits unrestricted use, distribution, and reproduction in any medium, provided the original author and source are credited.

Oral cavity cancer is one of the most common malignancies worldwide, with high frequency in southern Asia as well as the Pacific Islands, and accounts for 30% of all cancers in these regions [1]. Cancers involving the lips, mouth, and tongue define oral cancer. This definition is adopted from the International Classification of Diseases coding scheme, the World Health Organization case definition, and the International Agency for Research and Cancer [2].

Among the oral cancers, tongue carcinomas are one of the most common cancers with unpredictable lymphatic spread and distant metastasis. The prognostication of tongue carcinomas is usually done by traditional biomarkers and histopathological features. The pathological features, such as perineural invasion and lymphovascular invasion, have shown to have prognostic value but do not have reliable prognostic significance [3].

Recently, tumor budding has been demonstrated as a prognostic marker and is a characteristic of the aggressiveness of cancer [4]. Tumor budding is characterized by pathological alveoli harboring one to four cancer cells at the invasive front [5]. Tumor budding is a dependable prognostic marker of oral cavity cancers. However, it is not considered a part of the standard staging of these cancers.

This study aims at conducing that tumor-budding pattern is a reliable prognostic factor and its role in determining the risk of lymph node metastasis (LNM) and overall survival (OS) of the patients with carcinoma tongue.

Materials And Methods

Search strategy

We performed a systematic literature search on the MEDLINE, Embase, and Google Scholar databases for articles published before March 2020 using the following strategy. The articles were searched using Medical Education Subject Headings (MeSH) keywords "(oral cancer) OR (tongue cancer)) OR (tongue carcinoma)) AND (tumor-budding)) AND (lymph node)) AND (metastasis)." Preferred Reporting Items for Systematic Reviews and Meta-Analyses (PRISMA) guidelines were followed to search and report the articles.

Study selection

All studies that reported an association of tumor budding with LNM and OS for tongue cancer patients were identified by a comprehensive computer-based search. Two authors (PJ and VA) independently assessed titles and abstracts for eligibility. The reference lists were scanned for similar articles. All the screened articles were assessed to match the eligibility and any discrepancy was resolved through discussion. The studies that met the following inclusion criteria were included in the meta-analysis. The criteria of inclusion were articles published in English that were clinical trials and studies that compared the OS and LNM on tumor budding. Studies containing republished data, inability to extract data from the published results, and publications in the form of editorials, comments, review articles, meeting abstracts, or those that omitted reported outcomes were excluded.

Data extraction

The relevant data were extracted from the screened articles independently by two authors (PJ and VA). The data extracted from the articles that fulfilled the criteria were the following: the first author and the basic characteristics of the study, year of publication, study setting, design of the study, duration of the study, data sources, multivariate adjustments; the basic patient characteristics, including age, gender, stage, treatment, and survival periods; comparative outcomes, including hazard ratio (HR) for LNM, and OS on different tumor-budding subgroups.

Quality assessment

Two authors (PJ and VA) independently appraised the quality of each included study using the Oxford Quality Scoring System [6]. The included studies are shown in Table 1. If the study did not meet more than one criterion in the selection domain or if the compatibility domain did not have a score and if more than one criterion in the outcome domain were not met, it was considered to be of poor quality and hence excluded. Any disagreements between reviewers were resolved by consensus.

Author name	Year	Study design	Sample size	Endpoint	OQSS	Tumour-budding cut-off
Wang et al. [4]	2011	RCS	230	OS	3	<5, ≥5
Nanxie et al. [7]	2014	RCS	195	LNM, OS	3	<5, ≥5
Angadi et al. [8]	2015	RCS	75	LNM	4	<10, ≥10
Hori et al. [9]	2017	RCS	48	LNM	4	<5, ≥5
Yamakawa et al. [10]	2018	RCS	337	LNM	3	<5, ≥5
Shimizu et al. [11]	2018	RCS	91	LNM, OS	2	<5, ≥5
Sakata et al. [12]	2018	RCS	97	LNM	3	<4,≥4
Ebihara et al. [5]	2019	RCS	64	LNM, OS	4	<5, ≥5
Elseragy et al. [3]	2019	RCS	311	OS	3	<5, ≥5

TABLE 1: Characteristics of included studies

RCS: retrospective cohort study; LNM: lymph node metastasis; OS: overall survival; OQSS: Oxford Quality Scoring System

Statistical analysis

RevMan software version 5.3 (The Nordic Cochrane Centre, Cochrane Collaboration, Copenhagen) was used for statistical analysis. HR was analyzed as a continuous variable and 95% CI was recorded. Heterogeneity was assessed using the χ^2 and I² tests. I² of 0-30, 30-60, 60-70, and >75% represent low, moderate, substantial, and considerable heterogeneity, respectively. Studies with a P-value of <.1 and I² > 40% indicated substantial heterogeneity. The fixed-effects model was used with P >.10 and I²<25%. If significant heterogeneity existed in the fixed-effects model then the random-effects model was used to estimate the pooled HR. The Ztest was used to determine the pooled HR, and the significance was set to reject the null hypothesis at P <.05. Funnel plots were adapted to investigate possible bias.

Results

Studies included

A total of 85 potentially relevant articles were identified with our predefined search strategy. Based on inclusion and exclusion criteria and following the screening of titles and abstracts, 46 studies were excluded. After excluding duplicates, the reviewers identified 16 studies for an

extensive review. Of these, nine studies were entered into the meta-analysis (Figure 1). The quality of articles was assessed by the Oxford Quality Scoring System (OQSS) and was, by and large, acceptable. The main characteristics of the included studies are provided in Table 1.

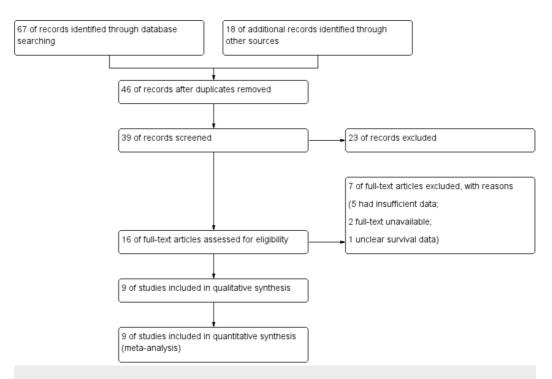

FIGURE 1: PRISMA flow chart showing study selection

PRISMA: Preferred Reporting Items for Systematic Reviews and Meta-Analyses

Meta-analysis results

In the present study, we performed a meta-analysis and examined the association of tumor budding and LNM and OS.

LNM, as the primary outcome, was extracted from seven studies with available data. A pooled HR and its 95% confidence interval (CI) were calculated with a fixed model for LNM. The pooled HR was 3.07 (95% CI: 2.08-4.52 with I² 20% and P 0.28) for LNM with a statistically significant P <.00001 (Figure 2). The result showed that high tumor budding is associated with LNM.

Study or Subgroup	log[Hazard Ratio] S	E Weight	Hazard Ratio IV, Fixed, 95% Cl	Year	Hazard Ratio IV, Fixed, 95% Cl
Nanxie et al. 2014	0.5822 0.450		, ,		
Angadi et al. 2015	1.9149 0.55		6.79 [2.28, 20.18]		
Hori et al. 2017	2.245 0.871		9.44 [1.71, 52.10]		· · · · · · · · · · · · · · · · · · ·
Yamakawa et al. 2018	0.7975 0.335	6 34.6%	2.22 [1.15, 4.29]	2018	_
Shimizu et al. 2018	1.1151 0.432	9 20.8%	3.05 [1.31, 7.12]	2018	_
Sakata et al. 2018	2.1066 0.838	6 5.5%	8.22 [1.59, 42.53]	2018	
Ebihara et al. 2019	1.3429 1.372	4 2.1%	3.83 [0.26, 56.42]	2019	
Total (95% CI)		100.0%	3.07 [2.08, 4.52]		•
Heterogeneity: Chi ² = 7.4	Хо				
Test for overall effect: Z =				0.01 0.1 1 10 100 Favours High TBP Favours Low TBP	

FIGURE 2: Forest plot showing tumor budding and LNM

LNM: Lymph node metastasis; SE: standard error; CI: confidence interval

Overall survival, as the primary outcome, was extracted from five studies with available data.

The pooled HR was 2.40 (95% CI: 1.84-3.14 with I² 0% and *P* 0.53) for OS with a statistically significant P <.00001 (Figure 3). The result showed that high tumor-budding is associated with poor OS.

				Hazard Ratio		Hazard Ratio
Study or Subgroup	log[Hazard Ratio]	SE	Weight	IV, Fixed, 95% Cl	Year	IV, Fixed, 95% Cl
Wang et al. 2011	1.1082	0.3485	15.4%	3.03 [1.53, 6.00]	2011	
Nanxie et al. 2014	1.7192	0.7722	3.1%	5.58 [1.23, 25.35]	2014	
Shimizu et al. 2018	0.7839	0.1897	52.0%	2.19 [1.51, 3.18]	2018	
Elseragy et al. 2019	0.708	0.2749	24.8%	2.03 [1.18, 3.48]	2019	
Ebihara et al. 2019	1.4839	0.6379	4.6%	4.41 [1.26, 15.40]	2019	
Total (95% CI)			100.0%	2.40 [1.84, 3.14]		◆
Heterogeneity: Chi² = 3.15, df = 4 (P = 0.53); l² = 0%						
Test for overall effect: Z = 6.41 (P < 0.00001)						0.01 0.1 1 10 100 Favours High TBP Favours Low TBP

FIGURE 3: Forest plot showing tumor budding and OS

OS: overall survival; SE: standard error; CI: confidence interval

Publication bias

The publication bias of the included studies was evaluated by funnel plots. No publication bias was established for LNM and OS, as shown in Figure 4 and Figure 5, respectively [3-5,7-12]. This indicated that the publication bias was minute in the current meta-analysis.

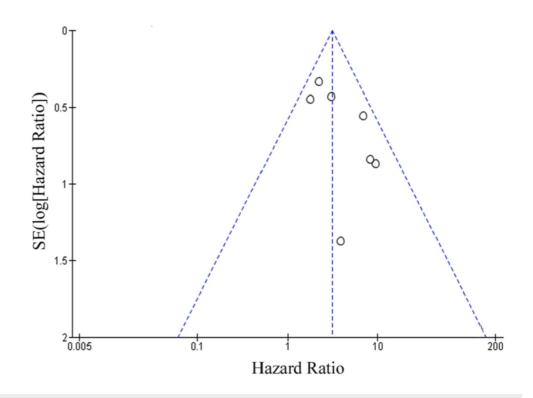

FIGURE 4: Funnel plot showing tumor budding and LNM

LNM: lymph node metastasis; SE: standard error

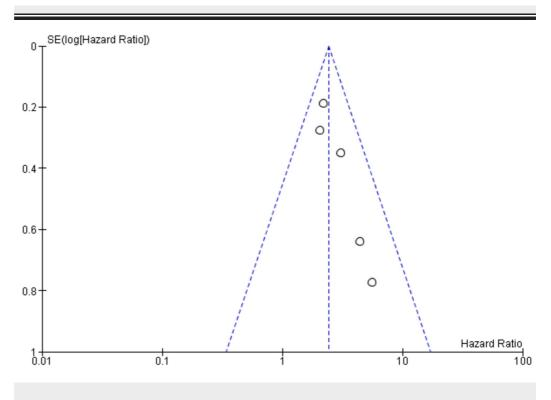

FIGURE 5: Funnel plot showing tumor budding and OS

OS: overall survival; SE: standard error

Discussion

Oral squamous cell carcinoma (OSCC) presents with a clinically node-positive disease in about 18%-45% cases [13]. The LNM more commonly seen with OSCC are level I and II cervical lymph nodes. This most common lymph nodal involvement occurs in up to 60%-70% of tongue cancers [14]. The total number of positive nodes has been recognized as a prognostic marker of adverse outcomes [15]. The OS benefit with LNM and the actuarial OS in patients without LNM is 95% and 71%, respectively [16].

Many prognostic markers have been correlated with survival outcome in OSCC, with numerous studies, which repeatedly demonstrated tumor budding as one such promising prognostic marker. In accordance with the International Tumor Budding Consensus Conference (ITBCC 2016) recommendation, tumor budding or sprouting is a continuous phenomenon characterized by the presence of single cancer cells or small clusters of less than five cancer cells outside the main part of the tumor [17-18]. Xie et al. reported an excellent reproducibility and reliability of the ITBCC 2016 scoring method of tumor budding in oral tongue cancer [19]. It is an expression of loss of cellular cohesion and active invasive movement indicating the aggressiveness of the malignancy. It is considered the first histopathological event and initiator of metastasis [20].

This meta-analysis was intended to emphasize the association between tumor budding and LNM and OS in tongue cancer. Our study results demonstrated that a higher tumor budding pattern is associated with an increased incidence of LNM and OS. These findings were further supported by a recent meta-analysis by Almangush et al., which included 16 studies that evaluated the prognostic value of tumor budding in OSCC. They showed that there was a significant association between tumor budding and LNM (odds ratio=7.08, 95% CI=1.75-

28.73) and overall OS (HR=1.88, 95% CI=1.25-2.82), adding strength to our results [21].

There are certain limitations in our study that need to be specified. First, there was an inclusion of retrospective studies; hence, there exists a possibility of unavoidable selection bias. Second, there are no randomized controlled trials on this topic that needs to be addressed. Lastly, the absence of prospective studies was also to be noted.

However, the strengths of this meta-analysis are the precision of estimates that are based on a large dataset. This meta-analysis included nine studies involving 1448 patients. The statistical power is satisfactory enough to hold up the results. To our knowledge, this study is the largest analysis of the impact of tumor budding on LNM and OS in oral tongue cancer. The other strengths of this meta-analysis are the precision of tumor budding-specific estimates and the investigation of many covariates. The cut-off value of tumor buds for predicting LNM in each included study is different altogether. The most reliable cut-off value for defining the tumor budding pattern, which could predict the prognosis of tongue cancer patients, is a subject of debate. However, in our study, there is significant statistical power with little heterogeneity when a cut-off of five buds or more is associated with a higher chance of metastasis and poor OS. The other strength of our meta-analysis is the minimal heterogeneity between studies and their subgroups enhances the robustness of the results.

Our findings should be expounded within the order of the effectiveness and limitations of a study-level meta-analysis of heterogeneous studies. Therefore, a large cohort study or an individual patient data meta-analysis is required to assert our results and ascertain the inconsiderable differences.

Conclusions

Our meta-analysis reviewed the current research targeting the prognostic role of tumor budding in predicting lymph node metastasis and assessing survival in tongue cancer patients. Our findings have demonstrated that a higher tumor budding score is a predictor of poor survival and a higher chance of lymph node metastasis. We conclude that the tumor budding could provide answers for the lacunae in the current TNM staging system.

Additional Information

Disclosures

Human subjects: All authors have confirmed that this study did not involve human participants or tissue. Animal subjects: All authors have confirmed that this study did not involve animal subjects or tissue. Conflicts of interest: In compliance with the ICMJE uniform disclosure form, all authors declare the following: Payment/services info: All authors have declared that no financial support was received from any organization for the submitted work.
Financial relationships: All authors have declared that they have no financial relationships at present or within the previous three years with any organizations that might have an interest in the submitted work. Other relationships: All authors have declared that there are no other relationships or activities that could appear to have influenced the submitted work.

References

- Chatterjee D, Bansal V, Malik V, et al.: Tumour budding and worse pattern of invasion can predict nodal metastasis in oral cancers and associated with poor survival in early-stage tumors. Ear Nose Throat J. 2019, 98:112-119. 10.1177/0145561319848669
- Fritz A, Percy C, Jack A, Shanmugaratnam K, Sobin L, Parkin DM, Whelan S: International Classification of Diseases for Oncology. World Health Organization, Geneva, Switzerland; 2000.

- Elseragy A, Salo T, Coletta RD, et al.: A proposal to revise the histopathologic grading system of early oral tongue cancer incorporating tumour budding. Am J Surg Pathol. 2019, 43:703-709. 10.1097/PAS.00000000001241
- 4. Wang C, Huang H, Huang Z, et al.: Tumour budding correlates with poor prognosis and epithelial-mesenchymal transition in tongue squamous cell carcinoma. J Oral Pathol Med. 2011, 40:545-551. 10.1111/j.1600-0714.2011.01041.x
- Ebihara Y, Yoshida S, Nakahira M, et al.: Importance of tumour budding grade as independent prognostic factor for early tongue squamous cell carcinoma. Head Neck. 2019, 41:1809-1815. 10.1002/hed.25614
- Jadad AR, Moore RA, Carroll D, Jenkinson C, Reynolds JM, Gavaghan DJ, McQuay HJ: Assessing the quality of reports of randomized clinical trials: is blinding necessary? . Control Clin Trials. 1996, 17:1-12. 10.1016/0197-2456(95)00134-4
- Xie N, Wang C, Liu X, Li R, Hou J, Chen X, Huang H: Tumour budding correlates with occult cervical lymph node metastasis and poor prognosis in clinical early-stage tongue squamous cell carcinoma. J Oral Pathol Med. 2015, 44:266-272. 10.1111/jop.12242
- 8. Angadi P, Patil P, Hallikeri K, Mallapur M, Hallikerimath S, Kale A: Tumour budding is an independent prognostic factor for prediction of lymph node metastasis in oral squamous cell carcinoma. Int J Surg Pathol. 2015, 23:102-110. 10.1177/1066896914565022
- 9. Hori Y, Kubota A, Yokose T, et al.: Predictive significance of tumor depth and budding for late lymph node metastases in patients with clinical no early oral tongue carcinoma. Head Neck Pathol. 2017, 11:477-486. 10.1007/s12105-017-0814-1
- 10. Yamakawa N, Kirita T, Umeda M, et al.: Tumour budding and adjacent tissue at the invasive front correlate with delayed neck metastasis in clinical early-stage tongue squamous cell carcinoma. J Surg Oncol. 2019, 119:370-378. 10.1002/jso.25334
- 11. Shimizu S, Miyazaki A, Sonoda T, et al.: Tumour budding is an independent prognostic marker in early stage oral squamous cell carcinoma: with special reference to the mode of invasion and worst pattern of invasion. PLoS One. 2018, 13:e0195451. 10.1371/journal.pone.0195451
- 12. Sakata J, Yamana K, Yoshida R, et al.: Tumour budding as a novel predictor of occult metastasis in cT2N0 tongue squamous cell carcinoma. Hum Pathol. 2018, 76:1-8. 10.1016/j.humpath.2017.12.021
- El-Naaj, Imad Abu, Shveis M, Sabo E, Peled M: Incidence of oral cancer occult metastasis and survival of T1-T2N0 oral cancer patients. J Oral Maxillofac Surg. 2011, 69:2674-2679. 10.1016/j.joms.2011.02.012
- 14. Sano D, Myers JN: Metastasis of squamous cell carcinoma of the oral tongue . Cancer Metastasis Rev. 2007, 26:645-662. 10.1007/s10555-007-9082-y
- Karjol U, Jonnada P, Chandranath A, Cherukuru S: Lymph node ratio as a prognostic marker in rectal cancer survival: a systematic review and meta-analysis. Cureus. 2020, 12:e8047. 10.7759/cureus.8047
- Woolgar JA, Scott J, Vaughan ED, Brown JS, West CR, Rogers S: Survival, metastasis and recurrence of oral cancer in relation to pathological features. Ann R Coll Surg Engl. 1995, 77:325-331.
- Mäkitie AA, Almangush A, Rodrigo JP, Ferlito A, Leivo I: Hallmarks of cancer: tumour budding as a sign of invasion and metastasis in head and neck cancer. Head Neck. 2019, 41:3712-3718. 10.1002/hed.25872
- Lugli A, Kirsch R, Ajioka Y, et al.: Recommendations for reporting tumour budding in colorectal cancer based on the international tumour budding consensus conference (ITBCC) 2016. Mod Pathol. 2017, 30:1299-1311.
- Xie N, Yu P, Liu H, et al.: Validation of the international tumour budding consensus conference (2016) recommendations in oral tongue squamous cell carcinoma. J Oral Pathol Med. 2019, 48:451-458. 10.1111/jop.12856
- Koike M, Kodera Y, Itoh Y, Nakayama G, Fujiwara M, Hamajima N, Nakao A: Multivariate analysis of the pathologic features of esophageal squamous cell cancer: tumour budding is a significant independent prognostic factor. Ann Surg Oncol. 2008, 15:1977-1982. 10.1245/s10434-008-9901-6
- 21. Almangush A, Pirinen M, Heikkinen I, Makitie AA, Salo T, Leivo I: Tumour budding in oral squamous cell carcinoma: a meta-analysis. Br J Cancer. 2018, 118:577-586.