Ophthalmic Images

Archipelago keratitis

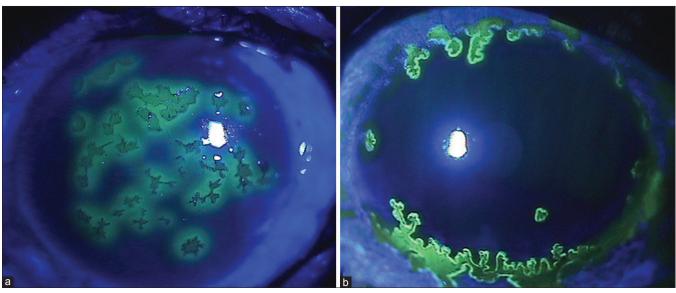

Figure 1: (a) Diffuse slit examination of the cornea, stained with rosebengal and fluorescein under cobalt blue filter showing multiple foci or islands of small dendrites spread across the entire cornea. (b) Diffuse slit examination of the cornea stained with fluorescein under cobalt blue filter showing multiple islands and a chain of dendrites at limbus

Archipelago keratitis is an atypical form of herpes simplex virus epithelial keratitis. It can present as multiple foci of small dendritic epithelial keratitis [Fig. 1] involving either the periphery or the entire cornea resembling an archipelago (Greek word: cluster of islands).^[1] The migration of limbal epithelial cells to the center of the cornea facilitates the viral spread, resulting in this unique pattern. This is seen with induced immunosuppression with systemic or topical agents or due to acquired immune deficiency. Diagnosis is clinical with a history of immunosuppression. Prompt initiation of topical antiviral therapy will aid in complete resolution.

Financial support and sponsorship Nil.

Conflicts of interest

There are no conflicts of interest.

Himanshu P Matalia, Chinnappaiah Nandini, Majji Saishree, Jyoti Matalia¹

Department of Cornea and Refractive Surgery, ¹Pediatiric Ophthalmology Services, Narayana Nethralaya, Bangalore, Karnataka, India

Correspondence to: Dr. Chinnappaiah Nandini, Department of Cornea and Refractive Surgery, Narayana Nethralaya-2, Narayana Health City, 258/A, Bommasandra, Hosur Road, Bangalore - 560 099, India. E-mail: drcnandini@gmail.com

Reference

 Gabison EE, Alfonsi N, Doan S, Racine L, Sultan G, Baudouin C, et al. Archipelago keratitis: a clinical variant of recurrent herpetic keratitis? Ophthalmology 2007;114:2000-5.

This is an open access journal, and articles are distributed under the terms of the Creative Commons Attribution-NonCommercial-ShareAlike 4.0 License, which allows others to remix, tweak, and build upon the work non-commercially, as long as appropriate credit is given and the new creations are licensed under the identical terms.

Access this article online	
Quick Response Code:	Website:
同時的發展同	www.ijo.in
	DOI: 10.4103/ijo.IJO_1354_18
ELIOSOMESTES	

Cite this article as: Matalia HP, Nandini C, Saishree M, Matalia J. Archipelago keratitis. Indian J Ophthalmol 2019;67:555.