

einstein

Official Publication of the Instituto Israelita de Ensino e Pesquisa Albert Einstein

ISSN: 1679-4508 | e-ISSN: 2317-6385

LEARNING BY IMAGES

Left ventricular noncompaction highlighted by three-dimensional and speckle tracking echocardiography

Viviane Tiemi Hotta^{1,2}, Luiz Mário Baptista Martinelli^{1,2}, Valdir Ambrósio Moisés^{2,3}, Charles Mady¹, Fábio Fernandes¹

¹ Instituto do Coração (InCor), Hospital das Clínicas, Faculdade de Medicina, Universidade de São Paulo, São Paulo, SP, Brazil.

² Fleury Medicina e Saúde, Grupo Fleury, São Paulo, SP, Brazil.

³ Escola Paulista de Medicina, Universidade Federal de São Paulo, São Paulo, SP, Brazil.

DOI: 10.31744/einstein_journal/2022AI6853

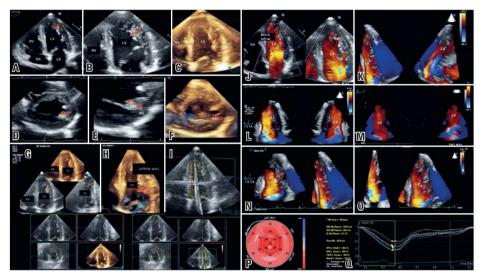

Source: Hotta VT, Martinelli LM, Fernandes F, Moises VA, Vieira ML, Mady C. P697 left ventricular non compaction highlighted by three-dimensional and speckle tracking echocardiography [Poster Session i394]. Eur Heart J Cardiovasc Imaging. 2020;21(Supp 1):jez319.371.^(a)

LA: left atrium; LV: left ventricle; RA: right atrium; RV: right ventricle; MNC: noncompacted myocardium; MC: compacted myocardium. **Figure 1.** Images from conventional, three-dimensional and speckle tracking echocardiography. 2D echo and 3D echo, respectively, on apical 4-chamber view (A, B and C) and transversal view (D, E and F) depicting left ventricular noncompaction (red arrows). 3D echo on apical 4-chamber and transversal view of the same patient (C and F). 3D and triplanar views of the left ventricle (G, H and I). 2D (J) and 3D color Doppler (K to 0) showing blood flow within the left ventricle recesses. Strain analysis with global longitudinal strain slightly decreased = -17% (P and Q)

Left ventricular noncompaction (LVNC) is a relatively new and heterogeneous cardiomyopathy, first reported by Chin et al. in 1990.⁽¹⁾ It is characterized by prominent ventricular trabeculations, intratrabecular recesses and a bi-layered myocardium, composed of compacted and noncompacted layers.^(1,2) Left ventricular noncompaction may be an isolated finding or associated to other cardiomyopathies, metabolic disorders and congenital heart diseases.⁽²⁾ It is believed to result from failure of ventricular compaction in the embryogenic phase, with increasing evidence of a genetic component.⁽²⁾

Since its first description, much has been learned about this disease, but there are some limitations for its diagnosis. Cardiac magnetic resonance imaging is considered the gold standard for diagnosis of LVNC, but echocardiography

How to cite this article:

Hotta VT, Martinelli LM, Moisés VA, Mady C, Fernandes F. Left ventricular noncompaction highlighted by three-dimensional and speckle tracking echocardiography. einstein (São Paulo). 2022;20:eAl6853.

Corresponding author:

Viviane Tiemi Hotta Avenida Dr. Enéas Carvalho de Aguiar, 44 - Cerqueira Cesar Zip code: 05403-000 - São Paulo, SP, Brazil Phone: (55 11) 2661-5057 E-mail: viviane.hotta@gmail.com

Received on:

June 17, 2021

Accepted on: Jan 6, 2022

Copyright 2022

This content is licensed under a Creative Commons Attribution 4.0 International License. remains the first line imaging modality due to its availability and cost-effectiveness.

We report a case of an asymptomatic 21-yearold male, with no personal or family history of cardiomyopathy. Two-dimensional echocardiography echo) showed increased left ventricular (2D trabeculation in the apical segments of lateral and anterior walls, and a noncompacted myocardium/ compacted + noncompacted myocardium ratio of 0.33, compatible with LVNC, according to Chin's criteria.⁽¹⁾ 3D echo provided more detailed left ventricle morphology analysis and 3D echo color Doppler demonstrated ventricular flow within the intraventricular recesses. Strain analysis by speckle tracking echocardiography (STE) evidenced global longitudinal strain = -17% (normal values <-18%). probably related to an incipient systolic dysfunction not shown by evaluation of left ventricular ejection fraction in 2D echo (Figure 1).

This case illustrates echocardiographic modalities for LVNC diagnosis. 3D echo and STE are technologies that may play an incremental role in evaluation of LVNC but need further investigation and validation.⁽³⁾

AUTHORS' CONTRIBUTION

Viviane Tiemi Hotta: conception and writing of the manuscript, acquisition and processing of images,

critical review of the manuscript. Luiz Mário Baptista Martinelli: acquisition, image processing, critical review of the manuscript. Valdir Ambrósio Moisés, Charles Mady and Fábio Fernandes: critical review of the manuscript.

AUTHORS' INFORMATION

Hotta VT: http://orcid.org/0000-0002-9236-3815 Martinelli LM: http://orcid.org/0000-0002-3198-7114 Moisés VA: http://orcid.org/0000-0001-8952-8474 Mady C: http://orcid.org/0000-0002-8838-199X Fernandes F: http://orcid.org/0000-0002-9323-8805

REFERENCES

- Chin TK, Perloff JK, Williams RG, Jue K, Mohrmann R. Isolated noncompaction of left ventricular myocardium. A study of eight cases. Circulation. 1990;82(2):507-13.
- Mavrogeni SI, Markousis-Mavrogenis G, Vartela V, Manolopoulou D, Abate E et al. The pivotal role of cardiovascular imaging in the identification and risk stratification of non-compaction cardiomyopathy patients. Heart Fail Rev. 2020;25(6):1007-15. Review.
- Hotta VT, Martinelli LM, Fernandes F, Moises VA, Vieira ML, Mady C. P697 left ventricular non compaction highlighted by three-dimensional and speckle tracking echocardiography [Poster Session i394]. Eur Heart J Cardiovasc Imaging. 2020;21(Supp 1):jez319.371.