



Case report

Bilateral injection-site granuloma by subcutaneous administration of luteinizing hormone-releasing hormone analogue: a case report

Riko Kitazawa¹, Fukashi Yamamichi², Toshiharu Hidaka³,
Shinichi Morishita², Takeshi Kondo¹, Kiyoshi Mori¹ and Sohei Kitazawa^{1*}

Addresses: ¹Division of Pathology, Department of Pathology, Kobe University Graduate School of Medicine, 7-5-1 Kusunoki-cyo, Chuo-ku, Kobe 650-0017, Japan

²Division of Urology, Kobe 100 Years Memorial Hospital, 1-9-1 Misaki-cho, Hyogo-ku, Kobe 652-0855, Japan

³Division of Surgery, Kobe 100 Years Memorial Hospital, 1-9-1 Misaki-cho, Hyogo-ku, Kobe 652-0855, Japan

Email: RK - riko@med.kobe-u.ac.jp; FY - morishita@kobe-century-mh.or.jp; TH - Hidaka@kobe-century-mh.or.jp;

SM - morishita@kobe-century-mh.or.jp; TK - kondo@med.kobe-u.ac.jp; KM - kiyoshim@med.kobe-u.ac.jp; SK* - kitazawa@med.kobe-u.ac.jp

* Corresponding author

Received: 17 June 2009 Accepted: 19 August 2009 Published: 15 September 2009

Cases Journal 2009, **2**:8326 doi: 10.4076/1757-1626-2-8326

This article is available from: <http://casesjournal.com/casesjournal/article/view/8326>

© 2009 Kitazawa et al.; licensee Cases Network Ltd.

This is an Open Access article distributed under the terms of the Creative Commons Attribution License (<http://creativecommons.org/licenses/by/3.0>), which permits unrestricted use, distribution, and reproduction in any medium, provided the original work is properly cited.

Abstract

We report a typical case of injection-site granuloma attributed to subcutaneous administration of leuprorelin acetate, an LHRH agonist. A 70-year-old man who had undergone total prostatectomy and was subsequently given leuprorelin injections for prostatic cancer presented with bilateral nodules in the lower abdominal wall. An excisional biopsy revealed a non-caseous epithelioid granuloma consisting of CD-68 positive histiocytic cells with infiltration of T-lymphocytes and eosinophils; skin metastasis from prostatic adenocarcinoma was ruled out through histological and immunohistochemical analysis. Generally, granulomas may be caused by delayed-type hypersensitivity to the constituents of leuprorelin acetate injections.

Introduction

Although clinically localized prostatic cancer is treated by prostatectomy or radiotherapy (external beam radiotherapy or brachytherapy), endocrine therapy is chosen for advanced or metastatic cancer because most prostatic cancer cells depend on androgens for their growth. To deprive of androgens, synthetic agonists of luteinizing hormone-releasing hormone (LHRH) are administered instead of conducting an orchiectomy [1]. LHRH agonists, after the initial transient flare-up of LH secretion, suppress LH release and sex hormones by down-regulating the receptors of gonadotrophs of the pituitary gland and

ablating androgens. Although decrease of libido and osteopenia are well-known as the major side effects of LHRH agonists, we describe a rare case of injection-site granuloma (attributed to subcutaneous administration of an LHRH agonist) and emphasize its importance since it could mimic cancer metastasis, as in this case.

Case presentation

A 70-year-old Japanese man presenting with bilateral subcutaneous nodules in the lower abdominal region was referred to our hospital. He had undergone total prostatectomy 6 months earlier and had then received monthly

subcutaneous injections of 3.7 mg leuporelin acetate, a synthetic LHRH agonist. The bilateral nodules in the lower abdomen were located at the sites of the leuporelin injections. The nodules were excised to rule out skin metastasis from prostatic cancer.

Pathologic findings

Grossly, the well-circumscribed nodules, approximately 20 mm in diameter, were located in the upper dermis of subcutaneous adipose tissue (Figure 1). Microscopically, they were non-caseous granulomatous lesions with multinucleated giant cells containing lipid droplets infiltrated with lymphocytes and eosinophils (Figure 2A). Ziehl-Neelsen, Periodic acid-Schiff (PAS) and Grocott staining showed no bacterial, fungal or protozoan component. Immunohistochemically, epithelioid cells were negative for cytokeratin 7, cytokeratin 20, low molecular weight keratin (CAM5.2) and prostate specific antigen (PSA), indicating that metastasis from prostatic cancer could be ruled out. Furthermore, epithelioid cells and multinucleated giant cells positive for CD68 (Fig. 2B) were histiocytic cells; infiltrating lymphocytes positive for CD-3 (Figure 2C), but negative for CD-20, were T-lymphocytes. These findings suggested that the granulomas at the injection sites were caused by delayed-type hypersensitivity to the leuporelin acetate.

Discussion

Long-acting, synthetic LHRH agonists such as leuporelin and goserelin acetate have been widely used for advanced

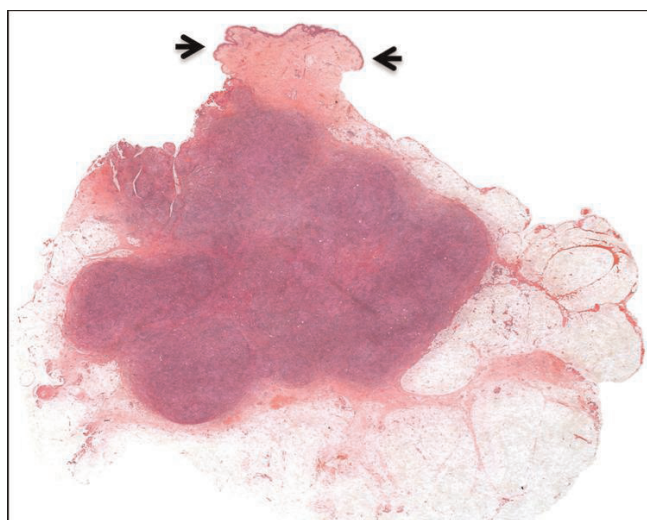

Figure 1. Cross-section of the lesion excised from the right lower abdomen. Epidermis covering the lesion (arrows) was intact. The well-circumscribed nodules, 17 × 15 mm, were located in the upper dermis to subcutaneous adipose tissue (HE, X10).

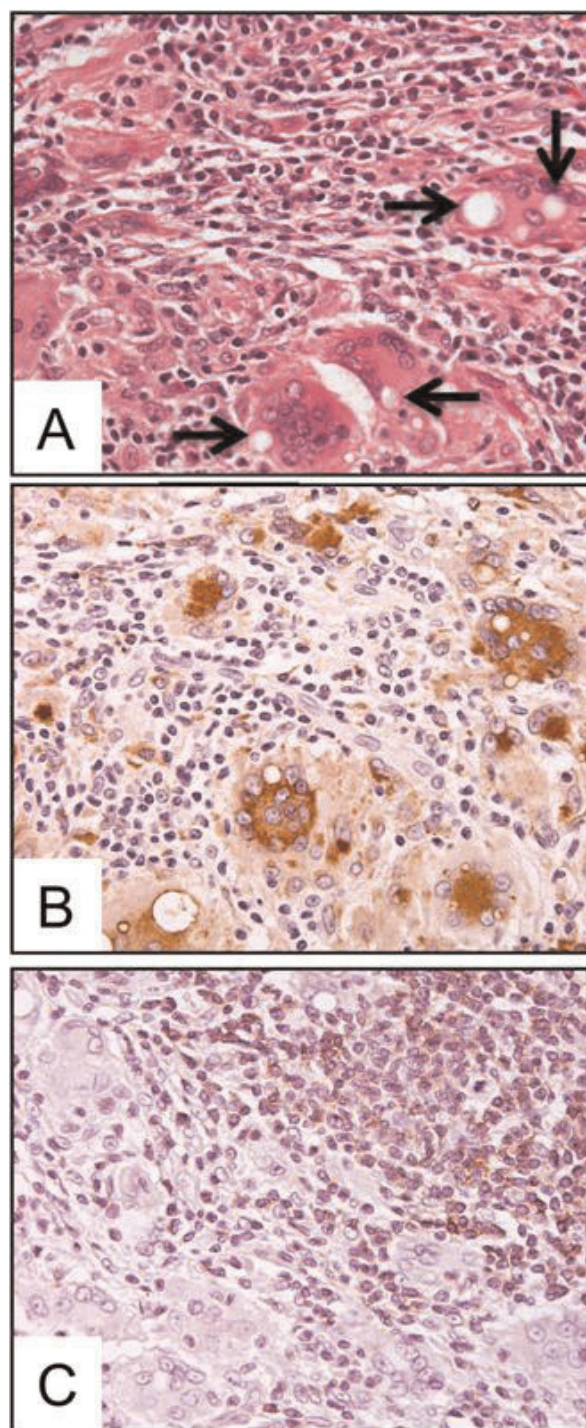

Figure 2. Microscopic findings of non-caseous epithelioid granulomatous lesion. **(A):** High-power view of the nodule revealed epithelioid cells and multinucleated giant cells with droplets (arrows) and infiltration of eosinophils and lymphocytes (HE, X400). **(B):** Immunohistochemical staining for CD-68. Epithelioid cells and multi-nucleated giant cells were positive for CD-68. **(C):** Immunohistochemical staining for CD-3. (counterstained with Hematoxylin, X400).

prostatic cancer [2]. Major side effects of LHRH analogues are hot flashes, osteopenia and decreased libido due to androgen deprivation. Injection-site granuloma is associated with insulin and aluminum-containing tetanus toxoid vaccines [3]. Injections of LHRH analogue rarely cause skin lesion-mimicking metastasis of prostatic cancer [4-6]. In this case, histological and immunohistochemical analysis of the lesions at the injection sites ruled out skin metastasis and infection by microorganisms. Granulomas consisting of CD-68 positive histiocytes and CD3-positive T lymphocytes were compatible with those seen in delayed-type hypersensitivity reactions; droplet-containing phagosomes were also observed in mono- and multi-nucleated histiocytes. Since leuprorelin acetate is combined with lactic acid, glycolic acid co-polymers or lactic acid polymers, the formation of granulomas may be related to the co-polymers or to the LHRH analogue itself. Indeed, Manasco *et al.* have demonstrated that the polymer, and not the diluent of leuprorelin acetate, elicits a skin reaction, concluding that the causative agent is the polymer [7]. Therefore, in prostatic cancer patients treated with LHRH analogues, both the remission due to the expansion of testosterone-insensitive clones and the possible failure of leuprorelin administration because of local skin reaction should be taken into consideration. In summary, we reported a case of bilateral injection-site granuloma by leuprorelin administration.

Consent

Written informed consent was obtained from the patient for publication of this case report and accompanying images. A copy of the written consent is available for view by the Editor-in-Chief of the journal.

Competing interests

The authors declare that they have no competing interests.

Authors' contributions

RK performed the histological examinations and was the major contributor in writing the manuscript. SM, TH and FY were contributors in the clinical management of the patient. KM and TK assisted in immunohistochemical evaluations. SK supported the case analysis and the writing of the manuscript. All authors read and approved the final manuscript.

Acknowledgements

The authors thank Shuichi Matsuda, Noriko Sakamoto and Miki Zenigami-Yamasaki for their excellent technical assistance.

References

1. Mcleod DG: **Hormonal therapy: Historical perspective to future directions.** *Urology* 2003, **43**:3-7.
2. Marks LS: **Luteinizing hormone-releasing hormone agonists in the treatment of men with prostate cancer: Timing, alternatives, and the 1-year implant.** *Urology* 2003, **62**:36-42.
3. Fawcett HA, Smith NP: **Injection-site granuloma due to aluminum.** *Arch Dermatol* 1984, **120**:1318-1322.
4. Whitaker IS, Fazel HB: **Leuprorelin acetate granulomas: recurrent subcutaneous nodules mimicking metastatic deposits at injection sites.** *BJU Int* 2002, **90**:350.
5. Sakamoto R, Higashi Y, Mera K, Kanekura T, Kanzaki T: **Granulomas induced by subcutaneous injection of leuprorelin acetate.** *J Dermatol* 2006, **1**:43-45.
6. Shiota M, Tokuda N, Kanou T, Yamasaki H: **Injection-site granulomas resulting from the administration of both leuprorelin acetate and goserelin acetate for the treatment of prostatic cancer.** *J Nippon Med Sch* 2007, **74**:306-308.
7. Manasco PK, Pescovitz OH, Blizzard RM: **Local reactions to depot leuprolide therapy for central precocious puberty.** *J Pediatr* 1993, **123**:334-335.

Do you have a case to share?

Submit your case report today

- Rapid peer review
- Fast publication
- PubMed indexing
- Inclusion in Cases Database

Any patient, any case, can teach us something



**CASES
NETWORK**

www.casesnetwork.com