Delayed Cavernous Carotid Artery Pseudoaneurysm Caused by Absorbable Plate Following Transsphenoidal Surgery: Case Report and Review of the Literature

Alexander Tuchman¹ Alexander A. Khalessi¹ Frank J. Attenello¹ Arun P. Amar¹ Gabriel Zada¹

| Neurol Surg Rep 2013;74:10-16.

Address for correspondence Alexander Tuchman, Department of Neurosurgery, University of Southern California, 1200 N. State Street, Suite 3300, Los Angeles, CA 90033, USA (e-mail: alexandertuchman@qmail.com).

Abstract

Background Bioabsorbable plates are frequently utilized in the repair of skull base defects following transsphenoidal operations. Traumatic intracranial pseudoaneurysms are a rare complication of transsphenoidal surgery. To date, iatrogenic carotid pseudoaneurysm associated with the use of an absorbable plate has been reported once. **Results** A 57-year-old man with a large nonfunctional pituitary macroadenoma underwent an endoscopic transsphenoidal operation with gross total resection. An absorbable plate was placed extradurally to reconstruct the sellar floor. He experienced delayed repeated epistaxis, followed by a right middle cerebral artery distribution embolic stroke. Computed tomorgraphy (CT) angiogram 6 weeks postoperatively revealed a 6×4 mm pseudoaneurysm located on the medial wall of the right cavernous internal carotid artery. Stent coiling was used to successfully obliterate the pseudoaneurysm, and the patient fully recovered.

Keywords

- cavernous
- ► carotid
- ► pseudoaneurysm
- ► artery

Conclusion Delayed erosion of the carotid artery wall caused by a plate used to reconstruct the sellar floor may manifest with epistaxis or embolic stroke. The authors' preference is to avoid insertion of a rigid plate for sellar floor reconstruction in the absence of intraoperative cerebrospinal fluid (CSF) leaks, unless it is required to buttress a large skull base defect. Short-segment embolization with stent coiling is the preferred treatment option for carotid pseudoaneurysms following transsphenoidal operations.

Introduction

The transsphenoidal approach is the most commonly utilized operation for the surgical treatment of sellar lesions and is a relatively safe operation in experienced centers. Following resection of pituitary adenomas and other sellar tumors, many surgeons utilize absorbable plates to reconstruct the bony sellar floor to serve as a buttress for the sellar contents and repair construct. Although usually safe, vascular injury in conjunction with insertion of rigid plates following sellar tumor resection has been described once before.

Common complications of transsphenoidal operations include endocrine abnormalities and cerebrospinal fluid (CSF) leaks.³ Vascular injury is a rare but serious complication of transsphenoidal surgery encountered in 0.8 to 1.1% of cases, with an associated mortality of nearly 30%.^{4–6} The majority of vascular injuries are identified at the time of surgery, usually resulting from direct injury to the internal carotid artery during resection of tumor within the cavernous sinus or upon opening of the dura, often resulting in profuse arterial hemorrhage.^{6–9} Other described vascular complications include vasospasm, carotid thrombosis,

¹ Department of Neurosurgery, University of Southern California, Los Angeles, California, USA

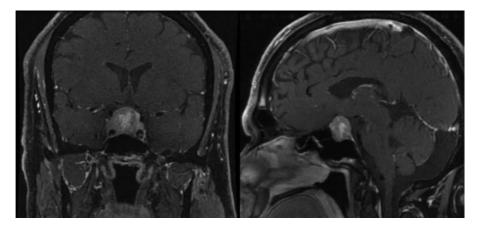

Fig. 1 Preoperative MRI Sella with contrast.

cavernous sinus thrombosis, embolism, caroticocavernous fistula, or pseudoaneurysm.^{2,3,7,8,10–19}

Postoperative carotid pseudoaneurysm, though rare, represents a grave risk to the patient if unrecognized. It may lead to delayed hemorrhagic or embolic complications when the patient is no longer in a monitored hospital setting. This case report highlights the importance of rapid diagnosis and treatment of these lesions. We present a rare case of delayed pseudoaneurysm and embolic stroke following erosion of a rigid plate into the cavernous internal carotid artery.

Case Report

A 57-year-old man with a nonfunctional pituitary macroadenoma causing vision loss underwent a gross total, endoscopic transsphenoidal resection (>Fig. 1). The tumor was invading the right cavernous sinus wall. During the procedure to resect the tumor from this region, there was some venous bleeding that was easily controlled by temporarily packing the area using Gelfoam (Pfizer, New York, New York, USA) with thrombin. Following resection, a custom-fit bioabsorbable plate was placed extradurally to reconstruct the sellar floor. The patient was discharged home on postoperative day 2 in excellent condition. Four weeks later, he experienced epistaxis for which he was treated at an outside emergency department. The bleeding was controlled with nasal packs, and the patient was discharged home. Six weeks following the operation, he presented to clinic with dysarthria as well as left hand and facial weakness and was admitted for further work-up. Neuroimaging revealed subacute infarcts in right middle cerebral artery distribution. Computed tomography (CT) angiogram showed a $6 \times 4 \text{ mm}$ pseudoaneurysm located on the medial wall of the right cavernous internal carotid artery. A hypodensity likely representing the implanted absorbable plate was noted to be compressing the right carotid artery in this region (**>Fig. 2**). Stent coiling with placement of eight detachable coils was used to successfully obliterate the pseudoaneurysm (►Fig. 3). Follow-up digital subtraction angiogram and CT angiogram demonstrated durable obliteration of the pseudoaneurysm with preserved flow through the carotid

artery. On follow-up, the patient's neurological deficits have resolved.

Discussion

latrogenic carotid pseudoaneurysm is an extremely rare complication of transsphenoidal surgery, with only 24 reported cases found in our review of the literature. Only one previous case was associated with sellar floor reconstruction.² A pseudoaneurysm is caused by injury to the carotid artery wall leading to an encapsulated hematoma in communication with the ruptured artery. In general, an aneurysmal rupture of the cavernous carotid will result in a caroticocavernous fistula. However, severe epistaxis and pituitary apoplexy have been reported in patients whose medial cavernous sinus wall has been eroded by tumor or violated during surgery.⁴ Thus, the consequences of aneurysmal rupture support urgent treatment of even incidentally diagnosed lesions, as they represent a grave risk to the postoperative

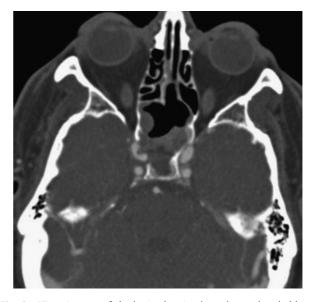

Fig. 2 CT-angiogram of the brain showing hypodense absorbable plate compressing the right cavernous carotid artery.

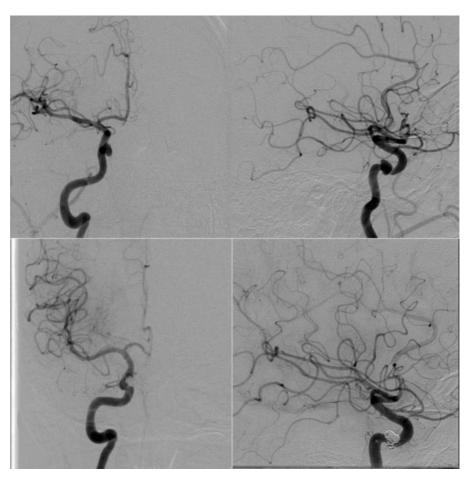

Fig. 3 Digital subtraction angiogram showing right cavernous carotid pseudoaneurysm before and after stent-assisted coil embolization.

patient. Because of the extremely low reported incidence of pseudoaneurysms after transsphenoidal surgery, postoperative angiography is not routinely performed.⁶ Although in cases where there is significant arterial bleeding or concern for carotid injury, many experts recommend immediate postoperative angiography.^{6,15}

Based on the uneventful operative course and features observed on CT angiogram, the pseudoaneurysm was likely caused by erosion of the absorbable plate into the cavernous carotid artery. This has been previously reported by Crowley et al and was also associated with delayed severe epistaxis followed by transient ischemic deficits.² Despite its low complication rates, these cases highlight the risks associated with sellar floor reconstruction.²⁰ Both patients were treated via endovascular means with good results. In a majority of cases, the absorbable plates used to reconstruct the bony sellar floor can be custom fit to approximate the size of the defect. The surgeon must take extra care to ensure that the cut edges are as round and smooth as possible, and that the size of the plate is just large enough to be inserted beneath the bony edges of the lateral sellar floor, and in an extradural fashion. Perhaps more importantly, the authors now make every attempt to only use a rigid buttress when necessary—that is, only in cases where intraoperative CSF leaks are observed in the setting of a large bony defect that cannot be repaired or adequately buttressed with routine techniques, including cellulose sponge, Duragen (Integra LifeSciences Corporation, Plainsboro, New Jersey, USA), and fibrin glue.

According to our search of the literature, 18 publications reporting 24 cases of iatrogenic carotid pseudoaneurysm following transsphenoidal surgery were identified (>Table 1). Among published cases, the mean patient age was 45.6 (range 22 to 74), with a slight female predominance (13/22 patients). Intraoperative arterial hemorrhage requiring packing was described in 17 of 24 cases; 21% of cases reported the operation as uneventful. We recommend additional delayed imaging in patients with high suspicion for arterial injury, considering multiple reports in which the immediate postoperative angiogram was negative, only to have the patient present with a pseudoaneurysm in a delayed fashion. 16,17,21 Common presentations prior to diagnosis included severe epistaxis, 10 postoperative high-suspicion angiogram, 10 routine follow-up imaging, 2 and cranial neuropathy.¹ The interval to diagnosis following surgery varied between 0 days and 10 years. Delay to diagnosis may lead to aneurysmal rupture or embolic stroke outside of a monitored setting. In fact, in nine cases reported in the literature, the patient was discharged from the hospital prior to the diagnosis being made.

The treatment options for cavernous carotid pseudoaneurysms include open or endovascular surgery. Although conservative management may be an option, one report in which

This document was downloaded for personal use only. Unauthorized distribution is strictly prohibited.

	Age/sex	Lesion	Intraoperative findings	Presentation/diagnosis of pseudoaneurysm	Time to diagnosis	Treatment	Outcome
Wilson 1978 ¹⁹	NR	GH adenoma	Hemorrhage controlled with packing	Delayed epistaxis	NR	Emergency carotid ligation	NR
Paullus 1979 ¹⁴	48M	Pituitary adenoma	Hemorrhage controlled with packing	Proptosis, complete left external ophthalmoplegia	6 days	Clip left supraclinoid ICA, aneurysm embolized with muscle plugs, common carotid ligation	Panhypopituitary
Cabezudo 1981 ¹⁰	41F	GH adenoma	Hemorrhage controlled with packing	Delayed epistaxis	1 month	Gradual closure of carotid with Selverstone clamp over 7 days	Соод
Reddy 1990 ¹⁶	56F	GH Macroadenoma	Hemorrhage controlled with packing	Delayed epistaxis after negative angiogram on POD 1 and 7	6 weeks	Surgical clip of supraclinoid ICA and ligation of extracranial ICA	Cood
Ahuja 1992 ⁷	52F	GH microadenoma	Hemorrhage controlled with packing	Follow-up angiogram	9 days	Endovascular balloon occlusion of ICA	Temporary hemiparesis
Raymond 1997 ¹⁵	51F	ACTH adenoma	Unremarkable	Delayed epistaxis	10 years	Endovascular balloon occlusion	Cood
Raymond 1997 ¹⁵	28M	GH adenoma	Hemorrhage controlled with packing	Angiogram	10 days	Surgical packing	Cood
Raymond 1997 ¹⁵	74F	Pituitary Macroadenoma	Hemorrhage controlled with packing	Postoperative angiogram	Immediate	Failed carotid occlusion test no further treatment	Death at 2 years secondary to epistaxis
Bavinzki 1997 ²⁶	54F	NR	NR	Headache, giant aneurysm noted on head CT	1 year	Cavernous carotid artery occlusion with Fogarty balloon catheter inserted through cervical ICA	Cood
Chen 1998 ²¹	25F	Traumatic CSF leak	Hemorrhage controlled with packing	Delayed epistaxis	5 days	Endovascular balloon occlusion of ICA	Balloon migration causing episode of ep- istaxis, good at 6 years
Chen 1998 ²¹	27F	Pituitary adenoma	Hemorrhage controlled with packing	Postoperative angiogram	Immediate	Endovascular balloon and coil occlusion of ICA	Cood
Chen 1998 ²¹	63M	Recurrent pituitary adenoma	Hemorrhage controlled with packing	Initial negative angio- gram delayed epistaxis	2 weeks	Failed BTO, coil emboli- zation of pseudoaneurysm	Cood
Laws 1999 ⁶	NR	NR	NR	NR	NR	Open repair via pterional craniotomy	NR

Table 1 Diagnosis, Treatment, and Outcome of Pseudoaneurysms Following Transsphenoidal Surgery

(Continued)

This document was downloaded for personal use only. Unauthorized distribution is strictly prohibited.

6	
(Continued)	
nti	
2	
_	
Table	
F	

Abbreviations: ACTH, adrenocorticotropic hormone; BTO, balloon test occlusion; CSF, cerebrospinal fluid; CT, computed tomography; GH, growth hormone; ICA, internal carotid artery; MRI, magnetic resonance imaging; NR, not reported, POD, postoperative day; PTCA, percutaneous trasnluminal coronary angioplasty; PTFE, polytetrafluoroethylene.

a patient refused surgical management resulted in death at 2 years secondary to uncontrollable epistaxis. 15 Despite reports that conservatively managed postprocedure femoral pseudoaneurysms spontaneously close in 89% of patients, we recommend treatment even in incidental false aneurysms of the carotid because of the higher morbidity associated with carotid rupture.²²

Additional surgical options for cavernous carotid pseudoaneurysms include extracranial to intracranial (EC-IC) bypass with carotid occlusion, craniotomy with direct repair of the carotid artery within the cavernous sinus, or trapping the aneurysm via cervical carotid ligation and supraclinoid carotid clip ligation.^{6,13,15,23,24} Endovascular options may include balloon occlusion of the carotid artery, coil embolization of the pseudoaneurysm or carotid artery, and/or placement of a flow-diverting stent.^{3,7,8,12,15,18} With the advancement in endovascular techniques, open surgery has become less common. Successful carotid artery occlusion, aneurysm trapping, stenting, or coiling can be achieved without subjecting the patient to the risks associated with open craniotomy and manipulation of a cavernous carotid pseudoaneurysm.

Some authors prefer carotid occlusion, when feasible, to avoid the risks associated with manipulation of the false aneurysm. Coil migration of cavernous pseudoaneurysms has been reported. Struffert described two cases requiring repeat transsphenoidal surgery to retrieve coils that had migrated from a pseudoaneurysm into the patients' nostril.¹⁷ The use of a flow-iverting stent may obviate the need for an intra-aneurysmal embolization.^{18,25} However, flow-diverting stents surrender future endovascular access to the pseudoaneurysm, because once deployed a microcatheter cannot be passed through it. If the patient experiences breakthrough bleeding, he or she could not be treated with further embolic agents.

Conclusion

Although rare, erosion of an absorbable plate used to reconstruct the bony sellar floor may cause a carotid artery pseudoaneurysm, potentially resulting in a subacute presentation of epistaxis or embolic stroke. The authors' preference is to avoid the use of rigid plating for sellar floor reconstruction in the absence of intraoperative CSF leaks, unless required to buttress a large skull base defect and CSF leak repair construct. Short-segment embolization with stent coiling is the preferred option for the treatment of iatrogenic carotid pseudoaneurysms following endonasal skull base operations.

References

- 1 Cappabianca P, Cavallo LM, Colao A, de Divitiis E. Surgical complications associated with the endoscopic endonasal transsphenoidal approach for pituitary adenomas. J Neurosurg 2002;97
- 2 Crowley RW, Dumont AS, Jane JA Jr. Bilateral intracavernous carotid artery pseudoaneurysms as a result of sellar reconstruction during the transsphenoidal resection of a pituitary macroadenoma: case report. Minim Invasive Neurosurg 2009;52(1): 44-48

- 3 Kadyrov NA, Friedman JA, Nichols DA, Cohen-Gadol AA, Link MJ, Piepgras DG. Endovascular treatment of an internal carotid artery pseudoaneurysm following transsphenoidal surgery. Case report. J Neurosurg 2002;96(3):624-627
- 4 Berker M, Aghayev K, Saatci I, Palaoğlu S, Onerci M. Overview of vascular complications of pituitary surgery with special emphasis on unexpected abnormality. Pituitary 2010;13(2): 160-167
- 5 Ciric I, Ragin A, Baumgartner C, Pierce D. Complications of transsphenoidal surgery: results of a national survey, review of the literature, and personal experience. Neurosurgery 1997;40(2): 225-236, discussion 236-237
- 6 Laws ER Jr. Vascular complications of transsphenoidal surgery. Pituitary 1999;2(2):163-170
- 7 Ahuja A, Guterman LR, Hopkins LN. Carotid cavernous fistula and false aneurysm of the cavernous carotid artery: complications of transsphenoidal surgery. Neurosurgery 1992;31(4):774-778, discussion 778-779
- 8 Cappabianca P, Briganti F, Cavallo LM, de Divitiis E. Pseudoaneurysm of the intracavernous carotid artery following endoscopic endonasal transsphenoidal surgery, treated by endovascular approach. Acta Neurochir (Wien) 2001;143(1):95-96
- 9 Dusick JR, Esposito F, Malkasian D, Kelly DF. Avoidance of carotid artery injuries in transsphenoidal surgery with the Doppler probe and micro-hook blades. Neurosurgery 2007;60(4, Suppl 2):322-328, discussion 328-329
- 10 Cabezudo JM, Carrillo R, Vaquero J, Areitio E, Martinez R. Intracavernous aneurysm of the carotid artery following transsphenoidal surgery. Case report. J Neurosurg 1981;54(1):118-121
- Camp PE, Paxton HD, Buchan GC, Gahbauer H. Vasospasm after transsphenoidal hypophysectomy. Neurosurgery 1980;7(4):382-386
- Ciceri EF, Regna-Gladin C, Erbetta A, et al. Iatrogenic intracranial pseudoaneurysms: neuroradiological and therapeutical considerations, including endovascular options. Neurol Sci 2006;27 (5):317-322
- 13 Dolenc VV, Lipovsek M, Slokan S. Traumatic aneurysm and carotidcavernous fistula following transsphenoidal approach to a pituitary adenoma: treatment by transcranial operation. Br J Neurosurg 1999;13(2):185-188
- 14 Paullus WS, Norwood CW, Morgan HW. False aneurysm of the cavernous carotid artery and progressive external ophthalmoplegia after transsphenoidal hypophysectomy. Case report. J Neurosurg 1979;51(5):707-709
- Raymond J, Hardy J, Czepko R, Roy D. Arterial injuries in transsphenoidal surgery for pituitary adenoma; the role of angiography and endovascular treatment. AJNR Am J Neuroradiol 1997;18 (4):655-665
- 16 Reddy K, Lesiuk H, West M, Fewer D. False aneurysm of the cavernous carotid artery: a complication of transsphenoidal surgery. Surg Neurol 1990;33(2):142-145
- 17 Struffert T, Buhk JH, Buchfelder M, Rohde V, Doerfler A, Knauth M. Coil migration after endovascular coil occlusion of internal carotid artery pseudoaneurysms within the sphenoid sinus. Minim Invasive Neurosurg 2009;52(2):89-92
- 18 Vanninen RL, Manninen HI, Rinne J. Intrasellar latrogenic carotid pseudoaneurysm: endovascular treatment with a polytetrafluoroethylene-covered stent. Cardiovasc Intervent Radiol 2003; 26(3):298-301
- Wilson CB, Dempsey LC. Transsphenoidal microsurgical removal of 250 pituitary adenomas. J Neurosurg 1978;48(1):13-22
- 20 Cappabianca P, Cavallo LM, Esposito F, Valente V, De Divitiis E. Sellar repair in endoscopic endonasal transsphenoidal surgery: results of 170 cases. Neurosurgery 2002;51(6):1365-1371, discussion 1371-1372
- Chen D, Concus AP, Halbach VV, Cheung SW. Epistaxis originating from traumatic pseudoaneurysm of the internal carotid artery: diagnosis and endovascular therapy. Laryngoscope 1998;108(3): 326-331

22 Toursarkissian B, Allen BT, Petrinec D, et al. Spontaneous closure of selected iatrogenic pseudoaneurysms and arteriovenous fistulae. J Vasc Surg 1997;25(5):803–808, discussion 808–809

16

- 23 Charbel FT, Gonzales-Portillo G, Hoffman W, Cochran E. Distal internal carotid artery pseudoaneurysms: technique and pitfalls of surgical management: two technical case reports. Neurosurgery 1999;45(3):643–648, discussion 648–649
- 24 Kachhara R, Menon G, Bhattacharya RN, et al. False aneurysm of cavernous carotid artery and carotid cavernous fistula: complica-
- tions following transsphenoidal surgery. Neurol India 2003;51(1): 81–83
- 25 de Souza JM, Domingues FS, Espinosa G, Gadelha M. Cavernous carotid artery pseudo-aneurysm treated by stenting in acromegalic patient. Arq Neuropsiquiatr 2003;61(2B): 459–462
- 26 Bavinzski G, Killer M, Knosp E, Ferraz-Leite H, Gruber A, Richling B. False aneurysms of the intracavernous carotid artery—report of 7 cases. Acta Neurochir (Wien) 1997;139(1):37–43