Case Report

Korean J Transplant 2020;34:272-278 https://doi.org/10.4285/kjt.20.0034 PISSN 2671-8790 elSSN 2671-8804

Acute allograft dysfunction mimicking thrombotic microangiopathy in kidney transplant recipient with renal infarction: case report and review of literatures

Sua Lee¹, Lo-Yi Ho², Byung Ha Chung^{3,4}, Sun Cheol Park⁵, Chul Woo Yang^{3,4}

¹Division of Nephrology, Department of Internal Medicine, Seoul National University Hospital, Seoul, Korea ²Department of Medicine and Geriatrics, Kwong Wah Hospital, Hong Kong, China

³Transplant Research Center, Department of Internal Medicine, Seoul St. Mary's Hospital, College of Medicine, The Catholic University of Korea, Seoul, Korea

⁴Division of Nephrology, Department of Internal Medicine, College of Medicine, The Catholic University of Korea, Seoul, Korea

⁵Division of Vascular and Transplant Surgery, Department of Surgery, College of Medicine, The Catholic University of Korea, Seoul, Korea

Acute allograft dysfunction is rarely observed in kidney transplantation (KT). We report an unusual case of acute allograft dysfunction mimicking thrombotic microangiopathy (TMA) in recipient with renal infarction. A 65-year-old man underwent KT from his 39-year-old son. Pre-transplant donor evaluation was normal except for the branches of the upper and lower pole renal arteries originating from the aorta in renal computed topographic angiography, respectively. The immediate post-transplant clinical course was uneventful, but serum creatinine (SCr) increased from 2.2 to 4.5 mg/dL, anemia and thrombocytopenia were shown, and serum lactate dehydrogenase increased to 919 U/L on the third day after transplantation. We suspected TMA, because of no evidence of acute bleeding. The laboratory parameters associated with TMA were within normal ranges. Renal magnetic resonance angiography revealed a focal wedge-shaped perfusion defect in the upper pole of the graft and renal Doppler ultrasonography showed decreased perfusion of the lower pole of the graft. Graft function improved with conservative therapy. The patient was discharged with SCr of 1.21 mg/dL. Graft function has been stable after discharge. Acute allograft infarction should be considered in the differential diagnosis of acute allograft dysfunction mimicking TMA in recipients with grafts supplied by multiple renal arteries.

Keywords: Kidney transplantation; Primary graft dysfunction; Thrombotic microangiopathy

Received July 30, 2020 Revised October 15, 2020 Accepted October 26, 2020

Corresponding author: Chul Woo Yang Department of Internal Medicine, Seoul St. Mary's Hospital, College of Medicine, The Catholic University of Korea, 222 Banpo-daero, Seocho-gu, Seoul 06591, Korea Tel: +82-2-2258-6851 Fax: +82-2-2258-6917

E-mail: yangch@catholic.ac.kr

© The Korean Society for Transplantation This is an Open Access article distributed under the terms of the Creative Commons Attribution Non-Commercial License (http://creativecommons.org/licenses/ by-nc/4.0/) which permits unrestricted non-commercial use, distribution, and reproduction in any medium, provided the original work is properly cited.

HIGHLIGHTS

- Renal infarction is a rare complication of allograft and is associated with high rates of allograft loss.
- The clinical manifestations of renal infarction are similar to those of thrombotic microangiopathy.
- Multiple renal arteries supplying the allograft are one of causes in renal infarction.

INTRODUCTION

Renal infarction is a rare cause of acute kidney injury that results from inadequate blood flow to the kidney [1]. The incidence of acute infarction in native kidneys is reported between 0.004% and 0.1% [2,3]. From autopsy study, the incidence was reported as 0.48-1.4% [4]. The incidence of infarction in renal allografts is not confirmed, but it is considered to be less than that in native kidneys. The etiology of acute allograft dysfunction in the early posttransplant period is varied. Some of the causes of acute allograft dysfunction have clinical manifestations that are similar to those of thrombotic microangiopathy (TMA), and they should be considered during differential diagnosis. The main clinical manifestations of renal infarction include abdominal pain, hematuria, and elevated serum lactate dehydrogenase (LDH) level, but since these also occur in TMA, diagnosis of renal infarction in the early posttransplantation period is more difficult. Here, we report an unusual case of renal infarction mimicking TMA in a kidney transplant (KT) recipient with a graft that was supplied by multiple renal arteries.

CASE REPORT

This study was approved by the Institutional Review Boards (IRB) of the Catholic University of Korea (KC19ZESE0699) and an informed consent was received from the patient and a caregiver. The images are published under agreement of the patient.

A 65-year-old man visited the department of transplantation of our hospital for KT. He was diagnosed with endstage renal disease of unknown origin. Renal ultrasonography (US) and magnetic resonance imaging performed 4 years ago revealed a 2 cm renal mass at the lower pole of the kidney suspected to be renal cell carcinoma, and radiofrequency ablation was used to treat the renal mass. Follow-up radiological evaluations did not show tumor recurrence. The demographic characteristics and underlying diseases of patient were presented in Table 1. His 39-year-

Table 1. Demographic characteristics of patient

Clinical feature	Result
Body weight (kg)	69
Height (m)	1.76
Body mass index (kg/m ²)	22.3
Systolic and diastolic blood pressure (mmHg)	140/90
Underlying disease	
Hypertension	+
Diabetes	-
Cardiovascular disease	-
Valvular heart disease	-
Atrial fibrillation	-
Current smoking	Non-smoker
Current alcohol use	(-)

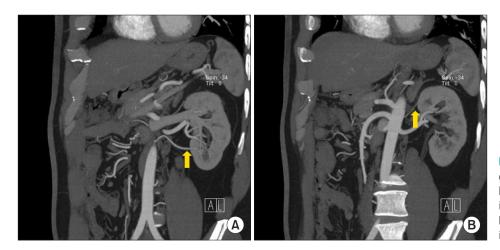

Fig. 1. Renal computed tomography angiogram of the donor. A small lower polar branch arises from the aorta (arrow), supplying the lower pole (A) and a tiny upper polar branch arises from the aorta (arrow), supplying the upper pole of the left kidney (B).

KJT

old son was a kidney donor. The results of pretransplant donor evaluation were within normal ranges except for a lower polar renal artery branch 2.7 mm in diameter found on renal computed tomography (CT) angiogram, which originated from the aorta and separately supplied the lower pole of the left kidney (Fig. 1A).

The transplantation was an ABO-compatible transplantation. The patient's human leukocyte antigen (HLA) type was A02/33, B35/44, DR12/13 and the donor's HLA type was A02/33, B35/67, DR12/-. There was only one HLA mismatch. The results of panel reactive antibody and HLA crossmatch tests were negative. The patient underwent living donor KT on a scheduled day. He was administered basiliximab (anti-cluster of differentiation 25 monoclonal antibody) for induction and tacrolimus, methylprednisolone, and mycophenolic acid for maintenance immunosuppressive therapy. The transplantation was completed successfully with no complications. The total ischemia time was 60 minutes and the warm ischemia time was 2 minutes 43 seconds. The lower polar renal artery branch seen on renal CT angiogram was reconstructed using the end-to-side anastomosis technique with the middle renal artery. The total volume of blood lost during the operation was estimated to be about 250 mL. On the 1st day after transplantation, serum creatinine (SCr) level fell to 2.19 mg/dL, hourly urine output maintained at 100-300 mL, and the tacrolimus trough level was 4.3 ng/mL.

However, on the 2nd day after transplantation, SCr level increased to 2.61 mg/dL and hourly urine output decreased to 60-130 mL. The patient complained of no symptoms such as abdominal pain, nausea, vomiting and fever. At first, we suspected acute T-cell mediated allograft rejection and started the patient on 1.25 mg/kg of anti-thy-

mocyte immunoglobulin (ATG).

SCr level increased to 4.53 mg/dL on the 3rd day after transplantation despite ATG administration, and within 3 days after transplantation, serum hemoglobin concentration decreased from 10.9 g/dL to 7.0 g/dL (reference, 13.0–18.0 g/dL) and platelet count decreased from 159,000/mm³ to 65,000/mm³ (reference, 150,000– 450,000/mm³). Additionally, serum LDH level suddenly increased to 919 U/L (reference, 250–450 U/L). The rapid progression of allograft dysfunction, the sudden progression of anemia and thrombocytopenia, and the increase in serum LDH level informed our suspicion of TMA in accordance with the diagnostic criteria of TMA [5].

On the 4th day after transplantation, SCr level eventually rose to 5.59 mg/dL with worsening anemia and thrombocytopenia at 6.1 g/dL and 65,000/mm³, respectively. However, the laboratory parameters associated with TMA were within normal range (corrected reticulocyte count, 0.8%; absolute reticulocyte count, 37/mm³; haptoglobin concentration, 147 mg/dL [reference, 30–200 mg/dL], Coombs test was negative, and no schistocytes were found). We excluded TMA and considered other causes. On the 6th day after transplantation, renal magnetic resonance angiography (MRA) revealed a focal wedge-shaped perfusion defect in the upper pole of the graft suggestive of infarction without evidence of acute bleeding such as hematoma, renal arterial bleeding (Fig. 2A).

We reviewed the pretransplant examinations and renal CT angiogram showed an upper polar renal artery branch about 1 mm in diameter originating from the aorta and supplying the left kidney, but this finding was not previously mentioned by the radiologist (Fig. 1B). A surgeon informed us of an additional small-caliber polar renal artery

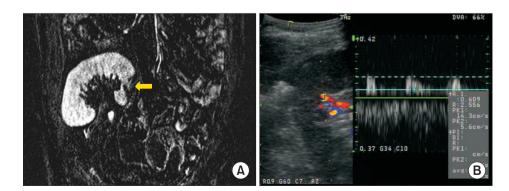

Fig. 2. Radiologic findings of the recipient. Focal wedge shaped perfusion defect in the upper pole of the transplanted kidney on flair images (arrow), coronal view of renal magnetic resonance angiography (A) and slightly decreased vascularity and perfusion in inferior pole of graft kidney on kidney Doppler ultrasonography (B). Peak systolic velocity of lower inter-lobar artery reduced to 14.3 cm/sec.

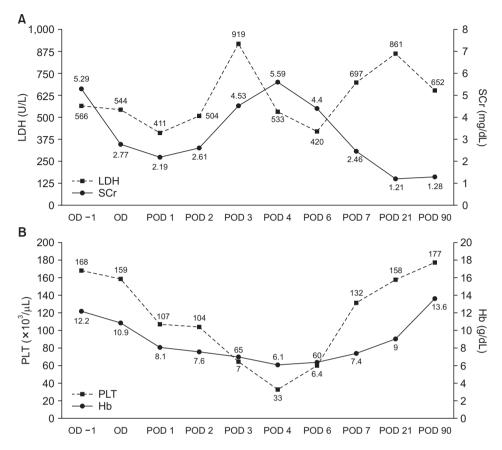

Fig. 3. Change of laboratory findings after kidney transplantation. (A) On the 1st day after transplantation, serum creatinine (SCr) decreased to 2.19 mg/dL. However, on the 2nd day after transplantation, SCr began to increase and reached to 5.59 mg/dL on the 4th day after transplantation. At the same time, serum lactate dehydrogenase (LDH) also increased to 919 U/L. SCr recovered to 1.21 mg/dL on the day of discharge. (B) Serum hemoglobin (Hb) decreased from 10.9 g/dL to 7 g/dL for 3 days after transplantation. At the same time, serum platelet (PLT) count decreased from $159 \times 10^3/\mu$ L to $65 \times 10^3/\mu$ L. Serum Hb and PLT count recovered to normal with allograft renal function. OD, operative day; POD, postoperative day.

branch, which supplied the upper pole of the graft kidney and appeared damaged after nephrectomy, and it was therefore ligated before transplantation. Renal Doppler US revealed decreased perfusion of the lower pole of the graft, which was suggestive of infarction (Fig. 2B).

Therefore, the patient was diagnosed with renal infarction and acute kidney injury caused by ligation of the upper polar branch and reconstruction of the lower polar branch. Renal function improved with conservative therapy, and on the 21st day after transplantation, the patient was discharged with a SCr level of 1.21 mg/dL. The SCr level remained at 1.28 mg/dL 3 months after transplantation.

The change of laboratory findings after KT is shown in Fig. 3.

DISCUSSION

Allograft dysfunction calls for immediate attention and action to transplant nephrologists and surgeons. In general, recovery of allograft function takes 7 to 14 days and there are several important causes of early allograft dysfunction. Hyperacute rejection, renal vascular complications, delayed allograft function, and TMA are possible causes of allograft dysfunction in the early posttransplant period [6].

TMA of renal allografts is a serious complication in KT recipients and can either be recurrent or de novo. It mostly occurs within the first month of transplantation at a reported incidence of more than 60% [5]. TMA may be suspected when the following are present: anemia, thrombocytopenia, schistocytes in peripheral blood smears, low haptoglobin levels, elevated serum LDH levels, low hematocrit, and acute allograft dysfunction. This is because TMA has a relatively high incidence after transplantation, while infarction of renal allografts rarely occurs. Histopathological findings from biopsy remain the gold standard in the diagnosis of TMA in renal allografts. Therefore, we planned to perform allograft biopsy to confirm the diagnosis after thrombocytopenia had improved and the risk of bleeding had decreased. Fortunately, allograft function improved and allograft biopsy was not performed. Poor allograft outcomes typically result from TMA in the posttransplant period, and patient survival of at least 3 years is reported to be about 50% [7]. Thus, prompt diagnosis and treatment are necessary to improve patient survival and allograft outcomes.

The incidence of infarction in renal allografts is not confirmed, but it is considered to be less than that in native kidneys. Previous studies reported that the incidence of arterial thrombosis and venous thrombosis in allografts were 0.2%-3.5% and 0.3%-3.0%, respectively [8-11]. Especially, segmental infarction is uncommonly recognized. But, the incidence of focal perfusion defects, including renal allograft infarction, recognized through imaging study was reported as 4%-42% [12]. It reflects heterogeneity of focal perfusion defects in renal transplantation. The common causes of renal infarction in native kidney are cardiac disease, prosthetic valve, arteriosclerosis, polyarteritis nodosa, lupus erythematous, trauma, polycythaemia vera, hypercoagulable disorders and idiopathic [4,13]. In renal allograft, early infarction occurring within 24 hours after transplantation is associated with graft tubular damage, prolonged ischemia, graft edema and diminished perfusion. On the other hand, late infarction occurring after 24 hours after transplantation is associated with cyclosporine toxicity and rejection [8,12,14].

In our patient, renal infarction occurred due to a reduction in blood supply as a result of ligation of the upper polar renal artery branch and end-to-side anastomosis of the lower polar branch. The rate of prevalence of multiple renal arteries is reported to be 12% to 23% for double arteries, 0.7% to 4% for triple arteries, and 0.2% to 1% for quadruple arteries [15,16]. Our allograft had triple renal arteries, which is rare. The upper polar artery as seen on the renal CT angiography of the donor was small in diameter, and since its incidence is low, it was difficult to recognize it. To determine the cause of acute allograft dysfunction, another branched artery was identified on the donor's renal CT angiogram, and it was consistent with the intraoperative findings reported by the surgeon. In allografts with multiple renal arteries, the incidence of vascular complications, such as renal artery stenosis, renal artery thrombosis, and renal vein thrombosis, is reported to be between 1% and 4% [17-19]. The incidence of infarction in allograft with multiple renal arteries is unclear, but it is considered to be lower than the incidence of vascular complications. A study from our center reported that, in allografts with multiple renal arteries, the incidence of vascular complications and renal infarction were 4.3% and 0.2%, respectively [20]. The etiology of acute allograft dysfunction in our patient was unclear even though the infarct area identified by MRA of the recipient was localized to the upper pole, and the size of the infarct area was small. As infarction is suspected based on decreased perfusion of the lower pole as seen on renal Doppler US performed on the first day after transplantation, it follows that decreased perfusion of the upper and lower poles may induce acute allograft dysfunction. Renal Doppler US is noninvasive, but is not sensitive enough to detect early renal parenchymal change [21,22]. Renal Doppler US performed on the 1st day after transplantation showed decreased vascularity and perfusion of the lower interlobar artery but did not show a change in renal parenchyma. Furthermore, considering the findings of the renal MRA performed on the sixth day after transplantation and the improvement in renal function following conservative therapy, infarction of the lower pole may have been caused by transient ischemia. With regard to laboratory findings, increased serum LDH level is the most sensitive marker, but it is not specific to renal infarction [21]. For these reasons, renal infarction may be misdiagnosed as other diseases such as TMA. As our patient had elevated serum LDH level with anemia, thrombocytopenia, and acute allograft dysfunction, we confused renal infarction with TMA.

The prognosis of renal infarction in native kidney has not been clearly established. However, despite aggressive treatment, renal infarction can lead to acute kidney injury, chronic kidney disease, end-stage renal disease and death [4,13]. Whereas graft function can recover to almost normal creatinine clearance in a segmental infarction of allograft. However, because long-term graft function can be compromised according to predisposing conditions, close monitoring is necessary [12].

In conclusion, renal infarction is a rare complication of allograft and is associated with high rates of allograft loss. The etiology of renal infarction is varied and includes the presence of multiple renal arteries supplying the allograft. Moreover, the clinical manifestations of renal infarction are similar to those of TMA, and this can lead to a misdiagnosis. Renal infarction should be considered in the differential diagnosis of acute allograft dysfunction mimicking TMA in KT recipients with grafts supplied by multiple renal arteries.

ACKNOWLEDGMENTS

Conflict of Interest

Chul Woo Yang is an editorial board member of the journal but did not involve in the peer reviewer selection, evaluation, or decision process of this article. No other potential conflicts of interest relevant to this article were reported.

Funding/Support

This study was supported by research grant from Catholic Nephrologists Alumni.

ORCID

Sua Lee	https://orcid.org/0000-0001-8983-1457
Lo-yi Ho	https://orcid.org/0000-0001-5509-9675
Byung Ha Chung	https://orcid.org/0000-0003-0048-5717
Sun Cheol Park	https://orcid.org/0000-0003-2701-0180
Chul Woo Yang	https://orcid.org/0000-0001-9796-636X

Authors Contributions

Conceptualization: CWY. Data curation: SL. Methodology: SL, LYH. Investigation: SL. Validation: SL. Visualization: SL. Supervision: CWY. Writing-original draft: SL, Yang CW. Writing-review & editing: SL, LYH, BHC, SCP, CWY.

REFERENCES

- 1. Sharma SG, Post JB, Herlitz LC, Markowitz G. Renal cortical infarction following treatment with sumatriptan in a kidney allograft recipient. Am J Kidney Dis 2013;61:326-9.
- 2. Domanovits H, Paulis M, Nikfardjam M, Meron G, Kürkciyan I, Bankier AA, et al. Acute renal infarction. Clinical characteristics of 17 patients. Medicine (Baltimore) 1999;78:386-94.
- Huang CC, Lo HC, Huang HH, Kao WF, Yen DH, Wang LM, et al. ED presentations of acute renal infarction. Am J Emerg Med 2007;25:164-9.
- 4. Chu PL, Wei YF, Huang JW, Chen SI, Chu TS, Wu KD.

Clinical characteristics of patients with segmental renal infarction. Nephrology (Carlton) 2006;11:336-40.

- 5. Nadasdy T. Thrombotic microangiopathy in renal allografts: the diagnostic challenge. Curr Opin Organ Transplant 2014;19:283-92.
- Goldberg RJ, Weng FL, Kandula P. Acute and chronic allograft dysfunction in kidney transplant recipients. Med Clin North Am 2016;100:487-503.
- 7. Reynolds JC, Agodoa LY, Yuan CM, Abbott KC. Thrombotic microangiopathy after renal transplantation in the United States. Am J Kidney Dis 2003;42:1058-68.
- 8. Harmon WE, Stablein D, Alexander SR, Tejani A. Graft thrombosis in pediatric renal transplant recipients. A report of the North American Pediatric Renal Transplant Cooperative Study. Transplantation 1991;51:406-12.
- 9. Lee HM, Mendez-Picon G, Pierce JC, Hume DM. Renal artery occlusion in transplant recipients. Am Surg 1977;43:186-92.
- 10. Venkateswara K, Smith EJ, Alexander JW, Fidler JP, Pemmaraju SR, Pollack VE. Thromboembolic disease in renal allograft recipients. What is its clinical significance? Arch Surg 1976;111:1086-92.
- 11. Rijksen JF, Koolen MI, Walaszewski JE, Terpstra JL, Vink M. Vascular complications in 400 consecutive renal allotransplants. J Cardiovasc Surg (Torino) 1982;23:91-8.
- 12. Kanchanabat B, Siddins M, Coates T, Tie M, Russell CH, Mathew T, et al. Segmental infarction with graft dysfunction: an emerging syndrome in renal transplantation? Nephrol Dial Transplant 2002;17:123-8.
- 13. Oh YK, Yang CW, Kim YL, Kang SW, Park CW, Kim YS, et al. Clinical characteristics and outcomes of renal infarction. Am J Kidney Dis 2016;67:243-50.
- 14. Singh A, Stablein D, Tejani A. Risk factors for vascular thrombosis in pediatric renal transplantation: a special report of the North American Pediatric Renal Transplant Cooperative Study. Transplantation 1997;63:1263-7.
- 15. Pollak R, Prusak BF, Mozes MF. Anatomic abnormalities of cadaver kidneys procured for purposes of transplantation. Am Surg 1986;52:233-5.
- Ozkan U, Oğuzkurt L, Tercan F, Kizilkiliç O, Koç Z, Koca N. Renal artery origins and variations: angiographic evaluation of 855 consecutive patients. Diagn Interv Radiol 2006;12:183-6.
- 17. Aydin C, Berber I, Altaca G, Yigit B, Titiz I. The outcome of kidney transplants with multiple renal arteries. BMC

KJT

Surg 2004;4:4.

- 18. Gawish AE, Donia F, Samhan M, Halim MA, Al-Mousawi M. Outcome of renal allografts with multiple arteries. Transplant Proc 2007;39:1116-7.
- 19. Ghazanfar A, Tavakoli A, Zaki MR, Pararajasingam R, Campbell T, Parrott NR, et al. The outcomes of living donor renal transplants with multiple renal arteries: a large cohort study with a mean follow-up period of 10 years. Transplant Proc 2010;42:1654-8.
- 20. Hwang JK, Kim SD, Park SC, Choi BS, Kim JI, Yang CW,

et al. The long-term outcomes of transplantation of kidneys with multiple renal arteries. Transplant Proc 2010;42:4053-7.

- 21. Erenler KA, Duran L, Erenler BH, Baş Y, Yilmaz ZC. Diagnosis and management of renal infarction in the emergency department: a review. J Nephrol Urol 2015;3:13-7.
- 22. Voss DM, Bailey RR, Gardner J, Chisholm RJ. Diagnosis of cortical infarction in a renal transplant using ultrasonography. Nephron 1994;68:378-9.