

## Transcolonic lumen-apposing metal stent placement complicating a palliative endoscopic ultrasound-guided gastrojejunostomy

OPEN  
ACCESS

A rare complication associated with an endoscopic ultrasound (EUS)-guided gastroenteroanastomosis (EUS-GE) [1] created using a lumen-apposing metal stent (LAMS) is stent dislocation into the colon with a resulting gastrocolostomy [2–4]. We report an EUS-GE with stent dislocation and formation of a gastrocolostomy and a colojejunal fistula that was rescued by transcolonic insertion of an intestinal stent (► **Video 1**).

A 78-year-old patient developed a stenosis at the flexura duodenojejunalis due to advanced pancreatic cancer. A 0.035-inch guidewire and a 7-Fr nasojejunal tube (nasobiliary drainage; Endo-Flex GmbH, Voerde, Germany) were placed across the stenosis to fill the small bowel with fluid. The fluid-filled small bowel was visualized from the stomach with a linear echoendoscope, and a 20-mm LAMS (Hot AXIOS; Boston Scientific, Marlborough, Massachusetts, USA) was directly placed (► **Fig. 1 a–c**). Correct positioning of the LAMS was confirmed by the flow of contrast medium and by endoscopic inspection, and abdominal ultrasound assessment showed an optimally positioned stent (► **Fig. 1 d**). The patient tolerated oral diet well and was able to be discharged.

He presented again 14 days later with malodorous vomiting and watery diarrhea. Gastroscopy revealed the surprising finding of a LAMS dislocation from the jejunum, with a gastrocolostomy and a fistula from the colon to the jejunum at the lateral border of the LAMS (► **Fig. 2**). A fully covered 6-cm duodenal stent (Taewoong Niti-S Duodenal Stent; 20 × 60 mm; Taewoong Medical Co., Ltd., Seoul, South Korea) was inserted through the LAMS via the colon into the small intestine. A functional gastrojejunostomy was recreated through a transcolonic interposition (► **Fig. 3**). A postinterventional ultrasound check indicated appropriately positioned stents (► **Fig. 4 a**).



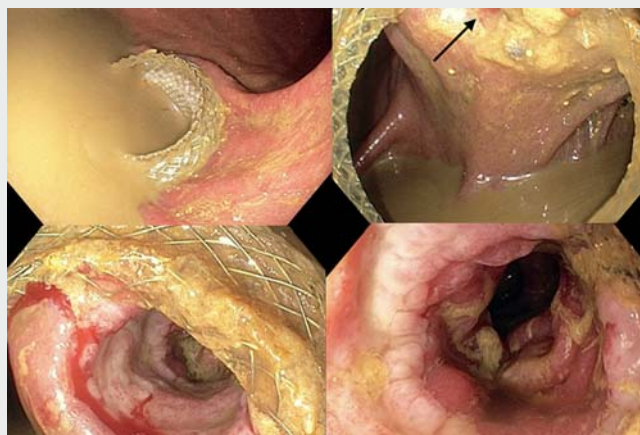

► **Video 1** Endoscopic ultrasound-guided gastrojejunostomy using a lumen-apposing metal stent complicated by stent dislocation and formation of a gastrocolostomy and colojejunal fistula is managed by transcolonic stent insertion.



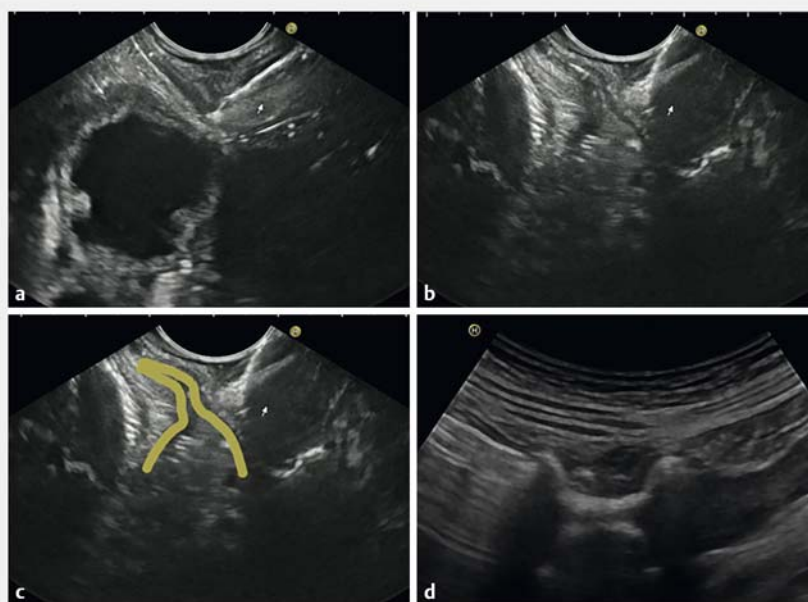

► **Fig. 1** Endoscopic ultrasound (EUS) images showing: **a** the EUS-guided gastrojejunostomy, with no evidence of colonic interposition seen; **b** the colonic wall between the two flanges following placement of the lumen-apposing metal stent (LAMS); **c** the colonic wall highlighted between the two flanges of the LAMS; **d** ultrasound check showing appropriate stent positioning: on the left side is the stomach with air in it, on the right side is the jejunum and the colonic wall is not recognizable in this image.



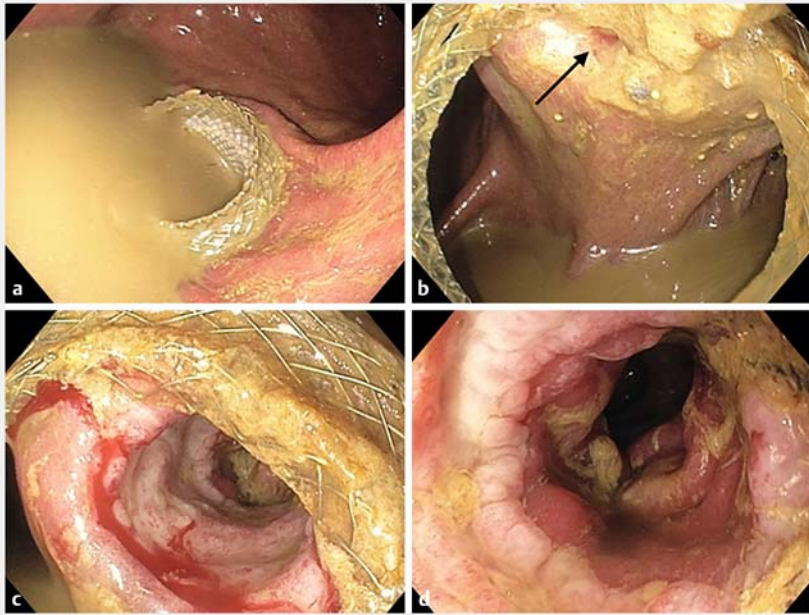

► **Fig. 2** Endoscopic images 14 days later showing: **a** the dislocated lumen-apposing metal stent (LAMS) with a gastrocolostomy and colonic content visible in the stomach; **b** a view through the LAMS into the colon, with a colojejunal fistula at the upper edge of the LAMS (black arrow); **c** the colojejunal fistula at the edge of the LAMS after passage with the endoscope; **d** the fistula.



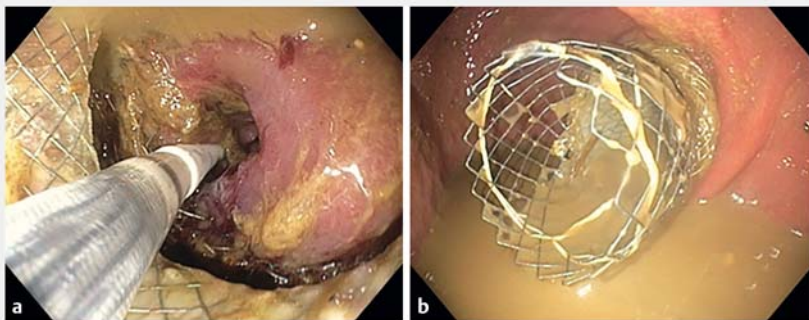

► **Fig. 3** Endoscopic views showing: **a** the aboral margin of a fully covered (except proximal flange) 6-cm duodenal stent during placement; **b** the endoluminal view from the stomach after stent placement.

The patient was discharged 2 days later, with stable oral intake.

After 1 week, the patient presented with multiple injuries from a car accident. Neither the computed tomography (► **Fig. 4b**) nor the intraoperative findings demonstrated signs of peritonitis. Unfortunately, the patient died a few days later owing to complications from the accident.

Video analysis of the placement of the LAMS demonstrated a completely col-

lapsed colon between the stomach and small intestine, which was detected by image-per-image analysis after stent dislocation. Therefore, when creating a gastroenteroanastomosis, attention should be paid to the avoidance of an unintentional colon interposition. Various approaches have been described to address this problem [2–4].

Endoscopy\_UCTN\_Code\_CPL\_1AL\_2AB

## Competing interests

Prof. U. Will is a consultant for Boston Scientific. The remaining authors declare that they have no conflict of interest.

## The authors

Viliam Masaryk<sup>1</sup>, Frank Meyer<sup>2</sup>, Uwe Will<sup>1</sup>

1 Department of Gastroenterology, Hepatology, Diabetes and General Internal Medicine, SRH Wald-Klinikum Gera GmbH, Gera, Germany

2 Department of General, Abdominal, Vascular and Transplant Surgery, University Hospital Magdeburg, Magdeburg, Germany

## Corresponding author

Viliam Masaryk, MD

Department of Gastroenterology, Hepatology, Diabetes and General Internal Medicine, SRH Wald-Klinikum Gera GmbH, Straße des Friedens 122, 07548 Gera, Germany  
masaryk.viliam@gmail.com



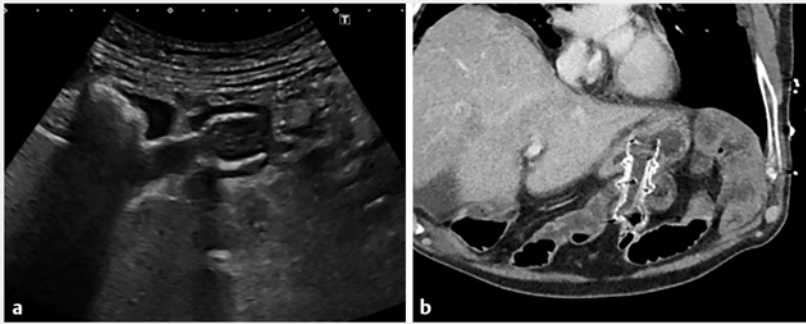

► **Fig. 4** Final appearances on: **a** ultrasound scan, with the lumen-apposing metal stent (LAMS) not well recognizable and the distended intestinal stent visible; **b** a reconstructed computed tomography scan, with both stents in situ: a functioning gastrojejunostomy created by the LAMS between the stomach and colon, and the transcolonic intestinal stent between the stomach and jejunum.

## ENDOSCOPY E-VIDEOS

<https://eref.thieme.de/e-videos>



*Endoscopy E-Videos* is an open access online section, reporting on interesting cases and new techniques in gastroenterological endoscopy. All papers include a high quality video and all contributions are freely accessible online. Processing charges apply (currently EUR 375), discounts and waivers acc. to HINARI are available.

This section has its own submission website at

<https://mc.manuscriptcentral.com/e-videos>

## References

- [1] Tyberg A, Perez-Miranda M, Zerbo S et al. Endoscopic ultrasound-guided gastrojejunostomy: a novel technique. *Endoscopy* 2017; 49: E252–E253
- [2] Pham KD, Havre RF. Endoscopic management of gastrocolic fistula after endoscopic ultrasound-guided gastrojejunostomy (EUS-GJ). *Endoscopy* 2019; 51: E169
- [3] Keane MG, Barbouti O, Reffitt D et al. Removal of a migrated lumen-apposing metal stent and endoscopic closure of a gastrocolonic fistula. *Endoscopy* 2020; 52: E170–E171
- [4] Laroyenne A, Lafeuille P, Lambin T et al. Accidental gastrocolonic anastomosis by apposition stent: a one-month healing delay makes it possible to treat a stabilized gastrocolonic fistula rather than a double perforation. *Endoscopy* 2022; 54: E212–E214

## Bibliography

*Endoscopy* 2023; 55: E370–E372

DOI 10.1055/a-1996-0346

ISSN 0013-726X

© 2023. The Author(s).

This is an open access article published by Thieme under the terms of the Creative Commons Attribution-NonDerivative-NonCommercial License, permitting copying and reproduction so long as the original work is given appropriate credit. Contents may not be used for commercial purposes, or adapted, remixed, transformed or built upon. (<https://creativecommons.org/licenses/by-nc-nd/4.0/>)

Georg Thieme Verlag KG, Rüdigerstraße 14, 70469 Stuttgart, Germany

