

Incidental Finding of Lamellar Calcification of the Falx Cerebri Leading to the Diagnosis of Gorlin-Goltz Syndrome

I. Saulite^a B. Voykov^b T. Mehra^d W. Hoetzenecker^e E. Guenova^{c, e}

^aDepartment of Dermatology, Riga Stradiņš University, Riga, Latvia; ^bCentre for Ophthalmology, and ^cDepartment of Dermatology, University Hospital Tübingen, Tübingen, Germany; ^dMedical Controlling and Statistics, and ^eDepartment of Dermatology, University Hospital of Zurich, Zurich, Switzerland

Key Words

Gorlin-Goltz syndrome · Nevoid basal cell carcinoma syndrome · Calcification · Falx cerebri

Abstract

Here, we report the case of an incidental finding of lamellar calcification of the falx cerebri in a routine computed tomography scan of the head after an accidental trauma. This lamellar calcification led to the diagnosis of Gorlin-Goltz syndrome (GGS) in the patient and her daughter. Lamellar calcification of the falx cerebri is a pathognomonic feature of GGS. Our case report highlights the importance of a multidisciplinary diagnostic approach to GGS.

© 2013 S. Karger AG, Basel

Introduction

Gorlin-Goltz syndrome (GGS), or nevoid basal cell carcinoma syndrome, is an autosomal dominant genetic disease with an estimated prevalence of 1:57,000–1:256,000 and a high level of penetrance and variable expressiveness [1–3]. Calcification of the falx cerebri is one of the major diagnostic criteria of GGS that can be detected in 79% of patients with GGS [4].

Case Report

A 53-year-old woman was referred to a radiologist for performance of a routine computed tomography scan of the head to exclude intracranial hemorrhage after accidental head trauma. The computed tomography imaging detected lamellar calcification of the falx cerebri, which is a pathognomonic feature of GGS (fig. 1) [5]. Meeting the criteria for GGS and considering the pathognomonic feature of the lamellar calcification (major criterion for GGS), the patient was referred to the Department of Dermatology.

An examination of the patient's skin showed multiple small lesions clinically resembling basal cell carcinomas (BCCs) on the back, for which shave excisions were carried out. One suspected nodular BCC on the nose was removed by Mohs micrographic surgery. Pathologic examination of the lesions revealed 9 superficial BCCs on the back and 1 nodular BCC on the nose. The patient reported that the first BCC had occurred at the age of 27 years, and subsequently 4 other superficial BCCs had been removed by shave excision until the diagnosis of GGS was established. Furthermore, the patient presented with multiple palmar pits and marked syndactyly of the toes. Therefore, in our case, 2 major criteria [(I) lamellar calcification of falx cerebri, and (II) more than 2 BCCs] and 1 minor criterion (marked syndactyly of digits) were detected [6]. Additionally, the diagnosis of GGS was confirmed by positive testing for mutations in the tumor suppressor gene PTCH. Taking into account that GGS is an autosomal dominant genetic disease with nearly full penetrance and variable expressivity [7], the daughters of our patient were screened for PTCH gene mutations as well. Although they both had no BCCs upon clinical inspection and none recorded in their medical history, one of the daughters tested positive for a PTCH gene mutation.

Discussion

As a consequence, our patient and her daughter are now being screened for BCCs on a regular basis as well as having been made aware of the necessity for adequate primary prophylaxis of skin cancer, such as the avoidance of excessive exposure to ultraviolet radiation [8]. As GGS is a genetic syndrome affecting different organs, early recognition of the specific criteria for GGS is crucial [8, 9]. In our case, the incidental finding of lamellar calcification of the falx cerebri of the head finally led to the diagnosis of GGS. Our case report highlights the importance of a multidisciplinary diagnostic approach to GGS. Physicians should always approach GGS patients systematically, thus remarkably improving clinical outcomes [8].

Disclosure Statement

The authors have no conflict of interests. This work was partly funded by a research grant from the German Research Foundation (GU1271/2-1) to E.G.

References

- 1 Lo Muzio L: Nevoid basal cell carcinoma syndrome (Gorlin syndrome). *Orphanet J Rare Dis* 2008;3:32.
- 2 Kiran NK, Tilak Raj TN, Mukunda KS, Rajashekar Reddy V: Nevoid basal cell carcinoma syndrome (Gorlin-Goltz syndrome). *Contemp Clin Dent* 2012;3:514–518.

- 3 Jawa DS, Sircar K, Somani R, Grover N, Jaidka S, Singh S: Gorlin-Goltz syndrome. *J Oral Maxillofac Pathol* 2009;13:89–92.
- 4 Kimonis VE, Mehta SG, Digiovanna JJ, Bale SJ, Pastakia B: Radiological features in 82 patients with nevoid basal cell carcinoma (NBCC or Gorlin) syndrome. *Genet Med* 2004;6:495–502.
- 5 Lambrecht JT, Stübinger S, Siewert B, Härle F: Calcification of the falx cerebri. A pathognomonic symptom of Gorlin-Goltz syndrome (in German). *HNO* 2005;53:701–704.
- 6 Kimonis VE, Goldstein AM, Pastakia B, Yang ML, Kase R, DiGiovanna JJ, Bale AE, Bale SJ: Clinical manifestations in 105 persons with nevoid basal cell carcinoma syndrome. *Am J Med Genet* 1997;69:299–308.
- 7 Boutet N, Bignon Y-J, Drouin-Garraud V, Sarda P, Longy M, Lacombe D, Gorry P: Spectrum of PTCH1 mutations in French patients with Gorlin syndrome. *J Invest Dermatol* 2003;121:478–481.
- 8 Veenstra-Knol HE, Scheewe JH, van der Vlist GJ, van Doorn ME, Ausems MG: Early recognition of basal cell nevus syndrome. *Eur J Pediatr* 2005;164:126–130.
- 9 Jones EA, Sajid MI, Shenton A, Evans DG: Basal cell carcinomas in gorlin syndrome: a review of 202 patients. *J Skin Cancer* 2011;2011:217378.

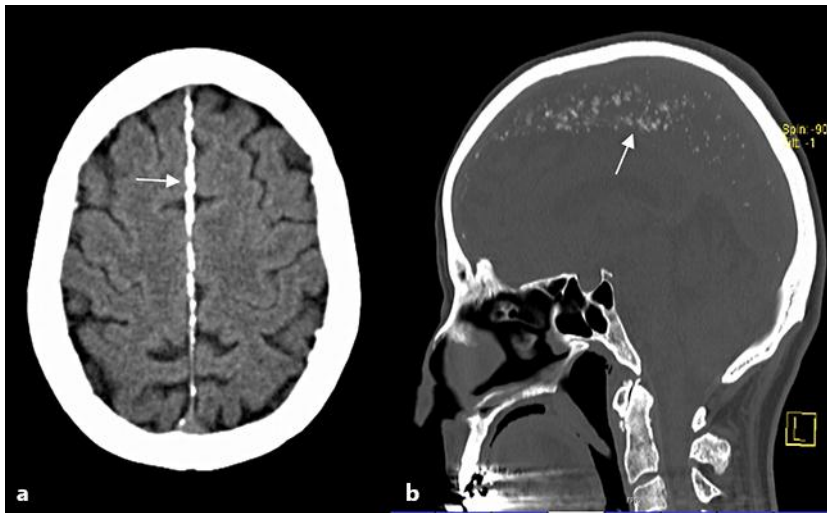

Fig. 1. Calcification of the falx cerebri. Brain computed tomography scan showing lamellar calcifications of the falx cerebri (white arrow). **a** Axial view. **b** Sagittal view.