

Usefulness of aqueous and vitreous humor analysis in infectious uveitis

Helen Nazareth Veloso dos Santos⁽⁾,^{1,*} Eduardo Ferracioli-Oda⁽⁾,¹ Thaisa Silveira Barbosa⁽⁾,¹ Camila Sayuri Vicentini Otani⁽⁾,¹ Tatiana Tanaka⁽⁾,¹ Luciane de Carvalho Sarahyba da Silva⁽⁾,¹ Guilherme de Oliveira Lopes⁽⁾,¹¹ Andre Doi⁽⁾,¹¹ Carlos Eduardo Hirata⁽⁾,¹ Joyce Hisae Yamamoto⁽⁾

¹Servico de Uveites, Departmento de Oftalmologia, Hospital das Clinicas HCFMUSP, Faculdade de Medicina, Universidade de Sao Paulo, Sao Paulo, SP, BR. ^{II} Secao de Biologia Molecular, Hospital das Clinicas HCFMUSP, Faculdade de Medicina, Universidade de Sao Paulo, Sao Paulo, SP, BR. ^{III} Secao de Citometria de Fluxo, Divisao do Laboratorio Central DLC, Hospital das Clinicas HCFMUSP, Faculdade de Medicina, Universidade de Sao Paulo, Sao Paulo, SP, BR.

Santos HNV, Ferracioli-Oda E, Barbosa TS, Otani CSV, Tanaka T, Silva LCS, et al. Usefulness of aqueous and vitreous humor analysis in infectious uveitis. Clinics. 2020;75:e1498

*Corresponding author. E-mail: helenvesantos@yahoo.com.br

OBJECTIVE: To evaluate the role of intraocular fluid analysis as a diagnostic aid for uveitis.

METHODS: Twenty-eight samples (27 patients including 3 HIV-infected patients) with active (n=24) or non-active (n=4) uveitis were submitted to aqueous (AH; n=12) or vitreous humor (VH) analysis (n=16). All samples were analyzed by quantitative PCR for herpes simplex virus (HSV), varicella zoster virus (VZV), cytomegalovirus (CMV), Epstein-Barr virus (EBV) and Toxoplasma gondii.

RESULTS: The positivity of the PCR in AH was 41.7% (5/12), with 50% (2/4) in immunocompetent and 67% (2/3) in HIV + patients. The positivity of the PCR in VH was 31.2% (5/16), with 13% (1/8) in immunocompetent and 50% (4/8) in immunosuppressed HIV negative patients. The analysis was a determinant in the diagnostic definition in 58% of HA and 50% of VH.

CONCLUSION: Even in posterior uveitis, initial AH analysis may be helpful. A careful formulation of possible clinical diagnosis seems to increase the chance of intraocular sample analysis being meaningful.

KEYWORDS: Polymerase Chain Reaction; Infectious Disease; Uveitis; Aqueous Humor; Vitreous Humor.

INTRODUCTION

Uveitis can cause significant visual loss, accounting for up to 20% of the cases of legal blindness (1,2) and can be related to an infectious or noninfectious cause, the distribution of which varies according to the country and region studied (3,4). In Brazil, infectious uveitis accounts for 46% to 63% of uveitis in tertiary services (5); similarly this high rate is observed in Argentina (48%), in India (55%) and in the United States (26 to 36%), whereas in some countries infectious uveitis is less frequent, e.g., in Japan (13 to 19%) and in China (5%) (6-8). The most frequent microorganisms related to infectious uveitis are Toxoplasma gondii, Treponema pallidum, Mycobacterium tuberculosis and herpes virus family ((herpes simplex virus (HSV), herpes zoster virus (VZV), cytomegalovirus (CMV), Epstein-Barr virus (EBV)) (9,10). Noninfectious uveitis, on the other hand, comprises a group of heterogenous disorders that may be either confined to the eye or associated with systemic symptoms (11).

Copyright © 2020 **CLINICS** – This is an Open Access article distributed under the terms of the Creative Commons License (http://creativecommons.org/licenses/by/ 4.0/) which permits unrestricted use, distribution, and reproduction in any medium or format, provided the original work is properly cited.

No potential conflict of interest was reported.

Received for publication on August 16, 2019. Accepted for publication on November 21, 2019

DOI: 10.6061/clinics/2020/e1498

Techniques based on polymerase chain reaction (PCR) and biomarkers have been studied and applied in intraocular fluids since the end of the 20th century (12,13), with the aqueous humor analysis in cases of posterior uveitis described as useful for the etiological diagnosis in up to 29% of the cases studied, according to Rothova et al. (14). However, in Brazil, as well as in many countries, PCR of ocular fluid is not included in a daily clinical practice among uveitis specialists, with few related studies (5,12). Thus, we report our experience in the use of PCR technology in the analysis of aqueous and vitreous humor in patients with uveitis, emphasizing the importance of a detailed elaboration of the clinical hypothesis to the success of a final diagnosis.

METHODS

This prospective study included 27 patients (28 samples), including 3 HIV-infected patients who presented in the Uveitis Service, Hospital das Clinicas HCFMUSP, Faculdade de Medicina, Universidade de Sao Paulo, Sao Paulo, SP, BR, between March 2014 and October 2017, with active (n=24) or non-active (n=4) uveitis and submitted to analysis of aqueous humor (AH; n=12) or vitreous humor (VH; n=16). Intraocular fluid analysis was indicated in selective cases, e.g. atypical cases and/or evolution, intraocular tumor suspicion, and severe inflammation with imminent risk of visual loss and immunosuppression. The average time between clinical onset and aqueous/vitreous tap was 27 months



(range: 1.5-72 months). Controls consisted of AH samples from patients undergoing cataract surgery (n=10) and of VH samples from patients undergoing vitrectomy (n=4); control cases for vitreous samples had disorders not related to infectious or inflammatory causes, i.e., epiretinal membrane and retinal detachment. Patients with diabetes and age-related macular disease were also excluded from the control group. This study was approved by the Institutional Ethics Committee. It adheres to the tenets of the Declaration of Helsinki.

All patients underwent complete ocular examination including measurement of the best corrected visual acuity, anterior and posterior segment biomicroscopy, applanation tonometry, and indirect binocular ophthalmoscopy. Complementary exams such as retinography, fluoresceinangiography (FA), indocyanine green angiography (ICGA), spectral-domain optical coherence tomography (OCT), ocular ultrasound, electroretinogram and visual field tests were performed whenever indicated for better characterization and follow-up of patients. Based on the initial clinical diagnosis, laboratory and systemic investigation was carried out for infectious or noninfectious diagnosis.

Active disease was defined as the presence of 1 + or more cells in the anterior chamber and cells in the anterior vitreous, 1 + or more vitreous haze, exudative chorioretinitis or retinochoroiditis lesions, optic neuritis, retinal vasculitis and macular edema. Posterior segment abnormalities were better characterized by FA and OCT.

For anterior chamber paracentesis, uveitis should be active with a minimum of 2 + cells. Diagnostic vitrectomy was performed when indicated. Vitrectomy had diagnostic (n=4), diagnostic and therapeutic (n=9) and therapeutic (n=3) indication.

All samples were analyzed by quantitative PCR for *Toxoplasma gondii*, HSV, VZV, CMV and EBV. DNA was extracted from samples using QiAamp[®] DNA mini kit (Qiagen Biotecnologia Brasil) on the Qiacube platform. From March 2014 to May 2017, real time PCR for these agents, except for VZV was carried out according to previous studies (12,15,16) and validated in our institution. PCR for VZV was qualitative PCR.(16) From May to October 2017, a multiplex PCR test, FTD Neuro9 (Fast track diagnostics, Siemens Healthineers Company), an in vitro diagnostic test certified by European Community and validated by the College of American Pathologists was used, optimizing the small sample amount. The multiplex PCR test includes HSV, VZV, CMV and EBV (15-17). For *Toxoplasma gondii*, real time PCR using SYBR green DNA-dye-complex was implemented (18).

Vitreous samples complementary analysis was defined according to the suspected diagnosis.

Main outcomes consisted of PCR positivity and whether the PCR results changed the clinical management of each case. PCR results were considered determinant when the results were accordingly or changed the initial clinical diagnosis.

A descriptive analysis was included. Fisher's exact test was used for relation analysis between PCR positivity and immune status; significance < 0.05.

RESULTS

The positivity of the PCR in AH was 41.7% (5/12), 50% (2/4) in immunocompetent and 37.5% (3/8) in immunosuppressed patients (p > 0.999, Fisher's exact test); among immunosuppressed, 67% (2/3) were HIV + patients. The clinical diagnosis of those with AH PCR positive samples included

the following: for CMV, a 19-year-old male with recurrent unilateral anterior hypertensive uveitis with clinical characteristics of Posner-Schlossman syndrome; for HSV, a 48-year-old female with acute retinal necrosis (ARN); for *T.gondii*, 2 HIV-positive patients, a 36-year-old male with ARN and a 70-year-old male with diffuse uveitis; and, for EBV, an eight-year-old girl with poli articular juvenile idiopathic arthritis and chronic anterior uveitis refractory to prednisone, mycophenolate mofetil and infliximab infusion.

The positivity of the PCR in VH was 31.2% (5/16), which was 13% (1/8) immunocompetent and 50% (4/8) in immunosuppressed HIV-negative patients (p=0.282, Fisher's exact test). T.gondii were detected in 4 samples: in a 66-year-old male with lymphoma with recurrent urinary tract infection and diffuse uveitis; in a 56-year-old woman with eosinophilic vasculitis in use of high dose of oral prednisone and posterior uveitis; in a 64-year-old woman with T-cell lymphoma and posterior atypical uveitis; and in a 64-year-old woman with granulomatous diffuse uveitis. CMV was detected in a 65-year-old male with lymphoma and post bone marrow transplantation with diffuse uveitis. Cytology and flow cytometry were performed in seven vitreous humor samples, being negative for atypia or for monoclonal expansion of T or B cells. Culture was positive for C. albicans in two cases: a 66-year-old male with lymphoma who was PCR positive as described previously and a 71-year-old woman with central venous access for recurrent pulmonary infection and chronic obstructive pulmonary disease with fungal endogenous endophthalmitis (Table 1).

 Table 1 - Clinical data and polymerase chain reaction (PCR)

 results of 28 samples of patients with uveitis included in the study.

Description	Aqueous humor	Vitreous humor
N	12	16
Clinical diagnosis		
Anterior uveitis, n (%)	4 (33.3)	-
Uveitis associated with JIA [!]	2	-
Posner-Schlossman syndrome	1	-
Herpetic uveitis	1	
Posterior uveitis, n (%)	5 (41.7)	10 (62.5)
Ocular toxoplasmosis	1	6
Acute retinal necrosis	2	3
Cytomegalovirus retinitis	2	-
Ocular syphilis	-	1
Diffuse uveitis, n (%)	3 (25)	6 (37.5)
Ocular toxoplasmosis	1	1
Intraocular lymphoma	-	2
Fungal endophthalmitis	-	2
Ocular tuberculosis	1	-
Idiopathic	1	1
PCR positivity, n (%)	5 (41.7)	5 (31.2)
T. gondii	2	4
Cytomegalovirus	1	1
Herpes simplex virus	1	-
Epstein-Barr virus	1	-
Clinical impact, n (%)	7 (58.3)	8 (50)
Changed treatment	2	3
Confirmed clinical diagnosis	5	5
Immunological status		
HIV positive	3	0
Others (malignancy,	1	8
immunosuppressive drug)		
Immunocompetent	8	8

¹JIA: juvenile idiopathic arthritis (two samples at different occasions).

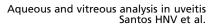

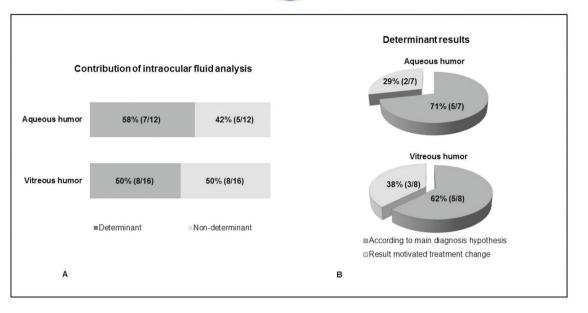

Figure 1 - A. Contribution of intraocular fluid analysis in patients with uveitis; B. Determinant results found for aqueous and vitreous humor. The results were considered determinant when they were in accordance with the initial clinical hypothesis (B. dark gray) or changed the initial clinical diagnosis (B. light gray).

The analysis of the intraocular fluid was determinant in the diagnostic definition in seven out of twelve samples of AH (58%) and eight out of 16 samples of VH (50%) (Figure 1). Concerning the determinant cases, a previous clinical diagnosis was confirmed in 71% of cases and in 62% of cases, AH and VH samples, respectively; and a different diagnosis was made in 29% and 38% of AH and VH samples, respectively.

A summary of similar studies in the literature, including the present study results, with AH and/or VH analysis in patients with uveitis is represented in Table 2. No statistically significant difference between PCR positivity and immune status was found and no positivity was observed in any control samples.

DISCUSSION

Our study aimed to evaluate the role of intraocular fluid analysis as a diagnostic aid for uveitis. Intraocular fluid analysis was indicated in selective cases, e.g., atypical cases and/ or evolution, intraocular tumor suspicion, severe inflammation with imminent risk of visual loss and immunosuppression. We verified that it was a determinant in the diagnostic definition of 58% AH and in 50% of VH; our positivity for PCR in AH and VH was 41.7% and 31.2%, respectively.

Several studies pointed out the value of vitreous sample analysis for diagnostic purposes in case of posterior/diffuse uveitis (12,19); nevertheless, Rothova et al. (14,20) have shown that an initial AH analysis can be useful and even avoid the need for a more invasive procedure, such as vitrectomy *pars* plana. These authors verified that 15 out of 44 patients (34%) with posterior uveitis had their etiological diagnosis confirmed by AH analysis. In a similar study carried out in Thailand, the same authors observed PCR positivity for AH and VH of 35% and 19%, respectively, in cases of posterior uveitis or panuveitis (21). These data are still in agreement with several studies of other authors (22,23). Our findings also corroborate the usefulness of initial AH analysis in cases of posterior uveitis, i.e. in three out of five patients (60%) with posterior uveitis, AH analysis was determinant for the final diagnosis (two cases of ARN with PCR positive each for HSV and *T. gondii*, and one case of diffuse uveitis with PCR positive for *T. gondii*).

Importantly, uveitis secondary to toxoplasmosis may have atypical presentations and, in this situation, PCR analysis of intraocular fluid is an important diagnostic tool (24). Indeed, in our series of cases, there were two cases with a final diagnosis of ARN caused by T. gondii. Talabani et al. evaluated the contribution of immunoblotting, real-time PCR and Goldmann-Witmer coefficient (GWC) to diagnosis of atypical toxoplasmic retinochoroiditis in 54 patients (25). Unlike immunoblotting and the GWC, the PCR results of AH were not influenced by the longer interval between onset and paracentesis. The presence of positive PCR results in the late phases of ocular toxoplasmosis, in turn, could be attributed to intraocular slow release of T. gondii tachyzoites. The analysis of AH, therefore, in cases of atypical presentation uveitis, such as in ocular toxoplasmosis may be an easy diagnostic tool that can be used for initiating appropriate treatment at a timely stage.

VH analysis, in turn, is useful in atypical cases and in cases in which there is suspicion of malignancy, and it is very helpful diagnosing infections with multiple pathogens (12,26). In our series, we identified a patient whose vitreous sample was PCR positive for T.gondii and also culture positive for Candida albicans: a 66-year-old male patient with bilateral diffuse uveitis and previous treatment for lymphoma, use of urethral catheter and recidivant urinary tract infections at the time of VH analysis. Scheepers et al. (27) described, in 159 patients, who were 142 HIV-positive, five patients that tested PCR positive for more than one pathogen: four patients were CMV and VZV positive, and one patient was CMV and T. gondii positive (23). Multiple infections in patients with some type of immunodeficiency have been previously reported, mainly due to reactivation of latent infection (23,28,29).



Table 2 - Summary of similar studies in the literature, including the present study results, with aqueous and/or vitreous humor analysis in patients with uveitis.

Description	Number of individuals	Uveitis Classification	PCR Positivity	Investigated Pathogens
Rothova et al. (14)	152 patients 40 controls	Posterior	Overall positivity:* 29% (44/152) 34% (15/44 PCR; AH)	T. gondii HSV, VZV, CMV
Santos et al. (12)	27 patients	Anterior Intermediate Posterior Panuveitis	19.2% (5/26; AH) 30% (6/20; VH)	T. gondii HSV, VZV, CMV M. tuberculosis
Kongyai et al. (21)	80 patients	Posterior Panuveitis	30% (24/80) 35% (19/54; AH) 19% (5/26; VH)	T. gondii HSV, VZV, CMV
Scheepers et al. (27)	159 patients	Anterior Intermediate Posterior Panuveitis	59% *(94/159; AH and/or VH)	T. gondii HSV, VZV, CMV M. tuberculosis
Errera et al. (30)	42 patients 16 controls	Anterior	Overall positivity:* 38% (16/42; AH) 35.7% (5/14 PCR; AH)	HSV, VZV, CMV
Santos et al. (31)	55 patients 12 controls	Posterior (toxoplasmic retinochoroiditis)	37.2% (16/43; AH)	T. gondii
Chronopoulos et al. (32)	45 patients	Anterior Intermediate Posterior Panuveitis	48.9% (22/45; AH)	T. gondii HSV, VZV,CMV, EBV
Kumar et al. (33)	126 patients 100 controls	Anterior Intermediate Posterior Panuveitis	32.4% (12/37; AH) 23.6% (21/89; VH)	T. gondii HSV,VZV, CMV
Calvo et al. (34)	14 patients	Posterior (Acute retinal necrosis)	78.5% (11/14; AH)	HSV, VZV
Elyashiv et al. (35)	28 patients	Posterior	57% (16/28; AH)	T. gondii HSV, VZV, CMV
Present study	28 patients	Anterior Posterior Panuveitis	41.7% (5/12; AH) 31.2% (5/12; VH)	T. gondii HSV, CMV, EBV

PCR = polymerase chain reaction; AH = aqueous humor; VH = vitreous humor; *T. gondii* = *Toxoplasma gondii*; HSV = herpes *simplex* virus; VZV = *Varicela zoster* virus; CMV = cytomegalovirus; EBV = *Epstein-Barr* virus; *M. tuberculosis* = *Mycobacterium tuberculosis*.

* These studies included other methods beyond PCR analysis.

In the literature, PCR positivity for AH and for VH from patients with uveitis (including anterior, posterior, intermediate and diffuse uveitis) varied from 19 to 57% and from 19 to 30%, respectively (12,14,21,27,30-35). In our study, the PCR positivity was similar to the best results in the literature, 41.7% for AH and 31.2% for VH (Table 1). Several factors may influence PCR positivity (23). These include: a. prevalence of the disease in the tested population (32); b. pathogen characteristics, e.g., after disease onset, viral DNA can be detected earlier than *T. gondii* DNA (36); c. sample characteristics (AH *versus* VH; volume), adequate conditions for sampling collection and transportation (36); d. PCR assay (e.g., in house, multiplex) (33); e. activity of disease; f. patient's immune status and (14); g. previous specific or nonspecific treatment, reducing pathogen load (32).

While sampling ocular fluid for diagnostic purpose, disease activity status seems to be relevant and could contribute to the high PCR positivity obtained in our study. Indeed, AH analysis was carried out only if there was at least 2+ cells in the anterior chamber (37); while 12 of 16 patients with VH analysis did have active uveitis at the time of analysis. Among the four VH samples from patients with

inactive uveitis, two had the clinical diagnosis of ARN and negative PCR analysis; in these cases, vitrectomy was indicated to address ocular complications, mainly retinal detachment. High PCR positivity, described by Calvo et al. (34), while analyzing AH of 14 patients with ARN, may be due to sampling all patients at initial presentation.

Careful planning and selecting cases with suspicion of an infectious etiology before sampling ocular fluid may also have contributed significantly to our results (38). Several studies have demonstrated the usefulness of intraocular fluid in uveitis as a determinant of a definitive diagnosis in 57.2% to 76.6% of cases (23,27). Scheepers et al. were able to confirm the pretest diagnosis 34.6% and verified a change in diagnosis in 22.6% of the patients who submitted to the analysis of intraocular fluid through PCR (27). The results found are attributed by the authors, among other factors, to the fact that all patients undergoing intraocular fluid analysis had previously been diagnosed with infectious uveitis. Harper et al., in turn, attributed the results mainly to the fact that PCR analysis was performed prior to a careful clinical study of each patient in addition to a detailed ophthalmological examination (23). In this study, the pretesting



hypothesis was confirmed in 57.1% and the diagnosis was altered in 19.5% of the patients. In our study, the analysis of the intraocular fluid was a determinant in the diagnostic definition in seven out of 12 samples of AH (58%) and in eight out of 16 samples of VH (50%). Among those cases in which the PCR analysis was determinant for the final diagnosis, in one third it motivated treatment change. This was remarkable for cases with viral or undefined clinical diagnosis that came about due to toxoplasmosis indicating the importance of ocular fluid analysis in atypical ocular toxoplasmosis.

The main limitation of this study is the small number of patients and, despite being a prospective study, paired AH and VH sampling was not possible. Nevertheless, similar studies in Brazil are scarce and this study demonstrates that intraocular fluid PCR analysis is useful for diagnostic purposes attempting to a previous careful planning in cases with infectious etiology suspicion and to disease activity status.

AUTHOR CONTRIBUTIONS

Santos HNV was responsible for the data curation, formal analysis, investigation, visualization, manuscript original draft, review and editing. Ferracioli-Oda E, Barbosa TS and Otani CSV were responsible for the data curation, project administration, validation, visualization, manuscript writing, review and editing. Tanaka T was responsible for the conceptualization, data curation, formal analysis, project administration, validation, visualization, manuscript writing, review and editing. Silva LCS and Lopes GO were responsible for the data curation, formal analysis, project administration, validation, visualization, manuscript writing, review and editing. Doi A was responsible for the conceptualization, formal analysis, methodology, supervision, validation, visualization, writing manuscript original drafting, review and editing. Hirata CE was responsible for the investigation, supervision, validation, visualization, writing manuscript original drafting, review and editing. Yamamoto JH was responsible for the conceptualization, data curation, formal analysis, investigation, methodology, project administration, supervision, visualization, writing manuscript original drafting, review and editing.

REFERENCES

- Suttorp-Schulten MS, Rothova A. The possible impact of uveitis in blindness: a literature survey. Br J Ophthalmol. 1996;80(9):844-8. https:// doi.org/10.1136/bjo.80.9.844
- Rothova A, Suttorp-van Schulten MS, Frits Treffers W, Kijlstra A. Causes and frequency of blindness in patients with intraocular inflammatory disease. Br J Ophthalmol. 1996;80(4):332-6. https://doi.org/10.1136/ bjo.80.4.332
- Gouveia EB, Yamamoto JH, Abdalla M, Hirata CE, Kubo P, Olivalves E. Causes of uveitis in a tertiary center in São Paulo city, Brazil. Arq Bras Oftalmol. 2004;67:139-45. https://doi.org/10.1590/S0004-2749200400010 0025
- Oruc S, Kaplan AD, Galen M, Kaplan HJ. Uveitis referral pattern in a Midwest University Eye Center. Ocul Immunol Inflamm. 2003;11(4): 287-98. https://doi.org/10.1076/ocii.11.4.287.18270
- Gonzalez Fernandez D, Nascimento H, Nascimento C, Muccioli C, Belfort R Jr. Uveitis in São Paulo, Brazil: 1053 New Patients in 15 Months. Ocul Immunol Inflamm. 2017;25(3):382-7. https://doi.org/10.3109/09273948. 2015.1132741
- Siak J, Jansen A, Waduthantri S, Teoh CS, Jap A, Chee SP. The Pattern of Uveitis among Chinese, Malays, and Indians in Singapore. Ocul Immunol Inflamm. 2017;25(sup1):S81-93. https://doi.org/10.1080/09273948.2016. 1188968
- Venkatesh P, Gogia V, Shah B, Gupta S, Sagar P, Garg S. Patterns of uveitis at the Apex Institute for Eye Care in India: Results from a prospectively enrolled patient data base (2011-2013). Int Ophthalmol. 2016;36(3):365-72. https://doi.org/10.1007/s10792-015-0128-9
- Ohguro N, Sonoda KH, Takeuchi M, Matsumura M, Mochizuki M. The 2009 prospective multi-center epidemiologic survey of uveitis in Japan. Jpn J Ophthalmol. 2012;56(5):432-5. https://doi.org/10.1007/s10384-012-0158-z

- Al Dhibi HA, Al Shamsi HN, Al-Mahmood AM, Al Taweel HM, Al Shamrani MA, Arevalo JF, et al. Patterns of Uveitis in a Tertiary Care Referral Institute in Saudi Arabia. Ocul Immunol Inflamm. 2017;25(3): 388-95. https://doi.org/10.3109/09273948.2015.1133836
- Silva LM, Muccioli C, Oliveira Fd, Arantes TE, Gonzaga LR, Nakanami CR. Visual impairment from uveitis in a reference hospital of Southeast Brazil: a retrospective review over a twenty years period. Arq Bras Oftalmol. 2013;76(6):366-9. https://doi.org/10.1590/S0004-274920130006 00010
- Lee RW, Nicholson LB, Sen HN, Chan CC, Wei L, Nussenblatt RB, et al. Autoimmune and autoinflammatory mechanisms in uveitis. Semin Immunopathol. 2014;36(5):581-94. https://doi.org/10.1007/s00281-014-0433-9
- Santos FF, Commodaro AG, Souza AV, Pinho JR, Sitnik R, Garcia C, et al. Real-time PCR in infectious uveitis as an alternative diagnosis. Arq Bras Oftalmol. 2011;74(4):258-61. https://doi.org/10.1590/S0004-27492011000 400006
- Mochizuki M, Sugita S, Kamoi K, Takase H. A new era of uveitis: impact of polymerase chain reaction in intraocular inflammatory diseases. Jpn J Ophthalmol. 2017;61(1):1-20. https://doi.org/10.1007/s10384-016-0474-9
- Rothova A, de Boer JH, Ten Dam-van Loon NH, Postma G, de Visser L, Zuurveen SJ, et al. Usefulness of aqueous humor analysis for the diagnosis of posterior uveitis. Ophthalmology. 2008;115(2):306-11. https://doi. org/10.1016/j.ophtha.2007.05.014
- Demirag A, Hizel N, Karakayali H, Moray G, Akkoc H, Bilgin N, et al. Kaposi sarcoma-associated herpesvirus/human herpesvirus type 8 and Epstein-Barr virus in immunosuppressed renal transplant recipients. Transplant Proc. 1998;30(7):3166-7. https://doi.org/10.1016/S0041-1345(98)00979-8
- Schmutzhard J, Merete Riedel H, Zweygberg Wirgart B, Grillner L. Detection of herpes simplex virus type 1, herpes simplex virus type 2 and varicella-zoster virus in skin lesions. Comparison of real-time PCR, nested PCR and virus isolation. J Clin Virol. 2004;29(2):120-6. https://doi.org/ 10.1016/S1386-6532(03)00113-6
- Machida U, Kami M, Fukui T, Kazuyama Y, Kinoshita M, Tanaka Y, et al. Real-time automated PCR for early diagnosis and monitoring of cytomegalovirus infection after bone marrow transplantation. J Clin Microbiol. 2000;38(7):2536-42. https://doi.org/10.1128/JCM.38.7.2536-2542.2000
- Cassaing S, Bessieres MH, Berry A, Berrebi A, Fabre R, Magnaval JF. Comparison between two amplification sets for molecular diagnosis of toxoplasmosis by real-time PCR. J Clin Microbiol. 2006;44(3):720-4. https://doi.org/10.1128/JCM.44.3.720-724.2006
- Jeroudi A, Yeh S. Diagnostic vitrectomy for infectious uveitis. Int Ophthalmol Clin. 2014;54(2):173-97. https://doi.org/10.1097/IIO.000000000 000017
- Oahalou A, Schellekens PA, de Groot-Mijnes JD, Rothova A. Diagnostic pars plana vitrectomy and aqueous analyses in patients with uveitis of unknown cause. Retina. 2014;34(1):108-14. https://doi.org/10.1097/IAE. 0b013e31828e6985
- Kongyai N, Pathanapitoon K, Sirirungsi W, Kunavisarut P, de Groot-Mijnes JD, Rothova A. Infectious causes of posterior uveitis and panuveitis in Thailand. Jpn J Ophthalmol. 2012;56(4):390-5. https://doi.org/ 10.1007/s10384-012-0144-5
- Van Gelder RN. Cme review: polymerase chain reaction diagnostics for posterior segment disease. Retina. 2003;23(4):445-52. https://doi.org/ 10.1097/00006982-200308000-00001
- Harper TW, Miller D, Schiffman JC, Davis JL. Polymerase chain reaction analysis of aqueous and vitreous specimens in the diagnosis of posterior segment infectious uveitis. Am J Ophthalmol. 2009;147(1):140-147.e2. https://doi.org/10.1016/j.ajo.2008.07.043
- Steeples LR, Guiver M, Jones NP. Real-time PCR using the 529 bp repeat element for the diagnosis of atypical ocular toxoplasmosis. Br J Ophthalmol. 2016;100(2):200-3. https://doi.org/10.1136/bjophthalmol-2015-306801
- Talabani H, Asseraf M, Yera H, Delair E, Ancelle T, Thulliez P, et al. Contributions of immunoblotting, real-time PCR, and the Goldmann-Witmer coefficient to diagnosis of atypical toxoplasmic retinochoroiditis. J Clin Microbiol. 2009;47(7):2131-5. https://doi.org/10.1128/JCM.00128-09
- Sato T, Kitamura R, Kaburaki T, Takeuchi M. Retinitis associated with double infection of Epstein-Barr virus and varicella-zoster virus: A case report. Medicine. 2018;97(31):e11663. https://doi.org/10.1097/MD.00000 00000011663
- Scheepers MA, Lecuona KA, Rogers G, Bunce C, Corcoran C, Michaelides M. The value of routine polymerase chain reaction analysis of intraocular fluid specimens in the diagnosis of infectious posterior uveitis. ScientificWorldJournal. 2013;2013:545149. https://doi.org/10.1155/2013/545149
- Roy R, Pal BP, Mathur G, Rao C, Das D, Biswas J. Acute retinal necrosis: clinical features, management and outcomes-a 10 year consecutive case series. Ocul Immunol Inflamm. 2014;22(3):170-4. https://doi.org/ 10.3109/09273948.2013.819928
- Hillenkamp J, Nölle B, Bruns C, Rautenberg P, Fickenscher H, Roider J. Acute retinal necrosis: clinical features, early vitrectomy, and outcomes. Ophthalmology. 2009;116(10):1971-5.e2. https://doi.org/10.1016/j.ophtha. 2009.03.029



- Errera MH, Goldschmidt P, Batellier L, Degorge S, Heron E, Laroche L, et al. Findings in Detection of Herpesviridae by polymerase chain reaction and intraocular antibody production in a case series of anterior uveitis. Ocul Immunol Inflamm. 2013;21(1):61-8. https://doi.org/10.3109/ 09273948.2012.730653
- Santos FF, Nascimento H, Muccioli C, Costa DF, Rizzo LV, Commodaro AG, et al. Detection of Toxoplasma gondii DNA in peripheral blood and aqueous humor of patients with Toxoplasmic active focal necrotizing retinochoroiditis using real-time PCR. Arq Bras Oftalmol. 2015;78(6): 356-8. https://doi.org/10.5935/0004-2749.20150094
- Chronopoulos A, Roquelaure D, Souteyrand G, Seebach JD, Schutz JS, Thumann G. Aqueous humor polymerase chain reaction in uveitis – utility and safety. BMC Ophthalmol. 2016;16(1):189. https://doi.org/ 10.1186/s12886-016-0369-z
- Kumar A, Singh MP, Bansal R, Gupta A, Ram J, Ratho RK. Development and evaluation of multiplex real-time PCR for diagnosis of HSV-1, VZV, CMV, and Toxoplasma gondii in patients with infectious uveitis. Diagn Microbiol Infect Dis. 2017;89(3):191-6. https://doi.org/10.1016/j.diag microbio.2017.08.002

- Calvo CM, Khan MA, Mehta S, Garg SJ, Dunn JP. Correlation of Clinical Outcomes with Quantitative Polymerase Chain Reaction DNA Copy Number in Patients with Acute Retinal Necrosis. Ocul Immunol Inflamm. 2017;25(2):246-52. https://doi.org/10.3109/09273948.2015.1115081
- 2017;25(2):246-52. https://doi.org/10.3109/09273948.2015.1115081
 Elyashiv SM, Sansom CM, Jabs DA. Retinal findings in presumed infectious posterior uveitis and correlation with polymerase chain reaction results. Retina. 2018. https://doi.org/10.1097/iae.00000000002423
- 36. De Groot-Mijnes JD, Rothova A, Van Loon AM, Schuller M, Ten Dam-Van Loon NH, De Boer JH, et al. Polymerase chain reaction and Goldmann-Witmer coefficient analysis are complimentary for the diagnosis of infectious uveitis. Am J Ophthalmol. 2006;141(2):313-8. https://doi.org/ 10.1016/j.ajo.2005.09.017
- Jabs DA, Nussenblatt RB, Rosenbaum JT; Standardization of Uveitis Nomenclature (SUN) Working Group. Standardization of uveitis nomenclature for reporting clinical data. Results of the First International Workshop. Am J Ophthalmol. 2005;140(3):509-16. https://doi.org/ 10.1016/j.ajo.2005.03.057
- Jabs DA, Busingye J. Approach to the diagnosis of uveitides. Am J Ophthalmol. 2013;156(2):228-36. https://doi.org/10.1016/j.ajo.2013.03.027