


# Pravastatin-Induced Acute Pancreatitis: A Case Report and Literature Review

Journal of Investigative Medicine High  
Impact Case Reports  
Volume 9: 1–5  
© 2021 American Federation for  
Medical Research  
DOI: 10.1177/23247096211028386  
journals.sagepub.com/home/hic  


Zahid Ijaz Tarar, MD<sup>1</sup>, Muhammad Usman Zafar, MD<sup>2</sup>,  
Ghulam Ghous, MD<sup>1</sup>, Umer Farooq, MD<sup>3</sup>,  
and Hafiz Muhammad Hassan Shoukat, MD<sup>4</sup>

## Abstract

Pancreatitis is inflammation of pancreas associated most commonly with chronic alcoholism and gallstones. Other less common causes of pancreatitis are hyperlipidemia, infections, surgery, trauma, post endoscopic retrograde cholangiopancreatography, and drugs. Drugs are now increasingly recognized as a cause of pancreatitis, and high suspicion and exclusion of other most common causes is required before considering drug-induced pancreatitis. There are few case reports of acute pancreatitis in the literature after statin use, but out of these, only 3 are after starting pravastatin. We are reporting a case of 49-year-old male who presented with nausea, vomiting, and abdominal pain. His laboratory findings were significant for lipase more than 10 000 on admission, and computed tomography scan of abdomen was showing peripancreatic fat stranding and inflammation. After exclusion of most common causes of pancreatitis, pravastatin was found probable culprit for his symptoms, which he started taking 2 weeks ago. We also reviewed the literature on statins-induced acute pancreatitis. With increased uses of statins, physician need to be vigilant to suspect statins as a culprit in cases of pancreatitis with unknown etiology. Prompt discontinuation of statins is required in these cases.

## Keywords

gastroenterology, acute pancreatitis, drug-induced pancreatitis, pravastatin, statins side effects

## Introduction

Acute pancreatitis is a life-threatening condition. It is one of the leading gastrointestinal causes of hospitalization in the United States.<sup>1</sup> Among the numerous documented etiologies of acute pancreatitis, gallstones and alcoholism are the most common. Among other less common causes, drug-induced causes account for less than 2%.<sup>2,3</sup> Drug-induced pancreatitis has been reported since 1950s, and with time, new medications are added in the list.<sup>4</sup> Even with advances in diagnostic medicine, etiologies in 30% cases of pancreatitis remains unknown.<sup>5</sup> Previously, drug-induced pancreatitis was classified as definite, probable, or possible, but now used classification was introduced by Badalov and colleagues in which drugs are divided into 5 classes: 1a, 1b, II, III, and IV. This classification is based on number of case reports, ability to exclude other causes, latency period, and available challenge data. Pravastatin is defined as class 1a drug based on the presence of at least 1 case report and positive challenge data.<sup>6</sup> Few other drugs frequently used in clinical practice associated with pancreatitis are angiotensin-converting enzyme inhibitors, diuretics, oral contraceptives, highly active antiretroviral therapy, valproic acid, atypical antipsychotics, antibiotics, and antivirals.<sup>4,6</sup>

There are a few reported cases of statin-induced pancreatitis, and in our research, we found only 3 cases of pravastatin-induced pancreatitis. We are reporting the fourth case of pravastatin-induced pancreatitis. Drug-induced pancreatitis is a diagnosis of exclusion, and one needs a high index of suspicion to recognize it.

## Case Presentation

A 49-year-old male with past medical history of dyslipidemia, hypertension, coronary artery disease status post coronary artery bypass grafting, diabetes mellitus, liver cirrhosis secondary to hepatitis C presented with a 3-day history of

<sup>1</sup>University of Missouri, Columbia, MO, USA

<sup>2</sup>Lehigh Valley Health Network, Allentown, PA, USA

<sup>3</sup>Loyola Medicine, MacNeal Hospital, Berwyn, IL, USA

<sup>4</sup>Premier Health Miami Valley Hospital, Dayton, OH, USA

Received May 15, 2021. Revised June 3, 2021. Accepted June 9, 2021.

### Corresponding Author:

Zahid Ijaz Tarar, MD, Department of Internal Medicine, University of Missouri, 1 Hospital Drive, Columbia, MO 65211, USA.  
Email: Ztmbc@health.missouri.edu



epigastric pain radiating to the back, nausea, and vomiting. He reported that the pain was started initially in the right lower quadrant but later migrated to epigastric area, 9/10 in intensity, and sharp in character. He also endorsed associated fever, shortness of breath, decreased appetite, and abdominal distention. On presentation, he was normotensive with blood pressure of 130/80 mm Hg, heart rate 78 beats/minute, temperature 97.8 °F, and respiratory rate of 18 breaths/minute. Physical examination was significant for severe epigastric tenderness. There was no rebound tenderness or rigidity. The patient denied any history of similar complaints in the past. He denied cigarette smoking, and there was no known alcohol or illicit drug abuse. He also denied any recent abdominal trauma. He denied family history of chronic pancreatitis and personal history of cystic fibrosis or any other autoimmune diseases.

### Investigations

At the time of admission, laboratory findings were significant for a lipase greater than 10 000 units/L. Other significant laboratory values were white blood cell 11.5, alanine aminotransferases 115 units/L, aspartate aminotransferases 102 units/L, creatinine 1.37 mg/dL, and alkaline phosphatase 78. Electrocardiogram and chest X-ray were unremarkable. Based on history, physical examination findings, and elevated lipase, a diagnosis of acute pancreatitis was made. This was confirmed with computed tomography scan of abdomen showing peripancreatic fat stranding consistent with acute pancreatitis, and it was negative for intra- or extrahepatic biliary ductal dilatation (Figures 1 and 2).

Further workup was done to find the etiology of his pancreatitis. Ultrasound of abdomen was negative for gallstones. Triglyceride level was 78 mg/dL and calcium were 8.8 mg/dL. A urine drug screen was negative. The patient denied alcohol intake and had no prior history of alcohol abuse. No other causes were identified. A review of his home medication revealed that he was recently started on 80 mg of pravastatin 2 weeks ago. We believe that pravastatin was the probable cause of his acute pancreatitis. The Naranjo Nomogram for adverse drug reaction assessment Naranjo score was 6 (Table 1).

### Treatment and Outcome

The patient was placed on bowel rest, started on intravenous fluids and pain medications. All his medications were continued except pravastatin. His hospital course was complicated by small bowel obstruction, managed with nasogastric tube insertion connected to suction. After discontinuing pravastatin, his abdominal pain, nausea, and vomiting resolved. Repeat lipase at 48 hours was 378 U/L, and at 96 hours, it had dropped down to 90 U/L. His small bowel obstruction also resolved, and his diet was advanced as



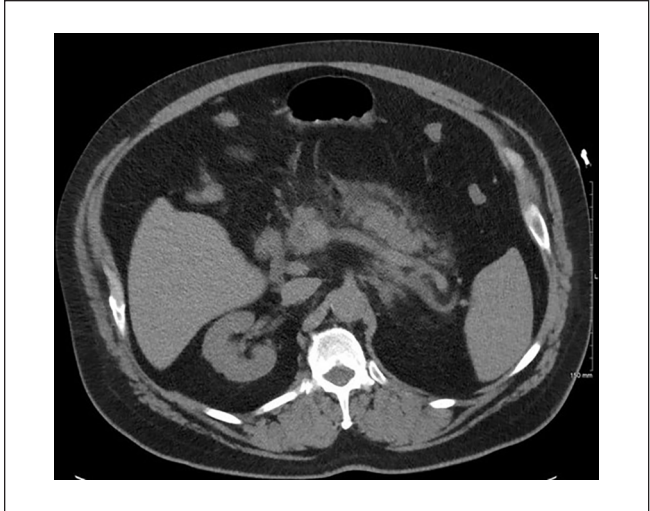

**Figure 1.** Computed tomography (axial view) scan of abdomen showing diffuse peripancreatic inflammatory changes and fat stranding.



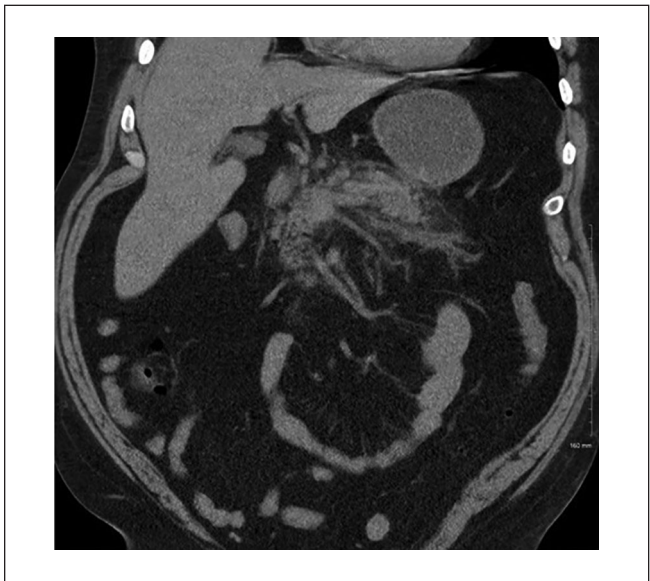

**Figure 2.** Computed tomography (coronal view) scan of abdomen showing diffuse peripancreatic inflammatory changes and fat stranding.

tolerated. At discharge, he was hemodynamically stable and asymptomatic. All his medications were continued except pravastatin. After stopping pravastatin, patient recovered well, and at 2-week follow-up in clinic, he was asymptomatic and pain free.

### Discussion

Statins are generally well tolerated, but there are reported cases of acute pancreatitis with different statins that point

**Table 1.** Naranjo assessment scale depicting a score of 6 in the present case; a score of <1 is doubtful, 1–4 possible, 5–8 probable, >9 definitive for adverse drug reaction.

Questions	Yes	No	Do not know	Patients score
1. Are there previous conclusive reports on this reaction?	+1	0	0	+1
2. Did the adverse event appear after the suspected drug was administered?	+2	-1	0	+2
3. Did the adverse reaction improve when the drug was discontinued, or a specific antagonist was administered?	+1	0	0	+1
4. Did the adverse event reappear when the drug was readministered?	+2	-1	0	
5. Are there alternative causes (other than the drug) that could on their own have caused the reaction?	-1	+2	0	+2
6. Did the reaction reappear when a placebo was given?	-1	+1	0	
7. Was the drug detected in blood (or other fluids) in concentration known to be toxic?	+1	0	0	
8. Was the reaction more severe when the dose was increased or less severe when the dose was decreased?	+1	0	0	
9. Did the patient have a similar reaction to the same or similar drugs in any previous exposure?	+1	0	0	
10. Was the adverse event confirmed by any objective evidence?	+1	0	0	
Total score				6

**Table 2.** Cases of Statins induced pancreatitis previously reported in the literature.

Authors	Age, gender	Drugs	Onset of symptoms after statin use	Rechallenge	Outcome
Belaiche et al <sup>9</sup>	63, male	Atorvastatin 10 mg daily	8 hours	No	Complete recovery
Kanbay et al <sup>10</sup>	86, male	Atorvastatin 20 mg daily, lisinopril 10 mg daily	9 months	No	Complete recovery
Sing et al <sup>11</sup>	77, female	Atorvastatin and rosuvastatin	Not known	Yes: recurrence with rosuvastatin	Complete recovery
Prajapati et al <sup>12</sup>	58, male	Atorvastatin 10 mg	6 months	No	Complete recovery
Miltiados et al <sup>13</sup>	60, male	Atorvastatin 40 mg daily, salicylates 100 mg daily	5 years	No	Complete recovery
Deshpande et al <sup>14</sup>	53, male	Atorvastatin 10 mg daily	1.5 months	No	Complete recovery
Pluhar <sup>15</sup>	46, male	Lovastatin 20 mg BID	1 week	Yes: recurrence	Complete recovery
Abdul-Ghaffar and el-Sonbaty <sup>16</sup>	55, female	Lovastatin 20 mg BID, gemfibrozil 300 mg BID	2 months	No	Complete recovery
Wong et al <sup>17</sup>	73, male	Lovastatin 20 mg daily, erythromycin	7 years	Yes: no recurrence	Complete recovery
Chintanaboina and Gopavaram <sup>18</sup>	50, female	Rosuvastatin	Few days, recurrence after 8 weeks	Yes: recurrence	Complete recovery
Tysk et al <sup>19</sup>	36, male	Fluvastatin 40 mg daily	3 months	Yes: recurrence	Complete recovery
Hunninghake et al <sup>20</sup>	Unknown	Fluvastatin	Unknown	Unknown	Complete recovery
Anagnostopoulos et al <sup>21</sup>	56, male	Pravastatin 40 mg daily	6 months	Yes: recurrence	Complete recovery
Becker et al <sup>22</sup>	60, male	Pravastatin 40 mg daily	Unknown	No	Complete recovery
Tsigrelis and Pitchumonj <sup>23</sup>	50, male	Pravastatin 10 mg daily	4 days	No	Complete recovery
Etienne and Reda <sup>8</sup>	58, male	Simvastatin 10 mg daily, venlafaxine	10 years	No	Complete recovery
McDonald et al <sup>24</sup>	70, male	Simvastatin 10 mg daily plus fenofibrate	6 months	No	Fatal
Ramdani et al <sup>25</sup>	40, male	Simvastatin 10 mg daily	8 months	Yes: recurrence	Complete recovery
Couderc et al <sup>26</sup>	55, female	Simvastatin 10 mg daily	3 months	No	Complete recovery
Lons and Chousterman <sup>27</sup>	50, male	Simvastatin 20 mg daily	12 hours	No	Complete recovery
Antonopoulos et al <sup>28</sup>	58, male	Simvastatin and salicylates	2 months	No	Complete recovery
Pezzilli et al <sup>29</sup>	64, male	Simvastatin 20 mg daily	6 months	Yes: recurrence	Complete recovery
Current case	49, male	Pravastatin 80 mg daily	2 weeks	No	Complete recovery

Abbreviation: BID, twice daily.

toward a class effect.<sup>7,8</sup> Exact mechanism of statin-induced pancreatitis is not well recognized, but different mechanisms are described, which include immune-mediated inflammatory response, direct cellular toxicity, and metabolic effect.<sup>4</sup>

Our patient was not an alcoholic and had no family history of pancreatitis. In addition, other causes of pancreatitis were ruled out, which further strengthen the possibility that pravastatin was the probable etiology of acute pancreatitis. In literature, there are reports of pancreatitis due to atorvastatin,<sup>9-14</sup> lovastatin,<sup>15-17</sup> rosuvastatin,<sup>11,18</sup> fluvastatin,<sup>19,20</sup> pravastatin,<sup>21-23</sup> and simvastatin.<sup>8,24-29</sup> There are, so far, 3 reports of pravastatin-induced pancreatitis, and we are reporting the fourth case.

In previously reported cases, pancreatitis developed when statins were introduced in presence of another drug that led to pancreatitis.<sup>10,13,16,17</sup> This could indicate a possible drug interaction as a mechanism of statin-induced pancreatitis. Our patient was on lisinopril for the past 3 years, which has been reported as a cause of drug-induced pancreatitis,<sup>30</sup> but lisinopril was not stopped and his symptoms were resolved. We, therefore, suggest that our patient developed pancreatitis due to pravastatin.

In majority of statin-induced pancreatitis, patient outcome was favorable except in 1 case where patient had a fatal outcome.<sup>24</sup> The exact time of developing pancreatitis is not well defined as in 1 case, it developed right after starting statins,<sup>9,27</sup> and in other cases, it developed within months to years.<sup>13,17,26</sup> In few cases, statins were reintroduced, which lead to recurrence of pancreatitis,<sup>15,19,21,25</sup> except in one case where readministration of statin was not associated with recurrence.<sup>17</sup> We did not challenge our patient with statin.

We reviewed the literature in detail and found 22 case reports of acute pancreatitis secondary to statins between inception and April 10, 2021. The previously reported cases of statin-induced pancreatitis and our case are reported in Table 2.

Based on these findings, statins should be considered a possible cause of pancreatitis in patients who are on statin and need immediate attention and discontinuation. More prospective studies are needed on a large population to look into this association of statin-induced pancreatitis.

### Declaration of Conflicting Interests

The author(s) declared no potential conflicts of interest with respect to the research, authorship, and/or publication of this article.

### Funding

The author(s) received no financial support for the research, authorship, and/or publication of this article.

### Ethics Approval

Our institution does not require ethical approval for reporting individual cases or case series.

### Informed Consent

Verbal informed consent was obtained from the patient for their anonymized information to be published in this article.

### References

1. Peery AF, Crockett SD, Murphy CC, et al. Burden and cost of gastrointestinal, liver, and pancreatic diseases in the United States: update 2018. *Gastroenterology*. 2019;156:254-272.e11.
2. Tenner S, Baillie J, DeWitt J, Vege SS; American College of Gastroenterology. American College of Gastroenterology guideline: management of acute pancreatitis. *Am J Gastroenterol*. 2013;108:1400-1416.
3. Lankisch PG, Dröge M, Gottesleben F. Drug induced acute pancreatitis: incidence and severity. *Gut*. 1995;37:565-567.
4. Kaurich T. Drug-induced acute pancreatitis. *Proc (Bayl Univ Med Cent)*. 2008;21:77-81.
5. Testoni PA. Acute recurrent pancreatitis: etiopathogenesis, diagnosis and treatment. *World J Gastroenterol*. 2014;20:16891-16901.
6. Badalov N, Baradaran R, Iswara K, Li J, Steinberg W, Tenner S. Drug-induced acute pancreatitis: an evidence-based review. *Clin Gastroenterol Hepatol*. 2007;5:648-661.
7. Jones MR, Hall OM, Kaye AM, Kaye AD. Drug-induced acute pancreatitis: a review. *Ochsner J*. 2015;15:45-51.
8. Etienne D, Reda Y. Statins and their role in acute pancreatitis: case report and literature review. *World J Gastrointest Pharmacol Ther*. 2014;5:191-195.
9. Belaïche G, Ley G, Slama JL. Acute pancreatitis associated with atorvastatine therapy [in French]. *Gastroenterol Clin Biol*. 2000;24:471-472.
10. Kanbay M, Sekuk H, Yilmaz U, Gur G, Boyacioglu S. Acute pancreatitis associated with combined lisinopril and atorvastatin therapy. *Dig Dis*. 2005;23:92-94.
11. Singh S, Nautiyal A, Dolan JG. Recurrent acute pancreatitis possibly induced by atorvastatin and rosuvastatin. Is statin induced pancreatitis a class effect? *JOP*. 2004;5:502-504.
12. Prajapati S, Shah S, Desai C, Desai M, Dikshit RK. Atorvastatin-induced pancreatitis. *Indian J Pharmacol*. 2010;42:324-325.
13. Miltiadous G, Anthopoulou A, Elisaf M. Acute pancreatitis possibly associated with combined salicylate and atorvastatin therapy. *JOP*. 2003;4:20-21.
14. Deshpande PR, Khera K, Thunga G, Hande M, Gouda STG. Atorvastatin-induced acute pancreatitis. *J Pharmacol Pharmacother*. 2011;2:40-42.
15. Pluhar W. A case of possible lovastatin-induced pancreatitis in concomitant Gilbert syndrome [in German]. *Wien Klin Wochenschr*. 1989;101:551-554.
16. Abdul-Ghaffar NU, el-Sonbaty MR. Pancreatitis and rhabdomyolysis associated with lovastatin-gemfibrozil therapy. *J Clin Gastroenterol*. 1995;21:340-341.
17. Wong PW, Dillard TA, Kroenke K. Multiple organ toxicity from addition of erythromycin to long-term lovastatin therapy. *South Med J*. 1998;91:202-205.
18. Chintanaboina J, Gopavaram D. Recurrent acute pancreatitis probably induced by rosuvastatin therapy: a case report. *Case Rep Med*. 2012;2012:973279.
19. Tysk C, Al-Eryani AY, Shawabkeh AA. Acute pancreatitis induced by fluvastatin therapy. *J Clin Gastroenterol*. 2002;35:406-408.

20. Hunninghake D, Bakker-Arkema RG, Wigand JP, et al. Treating to meet NCEP-recommended LDL cholesterol concentrations with atorvastatin, fluvastatin, lovastatin, or simvastatin in patients with risk factors for coronary heart disease. *J Fam Pract.* 1998;47:349-356.
21. Anagnostopoulos GK, Tsiakos S, Margantinis G, Kostopoulos P, Arvanitidis D. Acute pancreatitis due to pravastatin therapy. *JOP.* 2003;4:129-132.
22. Becker C, Hvalic C, Delmore G, Krähenbühl S, Schlienger R. Recurrent acute pancreatitis during pravastatin-therapy [in German]. *Praxis (Bern 1994).* 2006;95:111-116.
23. Tsigrelis C, Pitchumoni CS. Pravastatin: a potential cause for acute pancreatitis. *World J Gastroenterol.* 2006;12:7055-7057.
24. McDonald KB, Garber BG, Perreault MM. Pancreatitis associated with simvastatin plus fenofibrate. *Ann Pharmacother.* 2002;36:275-279.
25. Ramdani M, Schmitt AM, Liautard J, et al. Simvastatin-induced acute pancreatitis: two cases [in French]. *Gastroenterol Clin Biol.* 1991;15:986.
26. Couderc M, Blanc P, Rouillon JM, Bauret P, Larrey D, Michel H. A new case of simvastatin-induced acute pancreatitis [in French]. *Gastroenterol Clin Biol.* 1991;15:986-987.
27. Lons T, Chousterman M. Simvastatin: a new drug responsible for acute pancreatitis? [in French]. *Gastroenterol Clin Biol.* 1991;15:93-94.
28. Antonopoulos S, Mikros S, Kokkoris S, et al. A case of acute pancreatitis possibly associated with combined salicylate and simvastatin treatment. *JOP.* 2005;6:264-268.
29. Pezzilli R, Ceciliato R, Corinaldesi R, Barakat B. Acute pancreatitis due to simvastatin therapy: increased severity after rechallenge. *Dig Liver Dis.* 2004;36:639-640.
30. Brown KV, Khan AZ, Paterson IM. Lisinopril-induced acute pancreatitis. *J R Army Med Corps.* 2007;153:191-192.