



A Computed Tomographic and Pathological Study of Equine Cheek Teeth Infundibulae Extracted From Asymptomatic Horses. Part 2: MicroCT, Gross, and Histological Findings

Apryle Horbal, Sionagh Smith and Padraic M. Dixon*

The Royal (Dick) School of Veterinary Studies and The Roslin Institute, The University of Edinburgh, Midlothian, United Kingdom

OPEN ACCESS

Edited by:

Derek Cissell, University of California, Davis, United States

Reviewed by:

Carlos Alberto Antunes Viegas, Universidade de Trás-os-Montes e Alto Douro, Portugal Scott Joseph Hetzel, University of Wisconsin-Madison, United States Carsten Staszyk, University of Giessen, Germany

*Correspondence:

Padraic M. Dixon p.m.dixon@ed.ac.uk

Specialty section:

This article was submitted to Veterinary Dentistry and Oromaxillofacial Surgery, a section of the journal Frontiers in Veterinary Science

Received: 30 October 2018 Accepted: 02 April 2019 Published: 26 April 2019

Citation:

Horbal A, Smith S and Dixon PM (2019) A Computed Tomographic and Pathological Study of Equine Cheek Teeth Infundibulae Extracted From Asymptomatic Horses. Part 2: MicroCT, Gross, and Histological Findings. Front. Vet. Sci. 6:125. doi: 10.3389/fvets.2019.00125 **Background:** Equine maxillary cheek teeth infundibulae are frequently affected by developmental and acquired disorders, but the imaging, gross, and histological features of normal and abnormal infundibulae remain incompletely understood.

Objective: To perform MicroCT, gross examination, and histology on sectioned teeth and compare the imaging and anatomical findings.

Study design: Ex vivo original study.

Methods: Eight maxillary cheek teeth of different ages and with varying grades of unilateral (n = 5) or bilateral (n = 3) occlusal infundibular caries were extracted from equine heads obtained from an abattoir. The teeth were imaged by MicroCT, then transversely sectioned and grossly and histologically examined, with the imaging and gross and histological anatomical findings examined and compared.

Results: Fifteen infundibulae, including two without occlusal caries had subocclusal cemental hypoplasia or caries. One infundibulum without occlusal caries had no subocclusal cemental defects. Histologically, hypoplastic cemental areas consisted of irregularly-shaped, wide central channels, with multiple, large, cylindrical side-branches that extended peripherally to a variable extent. Cementum with extensive, wide, empty channels, and cementum with a more irregular moth-eaten appearance had dark or eroded gross appearance and a low HU on CT. Some infundibulae had cement-free areas that only contained fragments of collagen-like material, especially at their apical aspects (apical cemental hypoplasia). Carious subocclusal areas had connections with the occlusal surface and had disrupted cemental architecture, including of their central vascular channel that, along with their side branches, contained degraded food, and cemental debris.

Main Limitations: No clinical histories or accurate ages were available for these eight teeth.

1

Conclusions: Hypoplastic cemental lesions, including at central linear and apical sites, histologically contain areas with multiple wide-branched, cylindrical channels or even areas of total cement hypoplasia visible on gross sections When such cemental defects contact the occlusal surface due to normal wear, food impaction, and caries can ensue.

Keywords: equine dentistry, equine dental imaging, equine infundibular pathology, equine dental pathology, equine dental caries

INTRODUCTION

Anatomical (1, 2) and computed tomographic (CT) studies (3–6) have shown that up to 90% of equine cheek teeth infundibulae, in particular the rostral (mesial) infundibulae of the Triadan 09 position, are incompletely filled with normal cementum, that preferably should completely fill the infundibulum. These infundibular defects, initially developmental in origin, include the very common presence of a fine central cemental defect (variously termed "central vascular channel," "vascular channel," or "central linear defect") or larger areas of discolored hypoplastic cementum or even a total absence of cementum, as described (1, 2, 7) and also reported in the companion article (8).

Caries of infundibular cementum is an acquired, bacterial-acid mediated disorder that appears to preferentially affect infundibulae already affected by developmental defects that later trap food (8–10). Infundibular cemental caries can extend to the adjacent infundibular enamel and even to dentine and pulp where it can cause apical infection (without fracture development) (2, 7, 9–14). Maxillary cheek teeth can develop midline sagittal fractures that were initially termed "idiopathic cheek teeth fractures" (15) but later renamed *caries-related infundibular fractures* (12).

Dacre et al. (11) and later Suske et al. (3, 7) have described the gross and histological findings in maxillary cheek teeth infundibulae with various developmental and acquired cemental defects that predisposed to the above serious clinical disorders. Despite these studies, our knowledge of equine cheek teeth infundibulae in health and disease remains incomplete. The aim of this study was to examine the microCT characteristics of cheek teeth infundibulae with and without occlusal infundibular caries in horses of different ages and also to compare the gross, microCT and histological appearances of a range of infundibular appearances, to allow a more objective assessment of infundibular CT imaging.

MATERIALS AND METHODS

Micro Computed Tomographic (MicroCT) Imaging

The eight cheek teeth used in this study were from equine heads with unknown histories obtained from an abattoir and included Triadan 08 (n=1), 09 (n=6), 10 (n=1) from age groups <5 years (n=2); 5–10 years (n=2); 10–15 years (n=1); 15–20 years (n=2); >20 years (n=1). Occlusal caries was present in 13 of the 16 infundibulae of these teeth, as follows: grade 1 (n=10), grade 2 (n=1), and grade 3 (n=2) caries. Micro computed tomographic (MicroCT) scanning (XTreme CT,

Scanco Medical AG, Bruttisellen, Switzerland) was performed at an isotropic spatial resolution of $82\,\mu m$. Acquired images were examined using OsiriX[©] software. The attenuation of normal appearing infundibular cementum and of infundibular cemental lesions was measured in Hounsfield Units (HU) utilizing an ROI measurement tool on sagittal, two-dimensional images using OsiriX[©] software.

Gross Examination and Histological Preparation

Transverse sections of teeth, circa 5 mm thick were cut from sites selected on MicroCT images and were visually examined and photographed as described (14). Areas of hypointense or otherwise irregular cementum detected on MicroCT imaging and gross visual examination were later examined by low power microscopy allowing areas of normal and abnormal cementum to be selected for high-power microscopy and imaging. Sections were then decalcified and prepared for histology with H& E staining as described (11, 14).

RESULTS

MicroCT Findings

Fifteen of the 16 infundibulae, including two of three without occlusal caries had subocclusal cemental lesions identified on MicroCT, with only one infundibulum being completely filled with normal appearing cementum. The eight rostral (mesial) infundibulae had cemental defects including central linear defects in 7/8, that was combined with apical cemental hypoplasia in 5/7 and caries in 2/7. One rostral infundibulum had marked caries with no remaining cement. The eight caudal (distal) infundibulae had apical cemental hypoplasia in 1/8; central linear defects in 4/8 with concurrent apical cemental hypoplasia in two; caries in two and one infundibulum had no lesions.

Gross Visual Examination and Histological Findings

A transverse histological section of a grossly normal infundibulum with a "normal" central vascular channel from a control tooth (no infundibular caries or subocclusal cemental defect) is shown in **Figure 1**. An example of a histological image of a food debris-filled, central linear cemental defect (linear defect wider than a "normal" central vascular channel) as described in an accompanying article (8) but without surrounding cemental caries is shown in **Figure 2**.

Further descriptions of infundibular histology of maxillary cheek teeth with infundibular cemental hypoplasia and/or caries and corresponding MicroCT and gross images are presented in

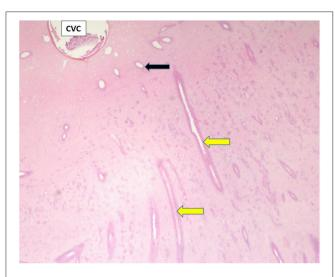

FIGURE 1 | Transverse histological section of part of a grossly normal infundibulum. A small, round central vascular channel (CVC) at top left of image contains small amounts of degraded cementum. This infundibulum is filled with relatively dense cementum containing empty, relatively small, mainly transversely oriented lateral branches from the CVC (yellow arrows) but also some more vertically, and obliquely oriented small lateral branches (black arrow). (H&E; x 40 magnification when image is 140 mm wide).

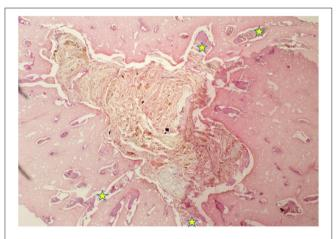

FIGURE 2 | H&E stained transverse section of a central, longitudinally-oriented, subocclusal cemental defect of a rostral infundibulum that had occlusal caries. The image highlights a triangular cemental defect (central vascular channel) tightly packed with plant material, and surrounded by histologically normal cementum, with well-defined margins, indicating that this was a developmental rather than carious cemental defect. Some food material and minimal amounts of cellular debris and cemental fragments are also present in many smoothly-outlined, horizontally oriented lateral channels (yellow stars) branching off the central defect. Under the appropriate conditions, this deeper area of the infundibulum would later have developed caries (H&E; x 40 magnification when image is 140 mm wide).

Figures 3–11. These panels of figures include MicroCT, gross, and histological images of the same teeth at different subocclusal levels for example in: **Figure 3**—(Tooth A; 30 mm subocclusally) and **Figure 4** (tooth A; 40 mm subocclusally) and **Figure 8** (tooth C; 15 mm subocclusally) and **Figure 9** (Tooth C; 30 mm subocclusally). Comparison of images of these teeth at different

levels shows the expansion of linear cemental lesions (likely in areas of developmental hypoplasia) more apically.

Subocclusal sections that appeared to have areas of almost total cemental hypoplasia on microCT with marked hypointensity had corresponding grossly recognizable defective or absent cementum at these same sites (e.g., Figures 3, 9, 10). However, other microCT images showed areas of marked cemental hypointensity that were larger than the lesions observed on gross and histological sections (Figures 4, 7, 8).

Gross examination of these 16 transverse sections showed the infundibulae to be variably filled with cementum ranging from dense, cream-colored normal cementum with just a fine central vascular channel; to tan, brown, or even black, variably porous cementum; to areas with partial (Figures 3–8, 11) or total absence of cementum, especially apically, with just fragments of connective-type tissue present in the infundibulum (Figures 9, 10).

Histological examinations showed that normal cementum had limited numbers of small side channels branching off the central vascular channel (Figures 1, 6-8). In contrast, areas of hypointense cementum contained higher numbers of much wider channels branching off the consistently present "central" vascular channel that was not always centrally positioned (Figures 2-5, 11). These lateral channels appeared to be the sites of former lateral branches of the large central blood vessel that supported cementum deposition more peripherally that were not replaced with cementum during development. Some such areas had a dense, smooth bordered central vascular channel, and side branches which, even though they often contained food material, had minimal evidence of carious destruction (Figure 2). However, if the horses had lived longer, it is likely that bacterial degradation of this cementum, i.e., caries would have occurred. Larger areas completely devoid of cementum (or plant material) were recognized both apically and centrally, sometimes containing fibrillar, collagenous-type material, possibly remnants of the enamel organ, and/or the dental follicle tissue (3) (e.g., Figures 5, 10, 11) indicative of developmental cemental hypoplastic defects.

Some areas of porous cementum, even deep within the infundibulum (Figure 2) without obvious caries, were filled with plant material that likely was the cause of much of the discolored carious cementum, but some hypoplastic areas without any occlusal connection (and thus not containing detectable food) also had strands of a basophilic collagenous-type material (Figures 6, 7). The grossly apparent, dark staining in these areas (Figures 6, 7) did not appear to be of bacterial or food origin, and was possibly due to residual porphyrin from the previous blood supply (7). Carious areas contained food material with disintegrating cementum in which there was loss of a well-defined central vascular channel and side branches (e.g., Figure 4). The most carious affected tooth (Tooth F), disintegrated during decalcification and could not be histologically examined.

MicroCT Assessment of Infundibular Contents Density

The density of rostral and caudal infundibular cementum that appeared normal on gross and CT imaging was obtained from

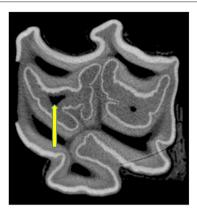

Micro CT transverse section: Rostral
Infundibulum (on left): Triangular central
vascular channel (arrow) (1.63 mm diameter)
Caudal Infundibulum: Oval central vascular
channel (0.69 mm diameter). P= 1st Pulp horn

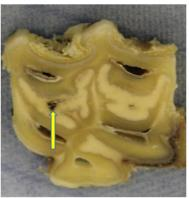

Gross transverse section: Rostral Infundibulum: Localised area of porous, discoloured cementum surrounds the triangular central linear defect (arrow). Caudal Infundibulum: Small area of tan cementum at site of a central vascular channel. P=1st Pulp horn

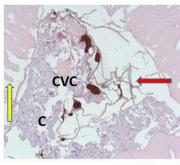

Histology of rostral infundibulum. Fragments of plant material and degraded lytic cementum (C) with fibrillar material (red arrow) lie within the central vascular channel (CVC). Many lateral vascular branches are present in cementum off the CVC (yellow arrow) H&E.

FIGURE 3 | Tooth A, 30 mm subocclusally. Transverse microCT image and gross section (both x2 magnification—editor when this image is 19.6 cm wide), and histological section (H&E, x10 magnification). The rostral (mesial) infundibulum lies on the left of the microCT and gross section images.

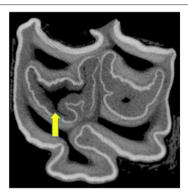

MicroCT Image: Rostral infundibulum: The area of cemental hypoplasia is enlarged at this level & branches circumferentially from the central infundibular defect into its buccal infoldings (arrow). Caudal infundibulum: Oval central linear defect

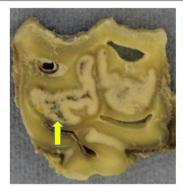

Gross transverse section. Rostral Infundibulum: non-continuous areas of discoloured cementum centrally in the infundibular cementum, extending peripherally (arrow).

Caudal Infundibulum: localised oval area of

Caudal Infundibulum: localised oval area of discoloured cementum centrally in infundibulum

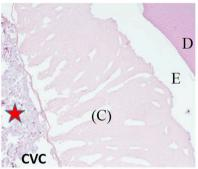

Histological image of rostro-palatal border of the rostral infundibulum. Fragments of plant material and degraded cementum (red star) lie within the central vascular channel (CVC). Many wide channels branching off the central linear defect into cementum (C) are empty, conferring a porous appearance to the cementum. (E= enamel space; D= dentine). H&E

FIGURE 4 | Tooth A, 40 mm subocclusally. Transverse microCT image and gross section (both x2 magnification—editor when image is 19.6 cm wide) and histological section (H&E, x 10 magnification). The rostral (mesial) infundibulum lies on the left of the microCT and gross section images.

six teeth at different subocclusal levels. Cemental density could not be assessed in Tooth D (**Figure 10**) that had gross cemental hypoplasia/aplasia or in a Tooth F with marked caries and no cementum.

Normal appearing cementum (n=17 sites) had a median density of 3,438 Hounsfield units (HU), (range: 2,029–3,725 HU; total range of 1,696 HU). Areas of normal appearing cementum, including an area with a cemental HU values of 3,578 (caudal infundibulum of tooth A, 30 mm subocclusally—Figure 3) and an area with a cemental HU value of 3,529 (caudal

infundibulum of tooth B, 50 mm subocclusally—**Figure 7**) were histologically noted to have small, well-defined central vascular channels and side branches such as shown in **Figures 1**, **6–8**. More occlusal cementum in six infundibulae had a median HU value of 3,601, while 22 mm more apically it had a lower value of 3,196, indicating an age-related decrease in (more apically situated) cementum.

The median density of all abnormal (aplastic/hypoplastic or carious) cementum (N = 16 sites) was 501 HU, (range: -692 to 1,343 HU; total range of 2,035 HU). Cementum with a moderate

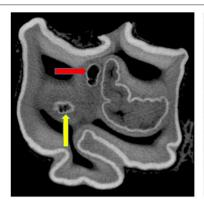

MicroCT image: Rostral Infundibulum: Only a small area of its central apex (yellow arrow) and the bucco-apical aspect of its caudal buccal infolding (red arrow) remain, with cemental hypoplasia in both.

Caudal Infundibulum: Small irregular area of cemental hypoplasia centrally and extending into the rostral buccal infolding

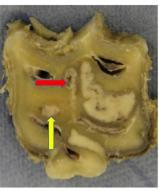

Gross transverse Section: Rostral
Infundibulum: Only its apical aspect (yellow
arrow) and a small area of discoloured
cementum lying within the caudal buccal
infolding (red arrow) are visible. Caudal
Infundibulum: An irregularly linear
(serpiginous) region of discoloured cementum
in centre of infundibulum extends into the
rostral buccal infolding

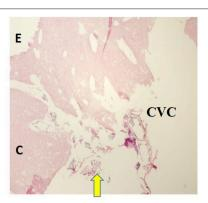

Histological image of palatal border of caudal infundibulum. Extensive, wide horizontal "channels" branch off the central vascular channel (CVC) throughout cementum (C) with some channels containing plant material more axially. Caudal Infundibulum Hypoplastic region surrounding the CVC contains a small amount of plant and cellular debris (arrow) (E= enamel space), H&E.

FIGURE 5 | Tooth A, 55 mm subocclusally. Transverse microCT image and gross section (both x2 magnification—editor when image is 19.6 cm wide) and histological section (H&E, x 10 magnification). The rostral (mesial) infundibulum lies on the left of the microCT and gross section images.

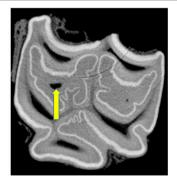

MicroCT transverse image; Rostral
Infundibulum: an oval central defect (palatobuccal diameter: 1.1 mm) is present at site of
the central vascular channel (arrow). Caudal
Infundibulum: The size of the "central"
vascular channel (actually peripherally
positioned) is within normal limits

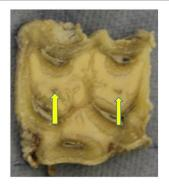

Gross transverse image; Rostral
Infundibulum: Small area of slightly
discoloured cementum present at the central
vascular channel site (arrow). Caudal
Infundibulum: Relatively large area of
discoloured cementum present at the central
vascular channel site (arrow)

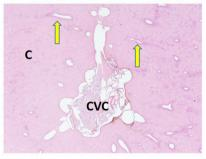

Histological image of the normal caudal infundibulum. Long, horizontal, narrow diameter, empty lateral branches (arrows) originate from the central vascular channel (CVC) that contains pale cellular debris but no plant material. (C= cementum). H&E

FIGURE 6 | Tooth B, 20 mm subocclusally. Transverse microCT image and gross section (both x2 magnification—editor when image is 19.6 cm wide) and histological section (H&E, x 9 magnification). The rostral (mesial) infundibulum lies on the left of the microCT and gross section images.

degree of cemental hypoplasia (n = 5 sites) anatomically and on microCT imaging including the caudal infundibulum of tooth C, 15 mm subocclusally (**Figure 8**) that had a HU of 1,132, whilst its rostral infundibulum with more marked hypoplasia had a HU value of 475 (**Figure 8**).

Cementum with gross hypoplasia/aplasia (n=4 sites) as shown in both infundibulae in **Figure 10** (i.e., Tooth

D 30 mm subocclusally) had a HU value of -396 for its rostral infundibulum that contained cementum of moth-eaten appearance with basophilic pockets of mineralization. Its caudal infundibulum containing just stands of collagen-like tissue had an even lower HU value of -560. At a more apical level (image not shown) this caudal infundibular cement had the least dense area recorded (-692 HU).

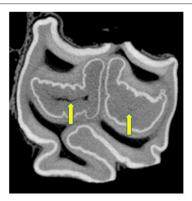

MicroCT transverse section. Rostral Infundibulum: A thin linear area of cemental hypoplasia runs sagittally in the centre of the infundibulum (arrow). Caudal infundibulum: Small, slightly hypointense cemental area (arrow) within region of the central vascular channel

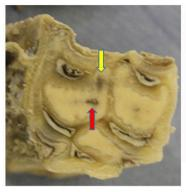

Gross transverse section. Rostral Infundibulum: Central linear area of discoloured cementum is more apparent at caudal aspect of infundibulum (red arrow). An area of discoloured cementum is also present at the caudal buccal infolding (yellow arrow). Caudal Infundibulum: Localised area of slightly discoloured cementum present centrally

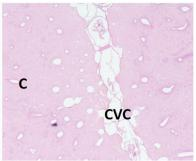

Histological image of central vascular channel (CVC) of rostral infundibulum.

Linear defect at CVC has extensive horizontal small branches extending into cementum (C). Fragments of cementum and of strands of soft tissue (but no food material) are present centrally in CVC H&E.

FIGURE 7 | Tooth B, 50 mm subocclusally. Transverse microCT image and gross section (both x2 magnification—editor when image is 19.6 cm wide) and histological section (H&E, x 10 magnification). The rostral (mesial) infundibulum lies on the left of the microCT and gross section images.

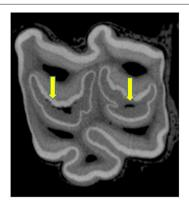

MicroCT transverse image: Rostral Infundibulum: A linear area of cemental hypoplasia lies on the buccal aspect of the central vascular channel site (arrow).

Caudal Infundibulum: A small, oval central cemental defect is present (arrow)

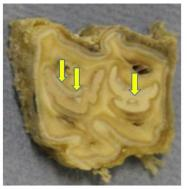

Gross transverse section. Rostral
Infundibulum: A linear area of pale
yellow/white cementum lies buccal to the
central vascular channel site (arrows).
Caudal Infundibulum: Pale yellow/white
cementum is present in the central
vascular channel site (arrow)

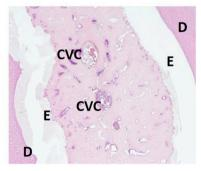

Histological image of the rostral Infundibulum and surrounding enamel and dentine. Two small central vascular channels (CVC) are filled with plant material and pale pink, cellular material with little evidence of cementum destruction; D=dentine; E= enamel space; C=cementum). H&E.

FIGURE 8 | Tooth C, 15 mm subocclusally. Transverse microCT image and gross section (both x2 magnification—editor when image is 19.6 cm wide) and histological section (H&E, x 4.5 magnification). The rostral (mesial) infundibulum lies on the left of the microCT and gross section images.

Infundibular cementum with caries and containing food material, e.g., the rostral infundibulum of tooth A 30 mm subocclusally (**Figure 3**) had a HU value of 99, whilst at

40 mm subocclusally (**Figure 4**) this infundibulum had a HU value of 22. Tooth E, 15 mm subocclusally (**Figure 11**) had less severe carious changes in its rostral infundibulum with

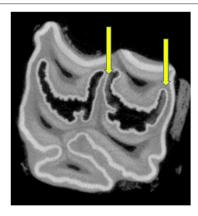

MIcroCT transverse image. Rostral Infundibulum:
Almost complete cemental hypoplasia, with miniscule
areas of residual hypointense cementum in the caudal
buccal infolding. Caudal Infundibulum: Marked central
cemental hypoplasia; some hypointense cementum
remaining in buccal infoldings (arrows). Palato-buccal
width of infundibular defect: 3.56 mm

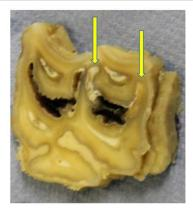

Gross transverse image. Rostral Infundibulum:
Total cemental hypoplasia, except in caudal buccal
infolding; some discolouration of the surrounding
enamel (that appeared normal on CT). Caudal
Infundibulum: Complete cemental hypoplasia of
centre of infundibulum with adjacent enamel
discoloured. Some discoloured cementum remains
in both buccal infoldings (arrows)

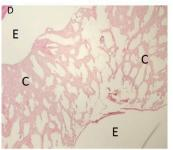

Histological image of caudal infundibular buccal infolding. Cementum (C) has a marked, irregular moth-eaten appearance, but without the presence of food (caries), dissimilar to the regular cylindrical defects present at former vasculature sites. Small basophilic cemental pockets contain a basophilic acellular material. Darker pink strands of collagenlike material present (at bottom of image) (E= enamel; D= dentine). H&E.

FIGURE 9 | Tooth C, 30 mm subocclusally. Transverse microCT image and gross section (both x2 magnification—editor when image is 19.6 cm wide) and histological section (H&E, x 10 magnification). The rostral (mesial) infundibulum lies on the left of the microCT and gross section images.

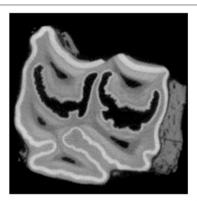

MIcroCT transverse image. Rostral Infundibulum: Complete cemental hypoplasia and slight hypointensity of surrounding enamel. Caudal Infundibulum: Complete cemental hypoplasia and some hypointensity of surrounding enamel

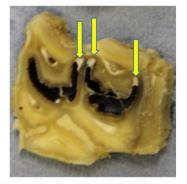

Gross transverse image. Rostral Infundibulum:
Almost complete cemental hypoplasia (except in caudal, buccal infoldings – not seen on CT-arrow) and discolouration of infundibular enamel Caudal Infundibulum: Almost complete central cemental hypoplasia (except in buccal infoldings with small areas of cementum not seen on CT-arrows). Strands of soft tissue remnants centrally and discolouration of surrounding enamel

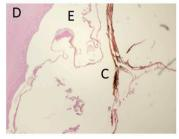

Histological Image of caudal infundibular amelocemental junction. The infundibular defect contains strands of fibrillated, degenerated material. The limited cemental remnants (C) appear to be peeling away from the amelocemental junction. No food material, i.e. no contact with occlusal surface, and thus caries is present. D= dentine, E= enamel). H&E

FIGURE 10 | Tooth D, 30 mm subocclusally. Transverse microCT image and gross section (both x2 magnification—editor when image is 19.6 cm wide) and histological section (H&E, x 10 magnification). The rostral (mesial) infundibulum lies on the left of the microCT and gross section images.

a HU value of 1,265 HU and unusually, a lower density of 717 in its *caudal* infundibulum. The tooth most severely affected with caries contained just necrotic food material in its infundibulae with no cementum available for measurement (**Figure 10**).

DISCUSSION

Micro-CT Findings

Micro-computed tomography (microCT) allowed assessment of cheek tooth anatomy in much greater detail than the

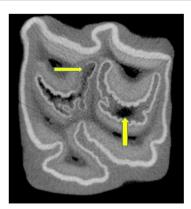

MicroCT transverse image. Rostral Infundibulum: Thin linear area of cemental hypoplasia is present on the buccal margin of this narrow infundibulum. Hypointense infundibular enamel present, especially at caudobuccal infolding (arrow). Caudal Infundibulum: Large, poorly defined central linear defect (arrow).

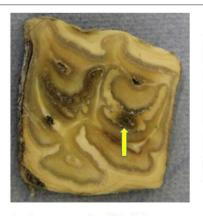

Gross transverse image. Rostral Infundibulum:
Discoloured, mottled cementum especially on
buccal margin; discolouration and loss of definition
of much of surrounding enamel that is not very
obvious on CT imaging. Caudal Infundibulum:
Discoloured cementum around the central vascular
channel with discolouration of adjacent buccal
enamel (arrow) that closely matches CT image.

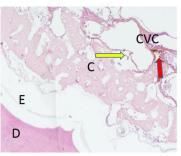

Histological image of mid-palatal margin of rostral infundibulum. Cementum (C) is peeling away (yellow arrow) and forming fibrils around the central vascular channel (CVC).Remaining cementum has basophilic stippling; a moth-eaten appearance along with some well-defined cylindrical linear defects. Small brown particles in central vascular channel (red arrow) are possibly plant fragments. H&E.

FIGURE 11 | Tooth E, 15 mm subocclusally. Transverse microCT image and gross section (both x2 magnification—editor when image is 19.6 cm wide) and histological section (H&E, x 10 magnification). The rostral (mesial) infundibulum lies on the left of the microCT and gross section images.

conventional CT imaging used to examine 200 infundibulae in a companion study (8), without the physical disruption of dental structure (including complete enamel loss by the prolonged decalcification process) that is necessary for histological examination of these large calcified structures. While a standard CT scan image volumes of 1 mm³, a microCT scanner can image sections as small as 1–5 $\mu m³$ (16). Similar types of infundibular abnormalities were identified using micro-CT and standard CT imaging of in the companion study (8). However, MicroCT images allowed more detailed evaluation of infundibular anatomy and also allowed localized measurement of infundibular tissue attenuation.

Some microCT images showed areas of marked cemental hypointensity that were larger than the lesions observe on gross and histological sections (Figures 4, 8, 9). In these infundibulae, some hypointense cemental areas that appeared to be completely devoid of cementum on MicroCT imaging were histologically found to contain very porous, likely minimally calcified cementum (Figures 4, 8, 9). However, cementum with reduced calcification would not be identified histologically, because all calcified tissues are fully removed during histological preparation. Additionally, the HU values of these hypointense areas also confirmed that they were not completely devoid of tissue, showing that CT can overestimate the size of cemental lesions.

Histological Findings

Only one of 16 infundibulae (6.25%) examined by MicroCT and grossly had no detectable cemental defects grossly or histologically (in the 7 teeth that could be examined). The remaining 15/16 infundibulae had cemental defects with some

examples outlined in Figures 3-11. All infundibulae contained an obvious central vascular channel with multiple horizontal branches extending peripherally through the cementum, including into the buccal infoldings in some infundibulae. These buccal infoldings are documented to be the first infundibular areas to be filled with cementum (3, 9) but in this study, they had cemental lesions similar to those observed in more central areas of some infundibulae. The larger central cemental defects were often irregularly shaped (Figures 2-11) but the lateral branches were typically cylindrical and tapered in a peripheral direction. These branches varied from empty to containing pale eosinophilic cellular debris, fragmented cemental debris, and/or food material. Some very hypoplastic areas had an irregular, moth-eaten appearance (Figure 9). These findings are similar to those of a recent study (7) where extensive lateral vascular branching surrounding a variably-sized central vascular channel was histologically present in all infundibular cementum sections examined.

Cemental caries was sometimes accompanied by disrupted vascular channel architecture, i.e., with carious destruction and thus irregularity of the usually well-defined cylindrical vascular site walls by caries (Figures 4, 9). Whilst some cemental defects contained some food particles (e.g., Figures 3, 4, 8) it is likely that most intra-infundibular food material was lost during decalcification and histological preparation.

Because all enamel is removed during decalcification of specimens just leaving an empty "enamel space," the enamel changes seen on microCT and gross sections (e.g., Figures 10, 11) could not be assessed histologically in these specimens. Kilic et al. (1) histologically described abnormal infundibular cemental architecture, similar to the hypoplastic cementum findings in

the current study, with up to one-third of cemental areas being composed of tortuous vascular channels, particularly in areas with gross cemental hypoplasia (1).

Some infundibulae had expansion of "normal" sized occlusal defects in an apical direction (as shown between **Figures 3**, **4** and between **Figures 8**, **9**) a feature also noticed on standard CT imaging in a companion study (8). Despite having relatively "normal" sized occlusal defects, some of these infundibulae had food penetration into the deeper attached cemental defects (e.g., **Figure 8**). Due to the prolonged mastication of horses (intermittently for up to 18 h/day) with massive masticatory occlusal pressures (of up to 2,000 Newtons) (17) it appears that even the smallest "normal" occlusal defects can have food deeply impacted within them—as also occurs with narrow, valveshaped cheek teeth diastemata (18). This finding further raises the question of what could be considered normal, in terms of dimensions of a central vascular channel.

The presence of food material, which could serve as a bacterial growth substrate, several centimeters below the occlusal surface, even in teeth with a normal sized central vascular channel defect, could allow significant caries to form prior to occlusal exposure of these deeper hypoplastic cemental areas, and early clinical detection of such subocclusal lesions may not be possible by routine dental examinations, that would just show a "normal" sized central vascular channel.

Density of Infundibular Cementum

In this study, the HU values for infundibular cementum on microCT imaging were generally higher than the reported HU values obtained by standard CT imaging. Currently, MicroCT imaging can only be performed on extracted teeth and it is also possible that the absence of alveoli and supporting bones may also have influenced infundibular cemental HU values as compared to standard CT imaging in a living horse. Using microCT, tissues of similar attenuation to water, such as soft tissue and fluids, have HU values similar to those obtained by standard (helical) CT. However, tissues with a higher mineral content (and thus with a higher attenuation than water) such as bone or mineralized dental tissues, react very differently when absorbing radiation on microCT than on a standard (helical) CT scan (20), for example, the HU of bone on microCT imaging can reach up to 7,000 HU.

For this reason, the median microCT assessed HU of normal cementum in this study (3,438 HU) was much higher than the value of 1,852 HU reported for equidae cementum using standard CT imaging (9, 19). In this study, infundibular cementum of normal appearance also had a broad HU range on microCT, i.e., from 2,029 to 3,725 HU. Such a broad HU range in bone would indicate that different types of bone (such as cancellous or cortical) were present, with a typical range of 2,000 HU between these two types of bone found on CT (20). The above wide HU range for equine infundibular cementum recorded in this study indicates that the structure of apparently normal cementum differs markedly between individual teeth. Density also differs between different levels of the infundibulae, with cementum becoming less dense more apically, i.e., the cement that is occlusally exposed in later life, but larger studies are needed to verify this finding.

Most infundibulae in this study contained extensive, lateral horizontal branches off the central vascular channel, which varied in number and size, and from being empty; filled with collagenous debris, food material, or degraded cementum; or combinations of these. It would appear that normal appearing cementum with low numbers of small lateral branches (e.g., **Figures 1, 6**) has the highest density (up to 3,725 HU) whilst cementum with more extensive and larger lateral branching is less dense (as low as 2,029 HU) as was found in deeper normal cementum (55 mm subocclusally) in **Figure 5**.

Although the central vascular channel was always visible on microCT, the lateral branches were too small to be imaged using this modality. The resolution of the microCT scanner used in the current study is stated to be $82\,\mu m$ (XTreme CT Specifications, Scanco Medical AG) which is greater than the $40.75\,\mu m$ median diameter of normal equine infundibular lateral cemental channels (1).

The minimum microCT HU value for hypoplastic/aplastic infundibular cementum in this study was -692 HU, which is relatively close to the designated attenuation of air (-1,000)HU). This can be explained by the recognized presence of some air in these very hypoplastic or aplastic areas. The maximum value for hypoplastic cementum was 1,343 HU, which is much lower than the minimum value obtained for grossly normal infundibular cementum (2,029 HU). When the density of abnormal cementum was compared with histological findings, carious cementum (containing fragments of cement and food material had a median attenuation of 408 HU. As noted the most carious tooth (tooth F) had no remaining infundibular cementum and could not be assessed, but if any cementum were present, it undoubtedly would have had even lower HU values. Overall, the severity of cemental hypoplasia and caries was seen to vary greatly. The limited numbers of observations presented here will represent a limited range of possible cemental densities.

CONCLUSION

This study showed that infundibular cemental hypoplastic and/or carious lesions appeared as hypointense lesions on MicroCT imaging with the degree of hypointensity varying with the degree of cemental developmental absence or carious loss. MicroCT appeared to overestimate the size of some lesions as compared to gross and histological examinations, due to the apparent presence of hypo-mineralized cementum in some lesions. Histologically, hypoplastic infundibular areas consisted of an often irregularly-shaped, wide central channels, with multiple, cylindrical side-branches that extended peripherally to a variable extent. Cementum with high numbers of wide empty channels or cementum of more irregular moth-eaten appearance had a low density on CT. Infundibular areas completely devoid of cementum and only containing fragments of collagen-like material and air, were sometimes present more apically and had HU values close to that of gas. Carious areas had connections with the occlusal surface with disruption of their cemental architecture and disrupted central and lateral vascular channels containing food and cemental debris.

ETHICS STATEMENT

This study was approved by the Ethical Review Committee of the Royal (Dick) School of Veterinary Studies and the Roslin Institute, The University of Edinburgh on 12th February 2012.

AUTHOR CONTRIBUTIONS

AH contributed to the study design and execution, data analysis and interpretation, and manuscript preparation. SS contributed to study design and execution and interpretation, and manuscript preparation. PD contributed

manuscript preparation.

to the study design and execution, data interpretation, and

FUNDING

This study was funded by the University of Edinburgh.

ACKNOWLEDGMENTS

The authors would like to thank Mr. Neil McIntyre and Craig Pennycook for their invaluable technical assistance and Prof. Carsten Staszyk, Justus Liebig University, Giessen for performing the MicroCT imaging.

REFERENCES

- Kilic S, Dixon PM, Kempson SA. A light microscopic and ultrastructural examination of calcified dental tissues on horses: 4. Cement and the amelocemental junction. Equine Vet J. (1997) 29:213–9. doi: 10.1111/j.2042-3306.1997.tb0 1671.x
- Fitzgibbon CM, Du Toit N, Dixon PM. Anatomical studies of maxillary cheek teeth infundibula in clinically normal horses. *Equine Vet J.* (2010) 1:37–43. doi: 10.2746/042516409X474761
- Suske A, Poschke A, Muller P, Wober S, Staszyk C. Infundibula of equine maxillary cheek teeth Part 1: develoment, blood supply and infundibular cementogenesis: Vet J. (2016) 209:57–65. doi: 10.1016/j.tvjl.2015. 07.029
- Veraa S, Voorhout G, Klein WR. Computed tomography of the upper cheek- teeth in horses with infundibular changes and apical infection. Equine Vet J. (2009) 41:872–6. doi: 10.2746/042516409X4 52143
- Windley Z, Weller R, Tremaine WH, Perkins JD. Two-dimensional and three-dimensional computer tomographic anatomy of the enamel, infundibulae and pulp of 126 equine cheek-teeth. Part 2: findings in teeth with macroscopic occlusal or computer tomographic lesions. *Equine Vet J.* (2009) 41:441–7. doi: 10.2746/042516409X3 91033
- Buhler M, Furst A, Lewis FI, Kummer M, Ohlerth S. Computed tomographic features of apical infection of equine maxillary cheek teeth: a retrospective study of 49 horses. *Equine Vet J.* (2014) 46:468–73. doi: 10.1111/evj.12174
- Suske A, Poschke A, Muller P, Wober S, Staszyk C. Infundibula of equine maxillary cheek teeth: part 2: morphological variations and pathological changes. Vet J. (2016) 209:66–73. doi: 10.1016/j.tvjl.2015.11.023
- Horbal A, Smith S, Dixon PM. A computed tomographic (CT) and pathological study of equine cheek teeth infundibulae extracted from asymptomatic horses. Part 1: characteristics and sites of infundibular lesions on CT imaging. Front Vet Sci. (2019) 6:00124. doi: 10.3389/fvets.2019. 00124
- Toit Nd, Burden FA, Kempson SA, Dixon PM. Pathological investigation of caries and occlusal pulpar exposure in donkey cheek teeth using computerised axial tomography with histological and ultrastructural examinations. Vet J. (2008) 178:387–95. doi: 10.1016/j.tvjl.2008. 09.015
- Borkent D, Dixon PM. Equine peripheral and infundibular dental caries: a review and proposals for their investigation. Equine Vet Educ. (2017) 29:621–62. doi: 10.1111/eve.12497
- Dacre I, Kempson S, Dixon PM. Pathological studies of cheek teeth apical infection in the horse: 5. Aetiopathological findings in 57 apically infected maxillary cheek teeth and histological and ultrastructural findings. Vet J. (2008) 3:352–63. doi: 10.1016/j.tvjl.2008. 09.024

- Dixon PM, Savill D, Horbyl A, Reardon RJ, Liuti T. Critical evaluation of *ex vivo* restoration of carious equine maxillary cheek teeth infundibulae following high-pressure gas and micro-particle abrasion. *Vet J.* (2014) 3:368– 74. doi: 10.1016/j.tvjl.2014.04.004
- Horbal A, Reardon RJM, Liuti T, Dixon PM. Evaluation of ex vivo restoration of carious equine maxillary cheek teeth infundibulae following debridement with dental drills and Hedstrom files. Vet J. (2017) 230:30–5. doi: 10.1016/j.tvjl.2017.11.001
- Liuti T, Smith S, Dixon PM. Radiographic, computed tomographic, gross pathological and histological findings with suspected apical infection in 32 equine maxillary cheek teeth 2012-2015. Equine Vet J. (2018) 50:41– 7. doi: 10.111/evj.12729
- 15. Dixon PM, Tremaine WH, Pickles K, Kuhns L, Hawe C, McCann J, et al. Equine dental disease part 3: equine dental disease Part 3: a long-term study of 400 cases: disorders of wear, traumatic damage and idiopathic fractures, tumours and miscellaneous disorders of the cheek teeth. Equine Vet J. (2000) 32:9–18. doi: 10.2746/0425164007776 12099
- Ritman EL. Micro-computed tomography-current status and developments. Ann Rev Biomed Eng. (2004) 6:185–208. doi: 10.1146/annurev.bioeng.6.040803.140130
- Huthmann S, Staszyk C, Jacob HG, Rohn K, Gasse H. Biomechanical evaluation of the equine masticatory action: calculation of the masticatory forces occurring on the cheek tooth battery. *J Biomech.* (2009) 67–70. doi: 10.1016/j.jbiomech.2008. 09.040
- Dixon PM, Ceen S, Barnett T, O'Leary J, Parkin TD, Barakzai SZ. A long-term study on the clinical effects of mechanical widening of cheek teeth diastemata for treatment of periodontitis in 202 horses (2008-2011). Equine Vet. J. (2013) 46, 76–80. doi: 10.1111/evj.12085
- du Toit N. An Anatomical, Pathological, and Clinical Study of Donkey Teeth. Ph.D. thesis. The University of Edinburgh (2009).
- Liu Y, Bäuerle T, Pan L, Dimitrakopoulou-Strauss A, Strauss LG, Heiss C, et al. Calibration of cone beam CT using relative attenuation ratio for quantitative assessment of bone density: a small animal study.
 Int J Comp Ass Rad Surg. (2013) 8:733–39. doi: 10.1007/s11548-012-0803-5

Conflict of Interest Statement: The authors declare that the research was conducted in the absence of any commercial or financial relationships that could be construed as a potential conflict of interest.

Copyright © 2019 Horbal, Smith and Dixon. This is an open-access article distributed under the terms of the Creative Commons Attribution License (CC BY). The use, distribution or reproduction in other forums is permitted, provided the original author(s) and the copyright owner(s) are credited and that the original publication in this journal is cited, in accordance with accepted academic practice. No use, distribution or reproduction is permitted which does not comply with these terms.