

## G OPEN ACCESS

**Citation:** Yamamoto K, Yanagawa Y, Oka S, Watanabe K (2020) Two cases of endoscopically diagnosed amebic colitis treated with paromomycin monotherapy. PLoS Negl Trop Dis 14(3): e0008013. https://doi.org/10.1371/journal. pntd.0008013

**Editor:** De'Broski R. Herbert, University of Pennsylvania, UNITED STATES

Published: March 19, 2020

**Copyright:** © 2020 Yamamoto et al. This is an open access article distributed under the terms of the Creative Commons Attribution License, which permits unrestricted use, distribution, and reproduction in any medium, provided the original author and source are credited.

**Funding:** KW recieved the Emerging/Re-emerging Infectious Diseases Project of Japan from the Japan Agency for Medical Research and Development (AMED, https://www.amed.go.jp/) under Grant Number 18k0108046 and 20fk0108138s0301 and a grant from the National Center for Global Health and Medicine (https:// www.ncgm.go.jp/) (29-2013 and 19A2016). The funders had no role in study design, data collection and analysis, decision to publish, or preparation of the manuscript.

**Competing interests:** All authors declare that there are no competing interests regarding the present report.

SYMPOSIUM

# Two cases of endoscopically diagnosed amebic colitis treated with paromomycin monotherapy

#### Kei Yamamoto<sup>1</sup>, Yasuaki Yanagawa<sup>2,3</sup>, Shinichi Oka<sup>2</sup>, Koji Watanabe<sup>2,3</sup>\*

Disease Control and Prevention Center, National Center for Global Health and Medicine, Tokyo, Japan,
AIDS Clinical Center, National Center for Global Health and Medicine, Tokyo, Japan,
Department of Parasitology, National Institute of Infectious Diseases, Tokyo, Japan

\* kwatanab@acc.ncgm.go.jp

## **Presentation of cases**

Patient 1 who was a 43-year-old male was first referred to our institute because of an allergic reaction to metronidazole with oral mucosal erosions during his sixth treatment for amebic colitis. He had a history of 5 recurrent episodes of amebic colitis (last treatment was 3 years earlier, using metronidazole followed by paromomycin) (S1 Table). Besides oral mucosal erosions, he complained of soft or loose stools 2 to 3 times daily without abdominal pain or fever. Although we proposed admission for close observation during his treatment, he selected outpatient treatment at a nearby hospital. Three months later, the patient returned to our hospital because his wife was also diagnosed with Entamoeba histolytica infection. The couple operated a Japanese inn in a suburban area of Tokyo. They had no travel history to developing countries within the past 10 years. He denied extramarital sexual intercourse and oral-anal sexual contact. He did not have any past histories, except for recurrent amebiasis. There were no reported outbreaks of gastrointestinal diseases for over 10 years in the couple's residential area. Results of a blood examination showed no particular abnormalities (Table 1). Although a direct microscopic examination was negative for any protozoa, the patient's stool tested positive for *E. histolytica* with polymerase chain reaction (PCR). Total colonoscopy showed white-coated ulcerative lesions at the cecum (Fig 1A). In a pathological examination, Entamoeba was identified on the surface mucosa in a biopsy sample (S1 Fig). We treated the patient with a lumen-active agent (paromomycin monotherapy) because (1) he had a past history of acute oral mucosal lesions owing to metronidazole, (2) tinidazole is not approved to treat amebiasis in Japan, and (3) his symptoms of *E. histolytica* were mild. Negative PCR results for *E. histolytica* were confirmed in stool samples taken at 1, 2, and 4 months after treatment. Follow-up colonoscopy showed that lesions of the cecum were completely resolved (Fig 1C).

Patient 2 was a 43-year-old female and the wife of patient 1. She was referred to our institute because of *Entamoeba* infection as confirmed on microscopic examination of a stool sample. One month before diagnosis, she had a positive fecal occult blood test result in an advanced health check. Dysentery, abdominal pain, and fever were not documented at referral. She denied extramarital sexual intercourse. She had a high anti–*E. histolytica* antibody titer (1:800). Direct microscopy of stool samples showed the cystic form of *Entamoeba*. *E. histolytica* was confirmed using PCR (Table 1). Total colonoscopy showed multiple, white-coated, ulcerative lesions from the cecum to the sigmoid colon (Fig 1B). The patient was treated with paromomycin monotherapy because her symptoms were mild, and she wished to avoid the

	Patient 1	Patient 2
Blood tests		
White blood cell count (per µL)	5,830	6,050
Eosinophils (per μL)	140	563
C-reactive protein (mg per dL)	0.02	0.02
Antibody titer against E. histolytica, immunofluorescence assay	Negative	Positive (1:800)
Stool testing		
Fecal occult blood, immunoassay	Positive	Positive
Microscopy	Negative	Cystic form of Entamoeba
Antigen detection <sup>a</sup>	Negative	Negative
PCR for <i>E. histolytica</i> (tRNA STR genotype)	Positive (genotype J8) <sup>b</sup>	Positive (genotype J13) <sup>b</sup>
Endoscopic findings		
Multiple or sporadic	Sporadic	Multiple
Distribution	Cecum	Cecum ascending colon, transverse colon descending colon, sigmoid colon
Pathological findings	Entamoeba	Negative

#### Table 1. Laboratory and endoscopic findings in the 2 cases.

<sup>a</sup>Tests were performed using frozen stocked samples by E. HISTOLYTICA QUIK CHEK (Techlab, Inc., Blacksburg VA, USA).

<sup>b</sup>Sequences of each STR genotypes are shown in <u>S2 Fig</u>.

PCR, polymerase chain reaction; STR, short tandem repeat; tRNA, transfer RNA

https://doi.org/10.1371/journal.pntd.0008013.t001

potential adverse events of metronidazole experienced by her husband. PCR for *E. histolytica* in stool samples collected at 1, 2, and 4 months after treatment were negative. Follow-up colonoscopy showed that all lesions had completely resolved (Fig 1D).

We informed both patients about risk behavior for acquiring *E. histolytica*, such as oralanal sexual contact or food and waterborne infections in poor sanitary settings. More than 2 years after treatment, neither patient has experienced recurrence of invasive *E. histolytica* infection.

#### Discussion

#### Epidemiology of sexually transmitted E. histolytica infection

Amebiasis is transmitted by oral ingestion of the transmissible cystic form of *E. histolytica* in human stool. This transmission occurs by ingestion of fecally contaminated food and water, mainly in developing countries. The pathogen can also be transmitted directly from human to human, with clustering of *E. histolytica* strains due to sexual contact. [1, 2] Over the past 2 decades, amebic infection has been increasingly reported as a sexually transmitted infection (STI) in developed countries of East Asia and in Australia. [3] *E. histolytica* has also been recently recognized as a comorbidity among HIV-infected men or as a domestic STI in developed European countries. [4, 5] Neither of our 2 patients had a history of travel to a developing country in their lifetime. Additionally, we performed genotyping of 6 short tandem repeat (STR) loci in transfer RNA lesions of *E. histolytica* in stool samples from both patients. [6] Interestingly, the STR genotypes were identical to previously reported genotypes of Japanese origin (S2 Fig; J8 in patient 1 and J13 in patient 2). Therefore, we could not identify the transmission route of the patients' infection. Additionally, because samples were not available at referral, we did not know the reason (reinfection, treatment failure by poor

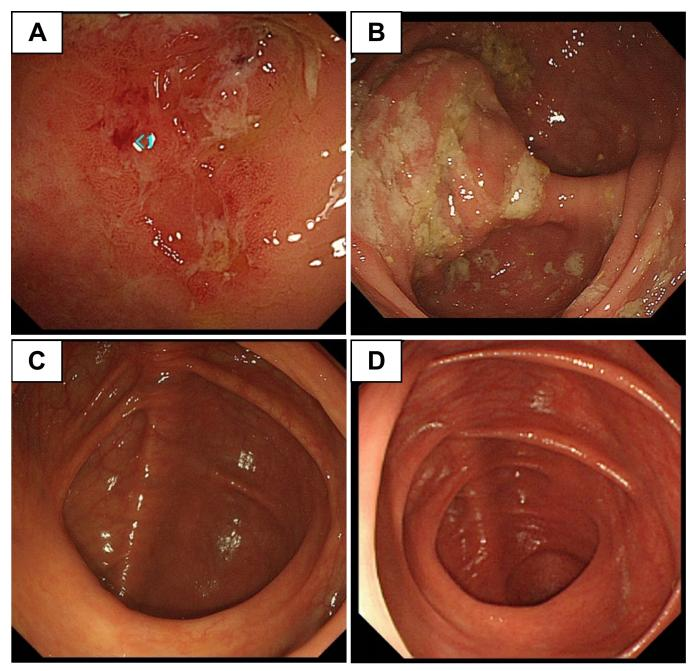

**Fig 1. Macroscopic findings during colonoscopy.** (A) Sporadic ulcerative lesions with edema were identified in the cecum of patient 1 before treatment. (B) Multiple ulcerative lesions with white moss were identified in patient 2 at the cecum before treatment. After completion of paromomycin monotherapy, all lesions were completely healed in (C) patient 1 and (D) patient 2.

https://doi.org/10.1371/journal.pntd.0008013.g001

adherence, or drug resistance) why patient 1 repeatedly developed *E. histolytica* infection before referral.

#### Treatment for endoscopically diagnosed amebic colitis

Noninvasive infections (described as asymptomatic intestinal colonization [7]) can be treated using a lumen-active agent, such as paromomycin [8], without a tissue-active agent. Tissue-

active agents, such as metronidazole, should be administered before a lumen-active agent for invasive intestinal diseases (amebic colitis). However, in clinical settings similar to the 2 present patients, the difference between intestinal colonization and invasive colitis is often uncertain. [9-12] Our patients had minimal symptoms but showed macroscopically visible intestinal ulcers upon colonoscopy and microscopically identified inflammation caused by E. histolytica in biopsy samples. This difference is presumably because disease severity (colonization or colitis) in amebiasis is not currently determined using pathophysiological criteria but is based on patients' symptoms. Furthermore, colonoscopy is not routinely recommended for asymptomatic cyst passers who may have ulcerative lesions in their large intestine, such as patient 2 (cystic form of Entamoeba in the stool and visible ulcers identified by colonoscopy). However, these cases are commonly treated by a lumen-active agent without a tissue-active agent. [7] These results raise the unresolved issue that monotherapy by a lumen-active agent can be inadequate treatment for asymptomatically infected patients with E. histolytica who are diagnosed by stool tests, such as microscopy or PCR. Additionally, as warranted in our cases, extra-intestinal lesions, such as liver abscess, should be ruled out before determining their treatment for all asymptomatically infected cases. However, imaging studies before treatment with a lumen-active agent are currently not recommended for these cases. [7] At a minimum, close follow-up is required when a tissue-active agent is not administered prior to a lumenactive agent. Additionally, nitroimidazole agents, especially metronidazole, often show toxicity in patients, such as drug hypersensitivity, neurological disorders, and sometimes Stevens-Johnson syndrome. [13, 14] Another problem in the clinical settings is that there are no available alternative regimens for invasive diseases for patients who are unable to tolerate a nitroimidazole agent. In our cases, we did not use tissue-active agents before paromomycin because of concern about adverse effects. Both patients achieved complete healing of ulcerative lesions after paromomycin monotherapy (Fig 1C and 1D). A study from Japan reported that 11 of 143 cases of amebiasis were treated with paromomycin monotherapy, although symptoms and outcomes of the treatment were unclear from the report. [15] Additionally, older reports published before the era of PCR differentiation of E. histolytica from nonpathogenic Entamoeba described the effectiveness of a single dose or 5 days of paromomycin, even for symptomatic amebic colitis, [16, 17] However, 6.3% to 44.0% of the cases experienced recurrence within 10 weeks of follow-up. Tissue-active agents are generally used for initial treatment, according to recent case reports of endoscopically diagnosed, asymptomatic amebic colitis. [9, 18] Furthermore, paromomycin is not systemically absorbed, and 100% is excreted in an unchanged form from stool. Taken together, these results suggest that the best treatment regimen for endoscopically diagnosed asymptomatic ulcers in the large intestine due to E. histolytica remains undetermined. Paromomycin monotherapy, which might be considered only for patients who are intolerant to nitroimidazole after excluding extraintestinal involvement, will not adequately treat all cases of intestinal amebiasis. Further investigations are required to determine appropriate treatment for asymptomatically infected patients with E. histolytica who are diagnosed via colonoscopy or stool tests.

#### Conclusion

Successful treatment with paromomycin monotherapy due to metronidazole intolerance was microbiologically and endoscopically confirmed in 2 patients with mild symptoms of *E. histo-lytica* infection and visible colonic ulcers. This finding suggests that this treatment is an option for amebic ulcers in the setting of metronidazole intolerance if there is no evidence of intestinal and extraintestinal invasive diseases. Additionally, a future proof-of-concept study is required for the appropriate treatment choice for asymptomatically infected individuals.

#### Key learning points

- *E. histolytica* infection is a common STI in Japan, and it is a comorbidity among HIVinfected men or as a domestic STI in developed European countries.
- *E. histolytica* can cause endoscopically visible ulcers in the large intestine, even if the patient does not have any abdominal symptoms.
- Appropriate treatment for such cases (asymptomatic or mildly symptomatic patients with endoscopically visible colonic ulcers) is still undetermined.

#### **Consent for publication**

Written informed consent was obtained from the patients for publication of details of the clinical courses.

### **Supporting information**

**S1 Table. Past treatment history of amebic colitis in patient 1.** (DOCX)

**S1** Fig. Histopathological findings of endoscopically diagnosed amebic colitis in patient 1. (PPTX)

S2 Fig. Schematic representation of STR types of each loci based on the nucleotide sequence of *E. histolytica* isolates from the present 2 cases. (PPTX)

#### Acknowledgments

We thank Dr. Kumiko Nakada-Tsukui (Department of Parasitic Diseases, National Institute of Infectious Diseases, Tokyo, Japan) for technical support with laboratory diagnosis and genotyping of *E. histolytica*, Dr. Eiko Okubo (Department of Gastroenterology, National Center for Global Health and Medicine, Tokyo, Japan) for supplying clinical images of patients' colonoscopies, and all staff of the National Center for Global Health and Medicine for completion of the patients' treatment. We also thank Analisa Avila, ELS, of Edanz Group (www. edanzediting.com/ac) for editing a draft of this manuscript.

#### References

- Salit IE, Khairnar K, Gough K, Pillai DR. A possible cluster of sexually transmitted Entamoeba histolytica: genetic analysis of a highly virulent strain. Clin Infect Dis. 2009; 49(3): 346–53. https://doi.org/10. 1086/600298 PMID: 19580413
- Escola-Verge L, Arando M, Vall M, Rovira R, Espasa M, Sulleiro E, et al. Outbreak of intestinal amoebiasis among men who have sex with men, Barcelona (Spain), October 2016 and January 2017. Euro Surveill. 2017; 22(30). pii: 30581. https://doi.org/10.2807/1560-7917.ES.2017.22.30.30581 PMID: 28797327
- Hung CC, Chang SY, Ji DD. Entamoeba histolytica infection in men who have sex with men. Lancet Infect Dis. 2012; 12(9): 729–36. https://doi.org/10.1016/S1473-3099(12)70147-0 PMID: 22917103
- Timsit BL, Deroux A, Lugosi M, Colombe B, Bouillet L. [Amoebosis: May sexual transmission be an underestimated way of contamination?]. Rev Med Interne. 2018; 39(7): 586–8. https://doi.org/10.1016/ j.revmed.2018.04.004 PMID: 29703611

- Roure S, Valerio L, Soldevila L, Salvador F, Fernandez-Rivas G, Sulleiro E, et al. Approach to amoebic colitis: Epidemiological, clinical and diagnostic considerations in a non-endemic context (Barcelona, 2007–2017). PLoS ONE. 2019; 14(2): e0212791. https://doi.org/10.1371/journal.pone.0212791 PMID: 30789955
- 6. Watanabe K, Gatanaga H, Escueta-de Cadiz A, Tanuma J, Nozaki T, Oka S. Amebiasis in HIV-1infected Japanese men: clinical features and response to therapy. PLoS Negl Trop Dis. 2011; 5(9): e1318. https://doi.org/10.1371/journal.pntd.0001318 PMID: 21931875
- Petri WA Jr., Haque R, 2015. Entamoeba species, Including Amebic Colitis and Liver Abscess. In: Bennett JE, Dolin R, and Blaser MJ(ed): Mandell, Douglas, and Bennett's principles and practice of infectious diseases, 8th edition. Philadelphia, PA: Elsevier/Saunders, 3047–3058. 2015.
- Blessmann J, Tannich E. Treatment of asymptomatic intestinal Entamoeba histolytica infection. N Engl J Med. 2002; 347:1384. https://doi.org/10.1056/NEJM200210243471722 PMID: 12397207
- Watanabe K, Nagata N, Sekine K, Watanabe K, Igari T, Tanuma J, et al. Asymptomatic Intestinal Amebiasis in Japanese HIV-1-Infected Individuals. Am J Trop Med Hyg. 2014; 91(4):816–20. https://doi.org/ 10.4269/ajtmh.14-0278 PMID: 25048374
- Okamoto M, Kawabe T, Ohata K, Togo G, Hada T, Katamoto T, et al. Amebic colitis in asymptomatic subjects with positive fecal occult blood test results: clinical features different from symptomatic cases. Am J Trop Med Hyg. 2005; 73(5): 934–5. PMID: 16282306
- Ishikane M, Arima Y, Kanayama A, Takahashi T, Yamagishi T, Yahata Y, et al. Epidemiology of Domestically Acquired Amebiasis in Japan, 2000–2013. Am J Trop Med Hyg. 2016; 94(5): 1008–14. <a href="https://doi.org/10.4269/ajtmh.15-0560">https://doi.org/10.4269/ajtmh.15-0560</a> PMID: 26976888
- 12. Spinzi G, Pugliese D, Filippi E. An Unexpected Cause of Chronic Diarrhea. *Gastroenterology* 2016; 150 (1): e5–6. https://doi.org/10.1053/j.gastro.2015.05.054 PMID: 26627328
- Johnson M. Metronidazole: An overview. Hooper DC ed. UpToDate. Waltham, MA: UpToDate Inc. https://www.uptodate.com. [cited 2019 Oct 1].
- Mazumdar G, Shome K. Stevens–Johnson syndrome following use of metronidazole in a dental patient. Indian J Pharmacol. 2014; 46(1): 121–122. <u>https://doi.org/10.4103/0253-7613.125193</u> PMID: 24550598
- Kikuchi T, Koga M, Shimizu S, Miura T, Maruyama H, Kimura M. Efficacy and safety of paromomycin for treating amebiasis in Japan. Parasitol Int. 2013; 62:497–501. https://doi.org/10.1016/j.parint.2013. 07.004 PMID: 23850836
- Chavarria AP, Hunter GW 3rd, Redmond DL, Lizono C, Loria AR. Single Dose of Paromomycin (Humatin) against Intestinal Amebiasis. Mil Med. 1964; 129: 947–51. PMID: 14216730
- Carter CH, Bayles A, Thompson PE. Effects of paromomycin sulfate in man against Entamoeba histolytica and other intestinal protozoa. Am J Trop Med Hyg. 1962; 11: 448–51. <u>https://doi.org/10.4269/ajtmh.</u> 1962.11.448 PMID: 13876942
- Wu N, Freiman JS. Caecal ulceration in an asymptomatic man. Gut. 2017; 66(5): 886. https://doi.org/ 10.1136/gutjnl-2016-312811 PMID: 27654584