

Apnoeic oxygenation using transnasal humidified rapid-insufflation ventilatory exchange during rigid bronchoscopy: a report of four cases Journal of International Medical Research 50(1) 1–7 © The Author(s) 2022 Article reuse guidelines: sagepub.com/journals-permissions DOI: 10.1177/03000605211068309 journals.sagepub.com/home/imr



Jaewoong Jung[®], Juhui Park, Misoon Lee [®] and Yang-Hoon Chung[®]

Abstract

General anaesthesia with a muscle relaxant is usually performed for rigid bronchoscopy (RB), but ventilation is challenging due to large amounts of leakage. OptiflowTM supplies 100% humidified, warmed oxygen at a rate of up to 70 l/min and this high flow rate may overcome the leakage problem. This case report describes four patients that were scheduled for RB. The lung lesions were all located below the carina, so a bronchial tube was inserted under general anaesthesia. Once a large amount of leakage was confirmed by manual ventilation, OptiflowTM was connected to the bronchial tube (flow rate, 70 l/min). All of the ports of the bronchoscopy were left open to prevent the risk of outlet obstruction. Oxygenation was well maintained with stable vital signs throughout the procedures, which took up to 34 min without airway intervention. There were no occurrences of cardiac arrhythmia or changes in the electrocardiograms. Respiratory acidosis recovered after emergence, which was confirmed by arterial blood gas analysis in all cases. Apnoeic oxygenation using OptiflowTM was applied successfully during RB. Applying OptiflowTM could make cases of difficult ventilation during RB much easier for the anaesthetist. Larger studies need to demonstrate the efficacy and safety of this technique.

Department of Anaesthesiology and Pain Medicine, Soonchunhyang University Bucheon Hospital, Soonchunhyang University College of Medicine, Bucheon, Republic of Korea

Corresponding author:

Yang-Hoon Chung, Department of Anaesthesiology and Pain Medicine, Soonchunhyang University Bucheon Hospital, Soonchunhyang University College of Medicine, 170 Jomaru-ro, Bucheon-si, Gyoenggi-do, 14584, Republic of Korea.

Email: drcyh79@schmc.ac.kr

Creative Commons Non Commercial CC BY-NC: This article is distributed under the terms of the Creative Commons Attribution-NonCommercial 4.0 License (https://creativecommons.org/licenses/by-nc/4.0/) which permits non-commercial use, reproduction and distribution of the work without further permission provided the original work is attributed as specified on the SAGE and Open Access pages (https://us.sagepub.com/en-us/nam/open-access-at-sage).

Keywords

Airflow, respiratory, apnoea, hypercapnia, quality improvement, case reports

Date received: 18 August 2021; accepted: 3 December 2021

Introduction

Rigid bronchoscopy (RB) is more invasive and stimulatory than flexible bronchoscopy and requires deep sedation or general anaesthesia.^{1,2} In therapeutic interventions, RB is usually performed under general anaesthesia using a muscle relaxant.^{1,3} There are two types of tubes used for RB; bronchial and tracheal tubes. Bronchial tubes are longer and thinner than tracheal tubes and have multiple fenestrations for ventilation of the non-intubated lung (Figure 1). These fenestrations in addition to the uncuffed, thin tube make a large amount of leakage inevitable. Thus, it is more difficult to maintain ventilation with а bronchial than а tracheal tube. Furthermore, because of the open airway system shared with the bronchoscopist, ventilation during RB is more challenging.

OptiflowTM (Fisher & Paykel Healthcare, Auckland, New Zealand), a commercial transnasal humidified rapid insufflation ventilatory exchange (THRIVE) device that supplies 100% humidified, warmed oxygen at a rate of up to 701/min, has been used during the perioperative period.⁴ OptiflowTM could overcome the problem of leakage through high flow and enable apnoeic oxygenation during RB. When accompanied by a deep understanding of the physiological basis and complications of apnoeic oxygenation, OptiflowTM could be a viable alternative ventilatory strategy during RB. This case report describes four patients in whom apnoeic oxygenation using OptiflowTM was applied successfully during scheduled RB.

Case reports

Case 1

In December 2020, a 61-year-old female with diabetes mellitus was diagnosed with necrotizing aspergilloma in the left upper lobe of the lung and scheduled for bronchoscopic removal of the obstructing endobronchial lesion in the Department of Anaesthesiology and Pain Medicine, Soonchunhyang University Bucheon Hospital, Soonchunhyang University

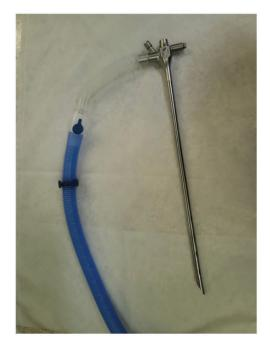

Figure I. The heated tube of the OptiflowTM was connected to the bronchial tube. The colour version of this figure is available at: http://imr.sage pub.com.

College of Medicine, Bucheon, Republic of Korea. Total intravenous anaesthesia (TIVA) was induced using propofol and remifentanil, and intubation was performed with an endotracheal tube. The surgeon inserted the bronchial tube using the 'intuthe endotracheal tube' bation over method.⁵ Because a large amount of leakage had prevented adequate ventilation through manual ventilation, OptiflowTM was connected to the bronchial tube and oxygen was supplied at a rate of 701/min. In such a high flow, if leakage is not confirmed, excessive volume and pressure could lead to catastrophic complications, so all of the ports of the bronchoscopy were left unsealed and open (Figure 2). The oxygen supply was maintained for 17 min until the end of the procedure and peripheral oxygen saturation (SpO₂) was maintained at 100% with stable vital signs. After the surgeon replaced the RB with an endotracheal tube, the patient was administered 200 mg sugammadex and awakened. The first end-tidal carbon dioxide (EtCO₂) was 78 mmHg and an arterial blood gas analysis (aBGA) results 30 min after emergence were within the normal ranges (pH, 7.367; PaO₂, 100 mmHg; PaCO₂, 43 mmHg; bicarbonate, 24.3 mmol/l).

Case 2

In December 2020, a 91-year-old male patient with hypertension and diabetes mellitus was scheduled for removal of a foreign body in the left main bronchus via RB due to failed flexible bronchoscopy in the Department of Anaesthesiology and Pain Medicine. Soonchunhyang University Bucheon Hospital, Soonchunhyang University College of Medicine, Bucheon, Republic of Korea. Anaesthesia was induced with TIVA. After muscle relaxation, the surgeon inserted a rigid bronchial tube via the 'laryngoscope method'⁵ and a large amount of leakage was confirmed by

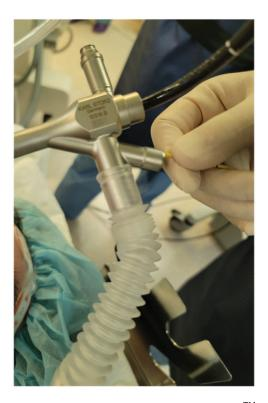

Figure 2. Apnoeic oxygenation using OptiflowTM. The high flow of OptiflowTM can overcome a large amount of leakage. All of the ports of the bron-choscopy were left unsealed and open to confirm the leakage and prevent the risk of outlet obstruction. The colour version of this figure is available at: http://imr.sagepub.com.

manual ventilation. OptiflowTM was connected to the bronchial tube and the oxygen flow was maintained at 701/min during the procedure without using the sealing cap. Total procedure time was 22 min without any airway intervention and vital signs were stable without desaturation or electrocardiogram (ECG) changes. The patient recovered from anaesthesia without any adverse events. An aBGA performed in the post-anaesthesia care unit (PACU) revealed values within the normal ranges (pH, 7.44; PaO₂, 120 mmHg; PaCO₂, 40 mmHg; bicarbonate, 27.2 mmol/l).

Case 3

In January 2021, a 38-year-old female patient that takes levothyroxine because of Hashimoto's thyroiditis was scheduled for a bronchoscopic biopsy due to diffuse interstitial lung disease in both lower lobes in the Department of Anaesthesiology and Pain Medicine, Soonchunhyang University Bucheon Hospital, Soonchunhyang University College of Medicine, Bucheon, Republic of Korea. The initial SpO₂ was 95%, and a rigid bronchial tube was inserted using the 'intubation over endotracheal tube' method after inducing anaesthesia. After checking the large amount of leakage with manual ventilation, oxygen was supplied at a rate of 701/min using OptiflowTM. The SpO₂ decreased to 93% but was maintained above 91% during the entire procedure without any ECG changes. Total procedure time was 34 min without airway intervention and an aBGA performed at the end of the procedure showed severe respiratory acidosis (pH, 6.97; PaO₂, 79 mmHg; PaCO2, 132 mmHg; bicarbonate, 27.2 mmol/l). A supraglottic airway device was inserted after removing the rigid bronchial tube and the first EtCO₂ was 70 mmHg. After emergence, an aBGA performed in the PACU revealed values in the normal ranges (pH, 7.38; PaO₂, 138 mmHg; PaCO₂, 39 mmHg; bicarbonate, 23.1 mmol/l).

Case 4

In February 2021, a 53-year-old male patient with asthma was scheduled for RB and endoscopic excision of an obstructing lesion in the right intermedius bronchus in the Department of Anaesthesiology and Pain Medicine, Soonchunhyang University Bucheon Hospital, Soonchunhyang University College of Medicine, Bucheon, Republic of Korea. He did not complain of dyspnoea and the initial SpO₂

was 98%. After arterial cannulation, a baseline aBGA was performed. Preoxygenation was performed with 201/min of oxygen using OptiflowTM for 3 min, with his mouth closed. After anaesthesia induction using propofol and remifentanil, a bronchial tube was inserted into the bronchus and leakage was confirmed by manual ventilation. Oxygen was supplied at a rate of 701/min using OptiflowTM and the SpO₂ was well maintained at 100%. After 5 min after intervention, laser ablation was planned to dissect the lesion. For lowering the inspired fraction of oxygen (FiO₂), the OptiflowTM was stopped and manual ventilation was started with FiO₂ of 0.3 and flow rate of 101/min. A large amount of leakage prevented adequate manual ventilation and the SpO₂ decreased to 96%. Laser ablation was ended after 3 min (10 min after intervention). OptiflowTM was resupplied at a rate of 701/min and the SpO2 immediately recovered to 100%. The procedure was terminated after 5 min without airway intervention (15 min after intervention). An aBGA performed in the PACU was within the normal range (Table 1).

These case studies were approved Institutional the Review Board by of Soonchunhyang University College of Medicine (IRB No. 2021-02-013) and the requirement for informed consent was waived because all data were obtained by retrospective chart review. The reporting of this study conforms with CARE guidelines.⁶ All patients were informed about the anaesthesia method that they would receive before the surgery.

Discussion

An inappropriate ventilatory strategy during RB can lead to fatal complications, such as hypoxaemia, hypercapnia and hypotension, which extends the procedure time. A leakage is inevitable during RB, particularly when using a bronchial tube,

5

Time	aBGA			
	PН	PaO ₂ (mmHg)	PaCO ₂ (mmHg)	HCO ³ (mmol/l)
Baseline	7.50	88	39	30.4
After preoxygenation	7.56	265	32	28.7
5 min after Optiflow [™] was applied	7.22	216	76	31.1
5 min after Optiflow [™] was re-applied	7.07	371	108	31.3
At PACU	7.44	203	38	25.8

Table 1. Arterial blood gas analysis (aBGA) over time in a 53-year-old male patient (case 4) with asthma that was scheduled for rigid bronchoscopy and endoscopic excision of an obstructing lesion in the right intermedius bronchus.

PACU, post-anaesthesia care unit.

so adequate ventilation can be difficult. Apnoeic oxygenation using OptiflowTM was successfully used in four patients scheduled for RB, where the entire procedure time was 17–34 min. The bronchial tube acted as a conduit for direct delivery of oxygen and the large amount of leakage was overcome by using a high flow rate of 70 l/min.

OptiflowTM produces oxygenation via 'aventilatory mass flow'.⁷ A previous report stated that apnoea was maintained for up to 65 min during upper airway surgery.⁸ Airway patency should be secured to ensure a high oxygen flow rate to the alveoli. Several studies have reported that pharyngeal catheters deliver oxygen more effectively to alveoli by reducing the distance from the oxygen outlet to the pharyngeal inlet.⁹⁻¹¹ A bronchial tube is inserted through the trachea into the bronchus, so that direct delivery of oxygen to the alveoli is possible. An open airway system produces a large amount of leakage, but this can be overcome by using a 701/min oxygen flow rate. Since the amount of leakage was unpredictable, as high as possible flow rate was applied in these current four cases.

However, if no leakage is present, catastrophic complications may occur, such as barotrauma and volutrauma generated by the high oxygen flow rate. This is why leakage was confirmed by manual ventilation in

before the current cases applying OptiflowTM. In addition, all of the ports of the bronchoscopy were left open to confirm the leakage and prevent the risk of outlet obstruction, which allowed the sound of leakage to be heard while applying OptiflowTM. Since all procedures were performed using flexible bronchoscopy through rigid bronchoscopy, the risk of outlet obstruction could also be excluded by watching the video displayed on the monitor. In the PACU, postoperative chest X-ray was performed to check for problems such as pneumothorax.

Jet ventilation is commonly used during \mathbf{RB}^{1} because it enables adequate ventilation and provides access to the airway.¹² However, jet ventilation requires special equipment and familiarity with this technique. A motionless operative field is also considered beneficial for high-frequency jet ventilation,¹ but this can be achieved via apnoeic oxygenation using OptiflowTM. Apnoeic oxygenation using OptiflowTM makes the anaesthetist operate in a handsfree manner, so they can focus on other anaesthesia aside from aspects of ventilation.

Apnoeic oxygenation carries a risk of hypercapnia; this can be also caused by the OptiflowTM device, although the rate is lower compared with conventional apnoea.⁸ The high flow of oxygen can flush out the expired CO_2 , thereby reducing the CO_2 accumulation.¹³ Because EtCO₂ cannot be monitored during apnoea, serial aBGA or transcutaneous capnography should be used to monitor CO_2 . This was a limitation in this current case series. Because there is the risk of acidosis and cardiac arrhythmia, the ECG should be monitored more carefully. In these current cases, acute respiratory acidosis disappeared after the end of anaesthesia, as confirmed by aBGA after emergence. However, further studies on the rate of increased CO_2 are required when direct delivery of oxygen to the alveoli is applied.

Several precautionary measures are applying OptiflowTM required before during RB. First, leakage should be confirmed. A high oxygen flow can itself cause catastrophic complications. Therefore, for safety reasons, it is necessary to continuously check for leakage. Secondly, OptiflowTM cannot be used in procedures with a risk of airway fire, such as laser ablation. In these procedures, another type of THRIVE device that allows adjustment of FiO2 or another ventilatory strategy should be employed. Thirdly, the anaesthetist should consider alternative ventilatory strategies and the equipment must be prepared meticulously. It is also important to consider the basal lung function of the patient, extension of the lesion and type of intervention. Finally, monitoring the level of CO₂ should be undertaken throughout entire procedure.

In conclusion, skilled anaesthetists are required for successful ventilation during RB. If the anaesthetist applies the Optiflow[®] device properly, it may be a good ventilatory option during RB. OptiflowTM may overcome a large amount of leakage and allow the anaesthetist to ventilate more easily without airway intervention in a setting of the shared airway. In addition, it should be kept in mind that meticulous attention is needed for possible complications that may occur due to apnoeic oxygenation using the high flow of oxygen. As these current findings are based on four cases, it would be improper to recommend this technique until further larger efficacy and safety studies have been published.

Author contributions

Jaewoong Jung helped with the study conception, protocol design, administered the anaesthesia and wrote/revised the manuscript. Misoon Lee helped with the protocol design and collected the data. Juhui Park helped with conducting the study and collected the data. Yang-Hoon Chung helped with the study conception, protocol design and revised the manuscript. All authors provided approval for the final version of the manuscript.

Acknowledgements

We would like to thank the nurses in the PACU at Soonchunhyang University Bucheon Hospital for their help.

Declaration of conflicting interest

The authors declare that there are no conflicts of interest.

Funding

The authors disclosed receipt of the following financial support for the research, authorship, and publication of this article: This work was supported by the Soonchunhyang University Research Fund.

ORCID iDs

Jaewoong Jung D https://orcid.org/0000-0003-0624-1713 Misoon Lee D https://orcid.org/0000-0001-7470-0921 Yang-Hoon Chung D https://orcid.org/0000-0002-9823-9030

References

1. Pathak V, Welsby I, Mahmood K, et al. Ventilation and anesthetic approaches for rigid bronchoscopy. *Ann Am Thorac Soc* 2014; 11: 628–634.

- Pawlowski J. Anesthetic considerations for interventional pulmonary procedures. *Curr Opin Anaesthesiol* 2013; 26: 6–12.
- Murgu S, Laxmanan B, Stoy S, et al. Evaluation of Safety and Short-term Outcomes of Therapeutic Rigid Bronchoscopy Using Total Intravenous Anesthesia and Spontaneous Assisted Ventilation. *Respiration* 2020; 99: 239–247.
- Kim HJ and Asai T. High-flow nasal oxygenation for anesthetic management. *Korean J Anesthesiol* 2019; 72: 527–547.
- Alraiyes AH and Machuzak MS. Rigid bronchoscopy. *Semin Respir Crit Care Med* 2014; 35: 671–680.
- Gagnier JJ, Kienle G, Altman DG, et al. The CARE guidelines: consensus-based clinical case reporting guideline development. *Headache* 2013; 53: 1541–1547.
- Saracoglu A, Pence HH, Yilmaz M, et al. Apneic Oxygenation and High Flow. Int J Anesth Anesthesiol 2018; 5: 081.
- 8. Patel A and Nouraei SA. Transnasal Humidified Rapid-Insufflation Ventilatory Exchange (THRIVE): a physiological method of increasing apnoea time in patients with difficult airways. *Anaesthesia* 2015; 70: 323–329.

- Heard A, Toner AJ, Evans JR, et al. Apneic Oxygenation During Prolonged Laryngoscopy in Obese Patients: A Randomized, Controlled Trial of Buccal RAE Tube Oxygen Administration. *Anesth Analg* 2017; 124: 1162–1167.
- Toner AJ, Douglas SG, Bailey MA, et al. Effect of Apneic Oxygenation on Tracheal Oxygen Levels, Tracheal Pressure, and Carbon Dioxide Accumulation: A Randomized, Controlled Trial of Buccal Oxygen Administration. *Anesth Analg* 2019; 128: 1154–1159.
- 11. Jung J, Chung YH and Chae WS. A novel application of Transnasal Humidified Rapid Insufflation Ventilatory Exchange via the oral route in morbidly obese patient during monitored anesthesia care - A case report. *Anesth Pain Med (Seoul)* 2020; 15: 505–509.
- Putz L, Mayne A and Dincq AS. Jet Ventilation during Rigid Bronchoscopy in Adults: A Focused Review. *Biomed Res Int* 2016; 2016: 4234861.
- Huang L, Dharmawardana N, Badenoch A, et al. A review of the use of transnasal humidified rapid insufflation ventilatory exchange for patients undergoing surgery in the shared airway setting. *J Anesth* 2020; 34: 134–143.