

LOWER LIMB

Ann R Coll Surg Engl 2014; **96**: 67–72 doi 10.1308/003588414X13824511649850

Hip resurfacing arthroplasty at a non-specialist centre

N K Patel, J Wright, S Sabharwal, A Afsharpad, R Bajekal

Department of Trauma and Orthopaedic Surgery, Barnet and Chase Farm NHS Trust, Barnet, Hertfordshire, UK

ABSTRACT

INTRODUCTION Few studies have reported the outcome of hip resurfacing arthroplasty (HRA) with respect to implant characteristics from non-specialist centres. We report the survival, clinical and radiological outcomes of a single surgeon series of HRA with an average follow-up duration of five years.

METHODS All consecutive HRAs performed by a single surgeon between 2003 and 2011 at a district general hospital were retrospectively examined clinically and radiologically.

RESULTS A total of 85 patients underwent 109 HRAs (58 male [53.2%] and 51 female patients [46.8%]) with a mean follow-up period of 62 months (range: 12–102 months). The median age was 57 years (range: 25–75 years). The mean acetabular and femoral head component sizes were 54mm (range: 48–64mm) and 48mm (range: 42–58mm) respectively with a mean acetabular inclination angle of 42.9° (range: 20–75°).

The survival rate was 95% with five revisions due to aseptic loosening (n=3) and fracture (n=2): these were predominantly for female patients (n=4), with significantly smaller mean acetabular (51mm, p=0.04) and femoral (44mm, p=0.02) implant sizes. Furthermore, they had a higher mean acetabular inclination angle of 48.1° (p=0.74). The mean Oxford hip score was 43.8 (range: 25–48) and the mean University of California Los Angeles (UCLA) activity score was 6.8 (range: 3–10). Radiolog-ical findings included heterotopic ossification in 13 (11.9%), radiolucent lines in 6 (5.5%), femoral neck thinning in 2 (1.8%) and femoral neck notching in 5 patients (4.6%).

CONCLUSIONS We have shown that HRA at a non-specialist centre has short to medium-term outcomes comparable with those at specialist centres. HRA therefore remains a viable option although vigilance is required in case selection and follow-up according to national guidance.

KEYWORDS

Metal-on-metal - Hip resurfacing - Arthroplasty - District general hospital - Outcome

Accepted 3 September 2013

CORRESPONDENCE TO

Nirav K Patel, Specialist Registrar, North West Thames (Imperial College) Rotation, London, Email: niravpatel@doctors.org.uk

The concept of hip resurfacing with a prosthetic material has existed since the middle of the 20th century, with Smith-Peterson's use of the Vitallium[®] (Austenal Laboratories, New York, USA) mould arthroplasty,¹ followed by Charnley's work with polytetrafluoroethylene resurfacing.² Charnley's technique unfortunately tended to fail early, leading to a fall from favour in the technique towards his low friction arthroplasty.³

The modern hip resurfacing arthroplasty (HRA) uses a large diameter cobalt-chrome alloy metal-on-metal (MoM) bearing. It was developed in the 1990s by McMinn⁴ for use in young and active patients with osteoarthritis.^{5,6} It has theoretical advantages over conventional total hip replacement (THR) including femoral bone stock preservation, better stability and lower wear characteristics to facilitate high levels of function.^{7,8}

Initial outcomes of HRA were similar to THR⁹ with good early-mid term survival,^{5,6} leading to a rapid increase in use

and production by various manufacturers. However, there has been much concern regarding long-term follow-up¹⁰ with significant complications and high failure rates.^{5,11} These include fracture (1–2%),⁵ avascular necrosis and adverse reaction to metal debris (ARMD) in particular.^{12–14} ARMD occurs secondary to metal ion release from edge loading and wear, which depends on implant type, size and position.^{15,16} Women in particular have been shown to have high failure rates, as has the use of the ASR[™] prosthesis (DePuy, Warsaw, IN, USA).¹⁷ These concerns have led to a withdrawal of this particular HRA from the market.

Although these adverse reactions are thought to occur infrequently,¹⁸ the use of MoM HRA has now become significantly limited to young male patients with isolated primary osteoarthritis and good bone quality.^{19,20} Those patients with HRA in situ require rigorous monitoring according to Medicines and Healthcare products Regulatory Agency (MHRA) guidance.²¹

Ann R Coll Surg Engl 2014; 96: 67-72

Table 1 Baseline patient demographics						
	Patients (<i>n</i> =109)					
Mean age in years (range)	57 (25–75)					
Sex						
Male	58 (53.2%)					
Female	51 (46.8%)					
Diagnosis (hip)						
Osteoarthritis	97 (89.0%)					
Developmental dysplasia	7 (6.4%)					
Rheumatoid arthritis	3 (2.8%)					
Psoriatic arthritis	2 (1.8%)					

Nevertheless, the long-term outcomes from specialist centres have been encouraging.^{7,18} Few data from non-specialist centres examining survival and implant characteristics with five-year follow-up are available.^{22,25} We report the outcomes of a single surgeon series of HRA at a UK district general hospital with a five-year follow-up period. The primary endpoint was a need for revision while secondary endpoints were clinical and radiological outcomes with respect to type, size and position of implants.

Methods

All consecutive patients who underwent HRA by the senior author (RB) between 2003 and 2010 at a typical UK district general hospital were investigated retrospectively. All patients had failed non-operative management with significant complaints of pain, difficulty with activities of daily living and function. The baseline patient demographics are shown in Table 1. All the patients gave informed consent prior to being included in the study. The study was authorised by the local ethics committee and was performed in accordance with the ethical standards of the Declaration of Helsinki.

Surgical technique and postoperative management

All procedures were performed using a standard posterior approach, according to the manufacturer's suggested technique. All acetabular components were press-fit and had a metal backed socket with a metal bearing. Simplex[™] antibiotic bone cement (Stryker, Kalamazoo, MI, USA) was used to fix the femoral components. A standardised post-operative regime of care for joint arthroplasty was used. Each patient received 24 hours of prophylactic antibiotic cover with intraoperative calf pumps, thromboembolic deterrent stockings and low molecular weight heparin until discharge as venous thromboprophylaxis. All patients were fully weight bearing with crutches as tolerated following surgery.

Clinical and radiological evaluation

All patients were followed up clinically and radiologically at 6 weeks, 6 months and 12 months postoperatively with

Ann R Coll Surg Engl 2014; **96**: 67–72

Table 2	Brooker classification of heterotopic ossification ²⁸
Class	Description
1	Islands of bone in the soft tissues
П	Bone spurs arising from proximal femur/pelvis with ≥1cm joint space between ends
111	Bone spurs arising from proximal femur/pelvis with <1cm joint space between ends
IV	Apparent ankylosis of hip joint

subsequent lifelong annual reviews. Early and late postoperative complications were recorded, including the need for revision, which was the endpoint for survival. Postoperative activity scores were recorded including the Oxford hip score (OHS)²⁴ and the University of California Los Angeles (UCLA) activity score²⁵ at the latest follow-up visit or by telephone.

Serial radiographic examination included anteroposterior (AP) pelvic and lateral hip radiography to assess for implant position, radiolucent lines (defined as >2mm at the bone implant–cement interface in any of the zones described by Delee and Charnley²⁶ for the acetabular component and Amstutz²⁷ for the femoral component), fracture and heterotopic ossification (according to Brooker classification, Table 2).²⁸

Specifically, the acetabular component inclination was measured against the horizontal line between ischial tuberosities, and the femoral component stem shaft angle was defined as the angle between a line along the femoral stem and the proximal femoral canal. Femoral neck width was measured at the implant neck junction on the latest postoperative AP radiography. Thinning was present when there was a reduction of >10% in the same dimension compared with the immediate postoperative radiography.⁷ Femoral neck notching was present when a surgically induced superior or inferior notch of the neck of >1mm was seen on either AP or lateral radiography. These measurements were performed by two authors (NP and JW) using picture archiving and communication system (PACS) software (Kodak, Rochester, NY, USA) with the average used in data analysis.

Statistical analysis

Statistical analysis was performed using SPSS[®] version 11.0 (SPSS, Chicago, IL, USA). Mann–Whitney U and Fisher's exact tests were used for analysis of statistical significance. A *p*-value of ≤ 0.05 was considered as statistically significant.

Results

A total of 109 HRA procedures were performed in 85 patients. The mean follow-up duration was 62 months (range: 12–102 months). No patients were lost to follow-up. Of the 109 HRAs, 105 were Birmingham Hip Resurfacing (BHR) (Smith & Nephew, Warwick, UK), 2 were Adept[®] (DePuy), 1 was Conserve[®] Plus (Wright, Arlington, TN, USA) and 1 was ASR[™] (DePuy). The mean acetabular component size was 54.7mm (range: 48–64mm) and the mean femoral component size was 48.1mm (range: 42–58mm).

68

۲

Table 3	Table 3 Details of patients with revisions							
Age / sex	Diagnosis	Implant	Time to revision	Aetiology	Operation	New bearing	Outcome	
57 F	OA	BHR	7 mths	Fracture	Stem revision	MoM	Radicular (back) pain	
62 F	RA	BHR	29 mths	Aseptic loosening (poor primary fixation)	Cup/stem revision	MoP	Pain free	
58 F	OA	ASR™	42 mths	Aseptic loosening (lack of primary fixation)	Cup/stem revision	MoP	Pain free	
58 F	DDH	BHR	34 mths	Aseptic loosening (lack of primary fixation)	Cup/stem revision	MoP	Pain free	
56 M	OA	BHR	5 mths	Fracture	Stem revision	МоМ	Pain free	

OA = osteoarthritis; BHR = Birmingham Hip Resurfacing; MoM = metal-on-metal; RA = rheumatoid arthritis;

MoP = metal-on-polyethylene; DDH = developmental dysplasia of the hip

Table 4 Comparison of patients with and without revisions						
	Patients without revision (n=104)	Patients with revision (n=5)	<i>p</i> -value			
Mean age (range)	56.9 (25–75)	58.7 (56–62)	0.06			
Sex						
Male	57 (54.8%)	1 (20.0%)	0.05*			
Female	57 (45.2%)	4 (80.0%)				
Mean implant size						
Acetabular	54mm (48–64mm)	50mm (48–54mm)	0.04*			
Femoral	48mm (42–58mm)	44mm (42–46mm)	0.02*			
Mean inclination angle						
Acetabular	44.7° (15.9–61.0°)	48.1° (20.8–75.2°)	0.74			
Femoral	137.3° (120.1–155.5°)	137.3° (132.4–149.5°)	0.39			

The cumulative survival rate was 95% (95% confidence interval: 90.6–99.3%) and there were five revisions (4.6%). The mean time to revision was 23.4 months (range: 5–42 months). Information regarding the revised patients is shown in Table 3 and a comparison with non-revised patients in Table 4. The Kaplan–Meier survival curve is shown in Figure 1. There were no cases of deep infection.

Two patients (one male and one female) required revision for a femoral neck fracture, both within one year of surgery. Radiography showed that the female patient had pre-existing femoral neck thinning. The male patient had neither thinning nor notching but the original procedure was performed by a trainee, under supervision. Both patients underwent revision of the femoral components to an uncemented THR, with MoM bearings. At the time of revision there was no evidence of ARMD or osteonecrosis. At the

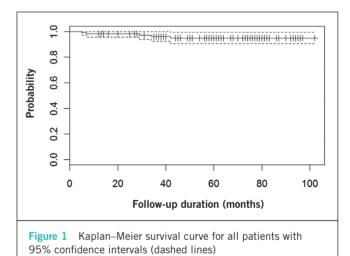

latest follow-up visit, the male patient was symptom free, and the female patient had developed radicular low back pain with a cobalt level of 108nmol/l (acceptable upper limit 119nmol/l) and a chromium level of 69nmol/l (acceptable upper limit 134.5nmol/l).²¹

Three patients required revision for aseptic loosening (two patients acetabular and one patient both acetabular and femoral). The acetabular inclination angles prior to revision were 20°, 60° and 75° respectively. One of these patients had a preoperative diagnosis of developmental dysplasia of the hip and presented with a dislocation secondary to a lack of primary fixation. The other two patients with aseptic loosening were also found to have a lack of primary fixation but no evidence of ARMD or osteonecrosis. All patients had both femoral and acetabular components revised to a metal-onpolyethylene bearing, and are pain free at follow-up. At the time of each revision, samples were sent for microbiological analysis and revealed no growth. Samples sent for histological analysis also did not reveal any specific abnormality.

At the latest follow-up visit, the mean OHS was 43.8 (25–48) and the mean UCLA activity score was 6.8 (range: 3–10). Radiological analysis showed that the mean implant

Ann R Coll Surg Engl 2014; 96: 67–72

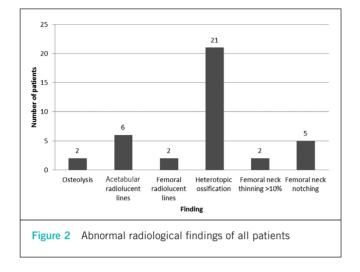

angle was 42.9° (range: 20.0–75.0°) and 137.3° (range: 119.3– 155.5°) for the acetabular (inclination) and femoral (stem shaft angle) components respectively. Neck thinning of >10% was seen in two patients (1.8%). Heterotopic ossification was seen in 21 patients (19.2%): 6 Brooker class I, 5 Brooker class II and 2 Brooker class III. Other radiological findings are shown in Figure 2.

There were four early complications (3.7%) with three surgical site infections (all treated successfully with oral antibiotics) and one deep vein thrombosis (treated with three months of warfarin therapy). There were two patients with unexplained pain (one male, one female) in whom symptoms resolved without any treatment.

Discussion

We have demonstrated that HRA has a short to mediumterm survival rate of 95% in an independent non-specialist centre despite a relatively high number of female patients. Our patients had good OHS and UCLA activity scores overall. Although age was not an indicator for revision, female sex and smaller implant size were significant risk factors. Interestingly, there were no demonstrated cases of ARMD in our cohort.

Our survival rate is comparable with those for other specialist and non-specialist centres, with rates of 95.8–99.1% with a mean of 5–6 years of follow-up.^{8,22,25} Six-year results from the Finnish arthroplasty register for hip resurfacing in patients aged <55 years with osteoarthritis between 1991 and 2001 was 94% for each component.²⁹ Their study suggested an increased risk of revision in centres with an output of <100 HRAs per year, which is an important consideration for any non-specialist centre performing this procedure. Many of the procedures at our centre were performed in the early period of the study owing to progressively changing referral patterns and increasing vigilance with indications.

The two principal causes of failure in our study were femoral neck fracture and aseptic loosening. Fractures often occur early in the postoperative period,¹² as was the case

in our patients. One suggested cause is osteonecrosis¹² although there was no macroscopic evidence of this in the two patients in our study. Osteonecrosis can occur from poor surgical technique damaging the extraosseous blood supply to the femoral head^{50,51} or thermal osteonecrosis⁵² associated with bone cement. One patient with a fracture had both femoral neck thinning and notching of the proximal femur. As well as producing a stress riser, notching is also known to increase the risk of osteonecrosis through disruption of the blood supply to the femoral head.⁵¹ All but one case of notching were noted in the early period of introducing this procedure, demonstrating the steep learning curve associated with HRA.

Rather than loosening *per se*, a lack of primary fixation of the acetabular component was the cause of revision in three patients. This probably occurred from inadequate seating of the acetabular component, thereby hindering bone ongrowth on the hydroxyapatite coating. Although radiolucency around the femoral component was not associated with revision in this study, thermal osteonecrosis has been suggested as a cause for this.⁵² Patients undergoing revision THR following HRA do not usually have outcomes comparable with primary THR, particularly for pseudotumours,⁵⁵ yet the patients in our study who had revisions were largely pain free without failure at the latest follow-up visit, which may relate to the absence ARMD.

The risk factors for revision in our study included female sex and smaller implant size. This reproduces the findings of a number of studies including those by McBryde *et al*, who demonstrated through multivariate analysis that once implant size was taken into account, sex no longer influenced the revision rate, reflecting the smaller femoral head sizes in the female population.²⁰ Our results were good despite a higher proportion of female patients than the 33–41.2% in other studies.^{6,15,16,20} This may be attributable to use of the BHR dysplasia cup and a lower mean acetabular inclination angle than in other studies (46.2–47°).^{6,18,54} Age was not a risk factor for revision, a finding replicated in both registry data and a prospective series.^{17,20}

There were no cases of ARMD (including metallosis, aseptic lymphocytic vasculitis associated lesions or pseudotumours) identified in this study. Conversely, Grammatopolous et al found 16 of 53 revisions were for a pseudotumour out of a cohort of 1,375 patients (3.6% revision rate).³³ This may be explained by our lower patient numbers and that ARMD may be subclinical. Higher acetabular inclination angles have been shown to increase edge loading and wear, causing disruption of fluid film/mixed lubrication, with greater release of metal ions¹⁶ and possibly ARMD.⁵⁴ Our lack of ARMD may also be explained by the fact that we had a lower mean inclination angle than in other studies, which recommend that 45-55° are safe upper limits for implantation.^{16,554} Although we did not demonstrate that the inclination angle was significantly associated with revision, all three patients with aseptic loosening had angles outside acceptable ranges (20°, 60° and 75°).

Smaller component sizes can be less forgiving with regard to acetabular malpositioning, leading to increased risks of edge loading and impingement.³⁵ Measurement of cobalt

and chromium levels (with magnetic resonance imaging as appropriate) is now routine in our centre in patients with pain according to the MHRA guidelines.²¹

The vast majority of implants used in this series were BHRs, which may provide some explanation for the good results of this study. Registry data have suggested that ASR[™] (DePuy), Conserve[®] (Wright), Cormet[™] (Corin, Cirencester, UK), Durom[®] (Zimmer, Warsaw, IN, USA) and ReCap[®] (Biomet, Warsaw, IN, USA) are each associated with a higher revision hazard than the BHR.¹⁷ Of these, the (now withdrawn) ASR[™] had the greatest hazard ratio. Specifically, the BHR has a ten-year survival rate of 98%⁷ with superior function to and lower revision rates than hybrid THRs.⁹

Heterotopic ossification was particularly common in our patients (19.2%), albeit lower than other published series. Originally described as affecting 21% of THRs,²⁸ the rate is often higher in HRAs at 29.5%⁵⁶ and 58.6%.⁵⁷ This relates to greater bone debris from reaming the femoral head and soft tissue stretch compared with conventional THR. Apart from meticulous technique, no other prophylaxis was used routinely for our patients – this may include indomethacin and radiotherapy.^{56,37}

Study limitations

The limitations to this study include the small cohort size although this reflects the typical volume of HRA by a district general hospital surgeon. Pre-operative functional scores were not recorded accurately in our patients, which would have served as a useful baseline. The heterogeneous set of implants makes our results less generalisable although they give an indication of outcome variation. Measuring acetabular component orientation using PACS software may be inaccurate compared with the EBRA (Ein-Bild-Röntgen-Analyse) method.⁵⁵ Measurement of component version on non-standardised cross-table lateral views has been demonstrated to be unreliable.⁵⁸ Computed tomography is the ideal imaging modality for accurate measurement of component version. However, as version only has a weak correlation with adverse wear rates in HRA,39 it was not obtained routinely in this patient group. Finally, metal ion levels were not measured routinely as the facilities and funding were not available at that time. Nevertheless, this is now performed in all patients at our centre according to national guidance.²¹

Conclusions

We have demonstrated that HRA in a non-specialist centre has outcomes similar to those at other specialist centres despite a relatively higher number of female patients. Consequently, HRA still remains a viable option in selected young male patients with osteoarthritis. We have identified predictors of revision, which will help in patient selection. Experienced surgeons should perform these procedures, with good reproducible surgical technique, to avoid component malposition such as high acetabular inclination. There is a small margin for error and a significant risk of complications in comparison with THRs. Although we did not demonstrate any local soft tissue reactions, this remains an important problem, especially in women, who often require smaller implant sizes. We advocate regular lifelong follow-up visits in all HRA patients according to MHRA guidelines.

References

- Smith-Petersen MN. Evolution of mould arthroplasty of the hip joint. J Bone Joint Surg Br 1948; 30: 59–75.
- Charnley J. Arthroplasty of the hip. A new operation. Lancet 1961; 1: 1,129–1,132.
- Charnley J. Using Teflon in arthroplasty of the hip-joint. J Bone Joint Surg Am 1966; 48: 819.
- McMinn D, Daniel J. History and modern concepts in surface replacement. Proc Inst Mech Eng H 2006; 229–251.
- Shimmin A, Beaulé PE, Campbell P. Metal-on-metal hip resurfacing arthroplasty. J Bone Joint Surg Am 2008; 90: 637–654.
- Amstutz HC, Le Duff MJ, Campbell PA *et al.* Clinical and radiographic results of metal-on-metal hip resurfacing with a minimum ten-year follow-up. *J Bone Joint Surg Am* 2010; **92**: 2,663–2,671.
- Treacy RB, McBryde CW, Shears E, Pynsent PB. Birmingham hip resurfacing: a minimum follow-up of ten years. J Bone Joint Surg Br 2011; 93: 27–33.
- Steffen RT, Pandit HP, Palan J *et al*. The five-year results of the Birmingham Hip Resurfacing arthroplasty: an independent series. *J Bone Joint Surg Br* 2008; **90**: 436–441.
- Baker RP, Pollard TC, Eastaugh-Waring SJ, Bannister GC. A medium-term comparison of hybrid hip replacement and Birmingham hip resurfacing in active young patients. *J Bone Joint Surg Br* 2011; **93**: 158–163.
- 10. British Orthopaedic Association, British Hip Society. *Large Diameter Metal on Metal Bearing Total Hip Replacements*. London: BOA; 2011.
- 11. Springer BD, Connelly SE, Odum SM *et al.* Cementless femoral components in young patients: review and meta-analysis of total hip arthroplasty and hip resurfacing. *J Arthroplasty* 2009; **24(6 Suppl)**: 2–8.
- 12. Steffen RT, Foguet PR, Krikler SJ *et al.* Femoral neck fractures after hip resurfacing. *J Arthroplasty* 2009; **24**: 614–619.
- Hart AJ, Sabah S, Henckel J *et al.* The painful metal-on-metal hip resurfacing. J Bone Joint Surg Br 2009; 91: 738–744.
- Carrothers AD, Gilbert RE, Jaiswal A, Richardson JB. Birmingham hip resurfacing: the prevalence of failure. *J Bone Joint Surg Br* 2010; **92**: 1,344–1,350.
- Glyn-Jones S, Pandit H, Kwon YM *et al.* Risk factors for inflammatory pseudotumour formation following hip resurfacing. *J Bone Joint Surg Br* 2009; 91: 1,566–1,574.
- De Haan R, Pattyn C, Gill HS et al. Correlation between inclination of the acetabular component and metal ion levels in metal-on-metal hip resurfacing replacement. J Bone Joint Surg Br 2008; 90: 1,291–1,297.
- Jameson SS, Baker PN, Mason J *et al.* Independent predictors of revision following metal-on-metal hip resurfacing: a retrospective cohort study using National Joint Registry data. *J Bone Joint Surg Br* 2012; **94**: 746–754.
- Holland JP, Langton DJ, Hashmi M. Ten-year clinical, radiological and metal ion analysis of the Birmingham Hip Resurfacing: from a single, non-designer surgeon. J Bone Joint Surg Br 2012; 94: 471–476.
- De Smet KA, Van Der Straeten C, Van Orsouw M et al. Revisions of metal-onmetal hip resurfacing: lessons learned and improved outcome. Orthop Clin North Am 2011; 42: 259–269.
- McBryde CW, Theivendran K, Thomas AM *et al.* The influence of head size and sex on the outcome of Birmingham hip resurfacing. *J Bone Joint Surg Am* 2010; **92**: 105–112.
- Medicines and Healthcare products Regulatory Agency. Medical Device Alert. Ref: MDA/2012/036. London: MHRA; 2012.
- Heilpern GN, Shah NN, Fordyce MJ. Birmingham hip resurfacing arthroplasty: a series of 110 consecutive hips with a minimum five-year clinical and radiological follow-up. J Bone Joint Surg Br 2008; 90: 1,137–1,142.
- Hing CD, Back DL, Bailey M *et al.* The results of primary Birmingham hip resurfacings at a mean of five years. An independent prospective review of the first 230 hips. *J Bone Joint Surg Br* 2007; **89**: 1,431–1,438.
- Dawson J, Fitzpatrick R, Carr A, Murray D. Questionnaire on the perceptions of patients about total hip replacement. *J Bone Joint Surg Br* 1996; 78: 185–190.
- Zahiri CA, Schmalzried TP, Szuszczewicz ES, Amstutz HC. Assessing activity in joint replacement patients. J Arthroplasty 1998; 13: 890–895.
- 26. DeLee JG, Charnley J. Radiological demarcation of cemented sockets in total hip replacement. *Clin Orthop Relat Res* 1976; **121**: 20–32.

Ann R Coll Surg Engl 2014; 96: 67-72

PATEL WRIGHT SABHARWAL AFSHARPAD BAJEKAL

HIP RESURFACING ARTHROPLASTY AT A NON-SPECIALIST CENTRE

۲

- Amstutz HC, Beaulé PE, Dorey FJ et al. Metal-on-metal hybrid surface arthroplasty: two to six-year follow-up study. J Bone Joint Surg Am 2004; 86: 28–39.
- Brooker AF, Bowerman JW, Robinson RA, Riley LH. Ectopic ossification following total hip replacement. Incidence and a method of classification. *J Bone Joint Surg Am* 1973; 55: 1,629–1,632.
- Seppänen M, Mäkelä K, Virolainen P *et al*. Hip resurfacing arthroplasty: shortterm survivorship of 4,401 hips from the Finnish Arthroplasty Register. *Acta Orthop* 2012; 83: 207–213.
- Beaulé PE, Campbell P, Shim P. Femoral head blood flow during hip resurfacing. *Clin Orthop Relat Res* 2007; 456: 148–152.
- Beaulé PE, Campbell PA, Hoke R, Dorey F. Notching of the femoral neck during resurfacing arthroplasty of the hip: a vascular study. *J Bone Joint Surg Br* 2006; 88: 35–39.
- Gill HS, Campbell PA, Murray DW, De Smet KA. Reduction of the potential for thermal damage during hip resurfacing. *J Bone Joint Surg Br* 2007; 89: 16–20.
- Grammatopolous G, Pandit H, Kwon YM *et al*. Hip resurfacings revised for inflammatory pseudotumour have a poor outcome. *J Bone Joint Surg Br* 2009; **91**: 1,019–1,024.

- 34. Grammatopoulos G, Pandit H, Glyn-Jones S et al. Optimal acetabular
- orientation for hip resurfacing. J Bone Joint Surg Br 2010; 92: 1,072–1,078.
 35. Shimmin AJ, Walter WL, Esposito C. The influence of the size of the component on the outcome of resurfacing arthroplasty of the hip: a review of the literature. J Bone Joint Surg Br 2010; 92: 469–476.
- Kruser TJ, Kozak KR, Cannon DM *et al*. Low rates of heterotopic ossification after resurfacing hip arthroplasty with use of prophylactic radiotherapy in select patients. *J Arthroplasty* 2012; 27: 1,349–1,353.
- Back DL, Smith JD, Dalziel RE et al. Incidence of heterotopic ossification after hip resurfacing. ANZ J Surg 2007; 77: 642–647.
- Ghelman B, Kepler CK, Lyman S, Della Valle AG. CT outperforms radiography for determination of acetabular cup version after THA. *Clin Orthop Relat Res* 2009; 467: 2,362–2,370.
- Hart AJ, Ilo K, Underwood R *et al.* The relationship between the angle of version and rate of wear of retrieved metal-on-metal resurfacings: a prospective, CT-based study. *J Bone Joint Surg Br* 2011; **93**: 315–320.

72

۲

Volume 96 Issue 1.indb 72

۲