J Korean Neurosurg Soc 54 : 528-531, 2013

Copyright © 2013 The Korean Neurosurgical Society

Successful Treatment of Infantile Fibrosarcoma Spinal Metastasis by Chemotherapy and Stereotactic Hypofractionated Radiotherapy

Cheng-Hsiang Lo, M.D.,¹ Shin-Nan Cheng, M.D.,² Kuen-Tze Lin, M.D.,¹ Yee-Min Jen, M.D., Ph.D.¹ Departments of Radiation Oncology,¹ Pediatrics,² Tri-Service General Hospital, National Defense Medical Center, Taiwan, ROC

We report a case of infantile fibrosarcoma in an 8-month-old boy manifested as a right-sided lower leg mass. Repeated local recurrence and distant metastasis were noted during the following three-year period. Whole body fluoro-deoxyglucose positron emission tomography scan revealed an asymptomatic metastasis involving the fourth lumbar vertebrae. The patient received chemotherapy (VAC regimen) with Cyberknife[®] stereotactic hypofraction-ated radiotherapy (26 Gy; 4 fractions). This treatment reduced tumor size by 23% without acute radiation toxicity even after 33 months. This case suggests that combining chemotherapy and this form of radiotherapy may be safe and effective against childhood spinal metastasis.

Key Words : Cyberknife® · Hypofractionated radiotherapy · Infantile fibrosarcoma · Spinal metastasis.

INTRODUCTION

Infantile fibrosarcoma is a rare soft tissue sarcoma diagnosed in fetuses, neonates, or infants¹¹⁾. The areas most commonly involved are the extremities, followed by the spine, head and neck^{3,12)}. While considered a non-aggressive form of sarcoma, complete surgical resection is rarely feasible at diagnosis. Nearly half of the patients require chemotherapy to reduce tumor size before surgery, and/or to prevent recurrence after surgery^{3,12)}. The role of radiotherapy is debated and is mostly reserved as salvage therapy or to preserve the organ function. Metastases have reported in the lung, bones, central nervous system, kidneys, and the eyes¹⁵⁾. Unfortunately, surgery is not an option for infantile fibrosarcoma developing in the head and spine due to the high risks of nerve damage. Their chances of survival are considerably lower because they rely on non-invasive therapies.

Spinal metastasis is a common problem among cancer patients, and is generally treated by radiotherapy¹⁰. However, application in children and infants is restricted because of the possible late effect of radiotherapy in children including second malignancies, growth disturbance, and other skeletal abnormalities^{2,14}). These problems are due to unwanted irradiation of normal organs remote from the irradiated area. To decrease these undesirable adverse radiation effects, an optimal radiotherapeutic modality which focuses the delivered dose onto the lesions while sparing the peripheral normal tissue is necessary.

Cyberknife® (Accuray Incorporated, Sunnyvale, CA, USA), a stereotactic, linear-accelerator-mounted, image-based system, is capable of delivering radiation with millimetric precision. The high precision of the Cyberknife® allows clinicians to practice hypofractionated radiotherapy, whereby larger doses of radiation are delivered in fewer sessions, and over a shorter period of time, than standard radiation therapy, with minimal risk of peripheral tissues. It is now widely used for the treatment of adult spinal tumors including primary or metastatic lesions of various origins, and the efficacy and safety of Cyberknife® have been widely demonstrated for patients with limited spinal lesions^{1,5,10}. Here, we present a case of infantile fibrosarcoma with spinal metastasis. Cyberknife® stereotactic hypofractionated radiotherapy was used to treat the intraspinal lesion under general anesthesia, and a favorable outcome was achieved without undesirable side effects.

[•] Received : January 10, 2013 • Revised : April 28, 2013 • Accepted : December 10, 2013

[•] Address for reprints : Yee-Min Jen, M.D., Ph.D.

Department of Radiation Oncology, Tri-Service General Hospital, No. 325, Sec 2, Cheng-Gong Rd, Neihu, Taipei 114, Taiwan, ROC

Tel: +886-2-87927122, Fax: +886-2-66002357, E-mail: yeeminjen@gmail.com

[•] This is an Open Access article distributed under the terms of the Creative Commons Attribution Non-Commercial License (http://creativecommons.org/licenses/by-nc/3.0) which permits unrestricted non-commercial use, distribution, and reproduction in any medium, provided the original work is properly cited.

CASE REPORT

A previously healthy 8-month-old boy presented with a 3×3 cm mass in the right lower leg, which was surgically excised. Pathological analysis confirmed the diagnosis of infantile fibrosarcoma and the surgical margin was not clear. His parents refused reexcision but accepted monitoring by regular imaging. However, a mass was detected again in the same area two years after surgery. Therefore, the patient then underwent complete excision, and recurrent sarcoma was confirmed histologically. After the second resection, the patient had monthly follow-up and no evidence of disease was observed on an ongoing one year.

A surveillance whole-body fludeoxyglucose positron emission tomography scan conducted 3 years after the initial presentation demonstrated a recurrent mass in the right lower leg, one micrometastatic lesions at the left proximal fibula and another macrometastasis in the 4th lumbar vertebral column, respectively. Lumbar spine magnetic resonance imaging (MRI) revealed a contrast-enhancing lesion of 1.6 cm in the posterior aspect of the 4th lumbar vertebral column without spinal canal compression (Fig. 1). To preserve right lower leg, debulking surgery of the recurrent lesion was performed, and the histological features were found to be consistent with recurrent sarcoma with rhabomyosarcomatous differentiation. Two weeks after the surgery, the patient started to receive chemotherapy with a VAC regimen composed of vincristine (1.5 mg/m²), dactinomycin (0.045 mg/kg), and cyclophosphamide (2.2 g/m²) for a total of 44 weeks treatment course.

Given the potential risk of spinal pathologic fracture and myelopathy, radiotherapy was chosen to treat the 4th lumbar vertebral metastatic lesion. Cyberknife® hypofractionated radiotherapy was decided due to the solitary nature of the metastasis and fewer sessions are needed, which would decrease the frequency of general anesthesia for radiotherapy. The patient was immobilized in a vacuum mattress. Fused enhanced computed tomography (CT) (Accuray) and MRI scans were used in the treatment planning. The delineation of the gross tumor volume (GTV) and the organs at risk was carried out on the planning CT. Given the potential risk of kyphosis and scoliosis by asymmetric irradiation of the spine, the whole involved vertebra was contoured as the GTV. Clinical target volume was equal to the GTV and no margin was added to obtain the planning target volume (PTV), which was 8.84 mL. No fiducial or other markers were implanted to localize the irradiated area. A total of 26 Gy was prescribed to the 75% isodose line, covering 92.64% of the PTV with a maximal spinal cord dose of 744.26 cGy (Fig. 2). Cyberknife® stereotactic body radiotherapy was performed on the 15th, 16th, 19th, and 20th of October 2009 with a mean procedure time of 83 min (range 56 min to 128 min). The radiotherapy course was conducted in a manner concomitant with the first cycle of chemotherapy. During the radiotherapy, immobilization was aided by general anesthesia, and X-sight spine tracking (Accuray Inc.) was used to minimize setup error.

The patient tolerated the anesthesia and immobilization well and remained still during the radiotherapy. Up to the date of this report, i.e., 33 months after radiotherapy, the patient remains neurologically stable and 23% reduction in tumor volume was achieved on the surveillance MRI scans (Fig. 3). No acute radiation toxicity was found.

DISCUSSION

In contrast with adult patients, there is no established consensus about the best management of spinal metastasis in children. Sinha et al.¹⁶ presented a retrospective study of 20 children with metastatic spinal disease receiving various treatments including surgery, chemotherapy, radiotherapy and multi-modality combination therapy, and concluded that a standard treatment could not be established for metastatic tumor. Conventional radiotherapy is established as an effective modality for spinal tumors^{10,15)}. However, for durable tumor control and in cases of more radio-resistant malignancies, higher-dose radiotherapy may be needed and the radiotherapy is usually precluded by the radiosensitivity of the spinal cord or previous radiation⁴). Peugniez et al.¹³⁾ reported the application of conventionally fractionated Cyberknife® radiotherapy (1.8 Gy/fraction) with 25.2 Gy and 19.8 Gy, respectively, in 2 children with recurrent spinal tumor after prior radiotherapy. However, the disease progressed despite the re-irradiation which indicates that conventional radiotherapy may not be efficient for children spinal metastatic tumor. The present case report describes a successful treatment protocol for spinal metastasis combining chemotherapy and high-precision Cyberknife® stereotactic hypofractionated radiotherapy for children diagnosed with infantile fibrosarcoma.

The appropriate dose regimen for spinal radiotherapy for spinal metastasis depends on the primary cancer biology and other factors including tumor location, previous radiotherapy and

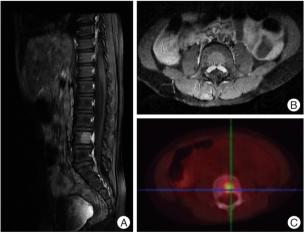

Fig. 1. Sagittal (A) and axial (B) views of T1-weighted MRI scans with gadolinium contrast enhancement reveals a contrast-enhancing nodule of 1.6 cm in the posterior aspect of the L4 vertebral body with local FDG uptake (C) at the posterior aspect of the vertebral column, which is consistent with tumor metastasis. FDG : fluoro-deoxyglucose.

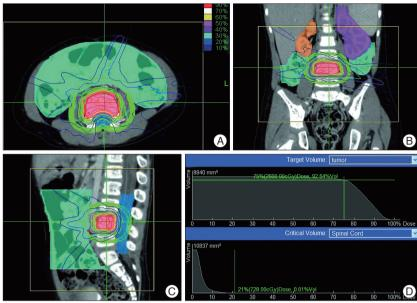

Fig. 2. Axial (A), coronal (B) and sagittal (C) views of the isodose distribution with a 10% step gradient, and the dose volume histogram of the planning target volume (PTV) and spinal cord (D). A dose of 26 Gy was prescribed to the 75% isodose lines, divided into 4 fractions with the PTV coverage of 92.64%. The maximal spinal cord dose is 744.3 cGy, which is equal to a biologically effective dose (BED₃) of 12.1 Gy.

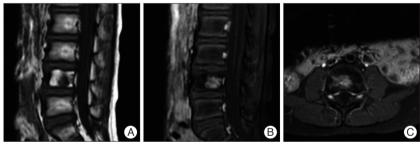

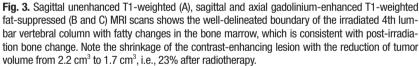

surrounding critical organs, especially the spinal cord. However, the notable increase in the overall duration of treatment in conventional fractionated radiotherapy hinders the usefulness of radiotherapy in children due to the need for anesthesia during radiotherapy. In contrast to conventional radiotherapy schemes, hypofractionated radiotherapy is attractive because the dose is delivered over a few days and decreases the complexity of the treatment. A variety of fractionation schemes have been used in adult spinal stereotactic radiotherapy with fraction doses ranging from 6 to 30 Gy in 1 to 5 fractions, and rare severe radiation dose-related myelopathy was identified in this range^{1,5,6)}. Nevertheless, the tolerability and feasibility of hypofractionated radiotherapy in children is rarely reported and limited to pediatric CNS tumors^{7,8)}. To our knowledge, this is the first report of Cyberknife® stereotactic hypofractionated radiotherapy in childhood spinal metastasis.

Each radiation schedule can be converted to biologically effective doses (BEDs) using the following formula and are compared on the same scale, where n is the number of fractions; d, the dose per fraction; and α/β , the alpha beta ratio for irradiated tissue with the BED for spinal cord being 3 (BED₃)⁹.

BED=nd
$$(1 + \frac{d}{\alpha/\beta})$$

Gibbs et al.⁶⁾ reported that limiting the volume of spinal cord treated above a BED3 of 29 Gy to less than 1 mL may decrease the occurrence of radiationinduced myelopathy. Higher radiation tolerance of lumbar spinal cord has been observed in some studies17). However, information from the literature about the tolerance dose for the spinal cord in children is sparse, motivating us to reduce the dose limit by about 50%, i.e., 14.5 Gy in our case. The dose we choose for this patient was 26 Gy in 4 fractions, with the maximal spinal cord BED₃ around 12 Gy and a good coverage of 92.64%. With this dose fraction, no severe adverse events was noted during and after treatment over the ongoing period of 33 months.

CONCLUSION

This is the first report of Cyberknife[®] stereotactic hypofractionated radiotherapy for infantile fibrosarcoma with spinal metastasis. At 33-month followup, the patient was still neurologically

stable and showed partial response with no acute radiation toxicity. This treatment may thus be a valid option for children with spinal metastasis. However, further clinical experiences and longer follow-up are needed to determine the efficiency and safety of Cyberknife[®] hypofractionated radiotherapy in childhood spinal metastatic disease.

References

- Chang UK, Youn SM, Park SQ, Rhee CH : Clinical results of cyberknife(r) radiosurgery for spinal metastases. J Korean Neurosurg Soc 46 : 538-544, 2009
- Diallo I, Haddy N, Adjadj E, Samand A, Quiniou E, Chavaudra J, et al. : Frequency distribution of second solid cancer locations in relation to the irradiated volume among 115 patients treated for childhood cancer. Int J Radiat Oncol Biol Phys 74 : 876-883, 2009
- 3. Fletcher CDM, Unni K, Mertens K : World Health Organization Classification of Tumours. Pathology and Genetics of Tumours of Soft

Tissue and Bone. Lyon : IARC Press, 2002, pp98-101

- Garg AK, Wang XS, Shiu AS, Allen P, Yang J, McAleer MF, et al. : Prospective evaluation of spinal reirradiation by using stereotactic body radiation therapy : The University of Texas MD Anderson Cancer Center experience. Cancer 117 : 3509-3516, 2011
- Gerszten PC, Burton SA, Ozhasoglu C, Welch WC : Radiosurgery for spinal metastases : clinical experience in 500 cases from a single institution. Spine (Phila Pa 1976) 32 : 193-199, 2007
- Gibbs IC, Patil C, Gerszten PC, Adler JR Jr, Burton SA : Delayed radiation-induced myelopathy after spinal radiosurgery. Neurosurgery 64 (2 Suppl) : A67-A72, 2009
- Giller CA, Berger BD, Gilio JP, Delp JL, Gall KP, Weprin B, et al. : Feasibility of radiosurgery for malignant brain tumors in infants by use of image-guided robotic radiosurgery : preliminary report. Neurosurgery 55 : 916-924; discussion 924-925, 2004
- Giller CA, Berger BD, Pistenmaa DA, Sklar F, Weprin B, Shapiro K, et al. : Robotically guided radiosurgery for children. Pediatr Blood Cancer 45 : 304-310, 2005
- Hall EJ, Brenner DJ: The radiobiology of radiosurgery: rationale for different treatment regimes for AVMs and malignancies. Int J Radiat Oncol Biol Phys 25: 381-385, 1993

- Hall WA, Stapleford LJ, Hadjipanayis CG, Curran WJ, Crocker I, Shu HK : Stereotactic body radiosurgery for spinal metastatic disease : an evidence-based review. Int J Surg Oncol 2011 : 979214, 2011
- Kerl K, Nowacki M, Leuschner I, Masjosthusmann K, Frühwald MC: Infantile fibrosarcoma - an important differential diagnosis of congenital vascular tumors. Pediatr Hematol Oncol 29: 545-548, 2012
- Orbach D, Rey A, Cecchetto G, Oberlin O, Casanova M, Thebaud E, et al.: Infantile fibrosarcoma: management based on the European experience. J Clin Oncol 28: 318-323, 2010
- 13. Peugniez C, Dewas S, Coche-Dequéant B, Leblond P, Defachelles AS, Thebaud E, et al. : Use of conventional fractionation with cyberknife in children : a report of 5 cases. J Pediatr Hematol Oncol 32 : 472-475, 2010
- 14. Ramuz O, Bourhis J, Mornex F : [Late effects of radiations on mature and growing bone]. Cancer Radiother 1 : 801-809, 1997
- Shah NN, Price MR, Loeb DM : Cardiac metastasis and hypertrophic osteoarthropathy in recurrent infantile fibrosarcoma. Pediatr Blood Cancer 59 : 179-181, 2012
- Sinha AK, Seki JT, Moreau G, Ventureyra E, Letts RM : The management of spinal metastasis in children. Can J Surg 40: 218-226, 1997
- Wara WM, Phillips TL, Sheline GE, Schwade JG : Radiation tolerance of the spinal cord. Cancer 35 : 1558-1562, 1975