

Bacterial Infection and Non-Hodgkin B-Cell Lymphoma: Interactions between Pathogen, Host and the Tumor Environment

Monika Maria Biernat * 🗅 and Tomasz Wróbel 🕒

Department of Haematology, Blood Neoplasms and Bone Marrow Transplantation, Wroclaw Medical University, 50-367 Wroclaw, Poland; tomasz.wrobel@umed.wroc.pl

* Correspondence: monika.biernat@umed.wroc.pl; Tel.: +48-(71)-7842580

Abstract: Non-Hodgkin B-cell lymphomas (NHL) are a heterogeneous group of lymphoid neoplasms with complex etiopathology, rich symptomatology, and a variety of clinical courses, therefore requiring different therapeutic approaches. The hypothesis that an infectious agent may initiate chronic inflammation and facilitate B lymphocyte transformation and lymphogenesis has been raised in recent years. Viruses, like EBV, HTLV-1, HIV, HCV and parasites, like *Plasmodium falciparum*, have been linked to the development of lymphomas. The association of chronic *Helicobacter pylori* (*H. pylori*) infection with mucosa-associated lymphoid tissue (MALT) lymphoma, *Borrelia burgdorferi* with cutaneous MALT lymphoma and *Chlamydophila psittaci* with ocular adnexal MALT lymphoma is well documented. Recent studies have indicated that other infectious agents may also be relevant in B-cell lymphogenesis such as *Coxiella burnettii*, *Campylobacter jejuni*, *Achromobacter xylosoxidans*, and *Escherichia coli*. The aim of the present review is to provide a summary of the current literature on infectious bacterial agents associated with B-cell NHL and to discuss its role in lymphogenesis, taking into account the interaction between infectious agents, host factors, and the tumor environment.

Keywords: lymphomagenesis; bacteria; B-cell lymphoma; *Helicobacter pylori*; tumor environment; host factors

1. Introduction

Non-Hodgkin B-cell lymphomas (NHL) are the most common hematological malignancies worldwide and the fifth most common cancer. It is a heterogeneous group of lymphoid neoplasms, including latent types such as marginal-zone lymphomas (MZL), follicular lymphomas, and aggressive diseases such as diffuse large B-cell lymphoma (DLBCL) and Burkitt's lymphoma, with complex etiopathology, a variety of symptomatology and clinical courses, and consequently different therapeutic approaches [1]. MZL are indolent diseases that arise from the small B cells of the marginal zone, which surrounds the lymph node and lies outside of the mantle zone. According to the latest WHO classification, there are three sub-types of MZL, namely extranodal MZL (EMZL), nodal MZL (NMZL) and splenic MZL (SMZL) [2,3]. Of the EMZLs, which are termed mucosa-associated lymphoma tissue (MALT) and account for 70% of MZLs, the most common lesions are located in the stomach (approximately 30–50%), with less frequent occurrences in the lung, skin, ocular adnexa, salivary glands, thyroid, breast and other sites (overall 8% of all NHLs). Furthermore, it is thought that autoimmune diseases such as Sjögren's syndrome and Hashimoto's disease may contribute to the development of MALT lymphomas, but the main driving factor has been attributed to chronic inflammatory processes [2,4,5]. For aggressive DLBCL and Burkitt lymphoma the epidemiology is different, and an intensive diagnostic and therapeutic approach should always be implemented as soon as possible.

Some specific bacterial species have been identified that correlate strongly with cancers. The microorganisms include *Salmonella typhimurium* which associates with hepatobiliary



Citation: Biernat, M.M.; Wróbel, T. Bacterial Infection and Non-Hodgkin B-Cell Lymphoma: Interactions between Pathogen, Host and the Tumor Environment. *Int. J. Mol. Sci.* 2021, *22*, 7372. https://doi.org/ 10.3390/ijms22147372

Academic Editor: Klaus Brandenburg

Received: 31 May 2021 Accepted: 7 July 2021 Published: 9 July 2021

Publisher's Note: MDPI stays neutral with regard to jurisdictional claims in published maps and institutional affiliations.



Copyright: © 2021 by the authors. Licensee MDPI, Basel, Switzerland. This article is an open access article distributed under the terms and conditions of the Creative Commons Attribution (CC BY) license (https:// creativecommons.org/licenses/by/ 4.0/). carcinoma, *Citrobacter rodentium* that can be a leading cause of human colorectal cancer, *Mycobacterium tuberculosis* which associates with lung cancer and two periopathogenic species *Fusobacterium nucleatum* and *Porphyromonas gingivalis* that play an important role in the development of colorectal and pancreatic cancer [6–8]. Some research also demonstrated the role of infections caused by bacteria, such as *Streptococcus* sp., *Peptostreptococcus* sp., *Prevotella* sp., *Fusobacterium* sp., *Porphyromonas gingivalis*, and *Capnocytophaga gingivalis* in the pathogenesis of oral cancer [8].

The role of infectious agents in the development of NHL has been studied for many years. The hypothesis that an infectious agent may initiate chronic inflammation, and therefore be the background of B lymphocyte transformation and lymphomagenesis has been raised in recent years [9–11]. Viruses, like EBV, HTLV-1, HIV, HCV and parasites, like *Plasmodium falciparum* have been linked to the development of lymphomas. Bacteria have been shown to be carcinogens and tumor promoters and can take part in tumorigenesis by activating various intracellular signaling pathways, modulating apoptosis and cell proliferation [12]. The complex relationship between these three components occurs when the cells of the immune system are at risk of malignant transformation, particularly in the case of lymphomas [13]. The association of chronic Helicobacter pylori (H. pylori) infection with MALT lymphoma, Borrelia burgdorferi with cutaneous MALT lymphoma and Chlamydophila psittaci with ocular adnexal MALT lymphoma is well documented [9,14]. Recent studies indicate that the list of infectious agents should be revised to include others that may also be relevant in B-cell lymphogenesis such as Coxiella burnetti, Campylobacter jejuni, Achromobacter xylosoxidans, and Escherichia coli [14]. Lymphogenesis is a complex process that can be influenced by many factors, not only tumor-dependent but also host-dependent, environmental, and epigenetic factors. Infectious agents can interact in complex ways with all these factors to promote tumor development and progression [15].

The aim of this review is to summarize the current literature on infectious bacterial agents associated with NHL, and to discuss their role in lymphogenesis taking into account the interaction between infectious agents and host factors, tumor environment and genetic factors.

2. Role of Bacteria in Gastrointestinal Lymphoma

2.1. H. pylori and MALT, DLBCL, and Burkitt lymphoma

H. pylori infection affects more than half of the world's population. In approximately 10–20% of infected individuals, it manifests as chronic gastritis and ulcers, and in only less than 1% does it lead to gastric cancer or MALT lymphoma [16]. Although the role of H. pylori in the development of adenocarcinoma is well documented and the bacterium has been recognized as a class I carcinogen, it is still not entirely clear why only a small percentage of infected individuals trigger carcinogenesis and develop gastric cancer and MALT lymphomas [17,18]. Gastric MALT lymphoma is a low-grade NHL, and is known to be a consequence of chronic inflammatory processes induced by *H. pylori* [9,19]. Intensive research in recent years using modern molecular techniques along with cellular and animal models has demonstrated the importance of *H. pylori* as a carcinogen and has greatly expanded the knowledge of the interaction of these spiral bacteria on the lymphoproliferative processes [20–22]. The pathogenesis of *H. pylori*-dependent chronic gastritis leading to metaplasia and activation of the carcinogenic processes is still the subject of intense research. H. pylori has unique properties that allow it to colonize the human gastric mucosa for extended periods of time [23]. The most important virulence factors are the CagA protein and the VacA toxin [20]. The CagA protein induces epithelial cells to secrete interleukin 8 (IL-8) through activation of NF-κB [20,23]. CagA is then transported into gastric epithelial cells through the type IV secretion system (TFSS), where Src and Abl family kinases can phosphorylate the tyrosine residues of the EPIYA (Glu-Pro-Ile-Tyr-Ala) fragment of CagA. After phosphorylation, CagA binds to Src homology-2 domain phosphatase (SHP-2) and modulates multiple signaling pathways by activation of endoplasmic reticulum kinases (ERK), the p38 mitogen-activated protein kinase (MAPK), and

an increase in the expression of Bcl-2 and Bcl-XL [24,25]. Activation of these signaling pathways causes changes in cell structure and architecture leading to reorganization of the actin cytoskeleton, cell elongation, disruption of B lymphocyte apoptosis and increased proliferation [20,25,26]. The CagA protein also affects the JAK-STAT signaling pathway through IL-3 secretion, which suppresses the proliferation of B-lymphocytes (Figure 1). However, the role of JAK-STAT signaling, as induced by CagA in the lymphogenesis of gastric MALT lymphoma, needs further research [26]. Interestingly, the role of CagA in lymphogenesis has been demonstrated in investigations examining tissue samples taken from patients suffering from gastric MALT lymphoma and DLBCL [27]. However, there is some debate surrounding whether the strains expressing the CagA protein are mainly associated with gastric DLBCL, and less frequently with gastric MALT lymphoma [28,29].

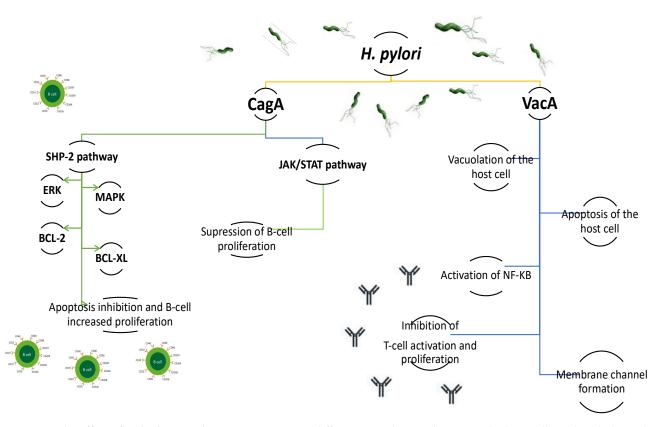

Figure 1. The effect of *Helicobacter pylori* CagA protein on different signaling pathways in the host cells and pathological changes caused by VacA toxin in the host cells. HP-2: Src homology-2 domain phosphatase; ERK: endoplasmic reticulum kinase; MAPK: p38 mitogen-activated protein kinase; BCL-2: B cell lymphoma-2 protein; BCL-XL: B cell lymphoma- XL protein; JAK/STAT pathway: Janus Kinase/Signal Transducer and Activator of Transcription pathway; NFKB: nuclear factor kappa B.

VacA cytotoxin can form intracellular vacuoles, leading to damage and disintegration of gastric epithelial cells. The activity of different VacA toxin alleles affects its cytotoxicity [30]. *H. pylori* strains housing the *vacAm2* allele were less biologically active in vivo, and less vacuolating in vitro; these strains are thought to be the predominant form in patients with gastric MALT lymphoma. Furthermore, the *H. pylori* strains possessing the *vacAs1m2* genotype associated with *iceA1* variants were found in MALT lymphoma patients at levels 5 times that of chronic gastritis [31]. Studies on overexpression of the p52 fragment of VacA toxin show that VacA induces the production of TNF-alpha, Il-1beta, nitric oxide, and oxygen radicals in THP-1 cells, and induces cell apoptosis (Figure 1). Additionally, it causes activation of NF- κ B, which triggers a cascade of reactions leading to the secretion of pro-inflammatory cytokines and cell apoptosis [32]. The VacA cytotoxin also depolarizes the cell membrane, alters mitochondrial membrane permeability, disrupts endosome and lysosome function, activates tumor process kinases, and inhibits antigen presentation and T cell activity [33,34].

2.2. H. pylori and Host Factors in Gastric Lymphogenesis

Research conducted in recent years has demonstrated that *H. pylori* colonization is crucial in the early phase of lymphogenesis (Figure 2) [35–37]. Chronic H. pylori infection induces the secretion of pro-inflammatory cytokines by macrophages and dendritic cells, such as interleukin-1 beta (IL-1 β), TNF- α , IL-8 and IL-6, and allows differentiation of Th1 and Th17 cells, which are involved in establishing persistent inflammation [38]. In gastric MALT-lymphoma, H. pylori-induced antigenic stimulation results in the formation of T-cell infiltrates that invade and destroy gastric glands [39]. These reactive Th1 CD4⁺ lymphocytes produce high levels of IFN- γ , and facilitate the proliferation of neoplastic B cells through CD40L-CD40 co-stimulation, and the secretion of Th2 cytokines including IL-4 [40]. The majority of CD4⁺ T-cells are suppressive CD25⁺ forkhead box P3 (FOXP3)⁺ regulatory T-cells (Tregs), which are themselves recruited by tumor B-cells; it has been suggested that higher numbers of tumor-infiltrating FOXP3⁺ cells are associated with better response to *H. pylori* eradiation therapy [41]. Recent findings indicated that a proliferationinducing ligand (APRIL) expressed by neutrophils, eosinophils and tumor-infiltrating macrophages seems to be important for gastric lymphogenesis induced by *H. pylori* [42]. Recently, Blosse et al. characterized the inflammatory response associated with gastric MALT lymphoma in the stomach of transgenic C57BL/6 mice, and additionally found APRIL-producing eosinophilic polynuclear cells in the lymphoid infiltrates of patients with gastric MALT lymphoma [39]. The authors have demonstrated that the T_{reg}-balanced inflammatory environment is an important contributor to gastric lymphogenesis [39]. In recent years, studies have examined the role of the PD-1 pathway in the context of H. pylori colonization, and T-cell dysfunction and PD-1 expression have been observed in these patients [43]. High levels of PD-L1 were found in human gastric biopsies taken from patients infected with *H. pylori*, when compared to *H. pylori* negative controls [44]. Shen et al. have demonstrated that the PD-1/PD-L1 checkpoint is involved in intraepithelial neoplasia and early-stage gastric cancer [45]. Furthermore, Holokai et al. hypothesized that *H. pylori*-induced PD-L1 expression within the gastric epithelium is mediated by the Shh signaling pathway during infection. The authors demonstrated that metaplastic cells may survive chronic inflammation by expressing the immunosuppressive ligand PD-L1, which would account for the persistence of the infection and progression to cancer [46]. The role of *H. pylori*-induced PD-L1 expression in lymphogenesis needs to be determined, especially in the context of new therapeutic options such as PD-1 and PD-L1 inhibitors, that act to control the immune checkpoints.

Previous observations on lymphogenesis have shown that host factors may also be important in the development of MALT lymphomas. It has been demonstrated that polymorphisms in TNF- α , GSTT1 and CTLA4 genes are associated with the risk of gastric MALT lymphoma [26]. Moreover, polymorphism of IL-22 was also associated with the susceptibility to gastric MALT lymphoma (Figure 2) [47]. Liao demonstrated that the C allele at rs1179246, C allele at rs2227485, A allele at rs4913428, A allele at rs1026788 and T allele at rs7314777 were significantly associated with increased risks of the disease, and the pattern of IL-22 expression in gastric mucosa predicted treatment responses to *H. pylori* eradication in patients with *H. pylori*-induced gastric MALT lymphoma [47]. These findings suggest that host factors and their alterations may be crucial for the pathogenesis of MALT lymphomas.

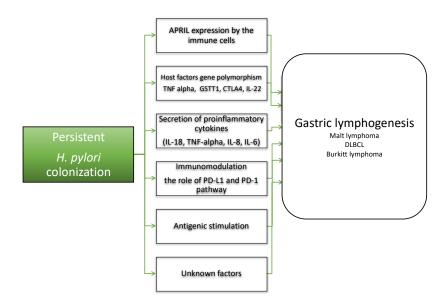

Figure 2. Involvement of *Helicobacter pylori* in gastric lymphogenesis. The complex relationship between pathogen-related events, host factors and immune mechanisms plays a key role in the development of gastric lymphoma. APRIL: a proliferation-inducing ligand; TNF alpha: Tumor Necrosis Factor α ; GSTT1: glutathione s-transferases theta 1, CTLA4: Cytotoxic T-lymphocyte-associated protein 4; IL-22: interleukin-22; IL-18: interleukin-18; IL-8: interleukin-8; IL-6: interleukin-6; PD-L1: programmed death-ligand 1; PD-1: Programmed cell death protein 1; MALT: mucosa-associated lymphoid tissue lymphoma; DLBCL: diffuse large B-cell lymphoma.

2.3. The Role of Epigenetic Factors and Molecular Factors in Gastric Lymphogenesis

The mechanisms underlying the progression of gastric MALT lymphomas are less clear, and are currently the subject of intensive research. It has been suggested that in later phases of the disease process there are some other factors, such as host, genetic and molecular factors, as well as changes in the tumor microenvironment, making the role of *H. pylori* is less relevant than during the initial stages of the disease [26,48]. Tumor progression is now known to be driven by an interaction between B-cell receptor (BCR)derived signals and T-helper (T_h) cell signals [42]. Moreover, it has been shown that chemokine receptors play a crucial role in malignant B-cell migration and transformation. It has been has found that the expression of the chemokine receptor, CXCR3 and its ligand Mig, which is expressed on activated T-cells and malignant B-cells, may be correlated with the metastatic migration of neoplastic B-cells into other organs. It has been suggested that this migration may indicate a loss of dependence on *H. pylori* and progression to advancedstage MALT lymphoma [26]. Deutsch et al. further suggested that the development of gastric MALT lymphoma is associated with increased CCR7, CXCR3 and CXCR7 expression and a loss of CXCR4. Transformation of gastric MALT lymphoma to extranodal DLBCL was accompanied by significant upregulation of chemokine receptors CCR1, CCR5, CCR8, CCR9, CXCR6, CXCR7 and XCR1 [49].

Epigenetic and genetic changes are also involved in lymphogenesis. Recent reports in murine models have revealed that micro RNA (miR), small non-coding RNA molecules play important roles in the regulation of cellular proliferation and apoptosis. Blosse et al. have demonstrated that miR-155, miR-150, miR-196a and miR-138 are upregulated, whereas miR-7 and miR-153 are downregulated in gastric lymphomagenesis in human samples compared to gastritis control samples [50]. In addition, it was found that the expression of miR-203 and its target ABL1 was dysregulated in MALT lymphoma biopsy samples [51]. miR-155 deserves special attention, as it plays a crucial role in the regulation of inflammation and immune responses. In vivo animal experiments have shown that miR-155 is necessary to control *H. pylori* infection through Th1 and Th17 responses contributing to bacterial persistence [50]. Furthermore, it has been demonstrated to be expressed at much higher levels in *H. pylori*-independent tumors than in *H. pylori*-dependent tumors [26,52].

These findings indicate that miRs are important molecules in the tumor environment, however further studies are needed in order to clarify the exact mechanism of miR dysregulation in lymphogenesis. Other studies highlight that epigenetic modifications through chromatin and DNA methylation are key events in the progression of the early stages of MALT lymphoma [26]. It was demonstrated that *H. pylori* causes DNA methylation and hypermethylation of the CpG islands, which result in the deletion and loss of expression of tumor suppressor genes [53]. Park et al. have demonstrated that the methylation of the cyclin-dependent kinase inhibitor p16^{INK4A} occurred in 75% of patients with gastric MALT lymphoma and it was more frequently in T (11:18) (q21;q21)-negative gastric MALT lymphomas [54]. Aberrant CpG methylation within certain genes, such as p16, MGMT and MINT31, was associated with *H. pylori* infection [26].

In light of the above, it cannot be excluded that other species of the *Helicobacter* genus, such as *Helicobacter heilmannii*, and gut microbiota interactions with *H. pylori* do not play important roles in lymphogenesis [55,56]. Recent studies have focused on intestinal microbes that may have impacts on local and distant tumor formation through disturbances in the ratio of its components, infection, microbial products or by modulating tumor immunosurveillance, however, the exact role of microbiota is not entirely clear [57,58].

2.4. H. pylori Eradication in B-Cell Lymphomas

Based on ESMO guidelines and Maastricht consensus recommendations, eradication of *H. pylori* infection using a combination of antibiotics and proton-pump inhibitors (PPI) for 7 days is the first-line treatment of gastric MALT lymphoma [59,60]. Epidemiological and clinical studies conducted over a number of years demonstrated regression of infiltrative lesions following H. pylori eradication in 60–90% of patients with low-grade gastric MALT lymphomas or early-stage DLBCL [20,61,62]. Based on clinical observations, eradication therapy is usually recommended for *H. pylori*-positive lymphomas but is also indicated in *H. pylori*-negative lymphomas, showing response rates of 83% [19,60,62]. Regression of submucosa localized lymphoma infiltrates has been reported in more than 80% of cases, whereas regression was present in around 50% of cases with deeper invasion [63]. In a study conducted by Moleiro et al., it was demonstrated that relapse occurred in 14% of the patients after a mean period of 21 months [64]. The authors indicated that relapse rates were higher in patients with *H. pylori* re-infection, in cases where more than one eradication regimen was used, and in cases with lymphomas localized in the corpus [64]. Based on the latest Maastricht consensus as the first line of empirical therapy, bismuthbased quadruple therapy or concomitant quadruple therapy can be used [60]. Due to insufficient numbers of prospective clinical studies, the optimal therapy regimens for gastric lymphomas with or without *H. pylori* infection have not been determined [19,65]. Other treatment options, including radiotherapy, chemotherapy and immunotherapy should be considered in all patients who do not respond to eradication therapy, or in patients with *H. pylori*-negative lymphomas. Moreover, similar recommendations should be made for patients with the presence of tumors housing the T (11;18) translocation that are less susceptible to eradication treatment. An emerging problem in all regions of the world is the increasing *H. pylori* antibiotic resistance, particularly to clarithromycin. This means that clarithromycin-based treatment cannot be considered without a further testing regime to see whether the organisms are sensitive [66,67]. Resistance of *H. pylori* strains to various antibiotics, mainly clarithromycin and levofloxacin, may be the one of the reasons for treatment failure.

There are some findings demonstrating that the lack of tumor regression after eradication therapy may be related to a complex process of multiple changes in the tumor immunological environment, such as lack of macrophage activity, upregulated expression of p-SHP, p-ERK, and Bcl-XL, nuclear translocation of NFATc1, and CD56+ NK cell activity. The member of the nuclear factor of the activated T cell family, NFATc1 has been detected in B-cell lymphomas, such as Burkitt lymphoma, Hodgkin lymphoma, and MALT lymphoma and it is supposed to be involved in lymphogenesis [26].

2.5. H. pylori and Gastric DLBCL

The association between *H. pylori* infection and DLBCL localized in the gastrointestinal tract has been theorized for a long time. DLBCL is the most common subtype of NHL and comprises a heterogeneous group of tumors. Among extra-nodal manifestations, primary gastrointestinal lymphomas are the most common presentation [63,68]. In some cases, MALT lymphoma may gradually progress to an aggressive DLBCL. For many years it was believed that MALT lymphoma is H. pylori-dependent and that this is lost with a high-grade transformation, but many reports published so far have demonstrated *H. pylori* dependence in both low-grade and high-grade gastric MALT lymphomas [28,29,69]. According to the WHO classification from 2016, it is recommended that when gastric MALT lymphoma patients demonstrate transformation into large-cell lymphoma, they should be re-classified as DLBCL; a distinct classification from de novo DLBCL, without histological infiltration of centrocyte-like cells in the lamina propria, and typical lympho-epithelial lesions [3,63,68]. H. pylori eradication is not a standard treatment for primary gastric DLBCL, however, some prospective studies have shown the regression of H. pylori-positive early stage (Lugano stage IE or II1) gastric DLBCL lymphoma after *H. pylori* eradication and complete response in two-thirds of patients [70]. Moreover, it was demonstrated by Kuo et al. that in all patients with *H. pylori*-positive DLBCL successfully treated with first-line eradication treatment, the overall survival was significantly higher than in *H. pylori*-negative DLBCL cases (76.1% vs. 39.8%, p < 0.001) [71]. Interestingly, it was suggested that *H. pylori*dependent gastric DLBCL possessed better overall survival than H. pylori-independent cases [71]. In the study published recently, Ben Younes et al. highlighted the role of the AKT signaling pathway in H. pylori-induced tumorigenesis and progression of MALT lymphoma into DLBCL [68]. The authors indicated that CagA localization in B-cells may predispose them to accumulate multiple genetic and epigenetic changes leading to loss of PTEN and/or cyclin A2 overexpression which were significantly associated with consecutive AKT activation [68]. Moreover, recent findings reported by Tsai et al. further demonstrate that most H. pylori-dependent tumors express CagA and BCL10, and CagA expression in post-*H. pylori* eradication biopsies is downregulated [70]. The authors pointed out that immunohistochemical assays for nuclear BCL-10 or NK-κB (p65) and CagA expression can help to predict *H. pylori* dependence in patients with early-stage gastric MALT lymphoma and gastric DLBCL (MALT) who receive first-line eradication treatment [70]. Researchers have also shown that some patients diagnosed with de novo DLBCL achieved complete remission after H. pylori eradication [69]. Moreover, Cheng et al. have demonstrated that positive *H. pylori* status was associated with better prognosis in patients with gastric de novo DLBCL [72]. Nevertheless, DLBCL is an aggressive tumor that may progress rapidly, and in some cases, relapses or progression after eradication treatment have been reported. This highlights that further studies are needed to help to stratify the group of patients with the risk of progression, to establish when *H. pylori* eradication therapy can be safely recommended and when and in which group of patients other treatment strategies should be implemented.

2.6. H. pylori and Burkitt Lymphoma

There are few cases in the literature, presented mainly as case reports, which demonstrate patients with gastric Burkitt lymphoma associated with *H. pylori* infection [73–77]. Burkitt lymphoma is a very aggressive type of NHL that is commonly localized in the gastrointestinal tract, although rarely in the stomach. While gastric Burkitt lymphoma in adults has a very low incidence, in children, its occurrence is even rarer. Most reports on the relationship between *H. pylori* and gastric Burkitt lymphoma presented cases of patients with a tumor mass primarily restricted to the stomach [74–76]. The possible role of *H. pylori* infection in the pathogenesis of Burkitt lymphoma pathogenesis needs to be evaluated, and some authors have speculated of a possible link related to the host immune response to CagA or other *H. pylori* virulence factors [76]. Another hypothesis is that gastric Burkitt lymphoma shares common developmental pathways with MALT lymphoma of the stomach [77]. The relationship between plasmocytomas and *H. pylori*, and more specifically the disappearance of these tumors after eradication treatment has also been reported [78].

2.7. Campylobacter jejuni and IPSID

Campylobacter jejuni (*C. jejuni*) is a microaerophilic Gram-negative bacillus that is responsible for asymptomatic carrier and mild, self-limiting gastroenteritis. However, more severe infections can lead to sepsis, and it is a known initiating agent of autoimmune diseases such as Guillain-Barre syndrome and reactive arthritis. Infection is quite common in humans worldwide and is associated with the consumption of contaminated food, mainly poultry and dairy products. Chronic antigenic stimulation in the course of campylobacteriosis has been linked to immunoproliferative small intestine lymphoma (IPSID), also known as alpha chain disease (ACD) [19,53]. This disease is classified as a variant of MALT which is localized primarily in the small intestine, but can be also detected in the stomach, colon, rectum, mesenteric lymph nodes, as well as other organs [79]. The disease has been described in young adults from the developing world, including India, the Mediterranean Basin, the Middle East, Africa, and South America, where low socioeconomic status, poor sanitation, malnutrition, and frequent enteric infections are common [80]. The disease is characterized by lymphoplasmocytic intestinal infiltrates with monotypic α -heavy chain expression. The pathogenesis is poorly understood and the association of *C. jejuni* infection with the development of infiltrative lesions is based on the detection of the genetic material of these bacteria in tissue from IPSID patients [81,82]. Moreover, clinical observations have shown the regression of infiltrative lesions in the course of IPSID, mainly from the macrolide or tetracycline group combined with antiparasitic drugs [81]. Nevertheless, the disease may progress from early plasmocytic lesions of low malignancy to a high-stage immunoblastic disease [19,80]. Cases of plasmoblastic lymphoma and DLBCL as progressions of IPSID have also been described [80,83]. The exact mechanism by which C. jejuni may contribute to the development of IPSID lesions is not clear. Some authors have hypothesized a role for C. jejuni CDT cytotoxin. It can be speculated that, as in the case of *H. pylori*, CDT-vacuolating cytotoxin enables the destruction of intestinal villi and invasion of the intestinal mucosa. Furthermore, CDT toxin leads to DNA damage as demonstrated in mouse models [84]. It has been demonstrated that cells exposed to CDT-DNA damaging agents suffer extensive genetic modifications that could cause apoptosis; hence, researchers speculate that the human clinical isolate C. jejuni 81–176 is able to promote colorectal cancer [85]. Adhesion of bacteria to endothelial cells in most cases leads to a strong immune response. However, it seems that, similar to H. pylori, Campylobacter infection can lead to asymptomatic fecal carriage in immunocompromized hosts [82]. The role of C. jejuni in intestinal lymphogenesis requires further investigation, along with a host of other pathogenic bacteria associated with the development of IPSID, such as Campylobacter coli, H. pylori, Vibrio fluvialis, Escherichia coli [80].

3. Role of Bacteria in Skin and Ocular NHL Lymphomas

3.1. Borrelia burgdorferi and Cutaneous NHL

Primary cutaneous NHL represent the second most common location of NHL after lymphomas in the gastrointestinal tract, with B-cell lymphomas accounting for approximately 30% of all cutaneous lymphomas. The association of *Borrelia burgdorferi* infection with the development of indolent lymphomas such as cutaneous MZL and follicular lymphoma (FL), but also aggressive lymphomas such as DLBCL with cutaneous localization and Mantle cell lymphoma has been described [86]. *Borrelia burgodorferi* is a spiral bacterium responsible for Lyme disease and the spirochetes are transmitted by *Ixodes damini* ticks. Chronic infection in the course of Lyme borreliosis such as acrodermatitis chronica atrophica, and polyradiculoneuritis may lead to the development of B-cell lymphomas. The DNA of *Borrelia burgdorferi* has been detected in biopsy samples of patients from Europe and Australia diagnosed with cutaneous MALT lymphomas and also in tissue samples from patients diagnosed with FL and DLBCL [14,53]. Furthermore, clinical observations from case reports of patients with low-stage cutaneous MALT lymphoma treated with antibiotics alone, mainly from the cephalosporin and tetracycline groups, led to regression of infiltrative lesions [5,86]. Based on these reports, therapy with oral antibiotics is currently acceptable as first-line treatment [87]. Travaglino et al., in a meta-analysis, showed that *Borrelia burgdorferi* was significantly associated with primary cutaneous lymphoma in endemic areas such as North American and Europe (from southern Scandinavia into the northern Mediterranean countries of Italy, Spain, and Greece, east from the British Isles into central Russia and the northeastern and north-central United States) [86,88]. It seems that in the course of local *Borrelia* infection, atypical lymphoid follicles are formed in the skin, and lymphocytes may further infiltrate the dermis and produce borrelial "lymphocytoma" which can be difficult to distinguish histologically from MZL. There are data demonstrating that persistent inflammation in the course of *Borrelia* infection may lead to monoclonal B-cell proliferation and BCL-2 protein expression [89,90]. Cutenous MALT may be associated with *Borrelia* afzelii, following the presentation of a case report [91]. However, the role of other *Borrelia* species in the development of B-cell lymphoma is still controversial.

3.2. Chlamydophila psittaci (Ch. psittaci) and Ocular MALT

Another example of the relationship between the inflammatory process induced by intracellular bacteria and lymphogenesis is the association of Chlamydophila species with ocular adnexal lymphoma. Ocular adnexal MALT lymphomas account for approximately 5–15% of all MALT lymphomas and their incidence is increasing in recent years [92]. The prevalence is highest in elderly patients older than 65 years of age, living in rural areas with a history of chronic conjunctivitis [53]. The lymphoma lesions occur principally in the conjunctiva, orbital soft tissue, and lachrymal apparatus, with bilateral involvement in 10–15% of cases without ocular infiltration [53,93]. The etiology of ocular adnexal MALT lymphoma is currently unknown, and observations have yielded conflicting results. Some reports demonstrated the presence of *Ch. psittaci* DNA in 11–87% of biopsy samples from patients in different geographical regions [92-94]. However, and conflicting with the previous research, Zang et al. did not confirm the association between Ch. psittaci and ocular lymphomas [95]. In a recent meta-analysis, Travaglino et al. showed that the prevalence of Chlamydia in patients with lymphoma varies widely, being most common in Korea and Italy [92]. Furthermore, these authors demonstrated that not only was Ch. psittaci detected in tissues in the course of ocular adnexal lymphoma but also *Ch. pneumoniae* in patients in China and Ch. trachomatis in patients in Great Britain [92]. It has been speculated that Chlamydia may play a role in the development of MALT lymphoma of other sites, such as the lung, skin, uterus, bowel, and stomach [92,93,96]. Chlamydia was isolated from conjunctival swabs and from blood samples taken from patients with lymphoma [14,97]. Chlamydia is intracellular bacteria that infect humans through contact with infected birds, most commonly leading to asymptomatic infections, but can also cause chronic conjunctivitis, pneumonia, hepatitis, and pericarditis [14,94]. The properties of Chlamydia that allow it to establish persistent infections are related to their complex developmental cycle and their occurrence in three forms: elementary body (EB), which is its metabolically inactive infectious form, metabolically active intracellular growth stage form called the reticulate body (RB) and intermediate body (IB). The ability of the bacteria to modify their life cycle in response to a changing environment leads to resistance of the infected cell to apoptosis [97,98]. However, a link between chlamydial life cycle and lymphogenesis needs to be established. Persistent infections that induced polyclonal B-cell expansion and proliferation were evaluated by detection of somatically hypermutated immunoglobulin genes with an ongoing mutations pattern. Moreover, chronic antigenic stimulation may lead to chromosomal abnormalities with genetic and epigenetic alterations resulting in activation of the NF-KB pathway [98,99]. Persistent infection leads to the formation of cells that gradually become independent of their involvement in the microenvironment. Chronic stimulation due to Ch. psittaci infection may be favored by molecular mimicry, as Ch. psittaci is able to induce immune reactions that cross-react with the host self-antigens, leading to

a failure to eliminate the pathogen and induce lymphogenesis [26,98]. Furthermore, the progression of OAMZL to the more aggressive DLBCL may be independent of chronic antigenic stimulation provided by the microorganism and instead be induced by mutations of tumor suppressor genes such as p53 and p16 [26,98,99].

Considering the fact that both the type of lymphoma and *Ch. psittaci* infection are rare diseases, there is currently no universal recommendation regarding the therapeutic approach. Often the lesions are located superficially, indolent and rarely lead to progression to more malignant types of lymphoma. Regression of lesions after antibiotic therapy with doxycycline was observed in 65% of patients in randomized control trials phase II [100]. Other treatment options include surgery and observation, radiotherapy, immunotherapy, radioimmunotherapy and immunomodulating agents in relapsed cases [97,98].

4. Role of Bacteria in Pulmonary Lymphogenesis

Pulmonary MALT-tissue lymphoma also known as bronchial-associated lymphoid tissue (BALT) lymphoma, is the most common B-cell lymphoma in lungs, and the prevalence of this type of disease accounts for 7–8% of all MALT types [101]. Considering that chronic inflammatory and autoimmune disorders play an important role in the pathogenesis of these lymphomas, a link between various micro-organisms and pulmonary MALT lymphoma has been sought, but so far the clear link with a particular infectious agent has not been identified. This disease is characterized by a slow-growing tumor, which infiltrates epithelial tissue and forms lympho-epithelial lesions. The disease, in most cases and as in other localizations of extranodal MALT lymphomas, is limited (IE or IIE) and a specific but relatively rare cytogenetic aberration for MALT lymphomas is T (11;18) (q21;q21), which is found in approximately 30–50% of MALT lymphomas with gastrointestinal and pulmonary localizations [101].

Achromobacter xylosoxidans and BALT

Achromobacter xylosoxidans is one candidate pathogen associated with pulmonary MALT, however recent work on the association of this bacterium with lymphogenesis brings conflicting results. Adam et al. examined lung tissue from 124 European patients with pulmonary MALT and genetic material of a Gram-negative rod from the Alcaligenes family was detected in 46% of patients vs. 18% in controls, with a significant difference in the prevalence rate for the different geographic regions, ranging from 33% to 67% [102]. In another study from a Japanese cohort analyzing tissue samples from 52 patients with pulmonary MALT and 18 patients of pulmonary DLBCL, the presence of Achromobacter xylosoxidans DNA was found only in 11% of DLBCL cases and 2% of BALT cases. The authors of the second paper speculated that differences in the prevalence of this bacterium between Europe and Asia may significantly affect the results of the analysis. Moreover, the diagnosis of pulmonary MALT itself is an important issue and may be difficult as it requires histopathological confirmation of clonal proliferation in all BALT cases to differentiate it from reactive lymphoid hyperplasia [103]. Achromobacter xylosoxidans is an opportunistic bacterium, with a low virulent potential although is very frequently resistant to antibiotics. The pathogen is usually isolated from patients with cystic fibrosis [104]. Clinical manifestations of infection are seen mainly in immunocompromised patients and include pneumonia, urinary tract infections, meningitis, and sepsis [104]. The question of whether this bacterium will be like H. pylori in gastric MALT is still open. In contrast, a recent metagenomic study by Borie et al. found no evidence that any bacterial, fungal, viral or parasitic pathogen is associated with pulmonary MALT [105].

The association between BALT and other bacterial pathogens such as Mycobacterium tuberculosis, Mycobacterium avium, Chlamydophila pneumoniae, Chlamydia trachomatis, Chlamydophila psittaci and Mycoplasma pneumoniae has been suggested [93,106,107]. Two cases of successful antibiotic therapy with clarithromycin for the treatment of BALT are described [108]. The role of infections in the development of BALT remains unclear. Some authors suggest the role of some pre-existing autoimmune disorders such as Sjögren's

syndrome, reactive arthritis or Hashimoto's thryroiditis. Because of the rarity of these types of lymphoma and the indolent clinical course, the optimal treatment strategies are not well defined and include surgery, radiation, chemotherapy and immunotherapy [109,110].

5. Escherichia coli and Primary Bladder MALT

Another pathogen that may also be associated with MALT lymphomas is Escherichia coli (E. coli). Recurrent infections with these bacteria have been reported in patients with primary bladder MALT lymphoma, an exceedingly rare form of lymphoma [111]. Based on the literature, 58 patients with this type of lymphoma were found, mainly from Asia and the UK with female predominance. A case of MALT lymphoma in the stomach and bladder was also described [111,112]. Chronic, recurrent cystitis of E. coli etiology has been observed in approximately 30% of patients, and it can be speculated that persistent cystitis is a necessary precursor of lymphoma. There are no treatment guidelines, with surgical excision, chemotherapy, radiation, or combined modality being utilized [111,113]. Furthermore, some patients were successfully treated with antibiotics [111,114,115]. E. coli is a Gram-negative rod-shaped bacterium. *E.coli* harmless strains are part of the natural bacterial microflora of the human body and they colonize the human digestive tract but there are also pathogenic *E. coli* strains responsible for many infections, including those of the urinary tract infections, wounds, pneumonia, diarrhea, meningitis and sepsis. Uropathogenic E. coli (UPEC) strains can permanently colonize the urinary tract, leading to an acute inflammatory process in about 70% of cases. More importantly, these strains can also lead to recurrent and persistent infections [116]. It is not entirely clear why some strains can invade the bladder mucosa and others cannot, and further research is needed on the exact mechanism of complex interactions of E. coli with host cells. In vitro studies have shown that UPEC E. coli strains through virulence factors, mainly adhesins, toxins, complex iron-uptake systems, and immune evasion strategies, have the ability to persist intracellularly in bone marrow-derived macrophages and uroepithelial cells and establish long-term infection [116,117]. UPEC are able to exist in intracellular bacteria communities, and inhibit the immune response by actively blocking TLR-4 signaling, NF-KB activity and pro-inflammatory cytokine production in urothelial cells [117]. However, the exact mechanisms of E. coli's role in lymphogenesis require further study. Given that E. coli infection is common worldwide, as is *H. pylori*, whereas the incidence of primary bladder MALT lymphoma is very rare, the role of this bacterium in the formation of bladder MALT lymphoma requires further investigation.

6. Coxiella burnetii (C. burnetii) and Various NHL

The list of bacterial pathogens involved in lymphogenesis has also recently included C. burnetii, the Gram-negative intracellular pathogen responsible for Q fever [118]. The role of this bacterium in the development of DLBCL and other NHL lymphomas was first reported in 2016, when C. burnetii lymphadenitis and hemophogocytic syndrome was linked to NHL lymphomas, such as DLBCL, MALT-lymphoma, FL, Mantle cell lymphoma and chronic lymphocytic leukemia [14]. C. burnetii infection is primarily zoonotic, acquired by respiratory droplets and is mainly asymptomatic in humans, however acute infection may manifest as flu-like illness, pneumonia, hepatitis, and a small percentage of patients may develop persistent infection which manifests as endocarditis, vasculitis, and lymphadenitis. C. burnetii was detected in monocytes, macrophages and dendritic cells in both chronic lesions such as granulomas and in NHL lesions. The role of *C. burnetii* in the pathogenesis of NHL is not fully understood. C. burnetii DNA was present in about 36% of cases with NHL vs. 8% of controls but this difference was not statistically significant [118]. It has been speculated that the risk of NHL could be increased after exposure to C. burnetii. Research into the relationship between this infection and NHL has been conducted in the Netherlands, where an outbreak of Q fever was reported between 2007 and 2010. The median time between primary C. burnetii infection and NHL diagnosis was 8 months, and the most common forms of lymphoma were CLL. Moreover, Melanotte et al. reported that

Q fever most commonly preceded DLBCL and mantle cell lymphoma [118,119]. According to the latest data, 45 cases of NHL associated with C. burnetii persistent infection have been described so far [14]. It has been reported that persistent Q fever is associated with an altered Th1 response with defective production of IFN- γ and overproduction of proinflammatory cytokines IL-10 and IL-6 [120]. The authors demonstrated in murine models that, in the absence of T-bet, which is a transcription factor known to initiate and coordinate the gene expression program during Th1 differentiation and is crucial for clearance of intracellular pathogens, leads to defective bacterial control, persistent infection, and organ injury manifesting as an increased number of granulomas [120]. The same authors in another study showed that during the course of Q fever soluble E-cadherin (sE-cad) can be detected in the sera of patients, indicating that sE-cad can be considered as a marker of a metabolic disorder and/or bacterial invasion in the course of Q fever. The role of sE-cad as a tumorigenic co-factor was highlighted in the infections caused by H. pylori, that trigger gastric adenocarcinoma. The association between sE-cad release and the induction of NHL is unknown so far [120]. In another study conducted by Melanotte et al., it was demonstrated that patients with C. burnetii lymphadenitis presented significantly elevated levels of BCL2 and ETS1 mRNAs, which may indicate the upregulation of antiapoptotic processes and the fact that lymphadenitis might constitute a critical step towards lymphomagenesis [121]. The association of Q fever with NHL requires further study.

7. Conclusions

The involvement of various pathogens in the development of NHL remains an open topic. We cannot forget the proven role of other pathogens such as HIV, HCV, HTLV-1, and EBV which have a known oncogenic potential in the development of NHL (primary splenic MALT lymphoma, Burkitt lymphoma, DLBCL and others). Moreover, a parasite such as *Plasmodium falciparum* is also considered a co-factor with EBV in the development of Burkitt lymphoma. Studies on the role of infectious agents in the lymphogenesis of certain B-cell lymphomas show that diagnosis of these infections, particularly caused by *H. pylori*, *C. jejuni*, *Borrelia burgdorferi* and *Chlamydophila psittaci* among others, antibiotic therapy should be included in the diagnostic and treatment process (Table 1).

Pathogen	Type of Lymphoma	Localization
Helicobacter pylori	Gastric MALT lymphoma, EMZL, non-gastric MALT DLBCL lymphoma Burkitt lymphoma IPSID	Stomach, intestine
Campylobacter jejuni	IPSID	Intestine
Borrelia burgdorferi, Borrelia afzelii	MALT lymphoma	Skin
Chlamydophila psittaci	Ocular adnexal MALT lymphoma	Eye
Achromobacter xylosoxidans	BALT lymphoma	Lungs
Chlamydophila pneumoniae, Chlamydia trachomatis, Mycoplasma pneumoniae,	BALT lymphoma	Lungs
Mycobacterium tuberculosis, Mycobacterium avium	MALT lymphoma	Lungs
Eschericha coli	MALT lymphoma	Bladder
Coxiella burnetii	MALT lymphoma, DLBCL, FL, B-CLL	Various localizations

Table 1. The association of certain bacterial pathogens with B-cell non-Hodgkin Lymphoma.

MALT: mucosa-associated lymphoma tissue; EMZL: extranodal marginal-zone lymphoma, DLBCL: diffuse large B-cell lymphoma, IPSID: immunoproliferative small intestine lymphoma, BALT: bronchial-associated lymphoid tissue lymphoma, FL-follicular lymphoma, B-CLL: B-cell chronic lymphocytic leukemia.

On the other hand, it is also necessary to consider the role of other infectious agents, especially viruses in lymphogenesis. In addition, host and tumor genomics and in vitro studies will be important to identify other factors regarding the pathogenesis of lymphoma development and progression, such as novel prognostic markers, microbiota–host relationships and genetic factors affecting the tumor microenvironment (Figure 3).

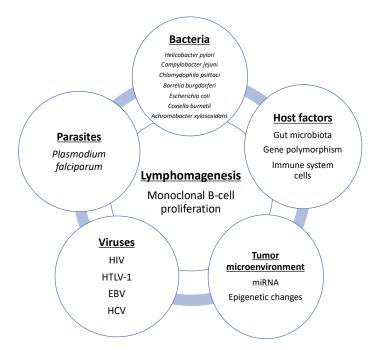

Figure 3. Known factors that play an important role in lymphomagenesis.

These important research challenges will be key to identifying new strategies for the treatment and prevention of B-cell lymphomas in the future.

Author Contributions: Conceptualization, M.M.B.; resources, M.M.B.; writing—original draft preparation, M.M.B.; writing—review and editing, M.M.B.; and T.W.; supervision, T.W. All authors have read and agreed to the published version of the manuscript.

Funding: This research received no external funding

Institutional Review Board Statement: Not applicable.

Informed Consent Statement: Not applicable.

Data Availability Statement: Not applicable.

Acknowledgments: We thank English native speaker Mark J. Hunt for the correction of the manuscript.

Conflicts of Interest: The authors declare no conflict of interest.

References

- Pratap, S.; Scordino, T.S. Molecular and cellular genetics of non-Hodgkin lymphoma: Diagnostic and prognostic implications. *Exp. Mol. Pathol.* 2019, 106, 44–51. [CrossRef] [PubMed]
- Sindel, A.; Al-Juhaishi, T.; Yazbeck, V. Marginal Zone Lymphoma: State-of-the-Art Treatment. *Curr. Treat. Options Oncol.* 2019, 5, 90. [CrossRef]
- Swerdlow, S.H.; Campo, E.; Pileri, S.A.; Harris, N.L.; Stein, H.; Siebert, R.; Advani, R.; Ghielmini, M.; Salles, G.A.; Zelenetz, A.D.; et al. The 2016 revision of the World Health Organization classification of lymphoid neoplasms. *Blood* 2016, 127, 2375–2390. [CrossRef]
- 4. Zucca, E.; Bertoni, F. The spectrum of MALT lymphoma at different sites: Biological and therapeutic relevance. *Blood* **2016**, *127*, 2082–2092. [CrossRef]
- Raderer, M.; Kiesewetter, B.; Ferreri, A.J. Clinicopathologic characteristics and treatment of marginal zone lymphoma of mucosaassociated lymphoid tissue (MALT lymphoma). CA Cancer J. Clin. 2016, 66, 153–171. [CrossRef] [PubMed]

- Laliani, G.; Ghasemian Sorboni, S.; Lari, R.; Yaghoubi, A.; Soleimanpour, S.; Khazaei, M.; Hasanian, S.M.; Avan, A. Bacteria and cancer: Different sides of the same coin. *Life Sci.* 2020, 1, 117398. [CrossRef] [PubMed]
- Rybojad, P.; Los, R.; Sawicki, M.; Tabarkiewicz, J.; Malm, A. Anaerobic bacteria colonizing the lower airways Anaerobic bacteria colonizing the lower airways in lung cancer patients in lung cancer patients. *Folia Histochem Cytobiol.* 2011, 49, 263–266. [CrossRef] [PubMed]
- 8. Karpiński, T.M. Role of Oral Microbiota in Cancer Development. *Microorganisms* 2019, 7, 20. [CrossRef] [PubMed]
- 9. Levine, A.M. Lymphomas and leukemias due to infectious organisms. Hematology 2012, 17 (Suppl. 1), S87–S89. [CrossRef]
- 10. Chiu, B.C.; Hou, N. Epidemiology and etiology of Non-Hodgkin lymphoma. Cancer Treat. Res. 2015, 165, 1–25.
- 11. Suarez, F.; Lecuit, M. Infection-associated non-Hodgkin lymphomas. Clin. Microbiol. Infect. 2015, 21, 991–997. [CrossRef] [PubMed]
- 12. Song, S.; Vuai, M.S.; Zhong, M. The role of bacteria in cancer therapy—Enemies in the past, but allies at present. *Infect. Agent Cancer* 2018, *13*, 9. [CrossRef]
- 13. Stevens, W.B.; Netea, M.G.; Kater, A.P.; van der Velden, W.J. 'Trained immunity': Consequences for lymphoid malignancies. *Haematologica* **2016**, *101*, 1460–1468. [CrossRef]
- 14. Melenotte, C.; Mezouar, S.; Mège, J.L.; Gorvel, J.P.; Kroemer, G.; Raoult, D. Bacterial infection and non-Hodgkin's lymphoma. *Crit. Rev. Microbiol.* **2020**, *46*, 270–287. [CrossRef] [PubMed]
- 15. Ferreri, A.J.; Ernberg, I.; Copie-Bergman, C. Infectious agents and lymphoma development: Molecular and clinical aspects. *J. Intern. Med.* **2009**, *265*, 421–438. [CrossRef] [PubMed]
- 16. Andersen, L.P. Colonization and infection by Helicobacter pylori in humans. Helicobacter 2007, 12, 12–16. [CrossRef]
- 17. Saleem, N.; Howden, C.W. Update on the management of Helicobacter pylori infection. *Curr. Treat. Options Gastroenterol.* **2020**, 17, 1–12. [CrossRef] [PubMed]
- 18. Fischbach., W.; Malfertheiner, P. Helicobacter pylori infection. Dtsch. Arztebl. Int. 2018, 22, 429–436.
- Matysiak-Budnik, T.; Fabiani, B.; Hennequin, C.; Thieblemont, C.; Malamut, G.; Cadiot, G.; Bouché, O.; Ruskoné-Fourmestraux, A. Gastrointestinal lymphomas: French Intergroup clinical practice recommendations for diagnosis, treatment and follow-up (SNFGE, FFCD, GERCOR, UNICANCER, SFCD, SFED, SFRO, SFH). *Dig. Liver Dis.* 2018, 50, 124–131. [CrossRef] [PubMed]
- 20. Floch, P.; Magraud, F.; Lehours, P. Helicobacter pylori strains and gastric MALT Lymphoma. Toxins 2017, 9, 132. [CrossRef] [PubMed]
- Pellicano, R.; Ianiro, G.; Fagoonee, S.; Settanni, C.R.; Gasbarrini, A. Extragastric diseases and *Helicobacter pylori*. *Helicobacter* 2020, 25 (Suppl. 1), e12741. [CrossRef]
- 22. Nakamura, S.; Matsumoto, T. *Helicobacter pylori* and gastric mucosa-associated lymphoid tissue lymphoma: Recent progress in pathogenesis and management. *World J. Gastroenterol.* **2013**, *7*, 8181–8187. [CrossRef]
- 23. Denic, M.; Touati, E.; De Reuse, H. Pathogenesis of *Helicobacter pylori* infection. *Helicobacter* 2020, 25 (Suppl. 1), e12736. [CrossRef] [PubMed]
- Kuo, S.H.; Chen, L.T.; Lin, C.W.; Wu, M.S.; Hsu, P.N.; Tsai, H.J.; Chu, C.Y.; Tzeng, Y.S.; Wang, H.P.; Yeh, K.H.; et al. Detection of the *Helicobacter pylori* CagA protein in gastric mucosa-associated lymphoid tissue lymphoma cells: Clinical and biological significance. *Blood Cancer J.* 2013, 3, e125. [CrossRef] [PubMed]
- 25. Backert, S.; Tegtmeyer, N. Type IV secretion and signal transduction of *Helicobacter pylori* CagA through interactions with host cell receptors. *Toxins* **2017**, *9*, 115. [CrossRef] [PubMed]
- Kuo, S.H.; Wu, M.S.; Yeh, K.H.; Lin, C.W.; Hsu, P.N.; Chen, L.T.; Cheng, A.L. Novel insights of lymphomagenesis of *Helicobacter* pylori-dependent gastric mucosa-associated lymphoid tissue lymphoma. *Cancers* 2019, 11, 547. [CrossRef]
- Kuo, S.H.; Yeh, K.H.; Chen, L.T.; Lin, C.W.; Hsu, P.N.; Wu, M.S.; Liou, J.M.; Tsai, H.J.; Tzeng, Y.S.; Cheng, A.L. *Helicobacter pylori* CagA translocation is closely associated with the expression of CagA-signaling molecules in low-grade gastric mucosa-associated lymphoid tissue lymphoma. *Am. J. Surg Pathol.* 2015, *39*, 761–766. [CrossRef]
- Delchier, J.C.; Lamarque, D.; Levy, M.; Tkoub, E.M.; Copie Bergman, C.; Deforges, L.; Chaumette, M.T.; Haioun, C. *Helicobacter pylori* and gastric lymphoma: High seroprevalence of CagA in diffuse large B-cell lymphoma but not in low-grade lymphoma of mucosa-associated lymphoid tissue type. *Am. J. Gastroenterol.* 2001, *96*, 2324–2328. [CrossRef] [PubMed]
- Kuo, S.H.; Chen, L.T.; Lin, C.W.; Yeh, K.H.; Shun, C.T.; Tzeng, Y.S.; Liou, J.M.; Wu, M.S.; Hsu, P.N.; Cheng, A.L. Expressions of the CagA protein and CagA-signaling molecules predict *Helicobacter pylori* dependence of early-stage gastric DLBCL. *Blood* 2017, 129, 188–198. [CrossRef] [PubMed]
- 30. Atherton, J.C.; Peek, R.M., Jr.; Tham, K.T.; Cover, T.L.; Blaser, M.J. Clinical and pathological importance of heterogeneity in vacA, the vacuolating cytotoxine gene of Helicobacter pylori. *Gastroenterology* **1997**, *112*, 92–99. [CrossRef]
- Papagiannakis, P.; Michalopoulos, C.; Papalexi, F.; Dalampoura, D.; Diamantidis, M.D. The role of *Helicobacter pylori* infection in hematological disorders. *Eur. J. Intern. Med.* 2013, 24, 685–690. [CrossRef]
- Luo, J.J.; Li, C.Y.; Liu, S.; Yu, W.; Tang, A.Y.; Cai, H.L.; Zhang, Y. Overexpression of *Helicobacetr pylori* VacA N-terminal fragment induces proinflammatory cytokine expression and apoptosis in human monocytic cell line through activation of NF-kB. *Can. J. Microbiol.* 2013, 59, 523–533. [CrossRef] [PubMed]
- 33. Gonzalez, C.A.; Figueiredo, C.; Lic, C.B.; Ferreira, R.M.; Pardo, M.L.; Ruiz Liso, J.M.; Alonso, P.; Sala, N.; Sanz-Anquela, J.M. *Helicobacter pylori cagA* and *vacA* genotypes as predictors of progression of gastric preneoplastic lesions: A long-term follow-up in a high- rise area in Spain. *Am. J. Gastroenterol.* 2011, 106, 867–874. [CrossRef]
- Hasanzadeh, L.; Ghaznavi-Rad, E.; Soufian, S.; Farjadi, V.; Abtahi, H. Expression and antigenic evaluation of vacA antigenic fragment of *Helicobacter pylori. Iran. J. Basic Med. Sci.* 2013, 16, 835–840.

- 35. de Brito, B.B.; da Silva, F.A.F.; Soares, A.S.; Pereira, V.A.; Santos, M.L.C.; Sampaio, M.M.; Neves, P.H.M.; de Melo, F.F. Pathogenesis and clinical management of *Helicobacter pylori* gastric infection. *World J. Gastroenterol.* **2019**, *7*, 5578–5589. [CrossRef] [PubMed]
- 36. Burkitt, M.D.; Duckworth, C.A.; Williams, J.M.; Pritchard, D.M. *Helicobacter pylori*-induced gastric pathology: Insights from in vivo and ex vivo models. *Dis. Model. Mech.* **2017**, *10*, 89–104. [CrossRef]
- 37. Abadi, A.T.B. Strategies used by Helicobacter pylori to establish persistent infection. World J. Gastroenterol. 2017, 23, 2870–2882. [CrossRef]
- 38. Minaga, K.; Watanabe, T.; Kamata, K.; Asano, N.; Kudo, M. Nucleotide-binding oligomerization domain 1 and *Helicobacter pylori* infection: A review. *World J. Gastroenterol.* 2018, 24, 1725–1733. [CrossRef]
- Blosse, A.; Peru, S.; Levy, M.; Marteyn, B.; Floch, P.; Sifré, E.; Giese, A.; Prochazkova-Carlotti, M.; Azzi Martin, L.; Dubus, P.; et al. APRIL-producing eosinophils are involved in gastric MALT lymphomagenesis induced by *Helicobacter* sp infection. *Sci. Rep.* 2020, *9*, 14858. [CrossRef]
- Barth, T.F.; Bentz, M.; Döhner, H.; Möller, P. Molecular aspects of B-cell lymphomas of the gastrointestinal tract. *Clin. Lymphoma*. 2001, 2, 57–64. [CrossRef] [PubMed]
- 41. Craig, V.J.; Cogliatti, S.B.; Arnold, I.; Gerke, C.; Balandat, J.E.; Wündisch, T.; Müller, A. B-cell receptor signaling and CD40 ligandindependent T cell help cooperate in *Helicobacter*-induced MALT lymphomagenesis. *Leukemia* 2010, 24, 1186–1196. [CrossRef]
- 42. Munari, F.; Lonardi, S.M.; Cassatella, M.A.; Doglioni, C.; Cangi, M.G.; Amedei, A.; Facchetti, F.; Eishi, Y.; Rugge, M.; Fassan, M.; et al. Tumor-associated macrophages as major source of APRIL in gastric MALT lymphoma. *Blood* **2011**, *117*, 6612–6616. [CrossRef]
- 43. Jubel, J.M.; Barbati, Z.R.; Burger, C.; Wirtz, D.C.; Schildberg, F.A. The role of PD-1 in acute and chronic infection. *Front. Immunol.* **2020**, *11*, 487. [CrossRef]
- Wu, Y.Y.; Chen, J.H.; Kao, J.T.; Liu, K.C.; Lai, C.H.H.; Wang, Y.M.; Hsieh, C.T.; Tzen, J.T.C.; Hsu, P.N. Expression of CD25(high) regulatory T cells and PD-1 in gastric infiltrating CD4(+) T lymphocytes in patients with *Helicobacter pylori* infection. *Clin. Vaccine Immunol.* 2011, *18*, 1198–1201. [CrossRef]
- Shen, B.; Qian, A.; Lao, W.; Li, W.; Chen, X.; Zhang, B.; Wang, H.; Yuan, F.; Sun, Y. Relationship between *Helicobacter pylori* and expression of programmed death-1 and its ligand in gastric intraepithelial neoplasia and early-stage gastric cancer. *Cancer Manag. Res.* 2019, *11*, 3909–3919. [CrossRef]
- 46. Holokai, L.; Chakrabarti, J.; Broda, T.; Chang, J.; Hawkins, J.A.; Sundaram, N.; Wroblewski, L.E.; Peek, R.M., Jr.; Wang, J.; Helmrath, M.; et al. Increased programmed death-ligand 1 is an early epithelial cell response to *Helicobacter pylori* infection. *PLoS Pathog.* 2019, 15, e1007468. [CrossRef]
- Liao, F.; Hsu, Y.C.; Kuo, S.H.; Yang, Y.C.; Chen, J.P.; Hsu, P.N.; Lin, C.W.; Chen, L.T.; Cheng, A.L.; Fann, C.S.; et al. Genetic polymorphisms and tissue expression of interleukin-22 associated with risk and therapeutic response of gastric mucosa-associated lymphoid tissue lymphoma. *Blood Cancer J.* 2014, *4*, eXX.
- 48. Pereira, M.I.; Medeiros, J.A. Role of *Helicobacter pylori* in gastric mucosa associated lymphoid tissue lymphomas. *World J. Gastroenterol.* **2014**, *20*, 684–698. [CrossRef]
- Deutsch, A.J.; Steinbauer, E.; Hofmann, N.A.; Strunk, D.; Gerlza, T.; Beham-Schmid, C.; Schaider, H.; Neumeister, P. Chemokine receptors in gastric MALT lymphoma: Loss of CXCR4 and upregulation of CXCR7 is associated with progression to diffuse large B-cell lymphoma. *Mod. Pathol.* 2013, 26, 182–194. [CrossRef]
- 50. Blosse, A.; Levy, M.; Robe, C.; Staedel, C.; Copie-Bergman, C.; Lehours, P. Deregulation of miRNA in *Helicobacter pylori*-induced gastric MALT lymphoma: From Mice to Human. *J. Clin. Med.* **2019**, *8*, 845. [CrossRef]
- Craig, V.J.; Cogliatti, S.B.; Rehrauer, H.; Wündisch, T.; Müller, A. Epigenetic silencing of microRNA-203 dysregulates ABL1 expression and drives *Helicobacter*-associated gastric lymphomagenesis. *Cancer Res.* 2011, 71, 3616–3624. [CrossRef]
- Saito, Y.; Suzuki, H.; Tsugawa, H.; Imaeda, H.; Matsuzaki, J.; Hirata, K.; Hosoe, N.; Nakamura, M.; Mukai, M.; Saito, H.; et al. Overexpression of miR-142-5p and miR-155 in gastric mucosa-associated lymphoid tissue (MALT) lymphoma resistant to *Helicobacter pylori* eradication. *PLoS ONE* 2012, 7, e47396. [CrossRef] [PubMed]
- 53. Ferreri, A.J.; Govi, S.; Ponzoni, M. Marginal zone lymphomas and infectious agents. *Semin. Cancer Biol.* 2013, 23, 431–440. [CrossRef] [PubMed]
- 54. Park, S.; Kim, K.M.; Kim, J.J.; Lee, J.H.; Rhee, J.C.; Ko, Y.H. Methylation of p16INK4A and mitotic arrest defective protein 2 (MAD2) genes in gastric marginal-zone B-cell lymphomas. *Acta Haematol.* **2008**, *120*, 217–224. [CrossRef]
- 55. Yamamoto, M.L.; Schiestl, R.H. Intestinal microbiome and lymphoma development. Cancer J. 2014, 20, 190–194. [CrossRef]
- 56. Saxena, A.; Mukhopadhyay, A.K.; Nandi, S.P. *Helicobacter pylori*: Perturbation and restoration of gut microbiome. *J. Biosci.* **2020**, 45, 110. [CrossRef]
- 57. Elsalem, L.; Jum'ah, A.A.; Alfaqih, M.A.; Aloudat, O. The bacterial microbiota of gastrointestinal cancers: Role in cancer pathogenesis and therapeutic perspectives. *Clin. Exp. Gastroenterol.* **2020**, *13*, 151–185. [CrossRef]
- 58. Dutta, D.; Lim, S.H. Bidirectional interaction between intestinal microbiome and cancer: Opportunities for therapeutic interventions. *Biomark Res.* **2020**, *8*, 31. [CrossRef]
- Zucca, E.; Arcaini, L.; Buske, C.; Johnson, P.W.; Ponzoni, M.; Raderer, M.; Ricardi, U.; Salar, A.; Stamatopoulos, K.; Thieblemont, C.; et al. ESMO Guidelines Committee. Marginal zone lymphomas: ESMO Clinical Practice Guidelines for diagnosis, treatment and follow-up. *Ann. Oncol.* 2020, *31*, 17–29. [CrossRef]
- Malfertheiner, P.; Megraud, F.; O'Morain, C.A.; Gisbert, J.P.; Kuipers, E.J.; Axon, A.T.; Bazzoli, F.; Gasbarrini, A.; Atherton, J.; Graham, D.Y.; et al. European Helicobacter and Microbiota Study Group and Consensus panel. Management of *Helicobacter pylori* infection-the Maastricht V/Florence Consensus Report. *Gut* 2017, *66*, 6–30. [CrossRef]

- 61. Wotherspoon, A.C.; Doglioni, C.; Diss, T.C.; Pan, L.; Moschini, A.; de Boni, M.; Isaacson, P.G. Regression of primary low-grade B-cell gastric lymphoma of mucosa-associated lymphoid tissue type after eradication of *Helicobacter pylori*. *Lancet* **1993**, 342, 575–577. [CrossRef]
- 62. Raderer, M.; Wohrer, S.; Kiesewetter, B.; Dolak, W.; Lagler, H.; Wotherspoon, A.; Muellauer, L.; Chott, A. Antibiotic treatment as sole management of *Helicobacter pylori*-negative gastric MALT lymphoma: A single center experience with prolonged follow-up. *Ann. Hematol.* **2015**, *94*, 969–973. [CrossRef]
- 63. Paydas, S. Helicobacter pylori eradication in gastric diffuse large B cell lymphoma. World J. Gastroenterol. 2015, 21, 3773–3776. [CrossRef]
- 64. Moleiro, J.; Ferreira, S.; Lage, P.; Dias Pereira, A. Gastric malt lymphoma: Analysis of a series of consecutive patients over 20 years. *UE Gastroenterol. J.* **2016**, *4*, 395–402. [CrossRef]
- 65. Asano, N.; Iijima, K.; Koike, T.; Imatani, A.; Shimosegawa, T. *Helicobacter pylori*-negative gastric mucosa-associated lymphoid tissue lymphomas: A review. *World J. Gastroenterol.* **2015**, *21*, 8014–8020. [CrossRef]
- Megraud, F.; Coenen, S.; Versporten, A.; Kist, M.; Lopez-Brea, M.; Hirschl, A.M.; Andersen, L.P.; Goossens, H.; Glupczynski, Y.; Study Group participants. *Helicobacter pylori* resistance to antibiotics in Europe and its relationship to antibiotic consumption. *Gut* 2013, 62, 34–42. [CrossRef] [PubMed]
- 67. Krzyżek, P.; Pawełka, D.; Iwańczak, B.; Kempiński, R.; Leśniakowski, K.; Mégraud, F.; Łaczmański, Ł.; Biernat, M.; Gościniak, G. High primary antibiotic resistance of *Helicobacter pylori* strains isolated from pediatric and adult patients in Poland during 2016–2018. *Antibiotics* **2020**, *9*, 228. [CrossRef] [PubMed]
- Younes, B.K.; Doghri, R.; Mrad, K.; Bedhiafi, W.; Benammar-Elgaaied, A.; Sola, B.; Aissa-Fennira, F.B. PTEN loss and cyclin A2 upregulation define a PI3K/AKT pathway activation in *Helicobacter pylori*-induced MALT and DLBCL gastric lymphoma with features of MALT. *Appl. Immunohistochem. Mol. Morphol.* 2021, 29, 56–61. [CrossRef]
- 69. Ferreri, A.J.; Govi, S.; Raderer, M.; Mulè, A.; Andriani, A.; Caracciolo, D.; Devizzi, L.; Ilariucci, F.; Luminari, S.; Viale, E.; et al. *Helicobacter pylori* eradication as exclusive treatment for limited-stage gastric diffuse large B-cell lymphoma: Results of multicenter phase 2 trial. *Blood* **2012**, *120*, 3858–3860. [CrossRef]
- 70. Tsai, H.J.; Tai, J.J.; Chen, L.T.; Wu, M.S.; Yeh, K.H.; Lin, C.W.; Wang, T.E.; Wang, H.P.; Yu, F.J.; Liou, J.M.; et al. Taiwan Cooperative Oncology Group A multicenter prospective study of first-line antibiotic therapy for early-stage gastric mucosa-associated lymphoid tissue lymphoma and diffuse large B-cell lymphoma with histological evidence of mucosa-associated lymphoid tissue. *Haematologica* 2020, 105, e349–e354.
- 71. Kuo, S.H.; Yeh, K.H.; Chen, L.T.; Lin, C.W.; Hsu, P.N.; Hsu, C.; Wu, M.S.; Tzeng, Y.S.; Tsai, H.J.; Wang, H.P.; et al. *Helicobacter pylori*related diffuse large B-cell lymphoma of the stomach: A distinct entity with lower aggressiveness and higher chemosensitivity. *Blood Cancer J.* 2014, 4, e220. [CrossRef]
- Cheng, Y.; Xiao, Y.; Zhou, R.; Liao, Y.; Zhou, J.; Ma, X. Prognostic significance of *Helicobacter pylori*-infection in gastric diffuse large B-cell lymphoma. *BMC Cancer* 2019, 19, 842. [CrossRef] [PubMed]
- 73. Kurucu, N.; Akyüz, C.; Yalçın, B.; Bajin, I.Y.; Varan, A.; Orhan, D.; Karnak, I.; Aydın, B.; Kutluk, T. Primary gastric lymphoma: A report of 16 pediatric cases treated at a single institute and review of the literature. *Pediatr. Hematol. Oncol.* **2020**, *37*, 656–664. [CrossRef]
- 74. Baumgaertner, I.; Copie-Bergman, C.; Levy, M.; Haioun, C.; Charachon, A.; Baia, M.; Sobhani, I.; Delchier, J.C. Complete remission of gastric Burkitt's lymphoma after eradication of *Helicobacter pylori*. *World J. Gastroenterol*. **2009**, *15*, 5746–5750. [CrossRef]
- 75. Moschovi, M.; Menegas, D.; Stefanaki, K.; Constantinidou, C.V.; Tzortzatou-Stathopoulou, F. Med Primary gastric Burkitt lymphoma in childhood: Associated with *Helicobacter pylori? Pediatr. Oncol.* **2003**, *41*, 444–447. [CrossRef]
- 76. Ruan, W.; Febo-Rodriguez, L.; Daignault, C.; Gulati, N.; Narine, K.; Sher, A.C.; Elghetany, M.T.; Cortes-Santiago, N.; Fishman, D.S.; Olive, A.P. Endoscopic ultrasound-guided diagnosis of *Helicobacter pylori*-associated gastric Burkitt's lymphoma in an adolescent patient: A rare case. *Clin. J. Gastroenterol.* 2021, 14, 88–91. [CrossRef]
- Grewal, S.S.; Hunt, J.P.; O'Connor, S.C.; Gianturco, L.E.; Richardson, M.W.; Lehmann, L.E. *Helicobacter pylori* associated gastric Burkitt lymphoma. *Pediatr. Blood Cancer.* 2008, 50, 888–890. [CrossRef]
- 78. Campuzano-Maya, G. Hematologic manifestations of Helicobacter pylori infection. World J. Gastroenterol. 2014, 20, 12818–12838. [CrossRef]
- 79. Al-Saleem, T. Immunoproliferative small intestinal disease (IPSID): A model for mature B-cell neoplasms. *Blood* 2005, 105, 2274–2280. [CrossRef]
- 80. Ewers, E.C.; Sheffler, R.L.; Wang, J.; Ngauy, V. Immunoproliferative small intestinal disease associated with overwhelming polymicrobial gastrointestinal infection with transformation to diffuse large B-cell lymphoma. *Am. J. Trop Med. Hyg.* **2016**, *94*, 1177–1181. [CrossRef]
- 81. Lecuit, M.; Abachin, E.; Martin, A.; Poyart, C.; Pochart, P.; Suarez, F.; Bengoufa, D.; Feuillard, J.; Lavergne, A.; Gordon, J.I.; et al. Immunoproliferative small intestinal disease associated with *Campylobacter jejuni*. N. Engl. J. Med. 2004, 350, 239–248. [CrossRef] [PubMed]
- 82. Mesnard, B.; De Vroey, B.; Maunoury, V.; Lecuit, M. Immunoproliferative small intestinal disease associated with *Campylobacter jejuni*. *Dig. Liver Dis.* **2012**, *44*, 799–800. [CrossRef]
- 83. Roncati, L.; Maiorana, A. IgA plasmablastic large B-cell lymphoma. Diagnosis 2017, 4, 105–107. [CrossRef]
- Kreling, V.; Falcone, F.H.; Kehrenberg, C.; Hensel, A. Campylobacter sp.: Pathogenicity factors and prevention methods-new molecular targets for innovative antivirulence drugs? *Appl. Microbiol. Biotechnol.* 2020, 104, 10409–10436. [CrossRef] [PubMed]

- He, Z.; Gharaibeh, R.Z.; Newsome, R.C.; Pope, J.L.; Dougherty, M.W.; Tomkovich, S.; Pons, B.; Mirey, G.; Vignard, J.; Hendrixson, D.R.; et al. *Campylobacter jejuni* promotes colorectal tumorigenesis through the action of cytolethal distending toxin. *Gut* 2019, *68*, 289–300. [CrossRef]
- Travaglino, A. *Borrelia burgdorferi* in primary cutaneous lymphomas: A systematic review and meta-analysis. J. Dtsch. Dermatol. Ges. 2020, 18, 1379–1384. [CrossRef] [PubMed]
- 87. Sriskandarajah, P.; Dearden, C.E. Epidemiology and environmental aspects of marginal zone lymphomas. *Best Pract. Res. Clin. Haematol.* **2017**, *30*, 84–91. [CrossRef] [PubMed]
- 88. Tadiotto Cicogna, G.; Ferranti, M.; Alaibac, M. Diagnostic Workup of Primary Cutaneous B Cell Lymphomas: A Clinician's Approach. *Front. Oncol.* 2020, 10, 988. [CrossRef]
- 89. Leinweber, B.; Colli, C.; Chott, A.; Kerl, H.; Cerroni, L. Differential diagnosis of cutaneous infiltrates of B lymphocytes with follicular growth pattern. *Am. J. Dermatopathol.* **2004**, *26*, 4–13. [CrossRef]
- Colli, C.; Leinweber, B.; Mullegger, R.; Chott, A.; Kerl, H.; Cerroni, L. *Borrelia burgdorferi*-associated lymphocytoma cutis: Clinicopathologic, immunophenotypic, and molecular study of 106 cases. *J. Cutan. Pathol.* 2004, *31*, 232–240. [CrossRef] [PubMed]
- 91. Aberer, E.; Fingerle, V.; Wutte, N.; Fink-Puches, R.; Cerroni, L. Within European margins. *Lancet* **2011**, 377, 178. [CrossRef]
- 92. Travaglino, A.; Mirella Pace, M.; Varricchio, S.; Della Pepa, R.; Iuliano, A.; Picardi, M.; Pane, F.; Staibano, S.; Mascolo, M. Prevalence of *Chlamydia psittaci*, *Chlamydia pneumoniae*, and *Chlamydia trachomatis* determined by molecular testing in ocular adnexa lymphoma specimens. *Am. J. Clin. Pathol.* **2020**, *153*, 427–434. [CrossRef] [PubMed]
- 93. Chanudet, E.; Adam, P.; Nicholson, A.G.; Wotherspoon, A.C.; Ranaldi, R.; Goteri, G.; Pileri, S.A.; Ye, H.; Müller-Hermelink, H.K.; Du, M.Q. *Chlamydiae* and *Mycoplasma* infections in pulmonary MALT lymphoma. *Br. J. Cancer* **2007**, *97*, 949–951. [CrossRef]
- Ferreri, A.J.M.; Guidoboni, M.; Ponzoni, M.; De Conciliis, C.; Dell'Oro, S.; Fleischhauer, K.; Caggiari, L.; Lettini, A.A.; Dal Cin, E.; Ieri, R.; et al. Evidence for an association between *Chlamydia psittaci* and ocular adnexal lymphomas. *J. Natl. Cancer Inst.* 2004, 96, 586–594. [CrossRef]
- 95. Zhang, G.S.; Winter, J.N.; Variakojis, D.; Reich, S.; Lissner, G.S.; Bryar, P.; Regner, M.; Mangold, K.; Kaul, K. Lack of an association between *Chlamydia psittaci* and ocular adnexal lymphoma. *Leuk. Lymphoma* **2007**, *48*, 577–583. [CrossRef] [PubMed]
- 96. Mutoh, T.; Takatsuki, H.; Mannoji, K.; Kawamura, K.; Okura, N.; Ohshima, K. Regression of uterine cervical diffuse large B-cell lymphoma transformed from mucosa-associated lymphoid tissue lymphoma subsequent to *Chlamydia trachomatis* eradication. *Rinsho Ketsueki* **2017**, *58*, 912–916.
- 97. Sassone, M.; Ponzoni, M.; Ferreri, A.J. Ocular adnexal marginal zone lymphoma: Clinical presentation, pathogenesis, diagnosis, prognosis, and treatment. *Best Pract. Res. Clin. Haematol.* **2017**, *30*, 118–130. [CrossRef]
- Collina, F.; De Chiara, A.; De Renzo, A.; De Rosa, G.; Botti, G.; Franco, R. *Chlamydia psittaci* in ocular adnexa MALT lymphoma: A possible role in lymphomagenesis and a different geographical distribution. *Infect. Agent Cancer* 2012, 7, 8. [CrossRef]
- Kalogeropoulos, D.; Papoudou-Bai, A.; Kanavaros, P.; Kalogeropoulos, C. Ocular adnexal marginal zone lymphoma of mucosaassociated lymphoid tissue. *Clin. Exp. Med.* 2018, 18, 151–163. [CrossRef] [PubMed]
- 100. Ferreri, A.J.; Govi, S.; Pasini, E.; Mappa, S.; Bertoni, F.; Zaja, F.; Montalbán, C.; Stelitano, C.; Cabrera, M.E.; GiordanonResti, A.; et al. *Chlamydophila psittaci* eradication with doxycycline as first-line targeted therapy for ocular adnexae lymphoma: Final results of an international phase II trial. J. Clin. Oncol. 2012, 30, 2988–2994. [CrossRef] [PubMed]
- 101. Sanguedolce, F.; Zanelli, M.; Zizzo, M.; Bisagni, A.; Soriano, A.; Cocco, G.; Palicelli, A.; Santandrea, G.; Caprera, C.; Corsi, M.; et al. Primary pulmonary B-cell lymphoma: A review and update. *Cancers* 2021, *13*, 415. [CrossRef] [PubMed]
- 102. Adam, P.; Czapiewski, P.; Colak, S.; Kosmidis, P.; Tousseyn, T.; Sagaert, X.; Boudova, L.; Okoń, K.; Morresi-Hauf, A.; Agostinelli, M.C.; et al. Prevalence of *Achromobacter xylosoxidans* in pulmonary mucosa-associated lymphoid tissue lymphoma in different regions of Europe. *Br. J. Haematol.* 2014, 164, 804–810. [CrossRef] [PubMed]
- 103. Aoyama, S.; Masaki, A.; Sakamoto, Y.; Takino, H.; Murase, T.; Ohshima, K.; Yoshino, T.; Kato, S.; Inagaki, H. *Achromobacter* infection is rare in Japanese patients with pulmonary B-cell lymphoma. *Intern. Med.* **2018**, *57*, 789–794. [CrossRef] [PubMed]
- 104. Cools, P.; Ho, E.; Vranckx, K.; Schelstraete, P.; Wurth, B.; Franckx, H.; Ieven, G.; Van Simaey, L.; Van Daele, S.; Verhulst, S.; et al. Epidemic *Achromobacter xylosoxidans* strain among Belgian cystic fibrosis patients and review of literature. *BMC Microbiol.* 2016, 16, 122. [CrossRef] [PubMed]
- 105. Borie, R.; Caro, V.; Nunes, H.; Kambouchner, M.; Cazes, A.; Antoine, M.; Crestani, B.; Leroy, K.; Copie-Bergman, C.; Kwasiborski, A.; et al. No evidence for a pathogen associated with pulmonary MALT lymphoma: A metagenomics investigation. *Infect. Agent Cancer.* 2021, 16, 10. [CrossRef]
- 106. Klein, T.O.; Soll, B.A.; Issel, B.F.; Fraser, C. Bronchus-associated lymphoid tissue lymphoma and *Mycobacterium tuberculosis* infection: An unusual case and a review of the literature. *Respir. Care* **2007**, *52*, 755–758.
- 107. Gaur, S.; Trayner, E.; Aish, L.; Weinstein, R. Bronchus-associated lymphoid tissue lymphoma arising in a patient with bronchiectasis and chronic *Mycobacterium avium* infection. *Am. J. Hematol.* **2004**, 77, 22–25. [CrossRef]
- 108. Ishimatsu, Y.; Mukae, H.; Matsumoto, K.; Harada, T.; Hara, A.; Hara, S.; Amenomori, M.; Fujita, H.; Sakamoto, N.; Hayashi, T.; et al. Two cases with pulmonary mucosa-associated lymphoid tissue lymphoma successfully treated with clarithromycin. *Chest* 2010, 138, 730–733. [CrossRef]
- 109. Sammassimo, S.; Pruneri, G.; Andreola, G.; Montoro, J.; Steffanoni, S.; Nowakowski, G.S.; Gandini, S.; Negri, M.; Habermann, T.M.; Raderer, M.; et al. A retrospective international study on primary extranodal marginal zone lymphoma of the lung (BALT lymphoma) on behalf of International Extranodal Lymphoma Study Group (IELSG). *Hematol. Oncol.* 2016, 34, 177–183. [CrossRef]

- 110. Perrone, S.; D'Elia, G.M.; Annechini, G.; Pulsoni, A. Infectious aetiology of Marginal Zone Lymphoma and role of anti-infective therapy. *Mediterr. J. Hematol. Infect. Dis.* **2016**, *8*, e2016006. [CrossRef]
- 111. Lyapichev, K.A.; Ivashkevich, Y.; Chernov, Y.; Chinenov, D.; Shpot, E.; Bessonov, A.A.; Dabaja, B.S.; Konoplev, S. MALT lymphoma of the urinary bladder shows a dramatic female predominance, uneven geographic distribution, and possible infectious etiology. *Res. Rep. Urol.* **2021**, *13*, 49–62.
- 112. Kröber, S.M.; Aepinus, C.; Ruck, P.; Müller-Hermelink, H.K.; Horny, H.P.; Kaiserling, E. Extranodal marginal zone B cell lymphoma of MALT type involving the mucosa of both the urinary bladder and stomach. *J. Clin. Pathol.* **2002**, *55*, 554–557. [CrossRef] [PubMed]
- 113. Simpson, W.G.; Lopez, A.; Babbar, P.; Payne, L.F. Primary bladder lymphoma, diffuse large B-cell type: Case report and literature review of 26 cases. *Urol. Ann.* 2015, 7, 268–272. [CrossRef]
- 114. Lucioni, M.; Nicola, M.; Croci, G.A.; Rattotti, S.; Gotti, M.; Arcaini, L.; Paulli, M.; Cristina, S.; Valentini, S.; Martinengo, C. Antibiotic therapy-induced remission of bladder mucosa-associated lymphoid tissue (MALT) lymphoma carrying t(11;18)(q21;q21) apoptosis inhibitor 2-MALT1. J. Clin. Oncol. 2013, 31, e304–e306. [CrossRef]
- 115. Fujimura, M.; Chin, K.; Sekita, N.; Kajimoto, S.; Kamijima, S.; Suzuki, H.; Ichikawa, T.; Mikami, K. Regression of mucosa-associated lymphoid tissue lymphoma of the bladder after antibiotic therapy: A case report. *Hinyokika Kiyo.* **2008**, *54*, 783–786.
- 116. Terlizzi, M.E.; Gribaudo, G.; Maffei, M.E. UroPathogenic *Escherichia coli* (UPEC) infections: Virulence factors, bladder responses, antibiotic, and non-antibiotic antimicrobial strategies. *Front. Microbiol.* **2017**, *8*, 1566. [CrossRef]
- 117. Hannan, T.J.; Totsika, M.; Mansfield, K.J.; Moore, K.H.; Schembri, M.A.; Hultgren, S.J. Host-pathogen checkpoints and population bottlenecks in persistent and intracellular uropathogenic *Escherichia coli* bladder infection. *FEMS Microbiol Rev.* 2012, *36*, 616–648. [CrossRef] [PubMed]
- 118. van Roeden, S.E.; van Houwelingen, F.; Donkers, C.M.J.; Hogewoning, M.M.A.; van der Hoek, W.; Kampschreur, L.M.; Bonten, M.J.M.; Hoepelman, A.I.M.; Bleeker-Rovers, C.P.; Wever, P.C.; et al. Exposure to *Coxiella burnetii* and risk of non-Hodgkin lymphoma: A retrospective population-based analysis in the Netherlands. *Lancet Haematol.* **2018**, *5*, e211–e219. [CrossRef]
- 119. Melenotte, C.; Million, M.; Audoly, G.; Gorse, A.; Dutronc, H.; Roland, G.; Dekel, M.; Moreno, A.; Cammilleri, S.; Carrieri, M.P.; et al. B-cell non-Hodgkin lymphoma linked to *Coxiella burnetii*. *Blood* **2016**, 127, 113–121. [CrossRef]
- 120. Mezouar, S.; Omar Osman, I.; Melenotte, C.; Slimani, C.; Chartier, C.; Raoult, D.; Mege, J.L.; Devaux, C.A. High concentrations of serum soluble E-Cadherin in patients with Q Fever. *Front. Cell Infect. Microbiol.* **2019**, *21*, 219. [CrossRef] [PubMed]
- 121. Melenotte, C.; Mezouar, S.; Ben Amara, A.; Benatti, S.; Chiaroni, J.; Devaux, C.; Costello, R.; Kroemer, G.; Mege, J.L.; Raoult, D. A transcriptional signature associated with non-Hodgkin lymphoma in the blood of patients with Q fever. *PLoS ONE* **2019**, *14*, e0217542. [CrossRef] [PubMed]