# Altered Sensorimotor Activation Patterns in Idiopathic Dystonia—An Activation Likelihood Estimation Meta-Analysis of Functional Brain Imaging Studies

Annemette Løkkegaard, 1,2†\* Damian M. Herz, 1,2† Brian N. Haagensen, Anne K. Lorentzen, Simon B. Eickhoff, and Hartwig R. Siebner 1,2

<sup>1</sup>Department of Neurology, Copenhagen University Hospital Bispebjerg, Copenhagen, Denmark

<sup>2</sup>Danish Research Centre for Magnetic Resonance, Centre for Functional and Diagnostic Imaging and Research, Copenhagen University Hospital Hvidovre, Hvidovre, Denmark <sup>3</sup>Institute of Neuroscience and Medicine (INM-1), Research Center Jülich, Germany <sup>4</sup>Institute of Clinical Neuroscience and Medical Psychology, Heinrich-Heine University Düsseldorf, Germany

Abstract: Dystonia is characterized by sustained or intermittent muscle contractions causing abnormal, often repetitive, movements or postures. Functional neuroimaging studies have yielded abnormal task-related sensorimotor activation in dystonia, but the results appear to be rather variable across studies. Further, study size was usually small including different types of dystonia. Here we performed an activation likelihood estimation (ALE) meta-analysis of functional neuroimaging studies in patients with primary dystonia to test for convergence of dystonia-related alterations in taskrelated activity across studies. Activation likelihood estimates were based on previously reported regional maxima of task-related increases or decreases in dystonia patients compared to healthy controls. The meta-analyses encompassed data from 179 patients with dystonia reported in 18 functional neuroimaging studies using a range of sensorimotor tasks. Patients with dystonia showed bilateral increases in task-related activation in the parietal operculum and ventral postcentral gyrus as well as right middle temporal gyrus. Decreases in task-related activation converged in left supplementary motor area and left postcentral gyrus, right superior temporal gyrus and dorsal midbrain. Apart from the midbrain cluster, all between-group differences in task-related activity were retrieved in a sub-analysis including only the 14 studies on patients with focal dystonia. For focal dystonia, an additional cluster of increased sensorimotor activation emerged in the caudal cingulate motor zone. The results show that dystonia is consistently associated with abnormal somatosensory processing in

Contract grant sponsor: "Grant of Excellence on the Control of Actions" sponsored by Lundbeckfonden; Contract grant number: R59 A5399; Contract grant sponsor: Deutsche Forschungsgemeinschaft (DFG); Contract grant numbers: EI 816/4-1 and LA 3071/3-1; Contract grant sponsor: National Institute of Mental Health; Contract grant number: R01-MH074457; Contract grant sponsor: European Commission (Human Brain Project).

A.L. and D.M.H. shared first authors.

\*Correspondence to: Annemette Løkkegaard, Department of Neurology, Copenhagen University Hospital Bispebjerg, Bispebjerg Bakke 23, Copenhagen 2400, Denmark. E-mail: alokkegaard@dadlnet.dk

Received for publication 1 October 2014; Revised 17 September 2015; Accepted 23 October 2015.

DOI: 10.1002/hbm.23050

Published online 9 November 2015 in Wiley Online Library (wileyonlinelibrary.com).

### © 2015 The Authors Human Brain Mapping Published by Wiley Periodicals, Inc.

This is an open access article under the terms of the Creative Commons Attribution-NonCommercial-NoDerivs License, which permits use and distribution in any medium, provided the original work is properly cited, the use is non-commercial and no modifications or adaptations are made.

the primary and secondary somatosensory cortex along with abnormal sensorimotor activation of mesial premotor and right lateral temporal cortex. *Hum Brain Mapp* 37:547–557, 2016. © 2015 The Authors Human Brain Mapping Published by Wiley Periodicals, Inc.

**Key words:** primary dystonia; functional magnetic resonance imaging; positron emission tomography; meta analyses; sensorimotor

•

### INTRODUCTION

Dystonia is a movement disorder characterized by "sustained or intermittent muscle contractions causing abnormal, often repetitive, movements, postures, or both" [Albanese et al., 2013]. Primary dystonia has many faces presenting a wide spectrum of clinical manifestations ranging from focal dystonia affecting a group of muscles in a single body part, to generalized dystonia involving the whole body. Dystonia may be continuously present, manifest itself intermittently, or be restricted to a specific task [Phukan et al., 2011]. The pathophysiology underlying dystonia still remains unclear [Neychev et al., 2011]. An increasing number of molecular causes have been revealed, but a shared genetic etiology may result in a wide spectrum of clinical manifestations. For instance, the genetic form of primary torsion dystonia, called DYT1 dystonia may present as severe generalized dystonia, but also as focal or segmental dystonia [Bressman et al., 1989]. Despite of the variety of causes and clinical presentations of dystonia, shared clinical features suggest common mechanisms of pathogenesis. In terms of pathophysiology, deficient inhibition, sensory dysfunction, and aberrant sensorimotor plasticity are key abnormalities, which are shared by different clinical phenotypes [Defazio et al., 2007; Quartarone et al., 2006; Sohn and Hallett 2004].

Functional neuroimaging has been used in a series of studies to identify alterations in task-related activation of the sensorimotor network, mainly in patients with focal forms of primary dystonia. These studies have yielded abnormal activation patterns in the sensorimotor network, but findings have been heterogeneous. This may be attributed to the fact that the task employed to map sensorimotor activation varied across studies. Most studies included only a relatively small number of patients and focused on different types of dystonia. Therefore, it remains unclear whether primary dystonia is associated with task-related alterations in sensorimotor networks that are consistent across tasks and sub-types of dystonia.

To address this question, we applied activation likelihood estimation (ALE) meta-analyses of published functional

### Abbreviations

ALE Activation likelihood estimation

FEW Family-wise error MA Modeled activation

PET Positron emission tomography SMA Supplementary motor area VCA Vertical commissure anterior neuroimaging studies in patients with primary dystonia [Eickhoff et al., 2012]. This approach allowed us to test for convergence of disease-related alterations in neural activity reported in previous studies. We deliberately chose to investigate changes associated with primary dystonia irrespective of the subtypes (i.e., focal, generalized etc.) or the type of sensorimotor task, because we aimed to identify general mechanisms and common pathways involved in the pathophysiology of primary dystonia.

### **METHODS**

# Literature Search and Study Selection

We conducted a literature search on Pubmed (www. pubmed.org) with the strings: "Dystonia" OR "spasmodic dysphonia" OR "blepharospasm" OR "writer\* cramp" OR "Meige" AND "fMRI" OR "functional MRI" OR "functional magnetic resonance" OR "PET" OR "positron emission tomography" resulting in 256 results on August 1, 2013. Additionally, we searched review papers and references of retrieved articles for further studies.

We included all fMRI or [15O]H2O positron emission tomography (PET) studies on patients with primary dystonia, which (i) compared activation patterns in dystonic patients to a matched healthy control group, (ii) applied motor, sensory or motor imagery tasks and (iii) were published in English. These studies were screened for eligibility and excluded if they (i) were review articles reporting no original data, (ii) did not compare dystonia patients and healthy controls in a whole-brain analysis (i.e., region of interest analyses, multivariate analyses or covariate analyses), (iii) included less than five patients, (iv) tested different tasks against each other rather than against baseline. We contacted the authors if stereotactic coordinates of maxima of the between-group comparison were not provided in the article. This resulted in 18 studies that were included in the meta-analyses (Table I): [Ali et al., 2006; Carbon et al., 2010; Ceballos-Baumann et al., 1995, 1997; de Vries et al., 2008; Dresel et al., 2006; Havrankova et al., 2012; Ibanez et al., 1999; Kadota et al., 2010; Lerner et al. 2004; Obermann et al., 2010; Opavsky et al., 2011, 2012; Peller et al., 2006; Playford et al., 1998; Preibisch et al., 2001; Schrag et al., 2013; Simonyan and Ludlow, 2010].

# **Activation Likelihood Estimation (ALE)**

For the meta-analyses, the revised version [Eickhoff et al., 2012] of the ALE approach for coordinate-based

TABLE I. Studies included in the meta-analysis

Study		Modality # Dys	)#	Handed-ness	Age Dys	Age C	# Foci	Contrast
De Vries et al., 2008 Cervical dystonia	Task:	fMRI 8 Imagery: Extension flexion of right hand Motor: Extension flexion of right hand	6	Right	30–55	31–52	12	Dys <c Dys<c< td=""></c<></c 
Dresel et al., 2006 <b>Meige</b>	Task:	Motor: Clenching of right hand fMRI 13	13	Right	62.4	54.8		Dys <c Dys&gt;C</c 
Blepharospasm	Task:	Whistling					4 9	Dys <c Dys&gt;C</c 
Havrankova et al., 2012	F	fMRI 11	11	Right	41.5	44.6	7 0	Dys <c< td=""></c<>
Writers Cramp Kadota et al., 2010	Lask:	Witing and random drawing with right hand fMRI	10	Right	28.6	28.5	ے ر	Dys <c< td=""></c<>
Musicians Dystonia Opavsky et al., 2011	I ask:	Lapping with both hands fMRI	6	Right	53.1	55.2		Dys>C
<b>Červical dystonia</b> Preibisch et al., 2001	Task:	Ipsilateral finger opposition test fMRI 12	10	Right	43.5	34.1	1	Dys>C
Writers cramp	Task:	Writing with right hand					П 4	Dys>C
Obermann et al., 2010		fMRI Paccing of left forces	17	Right	61.2	59.6	٠ ٧	
Opavsky et al., 2012	I dok.	fMRI 7	6	Right	53.1	55.2	D	Dys/C
Cervical dystonia	Task:	Electrical stimulation of median nerve ipsilateral to head turning	-	Dich+	9 05	ת ת	7	Dys <c< td=""></c<>
ADSD	Task:	tomatic voice production	1	111971			14	Dys>C
		Asymptomatic coughing					1 7 1	Dys/C Dys/C
		Asymptomatic breathing					- C1 0	Dys>C
		Asymptomatic whimper					o oo u	Dys <c Dys&gt;C</c 
ABSD	Task:	fMRI Symptomatic voice production	11	Right	56.6	55.7	12	Dys>C
		Asymptomatic coughing					1 W 15	Dys>C Dys>C
		Asymptomatic breathing					/ <del>4</del> 1 K	Dys <c< td=""></c<>
		Asymptomatic whimper					o 4 ω	Dys>C Dys>C
								,

TABLE I. (continued).

			,	•					
Study		Modality	# Dys	# C	Handed-ness	Age Dys	Age C	# Foci	Contrast
Peller et al., 2006		fMRI	17	17	Right	50.6	49.8		
Writers cramp	Task:	Sensory discrimination task (orientation of gratings) with right index finger	sk (orientation of ex finger					23	Dys>C
Schrag et al., 2013		PET	52	9	I	35.2	31		
ITD	Task:	Flexion of right foot						14	Dys>C
		The state of the s	c	Ç	Ė	,	1	9	Dys <c< td=""></c<>
Carbon et al. 2010	T	Motor: mosching countor o	y Jool the strict of the strict	21	Kight	46.1	44.7	c	7
Lerner et al., 2004	I dSN.	PET 1000 reaching counter-clock-wise with right mand.	10ck-wise with right Half	 10	Right	I	I	1	Dys
Writers cramp	Task:	Tapping with right hand			)			1	Dys>C
								1	Dys <c< td=""></c<>
	Task:	Writing with right hand						2	Dys>C
								1	Dys <c< td=""></c<>
Ibanez et al. 1999		PET	7	^	Right	42	39		
Writers cramp	Task:	Sustained contraction of right hand	ight hand						Dys <c< td=""></c<>
	Task:	Writing with right hand						8	Dys <c< td=""></c<>
Playford et al., 1998		PET	9	9	ı	33	32		
ITD	Task:	Free selection of joystick movement with right hand	novement with right han	pı				8	Dys>C
Ceballos-Baumann		PET	9	9	Right	53	47		
et al., 1997									
Writers cramp	Task:	Writing task with right hand	nd					9 9	Dys>C
Ceballos-Baumann		PET	9	9	I	33.3	39		
ITD	Task:	Free selection of joystick movement with right hand	novement with right han	pı				11	Dys>C
Ali et al., 2006		PET	6	10	Right	46	35	n	Dys
Spasmodic dysphonia	Task:	Narrative speech			)			6	Dys>C
								^	Dys <c< td=""></c<>
	Task:	Narrative whispering						4	Dys <c< td=""></c<>

# Dys # C, number of patients with dystonia and controls enrolled in the respective study; # Foci, number of activation foci reported in the respective study. ITD: idiopathic torsion dystonia, ADSD: adductor spasmodic dysphonia, ABSD: abductor spasmodic dysphonia

meta-analyses was used [Turkeltaub et al., 2002]. ALE has been described in detail previously [Eickhoff et al., 2009, 2012; Turkeltaub et al., 2012]. ALE was applied to assess convergence of activation maxima, which were reported to be increased or decreased in dystonia patients compared to healthy controls in the different experiments. The term "experiment" refers to a contrast, e.g., "Dystonia during task A > Control during task A" in a given study. Thus, one study can comprise several experiments.

The reported maxima for activation differences between dystonia patients and healthy controls were modeled as three-dimensional Gaussian probability distributions. The size of these distributions depended on the number of patients enrolled in the respective experiment to take into account sample-size related uncertainty about the exact localization of the maxima. For each experiment a modeled activation (MA) map was computed, which contained the combined probability for activation differences between dystonia patients and healthy controls based on the reported maxima. By taking the union of all MA maps (i.e., from all experiments), ALE scores were computed at each grey matter voxel describing the convergence of results across all experiments. The significance of convergence of reported activation maxima were compared to a random distribution of activation foci. Results were thresholded at P < 0.05 family-wise error (FWE) corrected at the cluster-level.

In addition to the main meta-analyses described above, we performed separate post hoc meta-analyses which only included manual motor tasks or tasks engaging face and laryngeal muscles.

Finally, to assess abnormal neural activity related to the distribution of dystonia, i.e., generalized vs. not-generalized dystonia, we conducted additional meta-analyses only including studies, which tested patients with focal forms of dystonia (n = 14). Note that there were not enough studies to conduct a separate analysis for generalized dystonia (n = 4).

Anatomical assignment of the resulting activation clusters was achieved using the SPM Anatomy toolbox, which relies on previous studies that provided details about cytoarchitecture and intersubject variability of brain areas [Eickhoff et al., 2007b] for localization of significant effects.

### **RESULTS**

We included 10 fMRI and 8 [15O]H2O PET studies in the ALE meta-analyses. These studies had an average sample-size of  $9.3\pm3.6$  (mean  $\pm$  SD) dystonia patients and  $9.9\pm3.3$  control participants (Table I) and reported results from 18 experiments and 101 patients for the contrast "Dystonia > Controls" as well as 21 experiments and 105 patients for the contrasts "Dystonia < Controls". Many neuroimaging studies investigated patients with writer's cramp or other forms of focal hand dystonia, but also other forms of focal or segmental dystonia (torticollis, ble-pharospasms, oromandibular dystonia, and laryngeal dys-

tonia) as well as generalized dystonia had been studied (Table I). Studies of paroxystic dystonia or dystonic tremor were not found using our search profile.

The ALE meta-analysis showed consistent increases in task-related activation in patients with dystonia relative to healthy controls. Significant convergence of activation maxima was found in the somatosensory cortex as well as the right middle temporal gyrus (Table II, Fig. 1). In the somatosensory cortex, increased activation was found almost mirrored symmetrically in both hemispheres with two distinct activation maxima in each hemisphere. One maximum was located in the rostral part of the parietal operculum and belonged to the secondary somatosensory cortex (S2), while the other maximum was located in the ventral part of the primary somatosensory area (S1), which contains the sensory presentations of the larynx and face.

The ALE meta-analysis also yielded consistent decreases in task-related activation in dystonia patients relative to healthy controls. ALE showed convergence of activation maxima in the supplementary motor area (SMA), left post-central gyrus, right superior temporal gyrus and dorsal midbrain, extending into the thalamus and cerebellum (Table II, Fig. 1). The deactivation maxima in SMA were located in the transition zone between SMA-proper and rostral SMA, extending into the very dorsal part of the anterior cingulate cortex. The maximum in the postcentral gyrus showing decreased task-related activation in dystonic patients was located within the hand representation of S1 which was more dorsally than the maximum showing increased task-related activation (Fig. 1).

We also conducted meta-analyses separately for tasks probing face or laryngeal muscles and tasks engaging hand muscles. The analysis only considering movements of face/laryngeal muscles showed the same bilateral increase in the sensory face area in patients with dystonia as the main meta-analyses. However, the motor-related decrease in the hand area of dystonia patients was not present. Conversely, only considering manual motor tasks yielded a consistent increase in the postcentral gyrus in the hand area of dystonia patients (Fig. 2), which was not present in the main meta-analyses, while the increase in the sensory face area disappeared.

Finally, ALE based on the 14 studies on patients with focal and segmental dystonia revealed an increase in task-related activation in the left caudal cingulate gyrus (Fig. 3). This activation maximum did not emerge in the meta-analysis including all forms of primary dystonia and was located ventrally to the SMA cluster where dystonic patients showed a decrease in task-related activation. Further, the activity decrease in the dorsal midbrain was no longer significant, when ALE was restricted to the 14 studies on focal dystonia. All other between-group differences in task-related sensorimotor activations that were found in the meta-analyses including all forms of primary dystonia, remained significant in the meta-analyses including only patients with focal and segmental dystonia.

TABLE II. Activation-likelihood-estimation analyses for between-group contrasts

		MN	II coordinates (n	nm)	
Neural region	Side	X	Y	Z	z-value
Increased activation between dystonia and controls (18	experiments, 101	oatients)			
Cluster 1:					
Maximum 1: pre-central gyrus, M1	Right	50	-4	30	7.47
Maximum 2: Inferior parietal lobule, S2	Right	60	-14	10	5.72
Cluster 2:	Ü				
Maximum 1: Primary somatosensory cortex, S1	Left	-54	-2	20	6.38
Cluster 3:					
Maximum 1: Primary somatosensory cortex, S1	Left	-38	-16	36	5.56
Maximum 2: Inferior parietal lobule, S2	Left	-48	-8	34	5.20
Cluster 4:					
Maximum 1: Middle temporal gyrus	Right	60	-30	-4	5.36
Decreased activation between dystonia and controls (2)	experiments, 105	patients)			
Cluster 1:	•	,			
Maximum 1: preSMA/SMA	Left	-8	0	54	5.48
Maximum 2: preSMA/ACC	Left	-2	12	48	4.58
Maximum 3: SMA	Left	-16	-8	62	3.24
Cluster 2:					
Maximum 1: dorsal midbrain <sup>a</sup>		2	-30	-6	4.29
Maximum 2: left cerebellum	Left	-8	-36	-12	3.45
Maximum 3: right thalamus	Right	4	-18	2	3.29
Maximum 4: upper cerebellar vermis	Right	6	-36	-14	3.26
Cluster 3:	O				
Maximum 1: Superior temporal gyrus (middle part)	Right	50	-6	-8	4.09
Cluster 4:	0				
Maximum 1: Primary somatosensory cortex, S1 <sup>b</sup>	Left	-52	-18	46	5.19

Clusters with convergence of activation maxima are reported at a statistical threshold of P < 0.05 cluster-corrected. Separate metaanalyses were performed where studies were divided into (i) experiments with hand vs face tasks and (ii) experiments with patients with focal and segmental vs all forms of dystonia.

<sup>a</sup>This cluster disappeared when only patients with focal and segmental dystonia were included. In addition, this meta-analysis showed increased activation of the middle cingulate gyrus (-4/12/38, z-value: 5.79) in patients with focal and segmental dystonia (see Fig. 3). <sup>b</sup>This cluster did not remain significant when only considering face tasks. Only considering hand tasks showed increased activation of the left postcentral gyrus at the hand area (-40/-26/52, z-value: 4.71) in the contrast dystonia > control (see Fig. 2).

# **DISCUSSION**

ALE meta-analyses identified regional changes in task-related activity in primary dystonia, which clustered in three cortical regions, including the somatosensory cortex, mesial pre-motor cortex, and right lateral temporal cortex. The most prominent differences in sensorimotor activation between patients and controls emerged in the anterior and inferior part of the parietal cortex. Patients showed a bilateral pattern of increased activation in S1 and S2 with two distinct activation maxima in the ventral part of the postcentral gyrus and the anterior part of the parietal operculum.

# **Primary Somatosensory Cortex (SI)**

The postcentral region showing increased task-related activation in dystonia was located in the ventral region of S1 where the face and larynx are somatotopically represented. Conversely, a more dorsal cluster in the left postcentral gyrus, located within the hand representation of S1, showed

the opposite pattern, namely a relative decrease in task-related activation in patients with dystonia.

We wondered whether the bilateral increase in taskrelated activation confined to the face area in S1 and the left-hemispheric reduction in activation confined to the S1 hand area were related to the differences in tasks used in experiments. This prompted us to conduct additional meta-analyses which only considered face-related experiments. This analysis showed increased activation of the sensory face area in dystonia patients, while the decrease in activation within the sensory hand area disappeared. Likewise, a meta-analysis which only included experiments involving manual motor tasks showed increased activation of the hand area in the postcentral gyrus, but no alterations in the face area. These patterns indicate that the location of altered activation in S1 has a somatotopic relation to the sensory feedback that is produced in the body part engaged in the task. The fact that most fMRI studies required patients to move the upper limb or oropharyngeal and laryngeal muscles may explain the lack of an

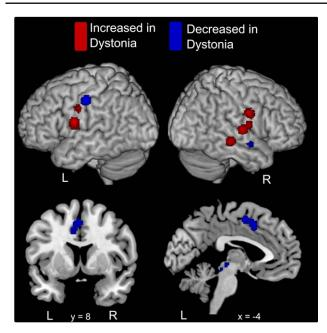

Figure 1.

Convergence of activation maxima for the group comparison between patients with dystonia and healthy controls. Red clusters indicate increased activity in dystonia patients compared to healthy controls, blue clusters indicate decreased activity in dystonia patients compared to healthy controls. Results are thresholded at P < 0.05 FWE corrected at the cluster level. L, left; R, right.

abnormal activity pattern in the leg representation of S1. This negative finding should therefore not be taken as evidence that sensory processing in the leg area is normal in dystonia.

The abnormal activation of S1 during sensorimotor tasks is in good agreement with a large body of research showing abnormal processing of somatosensory inputs in dystonia. First, sensory processing is impaired in dystonia, including temporal and spatial discrimination [Bara-Jimenez et al., 2000; Molloy et al 2003]. Second, aberrant cortical sensory processing and deficient afferent cortical inhibition has been demonstrated in patients with focal dystonia [Abbruzzese et al., 2001; Elbert et al., 1998]. Third, in a monkey model of task-specific hand dystonia, the emergence of dystonic symptoms was paralleled by a distortion and enlargement of sensory representations indicating aberrant sensory plasticity [Byl et al., 1996, Bara-Jimenez, 1998].

# Secondary Somatosensory Cortex (S2)

Our meta-analysis also yielded an abnormal activation pattern in the S2. Relative to healthy controls, patients with dystonia showed a symmetrical over-activation in the parietal operculum. Eickhoff et al [2006] used an observer-

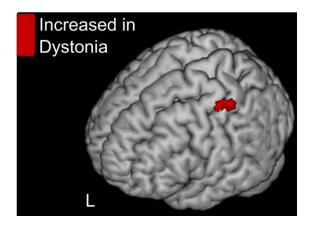

Figure 2.

When only considering studies with manual motor tasks, there was a consistent increase in the hand area of the left postcentral gyrus in patients with dystonia. Results are thresholded at P < 0.05 family-wise error corrected at the cluster level. L, left.

independent approach to define areal borders, in the parietal opercular cortex. Based on differences in the cytoarchitectonic profile, observer-independent parcellation showed that the human parietal operculum consists of four subregions: areas OP 1-4. Areas =OP1, OP 4, and OP 3, thought to be human homologues of areas SII, PV, and VS, respectively [Eickhoff et al.,, 2006, Eickhoff et al., 2007a]. A somatotopic arrangement in SII was found in non-human primates and humans [Disbrow et al., 2000], and somatotopy distinguishing face, hand and trunk was confirmed

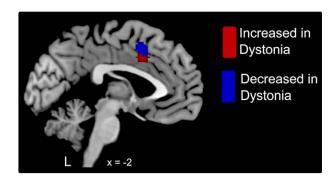

Figure 3.

Differences in activation between dystonia patients and healthy controls as revealed by meta-analyses discarding studies of patients with generalized dystonia. The figure illustrates the additional finding of increased middle cingulate gyrus activation in patients with focal and segmental dystonia compared to healthy controls (marked in red). Please note that all areas shown in Fig. I except the midbrain region also significantly differed between dystonia patients and healthy controls when discarding patients with generalized dystonia. Results are thresholded at P < 0.05 family-wise error corrected at the cluster level. L, left; R, right.

[Eickhoff et al., 2008]. The anatomical connectivity pattern suggests that the sub-regions SII (OP 1) and PV (OP 4) are implicated in integrating multimodal information across body parts [Disbrow et al., 2000]. Accordingly, the lateral parietal operculum was found to be activated in healthy subjects when they were touched and when they observed touching [Keysers et al., 2004]. Therefore, we hypothesize that the symmetric increase in the rostral part of the parietal operculum (area OP4) might reflect increased sensitivity to multimodal somatosensory input and deficient multisensory integration.

### **Mesial Premotor Areas**

The meta-analysis detected impaired activation of the SMA in patients with dystonia. The SMA cluster was centered on the vertical commissure anterior (VCA) line (y=0), which marks the transition zone from SMA-proper to pre-SMA. Since the SMA cluster extended into both, the rostral part of SMA-proper and the caudal part of pre-SMA, the ALE meta-analysis indicated deficient sensorimotor activation of both regions. The SMA-proper and pre-SMA are two functionally and structurally distinct areas. Therefore, we discuss the potential significance of the activity decrease in dystonia in these two areas separately.

The SMA-proper is closely interconnected with M1 and the motor part of the basal ganglia, and has direct connections to the spinal cord [Alexander et al., 1986; He et al., 1995; Muakkassa and Strick, 1979]. SMA-proper is activated during a variety of motor tasks, e.g., finger tapping [Boecker et al., 1994], sequential movements [Gerloff et al., 1997] or simple stimulus response paradigms [Kloppel et al., 2007] and is thought to be involved in core aspects of motor control such as motor preparation, -initiation, and -execution. The prominent role of SMA-proper in movement execution is reflected by its rostro-caudal somatotopical organization. The face and hand representations are located more rostrally and ventrally than the foot representations although there is substantial spatial overlap [Cauda et al., 2011; Chainay et al., 2004; Luppino et al., 1991]. Therefore, deficient task-related activation in rostral SMA-proper may be due to the fact that most neuroimaging studies in dystonia used tasks requiring manual or orofacial movements.

In contrast to SMA-proper, the pre-SMA is a prefrontal area subserving more cognitive aspects of motor control [Nachev et al., 2008], such as detecting and inhibiting erroneous responses [Mostofsky and Simmonds, 2008], switching between competing motor programs [Isoda and Hikosaka, 2007] and modulating the speed-accuracy tradeoff [Forstmann et al., 2008]. Our ALE meta-analysis revealed that the alterations in task-related activity also included the pre-SMA. This result shows that abnormal motor control extends beyond alterations in executive sensorimotor functions affecting cognitive aspects of motor control.

A sub-analysis of neuroimaging studies on patients with non-generalized dystonia revealed a cluster with increased activity in the mid-cingulate cortex, corresponding to the caudal cingulate motor zone [Picard and Strick, 2001]. The anterior cingulate zone has projections to premotor, primary motor and parietal areas, brainstem motor nuclei and spinal cord, which has been shown in monkey studies [Morecraft and Van Hoesen, 1992] and human tractography studies [Beckmann et al., 2009]. The caudal cingulate motor zone is an executive motor area, which contributes to context-sensitive control of actions for instance actions in response to pain [Perini et al., 2013]. Of note, an altered activation of the anterior cingulate area has been found in patients with focal musician's dystonia and was ascribed to abnormal error prediction and deficient feed forward control of motor commands [Lee et al., 2013].

# Middle and Superior Temporal Gyrus

The meta-analysis revealed increased activation of the right posterior middle temporal gyrus (MTG) and decreased activation of the superior temporal gyrus (STG) in idiopathic dystonia. These regions are associated with language processing, and the studies that revealed these changes were primarily studies of spasmodic dysphonia with a vocalization or whispering task. It was previously described that the right STG was activated during voice processing [Belin et al., 2000], and exhibited stronger responses to a variety of vocally expressed emotions rather than to neutral prosody [Ethofer et al., 2009], with activation related to pitch [Peck et al., 2009]. The STG is reportedly involved in audio-motor integration for vocal production [Hickok et al., 2003] as well as conscious self-monitoring of speech output [Hashimoto and Sakai, 2003; Schulz et al., 2005]. Therefore, it is possible that the abnormal activations in the lateral temporal cortex might be related to abnormal self-monitoring of vocal output in dystonia.

# **Subcortical Structures**

Our meta-analysis revealed decreased activation in the midbrain. Previously it was found that lesions in pontomesencephalic areas may elicit secondary dystonia [Loher and Krauss, 2009] and brain stem pathology has been described in DYT 1 dystonia [McNaught et al., 2004]. It was recently suggested that cervical dystonia is a disorder of a midbrain network for covert attentional orienting involving both the sensory and motor laminae of the superior colliculus [Hutchinson et al., 2014], and the result from the meta-analysis might fit with that theory.

The meta-analysis did not reveal consistent activity changes in the basal ganglia. However, this negative finding does not imply that the basal ganglia are not involved in the pathophysiology underlying dystonia. For instance, the putamen contralateral to the affected hand displayed a distorted somatotopic organization in patients with task-

specific hand dystonia [Delmaire et al., 2005]. Since an alteration of somatotopy might not translate into a significant change in task-related activation, such abnormalities might not be detected in a meta-analysis, which is based on magnitude differences in task-related activation between dystonic patients and healthy controls. Recent advances in fMRI using higher field strength might allow for a more fine-grained analysis of movement-related activation in the basal ganglia.

A growing body of evidence implicates cerebellar dysfunction in the pathophysiology of primary dystonia [for review, see Prudente et al., 2014]. We found a decreased activation in the left cerebellum and right cerebellar vermis that may corroborate the recent description of dystonia as a network disorder, involving both the corticostriato-pallido-thalamo-cortical and cerebellothalamo-cortical pathways [Lehericy et al., 2013].

### **LIMITATIONS**

This ALE study comprises a relatively low number of studies. 10 fMRI and 8 [<sup>15</sup>O]H<sub>2</sub>O PET studies. In addition, some of the experiments were conducted in the same patient group and thus do not constitute independent observations. Currently, no procedure exists to formally estimate a sufficient sample size in terms of studies, experiments, and subjects. A more conservative ALE in which only one MA map is generated for each subject group instead of each experiment [Turkeltaub et al., 2012] would significantly reduce power in the ALE analyses, which is already affected by the low number of studies that could be included. Furthermore, this approach would not take into account that different experimental tasks probe activity related to different aspects of sensorimotor control in dystonia.

### **CONCLUSIONS**

Our meta-analytical approach identified several brain regions where patients with idiopathic dystonia displayed a consistent alteration in task-related activity during sensorimotor tasks. Activation changes converged on clusters in somatosensory areas, mesial premotor areas and superior and medial temporal gyrus. These regional changes in sensorimotor activity suggest that various forms of idiopathic dystonias share common abnormalities in sensorimotor integration that are consistently expressed across a range of motor tasks.

# **ACKNOWLEDGMENTS**

The study was supported by a "Grant of Excellence on the Control of Actions" sponsored by Lundbeckfonden (Principal investigator: Hartwig R. Siebner). S.B.E. was supported by the Deutsche Forschungsgemeinschaft, the National Institute of Mental Health and the European Commission (Human Brain Project).

### REFERENCES

- Abbruzzese G, Marchese R, Buccolieri A, Gasparetto B, Trompetto C (2001): Abnormalities of sensorimotor integration in focal dystonia: a transcranial magnetic stimulation study. Brain 124: 537–545.
- Albanese A, Bhatia K, Bressman SB, DeLong MR, Fahn S, Fung VSC, Hallett M, Jankovic J, Jinnah HA, Klein C, Lang AE, Mink JW, Teller JK (2013): Phenomenology and classification of dystonia: a consensus update. Mov Disord 28:863–873.
- Alexander GE, DeLong MR, Strick PL (1986): Parallel organization of functionally segregated circuits linking basal ganglia and cortex. Annu Rev Neurosci 9:357–381.
- Ali SO, Thomassen M, Schulz GM, Hosey LA, Varga M, Ludlow CL, Braun AR (2006): Alterations in CNS activity induced by botulinum toxin treatment in spasmodic dysphonia: an H215O PET study. J Speech Lang Hear Res 49:1127–1146.
- Bara-Jimenez W, Catalan MJ, Hallett M, Gerloff C (1998): Abnormal somatosensory homunculus in dystonia of the hand. Ann Neurol 44:828–831.
- Bara-Jimenez W, Shelton P, Sanger TD, Hallett M (2000): Sensory discrimination capabilities in patients with focal hand dystonia. Ann Neurol 47:377–380.
- Beckmann M, Johansen-Berg H, Rushworth MF (2009): Connectivity-based parcellation of human cingulate cortex and its relation to functional specialization. J Neurosci 29:1175–1190.
- Belin P, Zatorre RJ, Lafaille P, Ahad P, Pike B (2000): Voice-selective areas in human auditory cortex. Nature 403:309–312.
- Boecker H, Kleinschmidt A, Requardt M, Hanicke W, Merboldt KD, Frahm J (1994): Functional cooperativity of human cortical motor areas during self-paced simple finger movements. A high-resolution MRI study. Brain 117:1231–1239.
- Bressman SB, de Leon D, Brin MF, Risch N, Burke RE, Greene PE, Shale H, Fahn S (1989): Idiopathic dystonia among Ashkenazi Jews: evidence for autosomal dominant inheritance. Ann Neurol 26:612–620.
- Byl NN, Merzenich MM, Jenkins WM (1996): A primate genesis model of focal dystonia and repetitive strain injury: I. Learning-induced dedifferentiation of the representation of the hand in the primary somatosensory cortex in adult monkeys. Neurology 47:508–520.
- Carbon M, Argyelan M, Habeck C, Ghilardi MF, Fitzpatrick T, Dhawan V, Pourfar M, Bressman SB, Eidelberg D (2010): Increased sensorimotor network activity in DYT1 dystonia: a functional imaging study. Brain 133:690–700.
- Cauda F, Giuliano G, Federico D, Sergio D, Katiuscia S (2011): Discovering the somatotopic organization of the motor areas of the medial wall using low-frequency BOLD fluctuations. Hum Brain Mapp 32:1566–1579.
- Ceballos-Baumann AO, Passingham RE, Warner T, Playford ED, Marsden CD, Brooks DJ (1995): Overactive prefrontal and underactive motor cortical areas in idiopathic dystonia. Ann Neurol 37:363–372.
- Ceballos-Baumann AO, Sheean G, Passingham RE, Marsden CD, Brooks DJ (1997): Botulinum toxin does not reverse the cortical dysfunction associated with writer's cramp. A PET study. Brain 120: 571–582.
- Chainay H, Krainik A, Tanguy ML, Gerardin E, Le BD, Lehericy S (2004): Foot, face and hand representation in the human supplementary motor area. Neuroreport 15:765–769.
- de Vries PM, Johnson KA, de Jong BM, Gieteling EW, Bohning DE, George MS, Leenders KL (2008): Changed patterns of

- cerebral activation related to clinically normal hand movement in cervical dystonia. Clin Neurol Neurosurg 110:120–128.
- Defazio G, Berardelli A, Hallett M (2007): Do primary adult-onset focal dystonias share aetiological factors? Brain 130:1183–1193.
- Delmaire C, Krainik A, Tezenas du MS, Gerardin E, Meunier S, Mangin JF, Sangla S, Garnero L, Vidailhet M, Lehéricy S (2005): Disorganized somatotopy in the putamen of patients with focal hand dystonia. Neurology 64:1391–1396.
- Disbrow E, Roberts T, Krubitzer L (2000): Somatotopic organization of cortical fields in the lateral sulcus of Homo sapiens: evidence for SII and PV. J Comp Neurol 418:1–21.
- Dresel C, Haslinger B, Castrop F, Wohlschlaeger AM, Ceballos-Baumann AO (2006): Silent event-related fMRI reveals deficient motor and enhanced somatosensory activation in orofacial dystonia. Brain 129:36–46.
- Eickhoff SB, Schleicher A, Zilles K, Amunts K (2006): The human parietal operculum. I. Cytoarchitectonic mapping of subdivisions. Cereb Cortex 16:254–267.
- Eickhoff SB, Grefkes C, Zilles K, Fink GR (2007a): The somatotopic organization of cytoarchitectonic areas on the human parietal operculum. Cereb Cortex 17:1800–1811.
- Eickhoff SB, Paus T, Caspers S, Grosbras MH, Evans AC, Zilles K, Amunts K (2007b): Assignment of functional activations to probabilistic cytoarchitectonic areas revisited. Neuroimage 36:511–521.
- Eickhoff SB, Grefkes C, Fink GR, Zilles K (2008): Functional lateralization of face, hand, and trunk representation in anatomically defined human somatosensory areas. Cereb Cortex 18: 2820–2830.
- Eickhoff SB, Laird AR, Grefkes C, Wang LE, Zilles K, Fox PT (2009): Coordinate-based activation likelihood estimation metaanalysis of neuroimaging data: a random-effects approach based on empirical estimates of spatial uncertainty. Hum Brain Mapp 30:2907–2926.
- Eickhoff SB, Bzdok D, Laird AR, Kurth F, Fox PT (2012): Activation likelihood estimation meta-analysis revisited. Neuroimage 59:2349–2361.
- Elbert T, Candia V, Altenmuller E, Rau H, Sterr A, Rockstroh B, Pantev C, Taub E (1998): Alteration of digital representations in somatosensory cortex in focal hand dystonia. Neuroreport 9: 3571–3575.
- Ethofer T, Kreifelts B, Wiethoff S, Wolf J, Grodd W, Vuilleumier P, Wildgruber D (2009): Differential influences of emotion, task, and novelty on brain regions underlying the processing of speech melody. J Cogn Neurosci 21:1255–1268.
- Forstmann BU, Dutilh G, Brown S, Neumann J, von Cramon DY, Ridderinkhof KR, Wagenmakers EJ (2008): Striatum and pre-SMA facilitate decision-making under time pressure. Proc Natl Acad Sci U S A 105:17538–17542.
- Gerloff C, Corwell B, Chen R, Hallett M, Cohen LG (1997): Stimulation over the human supplementary motor area interferes with the organization of future elements in complex motor sequences. Brain 120:1587–1602.
- Hashimoto Y, Sakai KL (2003): Brain activations during conscious self-monitoring of speech production with delayed auditory feedback: an fMRI study. Hum Brain Mapp 20:22–28.
- Havrankova P, Walker ND, Operto G, Sieger T, Vymazal J, Jech R (2012): Cortical pattern of complex but not simple movements is affected in writer's cramp: a parametric event-related fMRI study. Clin Neurophysiol 123:755–763.
- He SQ, Dum RP, Strick PL (1995): Topographic organization of corticospinal projections from the frontal lobe: motor areas on the medial surface of the hemisphere. J Neurosci 15:3284–3306.

- Hickok G, Buchsbaum B, Humphries C, Muftuler T (2003): Auditory-motor interaction revealed by fMRI: speech, music, and working memory in area Spt. J Cogn Neurosci 15:673–682.
- Hutchinson M, Isa T, Molloy A, Kimmich O, Williams L, Molloy F, Moore H, Healy DG, Lynch T, Walsh C, Butler J, Reilly RB, Walsh R, O'Riordan S (2014): Cervical dystonia: a disorder of the midbrain network for covert attentional orienting. Front Neurol 5:54
- Ibanez V, Sadato N, Karp B, Deiber MP, Hallett M (1999): Deficient activation of the motor cortical network in patients with writer's cramp. Neurology 53:96–105.
- Isoda M, Hikosaka O (2007): Switching from automatic to controlled action by monkey medial frontal cortex. Nat Neurosci 10:240–248.
- Kadota H, Nakajima Y, Miyazaki M, Sekiguchi H, Kohno Y, Amako M, Arino H, Nemoto K, Sakai N (2010): An fMRI study of musicians with focal dystonia during tapping tasks. J Neurol 257:1092–1098.
- Keysers C, Wicker B, Gazzola V, Anton JL, Fogassi L, Gallese V (2004): A touching sight: SII/PV activation during the observation and experience of touch. Neuron 42:335–346.
- Kloppel S, van ET, Glauche V, Vongerichten A, Münchau A, Frackowiak RS, Büchel C, Weiller C, Siebner HR (2007): The effect of handedness on cortical motor activation during simple bilateral movements. Neuroimage 34:274–280.
- Lee A, Furuya S, Karst M, Altenmüller E (2013): Alteration in forward model prediction of sensory outcome of motor action in focal hand dystonia. Front Hum Neurosci 7:172
- Lehericy S, Tijssen MA, Vidailhet M, Kaji R, Meunier S (2013): The anatomical basis of dystonia: current view using neuroimaging. Mov Disord 28:944–957.
- Lerner A, Shill H, Hanakawa T, Bushara K, Goldfine A, Hallett M (2004): Regional cerebral blood flow correlates of the severity of writer's cramp symptoms. Neuroimage 21:904–913.
- Loher TJ, Krauss JK (2009): Dystonia associated with pontomesencephalic lesions. Mov Disord 24:157–167.
- Luppino G, Matelli M, Camarda RM, Gallese V, Rizzolatti G (1991): Multiple representations of body movements in mesial area 6 and the adjacent cingulate cortex: an intracortical microstimulation study in the macaque monkey. J Comp Neurol 311:463–482.
- McNaught KS, Kapustin A, Jackson T, Jengelley TA, Jnobaptiste R, Shashidharan P, Perl DP, Pasik P, Olanow CW (2004): Brainstem pathology in DYT1 primary torsion dystonia. Ann Neurol 56:540–547.
- Molloy FM, Carr TD, Zeuner KE, Dambrosia JM, Hallett M (2003): Abnormalities of spatial discrimination in focal and generalized dystonia. Brain 126:2175–2182.
- Morecraft RJ, Van Hoesen GW (1992): Cingulate input to the primary and supplementary motor cortices in the rhesus monkey: evidence for somatotopy in areas 24c and 23c. J Comp Neurol 322:471–489.
- Mostofsky SH, Simmonds DJ (2008): Response inhibition and response selection: two sides of the same coin. J Cogn Neurosci 20:751–761.
- Muakkassa KF, Strick PL (1979): Frontal lobe inputs to primate motor cortex: evidence for four somatotopically organized 'premotor' areas. Brain Res 177:176–182.
- Nachev P, Kennard C, Husain M (2008): Functional role of the supplementary and pre-supplementary motor areas. Nat Rev Neurosci 9:856–869.
- Neychev VK, Gross RE, Lehericy S, Hess EJ, Jinnah HA (2011): The functional neuroanatomy of dystonia. Neurobiol Dis 42:185–201.

- Obermann M, Vollrath C, de Greiff A, Gizewski ER, Diener HC, Hallett M, Maschke M (2010): Sensory disinhibition on passive movement in cervical dystonia. Mov Disord 25:2627–2633.
- Opavsky R, Hlustik P, Otruba P, Kanovsky P (2011): Sensorimotor network in cervical dystonia and the effect of botulinum toxin treatment: a functional MRI study. J Neurol Sci 306:71–75.
- Opavsky R, Hlustik P, Otruba P, Kanovsky P (2012): Somatosensory cortical activation in cervical dystonia and its modulation with botulinum toxin: an fMRI study. Int J Neurosci 122: 45–52.
- Peck KK, Galgano JF, Branski RC, Bogomolny D, Ho M, Holodny AI, Kraus DH (2009): Event-related functional MRI investigation of vocal pitch variation. Neuroimage 44:175–181.
- Peller M, Zeuner KE, Munchau A, Quartarone A, Weiss M, Knutzen A, Hallett M, Deuschl G, Siebner HR (2006): The basal ganglia are hyperactive during the discrimination of tactile stimuli in writer's cramp. Brain 129:2697–2708.
- Perini I, Bergstrand S, Morrison I (2013): Where pain meets action in the human brain. J Neurosci 33:15930–15939.
- Phukan J, Albanese A, Gasser T, Warner T (2011): Primary dystonia and dystonia-plus syndromes: clinical characteristics, diagnosis, and pathogenesis. Lancet Neurol 10:1074–1085.
- Picard N, Strick PL (2001): Imaging the premotor areas. Curr Opin Neurobiol 11:663–672.
- Playford ED, Passingham RE, Marsden CD, Brooks DJ (1998): Increased activation of frontal areas during arm movement in idiopathic torsion dystonia. Mov Disord 13:309–318.

- Preibisch C, Berg D, Hofmann E, Solymosi L, Naumann M (2001): Cerebral activation patterns in patients with writer's cramp: a functional magnetic resonance imaging study. J Neurol 248:10–17.
- Prudente CN, Hess EJ, Jinnah HA (2014): Dystonia as a network disorder: what is the role of the cerebellum? Neuroscience 260:23–35.
- Quartarone A, Siebner HR, Rothwell JC (2006): Task-specific hand dystonia: can too much plasticity be bad for you? Trends Neurosci 29:192–199.
- Schrag AE, Mehta AR, Bhatia KP, Brown RJ, Frackowiak RS, Trimble MR, Ward NS, Rowe JB (2013): The functional neuroimaging correlates of psychogenic versus organic dystonia. Brain 136:770–781.
- Schulz GM, Varga M, Jeffires K, Ludlow CL, Braun AR (2005): Functional neuroanatomy of human vocalization: an H215O PET study. Cereb Cortex 15:1835–1847.
- Simonyan K, Ludlow CL (2010): Abnormal activation of the primary somatosensory cortex in spasmodic dysphonia: an fMRI study. Cereb Cortex 20:2749–2759.
- Sohn YH, Hallett M (2004): Surround inhibition in human motor system. Exp Brain Res 158:397–404.
- Turkeltaub PE, Eden GF, Jones KM, Zeffiro TA (2002): Meta-analysis of the functional neuroanatomy of single-word reading: method and validation. Neuroimage 16:765–780.
- Turkeltaub PE, Eickhoff SB, Laird AR, Fox M, Wiener M, Fox P (2012): Minimizing within-experiment and within-group effects in Activation Likelihood Estimation meta-analyses. Hum Brain Mapp 33:1–13.