

Neurological update: gliomas and other primary brain tumours in adults

Sebastian Brandner^{1,2}  · Zane Jaunmuktane^{1,3}

Received: 4 September 2017 / Revised: 14 October 2017 / Accepted: 16 October 2017 / Published online: 2 November 2017
© The Author(s) 2017. This article is an open access publication

Abstract The emerging understanding of molecular changes in a wide range of brain tumours has led to a significant shift in how these tumours are diagnosed, managed and treated. This article will provide a hands-on overview of the relevant biomarkers and their association with newly defined biological tumour entities.

Keywords IDH · ATRX · TERT · EGFR · BRAF · Histone · Mutation · Astrocytoma · Oligodendroglioma · Glioblastoma · Ependymoma · BRAF inhibitor · Tumour heterogeneity · MGMT · Temozolomide

Introduction

The traditional approach to diagnose brain tumours is the examination of a histological specimen. Conventionally, pathologists make the histological diagnosis by assessing morphological features of cellular atypia, variation of nuclear size (anisonucleosis), shape (pleomorphism), mitotic activity, cell density, characteristic architectural patterns, vascular properties, and cell necrosis. With the exception of

histone-mutant diffuse midline gliomas, these cytoarchitectural characteristics are taken into account when assigning a malignancy grade to the tumour according to the WHO classification scheme [28]. This is still the mainstay of the diagnostic approach and is suitable and adequate for the vast majority of tumours, including brain tumours. While a small proportion of brain tumours in adults is caused by germ line mutations and is associated with a number of syndromes, the majority of adult gliomas develop sporadically. Recent combined efforts by large research consortia have, however, led to the discovery of a number of key mutations, chromosome copy number variations and epigenetic alterations in a range of intrinsic brain tumours [27], challenging the clinical relevance of the traditional diagnostic approach. The first most detailed molecular subclassification of brain tumours has been achieved with medulloblastomas, a malignant, predominantly paediatric, brain tumour arising in the cerebellum, whereby the gene expression profile reflects the activation of distinct signalling pathways and correlates much better with clinical outcome and therapy response than the conventional subclassification approaches based on histological features [54]. In adults, the most common intrinsic brain tumours are gliomas, such as glioblastomas, astrocytomas, oligodendrogliomas and ependymomas, arising throughout the neuraxis and displaying variable biological behaviour. The discovery of mutations in specific genes has revolutionised our understanding of the pathogenesis of many type of glioma and has subsequently led to a biomarker-driven classification which in current practice not only supplements, but increasingly overrides the histological diagnosis. Another important development is the recognition of clinically relevant, molecularly defined tumour classes. Mounting evidence indicates that for certain nosological entities, for example, IDH-mutant astrocytomas [40] or ependymomas [31], the molecular profile much better reflects the biological

✉ Sebastian Brandner
s.brandner@ucl.ac.uk

¹ Division of Neuropathology, National Hospital for Neurology and Neurosurgery, University College London NHS Foundation Trust, Queen Square, London WC1N 3BG, UK

² Department of Neurodegeneration, Institute of Neurology, University College London, Queen Square, London WC1N 3BG, UK

³ Department of Molecular Neuroscience, Institute of Neurology, University College London, Queen Square, London WC1N 3BG, UK

behaviour, superseding the relevance of conventional histological grading, which is based on histological features.

The focus of this review article is limited to primary, intrinsic brain tumours occurring in adults. Each molecularly defined diagnostic group, i.e. IDH-mutant astrocytomas or oligodendrogliomas, histone-mutant gliomas, BRAF-mutant gliomas and ependymomas will be discussed separately with an emphasis on the specific molecular alterations in each group and their clinical relevance.

IDH-mutant gliomas: astrocytomas, glioblastomas and oligodendrogliomas

Genetics and pathology

The discovery of mutations in the isocitrate dehydrogenase genes 1 and 2 (*IDH1*, *IDH2*) in 2008 was a major breakthrough towards molecular biomarker-driven diagnosis of adult gliomas [34]. Mutations on codon 132 or 172 of the *IDH1* and *IDH2* genes, respectively, results in “neo-enzymatic activity” with the production of the novel oncometabolite 2-hydroxyglutarate [11] causing widespread methylation of the tumour cell DNA [55] and altered regulation

of histone methylation [9]. IDH-mutant gliomas mainly arise in young adults in their second to fourth decade of life and are rare in people over 55 [7]. *IDH* mutations occur in two classes of gliomas, astrocytomas and oligodendrogliomas. IDH-mutant astrocytomas over time progress to IDH-mutant anaplastic astrocytomas and IDH-mutant glioblastomas, previously also known as secondary glioblastomas. However, the IDH-mutant anaplastic astrocytoma and IDH-mutant glioblastoma can also develop de novo with no previous clinical and radiological evidence of a lower grade glioma. The majority (90%) of both astrocytomas and oligodendrogliomas carry a specific point mutation (R132H) in the *IDH1* gene [19], which can be detected immunohistochemically with a mutation-specific antibody [5]. The detection of the other mutations (Fig. 1) requires sequencing of the *IDH1* and *IDH2* genes [20, 36]. The presence of an *IDH1* or *IDH2* mutation is also required for the diagnosis of oligodendroglioma and anaplastic oligodendroglioma. The previously known entity of oligoastrocytoma was defined on histological grounds only and is now extinct [44], as there is robust evidence that the *IDH* mutations segregate either with the chromosomal codeletion of 1p/19q in oligodendrogliomas, or with a loss of function mutation in the *ATRX* gene (alpha thalassaemia/mental retardation syndrome X-linked)

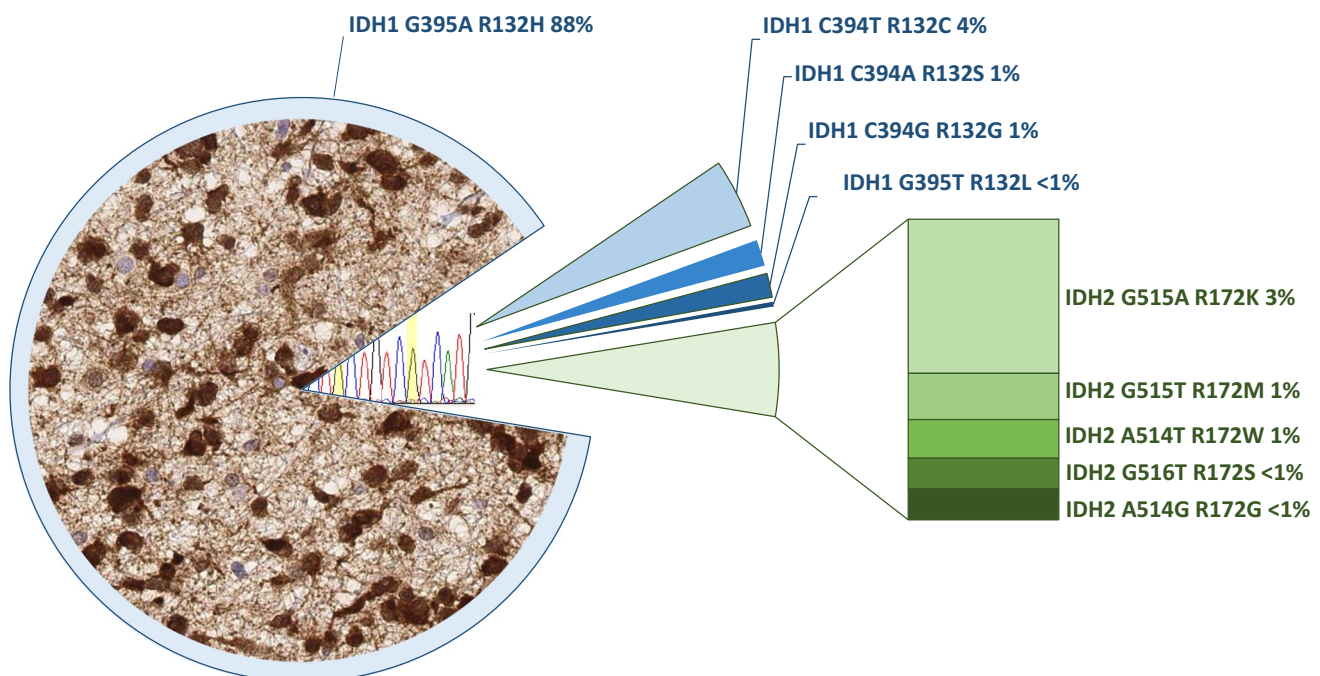

Fig. 1 Frequency of *IDH1* and *IDH2* mutations in a cohort of 747 oligodendroglial and astrocytic tumours (extracted from the data in [19]) and two added rare *IDH2* mutations. The left part of the graph shows a typical histological image of immunostaining in an *IDH1* R132H mutant astrocytoma with an antibody detecting this specific mutation. Approximately 90% of all IDH-mutant tumours and 95% of *IDH1* mutations are detected with this antibody. The remaining *IDH1*

mutations and all *IDH2* mutations are most commonly detected by sequencing the hotspot on codon 132 (*IDH1*) and 172 (*IDH2*) (right part of the figure). The frequency of IDH-mutant gliomas rapidly decreases with the age of the patient. The probability of an alternative *IDH* mutation is < 6% in a 50-year-old patient and decreases to < 1% in patients aged > 54 years [7]

in astrocytomas [41] (Fig. 2). Combined 1p/19q loss (also known as 1p/19q codeletion) can be tested with a number of molecular methods, such as fluorescent in situ hybridisation (FISH), qPCR and various array technologies. Mutations in the *ATRX* gene are routinely tested in most laboratories by immunostaining for the *ATRX* protein, which detects loss of expression resulting from the majority of *ATRX*

gene mutations [23, 25]. However, a small proportion of mutations in the *ATRX* gene does not result in the loss of protein expression, and thus are not detectable by immunohistochemistry. Sequencing of the *ATRX* gene would be desirable, but is currently not practical in routine diagnostics in most laboratories, due to the large size of the *ATRX* gene and the wide range of mutation sites. Diagnostically

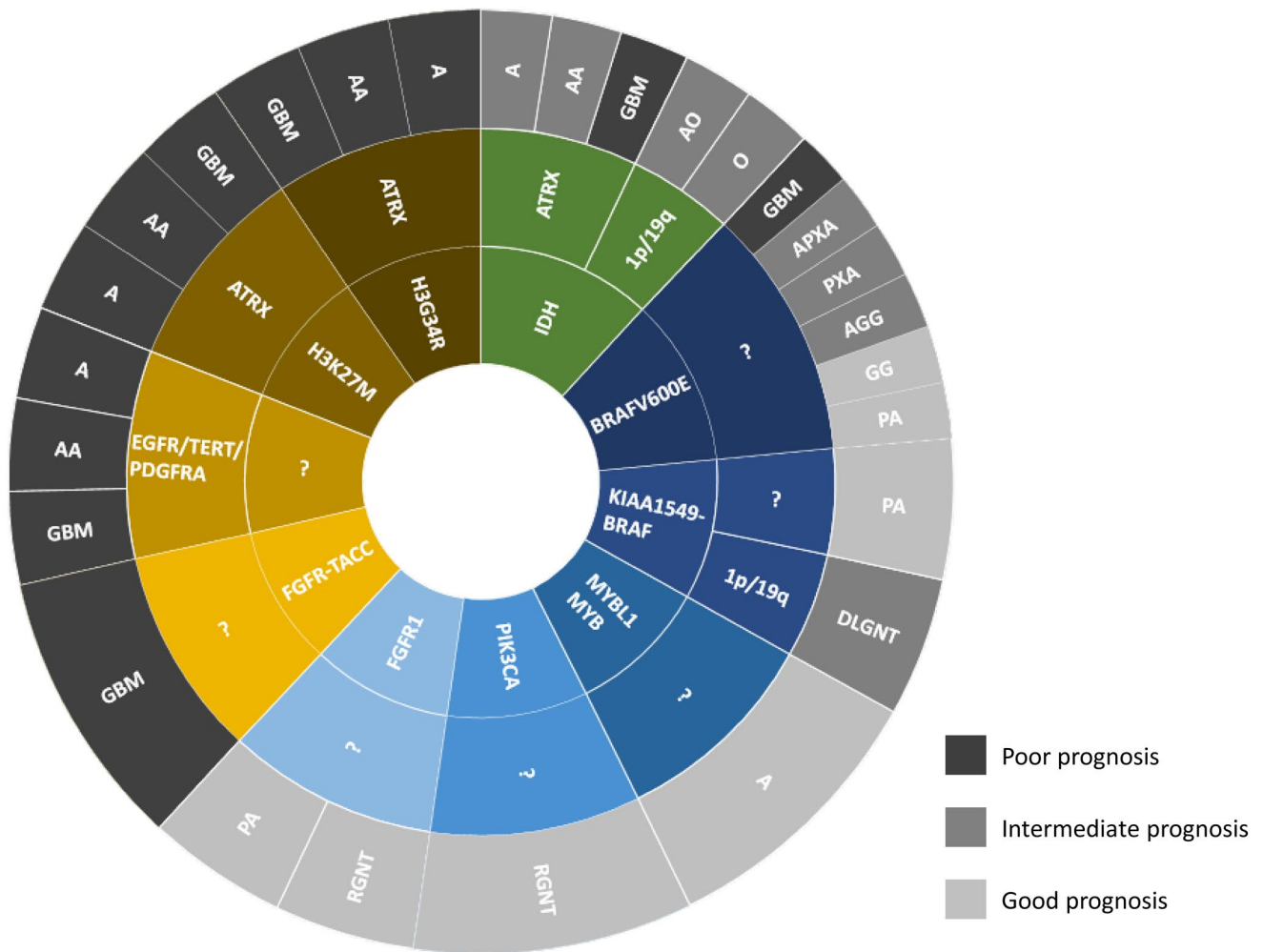

Fig. 2 Simplified scheme of known genetic alterations in the most common glial and glioneuronal tumours. The inner circle shows the presumed driver mutation, such as *IDH* (green), histone H3.3 K27M, G34R, *FGFR-TACC* fusion (brown), or *BRAF* alterations (dark blue), *MYB/MYBL1*, *PIK3CA* and *FGFR1* (lighter blue shades). The middle circle shows known additional mutations that are associated with the respective tumour entities. For example, in the group of *IDH*-mutant tumours, the 1p/19q codeletion defines the oligodendroglioma, whilst the *ATRX* mutation defines the *IDH*-mutant astrocytoma. The *IDH*-wildtype glioblastoma (light brown) currently does not have a defined driver mutation, but it contains a combination of signature alterations such as *EGFR* or *PDRGRA* amplifications, *TERT* promoter mutation and others. The outer circle shows the histological diagnosis with the abbreviations corresponding to the following histological entities: A astrocytoma, AA anaplastic astrocytoma, GBM glioblastoma, O oligodendroglioma, AO anaplastic oligoden-

droglioma, PXA pleomorphic xanthoastrocytoma, APXA anaplastic pleomorphic xanthoastrocytoma, GG ganglioglioma, AGG anaplastic ganglioglioma, PA pilocytic astrocytoma, DLGNT diffuse leptomeningeal glioneuronal tumour, RGNT rosette forming glioneuronal tumour. The grey shades for each histological diagnosis indicate the prognosis: light grey corresponds to good prognosis and darkest grey corresponds to poorest prognosis. Note that tumours with identical histological diagnoses, depending on their underlying genetic alteration, can show different biological behaviour and thus have a different prognosis. For example, H3 K27M mutant gliomas (brown) can have a low- or high-grade histological appearance but all have a poor prognosis. Conversely, *BRAF*-mutant gliomas cover a wide spectrum prognoses ranging from benign to highly malignant tumours. The diagram is for illustrative purposes and does not reflect frequencies of any of these entities

useful is the additional testing for mutations in the promoter region of telomerase reverse transcriptase (*TERT*), which leads to an upregulation of the telomerase complex activity, increasing tumour cell survival. Two hotspots in the *TERT* promoter (C228T or C250T) are strongly associated with oligodendrogliomas. Whilst *TERT* promoter mutations are also seen in a proportion of IDH-wildtype glioblastomas and other tumours, they are generally not seen in IDH-mutant astrocytomas [24]. IDH-mutant glioblastomas almost never show EGFR amplification, unlike their IDH-wildtype counterparts (see below) [41]. Of note, *IDH* mutations also are mutually exclusive with mutations in the *BRAF* gene (see below and Fig. 2).

Clinical relevance

The prognosis is currently determined more by the patient's age, performance status and the molecular genetic profile of IDH-mutant tumours, than by standard treatment options such as surgery, radiotherapy and chemotherapy [57]. The combination of *IDH* mutation and 1p/19q codeletion predicts a favourable response to upfront combined radiochemotherapy. The importance of a 1p/19q codeletion, in particular, in anaplastic oligodendrogliomas has been demonstrated in several prospective phase 3 trials [56]. While IDH-mutant astrocytomas have a poorer prognosis than IDH-mutant, 1p/19q codeleted oligodendrogliomas, IDH-mutant glioblastomas have a considerably better prognosis than IDH-wildtype glioblastomas [59]. Importantly, there appears to be little difference in overall survival between IDH-mutant WHO grade II astrocytomas and WHO grade III IDH-mutant anaplastic astrocytomas, in this instance challenging the current histological approach in assigning a malignancy grade to tumours [40]. A targeted therapy in the form of a “vaccine” has been developed against IDH-mutant tumour cells and is currently being rolled out in a clinical trial [48]. The production of a specific oncometabolite by IDH-mutant tumours has also led to studies measuring 2-hydroxyglutarate in body fluids, such as plasma and urine [14], and by imaging techniques [8] to assess disease progression and/or response to therapy.

IDH-wildtype gliomas: glioblastomas and their precursors

Genetics and pathology

Glioblastoma is the most common primary malignant brain tumour in adults. Glioblastoma shows a variable, but usually characteristic histopathological appearance and poses no diagnostic challenge in most cases. The morphological diagnostic features include tumour necrosis and/or microvascular

proliferation (vessels with multilayered abnormal endothelium) in a diffusely infiltrating, mitotically active astrocytic tumour. A challenge to diagnose glioblastoma histologically arises from small biopsies, which may contain only the infiltration zone of the tumour. It is increasingly important in clinical practice to recognise diffusely infiltrating gliomas, which do not show high-grade features by imaging or histology, yet represent early forms of IDH-wildtype glioblastoma [39] (Fig. 2). Prior to the discovery of *IDH* mutations as biomarkers of diffuse astrocytomas, such “early” glioblastomas were morphologically indistinguishable from other forms of astrocytomas but showed a rapid progression, posing a significant challenge to the WHO classification system. Currently, no specific mutation has been identified in IDH-wildtype glioblastomas that could serve as a useful biomarker, in the same way that *IDH* mutations do for oligodendrogliomas and astrocytomas. Instead, an increasing number of genetic and epigenetic alterations are discovered in IDH-wildtype glioblastomas, indicating that the nosological entity of an IDH-wildtype glioblastoma encompasses tumours with multiple distinct molecular signatures. The molecular alterations in IDH-wildtype glioblastomas include mutations in the *TERT* promoter [24], chromosome 10q loss, 7p gain or *EGFR* amplification, (some with an additional *EGFR* *vIII* mutation), *ID2*, *MYCN* and *PDGFRA* amplifications and *CDKN2A/B* deletions [45]. Molecular testing for these alterations can be helpful in identifying glioblastomas even in small samples, which do not demonstrate histological diagnostic criteria for glioblastoma (Fig. 2). It is now well established that the *p53* gene, one of the first genes found to be frequently altered in gliomas, can be mutant in both IDH-wildtype and IDH-mutant glioblastomas [25], and therefore the detection of *p53* mutations is diagnostically and prognostically not relevant [2]. A small proportion of IDH-wildtype glioblastomas harbour a *BRAF* V600E point mutation (see below) or *FGFR-TACC* fusions [13].

Clinical relevance

The molecular alterations mentioned above can under certain circumstances be diagnostically useful, and thus may be important for adequate treatment planning. However, none of these tests have any proven prognostic or predictive significance on their own. The only known biomarker indicating a benefit from treatment with a specific alkylating agent (temozolomide) is the methylation status of the MGMT promoter. MGMT is a DNA repair protein which repairs chemotherapy-induced alkylation at the O6 position of guanine, thus counteracting the effects of alkylating chemotherapy. Methylation of the MGMT promoter is thought to silence gene expression and therefore reduce the repair activity of the protein. MGMT promoter methylation is associated with prolonged progression free and overall survival in patients

with glioblastoma, who are treated with temozolomide [51, 56]. It must be noted that MGMT promoter methylation can occur in many other cancers and therefore cannot be used as a diagnostic marker. There are a number of ongoing clinical trials and emerging trials for both newly diagnosed and recurrent glioblastomas, using inhibitory drugs targeting specific cellular pathways or immunotherapy-based approaches with monoclonal antibodies or dendritic cell-derived vaccines. However, the existence of several molecularly and prognostically distinct subtypes of IDH-wildtype glioblastomas, and their highly infiltrative nature may contribute to the difficulties in finding an effective and tailored treatment for them.

BRAF-mutant gliomas

Genetics and pathology

Somatic mutations in the *BRAF* gene were initially discovered in melanomas and in a wide range of other cancers including colorectal and ovarian tumours as early as 2002 [12]. A decade later, mutations in the *BRAF* gene, the V600E point mutation in particular, have been demonstrated in a range of low-grade IDH-wildtype glial and glioneuronal tumours [47], and also are increasingly recognised in malignant variants [47, 53]. Mutations in the *BRAF* gene activate the MAP kinase pathway cascade, stimulating cell growth. Tumours in which this point mutation is most commonly found are pleomorphic xanthoastrocytoma (PXA, 60%), ganglioglioma and gangliocytoma (30%), subependymal giant cell astrocytoma (SEGA, 40%), desmoplastic infantile glioma (10%) and pilocytic astrocytoma (5% infratentorial and 20% supratentorial) [3, 10]. Unlike the well-defined molecular classes of IDH-mutant tumours, the V600E point mutation in the *BRAF* gene occurs only in a subset of these nosological tumour entities. In other words, while the presence of *IDH* mutation is required for the molecular diagnosis of an astrocytoma or oligodendroglioma, in tumours such as ganglioglioma, pleomorphic xanthoastrocytoma or pilocytic astrocytoma the *BRAF* V600E mutation is not always present. The *BRAF* V600E mutation has also been documented in a morphological variant of glioblastoma (epithelioid glioblastoma). It is being debated if epithelioid glioblastoma represents the most malignant form of PXA [53].

Currently, the detection of the *BRAF* V600E mutation is diagnostically useful for confirmation of a neoplastic process, but it does not identify a specific nosological entity. With personalised, targeted therapy in mind, in the future it may be more relevant to test for this mutation rather than providing a detailed histological characterisation of these brain tumours.

Apart from a single substitution V600E mutation, other mutations in the *BRAF* gene, which can occur in IDH-wildtype gliomas and glioneuronal tumours, include rearrangements, duplications and fusions with other genes and their detection may be diagnostically helpful. *KIAA1549-BRAF* fusions are particularly frequently seen in pilocytic astrocytomas, a low grade, predominantly paediatric tumour arising most commonly in the posterior fossa. This fusion mutation is most common (approximately 85%) in posterior fossa pilocytic astrocytomas, and less frequently (50–60%) in hemispheric and diencephalic locations [10]. Those pilocytic astrocytomas which do not harbour *KIAA1549-BRAF* fusion mutations, have been found to have mutations in genes encoding constituents of the MAP kinase pathway, including *FGFR1* and *NTRK* gene family, *NF1*, *PTPN11*, *KRAS* and *RAF1* [10, 21, 60].

Clinical relevance

Inhibition of the activating effects caused by the *BRAF* V600E mutation was the rationale for developing inhibitor drugs interrupting the BRAF/MEK component of the MAP kinase pathway. Target-specific drugs (e.g. Vemurafenib, Dabrafenib) were developed and initially approved for the treatment of *BRAF* V600E mutant melanomas, and have since been trialled first in malignant, and more recently in low-grade *BRAF* V600E mutant brain tumours [1, 35]. The development of drug resistance has led to the generation of MEK inhibiting drugs (e.g. Trametinib, Cobimetinib) which seem to be effective in combination with BRAF inhibitors [16, 18]. BRAF fusions have no known prognostic value, however, tumours bearing these mutations may in the future benefit from MAP kinase pathway inhibitors [43].

Histone-mutant gliomas

Genetics and pathology

Mutations in the histone genes have recently been demonstrated in several malignant tumours, including high-grade gliomas. Several histone gene families exist, and the most commonly affected histone genes in brain tumours encode histone variant H3.3 (*H3F3A*, *H3F3B*), and less commonly histone variant H3.1 (*HIST1H3B*, *HIST1H3C*) [22]. The identified missense mutations affect three specific amino acids in the N-terminal tail of histone H3 (i.e. K27M, G34R and G34V). These mutations are highly specific, and are considered as “driver” mutations, i.e. tumour-initiating [49]. The histone H3.3 K27M mutation almost exclusively occurs in CNS tumours of the midline (thalamus, basal ganglia, brain stem and spinal cord) mostly in children, but as the mutation can be easily detected by immunohistochemistry

with a histone H3.3 K27M mutation-specific antibody, it is increasingly frequently identified also in adults [6]. The H3 K27M mutant diffuse midline gliomas of the brain stem are also known as diffuse intrinsic pontine gliomas (DIPG). H3 K27M mutant gliomas correspond to WHO grade IV (i.e. the most malignant grade) irrespective of their histological appearance. Therefore, these tumours form the first entity in the WHO classification in which the molecular signature, rather than the morphology, defines the grade of malignancy. Instead tumours outside the midline, i.e. in the cerebral hemispheric regions, more commonly carry the histone H3.3 G34R or rarely G34V mutations. The majority of these mutations are found in the *H3F3A* gene. A proportion of histone-mutant tumours also harbour mutations in the *ATRX* gene. These often result in the loss of nuclear protein expression in tumour cells, which can be detected by immunohistochemistry and thus facilitate a more rapid histological diagnosis (Fig. 2).

Clinical relevance

For paediatric patients with diffuse intrinsic pontine gliomas (DIPG), the largest group of histone-mutant tumours, treatment options are very limited with no effective conventional chemotherapeutic agents, and radiation therapy being the standard of care, with a poor survival rate of less than 10% 2 years after diagnosis [26]. Although as of now, there is no specific treatment available for histone-mutant gliomas, the discovery of mutations in histone genes and ongoing further research into the underlying mechanisms has laid the foundation for the development of targeted therapies with the aim to inhibit histone methylase and demethylase (reviewed in [26]). H3.3 K27M mutations lead to a global reduction of trimethylated H3K27 (H3K27me3). The level of trimethylation at this residue is regulated by the methylating enzyme EZH2 and the de-methylating JMJD3. High EZH2 levels correlate with poor overall survival, suggesting it as a potential target, and experimental preclinical studies are promising [29]. Another strategy focuses on the inhibition of the demethylase JMJD3; such a treatment has been successful in preclinical studies (reviewed in [50]).

Other low-grade glial and glioneuronal tumours

Genetics and pathology

This paragraph summarises a number of rare, histologically diverse tumours, comprising dysembryoplastic neuroepithelial tumour (DNET), the above-mentioned ganglioglioma with its histological and grading variants (gangliocytoma, a predominantly neuronal variant, and anaplastic ganglioglioma, a malignant variant). Other rare entities in this

group are desmoplastic infantile astrocytoma (DIA) and ganglioglioma (DIG), papillary glioneuronal tumour, rosette forming glioneuronal tumour (RGNT), diffuse leptomeningeal glioneuronal tumour (also described as disseminated oligodendroglioma-like leptomeningeal neoplasm [42]), central neurocytoma and cerebellar liponeurocytoma. Apart from the anaplastic form of the ganglioglioma these lesions are well-differentiated, slow-growing neoplasms, which have distinct histologies, and varied genetic profiles. The *BRAF* V600E mutations occur in a proportion of gangliogliomas (see above) and rarely in DIA/DIG. Papillary glioneuronal tumours are rare, clinically benign and are characterised by a very specific chromosomal translocation resulting in a fusion oncogene *SLC44A1-PRKCA* [4]. RGNT occurs in the fourth and occasionally in the third ventricle and elsewhere periventricularly. They are rare, have a distinctive rosetting histological pattern and harbour mutations in the *PIK3CA* and *FGFR1* genes [17], but they currently have little diagnostic value as the histology is characteristic and unique in most instances. The rare diffuse leptomeningeal glioneuronal tumour has entered the 2016 update of the WHO classification as a new entity. Although it often shows histological similarities to oligodendroglioma, and harbours a solitary 1p or combined 1p/19q deletion, importantly it is not *IDH* mutant. *KIAA1549-BRAF* fusions can be present either alone or in conjunction with the 1p or 1p/19q deletions in diffuse leptomeningeal glioneuronal tumours [42]. An important differential diagnosis to this tumour is the pilocytic astrocytoma, which can have similar histological features (for example, clear cell morphology and leptomeningeal spread) and often harbours the *KIAA1549-BRAF* fusion. The central neurocytoma has a characteristic histology and apart from WNT pathway activation and *MYCN* amplification in some tumours, no characteristic mutations have been identified. Central neurocytoma can resemble, histologically, an oligodendroglioma, but can be molecularly easily discriminated as they have no *IDH* mutations or 1p/19q codeletion. A group of histologically relatively indistinct low-grade astrocytomas in children and young adults have emerged over the last years. These tumours do not harbour mutations in the *IDH*, *BRAF* or histone genes, but instead are characterised by *MYBL* gene rearrangements [37, 38, 60], which are thought to be driver mutations.

Clinical relevance

Most of the low-grade glial and glioneuronal tumours are benign have distinct histologies and the molecular markers identified in research studies are therefore of limited diagnostic value. Given their rarity and relatively indolent clinical behaviour, it is also unlikely that these tumours will be on the priority list in the near future for the development of

target-specific therapy against the disease causing genetic defect.

Ependymomas

Genetics and pathology

Ependymomas (and their variants subependymoma and myxopapillary ependymoma) are glial neoplasms predominantly arising within, or in the vicinity of, the ventricles and the spinal cord. The molecular classification of ependymomas has proven more meaningful for prognostication than the histological grading [31, 58], and although the nosological entity of anaplastic ependymoma is still recognised in the 2016 update of the WHO classification, it is clearly acknowledged that there is no association between histological grade and biological behaviour or survival. Over the last decade, distinct molecular subgroups of ependymomas have been demonstrated with various genetic techniques. Recently, a

uniform molecular classification scheme has been proposed, based on DNA methylation profiling, resulting in nine distinct molecular subgroups (Fig. 3): three molecular groups are allocated to each, supratentorial, posterior fossa and spinal locations. In the supratentorial location, ependymomas with the presence of a fusion gene between *C11ORF95* and *RELA* (ST-EPN-RELA) have a poor prognosis, and in the posterior fossa location the ependymoma group PF-EPN-A is characterised by a poor prognosis. All other ependymomas [the two remaining supratentorial groups ST-EPN-YAP1 (YAP fusion) and ST-EPN-SE (subependymoma) and the two remaining infratentorial groups PF-EPN-B, PF-EPN-SE (subependymoma)] show a comparatively good prognosis [31]. As all spinal ependymomas have a good prognosis (when completely surgically resected), a molecular characterisation is not essential in routine clinical pathological practice. Surrogate markers have recently been identified for some of these subgroups and can be easily implemented into routine diagnostic practice. Immunohistochemical detection of the global reduction of H3K27me3 is highly sensitive and

Location	Pathology	Abbreviation	Molecular profile (IHC surrogate marker)	WHO Grade			Overall survival 5Y	Age distribution			Gender distrib		
				I	II	III		4	18	60	M:F	1:3	1:1	3:1
Supratentorial (ST)	Subependymoma	ST-SE	Balanced				100						
	Ependymoma (WHO grades II & III)	ST-EPN YAP1	11q aberr, YAP1 fusion				100						
		ST-EPN RELA	11q aberr, RELA-Fusion, Chromotrypsis IHC: L1CAM, p65/RelA				75						
Posterior fossa (PF)	Subependymoma	PF-SE	Balanced				100						
	Ependymoma (WHO grades II & III)	PF-EPN-A	Balanced IHC: H3K27me3				68						
		PF-EPN-B	Chr Instability				100						
Spinal (SP)	Subependymoma	SP-SE	6q del				100						
	Myxopapillary Ependymoma	SP-MPE	Chr Instability				100						
	Ependymoma (WHO grades II & III)	SP-EPN	Chr Instability NF2				100						

Fig. 3 Diagrammatic summary of the most recent molecular subgrouping of ependymomas based on DNA methylation patterns [30, 31]. These molecular subgroups are genetically, epigenetically, transcriptionally, demographically and clinically distinct. Three topographically distinct overarching groups are identified, supratentorial (ST), posterior fossa (PF) and spinal (SP). Within each group there

are three molecularly distinct molecular subgroups. Two of these nine groups are characterised by poor 5 year survival. The molecular profile column includes the immunohistochemically detectable surrogate markers of the PF-EPN-A and ST-EPN-RELA. All spinal tumours show favourable outcome when surgically completely removed

specific for PF-EPN-A and robustly discriminates them from PF-EPN-B, thus aiding prognostication [32]. The ST-EPN-RELA subgroup can be identified by immunostaining for the surrogate markers L1 cell adhesion molecule (L1CAM) or anti-NF κ B (p65, RelA) [15], the latter based on the discovery that C11orf95–RELA fusions drive oncogenic NF- κ B signalling in ependymoma [33].

Clinical relevance

It is recommended that outside clinical trials, the WHO grading of ependymal tumours should not be used for the treatment decision [30]. Instead, the demonstration of nine clinically, demographically and molecularly distinct ependymoma entities offers new opportunities for (molecular) evidence-based treatments. A consensus publication [30] emphasises the controversy of the traditional histological grading system, and highlights the importance of the recognition of the molecular subgroups and mandates the use of the molecular classification of ependymomas for the enrolment in prospective clinical trials. However, as the recognition of the molecularly distinct subgroups is a recent development, no validated clinical trial data are available yet. This provides opportunities for the development of pre-clinical model systems and inclusion of advanced, genome wide molecular tests, such as methylation arrays and subsequent algorithmic classification into the routine diagnostics of supratentorial and infratentorial ependymomas.

Conclusion and outlook

Many of the tumour entities described in this review are now defined by the presence of a mutation that serves as a biomarker, and there is now a consensus that certain brain tumour types should be diagnosed according to distinct biomarker profiles rather than histological features alone. It is striking, that the histological grade in some entities has become subordinate to the molecular profile, e.g. in ependymomas [31] and possibly also in IDH-mutant astrocytomas [40]. Continuous advances in next generation sequencing and methylation arrays will increasingly aid the diagnosis of some brain tumour entities [52] and help the prognostication of others [46]. A molecular classifying algorithm based on DNA methylation profile has been developed for most types of brain tumours, helping pathologists in establishing the diagnosis of histologically unusual tumours and to determine the molecular subclasses for example of medulloblastomas or ependymomas (<http://www.molecularneuropathology.org>). In those entities, e.g. Histone H3-, or IDH-wildtype glioblastomas, where no driver mutations are found, identification of molecular heterogeneity and characterisation of molecular subgroups in histologically similar tumours will

help in the design of novel, more effective targeted therapies. The main clinical relevance of identifying specific (epi) genetic alterations in each tumour is in their potential to serve as target for inhibitor drugs, or for the development of therapies, such as immunotherapy with vaccines aiming at the destruction of cells expressing a mutant protein [48].

Acknowledgements This study was funded by Cancer Research UK C416/A23615, National Institute for Health Research Biomedical Research Centre's funding scheme to (UCLH), The Brain Tumour Charity (Grant no. 8/128) and Brain Tumour Research UK to SB.

Compliance with ethical standards

Conflicts of interest The authors declare no conflict of interest.

Open Access This article is distributed under the terms of the Creative Commons Attribution 4.0 International License (<http://creativecommons.org/licenses/by/4.0/>), which permits unrestricted use, distribution, and reproduction in any medium, provided you give appropriate credit to the original author(s) and the source, provide a link to the Creative Commons license, and indicate if changes were made.

References

- Banerjee A, Jakacki RI, Onar-Thomas A, Wu S, Nicolaidis T, Young Poussaint T, Fangusaro J, Phillips J, Perry A, Turner D, Prados M, Packer RJ, Qaddoumi I, Gururangan S, Pollack IF, Goldman S, Doyle LA, Stewart CF, Boyett JM, Kun LE, Fouladi M (2017) A phase I trial of the MEK inhibitor selumetinib (AZD6244) in pediatric patients with recurrent or refractory low-grade glioma: a Pediatric Brain Tumor Consortium (PBTC) study. *Neuro Oncol* 19:9
- Berger B, Capper D, Lemke D, Pfenning PN, Platten M, Weller M, von Deimling A, Wick W, Weiler M (2010) Defective p53 antiangiogenic signaling in glioblastoma. *Neuro Oncol* 12:894–907
- Brandner S, von Deimling A (2015) Diagnostic, prognostic and predictive relevance of molecular markers in gliomas. *Neuropathol Appl Neurobiol* 41:694–720
- Bridge JA, Liu XQ, Sumegi J, Nelson M, Reyes C, Bruch LA, Rosenblum M, Puccioni MJ, Bowdino BS, McComb RD (2013) Identification of a novel, recurrent SLC44A1–PRKCA fusion in papillary glioneuronal tumor. *Brain Pathol* 23:121–128
- Capper D, Weissert S, Balss J, Habel A, Meyer J, Jäger D, Ackermann U, Tessmer C, Korshunov A, Zentgraf H, Hartmann C, von Deimling A (2010) Characterization of R132H mutation-specific IDH1 antibody binding in brain tumors. *Brain Pathol* 20:245–254
- Castel D, Philippe C, Calmon R, Le Dret L, Truffaux N, Boddaert N, Pages M, Taylor KR, Saulnier P, Lacroix L, Mackay A, Jones C, Sainte-Rose C, Blauwblomme T, Andreuolo F, Puget S, Grill J, Varlet P, Debily MA (2015) Histone H3F3A and HIST1H3B K27M mutations define two subgroups of diffuse intrinsic pontine gliomas with different prognosis and phenotypes. *Acta Neuropathol* 130:815–827
- Chen L, Voronovich Z, Clark K, Hands I, Mannas J, Walsh M, Nikiforova MN, Durbin EB, Weiss H, Horbinski C (2014) Predicting the likelihood of an isocitrate dehydrogenase 1 or 2 mutation in diagnoses of infiltrative glioma. *Neuro Oncol* 16:1478–1483
- Choi C, Raisanen JM, Ganji SK, Zhang S, McNeil SS, An Z, Madan A, Hatanpaa KJ, Vemireddy V, Sheppard CA, Oliver D, Hulsey KM, Tiwari V, Mashimo T, Battiste J, Barnett S, Madden

- CJ, Patel TR, Pan E, Malloy CR, Mickey BE, Bachoo RM, Maher EA (2016) Prospective longitudinal analysis of 2-hydroxyglutarate magnetic resonance spectroscopy identifies broad clinical utility for the management of patients with IDH-mutant glioma. *J Clin Oncol* 34:4030–4039
9. Chowdhury R, Yeoh KK, Tian YM, Hillringhaus L, Bagg EA, Rose NR, Leung IK, Li XS, Woon EC, Yang M, McDonough MA, King ON, Clifton JJ, Klose RJ, Claridge TD, Ratcliffe PJ, Schofield CJ, Kawamura A (2011) The oncometabolite 2-hydroxyglutarate inhibits histone lysine demethylases. *EMBO Rep* 12:463–469
 10. Collins VP, Jones DT, Giannini C (2015) Pilocytic astrocytoma: pathology, molecular mechanisms and markers. *Acta Neuropathol* 129:775–788
 11. Dang L, White DW, Gross S, Bennett BD, Bittinger MA, Driggers EM, Fantin VR, Jang HG, Jin S, Keenan MC, Marks KM, Prins RM, Ward PS, Yen KE, Liau LM, Rabinowitz JD, Cantley LC, Thompson CB, Vander Heiden MG, Su SM (2010) Cancer-associated IDH1 mutations produce 2-hydroxyglutarate. *Nature* 465:966
 12. Davies H, Bignell GR, Cox C, Stephens P, Edkins S, Clegg S, Teague J, Woffendin H, Garnett MJ, Bottomley W, Davis N, Dicks E, Ewing R, Floyd Y, Gray K, Hall S, Hawes R, Hughes J, Kosmidou V, Menzies A, Mould C, Parker A, Stevens C, Watt S, Hooper S, Wilson R, Jayatilake H, Gusterson BA, Cooper C, Shipley J, Hargrave D, Pritchard-Jones K, Maitland N, Chenevix-Trench G, Riggins GJ, Bigner DD, Palmieri G, Cossu A, Flanagan A, Nicholson A, Ho JW, Leung SY, Yuen ST, Weber BL, Seigler HF, Darrow TL, Paterson H, Marais R, Marshall CJ, Wooster R, Stratton MR, Futreal PA (2002) Mutations of the BRAF gene in human cancer. *Nature* 417:949–954
 13. Di Stefano AL, Fucci A, Frattini V, Labussiere M, Mokhtari K, Zoppoli P, Marie Y, Bruno A, Boisselier B, Giry M, Savatovsky J, Touat M, Belaid H, Kamoun A, Idbaih A, Houillier C, Luo FR, Soria JC, Tabernero J, Eoli M, Patera R, Yip S, Petrecca K, Chan JA, Finocchiaro G, Lasorella A, Sanson M, Iavarone A (2015) Detection, characterization, and inhibition of FGFR–TACC fusions in IDH wild-type glioma. *Clin Cancer Res* 21:3307–3317
 14. Fathi AT, Nahed BV, Wander SA, Iafate AJ, Borger DR, Hu R, Thabet A, Cahill DP, Perry AM, Joseph CP, Muzikansky A, Chi AS (2016) Elevation of urinary 2-hydroxyglutarate in IDH-mutant glioma. *Oncologist* 21:214–219
 15. Figarella-Branger D, Lechapt-Zalcman E, Tabouret E, Junger S, de Paula AM, Bouvier C, Colin C, Jouvét A, Forest F, Andreiuolo F, Quintin-Roue I, Machel MC, Heitzmann A, Milin S, Sevestre H, Godfraind C, Labrousse F, Metellus P, Scavarda D, Pietsch T (2016) Supratentorial clear cell ependymomas with branching capillaries demonstrate characteristic clinicopathological features and pathological activation of nuclear factor-kappaB signaling. *Neuro Oncol* 18:919–927
 16. Flaherty KT, Infante JR, Daud A, Gonzalez R, Kefford RF, Sosman J, Hamid O, Schuchter L, Cebon J, Ibrahim N, Kudchadkar R, Burris HA 3rd, Falchook G, Algazi A, Lewis K, Long GV, Puzanov I, Lebowitz P, Singh A, Little S, Sun P, Allred A, Ouellet D, Kim KB, Patel K, Weber J (2012) Combined BRAF and MEK inhibition in melanoma with BRAF V600 mutations. *N Engl J Med* 367:1694–1703
 17. Gessi M, Moneim YA, Hammes J, Goschzik T, Scholz M, Denkhäus D, Waha A, Pietsch T (2014) FGFR1 mutations in rosette-forming glioneuronal tumors of the fourth ventricle. *J Neuropathol Exp Neurol* 73:580–584
 18. Gibney GT, Zager JS (2013) Clinical development of dabrafenib in BRAF mutant melanoma and other malignancies. *Expert Opin Drug Metab Toxicol* 9:893–899
 19. Hartmann C, Meyer J, Balss J, Capper D, Mueller W, Christians A, Felsberg J, Wolter M, Mawrin C, Wick W, Weller M, Herold-Mende C, Unterberg A, Jenken JW, Wesseling P, Reifenberger G, von Deimling A (2009) Type and frequency of IDH1 and IDH2 mutations are related to astrocytic and oligodendroglial differentiation and age: a study of 1,010 diffuse gliomas. *Acta Neuropathol* 118:469–474
 20. Horbinski C (2013) What do we know about IDH1/2 mutations so far, and how do we use it? *Acta Neuropathol* 125:621–636
 21. Jones DT, Hutter B, Jäger N, Korshunov A, Kool M, Warnatz HJ, Zichner T, Lambert SR, Ryzhova M, Quang DA, Fontebasso AM, Stutz AM, Hutter S, Zuckermann M, Sturm D, Gronych J, Lasitschka B, Schmidt S, Seker-Cin H, Witt H, Sultan M, Ralser M, Northcott PA, Hovestadt V, Bender S, Pfaff E, Stark S, Faury D, Schwartzentruber J, Majewski J, Weber UD, Zapatka M, Raeder B, Schlesner M, Worth CL, Bartholomae CC, von Kalle C, Imbusch CD, Radomski S, Lawrenz C, van Sluis P, Koster J, Volckmann R, Versteeg R, Lehrach H, Monoranu C, Winkler B, Unterberg A, Herold-Mende C, Milde T, Kulozik AE, Ebinger M, Schuhmann MU, Cho YJ, Pomeroy SL, von Deimling A, Witt O, Taylor MD, Wolf S, Karajannis MA, Eberhart CG, Scheurle W, Hasselblatt M, Ligon KL, Kieran MW, Korbel JO, Yaspo ML, Brors B, Felsberg J, Reifenberger G, Collins VP, Jabado N, Eils R, Lichter P, Pfister SM, International Cancer Genome Consortium PedBrain Tumor P (2013) Recurrent somatic alterations of FGFR1 and NTRK2 in pilocytic astrocytoma. *Nat Genet* 45:927–932
 22. Kallappagoudar S, Yadav RK, Lowe BR, Partridge JF (2015) Histone H3 mutations—a special role for H3.3 in tumorigenesis? *Chromosoma* 124:177–189
 23. Kannan K, Inagaki A, Silber J, Gorovets D, Zhang J, Kasthuber ER, Heguy A, Petrini JH, Chan TA, Huse JT (2012) Whole-exome sequencing identifies ATRX mutation as a key molecular determinant in lower-grade glioma. *Oncotarget* 3:1194–1203
 24. Koelsche C, Sahm F, Capper D, Reuss D, Sturm D, Jones DT, Kool M, Northcott PA, Wiestler B, Bohmer K, Meyer J, Mawrin C, Hartmann C, Mittelbronn M, Platten M, Brokinkel B, Seiz M, Herold-Mende C, Unterberg A, Schittenhelm J, Weller M, Pfister S, Wick W, Korshunov A, von Deimling A (2013) Distribution of TERT promoter mutations in pediatric and adult tumors of the nervous system. *Acta Neuropathol* 126:907–915
 25. Liu XY, Gerges N, Korshunov A, Sabha N, Khuong-Quang DA, Fontebasso AM, Fleming A, Hadjadj D, Schwartzentruber J, Majewski J, Dong Z, Siegel P, Albrecht S, Croul S, Jones DT, Kool M, Tonjes M, Reifenberger G, Faury D, Zadeh G, Pfister S, Jabado N (2012) Frequent ATRX mutations and loss of expression in adult diffuse astrocytic tumors carrying IDH1/IDH2 and TP53 mutations. *Acta Neuropathol* 124:615–625
 26. Long W, Yi Y, Chen S, Cao Q, Zhao W, Liu Q (2017) Potential new therapies for pediatric diffuse intrinsic pontine glioma. *Front Pharmacol* 8:495
 27. Louis DN, Perry A, Burger P, Ellison DW, Reifenberger G, von Deimling A, Aldape K, Brat D, Collins VP, Eberhart C, Figarella-Branger D, Fuller GN, Giangaspero F, Giannini C, Hawkins C, Kleihues P, Korshunov A, Kros JM, Beatriz Lopes M, Ng HK, Ohgaki H, Paulus W, Pietsch T, Rosenblum M, Rushing E, Soylemezoglu F, Wiestler O, Wesseling P, International Society Of N-H (2014) International Society Of Neuropathology-Haarlem consensus guidelines for nervous system tumor classification and grading. *Brain Pathol* 24:429–435
 28. Louis DN, Perry A, Reifenberger G, von Deimling A, Figarella-Branger D, Cavenee WK, Ohgaki H, Wiestler OD, Kleihues P, Ellison DW (2016) The 2016 World Health Organization classification of tumors of the central nervous system: a summary. *Acta Neuropathol* 131:803–820
 29. Mohammad F, Weissmann S, Leblanc B, Pandey DP, Hojfeldt JW, Comet I, Zheng C, Johansen JV, Rapin N, Porse BT, Tvardovskiy A, Jensen ON, Olaciregui NG, Lavarino C, Sunol M, de Torres C, Mora J, Carcaboso AM, Helin K (2017) EZH2 is a potential

- therapeutic target for H3K27M-mutant pediatric gliomas. *Nat Med* 23:483–492
30. Pajtler KW, Mack SC, Ramaswamy V, Smith CA, Witt H, Smith A, Hansford JR, von Hoff K, Wright KD, Hwang E, Frappaz D, Kanemura Y, Massimino M, Faure-Contier C, Modena P, Tabori U, Warren KE, Holland EC, Ichimura K, Giangaspero F, Castel D, von Deimling A, Kool M, Dirks PB, Grundy RG, Foreman NK, Gajjar A, Korshunov A, Finlay J, Gilbertson RJ, Ellison DW, Aldape KD, Merchant TE, Bouffet E, Pfister SM, Taylor MD (2017) The current consensus on the clinical management of intracranial ependymoma and its distinct molecular variants. *Acta Neuropathol* 133:5–12
 31. Pajtler KW, Witt H, Sill M, Jones DT, Hovestadt V, Kratochwil F, Wani K, Tatevossian R, Punchihewa C, Johann P, Reimand J, Warnatz HJ, Ryzhova M, Mack S, Ramaswamy V, Capper D, Schweizer L, Sieber L, Wittmann A, Huang Z, van Sluis P, Volckmann R, Koster J, Versteeg R, Fults D, Toledano H, Avigad S, Hoffman LM, Donson AM, Foreman N, Hewer E, Zitterbart K, Gilbert M, Armstrong TS, Gupta N, Allen JC, Karajannis MA, Zagzag D, Hasselblatt M, Kulozik AE, Witt O, Collins VP, von Hoff K, Rutkowski S, Pietsch T, Bader G, Yaspo ML, von Deimling A, Lichter P, Taylor MD, Gilbertson R, Ellison DW, Aldape K, Korshunov A, Kool M, Pfister SM (2015) Molecular classification of ependymal tumors across all CNS compartments, histopathological grades, and age groups. *Cancer Cell* 27:728–743
 32. Panwalkar P, Clark J, Ramaswamy V, Hawes D, Yang F, Dunham C, Yip S, Hukin J, Sun Y, Schipper MJ, Chavez L, Margol A, Pekmezci M, Chung C, Banda A, Bayliss JM, Curry SJ, Santi M, Rodriguez FJ, Snuderl M, Karajannis MA, Saratsis AM, Horbinski CM, Carret AS, Wilson B, Johnston D, Lafay-Cousin L, Zelcer S, Eisenstat D, Silva M, Scheinemann K, Jabado N, McNeely PD, Kool M, Pfister SM, Taylor MD, Hawkins C, Korshunov A, Judkins AR, Venneti S (2017) Immunohistochemical analysis of H3K27me3 demonstrates global reduction in group—a childhood posterior fossa ependymoma and is a powerful predictor of outcome. *Acta Neuropathol* 134(5):705–714. doi:10.1007/s00401-017-1752-4
 33. Parker M, Mohankumar KM, Punchihewa C, Weinlich R, Dalton JD, Li Y, Lee R, Tatevossian RG, Phoenix TN, Thiruvengadam R, White E, Tang B, Orisme W, Gupta K, Rusch M, Chen X, Li Y, Nagahawhatte P, Hedlund E, Finkelstein D, Wu G, Shurtleff S, Easton J, Boggs K, Yergeau D, Vadodaria B, Mulder HL, Becksfort J, Gupta P, Huether R, Ma J, Song G, Gajjar A, Merchant T, Boop F, Smith AA, Ding L, Lu C, Ochoa K, Zhao D, Fulton RS, Fulton LL, Mardis ER, Wilson RK, Downing JR, Green DR, Zhang J, Ellison DW, Gilbertson RJ (2014) C11orf95–RELA fusions drive oncogenic NF-kappaB signalling in ependymoma. *Nature* 506:451–455
 34. Parsons DW, Jones S, Zhang X, Lin JC, Leary RJ, Angenendt P, Mankoo P, Carter H, Siu IM, Gallia GL, Olivi A, McLendon R, Rasheed BA, Keir S, Nikolskaya T, Nikolsky Y, Busam DA, Tekleab H, Diaz LA Jr, Hartigan J, Smith DR, Strausberg RL, Marie SK, Shinjo SM, Yan H, Riggins GJ, Bigner DD, Karchin R, Papadopoulos N, Parmigiani G, Vogelstein B, Velculescu VE, Kinzler KW (2008) An integrated genomic analysis of human glioblastoma multiforme. *Science* 321:1807–1812
 35. Preusser M, Bienkowsky M, Birner P (2016) BRAF inhibitors in BRAF-V600 mutated primary neuroepithelial brain tumors. *Expert Opin Investig Drugs* 25:7–14
 36. Preusser M, Capper D, Hartmann C, Euro CNSRC (2011) IDH testing in diagnostic neuropathology: review and practical guideline article invited by the Euro-CNS research committee. *Clin Neuropathol* 30:217–230
 37. Qaddoumi I, Orisme W, Wen J, Santiago T, Gupta K, Dalton JD, Tang B, Hauptfear K, Punchihewa C, Easton J, Mulder H, Boggs K, Shao Y, Rusch M, Becksfort J, Gupta P, Wang S, Lee RP, Brat D, Peter Collins V, Dahiya S, George D, Konomos W, Kurian KM, McFadden K, Serafini LN, Nickols H, Perry A, Shurtleff S, Gajjar A, Boop FA, Klimo PD Jr, Mardis ER, Wilson RK, Baker SJ, Zhang J, Wu G, Downing JR, Tatevossian RG, Ellison DW (2016) Genetic alterations in uncommon low-grade neuroepithelial tumors: BRAF, FGFR1, and MYB mutations occur at high frequency and align with morphology. *Acta Neuropathol* 131:833–845
 38. Ramkissoon LA, Horowitz PM, Craig JM, Ramkissoon SH, Rich BE, Schumacher SE, McKenna A, Lawrence MS, Bergthold G, Brastianos PK, Tabak B, Ducar MD, Van Hummelen P, MacConaill LE, Pouissant-Young T, Cho YJ, Taha H, Mahmoud M, Bowers DC, Margraf L, Tabori U, Hawkins C, Packer RJ, Hill DA, Pomeroy SL, Eberhart CG, Dunn IF, Goumnerova L, Getz G, Chan JA, Santagata S, Hahn WC, Stiles CD, Ligon AH, Kieran MW, Beroukhi R, Ligon KL (2013) Genomic analysis of diffuse pediatric low-grade gliomas identifies recurrent oncogenic truncating rearrangements in the transcription factor MYBL1. *Proc Natl Acad Sci USA* 110:8188–8193
 39. Reuss DE, Kratz A, Sahm F, Capper D, Schrimpf D, Koelsche C, Hovestadt V, Bewerunge-Hudler M, Jones DT, Schittenhelm J, Mittelbronn M, Rushing E, Simon M, Westphal M, Unterberg A, Platten M, Paulus W, Reifenberger G, Tonn JC, Aldape K, Pfister SM, Korshunov A, Weller M, Herold-Mende C, Wick W, Brandner S, von Deimling A (2015) Adult IDH wild type astrocytomas biologically and clinically resolve into other tumor entities. *Acta Neuropathol* 130:407–417
 40. Reuss DE, Mamatjan Y, Schrimpf D, Capper D, Hovestadt V, Kratz A, Sahm F, Koelsche C, Korshunov A, Olar A, Hartmann C, Reijneveld JC, Wesseling P, Unterberg A, Platten M, Wick W, Herold-Mende C, Aldape K, von Deimling A (2015) IDH mutant diffuse and anaplastic astrocytomas have similar age at presentation and little difference in survival: a grading problem for WHO. *Acta Neuropathol* 129:867–873
 41. Reuss DE, Sahm F, Schrimpf D, Wiestler B, Capper D, Koelsche C, Schweizer L, Korshunov A, Jones DT, Hovestadt V, Mittelbronn M, Schittenhelm J, Herold-Mende C, Unterberg A, Platten M, Weller M, Wick W, Pfister SM, von Deimling A (2015) ATRX and IDH1-R132H immunohistochemistry with subsequent copy number analysis and IDH sequencing as a basis for an “integrated” diagnostic approach for adult astrocytoma, oligodendroglioma and glioblastoma. *Acta Neuropathol* 129:133–146
 42. Rodriguez FJ, Schniederjan MJ, Nicolaidis T, Tihan T, Burger PC, Perry A (2015) High rate of concurrent BRAF–KIAA1549 gene fusion and 1p deletion in disseminated oligodendroglioma-like leptomeningeal neoplasms (DOLN). *Acta Neuropathol* 129:609–610
 43. Ross JS, Wang K, Chmielecki J, Gay L, Johnson A, Chudnovsky J, Yelensky R, Lipson D, Ali SM, Elvin JA, Vergilio JA, Roels S, Miller VA, Nakamura BN, Gray A, Wong MK, Stephens PJ (2016) The distribution of BRAF gene fusions in solid tumors and response to targeted therapy. *Int J Cancer* 138:881–890
 44. Sahm F, Reuss D, Koelsche C, Capper D, Schittenhelm J, Heim S, Jones DT, Pfister SM, Herold-Mende C, Wick W, Mueller W, Hartmann C, Paulus W, von Deimling A (2014) Farewell to oligoastrocytoma: in situ molecular genetics favor classification as either oligodendroglioma or astrocytoma. *Acta Neuropathol* 128:551–559
 45. Sahm F, Schrimpf D, Jones DT, Meyer J, Kratz A, Reuss D, Capper D, Koelsche C, Korshunov A, Wiestler B, Buchhalter I, Milde T, Selt F, Sturm D, Kool M, Hummel M, Bewerunge-Hudler M, Mawrin C, Schuller U, Jungk C, Wick A, Witt O, Platten M, Herold-Mende C, Unterberg A, Pfister SM, Wick W, von Deimling A (2016) Next-generation sequencing in routine brain tumor diagnostics enables an integrated diagnosis and identifies actionable targets. *Acta Neuropathol* 131:903–910

46. Sahm F, Schrimpf D, Stichel D, Jones DTW, Hielscher T, Schefzyk S, Okonechnikov K, Koelsche C, Reuss DE, Capper D, Sturm D, Wirsching HG, Berghoff AS, Baumgarten P, Kratz A, Huang K, Wefers AK, Hovestadt V, Sill M, Ellis HP, Kurian KM, Okuducu AF, Jungk C, Drueschler K, Schick M, Bewerunge-Hudler M, Mawrin C, Seiz-Rosenhagen M, Ketter R, Simon M, Westphal M, Lamszus K, Becker A, Koch A, Schittenhelm J, Rushing EJ, Collins VP, Brehmer S, Chavez L, Platten M, Hanggi D, Unterberg A, Paulus W, Wick W, Pfister SM, Mittelbronn M, Preusser M, Herold-Mende C, Weller M, von Deimling A (2017) DNA methylation-based classification and grading system for meningioma: a multicentre, retrospective analysis. *Lancet Oncol* 18:682–694
47. Schindler G, Capper D, Meyer J, Janzarik W, Omran H, Herold-Mende C, Schmieder K, Wesseling P, Mawrin C, Hasselblatt M, Louis DN, Korshunov A, Pfister S, Hartmann C, Paulus W, Reifenberger G, von Deimling A (2011) Analysis of BRAF V600E mutation in 1,320 nervous system tumors reveals high mutation frequencies in pleomorphic xanthoastrocytoma, ganglioglioma and extra-cerebellar pilocytic astrocytoma. *Acta Neuropathol* 121:397–405
48. Schumacher T, Bunse L, Pusch S, Sahm F, Wiestler B, Quandt J, Menn O, Osswald M, Oezen I, Ott M, Keil M, Bals J, Rauschenbach K, Grabowska AK, Vogler I, Diekmann J, Trautwein N, Eichmüller SB, Okun J, Stevanovic S, Riemer AB, Sahin U, Friese MA, Beckhove P, von Deimling A, Wick W, Platten M (2014) A vaccine targeting mutant IDH1 induces antitumour immunity. *Nature* 512:324–327
49. Schwartzentruber J, Korshunov A, Liu XY, Jones DT, Pfaff E, Jacob K, Sturm D, Fontebasso AM, Quang DA, Tonjes M, Hovestadt V, Albrecht S, Kool M, Nantel A, Konermann C, Lindroth A, Jager N, Rausch T, Ryzhova M, Korbel JO, Hielscher T, Hauser P, Garami M, Klekner A, Bogner L, Ebinger M, Schuhmann MU, Scheurlen W, Pekrun A, Fruhwald MC, Roggendorf W, Kramm C, Durken M, Atkinson J, Lepage P, Montpetit A, Zakrzewska M, Zakrzewski K, Liberski PP, Dong Z, Siegel P, Kulozik AE, Zapatka M, Guha A, Malkin D, Felsberg J, Reifenberger G, von Deimling A, Ichimura K, Collins VP, Witt H, Milde T, Witt O, Zhang C, Castelo-Branco P, Lichter P, Faury D, Tabori U, Placc C, Majewski J, Pfister SM, Jabado N (2012) Driver mutations in histone H3.3 and chromatin remodelling genes in paediatric glioblastoma. *Nature* 482:226–231
50. Staedtke V, Bai RY, Laterra J (2016) Investigational new drugs for brain cancer. *Expert Opin Investig Drugs* 25:937–956
51. Stupp R, van den Bent MJ, Hegi ME (2005) Optimal role of temozolomide in the treatment of malignant gliomas. *Curr Neurol Neurosci Rep* 5:198–206
52. Sturm D, Orr BA, Toprak UH, Hovestadt V, Jones DTW, Capper D, Sill M, Buchhalter I, Northcott PA, Leis I, Ryzhova M, Koelsche C, Pfaff E, Allen SJ, Balasubramanian G, Worst BC, Pajtler KW, Brabetz S, Johann PD, Sahm F, Reimand J, Mackay A, Carvalho DM, Remke M, Phillips JJ, Perry A, Cowdrey C, Drissi R, Fouladi M, Giangaspero F, Lastowska M, Grajkowska W, Scheurlen W, Pietsch T, Hagel C, Gojo J, Lotsch D, Berger W, Slavc I, Haberler C, Jouvet A, Holm S, Hofer S, Prinz M, Keohane C, Fried I, Mawrin C, Scheie D, Mobley BC, Schniederjan MJ, Santi M, Buccoliero AM, Dahiya S, Kramm CM, von Bueren AO, von Hoff K, Rutkowski S, Herold-Mende C, Fruhwald MC, Milde T, Hasselblatt M, Wesseling P, Rossler J, Schuller U, Ebinger M, Schittenhelm J, Frank S, Grobholz R, Vajtai I, Hans V, Schneppenheim R, Zitterbart K, Collins VP, Aronica E, Varlet P, Puget S, Dufour C, Grill J, Figarella-Branger D, Wolter M, Schuhmann MU, Shalaby T, Grotzer M, van Meter T, Monoranu CM, Felsberg J, Reifenberger G, Snuderl M, Forrester LA, Koster J, Versteeg R, Volckmann R, van Sluis P, Wolf S, Mikkelsen T, Gajjar A, Aldape K, Moore AS, Taylor MD, Jones C, Jabado N, Karajannis MA, Eils R, Schlesner M, Lichter P, von Deimling A, Pfister SM, Ellison DW, Korshunov A, Kool M (2016) New brain tumor entities emerge from molecular classification of CNS-PNETs. *Cell* 164:1060–1072
53. Tanaka S, Nakada M, Nobusawa S, Suzuki SO, Sabit H, Miyashita K, Hayashi Y (2014) Epithelioid glioblastoma arising from pleomorphic xanthoastrocytoma with the BRAF V600E mutation. *Brain Tumor Pathol* 31:172–176
54. Taylor MD, Northcott PA, Korshunov A, Remke M, Cho YJ, Clifford SC, Eberhart CG, Parsons DW, Rutkowski S, Gajjar A, Ellison DW, Lichter P, Gilbertson RJ, Pomeroy SL, Kool M, Pfister SM (2012) Molecular subgroups of medulloblastoma: the current consensus. *Acta Neuropathol* 123:465–472
55. Turcan S, Rohle D, Goenka A, Walsh LA, Fang F, Yilmaz E, Campos C, Fabius AW, Lu C, Ward PS, Thompson CB, Kaufman A, Guryanova O, Levine R, Heguy A, Viale A, Morris LG, Huse JT, Mellinghoff IK, Chan TA (2012) IDH1 mutation is sufficient to establish the glioma hypermethylator phenotype. *Nature* 483:479–483
56. Weller M, van den Bent M, Hopkins K, Tonn JC, Stupp R, Falini A, Cohen-Jonathan-Moyal E, Frappaz D, Henriksson R, Balana C, Chinot O, Ram Z, Reifenberger G, Soffietti R, Wick W, European Association for Neuro-Oncology Task Force on Malignant G (2014) EANO guideline for the diagnosis and treatment of anaplastic gliomas and glioblastoma. *Lancet Oncol* 15:e395–e403
57. Weller M, Weber RG, Willscher E, Riehermer V, Hentschel B, Kreuz M, Felsberg J, Beyer U, Löffler-Wirth H, Kaulich K, Steinbach JP, Hartmann C, Gramatzki D, Schramm J, Westphal M, Schackert G, Simon M, Martens T, Bostrom J, Hagel C, Sabel M, Krex D, Tonn JC, Wick W, Noell S, Schlegel U, Radlwimmer B, Pietsch T, Loeffler M, von Deimling A, Binder H, Reifenberger G (2015) Molecular classification of diffuse cerebral WHO grade II/III gliomas using genome- and transcriptome-wide profiling improves stratification of prognostically distinct patient groups. *Acta Neuropathol* 129:679–693
58. Witt H, Mack SC, Ryzhova M, Bender S, Sill M, Isserlin R, Benner A, Hielscher T, Milde T, Remke M, Jones DT, Northcott PA, Garzia L, Bertrand KC, Wittmann A, Yao Y, Roberts SS, Massimi L, Van Meter T, Weiss WA, Gupta N, Grajkowska W, Lach B, Cho YJ, von Deimling A, Kulozik AE, Witt O, Bader GD, Hawkins CE, Tabori U, Guha A, Rutka JT, Lichter P, Korshunov A, Taylor MD, Pfister SM (2011) Delineation of two clinically and molecularly distinct subgroups of posterior fossa ependymoma. *Cancer Cell* 20:143–157
59. Yan H, Parsons DW, Jin G, McLendon R, Rasheed BA, Yuan W, Kos I, Batinic-Haberle I, Jones S, Riggins GJ, Friedman H, Friedman A, Reardon D, Herndon J, Kinzler KW, Velculescu VE, Vogelstein B, Bigner DD (2009) IDH1 and IDH2 mutations in gliomas. *N Engl J Med* 360:765–773
60. Zhang J, Wu G, Miller CP, Tatevossian RG, Dalton JD, Tang B, Orisme W, Punchihewa C, Parker M, Qaddoumi I, Boop FA, Lu C, Kandath C, Ding L, Lee R, Huether R, Chen X, Hedlund E, Nagahawatte P, Rusch M, Boggs K, Cheng J, Becksfort J, Ma J, Song G, Li Y, Wei L, Wang J, Shurtleff S, Easton J, Zhao D, Fulton RS, Fulton LL, Dooling DJ, Vadodaria B, Mulder HL, Tang C, Ochoa K, Mullighan CG, Gajjar A, Kriwacki R, Sheer D, Gilbertson RJ, Mardis ER, Wilson RK, Downing JR, Baker SJ, Ellison DW, St. Jude Children's Research Hospital-Washington University Pediatric Cancer Genome P (2013) Whole-genome sequencing identifies genetic alterations in pediatric low-grade gliomas. *Nat Genet* 45:602–612