

# Expressions of IL-6, TNF- $\alpha$ and NF- $\kappa$ B in the skin of Chinese brown frog (*Rana dybowskii*)

Liqin Xi, Chen Wang, Pengyu Chen, Qi Yang, Ruiqi Hu, Haolin Zhang, Qiang Weng, Meiyu Xu

College of Biological Sciences and Technology, Beijing Forestry University, Beijing, China

#### **Abstract**

The cytokine interleukin-6 (IL-6) mediates a wide range of inflammatory and immune responses. Tumor Necrosis Factor  $\alpha$ (TNF- $\alpha$ ) has a myriad of pro-inflammatory effects on the skin. Nuclear factor κB (NF-κB) is a transcriptional factor that regulates a battery of genes that are critical to immune system. In this study, we investigated the localizations and expression levels of IL-6, TNF-α and NF-κB in the skin of Rana dybowskii during the breeding period and pre-hibernation. Histologically, the skin of Rana dybowskii consisted of epidermis and dermis. Four kinds of cells were identified in the epidermis, while the dermis was composed of homogenous gel, mucous glands and granular glands. IL-6, TNF- $\alpha$  and NF- $\kappa B$ were immunolocalized in the epithelial and glandular cells in both periods. Western blotting showed that IL-6, TNF- $\alpha$  and NF- $\kappa B$ were significantly higher in the pre-hibernation compared to the breeding period. Real-Time PCR revealed that the relative mRNA levels of IL-6 and NB-κB in the pre-hibernation increased significantly compared with the breeding period, while the TNF- $\alpha$ mRNA expression levels were not significantly different between these two periods. These results suggested that IL-6, TNF- $\alpha$ and NF-κB might collectively be involved in the skin immune system of Rana dybowskii during the breeding period and pre-hibernation.

#### Introduction

Amphibian skin is naked and directly exposed to harsh environments and damaged by varieties of external factors, such as predators, microorganisms, parasites, and some physical injuries. 1.2 As the first line of defensing against external infection, the skin provides the most important barrier against environmental influences. Wound healing, regeneration and the development

of immune tolerance are main functions of the skin immune system.3 Moreover, the skin, as a biochemically and physiologically complex organ, has functions of defensing against predators and microorganisms, which makes amphibians thrive in a wide range of habitats and ecological conditions.<sup>1,4</sup> The secretions of cytokines by epidermal keratinocytes, particularly tumor necrosis factor alpha (TNF-α), interleukin-6 (IL-6) and interleukin-1β (IL-1β), play a key role in various immunological disorders and inflammation in the skin.<sup>5,6</sup> However, most relative reports were about the roles of IL-6, TNF- $\alpha$  and NF- $\kappa$ B in mammals skin, there were few reports about the physiological roles of IL-6 and TNF-α in amphibian skin, and until now there were no reports about the changes in the expressions of IL-6 and TNF-α in amphibian skin during different physiological states.

Cytokines are mediators with multiple functions, including the initiation or influence of numerous biological processes, such as, inflammation, sepsis and wound healing.<sup>7,8</sup> The pro-inflammatory cytokines IL-6 and TNF-α play key roles within the cytokine network.9 As a multifunctional cytokine, IL-6 is involved in the regulation of growth of various malignant tumors and inflammation.<sup>10</sup> IL-6 is produced by various types of cells, such as leukocytes, keratinocytes, endothelial cells, fibroblasts, and some tumor cells. What's more, IL-6 is frequently associated with the early stages of host defense and mediates a wide range of inflammatory and immune responses. 11,12 IL-6 contributes to the growth and differentiation of numerous cell types, including those of dermal and epidermal origin<sup>13</sup> and is closely linked to skin wound healing.14 IL-6 treatment also appears to modulate stratum corneum regeneration and skin barrier function<sup>15</sup> to maintain skin homeostasis. TNF-α acts as a mediator of both natural and acquired immunity, which could regulate many cellular and biological processes such as immune function, proliferation, cell differentiation, apoptosis and energy metabolism.16 TNF-α plays an important role in host defense against viral, bacterial, fungal, and parasitic pathogens, in particular against intracellular bacterial infections, such as Mycobacterium tuberculosis and Listeria monocytogenes. 17 In addition, TNF-α participates in re-epithelialization and neovascularization and has a beneficial effect on tissue repair of the skin. 18,19

Nuclear factor  $\kappa B$  (NF- $\kappa B$ ) is a transcriptional factor that regulates a battery of genes that are critical to innate and adaptive immunity, cell proliferation, inflammation, tumor development and inhibition of apop-

Correspondence: Meiyu Xu, College of Biological Science and Technology, Beijing Forestry University, Beijing 100083, China. Tel. +86.10.62336700.

E-mail: xumeiyu@bjfu.edu.cn

Acknowledgements: This study is supported by the Grant-in-Aid from National Natural Science Foundation of China (NSFC, No. J1310005).

Key words: IL-6; TNF-α; NF-κB; *Rana dybowskii*; skin.

Contributions: LX, experiments performing, data analysis, manuscript drafting; CW, experiments performing; PC, QY, RH, sample collection and experiments assistance; HZ participation in manuscript revising; QW, MX, study design and supervision, manuscript revising. All authors read and approved the final version.

Conflict of interest: The authors indicate no potential conflict of interest.

Received for publication: 16 July 2017. Accepted for publication: 19 September 2017.

This work is licensed under a Creative Commons Attribution-NonCommercial 4.0 International License (CC BY-NC 4.0).

©Copyright L. Xi et al., 2017 Licensee PAGEPress, Italy European Journal of Histochemistry 2017; 61:2834 doi:10.4081/ejh.2017.2834

tosis.<sup>20</sup> NF-κB is involved in the activation of immune cells by upregulating the expressions of many cytokines (such as IL-1β, IL-6, IL-18 and TNF-α), which are essential for the immune response.<sup>21</sup> In the skin, NF-κB regulates the expressions of many genes that are involved in the initiation of the inflammatory response, including cytokines, adhesion molecules and chemokines, matrix metalloproteases, and nitric oxide synthase.<sup>22</sup>

The Chinese brown frog (Rana dybowskii) is distributed throughout China, Korea, Japan, and eastern Siberia.23 Depending on the latitude and altitude, the hibernation of Rana dybowskii is from October to February next year, which is followed by the breeding period from February to June.24 The skin of Rana dybowskii has been used extensively in traditional Chinese medicine to heal burnt wounds because of the antimicrobial components, which may contribute to efficacy in wound healing.<sup>25</sup> Our previous study demonstrated the presence and seasonal expressions of IL-1β and IL-1R in the Rana dybowskii skin,26 which suggested that





IL-1β might play important role in the skin immune system of *Rana dybowskii* during the breeding period and pre-hibernation. In this study, we investigated the expressions of NF- $\kappa$ B, IL-6 and TNF- $\alpha$  in the skin of *Rana dybowskii* during the breeding period and pre-hibernation, in order to elucidate whether IL-6, TNF- $\alpha$  and NF- $\kappa$ B were collectively involved in the skin immune system of *Rana dybowskii*.

#### **Materials and Methods**

#### **Animals**

Fifty adult female Chinese brown frogs were obtained in April (breeding period, n=25) and October (pre-hibernation, n=25) from Jilin Baektu Mountain Chinese Brown Frog Breeding Farm, Jilin Province (125°40E-127°56E, 42°31N-44°40N), China. All animals were treated in accordance with the National Animal Welfare Legislation. All experimental procedures were conducted by the guidelines established and approved by the Beijing Forestry University. Skin samples from the back of Rana dybowskii were obtained after euthanized by 4% isoflurane. Part of the skin samples were fixed for 24 h in 4% paraformaldehyde in 0.05 M PBS, PH 7.4, for histological and immunohistochemical analysis. The remaining samples were stored at -80°C for protein and RNA extraction.

### Histology

The skin samples were dehydrated by a certain concentration of ethanol (80% for 30 min, 90% for 30 min, 95% for 30 min, 100% for 45 min for twice) and xylene (10 min each, three times), and immersed in paraffin (1 h each, three times) before embedding. Serial sections (6 µm) were mounted on slides coated with poly-l-lysine (Sigma-Aldrich, St. Louis, MO, USA). Sections were stained with hematoxylin and eosin (HE) for general histological observations

### **Immunohistochemistry**

The skin sections were deparaffinized, rehydrated and immunostained using conventional methods as below. The sections were incubated with 10% normal goat serum to reduce background staining caused by the secondary antibody. And then the sections were incubated with primary polyclonal antibody against IL-6 (1:200) (bs-0379R, Beijing Biosynthesis Biotechnology Co., Beijing, China), TNF-α (1:200)

(bs-2150R, Beijing Biosynthesis Biotechnology Co.), NF-κB (1:200) (bs-0465R, Beijing Biosynthesis Biotechnology Co.) for 12 h at 4°C. The control sections were treated with normal rabbit IgG rather than the primary antibody. The sections were then incubated with a secondary antibody, goat anti-rabbit lgG conjugated with biotin and peroxidase with avidin, using a rabbit ExtrAvidin staining kit (Sigma-Aldrich), followed by visualizing with 30 mg 3,3-diaminobenzidine (Wako, Tokyo, Japan) solution in 150 mL of 0.05 M Tris-HCl buffer, plus 30 µL H<sub>2</sub>O<sub>2</sub>. Finally, the reacted sections for IL-6, TNF-α and NFκB were counterstained with hematoxylin solution (Merck, Tokyo, Japan). The specificity of the NF-κB antibodies in this amphibian was described by previous study.26

#### Western blotting

Dorsal skin was weighed and diced into small pieces. The tissues were homogenized in a homogenizer containing 300 µL of 10 mg/mL phenylmethanesulfonyl fluoride (PMSF) stock and incubated on ice for 30 min throughout all the procedures. Homogenates were centrifuged at 12,000 × g for 10 min at 4°C. Protein extracts (25 μg) were mixed with an equal volume of 2 × Laemmli sample buffer. Equal amount of each sample was loaded and ran on a 12% (for IL-6, TNF- $\alpha$ ) or 10% (for NF- $\kappa$ B) SDS-PAGE gel at 18 V/cm, and then transferred to nitrocellulose membranes using a wet transblotting apparatus for 20 min (Bio-Rad, Richmond, CA, USA). The membranes were blocked in 2% bovine serum albumin for 1 h at room temperature. Primary incubation of the membranes was carried out using a 1:200 dilution of rabbit anti-rat IL-6, TNF-α and NF-κB, which were the same as used in immunohistochemistry, for overnight. Secondary incubation of the membranes was then carried out using a 1:1000 dilution of goat anti-rabbit or anti-mouse IgG tagged with horseradish peroxidase for 1 h. The membrane was then stained with 10 mg 3,3-diaminobenzidine (Wako) solution in 50 mL phosphate buffer (0.03 M) plus 3 μL H<sub>2</sub>O<sub>2</sub>. β-actin was used

for the endogenous control. Preabsorptions of the antibodies were performed with an excess of relative antigens (Sigma Chemical Co.) for the negative control. The intensities of the bands were quantified using Quantity One software (ver. 4.5, Bio-Rad Laboratories, Shanghai, China).

#### **RNA** isolation

Total RNA from skin tissue sample was extracted using TRIzol Reagent (Invitrogen, Carlsbad, CA, USA) according to the protocol. Approximately 0.1 g of skin tissues were pulverized in liquid nitrogen and immediately homogenized in 1 mL of TRIzol Reagent. The homogenate was placed at room temperature for 5 min so that the nucleoprotein complexes were separated completely. The mixture was vigorously shaken for 15 sec at room temperature after the addition of 0.2 mL of chloroform and then centrifuged at  $12,000 \times g$  for 15 min at 4°C. The aqueous phase was transferred to a fresh tube and 0.8 times volume of isopropanol (Beijing Hondar collet Technology Co., Beijing, China) was added. Samples were then kept at room temperature for 10 min. RNA was precipitated by centrifugation at  $13,000 \times g$  for 10 min at 4°C. Washing the RNA pellet with 70% ethanol for twice, allow it to air dry. The RNA was then dissolved in 60 µL of diethylprocarbonate-treated water (Beijing Hondar collet Technology Co., Beijing, China).

#### Real-time PCR Analysis

The mRNA expressions of IL-6, TNF- $\alpha$ and NB-κB during the breeding period and pre-hibernation were analyzed by real-time PCR using one-step SYBR PrimeScript RT-PCR kit (TaKaRa Company, Dalian, China). Tissues dissected from 3 to 10 individuals were pooled from Rana dybowskii to analyze expression in the skin. The primers for real-time PCR analysis were designed using the Primer 3 program (Table 1). The PCR reactions were carried out in a 20 μL volume and performed with ABI PRISM 7500 Fast Real-Time PCR System (Applied Biosystems, Foster City, CA, USA) using the following conditions: reverse transcription at 42°C for 5 min and 95°C for 30 s,

Table 1. Oligonucleotide primers used for quantitative Real-Time PCR.

Gene	Primer sequence	Product size (bp)
<i>IL-6</i>	GCCAGTTGCCTTCTTGGG (forward) CGACTTGTGAAGTGGTATA (reverse)	107bp
TNF-α	TACACCTCACCCACACAGTC (forward) CGCACCTCACAGACTGTTTT (reverse)	91bp
NF-κB	GAAAAGTCACAGCCAGCCA (forward) CGCTGTCACACAAACTGTCA (reverse)	136bp





followed by PCR reaction of 40 cycles at 95°C for 5 s and 60°C for 34 s and dissociation protocol. Transcript levels of the target genes were normalized to the  $\beta$ -actin after correcting for differences in amplification efficiency. The expression level of each target mRNA relative to  $\beta$ -actin mRNA was determined using the  $2^{-\Delta\Delta Ct}$  method.

#### Sequence analysis

DNA sequence was determined using the ABI-PRISM 3730 sequencer (Invitrogen). Searching of similar sequences was performed using BlastP in the nonredundant (nr) protein sequences database of the NCBI website.

#### Statistical analysis

Statistical comparisons were made with the Student's *t*-test using the SPSS computer package. A value of P<0.05 was considered as an indication of statistical significance. Mean values within the columns marked with asterisk were used to indicate significant difference.

#### Results

## Histological structure of *Rana* dvbowskii skin

Dorsal skin structural observations of the Rana dybowskii during the breeding period and pre-hibernation were shown in Figure 1 a,b. The skin of Rana dybowskii was composed of epidermis and dermis. The epidermis consisted of stratum corneum, stratum granulosum, stratum spinosum and stratum germinativum. The dermis was composed of stratum spongiosum and stratum compactum. The stratum spongiosum matrix was a homogenous gel, with mucous glands and granular glands embedded therein (Figure 1 a,b). The stratum compactum was mainly composed of collagen fibers, which were arranged in a tight, parallel wavy shape. Pigment cells were located between the epidermis and the dermis. They accumulated to the patch in the breeding period, while were dispersed in pre-hibernation period (Figure 1 c,d).

# Immunolocalizations of IL-6, TNF-α and NB-κB in *Rana dybowskii* skin

Immunoreactivities of IL-6, TNF- $\alpha$  and NF- $\kappa$ B were detected in the skin of *Rana dybowskii* during the breeding period and prehibernation (Figure 2). The expressions of IL-6 (Figure 2 a,b) and TNF- $\alpha$  (Figure 2 c,d) were localized in both the epidermal cells and gland cells of the breeding period and pre-

hibernation. In addition, NF-κB was also expressed in the epidermal cells and gland cells of dorsal skin (Figure 2 e,f). A substantial decrease in tissue immunostaning was

observed after pre-absorption of the polyclonal antibody against IL-6, TNF- $\alpha$  and NF- $\kappa$ B with the specific recombinant proteins (Figure 2 g,h).

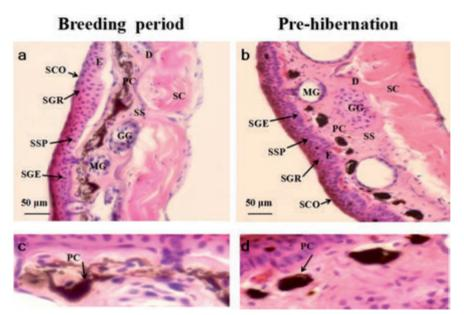

Figure 1. Structure observations of the skin from *Rana dybowskii* during the breeding period (a) and pre-hibernation (b). Pigment cells in the dermis during the breeding period (c) and pre-hibernation (d). E, epidermis; D, dermis; SCO, *stratum corneum*; SGR, *stratum granulosum*; SSP, *stratum spinosum*; SGE, *stratum germinativum*; SS, spongy layer; SC, dense layer; PC, pigment cells; MG, *mucus* glands; GG, granular glands.

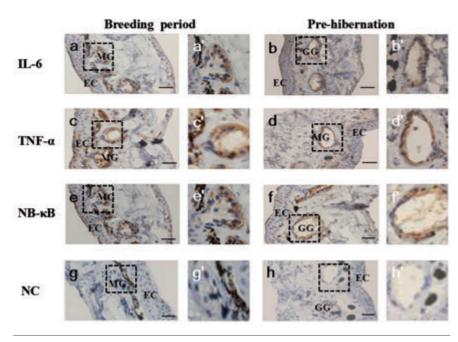

Figure 2. Immunohistochemical staining of IL-6, TNF- $\alpha$  and NF- $\kappa$ B was performed in skin of *Rana dybowski*i during the breeding period and pre-hibernation. Positive signal of IL-6 was localized in both the epidermal cells and glandular cells of the breeding period and pre-hibernation (a, b). The expression of TNF- $\alpha$  was observed in the epidermal and glandular cells of both period (c, d). Nuclear factor  $\kappa$ B (NF- $\kappa$ B) was also localized in the epidermal and glandular cells of both period (e, f). No immunostaining was detected in the negative control sections (g, h). EC, epidermal cells; MG, mucous gland; GG, granular glands. NC, negative control. Scale bars: 50  $\mu$ m.



# Expressions of IL-6, TNF-α and NF-κB in *Rana dybowskii* skin

The results of Western blotting analysis for IL-6, TNF-α and NF-κB in dorsal skin of Rana dybowskii of the breeding period and pre-hibernation were shown in Figure 3. Bands of approximately 28 kDa, 33 kDa and 61 kDa represented IL-6 (Figure 3a), TNF- $\alpha$  (Figure 3b), and NF- $\kappa$ B (Figure 3c), respectively. The quantification was normalized to the expressions of endogenous control β-actin. The protein concentrations of IL-6, TNF-α and NF-κB were significantly higher in pre-hibernation compared with the breeding period (Figure 3 a-c). The primary antibodies pre-absorbed with an excess amount of the antigens were used as the negative control (Figure 3 lane NC).

IL-6, TNF- $\alpha$  and NF-κB mRNA levels were detected in skin tissues of *Rana dybowskii* during the breeding period and pre-hibernation. The results showed that the relative mRNA levels of IL-6 and NF-κB in the pre-hibernation increased significantly compared with those in the breeding period (Figure 4 a,c), while the expression level of TNF- $\alpha$  mRNA in pre-hibernation was higher than that in the breeding period, but there was no significant difference between the breeding period and pre-hibernation (Figure 4b).

#### **Discussion**

The present study was the first attempt to investigate the seasonal immunolocalizations and expression patterns of IL-6 and TNF-α in the skin of Rana dybowskii. Our results demonstrated the presence of IL-6, TNF- $\alpha$  and NF- $\kappa$ B in the epithelial and gland cells in both the breeding period and pre-hibernation. Moreover, Western blotting data showed that IL-6, TNF-α and NF-κB protein levels were significantly higher in pre-hibernation compared to the breeding period. The mRNA expression levels of IL-6 and NF-κB were obviously increased during pre-hibernation, while there was no significant difference in the expression of TNF-α between these two periods. These findings suggested that IL-6 and TNF-α might participate in regulating Rana dybowskii skin function during the breeding period and pre-hibernation.

In amphibians, the mucus secreted by mucous glands helps to maintain a moist, slippery skin surface and prevents mechanical damage to the delicate skin. It also protects the skin from the harmful effects of prolonged contact with water, retards evaporative water loss and possesses a bacteriostatic effect.<sup>2</sup> The granular glands can syn-

thesize a wide range of chemical compounds, which provide protection against bacterial and fungal infection as well as predators.<sup>27</sup> Salamanders (*Salamandra* 

salamandra) deprived of their skin gland secretions soon died from a variety of infections unless kept under sterile conditions,<sup>28</sup> indicating that the glands were important to

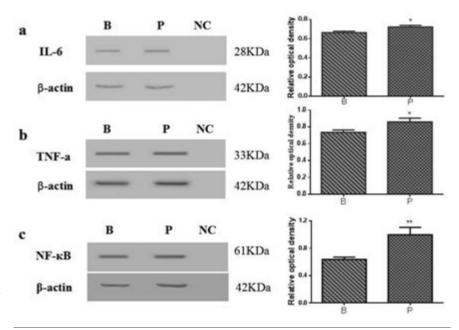

Figure 3. The results of Western blotting analysis for IL-6, TNF-α and NF-κB in dorsal skin of *Rana dybowskii* of the breeding period (n=10) and pre-hibernation (n=10). Bands of approximately 28 kDa for IL-6 (a), 33kDa for TNF-α (b), and 61 kDa for NF-κB (c). The pre-absorbed primary antibody was used instead of primary antibody for the negative control (lane NC). The expression levels were determined by densitometric analysis. Bars represent means±SD for three independent experiments. B, breeding period; P, pre-hibernation period; \*P<0.05; \*\*P<0.01.

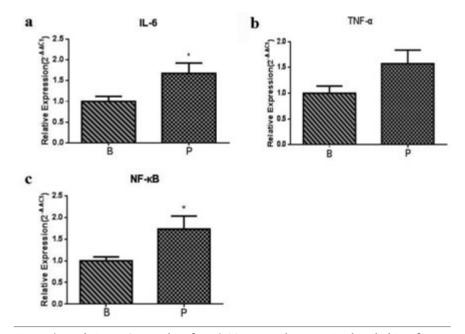

Figure 4. Real-time PCR results of IL-6, TNF- $\alpha$  and NF- $\kappa$ B in dorsal skin of *Rana dybowskii* of the breeding period (n=10) and pre-hibernation (n=10). The relative mRNA levels of IL-6, TNF- $\alpha$  and NF- $\kappa$ B in the skin of *Rana dybowskii* during breeding period and pre-hibernation were shown in (a), (b), and (c), respectively. Bars represent mean  $\pm$ SD for three independent experiments. B, breeding period; P, pre-hibernation period; \*P<0.05.



maintain the skin immune system. Studies have also shown that there were 155 proteins in the skin mucus of Chinese giant salamander and these proteins participated in varieties of physiological activities, including defense, immune response, wound healing, respiration.29 Our previous study demonstrated the expressions of IL-1β and IL-1R in the skin glandular cells of Rana dybowskii, which indicated that glandular cells had abilities to synthesize and secrete cytokines that were involved in the skin inflammation and immune response.26 At present, we further proved that glandular cells could express proinflammation cytokines IL-6 and TNF-α, which suggested that the mucous glands and granular glands might play vital roles in the immune function of Rana dybowskii skin by secreting immune proteins and cytokines.

IL-6 is a multifunctional cytokine involved in regulation of immune responses, acute-phase responses, hematopoiesis, and inflammation.<sup>17</sup> Evidence have shown that IL-6 deficiency exacerbated the skin inflammation in an irritant dermatitis murine model, which suggested that IL-6 acted in an anti-inflammatory manner during irritant dermatitis.30 Lin et al. proved that IL-6 had a crucial role in the skin wound-healing process by regulating leukocyte infiltration, angiogenesis, and collagen deposition.14 IL-6 was involved in the growth and differentiation of dermal and epidermal cells, and acted as a chemotactic factor for T cells.31 In this study, we examined IL-6 expression levels during the breeding period and pre-hibernation, which indicated that IL-6 might potentially be secreted in the skin of Rana dybowskii and participate in the skin's biological function, such as host defense.

TNF-α is a proinflammatory cytokine that controls multiple cellular processes, such as, the production of inflammatory mediators, cell proliferation and survival and different modalities of cell death, which are intricately linked to the epithelial response to injury.<sup>32</sup> It exerts pleiotropic effects on various cell types and plays a critical role in the pathogenesis of chronic inflammatory diseases.33,34 There were excellent evidence that TNF- $\alpha$  in the skin adhesion molecules induced chemokines in the skin, leading to attachment of inflammatory cells to vessels, rolling, emigration, and eventually chemotaxis into the skin.35,36 In this study, we demonstrated the expression of TNF-α at the protein and molecular level in the skin of Rana dybowskii, thus suggesting that the skin could synthesize and secrete TNF- $\alpha$  which might participate in the immune defense function of the skin. Besides, TNF- $\alpha$  had been shown to promote the immune/inflammatory reactions via the activation and induction of cytokines IL-6 and IL-1 $\beta$ . The expression of IL-1 $\beta$  in the skin of *Rana dybowskii* has been previously demonstrated. Combining the expressions of IL-6 and TNF- $\alpha$  in the skin at present study, we speculated that IL-6, TNF- $\alpha$  and IL-1 $\beta$  might play a synergistic role in mediating the progression of immune/inflammation in the skin of *Rana dybowskii*.

NF-κB was involved in cellular responses to stimuli, and plays a key role in regulating the immune response to infection becoming activated by cytokines and bacterial and viral antigens.38,39 NF-κB also played an important role in regulating the expressions of the IL-1 and IL-17 cytokine families as well as IL-6 and TNF-α.40 Furthermore, some of these cytokines activate NF-κB themselves, thus initiating an autoregulatory feedback loop. TNF-α was believed to mediate immune responses and inflammation by activating the NF-kB signaling pathways. NF-kB activation subsequently leads to increased expressions of other inflammatory cytokines, such as IL-6 and IL-1β, and endothelial adhesion molecules.<sup>41</sup> Therefore, the presence of NF-κB, IL-6 and TNF- $\alpha$  in the skin of Rana dybowskii raised the possibility that NF-κB signaling pathway might be crucial for IL-6 and TNF-α activity in the skin of Rana dybowskii.

Interestingly, the protein expressions of NF-κB, IL-6 and TNF- $\alpha$  were significantly higher in pre-hibernation compared to those of the breeding period. Seasonal immune function had often been observed in vertebrates.42 As an amphibian, Rana dybowskii goes into hibernation during the winter. Hibernation is a survival strategy enabling animals to cope with low temperatures and food restriction in winter.<sup>43</sup> The skin separates the external environment from the internal milieu of the body. Reduced temperature of the habitat during winter affect physiological processes that take place in the skin of frogs, including respiration and transport of water and ions.44 One strategy to increase survival is to enhance immune function prior to the onset of the poor conditions that may compromise it.45 Expressions of TNF-α, IL-1β, IL-1α and IL-6 mRNA in alpacas and llamas exposed to cold weather were increased quite significantly: these cytokines might participate in the immune and inflammatory responses against adverse weather conditions.46 The expressions of NF-κB, IL-6 and TNF-α were significantly increased in pre-hibernation,

which suggested that IL-6 and TNF- $\alpha$  immune response pathway in the skin, mediated by NF- $\kappa$ B transcriptional regulation, might be enhanced in pre-hibernation, for the purpose of improving defense against bacterial infections during hibernation.

In conclusion, the present study demonstrated the presence and seasonal expressions of IL-6, TNF-α as well as NF-κB in the *Rana dybowskii* skin. These data shed light to the understanding on the roles of cytokines including IL-6, TNF-α as well as NF-κB in the skin of hibernating amphibians. Further studies are needed to assess the concentrations of IL-6 and TNF-α in skin tissues of frog and clarify whether upstream signaling molecules of NF-κB signal pathway are present in the skin and regulate skin functions of *Rana dybowskii* during pre-hibernation and the breeding period.

### References

- Xu X, Lai R. The chemistry and biological activities of peptides from amphibian skin secretions. Chem Rev 2015; 115:1760-846.
- Clarke BT. The natural history of amphibian skin secretions, their normal functioning and potential medical applications. Biol Rev Camb Philos Soc 1997;72:365-79.
- Lauffer F, Ring J. Das Immunsystem der Haut. Aktuelle Rheumatologie 2015;40:118-23.
- Barra D, Simmaco M. Amphibian skin: a promising resource for antimicrobial peptides. Trends Biotechnol 1995;13: 205-9.
- Gröne A. Keratinocytes and cytokines. Vet Immunol Immunopathol 2002;88:1-12.
- Kupper TS, Fuhlbrigge RC. Immune surveillance in the skin: Mechanisms and clinical consequences. Nat Rev Immunol 2004;4:211-22.
- 7. Redl H, Schlag G, Bahrami S, Davies J, Waage A, Ceska M, et al. The cytokine network in trauma and sepsis I: TNF and IL-8. In: Schlag G., Redl H. (eds): Pathophysiology of shock, sepsis, and organ failure. Springer, Berlin Heidelberg; 1993. p.468-90.
- Bennett NT, Schultz GS. Growth factors and wound healing: biochemical properties of growth factors and their receptors. Am J Surg 1993;165:728-37.
- Lowry SF. Cytokine mediators of immunity and inflammation. JAMA Surg 1993;128:1235-41.





- Slater MD, Murphy CR. Co-expression of interleukin-6 and human growth hormone in apparently normal prostate biopsies that ultimately progress to prostate cancer using low pH, high temperature antigen retrieval. J Mol Histol 2006;37:37-41.
- Yang M, Wang XR, Wang L, Wang XZ, Li JX, Yang ZQ. IL-1α up-regulates IL-6 expression in bovine granulosa cells via MAPKs and NF-κB signaling pathways. Cell Physiol Biochem 2017;41: 265-73.
- 12. Ray A, LaForge KS, Sehgal PB. On the mechanism for efficient repression of the interleukin-6 promoter by glucocorticoids: enhancer, TATA box, and RNA start site (Inr motif) occlusion. Mol Cell Biol 1990;10:5736-46.
- Sehgal PB. Interleukin-6: Molecular pathophysiology. J Invest Dermatol 1990;94:S2-6.
- 14. Lin ZQ, Kondo T, Ishida Y, Takayasu T, Mukaida N. Essential involvement of IL-6 in the skin wound-healing process as evidenced by delayed wound healing in IL-6-deficient mice. J Leukoc Biol 2003;73:713-21.
- Wang XP, Schunck M, Kallen KJ, Neumann C, Trautwein C, Stefan RJ, et al. The IL-6 cytokine system regulates epidermal permeability barrier homeostasis. J Invest Dermatol 2004;123: 124-31.
- William PC, Jaswinder KS. TNF-a and adipocyte biology. FEBS Lett 2008;582:117-31.
- 17. Akdis M, Aab A, Altunbulakl C, Azkur K, Costa RA, Crameri R, et al. Interleukins (from IL-1 to IL-38), interferons, transforming growth factor β, and TNF-α: Receptors, functions, and roles in diseases. J Allergy Clin Immunol 2016;138:984-1010.
- Frank J, Born K, Barker JH, Marzi I. In vivo effect of tumor necrosis factor alpha on wound angiogenesis and epithelialization. Eur J Trauma 2003; 29:208-19.
- Mooney DP, O'reilly M, Gamelli RL. Tumor necrosis factor and wound healing. Ann Surg 1990;211:24.
- 20. Huang D, Yang LB, Wang CL, Ma SH, Cui L, Huang SY, et al. Immunostimulatory activity of protein hydrolysate from oviductus ranae on macrophage in vitro. Evide-Based Compl Alt 2014;2014:180234.
- 21. Han EH, Choi JH, Hwang YP, Park HJ, Choi CY, Chung YC, et al. Immunostimulatory activity of aqueous

- extract isolated from Prunella vulgari. Food Chem Toxicol 2009;47:62-9.
- 22. Zhang M, Zhou J, Wang L, Li B, Guo J, Guan X, et al. Caffeic acid reduces cutaneous tumor necrosis factor alpha (TNF-a), IL-6 and IL-1β levels and ameliorates skin edema in acute and chronic model of cutaneous inflammation in mice. Biol Pharm Bull 2014;37: 347-54.
- Yang SJ, Xiao XH, Xu YG, Li DD, Chai LH, Zhang JY. Induction of antimicrobial peptides from Rana dybowskii under Rana grylio virus stress, and bioactivity analysis. Can J Microbiol 2012;58:848-55.
- 24. Liu Y, Weng J, Huang S, Shen Y, Sheng X, Han Y, et al. Immunoreactivities of PPARγ2, leptin and leptin receptor in oviduct of Chinese brown frog during breeding period and pre-hibernation. Eur J Histochem 2014;58:2422.
- 25. Jin LL, Li Q, Song SS, Feng K, Zhang DB, Wang QY, et al. Characterization of antimicrobial peptides isolated from the skin of the Chinese frog, Rana dybowskii. Comp Biochem Physiol B Biochem Mol Biol 2009;154:174-8.
- 26. Xi L, Hu R, Guo T, Wang Y, Sheng X, Han Y, et al. Immunoreactivities of NF-κB, IL-1β and IL-1R in the skin of Chinese brown frog (Rana dybowskii). Acta Histochem 2017;119:64-70.
- Bettin C, Greven H. Bacteria on the Skin of Salamandra salamandra (L.). Zool Anz 1986;216:267-70.
- 28. Habermehl G, Preusser HJ. Hemmung des Wachstums von Pilzen und Bakterien durch das Hautdrüsensekret von Salamandra maculosa. Z Naturforsch B J Chem Sci 1969; 24:1599-601.
- 29. Guo W, Ao M, Li W, Wang J, Yu L. Major biological activities of the skin secretion of the Chinese giant salamander, Andrias davidianus. Z Naturforsch C 2012;67:86-92.
- 30. Lee EG, Mickle-Kawar BM, Gallucci RM. IL-6 deficiency exacerbates skin inflammation in a murine model of irritant dermatitis. J Immunotoxicol 2013; 10:192-200.
- Hirano T. Interleukin 6 and its receptor: ten years later. Int Rev Immunol 1998;16:249-284.
- 32. Leppkes M, Roulis M, Neurath MF, Kollias G, Becker C. Pleiotropic functions of TNF-α in the regulation of the intestinal epithelial response to inflammation. Int Immunol 2014;26:509-15.
- 33. Feldmann M, Maini RN. Anti-TNF

- alpha therapy of rheumatoid arthritis: what have we learned? Annu Rev Immunol 2001;19:163-96.
- 34. Bradley JR. TNF-mediated inflammatory disease. J Pathol 2008;214:149-60.
- 35. Krutmann J, Köck A, Schauer E, Parlow F, Möller A, Kapp A, et al. Tumor necrosis factor β and ultraviolet radiation are potent regulators of human keratinocyte ICAM-1 expression. J Invest Dermatol 1990;95:127-31.
- Swerlick RA, Lee KH, Li LJ, Sepp NT, Caughman SW, Lawley TJ. Regulation of vascular cell adhesion molecule 1 on human dermal microvascular endothelial cells. J Immunol 1992;149:698-705.
- 37. Mazza J, Rossi A, Weinberg JM. Innovative uses of tumor necrosis factor alpha inhibitors. Dermatol Clin 2010;28:559-75.
- 38. Gilmore TD. Introduction to NF-kappaB: players, pathways, perspectives. Oncogene 2006;25:6680-4.
- Perkins ND. Integrating cell-signalling pathways with NF-[kappa] B and IKK function. Nat Rev Mol Cell Biol 2007;8:49.
- 40. De Simone V, Franze E, Ronchetti G. Th17-type cytokines, IL-6 and TNF-alpha synergistically activate STAT3 and NF-kB to promote colorectal cancer cell growth. Oncogene 2015;34:3493-3503.
- 41. Jeon YJ, Kim BH, Kim S, Oh I, Lee S, Shin J, et al. Rhododendri ameliorates skin inflammation through inhibition of NF-κB, MAPK, and PI3K/Akt signaling. Eur J Pharmacol 2013;714:7-14.
- 42. Martin LB, Weil ZM, Nelson RJ. Seasonal changes in vertebrate immune activity: mediation by physiological trade-offs. Philos Trans R Soc Lond B Biol Sci 2008;363;321-39.
- 43. Andrews MT. Advances in molecular biology of hibernationin mammals. Bioessays 2007;29:431-40.
- Kosik-Bogacka DI, Tyrakowski T. Effect of hibernation on sodium and cloride ion transport in isolated frog skin. Folia Biol (Krakow) 2007;55:47-51.
- 45. Nelson RJ, Demas GE. Seasonal changes in immune function. Q Rev Biol 1996;71:511-48.
- Arias N, Velapatiño B, Hung A, Cok J. Cytokines expression in alpacas and llamas exposed to cold stress. Small Ruminant Res 2016;41:135-40.

