

NOTE

**Internal Medicine** 

## Rapid exacerbation of renal function after administration of hydroxyethyl starch in a dog

Junwoo BAE<sup>1)</sup>, Mahmoud SOLIMAN<sup>1)</sup>, Hyunwoo KIM<sup>1)</sup>, Seongwoo KANG<sup>1)</sup>, Woosun KIM<sup>1)</sup>, Soomin AHN<sup>1)</sup>, Kyoungoh CHO<sup>1)</sup>, Jihye CHOI<sup>1)</sup>, Suhee KIM<sup>2)</sup>, Jinho PARK<sup>3)</sup>, Sangki KIM<sup>4)</sup>, Yoonjung DO<sup>2)</sup>, Jaegyu YOO<sup>2)</sup> and Dohyeon YU<sup>5)\*</sup>

<sup>1)</sup>College of Veterinary Medicine, Chonnam National University, Gwangju 61186, Republic of Korea
 <sup>2)</sup>National Institute of Animal Science, Rural Development Administration, Wanju 55365, Republic of Korea
 <sup>3)</sup>College of Veterinary Medicine, Chonbuk National University, Jeonju 54896, Republic of Korea
 <sup>4)</sup>College of Industrial Science, Kongju National University, Yesan 32439, Republic of Korea

<sup>5)</sup>Institute of Animal Medicine, College of Veterinary Medicine, Gyeongsang National University, Jinju 52828, Republic of Korea

**ABSTRACT.** Hydroxyethyl starches (HES) are commonly used synthetic colloidal solution in veterinary medicine. Despite of possible adverse effect to kidney injury in human, there is no report about nephrotoxic effects of HES in dogs. HES was administered to a Golden retriever (4-year-old, intact male) with ascites in order to increase plasma osmolality. Initially, the dog was mild azotemic, however, kidney function was rapidly deteriorated after several days of HES administration. Finally, histopathological examination revealed remarkable osmotic nephrosis. In the case reported herein, acute kidney injury was remarkably developed after HES administration. Clinical and histopathologic findings of acute kidney injury support nephrotoxic effects of HES to a dog.

KEY WORDS: acute kidney injury, dog, hydroxyethyl starch, osmotic nephrosis

Hydroxyethyl starches are modified polysaccharides with long chain shaped molecular structures derived from amylopectin [2]. Hydroxyethyl starch molecules are hydrolyzed mainly by serum alpha-amylase [21]. The degradation rate of hydroxyethyl starch molecules by serum amylase is determined by their molecular weight, C2/C6 ratio, concentration and degree of molar substitution [17]. Degraded molecules in the blood are excreted through the kidneys, phagocytosed by reticuloendothelial cells or absorbed by various cells as a form of pinocytosis [22]. Cellular lysosomes lack amylase, therefore hydroxyethyl starch molecules can remain in cells without degradation, and this tissue storage may be potentially harmful to the host [23].

Hydroxyethyl starches have been recognized as relatively safe synthetic colloidal solutions. However, based on many ongoing reports of adverse effects and conflicting results from randomized-controlled trials, the use of hydroxyethyl starches in human medicine is still controversial [5]. As a result, the use of hydroxyethyl starch solutions is not recommended for specific circumstances, such as critically ill patients, sepsis, burn-injury, patients with impaired renal function or coagulopathy. The Food and Drug Administration has classified hydroxyethyl starches as a boxed warning drug since 2013 [11], and the Surviving Sepsis Campaign banned its use in 2012 based on reports that there were no significant differences in therapeutic effect, but more adverse effects, compared to the use of crystalloid in septic patients [1, 9].

While human medicine has limited the use of hydroxyethyl starches, there are ongoing debates over the use of HES in veterinary medicine, because of a lack of species-specific data. In 201 cases where 6% tetrastarch was administered, the creatinine concentration did not increase significantly [24], while 180 cases receiving 10% pentastarch were associated with an increased risk of kidney injury and mortality rate [15]. These two research papers have conflicting results, and a consensus about the use of HES in veterinary medicine has not been established.

The known adverse effects of HES in human medicine include acute kidney injury, coagulopathy, immune reaction, reticuloendothelial dysfunction and hepatopathy [14]. Moreover, the incidence of renal adverse effects by HES is increasing as reported by several large randomized controlled trials. In the Volume Substitution and Insulin Therapy in Severe Sepsis and the Crystalloids Morbidity Associated with Severe Sepsis trials, severe septic patients treated with HES had increased rates of acute

\*Correspondence to: Yu, D.: dvmydh@gmail.com

<sup>©2017</sup> The Japanese Society of Veterinary Science



This is an open-access article distributed under the terms of the Creative Commons Attribution Non-Commercial No Derivatives (by-nc-nd) License. (CC-BY-NC-ND 4.0: https://creativecommons.org/licenses/by-nc-nd/4.0/)

*J. Vet. Med. Sci.* 79(9): 1591–1595, 2017 doi: 10.1292/jvms.17-0196

Received: 11 April 2017 Accepted: 18 July 2017 Published online in J-STAGE: 2 September 2017

Analyte	Units	Reference interval	Day 1	Day 2	Day 3	Day 8	Day 10	Day 15
Albumin	g/dl	2.3-4.0	1.5	1.5	-	-	1.4	1.9
BUN	mg/dl	7–27	43	38	34	58	69	183
Creatinine	mg/dl	0.5 - 1.8	3.1	3.1	3.4	9.5	10.7	17.4
USG	-	-	-	1.015	-	1.020	1.025	1.009
Urine protein	mg/dl	-	-	n.d.	-	30	15	100
UPC	-	< 0.5	-	-	-	-	-	1.85

 Table 1. Serial result of serum albumin, BUN, serum creatinine concentration, urine specific gravity, urine protein (dipstick) and UPC

BUN=blood urea nitrogen; USG=urine specific gravity; UPC=urine protein creatinine ratio; n.d.=not detected.

Analyte	Units	Reference interval	Day 15 (after referral)
НСТ	%	37.3-61.7	16
MCV	$\mu m^3$	61.6-73.5	49.8
MCHC	g/dl	32.0-37.9	38.8
Reticulocyte count	$ imes 10^{3}/\mu l$	-	43
Platelet count	$\times 10^{3}/\mu l$	148-484	71
Neutrophils	$\times 10^{3}/\mu l$	2.95-11.64	13.71
Total protein	g/dl	5.2-8.2	4.9
Globulin	g/dl	2.5-4.5	3.0
Cholesterol	mg/dl	110-320	138
Bilirubin	mg/dl	0.0-0.9	1.7
ALP	IU/l	23-212	374
GGT	IU/l	0–7	33
Bile acids	$\mu$ g/m $l$	0-4.9	>12.25
aPTT	sec	72-102	120
Phosphorus	mg/dl	2.5-6.8	12.7
pН	-	7.335-7.446	7.328
HCO <sub>3</sub> <sup>-</sup>	mEq/l	18–24	11.5
Sodium	mEq/l	140-150	129.2
Potassium	mEq/l	3.5-5.8	6.54
Ionized calcium	mmol/l	1.12–1.42	1.12

Table 2. Summary of clinicopathological findings in a dog after referral

HCT=hematocrit, MCV=mean corpuscular volume, MCHC=mean corpuscular hemoglobin concentration, ALP=alkaline phosphatase, GGT=gamma-glutamyltransferase, aPTT=activated partial thromboplastin time.

kidney injury and renal replacement therapy [4, 13]. The Crystalloid versus Hydroxyethyl Starch trial found that use of HES in critically ill patients significantly increased the need for renal replacement therapy [12].

In veterinary medicine, the adverse effects of HES have rarely been investigated and only coagulopathy has been reported [6, 8, 10]. Therefore, there is insufficient evidence for the renal adverse effects of HES in veterinary medicine [1].

The following case report describes acute kidney injury after the administration of hydroxyethyl starch.

A 4-year-old intact male Golden retriever, weighing 32 kg, was admitted to a local animal hospital, because of abdominal distention, melena, lethargy and anorexia. The dog was raised indoors, and there was no possible toxicant exposure determined from its history.

On day 1, azotemia and hypoalbuminemia were found by blood chemistry panel at the local animal hospital. To increase the plasma osmolality, 6% hydroxyethyl starch 130/0.4 solution (Voluven<sup>®</sup>, Fresenius-Kabi, Bad Homburg, Germany) (10 ml/kg, IV, bolus) was administered by a local veterinarian. On day 8, the creatinine level was increased about three-fold, and proteinuria was profound. This rapidly deteriorating azotemia and proteinuria persisted during hospitalization at the local animal hospital (Table 1).

On day 15, the dog was referred to the Veterinary Medical Teaching Hospital for severe azotemia, ascites and gastrointestinal bleeding. The dog was normothermic (38.0°C), with a normal heart (120 bpm) and a normal respiratory rate (30/min), and hypertensive (Indirect systolic blood pressure 175 mmHg measured by Doppler method), possibly because of aggressive fluid administration from the local animal hospital before referral. Ecchymosis and a distended abdomen were obvious upon physical examination.

Microcytic non-regenerative anemia, neutrophilia and thrombocytopenia were found by complete blood count.

Hypoalbuminemia, hypoproteinemia, hyperbilirubinemia, increased alkaline phosphatase and gamma glutamyl transferase activity were found by blood chemistry panel. Increased fasting bile acid and mild increased activated partial thromboplastin were found by an additional liver function test. Deteriorated azotemia and hyperphosphatemia were observed.

Blood gas and electrolyte analysis indicated metabolic acidosis, hyponatremia, hyperkalemia and hypocalcemia (Table 2).

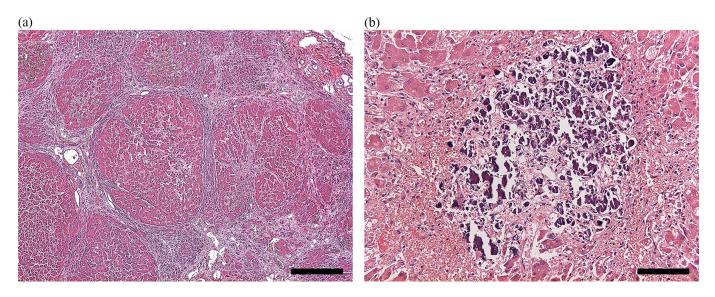

Fig. 1. Histopathological section of the liver, light microscopy. Hematoxylin and eosin stained section with (a) multiple hepatic nodules surrounded by thick fibrous septa; magnification  $40\times$ , bar=500  $\mu$ m and (b) moderate multiple calcium depositions in the necrotic areas; magnification  $200\times$ , bar=100  $\mu$ m.

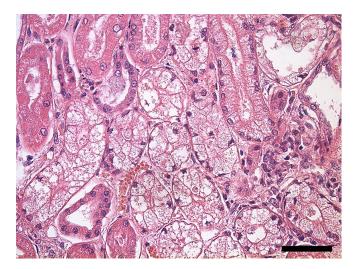

Fig. 2. Histopathological section of the kidney, light microscopy. Hematoxylin and eosin stained section with osmotic nephrosis lesion in the tubules; magnification 400×, bar=50 μm.

Hyposthenuria and proteinuria were also observed (Table 1). Throughout the intensive care unit stay, the dog showed anuria without any response to hydration.

Too much ascites had accumulated to obtain an accurate view by ultrasound. However, the echogenicity of the cortex of both kidneys was increased. The liver could not be accurately assessed by ultrasound because of a disturbance by the severe ascites. The ascites was removed under ultrasonographic guide, because of respiratory disturbance and its characteristic was transudate.

Chronic liver failure was suspected, because of decreased functional enzymes, ascites accumulation and coagulopathy. Globulin and cholesterol levels were within reference interval, and no marked proteinuria on day 2 could exclude protein-losing enteropathy and protein-losing nephropathy from differential diagnosis of hypoalbuminemia, respectively. Acute anuric renal failure and the decreased liver function were the probable cause of the present illness. Because of the moribund state of the dog, he was euthanized, and necropsy was performed.

After necropsy, gross examination showed multifocal nodules bulging on the surface of the liver, mild-to-moderate petechialto-ecchymotic hemorrhages in the heart, gastrointestinal bleeding and degeneration of the kidney cortex. Histopathological examination revealed multiple hepatic nodules surrounded by thick fibrous septa, moderate multiple calcium depositions in the necrotic areas of the hepatic nodules (Fig. 1), severe multiple linear renal tubular necrosis and moderate glomerular injury resulting in the mild transudation of albumin. Of note, osmotic nephrosis lesions were prominent in the renal tubules (Fig. 2).

In this case study, the rapid exacerbation of renal function after the administration of HES from a local animal hospital was remarkable. Creatinine levels were rapidly increased. Additional lab work and anuria indicated the dog had acute kidney injury, and

histopathological examination indicated that hydroxyethyl starch had induced the AKI. Liver cirrhosis was also confirmed based on necropsy and histopathological findings.

In veterinary medicine, the use of HES is controversial, because there is no evidence that the same adverse effects in human patients might appear in animals [1]. One study reported that the prevalence of adverse outcome in animal after HES administration is considerably lower than the prevalence in human [24]. The reasons for this are that the serum amylase activity in dogs is 13 times higher than in humans [18] and that animals tend to stay in hospital for a shorter duration compared with humans, so that the total administered volume is lower.

There are a few hypotheses about the mechanism of HES-induced acute kidney injury, such as obstruction of the tubular lumen, hyperviscosity-induced GFR decrease, clearance by the renal interstitial reticuloendothelial system and osmotic nephrosis have been proposed [16, 20]. A well-known hypothesis is that osmotic nephrosis is induced by absorbed molecules through renal tubular epithelial cells. Those molecules accumulate in the tubular epithelial cells, and cause swelling and vacuolization. Dextran, mannitol, immunoglobulins and iodinated contrast agents have also been shown to cause similar lesions [3, 7]. These osmotic nephrosis lesions are reversible, but can be long lasting [19].

In this case study, histopathological examination clearly provided pathological evidence of HES-induced kidney injury. Based on the histopathological findings in the kidney, the renal function of the dog was markedly influenced by osmotic nephrosis lesions. Petechia and ecchymosis were found in the skin by physical examination, although platelet counts were not markedly decreased. This suggests that platelet dysfunction had occurred. The adverse effects of HES, liver failure or uremic toxin produced by AKI are possible causes of platelet dysfunction, but this is yet to be determined.

Additionally, liver cirrhosis might influence the incidence of acute kidney injury. According to Wiedermann *et al.*, the cellular storage of HES might cause decreased liver function, and further research on tissue accumulation is needed [23]. We believe the dog described in this report had accelerated renal function impairment caused by an increased excretion load to the kidney caused by the insufficient removal of HES molecules by liver phagocytes.

This case report is a warning against the use of synthetic colloids in animals with decreased kidney function. Studies of HESinduced adverse effects in veterinary medicine, especially large-scale multicenter studies, should be continued.

ACKNOWLEDGMENT. This research was supported by Basic Science Research Program through the National Research Foundation of Korea (NRF) funded by the Ministry of Science, ICT & Future Planning (NRF-2014R1A1A1004588).

## REFERENCES

- 1. Adamik, K. N., Yozova, I. D. and Regenscheit, N. 2015. Controversies in the use of hydroxyethyl starch solutions in small animal emergency and critical care. J. Vet. Emerg. Crit. Care (San Antonio) 25: 20–47. [Medline] [CrossRef]
- 2. Boldt, J. 2009. Modern rapidly degradable hydroxyethyl starches: current concepts. Anesth. Analg. 108: 1574–1582. [Medline] [CrossRef]
- 3. Boldt, J. and Priebe, H. J. 2003. Intravascular volume replacement therapy with synthetic colloids: is there an influence on renal function? *Anesth. Analg.* **96**: 376–382. [Medline]
- Brunkhorst, F. M., Engel, C., Bloos, F., Meier-Hellmann, A., Ragaller, M., Weiler, N., Moerer, O., Gruendling, M., Oppert, M., Grond, S., Olthoff, D., Jaschinski, U., John, S., Rossaint, R., Welte, T., Schaefer, M., Kern, P., Kuhnt, E., Kiehntopf, M., Hartog, C., Natanson, C., Loeffler, M., Reinhart K., German Competence Network Sepsis (SepNet). 2008. Intensive insulin therapy and pentastarch resuscitation in severe sepsis. *N. Engl. J. Med.* 358: 125–139. [Medline] [CrossRef]
- Cazzolli, D. and Prittie, J. 2015. The crystalloid-colloid debate: Consequences of resuscitation fluid selection in veterinary critical care. J. Vet. Emerg. Crit. Care (San Antonio) 25: 6–19. [Medline] [CrossRef]
- Chohan, A. S., Greene, S. A., Grubb, T. L., Keegan, R. D., Wills, T. B. and Martinez, S. A. 2011. Effects of 6% hetastarch (600/0.75) or lactated Ringer's solution on hemostatic variables and clinical bleeding in healthy dogs anesthetized for orthopedic surgery. *Vet. Anaesth. Analg.* 38: 94–105. [Medline] [CrossRef]
- 7. Cittanova, M. L., Leblanc, I., Legendre, C., Mouquet, C., Riou, B. and Coriat, P. 1996. Effect of hydroxyethylstarch in brain-dead kidney donors on renal function in kidney-transplant recipients. *Lancet* **348**: 1620–1622. [Medline] [CrossRef]
- Classen, J., Adamik, K. N., Weber, K., Rubenbauer, S. and Hartmann, K. 2012. In vitro effect of hydroxyethyl starch 130/0.42 on canine platelet function. Am. J. Vet. Res. 73: 1908–1912. [Medline] [CrossRef]
- Dellinger, R. P., Levy, M. M., Rhodes, A., Annane, D., Gerlach, H., Opal, S. M., Sevransky, J. E., Sprung, C. L., Douglas, I. S., Jaeschke, R., Osborn, T. M., Nunnally, M. E., Townsend, S. R., Reinhart, K., Kleinpell, R. M., Angus, D. C., Deutschman, C. S., Machado, F. R., Rubenfeld, G. D., Webb, S., Beale, R. J., Vincent, J. L., Moreno R., Surviving Sepsis Campaign Guidelines Committee including The Pediatric Subgroup. 2013. Surviving Sepsis Campaign: international guidelines for management of severe sepsis and septic shock, 2012. *Intensive Care Med.* 39: 165–228. [Medline] [CrossRef]
- Falco, S., Bruno, B., Maurella, C., Bellino, C., D'Angelo, A., Gianella, P., Tarducci, A., Zanatta, R. and Borrelli, A. 2012. In vitro evaluation of canine hemostasis following dilution with hydroxyethyl starch (130/0.4) via thromboelastometry. J. Vet. Emerg. Crit. Care (San Antonio) 22: 640–645. [Medline] [CrossRef]
- FDA. Department of Health and Human Services U.S. Food and Drug Administration. 2013. Press release: FDA Safety Communication: Boxed warning on increased mortality and severe renal injury and risk of bleeding. https://www.fda.gov/Safety/MedWatch/SafetyInformation/ SafetyAlertsforHumanMedicalProducts/ucm358349.htm [accessed April 7, 2017].
- Gattas, D. J., Dan, A., Myburgh, J., Billot, L., Lo, S., Finfer, S. and CHEST Management Committee. 2013. Fluid resuscitation with 6% hydroxyethyl starch (130/0.4 and 130/0.42) in acutely ill patients: systematic review of effects on mortality and treatment with renal replacement therapy. *Intensive Care Med.* 39: 558–568. [Medline] [CrossRef]
- Guidet, B., Martinet, O., Boulain, T., Philippart, F., Poussel, J. F., Maizel, J., Forceville, X., Feissel, M., Hasselmann, M., Heininger, A. and Van Aken, H. 2012. Assessment of hemodynamic efficacy and safety of 6% hydroxyethylstarch 130/0.4 vs. 0.9% NaCl fluid replacement in patients with

severe sepsis: the CRYSTMAS study. Crit. Care 16: R94. [Medline] [CrossRef]

- 14. Hartog, C. S., Bauer, M. and Reinhart, K. 2011. The efficacy and safety of colloid resuscitation in the critically ill. *Anesth. Analg.* **112**: 156–164. [Medline] [CrossRef]
- Hayes, G., Benedicenti, L. and Mathews, K. 2016. Retrospective cohort study on the incidence of acute kidney injury and death following hydroxyethyl starch (HES 10% 250/0.5/5:1) administration in dogs (2007–2010). J. Vet. Emerg. Crit. Care (San Antonio) 26: 35–40. [Medline] [CrossRef]
- Hüter, L., Simon, T. P., Weinmann, L., Schuerholz, T., Reinhart, K., Wolf, G., Amann, K. U. and Marx, G. 2009. Hydroxyethylstarch impairs renal function and induces interstitial proliferation, macrophage infiltration and tubular damage in an isolated renal perfusion model. *Crit. Care* 13: R23. [Medline] [CrossRef]
- 17. Jungheinrich, C. and Neff, T. A. 2005. Pharmacokinetics of hydroxyethyl starch. *Clin. Pharmacokinet.* 44: 681–699. [Medline] [CrossRef]
- Mocharla, H., Mocharla, R. and Hodes, M. E. 1990. Alpha-amylase gene transcription in tissues of normal dog. *Nucleic Acids Res.* 18: 1031–1036. [Medline] [CrossRef]
- 19. Pillebout, E., Nochy, D., Hill, G., Conti, F., Antoine, C., Calmus, Y. and Glotz, D. 2005. Renal histopathological lesions after orthotopic liver transplantation (OLT). *Am. J. Transplant.* **5**: 1120–1129. [Medline] [CrossRef]
- 20. Schortgen, F. and Brochard, L. 2009. Colloid-induced kidney injury: experimental evidence may help to understand mechanisms. *Crit. Care* 13: 130. [Medline] [CrossRef]
- Treib, J., Haass, A., Pindur, G., Grauer, M. T., Wenzel, E. and Schimrigk, K. 1996. All medium starches are not the same: influence of the degree of hydroxyethyl substitution of hydroxyethyl starch on plasma volume, hemorrheologic conditions, and coagulation. *Transfusion* 36: 450–455. [Medline] [CrossRef]
- 22. Westphal, M., James, M. F., Kozek-Langenecker, S., Stocker, R., Guidet, B. and Van Aken, H. 2009. Hydroxyethyl starches: different products-different effects. *Anesthesiology* 111: 187–202. [Medline] [CrossRef]
- 23. Wiedermann, C. J. and Joannidis, M. 2014. Accumulation of hydroxyethyl starch in human and animal tissues: a systematic review. *Intensive Care Med.* 40: 160–170. [Medline] [CrossRef]
- Yozova, I. D., Howard, J. and Adamik, K. N. 2016. Retrospective evaluation of the effects of administration of tetrastarch (hydroxyethyl starch 130/0.4) on plasma creatinine concentration in dogs (2010–2013): 201 dogs. J. Vet. Emerg. Crit. Care (San Antonio) 26: 568–577. [Medline] [CrossRef]