

Magnet-assisted double-wire technique for patient with difficult endoscopic retrograde cholangiopancreatography cannulation



A 70-year-old man was referred to our hospital with acute abdominal pain, jaundice, and fever. Magnetic resonance cholangiopancreatography showed a dilated common bile duct obstructed by an 11 × 7 mm fusiform gallstone. Total bilirubin was 38.96 μmol/L. After anti-infection and fluid rehydration, endoscopic retrograde cholangiopancreatography (ERCP) was performed.

ERCP revealed a periampullary diverticulum, with the papilla at its side edge in the 8 o'clock position. Several cannulation attempts failed because the orifice of the papilla was obscured and faced into the diverticulum. For this situation, we secured a ring-shaped magnet, with a short string through the hole, using a clip [1]. Next, a large circular magnet with powerful magnetism was placed on the patient's external abdominal wall. By slowly moving the external magnet, the internal ring-shaped magnet could be moved to the opposite side of the diverticulum. The orifice was pulled toward the outside of the diverticulum and was stabilized by the magnetic force. Deep biliary papillotomy cannulation was successful using pancreatic guidewire-assisted biliary cannulation with magnet assistance. Finally, the stone in the dilated common bile duct was revealed by cholangiography and cleared after papillary balloon dilation (► Fig. 1, ► Video 1). Ampulla cannulation is the primary and most important step during ERCP. Various methods, such as double-wire technique and precut, have been used to increase the success rate of ERCP cannulation; however, certain cases are still difficult due to the altered anatomical position of the ampulla. In this case, we used the magnet-assisted double-wire technique as a novel traction method that can achieve ERCP success in difficult biliary cannulation.

Endoscopy_UCTN_Code_TTT_1AR_2AC



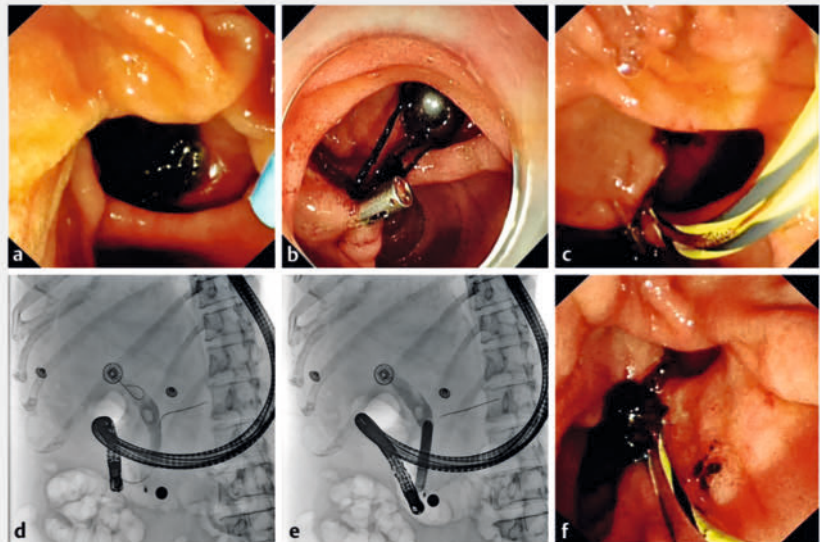

► **Fig. 1** Magnet-assisted double-wire technique in a patient with difficult endoscopic retrograde cholangiopancreatography cannulation. **a** The papilla was hard to view because it was located in the medial wall of the duodenum, and the clip traction effect was not successful. **b** A ring-shaped magnet was attached to the lower edge of the papilla with a metal clip. **c** Following cannulation of the pancreatic duct with a guidewire, a second zebra guidewire was inserted into the bile duct. This double guidewire technique maintained accessibility of the papilla to facilitate successful cannulation. **d** The bile duct stone was revealed by cholangiography. **e** The duodenal papilla was dilated using a dilation balloon. **f** The bile duct stone was removed.

Funding

Natural Science Foundation of Sichuan Province
2022NSFSC0819
National Natural Science Foundation of China
82000613, 82170675
Chengdu Science and Technology Project
2022-YF05-01722-SN

Conflict of Interest

The authors declare that they have no conflict of interest.



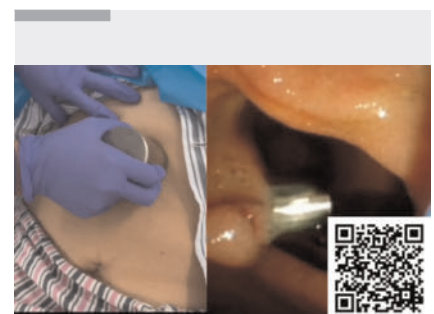

► **Video 1** Magnet-assisted double-wire technique for patient with difficult endoscopic retrograde cholangiopancreatography cannulation.

The authors

Hui Gong¹, Zhiyin Huang¹, Linjie Guo¹,
Wenjuan Yang¹, Bing Hu¹ 

¹ Department of Gastroenterology and
Hepatology, West China Hospital, Sichuan
University, China, Chengdu, China

Corresponding author

Bing Hu

West China Hospital, Sichuan University,
China, Department of Gastroenterology and
Hepatology, Chengdu, China
hubingnj@163.com
microsurgeon@gmail.com

Reference

- [1] Guo LJ, Ye L, Huang ZY et al. Magnetic
beads-assisted endoscopic submucosal dis-
section of duodenal heterotopic gastric mu-
cosa with fibrosis. *Endoscopy* 2019; 51:
E113–E115

Bibliography

Endoscopy 2023; 55: E1199–E1200

DOI 10.1055/a-2194-4607

ISSN 0013-726X

© 2023. The Author(s).

This is an open access article published by Thieme under the
terms of the Creative Commons Attribution License, permit-
ting unrestricted use, distribution, and reproduction so long
as the original work is properly cited.

(<https://creativecommons.org/licenses/by/4.0/>)

Georg Thieme Verlag KG, Rüdigerstraße 14,
70469 Stuttgart, Germany



ENDOSCOPY E-VIDEOS

<https://eref.thieme.de/e-videos>



E-Videos is an open access online
section of the journal *Endoscopy*,
reporting on interesting cases

and new techniques in gastroenterological
endoscopy. All papers include a high-quality
video and are published with a Creative
Commons CC-BY license. *Endoscopy*
E-Videos qualify for HINARI discounts and
waivers and eligibility is automatically
checked during the submission process.
We grant 100% waivers to articles whose
corresponding authors are based in Group
A countries and 50% waivers to those
who are based in Group B countries as
classified by Research4Life (see: [https://
www.research4life.org/access/eligibility/](https://www.research4life.org/access/eligibility/)).

This section has its own submission
website at
<https://mc.manuscriptcentral.com/e-videos>