

IMAGE | ESOPHAGUS

# Portal Hypertensive Polyposis: A Consequence of Esophageal **Variceal Ligation?**

Kimberly Kolkhorst, DO, and Prasad Kulkarni, MD

Department of Gastroenterology, University of South Florida, Tampa, FL

### **Case Report**

A 59-year-old man with history of nonalcoholic steatohepatitis (NASH) cirrhosis and portal hypertension with previous esophageal variceal ligation presented with 2 days of melena and fatigue. He was taking 20 mg of propranolol 3 times per day. Hemoglobin was 7 g/dL and platelets were 59,000/L. Esophagogogastroduodenostomy (EGD) performed 1 year earlier revealed large distal esophageal varices requiring ligation with 5 bands and gastritis located in the antrum. EGD during this admission revealed small distal esophageal varices, as well as 3 large polyps and many small polyps in the distal body and antrum (Figures 1 and 2). The large polyps were resected via hot snare polypectomy (Figure 3). Two hemoclips were applied to 1 polypectomy site and argon plasma coagulation ablation was performed for the base of the largest polyp. Histopathologic examination of the polyps revealed hyperplastic-like gastric polyps with marked foveolar hyperplasia with cystic dilations, edematous and fibrotic stroma, a prominent capillary proliferation in the lamina propria, and scattered telangiectactic vessels, consistent with portal hypertensive polyposis (PHP).

PHP is a rare entity documented in patients with history of cirrhosis and portal hypertension. The histopathological examination of portal hypertensive polyps reveals mucosal hyperplasia and vascular proliferation with significantly higher vessel diameter of >50 µm and increased vascular density as compared to non-portal hypertensive polyps.<sup>2</sup> Of note, our patient did not have the finding of PHP prior to esophageal variceal ligation. It is possible that altered hemodynamics in the portal pressure gradient following esophageal variceal ligation may have contributed to the formation of PHP. Previous studies have documented more frequent development and worsening of portal hypertensive gastropathy in patients following esophageal variceal ligation.<sup>3</sup>

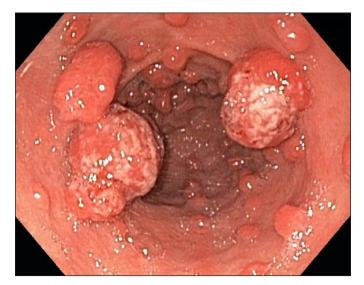

Figure 1. Endoscopic view of multiple, large portal hypertensive polyps in the antrum.

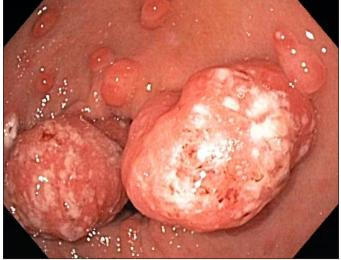

Figure 2. Endoscopic view of two large portal hypertensive polyps in the antrum.

ACG Case Rep J 2015;2(3):125-126. doi:10.14309/crj.2015.27. Published online: April 10, 2015.

Correspondence: Kimberly Kolkhorst, 12901 Bruce B. Downs Blvd, MDC 72, Tampa, FL 33612 (kkolkhor@health.usf.edu).



Copyright: © 2015 Kolkhorst et al. This work is licensed under a Creative Commons Attribution-NonCommercial-NoDerivatives 4.0 International License. To view a copy of this license, visit http://creativecommons.org/licenses/by-nc-nd/4.0.

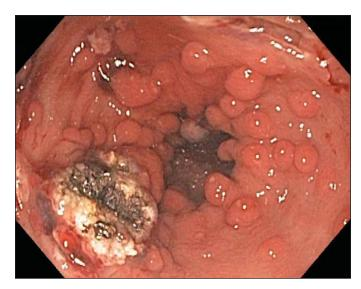

Figure 3. View of the antrum following hot snare removal of the largest polyps.

#### **Disclosures**

Author contributions: K. Kolkhorst wrote the manuscript and is the article guarantor. P. Kulkarni revised the manuscript.

Financial disclosure: None to report.

Informed consent was obtained for this case report.

Received: December 31, 2014; Accepted: March 18, 2015

#### References

- Carmack SW, Genta RM, Schuler CM, Saboorian MH. The current spectrum of gastric polyps: A 1-year national study of over 120,000 patients. Am J Gastroenterol. 2009;104(6):1524-32.
- Amarapurkar A, Amarapurkar D, Choksi M, et al. Portal hypertensive polyps: Distinct entity. Indian J Gastroenterol. 2013;2(3):195-9.
- Sarwar S, Khan AA, Alam A. Effect of band ligation on portal hypertensive gastropathy and development of fundal varices. J Ayub Med Coll Abbottabad. 2006;18(1):32-5.

## Publish your work in ACG Case Reports Journal

ACG Case Reports Journal is a peer-reviewed, open-access publication that provides GI fellows, private practice clinicians, and other members of the health care team an opportunity to share interesting case reports with their peers and with leaders in the field. Visit http://acgcasereports.gi.org for submission guidelines. Submit your manuscript online at http://mc.manuscriptcentral.com/acgcr.