# **Clinical Case Reports**

## CASE REPORT



# Reversible dementia: subclinical seizure in early-onset dementia

Elysia Tjong, William McHugh & Yen-Yi Peng 🝺

Department of Neurology, Renown Institute for Neurosciences, Renown Health, University of Nevada, Reno, Nevada, USA

#### Correspondence

Yen-Yi Peng, Department of Neurology, Renown Institute for Neuroscience, Renown Health, University of Nevada, Reno, 89502 NV, USA. Tel: 775.982.2970; Fax: 775.982.2973; E-mail: ypeng@renown.org

#### **Funding Information**

No sources of funding were declared for this study.

Received: 29 October 2016; Revised: 20 December 2016; Accepted: 6 January 2017

#### Clinical Case Reports 2017; 5(3): 321-327

doi: 10.1002/ccr3.843

## Introduction

Subclinical seizures are subtle/clinically unrecognized seizures apparent only on EEGs, which denotes focal seizures without impairment of consciousness. Furthermore, there are no observable motor or autonomic components. Patients may or may not have subjective sensory or psychic phenomena [1, 2]. Often, EEG is not deemed as part of routine assessments in patients being evaluated for dementia without clinically evident epileptic seizures [3, 4]. Therefore, subclinical seizures tend to be underdiagnosed [3].

Epileptic activity is known to be more prevalent in patients with dementia, and seizures are more common in patients with early-onset dementia, aged between 50 and 60 years [5]. Cognitive decline secondary to epilepsy may be reversible. It is imperative to identify reversible dementias, even if partial or full reversal of the cognitive symptoms cannot be guaranteed [6].

## **Case Report**

We present a case of a 61-year-old woman with progressive cognitive decline for about 4 years. She reported losing the ability to handle her profession. She also reported

#### **Key Clinical Message**

We report a case of early-onset dementia with subclinical seizures. Aggressive seizure control improved the patient's cognition. Commonly, an EEG is only performed following overt behavioral seizures. Therefore, subclinical seizures tend to be underdiagnosed. Serial or extended EEG should be seriously considered in patients with early-onset dementia.

### Keywords

Amyloid beta, Aß  $(_{1-42})/t$ -tau index, early-onset alzheimer's disease, reversible dementia, subclinical seizure, tau.

having trouble with word finding and short-term memory problems.

Since the onset of symptoms, she was evaluated by neurologists who specialize in dementia including a separate referral to the memory and aging center of a tertiary medical center for an extensive workup. Two years after onset, the MMSE score was 27 of 30 (recall 0/3) documented in one office visit. Three years after onset, the MMSE score was 26/30 (recall 0/3 and missed county) documented in another outpatient evaluation. After these evaluations, the patient was advised not to drive. Her symptoms met the criteria set by National Institute of Neurological and Communicative Disorders for probable AD. CSF Aß (1-42) beta amyloid protein was 359.9 pg/mL (low Aß (1-42) beta amyloid protein <1240 pg/mL), t-tau was 743.9 pg/mL (high tau >420 pg/mL), p-tau was 105.5 pg/mL, and Aß (1-42)/t-tau index [ATI, calculated as Aß  $(_{1-42})/(240 + 1.18 \text{ t-tau})$ ] was 0.32. (reference ranges: abnormal (i.e., AD range) values were ATI < 1.0 and p-tau > 61 pg/mL) [7]. The combination of high tau (i.e., >420 pg/mL) and low Aß (1-42) beta amyloid protein (i.e., <1240 pg/mL) has a sensitivity of greater than 95% in demented >60-year-old patients and a specificity of greater than 60% (Athena Neuroscience Inc., Worcester,

© 2017 The Authors. Clinical Case Reports published by John Wiley & Sons Ltd.

This is an open access article under the terms of the Creative Commons Attribution License, which permits use,

distribution and reproduction in any medium, provided the original work is properly cited.

MA, ADmark<sup>™</sup> Assays) [8]. The above CSF studies performed in Athena Diagnostics were consistent with AD. Serum microsomal - thyroperoxidase (TPO) Abs, CSF oligoclonal bands, CSF Tropheryma whipplei polymerase chain reaction (PCR), and CSF antibodies in the complete Encephalopathy-Autoimmune Panel of Mayo Clinic Laboratories were all negative, which include NMDA-R Ab CBA, VGKC-complex Ab IPA, GABA-B-R Ab CBA, AMPA-R Ab CBA, ANNA-1 (antineuronal nuclear Ab, type 1), ANNA-2 (antineuronal nuclear Ab, type 2), ANNA-3 (antineuronal nuclear Ab, type 3), AGNA-1 (antiglial nuclear Ab, type 1), PCA-1 (purkinje cell cytoplasmic Ab type 1), PCA-2 (Purkinje cell cytoplasmic Ab type 2), PCA-Tr (Purkinje cell cytoplasmic Ab type Tr), amphiphysin Ab, CRMP-5-IgG negative titer <1:2 (collapsin response mediator protein 5) and GAD-65 antibody.

The patient was treated as AD accordingly (donepezil 23 mg once daily). EEG was not offered in the first 4 years of disease onset as the patient never reported

clinically evident spells or epileptic seizures. Prior to EEG testing, the patient was deemed to be a candidate for assisted living.

Early onset of cognitive deficits motivated us to be extensive in diagnostic workup [9–13]. The Scalp EEG documented a one-minute long subclinical seizure with its focus originating from the left temporal region. (Figs 1 and 2). This electrographic seizure could be missed on routine bipolar montage because of in-phase cancellation. (Fig. 2) Levetiracetam (250–500 mg twice a day) was added but the patient's family did not notice any cognitive improvement. She had been taking 500 mg daily valproic acid for psychiatric disorders (anxiety and depression) for 1 year at the time of the routine EEG test.

Extended video EEG was subsequently performed to guide future treatment. Both valproic acid and levetiracetam were held on the first day of video EEG monitoring. On the first day, the video EEG was not remarkable and the patient remained oriented, with the ability to recall

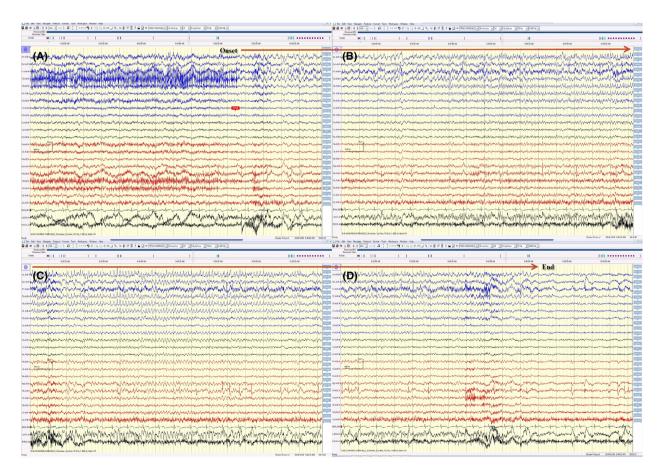

Figure 1. (A, B, C, and D) This electrical seizure started with sudden appearance of rhythmic 4 Hz activity (maximum at F7, T3) and evolution in amplitude, frequency, and morphology of this rhythmic activity spread over the left hemisphere displayed on an average reference montage. This electrical seizure lasted for around 1 min long.

three of three words after 5 min. On the second day, the patient developed four subclinical seizures lasting from 30 sec to 1 min with the seizure originating from the right temporal region. On the third day, the patient developed clusters of electrographic seizures approximately once per hour. Each electrographic seizure lasted from a minute to one and a half minutes. (Figs 3 and 4). There was no impairment of consciousness. There were no observable motor or autonomic components either. These electrographic seizures could be missed on routine bipolar montage because of in-phase cancellation. (Fig. 4) The majority of the seizures recorded during this admission had their seizure focus from the right temporal lobe. Only a couple of them had their focus from the left temporal region like that of the outpatient routine EEG. She remained oriented on day three of video EEG. Upon further request, she was able to recognize that the onset of right temporal seizures coincided with peculiar feelings in her stomach twice. She was not able to associate any feelings with those seizures from the left temporal region. On the fourth day, her amnesia became obvious. She was not able to recall that she had those sensory seizures. Nor could she recall the conversation with us the day before. She took the EEG leads off since she was confused. Epileptic amnesia secondary to prolonged postictal cognitive deficit was likely.

Levetiracetam was reinstituted and its dose was increased (levetiracetam 2000 mg once and followed by levetiracetam 750 mg three times a day). Her amnesia and confusion were partially alleviated the next day. This extended video EEG confirmed that subclinical seizures contribute to the patient's cognitive deficits. Aggressive seizure control is warranted.

Follow-up MRI of brain 4 days after this prolonged video EEG showed slightly increased signal abnormalities over right hippocampus on fluid-attenuated inversion recovery (FLAIR) sequences.(Fig. 5) Compared with MRI of the brain 3 years ago, this recent brain MRI did show progressive atrophy of the brain cortex. However, the bilateral hippocampus remained relatively intact. This slightly increased signal abnormality over right hippocampus could likely represent postictal edema secondary to the clusters of right temporal lobe seizures during this hospital stay.

Prior to this video EEG testing and optimization of antiseizure medication, the patient was deemed a candidate for assisted living by family. Six months after the video EEG, the patient remained independent and asked for the reinstatement of driving privilege. Five minutes delayed recall was 3/3. She was taking levetiracetam 500 mg three times a day and lamotrigine 100 mg twice a day. The benefits of aggressive

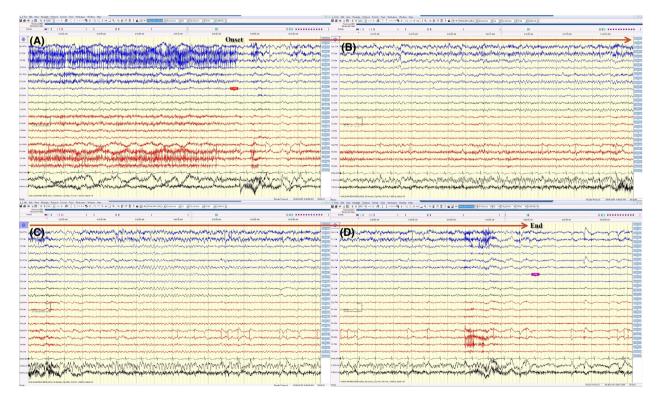

Figure 2. (A, B, C, and D) The same electrical seizure in Figure 1 displayed on a bipolar montage. This electrographic seizure could be easily missed on routine bipolar montage because of extensive in-phase cancellation.

E de min fb | 4 b |

**Figure 3.** (A, B, C, D and E) This electrical seizure started with sudden appearance of sharp activity (maximum at FP2, F8, T4), followed by rhythmic activity, with evolution in amplitude, frequency, and morphology of this rhythmic activity spread over the right temporal region displayed on an average reference montage. This electrical seizure lasted for around 70 sec.

seizure control on this patient's short-term memory and management of the activities of daily living were confirmed.

## Discussion

Subclinical seizures denote subtle/clinically unrecognized seizures apparent only on EEG, which indicate focal seizures without impairment of consciousness. There were no observable motor or autonomic components either. Because of epileptic amnesia, patients with subclinical seizures may not be able to recall any subtle semiology of their epileptic seizures.

For patients with subclinical seizures, absence of noticeable clinical presentation, and lack of reliable self-reported history, subclinical seizure remains to be a challenging diagnosis to make. Clinicians cannot depend on witness statements and self-reports in this scenario only. EEG tests are necessary.

Positive CSF t-tau, p-tau, Aß  $(_{1-42})$ , and ATI index were consistent with AD in this case. P-tau is considered to reflect the phosphorylation state of tau, being a more

	1 HILL I I III I I I I I I I I I I I I I				N
A)	and the second and the	/*************************************	man have been been and the second	mund have from	Mummy
-	~~~~~~~~~~~~~~~~~~~~~~~~~~~~~~~~~~~~~~				-hander
Varment warden warde	and a second a second secon				
					A manager Arm
				manufacture	human
And marker and a second and the second secon					
Munimum					
My market market and market and		Anna an anna an an an an an an an an an a	man and a second se		~~~~~~~~~~~~~~~~~~~~~~~~~~~~~~~~~~~~~~
Mary Marine market and a second a					
machine and the	warmen we and the and the second second warmen and the second s	Notes were		and many ment	Manual su
and the second s	~~~~~~~~~~~~~~~~~~~~~~~~~~~~~~~~~~~~~~		and the second s	menter and the second s	Januar
And the second and the second second	and make many and many and	maker many and and and a second second second	unprentaria and Long N.	min Anna Anna	Nummer
warman manual and the second of the		and designed and an and and and and and and and and	Manufacture and a second and a se	man and a second and a second	man
man man man market	mound and the second of the second and the second of the s	wanterman = - marana	know was a sub-	annonamina	Mohammin
www.man.man.man.man.man.man.man.man.man.man	and a second state of the second s	unannu 🧮 🚥 muunum	****		mpromension
Duset 🛁			~~~~~~~~~~~~~~~~~~~~~~~~~~~~~~~~~~~~~~		
a second a second and a second	Marine and the second s	and the second s	and the second second second and the second se	and much second where	- Khanner
al and the second s	and and a second of the second sec	Record and a second sec	have a second a second and the second second and the second s	and have been a survey and the second se	work succession that
44 P2N0 2P(LAK2), 2016/00, 5LV VIIII, FL3 TC, 1 300/TC, 50 TC	Rode Polec	4.25 (5-44) (5-64) (5-7	serv.(coors.hers		Reader Protocol 34202630 420204M
Normality <		FIX the fit the Report Future I area T	6 Weinigen Weine sep 1 mmm 今 ¥ □ □ ◆ □ ↓ ↓ ♥ 章 ☆ 賞 I ▲ 量 ★ [446 B 0.040) ▼ [1 mm/s] 1 mm/s]	•[1 •[10,00mm •][0:4] •[100.46 •	
	A 100 1 1	I I I I I I I I I I I I I I I I I I I	tin <u>n i inned t</u> mart <del></del>		t je t ji
	різании солони особони особони		datum da	errited is a second	анали создани
C) manufactory the	hannen marken marken marken war	·····	man man man man man	m man have been a some men	- remain and
manun manun manual p			and a company	and the second sec	
	and a second and the second			and the second sec	www.www.www.www.www.
	~~~~~~~~~~~~~~~~~~~~~~~~~~~~~~~~~~~~~~~				
man and the second second	-harmon and har a free of the second and the second s	man and the second s	man man man	man and a second and a second s	man
	and an	and the system of the second sec			~~~~~~~~~~~~~~~~~~~~~~~~~~~~~~~~~~~~~~
					man management
marin marine marine	-harmon and an and many many many	manager and and a second	more many more many	man man	monorm
man and a second and		man and a second a	- marine and a second second	manager and a second and a second	
				an and a second and a second and a second	uner warman
			and the second sec	man man and a second	mannen
a contraction and contract of the and be	and and and address of the her and a second a	warment and me the work about a last	a production of the standing o	and the market of the second s	My mand word and
an a	and a second the second of the second of the second of the second s	which is a set of the manual set of	and the second second and the second s	and the second of the second o	meren ward
			and a subscription of a subscription of a subscription of the subs	a have been a second as	alasti and and a second
ming man man and a mar	n him how all the work of the mathematical and the	wanter commenter the state	in which the stand of the same have the	m mond has the mond marked	-Manna Martin
المراحلي والجمع والمراجع والمناج والمناج والمنام وجاجعه وجاجعه والمعار والمار والمار والمار والمار والمار والم		and a factor of the second	and the second	Margaren and Margaren Margaren and	wellow we with win
AMPOND BPGLAR(2), 20 mones, Sprines, 74.8 m, 5 BB (m, BB (m, BB (m,			2006,10006,0006		
filer Religio Postcal Forest Tall: Webges: Window Hop		A SACRED ALLEAN SETTI MAN AND AND AND AND AND A SACRED			NAME POSTON (M.R. STATE & R.S. AN
the Target Potent Senset Tark Wangers Window Map 20 4 9 (20 - − − − − − − − − − − − − − − − − − −	A Z & Z + Colored Physics (2) (14,Ween (2)) (2,000) (2)				
	Gisbow ' Frinker' ' Codewar Costewar				
E)					
- Constant and the second	- Marine and a second and the second and a second	mon marker and			
***************************************					
	a na shekara				
and and a second and a second se	and the second of the second o				
a a martine and the second and the second and the					
	~~~~~~~~~~~~~~~~~~~~~~~~~~~~~~~~~~~~~~	and a strategy of the second se			
and and the second s					
	m m m m m m m m m m m m m m m m m m m				
make a when a man and an	me man and a man and a share have				
	A . AN MININ AND I MININ AN AND AND AND AND AND AND AND AND AND	A CONTRACT OF A			
many muchand	minumanter and share with a more hours when we wanter with	al music million			
and the second s	- Manufactor and the poly and the second and the se	ahmantaht an			

Figure 4. (A, B, C, D, and E) The same electrical seizure in Figure 3 displayed on a bipolar montage. This electrographic seizure became less conspicuous on routine bipolar montage because of extensive in-phase cancellation.

direct marker for AD. T-tau reflects the degree of neuronal damage [14]. Studies have shown that a combination of these biomarkers can be used to detect AD in subjects with mild cognitive impairment with positive and negative predictive values of >80% [15].

E. Tjong et al.

In this case, the epileptic amnesia is probably secondary to prolonged postictal cognitive deficit. Prolonged postictal cognitive deficits could be explained by ongoing ictal activity only recorded on intracranial EEG monitoring but not evident on scalp EEG [16]. In this case, abnormal MRI of the brain 4 days after discharge supports the existence of prolonged postictal cognitive deficits.

Dual diagnosis of subclinical seizure and AD remains viable in this case. Specifically, the toxic accumulation of

 $A\beta$  peptides could trigger abnormal synchronization within the hippocampus, which was reported in human amyloid precursor protein (hAPP) transgenic mice [13, 17, 18].

Single routine scalp EEG is limited in diagnosing subclinical seizures. It is exceptional to be able to record one electrographic seizure like this case in the first outpatient routine scalp EEG. The fact that the first 24 h of inpatient video EEG did not record any electrographic seizure supports the above argument. Spatial sampling in routine scalp EEG is incomplete, as significant amounts of cortex are not covered by standard electrode placement. Seizures deep inside the brain are not evident on scalp EEG. Temporal sampling is

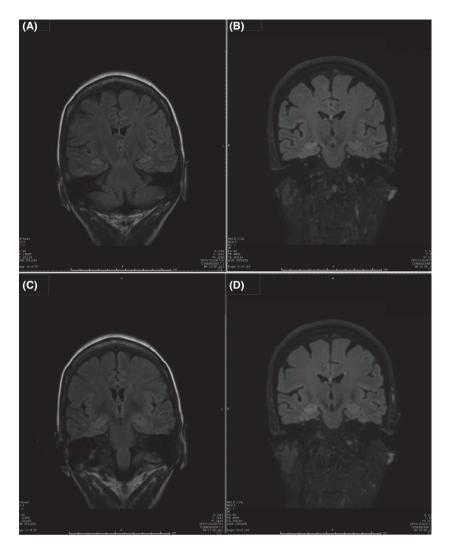

Figure 5. (A and C) MRI of the brain three years prior to video EEG test. B and D: MRI of the brain 4 days after extended video EEG showed subtle increased signal intensity on coronal FLAIR MR sequences in the right hippocampus.

also limited, and the relatively short duration of routine interictal EEG recording is another reason why patients with epilepsy may not show interictal epileptiform discharge (IED) in the routine scalp EEG study [19]. Therefore, subclinical seizures are likely to be underdiagnosed [3]. It is a logical assumption that dementia patients with subclinical seizures would easily go undiagnosed. In a recent study, subclinical epileptiform activity was detected in as many as 42.4% of AD patients [13]. More clinical studies are warranted to investigate the percentage of subclinical seizures as the reversible cause of dementia.

The limitations of depending on self-report alone in providing care to patients with subclinical seizures are evident. Serial or extended EEG would improve the diagnostic yield. Even though these EEG tests are resource intensive, until newer diagnostic tests emerge to replace, serial or extended EEG remains the most reliable investigative tool and should be seriously considered in patients with early-onset dementia (50–60 years) [13, 17, 18, 20].

## Authorship

ET: assisted in coordinating the patient's care and writing this manuscript. WM: was the neurologist for this patient. YYP: was the neurologist for this patient.

## **Conflict of Interest**

All authors declare no conflict of interest.

#### References

- 1. Yeager, C. L., and J. S. Guerrant. 1957. Subclinical epileptic seizures; impairment of motor performance and derivative difficulties. Calif. Med. 86:242–247.
- Berg, A. T., S. F. Berkovic, M. J. Brodie, J. Buchhalter, J. H. Cross, W. van Emde Boas, et al. 2010. Revised terminology and concepts for organization of seizures and epilepsies: report of the ILAE Commission on Classification and Terminology, 2005-2009. Epilepsia 51:676–685.
- Knopman, D. S., S. T. DeKosky, J. L. Cummings, H. Chui, J. Corey-Bloom, N. Relkin, et al. 2001. Practice parameter: diagnosis of dementia (an evidence-based review). Report of the Quality Standards Subcommittee of the American Academy of Neurology. Neurology 56:1143–1153.
- Park, I. S., S. W. Yoo, K. S. Lee, and J. S. Kim. 2014. Epileptic seizure presenting as dementia with Lewy bodies. Gen. Hosp. Psychiatry 36:230. e3-5.
- Amatniek, J. C., W. A. Hauser, C. DelCastillo-Castaneda, D. M. Jacobs, K. Marder, K. Bell, et al. 2006. Incidence and predictors of seizures in patients with Alzheimer's disease. Epilepsia 47:867–872.
- Tripathi, M., and D. Vibha. 2009. Reversible dementias. Indian J. Psychiatry. 51(Suppl. 1):S52–S55.
- Teng, E., T. R. Yamasaki, M. Tran, J. J. Hsiao, D. L. Sultzer, and M. F. Mendez. 2014. Cerebrospinal fluid biomarkers in clinical subtypes of early-onset Alzheimer's disease. Dement. Geriatr. Cogn. Disord. 37:307–314.
- Wagner, M., G. Teichner, and D. L. Bachman. 2003. Diagnostic challenges of using CSF assay of tau and beta-amyloid(42) in atypical degenerative dementias of the Alzheimer type. Arch. Clin. Neuropsychol. 18:893– 903.
- Paterson, R. W., L. T. Takada, and M. D. Geschwind. 2012. Diagnosis and treatment of rapidly progressive dementias. Neurol. Clin. Pract. 2:187–200.

- McKeon, A. 2016. Autoimmune encephalopathies and dementias. Continuum (Minneap Minn) 22(2 Dementia):538–558.
- McKeon, A. 2013. Immunotherapeutics for autoimmune encephalopathies and dementias. Curr. Treat Options Neurol. 15:723–737.
- Geschwind, M. D. 2016. Rapidly progressive dementia. Continuum (Minneap Minn) 22(2 Dementia):510–537.
- Vossel, K. A., K. G. Ranasinghe, A. J. Beagle, D. Mizuiri, S. M. Honma, A. F. Dowling, et al. 2016. Incidence and impact of subclinical epileptiform activity in alzheimer's disease. Ann. Neurol. 80:858–870.
- Palmio, J., J. Suhonen, T. Keranen, J. Hulkkonen, J. Peltola, and T. Pirttila. 2009. Cerebrospinal fluid tau as a marker of neuronal damage after epileptic seizure. Seizure 18:474–477.
- Hampel, H., K. Blennow, L. M. Shaw, Y. C. Hoessler, H. Zetterberg, and J. Q. Trojanowski. 2010. Total and phosphorylated tau protein as biological markers of Alzheimer's disease. Exp. Gerontol. 45:30–40.
- Hirsch, L. J., R. G. Emerson, and T. A. Pedley. 2001. Prolonged "postictal" aphasia: demonstration of persistent ictal activity with intracranial electrodes. Neurology 56:134–136.
- Vossel, K. A., A. J. Beagle, G. D. Rabinovici, H. Shu, S. E. Lee, G. Naasan, et al. 2013. Seizures and epileptiform activity in the early stages of Alzheimer disease. JAMA Neurol. 70:1158–1166.
- Noebels, J. 2011. A perfect storm: converging paths of epilepsy and Alzheimer's dementia intersect in the hippocampal formation. Epilepsia 52(Suppl. 1):39–46.
- Smith, S. J. 2005. EEG in the diagnosis, classification, and management of patients with epilepsy. J. Neurol. Neurosurg. Psychiatry 76(Suppl. 2):ii2–ii7.
- Mendez, M. F., P. Catanzaro, R. C. Doss, R. ARguello, and W. H. Frey 2nd. 1994. Seizures in Alzheimer's disease: clinicopathologic study. J. Geriatr. Psychiatry Neurol. 7:230–233.