

Since January 2020 Elsevier has created a COVID-19 resource centre with free information in English and Mandarin on the novel coronavirus COVID-19. The COVID-19 resource centre is hosted on Elsevier Connect, the company's public news and information website.

Elsevier hereby grants permission to make all its COVID-19-related research that is available on the COVID-19 resource centre - including this research content - immediately available in PubMed Central and other publicly funded repositories, such as the WHO COVID database with rights for unrestricted research re-use and analyses in any form or by any means with acknowledgement of the original source. These permissions are granted for free by Elsevier for as long as the COVID-19 resource centre remains active.

Case Report

Hemorrhagic stroke in setting of severe COVID-19 infection requiring Extracorporeal Membrane Oxygenation (ECMO)

Muhammad J. Zahid, DO,* Anam Baig, DO,† Nestor Galvez-Jimenez, MD, MSc, MHSA, FACP, Chairman,‡ and Nydia Martinez, MD, Associate Staff§

hemorrhage on heparin

© 2020 Elsevier Inc. All rights reserved.

Introduction

To date, stroke is reported to be one of the most common neurological complications of COVID-19 infection. Proposed mechanisms of cerebrovascular events include a pro-inflammatory state, endothelial dysfunction, and thrombosis in micro- and macro-vasculature.^{1,2} Patients with COVID-19 infection may develop severe acute respiratory distress syndrome (ARDS) and require ECMO support as a life-saving measure, which is accompanied with risk of bleeding namely due to use of anticoagulation.

Received May 17, 2020; accepted May 31, 2020. Corresponding author. E-mail: zahidm@ccf.org. 1052-3057/\$ - see front matter © 2020 Elsevier Inc. All rights reserved. https://doi.org/10.1016/j.jstrokecerebrovasdis.2020.105016 Here, we present a case of hemorrhagic stroke in a patient with severe ARDS related to COVID-19 requiring ECMO.

Case Presentation

38-year-old, previously healthy man was admitted to our hospital with fever, cough, and shortness of breath. He tested positive for both parainfluenza-2 and COVID-19. CT chest showed bilateral diffuse reticulonodular infiltrates. Patient's respiratory status worsened requiring mechanical ventilation and eventually ECMO support with continuous heparin infusion.

Other forms of therapy included course of Hydroxychloroquine, Azithromycin, and a dose of Tocilizumab. Patient became encephalopathic and a brain CT demonstrated a 2.6 cm left sub-insular parenchymal hemorrhage (Fig 1). Brain CT angiography showed no vascular abnormalities. Neurological examination revealed mild right facial weakness and dysarthria. Continuous EEG monitoring showed generalized slowing without EEG seizures. Follow up brain CT demonstrated resolution of hemorrhage. Overall, patient showed significant clinical improvement.

Objective: To highlight the increased risk of hemorrhagic stroke secondary to postulated COVID-19 mediated vasculopathy with concomitant ECMO related bleeding complications. *Background:* COVID-19 has shown to be a systemic illness, not localized to the respiratory tract and lung parenchyma. Stroke is a common neurological complication. In particular, critically ill patients on ECMO are likely at higher risk of developing hemorrhagic stroke. *Case Presentation:* 38-year-old man presented with fever, cough, and shortness of breath. Due to severe respiratory failure, he required ECMO support. Subsequently, he was found to have left temporal intraparenchymal hemorrhage. Overall, his clinical course improved, and he was discharged with minimal neurological deficits. *Conclusion:* Although intracranial hemorrhage is a known complication of ECMO, patients with COVID-19 infection may be at a higher risk of cerebrovascular complications due to vasculopathy. **Keywords:** COVID-19—hemorrhagic stroke—ECMO complications—intracranial

From the *PGY-2, Neurology, Cleveland Clinic Florida, Department of Neurology, 2950 Cleveland Clinic Blvd., Weston, FL 33331; †PGY-4, Neurology Cleveland Clinic Florida; ‡Department of Neurology Cleveland Clinic Florida; and §Department of Pulmonary and Critical Care Medicine Cleveland Clinic Florida.

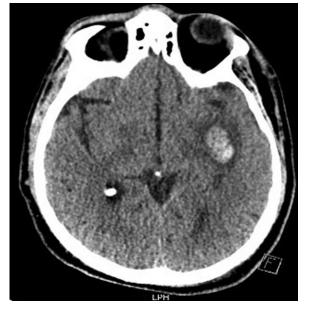

Figure 1. Brain CT without contrast demonstrating left sub-insular intraparenchymal hemorrhage with surrounding vasogenic edema.

Discussion

Intraparenchymal hemorrhages have been reported with ECMO. Postulated mechanisms include disruption in hemostasis likely potentiated by concomitant anticoagulation during ECMO, a pro-inflammatory state, which in this case can also be attributed to COVID-19, and hemodynamic dysfunction with loss of cerebral perfusion autoregulation.³

Thus, there may be dual pathogenesis resulting in hemorrhage: 1) COVID-19 related vasculopathy with endothelial damage of small vessels perhaps making them more susceptible to rupture. 2) ECMO related bleeding risks as mentioned above.

We aim to shed light on hemorrhagic stroke as one of the major neurological complications of COVID-19 infection in patients on ECMO. In these patients, a low threshold should be maintained to evaluate for intracranial hemorrhage.

References

- Varga Z, Flammer AJ, Steiger P, et al. Endothelial cell infection and endotheliitis in COVID-19. Lancet (London, England) 2020;395(10234):1417-1418 https://doi.org/ 10.1016/S0140-6736(20)30937-5.
- Avula A, Nalleballe K, Narula N, et al. COVID-19 presenting as stroke. Brain, behavior, and immunity 2020. S0889-1591(20)30685-1. Advance online publication https://doi. org/10.1016/j.bbi.2020.04.077.
- Fletcher-Sandersjöö A, Thelin EP, Bartek J, et al. Incidence, Outcome, and Predictors of Intracranial Hemorrhage in Adult Patients on Extracorporeal Membrane Oxygenation: A Systematic and Narrative Review. Frontiers in neurology 2018;9:548 https://doi.org/10.3389/fneur.2018.00548.