BOOST YOUR LEARNING WITH QUIZ

Clin Endosc 2023;56:132-134 https://doi.org/10.5946/ce.2022.298 pISSN: 2234-2400 • eISSN: 2234-2443

Open Access



A rapidly growing round mass in the gallbladder

Hong Ja Kim¹, Tae Hoon Lee²

¹Division of Gastroenterology, Department of Internal Medicine, Dankook University College of Medicine, Cheonan; ²Division of Gastroenterology and Hepatology, Department of Internal Medicine, Soonchunhyang University Cheonan Hospital, Soonchunhyang University School of Medicine, Cheonan, Korea

Quiz

A 72-year-old man was admitted for an abnormal gallbladder lesion on follow-up abdominal computed tomography (CT). He had a surgical history of hemicolectomy for sigmoid colon cancer two years ago. A physical examination of the abdomen showed a flat and non-tender abdomen. Blood chemistry and tumor marker tests, including CA19-9 results, were all within normal ranges.

Abdominal CT during the follow-up period after surgery showed minimal ovoid-shaped gallbladder wall thickening in the fundus lesion, suggesting fundal adenomyomatosis (Fig. 1A). Therefore, a follow-up CT was performed six months later for gallbladder lesions, which revealed an increased cystic mass lesion on the fundus of the gallbladder (Fig. 1B). Endoscopic ultrasonography (EUS) later revealed an approximately 2×1 cm elliptical wall thickening on the fundus (Fig. 2). The mucosal and serosal layers were well-preserved, and multiple internal hyperechogenic spots and hypoechoic lesions were mixed within a round, mass-like lesion. Moreover, no bile duct dilatation or lymph node enlargement was observed around the bile duct. What is the most likely diagnosis?

Received: October 23, 2022 Revised: December 6, 2022 Accepted: December 6, 2022

Correspondence: Tae Hoon Lee

Division of Gastroenterology and Hepatology, Department of Internal Medicine, Soonchunhyang University Cheonan Hospital, Soonchunhyang University School of Medicine, 31 Suncheonhyang 6-gil, Dongnam-gu, Cheonan 31151, Korea

E-mail: thlee9@schmc.ac.kr

Answer

The patient underwent laparoscopic cholecystectomy because

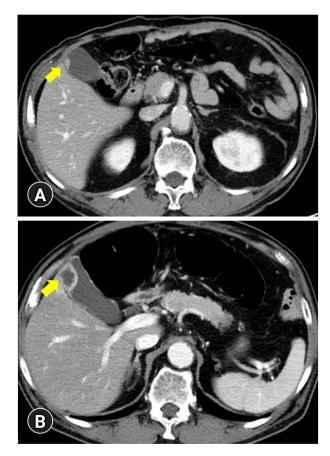

Fig. 1. Abdomen computed tomography (CT) findings. (A) Enhanced CT showed focal enhancement and wall thickening on the fundus (yellow arrow) of the gallbladder without disruption of the wall layer. (B) A follow-up CT showed similar findings, but with enlarged enhancing wall thickening and a hypodense lesion on the gallbladder fundus (yellow arrow). Direct liver invasion or wall disruption of the gallbladder was not definitive.

[©] This is an Open Access article distributed under the terms of the Creative Commons Attribution Non-Commercial License (http://creativecommons.org/licenses/by-nc/4.0/) which permits unrestricted non-commercial use, distribution, and reproduction in any medium, provided the original work is properly cited.

of a rapidly growing mass-like lesion, which made it difficult to rule out malignancy. Abdominal CT and EUS cannot differentiate between adenomyomatosis and adenoma. In addition, the role of magnetic resonance imaging (MRI) is limited in making a definite diagnosis compared with CT and EUS. Therefore, we decided to perform surgery instead of further follow-up or evaluation, such as an MRI. Histopathological examination of the resected gallbladder showed a Rokitansky-Aschoff sinus

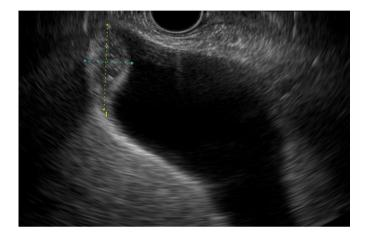

Fig. 2. Endoscopic ultrasound image shows about 2×1 cm sized elliptical wall thickening without disruption of the wall layer. Internal echogenicity was mixed with diffuse hyperechoic spots and hypoechoic lesions.

in the lower power field (\times 10, Fig. 3A) and foamy histiocytes, lymphocytes, and multinucleated giant cells (\times 100, Fig. 3B), suggesting xanthogranulomatous cholecystitis.

In the present case, a rapidly growing mass in the gallbladder was finally diagnosed as xanthogranulomatous cholecystitis, which is a rare benign inflammatory disease of the gallbladder. However, it may be misdiagnosed as carcinoma of the gallbladder on imaging.¹⁻³ Usually, imaging features of xanthogranulomatous cholecystitis and carcinoma of the gallbladder are similar and difficult to differentiate, and sometimes both conditions can co-exist. Therefore, cholecystectomy is the only definitive treatment for suspected xanthogranulomatous cholecystitis.

Xanthogranulomatous cholecystitis is characterized by a focal or diffuse destructive inflammatory process, with the accumulation of lipid-laden macrophages, fibrous tissue, and acute and chronic inflammatory cells microscopically.¹ The pathogenesis of xanthogranulomatous cholecystitis may be related to extravasation of bile into the gallbladder wall from rupture of Rokitansky-Aschoff sinuses or by mucosal ulceration. This event induces an inflammatory reaction in the interstitial tissue, whereby fibroblasts and macrophages phagocytose the biliary lipids in bile, such as cholesterol and phospholipids, leading to the formation of xanthoma cells.^{1,4,5} Lipid-laden macrophages are of two morphological types: rounded foamy macrophages and spindle-shaped cells with more granular cytoplasm and elongated nuclei. Other findings include the presence of choles-

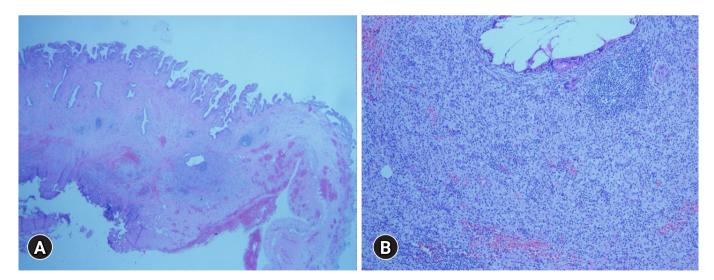

Fig. 3. Pathologic features of the resected specimen. (A) A Low-power field (hematoxylin and eosin stain, $\times 10$) showed Rokitansky-Aschoff sinuses resulting from hyperplasia and herniation of epithelial cells through the fibromuscular layer of the gallbladder wall. (B) A high-power field (hematoxylin and eosin stain, $\times 100$) revealed abundant infiltration of foamy histiocytes, lymphocytes, and multinucleated giant cells.

CLINICAL ENDOSCOPY

terol clefts, lipid droplets, hemosiderin deposits, and extravasated bile.¹ These pathologic characteristics may result in mixed hyperechoic and hypoechoic echotextures on EUS.⁶

In this case, focal small wall thickening of the gallbladder was initially suspected as fundal-type adenomyomatosis. However, a CT scan performed for colon cancer surveillance and follow-up imaging revealed a rapidly growing mass. Despite EUS findings, cholecystectomy was performed because it was difficult to exclude malignancy. Finally, the rapidly growing gallbladder fundus lesion was diagnosed as xanthogranulomatous cholecystitis.

Conflicts of Interest

Tae Hoon Lee is currently serving as a section editor of Clinical Endoscopy; however, he had not involved in the peer reviewer selection, evaluation, or decision process of this article. The authors have no potential conflicts of interest.

Funding

None.

Author Contributions

Conceptualization: THL, HJK; Data curation and Investigation: HJK; Writing-original draft: THL; Writing-review & editing: HJK, THL.

ORCID

Hong Ja Kim	https://orcid
Tae Hoon Lee	https://orcid

d.org/0000-0003-1781-4126 d.org/0000-0002-3545-9183

REFERENCES

- 1. Goodman ZD, Ishak KG. Xanthogranulomatous cholecystitis. Am J Surg Pathol 1981;5:653-659.
- 2. Hanada K, Nakata H, Nakayama T, et al. Radiologic findings in xanthogranulomatous cholecystitis. AJR Am J Roentgenol 1987;148:727-730.
- 3. Agarwal AK, Kalayarasan R, Javed A, et al. Mass-forming xanthogranulomatous cholecystitis masquerading as gallbladder cancer. J Gastrointest Surg 2013;17:1257-1264.
- 4. Makimoto S, Takami T, Hatano K, et al. Xanthogranulomatous cholecystitis: a review of 31 patients. Surg Endosc 2021;35:3874-3880.
- 5. Shuto R, Kiyosue H, Komatsu E, et al. CT and MR imaging findings of xanthogranulomatous cholecystitis: correlation with pathologic findings. Eur Radiol 2004;14:440-446.
- 6. Tanaka K, Katanuma A, Hayashi T, et al. Role of endoscopic ultrasound for gallbladder disease. J Med Ultrason 2021;48:187-198.