

Expert Endocrine Consult

## Diagnosis of Male Central Hypogonadism During Childhood

Romina P. Grinspon,<sup>1</sup> Sebastián Castro,<sup>1</sup> Franco G. Brunello,<sup>1,2</sup>  
Gabriela Sansó,<sup>1,3</sup> María Gabriela Ropelato,<sup>1,3</sup> and Rodolfo A. Rey<sup>1,3,4</sup>

<sup>1</sup>Centro de Investigaciones Endocrinológicas “Dr. César Bergadá” (CEDIE), CONICET – FEI – División de Endocrinología, Hospital de Niños Ricardo Gutiérrez, C1425EFD Buenos Aires, Argentina; <sup>2</sup>Departamento de Química Biológica, Instituto de Química Biológica de la Facultad de Ciencias Exactas y Naturales (IQUIBICEN) CONICET, Ciudad Universitaria, C1428EGA Buenos Aires, Argentina; <sup>3</sup>Unidad de Medicina Traslacional, Hospital de Niños Ricardo Gutiérrez, C1425EFD Buenos Aires, Argentina; and <sup>4</sup>Universidad de Buenos Aires, Facultad de Medicina, Departamento de Histología, Embriología, Biología Celular y Genética, C1121ABG Buenos Aires, Argentina

**ORCID numbers:** 0000-0002-6291-1518 (R. P. Grinspon); 0000-0002-8073-2046 (S. Castro); 0000-0003-0040-1210 (M. Gabriela Ropelato); 0000-0002-1100-3843 (R. A. Rey).

**Abbreviations:** ACMG: American College of Medical Genetics and Genomics; AMH: anti-Müllerian hormone; CSA, Catalytic Site Atlas; FGFR1, fibroblast growth factor receptor 1; FSH, follicle-stimulating hormone; GnRH, gonadotropin-releasing hormone; hCG, human chorionic gonadotropin; INSL3, insulin-like factor 3; LH, luteinizing hormone; MAF, minor allele frequency; NGS, next-generation sequencing; SNV, single-nucleotide variant; TSH, thyrotropin.

Received: 26 July 2021; Editorial Decision: 25 August 2021; First Published Online: 2 September 2021; Corrected and Typeset: 27 September 2021.

### Abstract

The diagnosis of male central (or hypogonadotropic) hypogonadism, typically based on low luteinizing hormone (LH) and testosterone levels, is challenging during childhood since both hormones are physiologically low from the sixth month until the onset of puberty. Conversely, follicle-stimulating hormone (FSH) and anti-Müllerian hormone (AMH), which show higher circulating levels during infancy and childhood, are not used as biomarkers for the condition. We report the case of a 7-year-old boy with a history of bilateral cryptorchidism who showed repeatedly low FSH and AMH serum levels during prepuberty. Unfortunately, the diagnosis could not be ascertained until he presented with delayed puberty at the age of 14 years. A gonadotropin-releasing hormone (GnRH) test showed impaired LH and FSH response. By then, his growth and bone mineralization were partially impaired. Gene panel sequencing identified a variant in exon 15 of *FGFR1*, affecting the tyrosine kinase domain of the receptor, involved in GnRH neuron migration and olfactory bulb morphogenesis. Testosterone replacement was started, which resulted in the development of secondary sexual characteristics and partial improvement of bone mineral density. This case illustrates the difficulty in making the diagnosis of central hypogonadism in boys during childhood based on classical criteria, and how serum FSH and AMH assessment may be helpful if it is suspected before the age of

puberty, and confirm it using next-generation sequencing. The possibility of making an early diagnosis of central hypogonadism may be useful for a timely start of hormone replacement therapy, and to avoid delays that could affect growth and bone health as well as psychosocial adjustment.

**Key Words:** Cryptorchidism, constitutional delay of puberty, Kallmann syndrome, micro-orchidism, micropenis, hormone replacement therapy

The hypothalamic–pituitary–testicular axis is of utmost importance for many developmental and maturational processes in the male. The testis has 2 morphologically and functionally distinct compartments: the seminiferous tubules and the interstitial tissue. In the seminiferous tubules reside the germ cells, which give rise to sperm in the adolescent and adult, supported by the somatic Sertoli cells, responsible for the production of the peptide hormones inhibin B and anti-Müllerian hormone (AMH, also known as Müllerian inhibiting substance or MIS). In the interstitial tissue, Leydig cells are responsible for the secretion of the male sex steroid testosterone and the peptide insulin-like factor 3 (INSL3). While Leydig cell function is mainly regulated by pituitary luteinizing hormone (LH), and also placental human chorionic gonadotropin (hCG) in the fetus [1], Sertoli cells depend on pituitary follicle-stimulating hormone (FSH) for proliferation [2] and on the paracrine action of testosterone for maturation [3]. LH and FSH secretion by the pituitary gonadotropes is, in turn, regulated by gonadotropin-releasing hormone (GnRH) produced in the hypothalamus. Testosterone and inhibin B exert a negative feedback on LH and FSH secretion, respectively.

Male hypogonadism is characterized by a decreased function of the testes, associated with reduced production of testicular hormones, including androgens, INSL3, AMH, and/or inhibin B, and/or impaired sperm output [4, 5]. Male hypogonadism is classified as primary (or hypergonadotropic), when the testis is primarily affected, and central (secondary or hypogonadotropic), when it results from an impaired GnRH or gonadotropin secretion. More rarely, both the hypothalamic–gonadotrope axis and the testes may be concomitantly affected, and this results in a combined or dual hypogonadism [4–6]. The diagnosis of male hypogonadism has classically relied on testosterone assessment. While this is adequate in the adult and in 2 periods of development, namely neonatal activation and puberty, the assessment of circulating levels of testosterone or gonadotropins may be uninformative during childhood [7–10]. Indeed, the LH–Leydig cell axis is physiologically quiescent from the sixth month of postnatal life until the onset of puberty, which makes central (“hypogonadotropic”) hypogonadism challenging to diagnose during childhood. Conversely, Sertoli cell hormones show high circulating

levels during the whole prepubertal period and may represent useful biomarkers for an early identification of central hypogonadism.

## Case Report

### Clinical and Laboratory Data

A 7-year-old boy was referred to the Division of Endocrinology of Ricardo Gutiérrez Children’s Hospital, a tertiary pediatric Hospital in Buenos Aires, for endocrine assessment after bilateral orchidopexy. He was born at term by cesarean section due to breech presentation. His birth weight (2780 g) and length (48 cm) were adequate for gestational age. He was the first child of healthy, nonconsanguineous parents of Argentine origin, both with no remarkable medical history. Adjusted mid-parental height was 166.2 cm (25th centile for Argentine male population), and maternal menarche occurred at 12 years, adequate for Argentine girls [11]. The proband had a normal, uneventful medical history, except for bilateral cryptorchidism operated at 5 and 6 years of age (1 testis at a time) in the small city where he lived, 250 km away from Buenos Aires. On the initial physical examination, his height was 127 cm (75th centile for age) and his weight was 33.7 kg (90th centile) (Fig. 1), his genital stage was G1 according to Marshall and Tanner [12]. The right testis was high scrotal, of small size (<1 mL), and the left testis was not palpable; the scrotum was hypoplastic. The penis was of normal size for age. The remainder of the examination was normal. Gonadotropins and testicular hormones were measured in serum to assess the hypothalamic–pituitary–testicular axis: LH, FSH, and testosterone were uninformative (Table 1 and Fig. 2), while AMH was extremely low compared with the normal range for age [13], suggesting an impaired Sertoli cell hormone output. Karyotype was normal: 46,XY in 20 metaphases. Testicular ultrasonography identified both testes in low inguinal position; the length of the right and left testes was 15 mm and 13 mm respectively, slightly smaller than the mean for age (ie,  $17 \pm 3$  mm) [14]. The patient grew along the 75th centile for height and 97th centile for weight (Fig. 1), with nothing else to highlight in his medical history.

At 12 years 2 months, physical examination showed Tanner stage G1 and PH3. Testicular ultrasonography showed prepubertal size (right testis 18 × 5 mm; left testis 15 × 5 mm). In the following 2 laboratory assessments, LH

and testosterone were uninformative, while FSH and AMH were low for age and Tanner stage G1 (Table 1 and Fig. 2). No changes in the genital examination were noticed at 13 years 10 months of age, with a bone age of 14 years. Penile length was 4 cm, within the normal range for the Argentine population [15]. Growth velocity was prepubertal, which resulted in a decline in height centile (Fig. 1). School performance was adequate and relationship with his peers was not affected. His nutrition habits suggested a moderately hypercaloric diet. Routine laboratory analyses showed normal blood cell counts, hemoglobin concentration, and liver and renal functions, with a moderate elevation of triglycerides (252 mg/dL). Thyrotropin (TSH), free thyroxine, prolactin, and cortisol serum levels were normal. Bone mineral density of the lumbar spine was 0.735 g/cm<sup>3</sup>, with a z-score at -1.7 for age, compared with the Argentine reference (16).

Central hypogonadism was suspected, and a GnRH infusion test showed an impaired response in both LH and FSH (Table 2) compared with validated cutoffs [17], confirming the diagnosis. Testosterone replacement was started with intramuscular testosterone enanthate 50 mg every 28 days, with progressive increases up to 250 mg every 28 days

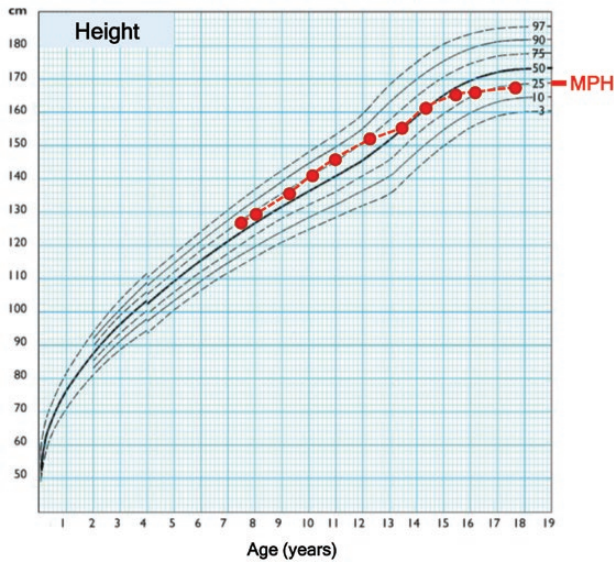

Figure 1. Growth chart of the patient, according to Argentine standards.

Table 1. Serum levels of gonadotropins, testosterone, and AMH in the reported case at different ages

	7 yr 8 mo.	Ref. 2-8 yr G1	12 yr 2 mo.	13 yr 1 mo.	Ref. ≥9 yr G1
		Mean (range) <sup>a</sup>			Mean (range) <sup>a</sup>
LH (IU/L)	0.16	0.10 (0.10-0.18)	<0.10	<0.10	0.10 (0.10-2.78)
FSH (IU/L)	0.66	0.75 (0.24-1.70)	0.39	0.26	1.70 (0.58-2.54)
Testosterone (nmol/L)	<0.34	<0.34 (<0.34-0.34)	0.81	<0.34	0.34 (<0.34-3.74)
(ng/dL)	<10	<10 (<10-10)	24	<10	10 (<10-108)
AMH (pmol/L)	108	684 (236-1831)	66	136	713 (257-1371)
(ng/mL)	15.1	95.8 (33.1-256.4)	9.2	19.0	99.9 (36.0-192.0)

<sup>a</sup>References for normal means and ranges for Tanner stage G1 are from Grinspon et al. [13]

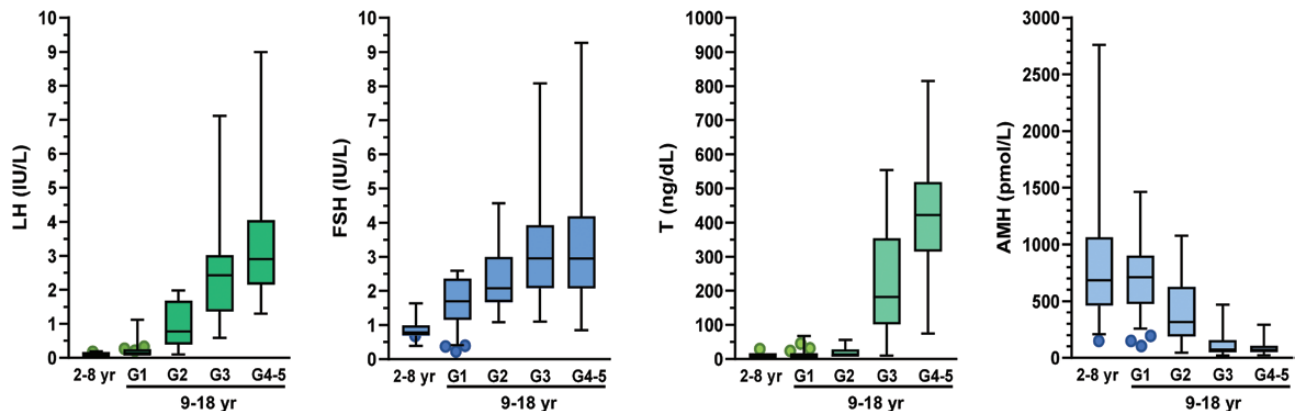

Figure 2. Serum levels of LH, FSH, testosterone (T), and anti-Müllerian hormone (AMH) in the reported case (dots) at the age of 7 years and ≥9 years and Tanner stage G1. Bars and whiskers represent the median, interquartile range and 3rd and 97th centiles in the normal population, as previously reported [13].

**Table 2.** Result of the GnRH test<sup>a</sup> in the reported case at the age of 14 years

	Basal	15 min	30 min	45 min	60 min	120 min	Reference cut-off <sup>b</sup>
LH (IU/L)	<0.10	1.54	1.60	1.47	1.27	1.04	≥5.80
FSH (IU/L)	0.34	1.94	2.32	2.51	2.72	3.01	≥4.60

<sup>a</sup>GnRH 100 µg, infused intravenously at 0.83 µg/min for 120 minutes [17].

<sup>b</sup>Reference levels for normal response in prepubertal boys, Tanner stage G1, aged 9-14 years [17].

2 years later. Olfaction was referred to as normal by the patient, but a magnetic resonance imaging scan showed reduced olfactory sulci and bulbs, with normal pituitary and central nervous system features. A validated test to assess olfaction could not be performed. Abdominal ultrasonography was normal. A repeated scan of the lumbar spine at 16 years 3 months of age, 2 years after start of testosterone treatment, showed a bone mineral density of 0.759 g/cm<sup>3</sup>, z-score -1.9. In his last visit at 17 years 8 months, the patient's height was 165 cm (25th centile), having reached an adult height coincident with mid-parental height, and his weight was 78.5 kg (90th centile). He had genitalia of adult aspect (Tanner stages G5 and PH5), with testicular volume of 2 mL and penile length of 10 cm. With the diagnosis of congenital central hypogonadism, he continued on testosterone enanthate treatment at 250 mg intramuscularly every 28 days.

### Genomic and Protein Structure Analyses

To search for gene variants responsible for the diagnosis, targeted next-generation sequencing (NGS) of the patient's genomic DNA obtained from peripheral blood cells was performed at the Translational Medicine Unit of Buenos Aires Children's Hospital, using the TruSight One@ sequencing panel (Illumina), which provides coverage of 4813 genes, with >99% of the bases of the target regions with ≥10× coverage and ≥20 sequencing quality (QUAL) score. The initial analysis identified 25595 variants in 4506 genes. After filtering for candidate variants with minor allele frequency (MAF) <1% in gnomAD and 1000 Genomes, further analysis of single nucleotide variants (SNVs) and indels, using a read depth ≥10×, a Phred quality score ≥20, and GQ score ≥60 among the 41 candidate genes for hypogonadotropic hypogonadism available in the TrueSight One@ sequencing panel (Illumina), detected 1 variant in exon 15 of *FGFR1* (Fig. 3A). The variant was NM\_001174067.1 (*FGFR1*): c.1955A>C, p.His652Pro. Sanger sequencing confirmed the existence of the variant in heterozygosis (Fig. 3B). The variant was not reported in any of the consulted databases, and an alternative variant in the same position (Hys652Arg, named Hys621Arg according to GenBank NM\_023110 sequence numbering used by the authors [18]) has been classified as pathogenic

in a patient with Kallmann syndrome (hypogonadotropic hypogonadism associated with hyposmia/anosmia, OMIM # 147950).

The bioinformatic analysis of the His652Pro variant revealed relevant issues related to its potential role for protein function. Analysis of the Hidden Markov Model (HMM) domain logo [19], retrieved from the Pfam 34.0 database (<http://pfam.xfam.org/>), shows that His652 is a highly conserved residue belonging to the protein tyrosine and serine/threonine kinase family (PF07714, Fig. 3C). Likewise, query of the Catalytic Site Atlas (CSA) database (<http://www.ebi.ac.uk/thornton-srv/databases/CSA/>) informed that the residues involved in the catalytic mechanism proposed for the phosphorylation of *FGFR1* substrates are Asp654, Arg658, Asn659, and Asp672. The availability of many crystals spanning this domain allows protein structural analysis, revealing that all 4 residues are in close proximity to His652, forming an active site rich in hydrogen bond interactions, surrounded by the alpha-helix elements of the protein secondary structure. Therefore, even though His652 is not tagged as an active site residue in CSA, it is likely to play a role in the structural integrity of the catalytic site and, thus, its mutation to proline could alter the active site structure in a significant way. Moreover, protein structure stability analysis using FoldX (<http://foldxsuite.crg.eu/>) on a set of 84 crystal chains with >99% sequence identity showed that His to Pro mutation results in a 1.16 ± 1.42 kcal/mol with a median of 1.55 kcal/mol penalty in the protein folding free energy, values which are compatible with a possible destabilization of the protein and its active site, likely leading to an altered phosphorylation of its substrates.

The variant found in our patient was therefore classified as likely pathogenic for central (hypogonadotropic) hypogonadism according to the American College of Medical Genetics and Genomics criteria, since it met the requirement of ≥3 moderate (PM1-PM6) criteria [20]. Both parents had the normal sequence, indicating that the variant in the patient was de novo.

### Discussion

We report the case of a boy referred at prepubertal age for endocrine assessment due to congenital



## Diagnosis of Central Hypogonadism at Pubertal Age

Pubertal delay in males is defined by the absence of testis enlargement ( $\geq 4$  mL), the clinical milestone of Tanner stage G2 [12], at an age that is 2 SDS later than the population mean, namely 14 years of age [21]. Constitutional delay of puberty, a transient condition characterized by the persistence of the physiological prepubertal status of the hypothalamic–pituitary–testicular axis, is by far the most frequent cause of late pubertal onset in boys [22, 23]. It is, however, a diagnosis of exclusion. Other main etiologies include primary and central hypogonadism. Primary hypogonadism is easily diagnosed because low gonadal hormones are associated with elevated gonadotropins [5]. Central hypogonadism may be congenital or acquired. The latter may be due to lesions of the central nervous system or to general chronic conditions, which can be ruled out with the general clinical assessment [24]. Conversely, the differential diagnosis between constitutional delay of puberty and congenital central hypogonadism is challenging in the case of males with a prepubertal appearance after the age  $\geq 12$  years [5, 21, 23, 25].

Circulating levels of LH and testosterone physiologically remain at prepubertal levels until Tanner stages 2 or 3 [13] and, therefore, are not useful for an early diagnosis in males with no anatomic signs of pubertal development at the expected age. Several diagnostic tests based on the stimulation of gonadotropin release have been proposed, but none is universally accepted [26]. The use of genomic analyses applying high throughput technologies has increased the diagnostic efficiency in patients with suspected congenital central hypogonadism [27, 28]. Our patient carries a single nucleotide variant at position 1935 of the gene encoding the fibroblast growth factor (FGF) receptor 1. The variant results in a change from histidine to proline at position 621 of the protein, where resides the tyrosine kinase domain of the receptor, susceptible to autophosphorylation. This variant is novel, yet a histidine–arginine variant reported at the same position proved to be causative of Kallmann syndrome, in other words central hypogonadism associated with hyposmia [18, 29]. In fact, the FGF signaling pathway is clearly involved in GnRH neuron migration and olfactory bulb morphogenesis during early fetal life [30], and loss-of-function mutations in *FGFR1* cause autosomal dominant Kallmann syndrome [31].

## Diagnosis of Central Hypogonadism in Prepubertal Patients: Difficulties and Potential Benefits

The term “hypogonadotropic” hypogonadism and its initial conceptual definition for the male, as low testosterone

with normal to low LH, were coined for the adult patient [5, 6]. As mentioned, except for the first 3 to 6 months of postnatal life, childhood is characterized by extremely low to undetectable circulating levels of LH and testosterone. This explains why, when the window of opportunity for clinically identifying central hypogonadism in the infant is missed [32], the diagnosis is usually delayed until the age of puberty when the typical features of pubertal delay call the attention of the patient, his family and/or the pediatrician [21, 25].

For many boys with constitutional delay of puberty, reassurance and watchful waiting are sufficient. However, delayed pubertal onset may cause significant psychosocial burden and the impact of its persistence into adulthood raises concern [33]. The delay in the action of sexual steroids on the skeleton may also negatively affect the pubertal growth spurt and the achievement of an adequate bone mass, and some patients may benefit from an early diagnosis that could drive medical intervention aiming to induce a development similar to that of their peers [21, 25, 34].

It is obvious that early intervention is only possible if the patient comes to the attention of the pediatric endocrinologist before pubertal delay is suspected, before 13–14 years of age. This is not unusual in boys with cryptorchidism or micropenis [35]. However, in many cases the patient is referred to the specialist after the age of 6 months, when the pituitary–Leydig cell axis is normally quiescent. Our patient was referred at the age of 7. As expected, basal levels of serum LH and testosterone were uninformative. However, the biomarkers of the pituitary–Sertoli cell axis indicated an impaired function. FSH has been frequently neglected in the assessment of testicular function when central hypogonadism is suspected, with LH levels being the most frequently used endpoint. In our patient, FSH was repeatedly below the normal range for age and Tanner stage 1 between 7 and 12 years of age. FSH actions with major physiological and clinical relevance on Sertoli cells include cell proliferation and secretion of AMH and inhibin B [36]. Persistently low FSH might underlie the small testicular volume in this patient, since the size of the testis depends mainly on the mass of Sertoli cells before puberty [37]. Similarly, AMH production is under FSH regulation during infancy and childhood [38, 39], and low AMH has been reported in untreated neonates with central hypogonadism [35, 40–43], with an increase after FSH administration [40, 42, 43]. Our patient had persistently low AMH between 7 and 12 years of age, while being at Tanner 1 stage. Unfortunately, we could not measure inhibin B levels, another potentially useful marker [35, 40–43], and INSL3, whose probably low production could underlie the lack of testis descent, together with testosterone deficiency [1, 44]. Nonetheless, the combined use of FSH and AMH

as serum biomarkers clearly pointed to the diagnosis of central hypogonadism at an age where this diagnosis is usually overlooked.

Central hypogonadism with otherwise normal pituitary function has classically been classified as anosmic/hyposmic (Kallmann syndrome) or normosmic. In patients with Kallmann syndrome, variants in genes involved in GnRH neuron specification and migration, which also regulate the olfactory tract development in early fetal life, are causative of Kallmann syndrome [23, 30]. Congenital normosmic central hypogonadism is most frequently associated with variants in genes involved in GnRH synthesis and secretion [25]. Although our patient did not refer with anosmia, the magnetic resonance imaging scan showed reduced olfactory sulci and bulbs. Hyposmia is not always easy to ascertain [45], and this is particularly true for pediatric patients, owing to the lack of validated olfactory tests for young children.

Congenital central (or hypogonadotropic) hypogonadism is a diagnosis difficult to establish during childhood, despite its suspicion in males with a history of micropenis, cryptorchidism, and/or micro-orchidism, based on LH and testosterone determinations, classically used in adults. The assessment of FSH and Sertoli cell biomarkers, such as serum AMH and inhibin B, may be very useful to drive the diagnosis and the search for its genetic etiology. The advent of NGS coupled to bioinformatic analysis has added a powerful tool for the ascertainment of the diagnosis in an increasing number of cases. The availability of an accurate diagnosis of central hypogonadism that will need hormone replacement treatment may be useful for a timely decision to start therapy, thus avoiding unnecessary delays that could undermine the adolescent's psychosocial state and bone health.

## Acknowledgments

We thank María Gabriela Ballerini, Patricia Bedecarrás, Mónica Campos, Silvina Gonzalez, and Ana María Montese for hormone measurements, Lucía González and Cintia Meneses for performing the GnRH tests, and María Esnaola Azcoiti, Ariel Berenstein, Agustín Izquierdo, Marcelo Martí, and Paula Scaglia for help with NGS, protein analysis and bioinformatics.

**Financial Support:** This research was funded by Fondo Argentino Sectorial (FONARSEC, Argentina), grant numbers FS-PBIT 12/2013 and FS BIO 05/2017; and Fondo para la Investigación Científica y Tecnológica (FONCYT, Argentina), grant numbers PIDC 32/2017 and PICT 2972/2018. S.C. and F.G.B. are recipient of doctoral fellowships from Consejo Nacional de Investigaciones Científicas y Técnicas (CONICET, Argentina).

## Additional Information

**Correspondence:** Romina P. Grinspon, MD, PhD, Centro de Investigaciones Endocrinológicas “Dr. César Bergadá” (CEDIE), CONICET – FEI – División de Endocrinología, Hospital de Niños

Ricardo Gutiérrez, Gallo 1330, C1425EFD Buenos Aires, Argentina. Email: [rgrinspon@cedie.org.ar](mailto:rgrinspon@cedie.org.ar); or Rodolfo A. Rey, MD, PhD, Centro de Investigaciones Endocrinológicas “Dr. César Bergadá” (CEDIE), CONICET – FEI – División de Endocrinología, Hospital de Niños Ricardo Gutiérrez, Gallo 1330, C1425EFD Buenos Aires, Argentina. Email: [rodolforey@cedie.org.ar](mailto:rodolforey@cedie.org.ar).

**Disclosures:** RPG reports lecture honoraria from Novo Nordisk and Raffo, and travel grants from Merck, Novo Nordisk, Pfizer, and Sandoz. RPG and RAR have received honoraria from CONICET (Argentina) for technology services using the AMH ELISA until 2020. RAR received royalties derived from an agreement between INSERM (France) and Beckman-Coulter-ImmunoTech until 2020, for the development of an AMH ELISA kit, as well as lecture honoraria from Novo Nordisk and Sandoz, and travel grants from Biosidus, Merck, Novo Nordisk, Pfizer and Sandoz.

**Data Availability:** Data sharing is not applicable to this article as no datasets were generated or analyzed during the current study.

## References

- Mäkelä JA, Koskenniemi JJ, Virtanen HE, Toppari J. Testis development. *Endocr Rev.* 2019;**40**(4):857-905.
- Meroni SB, Galardo MN, Rindone G, Gorga A, Riera ME, Cigorraga SB. Molecular mechanisms and signaling pathways involved in Sertoli cell proliferation. *Front Endocrinol (Lausanne).* 2019;**10**:224.
- Rey RA. The role of androgen signaling in male sexual development at puberty. *Endocrinology.* 2021; **162**(2):bqaa215.
- Rey RA, Grinspon RP, Gottlieb S, et al. Male hypogonadism: an extended classification based on a developmental, endocrine physiology-based approach. *Andrology.* 2013;**1**(1):3-16.
- Salonia A, Rastrelli G, Hackett G, et al. Paediatric and adult-onset male hypogonadism. *Nat Rev Dis Primers.* 2019;**5**(1):38.
- Grinspon RP, Freire AV, Rey RA. Hypogonadism in pediatric health: adult medicine concepts fail. *Trends Endocrinol Metab.* 2019;**30**(12):879-890.
- Conte FA, Grumbach MM, Kaplan SL. A diphasic pattern of gonadotropin secretion in patients with the syndrome of gonadal dysgenesis. *J Clin Endocrinol Metab.* 1975;**40**(4):670-674.
- Lustig RH, Conte FA, Kogan BA, Grumbach MM. Ontogeny of gonadotropin secretion in congenital anorchism: sexual dimorphism versus syndrome of gonadal dysgenesis and diagnostic considerations. *J Urol.* 1987;**138**(3):587-591.
- Ropelato MG, Escobar ME, Gottlieb S, Bergadá C. Gonadotropin secretion in prepubertal normal and agonadal children evaluated by ultrasensitive time-resolved immunofluorometric assays. *Horm Res.* 1997;**48**(4):164-172.
- Grinspon RP, Ropelato MG, Bedecarrás P, et al. Gonadotrophin secretion pattern in anorchid boys from birth to pubertal age: pathophysiological aspects and diagnostic usefulness. *Clin Endocrinol (Oxf).* 2012;**76**(5):698-705.
- Orden AB, Vericat A, Apezteguía MC. Age at menarche in urban Argentinian girls: association with biological and socioeconomic factors. *Anthropol Anz.* 2011;**68**(3):309-322.
- Marshall WA, Tanner JM. Variations in the pattern of pubertal changes in boys. *Arch Dis Child.* 1970;**45**(239):13-23.
- Grinspon RP, Bedecarrás P, Ballerini MG, et al; LAREP Group. Early onset of primary hypogonadism revealed by serum anti-Müllerian hormone determination during infancy and childhood in trisomy 21. *Int J Androl.* 2011;**34**(5 Pt 2):e487-e498.

14. Kunde M, Kunze C, Surov A, Ruschke K, Spielmann RP. [Evaluation of testicular volume in 0- to 18-year-old boys by sonography]. *Urologe A*. 2015;**54**(12):1772-1778.
15. Anigstein CR. Longitud y diámetro del pene en niños de 0 a 14 años de edad. *Arch Argent Pediatr*. 2005;**103**(5):401-405.
16. Cassinelli H, Mautalen CA, Bergadá C. Bone mineral density (BMD) evaluation in patients with long-term glucocorticoid therapy: effect of oral calcium and vitamin D. *Pediatr Res*. 1992;**32**:739-739.
17. Grinspon RP, Ropelato MG, Gottlieb S, et al. Basal follicle-stimulating hormone and peak gonadotropin levels after gonadotropin-releasing hormone infusion show high diagnostic accuracy in boys with suspicion of hypogonadotropic hypogonadism. *J Clin Endocrinol Metab*. 2010;**95**(6):2811-2818.
18. Dodé C, Fouveaut C, Mortier G, et al. Novel FGFR1 sequence variants in Kallmann syndrome, and genetic evidence that the FGFR1c isoform is required in olfactory bulb and palate morphogenesis. *Hum Mutat*. 2007;**28**(1):97-98.
19. Schuster-Böckler B, Schultz J, Rahmann S. HMM Logos for visualization of protein families. *BMC Bioinformatics*. 2004;**5**:7.
20. Richards S, Aziz N, Bale S, et al; ACMG Laboratory Quality Assurance Committee. Standards and guidelines for the interpretation of sequence variants: a joint consensus recommendation of the American College of Medical Genetics and Genomics and the Association for Molecular Pathology. *Genet Med*. 2015;**17**(5):405-424.
21. Raivio T, Miettinen PJ. Constitutional delay of puberty versus congenital hypogonadotropic hypogonadism: genetics, management and updates. *Best Pract Res Clin Endocrinol Metab*. 2019;**33**(3):101316.
22. Palmert MR, Dunkel L. Clinical practice. Delayed puberty. *N Engl J Med*. 2012;**366**(5):443-453.
23. Barroso PS, Jorge AAL, Lerario AM, et al. Clinical and genetic characterization of a constitutional delay of growth and puberty cohort. *Neuroendocrinology*. 2020;**110**(11-12):959-966.
24. Grob F, Zacharin M. Puberty in chronic inflammatory conditions. *Curr Opin Endocr Metab Res*. 2020;**14**:29-36.
25. Young J, Xu C, Papadakis GE, et al. Clinical management of congenital hypogonadotropic hypogonadism. *Endocr Rev*. 2019;**40**(2):669-710.
26. Harrington J, Palmert MR. Clinical review: distinguishing constitutional delay of growth and puberty from isolated hypogonadotropic hypogonadism: critical appraisal of available diagnostic tests. *J Clin Endocrinol Metab*. 2012;**97**(9):3056-3067.
27. Butz H, Nyírő G, Kurucz PA, Likó I, Patócs A. Molecular genetic diagnostics of hypogonadotropic hypogonadism: from panel design towards result interpretation in clinical practice. *Hum Genet*. 2021;**140**(1):113-134.
28. Saengkaew T, Howard SR. Next-generation sequencing approach in the diagnosis of delayed puberty. *Curr Opin Endocr Metab Res*. 2020;**14**:59-64.
29. Amato LGL, Montenegro LR, Lerario AM, et al. New genetic findings in a large cohort of congenital hypogonadotropic hypogonadism. *Eur J Endocrinol*. 2019;**181**(2):103-119.
30. Villanueva C, de Roux N. FGFR1 mutations in Kallmann syndrome. *Front Horm Res*. 2010;**39**:51-61.
31. Dodé C, Levilliers J, Dupont JM, et al. Loss-of-function mutations in FGFR1 cause autosomal dominant Kallmann syndrome. *Nat Genet*. 2003;**33**(4):463-465.
32. Grumbach MM. A window of opportunity: the diagnosis of gonadotropin deficiency in the male infant. *J Clin Endocrinol Metab*. 2005;**90**(5):3122-3127.
33. Dwyer AA. Psychosexual effects resulting from delayed, incomplete, or absent puberty. *Curr Opin Endocr Metab Res*. 2020;**14**:15-21.
34. Harrington J, Palmert MR. Distinguishing self-limited delayed puberty from permanent hypogonadotropic hypogonadism: how and why? *J Clin Endocrinol Metab*. 2021;dgab498. doi:10.1210/clinem/dgab498.
35. Braslavsky D, Grinspon RP, Ballerini MG, et al. Hypogonadotropic hypogonadism in infants with congenital hypopituitarism: a challenge to diagnose at an early stage. *Horm Res Paediatr*. 2015;**84**(5):289-297.
36. Grinspon RP, Urrutia M. The importance of follicle-stimulating hormone in the prepubertal and pubertal testis. *Curr Opin Endocr Metab Res*. 2020;**14**:137-144.
37. Rey R. Regulation of spermatogenesis. *Endocr Dev*. 2003;**5**:38-55.
38. Lasala C, Scheingart HF, Arouche N, et al. SOX9 and SF1 are involved in cyclic AMP-mediated upregulation of anti-Müllerian gene expression in the testicular prepubertal Sertoli cell line SMAT1. *Am J Physiol Endocrinol Metab*. 2011;**301**(3):E539-E547.
39. Lukas-Croisier C, Lasala C, Nicaud J, et al. Follicle-stimulating hormone increases testicular Anti-Müllerian hormone (AMH) production through Sertoli cell proliferation and a nonclassical cyclic adenosine 5'-monophosphate-mediated activation of the AMH Gene. *Mol Endocrinol*. 2003;**17**(4):550-561.
40. Bougnères P, François M, Pantalone L, et al. Effects of an early postnatal treatment of hypogonadotropic hypogonadism with a continuous subcutaneous infusion of recombinant follicle-stimulating hormone and luteinizing hormone. *J Clin Endocrinol Metab*. 2008;**93**(6):2202-2205.
41. Sarfati J, Bouvattier C, Bry-Gaillard H, Cartes A, Bouligand J, Young J. Kallmann syndrome with FGFR1 and KAL1 mutations detected during fetal life. *Orphanet J Rare Dis*. 2015;**10**:71.
42. Lambert AS, Bougnères P. Growth and descent of the testes in infants with hypogonadotropic hypogonadism receiving subcutaneous gonadotropin infusion. *Int J Pediatr Endocrinol*. 2016;**2016**:13.
43. Stoupa A, Samara-Boustani D, Flechtner I, et al. Efficacy and safety of continuous subcutaneous infusion of recombinant human gonadotropins for congenital micropenis during early infancy. *Horm Res Paediatr*. 2017;**87**(2):103-110.
44. Klonisch T, Fowler PA, Hombach-Klonisch S. Molecular and genetic regulation of testis descent and external genitalia development. *Dev Biol*. 2004;**270**(1):1-18.
45. Lewkowitz-Shpuntoff HM, Hughes VA, Plummer L, et al. Olfactory phenotypic spectrum in idiopathic hypogonadotropic hypogonadism: pathophysiological and genetic implications. *J Clin Endocrinol Metab*. 2012;**97**(1):E136-E144.