SCIENTIFIC REPORTS

natureresearch

Check for updates

OPEN

Impact of histological diagnosis on the treatment of atypical brainstem lesions

Marcos Dellaretti^{®1,2⊠}, Breno Bezerra Arruda Câmara¹, Pedro Henrique Piauilino Benvindo Ferreira¹, José Batista da Silva Júnior¹ & Rosa Maria Esteves Arantes^{®2}

For atypical brainstem lesions, histological diagnosis can have an impact on treatment, especially in cases where diffuse glioma is not found. Since radiotherapy is the only therapeutic modality that has shown clinical and radiographic improvement in patients with diffuse glioma, the misdiagnosis of diffuse glioma can have drastic consequences, particularly in patients with nontumorous lesions. Thus, the purpose of this study was to evaluate the impact of histological diagnosis on the treatment of atypical brainstem lesions. This was a retrospective study of 31 patients who underwent biopsy of atypical brainstem lesions. The procedures were performed between January 2008 and December 2018 at the Life Center Hospital and Santa Casa de Belo Horizonte, MG, Brazil. A diagnosis was obtained in 26 (83.9%) cases. Three patients presented complications: one presented bleeding with no clinical repercussions and two showed worsening of neurological diagnosis was diffuse glioma in seven cases (22.6%) and not diffuse glioma in 19 cases (61.3%). Thus, the histological diagnosis had an impact on the treatment of 19 patients (treatment impact rate: 61.3%). The histological diagnosis of intrinsic brainstem lesions is a safe, efficient procedure with a high diagnosis rate, and as such, it should be considered in the management of atypical lesions.

The treatment of patients with brainstem lesions, which account for only 1.6% of central nervous system tumors, is complex and controversial, particularly in cases in which surgical resection is not indicated^{1,2}.

The diagnosis of intrinsic brainstem tumors is based on imaging studies and clinical history, particularly in cases of "typical" diffuse pontine lesions, due to the high frequency of diffuse gliomas in such cases³.

The imaging characteristics that are considered typical of diffuse pontine gliomas are as follows: (a) an intrinsic and central tumor involving more than 50% of the axial diameter of the pons; (b) poorly defined margins; (c) T1 hypointensity; (d) T2 hyperintensity; (e) heterogeneous contrast uptake, if any; and (f) the absence of cystic or exophytic components^{4,5}.

Based on these radiographic parameters, a patient presenting with a clinical syndrome that is consistent with typical diffuse glioma is submitted to radiotherapeutic treatment without histological confirmation⁶. In contrast, a patient presenting with an image considered to be "atypical" requires histological confirmation of the diagnosis^{7–9}. For these lesions, the image shows the following characteristics: (a) T2 hyposignal; (b) diffusion restriction; (c) enhanced prominent contrast¹⁰; and (d) lesions outside the limits of the pons¹¹.

The differential diagnosis of these lesions ranges from nontumoral lesions, such as ischemia, demyelinating disease, vascular malformation, abscess, radionecrosis, tuberculoma and granuloma, to benign or malignant tumors, such as epidermoid cysts, metastatic tumors, and lymphoma, among others¹²⁻¹⁸.

Thus, the histological diagnosis of atypical lesions may have an impact on treatment, particularly in cases in which diffuse glioma is not found. Since radiotherapy is the only therapeutic modality that has shown clinical and radiographic improvement in patients with diffuse gliomas, the misdiagnosis of diffuse glioma can have drastic consequences, particularly in patients with nontumorous lesions^{11,19,20}.

¹Department of Neurosurgery, Hospital Santa Casa de Misericórdia de Belo Horizonte, Minas Gerais, Av. Francisco Sales, 1111, Belo Horizonte 30150-221, Brazil. ²Department of General Pathology, Institute of Biological Sciences, Federal University, Minas Gerais, Av. Pres. Antônio Carlos, 6627, Belo Horizonte 31270-901, Brazil. [⊠]email: mdellaretti@mac.com

Characteristic	Sample
Age (mean, years)	29.4
Sex	
Male Female	18 13
Location	
Pons Midbrain Medulla oblongata	20 9 2
Biopsy	
Stereotaxic Craniotomy	30 1
Anesthesia	
Local General	17 14

Table 1. Characteristics.

.....

Location	Histological diagnosis (N)
Midbrain	2 Germinoma 2 B-cell lymphoma 1 Diffuse high-grade glioma 1 Ganglioglioma 1 Toxoplasmosis 1 Inflamatory infiltrate 1 Inconclusive
Pons	5 Pilocytic astrocytoma 3 Diffuse high-grade glioma 2 Diffuse low-grade glioma 2 B-cell lymphoma 1 Ependymoma 1 Metastasis 1 Actinic lesion 1 Abscess 1 Inflammatory infiltrate 3 Inconclusive
Medulla oblongata	1 Diffuse low-grade glioma 1 Inconclusive

Table 2. Location and Histological Diagnosis.

The purpose of this study was to evaluate the impact of histological diagnosis on the treatment of atypical intrinsic brainstem lesions.

Methods

Sample. From January 2008 to December 2018, 103 patients with brainstem tumors were admitted to the Life Center Hospital and Santa Casa de Belo Horizonte, MG, Brazil, of which 31 were considered to have atypical tumors. All patients with atypical tumors underwent biopsy. This study analyzed the records of 31 patients who underwent biopsy of atypical brainstem lesions.

This study was approved by the *Santa Casa de Belo Horizonte* Ethics Committee (049/2011). The need to obtain informed consent from the patients was waived by the ethics committee, which approved this study's protocols.

The patients evaluated included 18 (58%) men and 13 (42%) women. The mean age of the patients was 29.4 years (standard deviation (SD) 95% CI: 21.2 to 37.6 years), ranging from 3 to 75 years. Fourteen patients were children (<18 years old), and 17 were adults (\geq 18 years).

The mean time between the onset of symptoms and biopsy was 68.6 days (SD 95% CI: 33.8 to 103.3 days), ranging from 1 to 360 days (Table 1).

The symptoms included hemiparesis in 11 patients, gait ataxia in 7, facial paresis in 5, nerve III paresis in 5, diplopia in 2, vertigo in 2, dysphagia in 1, tetraparesis in 1, dysphonia in 1 and signs of intracranial hypertension in 1.

The location of the lesion in the brainstem was the pons in 20 (64.5%) patients, the midbrain in 9 (30.0%) patients and the medulla oblongata in 2 (6.5%) patients.

Surgical technique. The transfrontal approach was chosen in most cases, except in one case that had a middle pontine lesion with infiltration of the middle cerebellar peduncle, for which a suboccipital approach was

preferable. Stereotactic biopsy was performed in 30 patients: a transfrontal approach was used in 29 (93.6%) patients and a suboccipital approach was used in 1 (3.2%) patient.

For one patient (3.2%), the biopsy was performed by craniotomy. This patient had an intrinsic pontine lesion with an extrinsic portion in the middle cerebellar peduncle.

In the children patients, stereotaxic biopsy was performed under general anesthesia, and in the adult patients, it was performed under local anesthesia and sedation. Thus, local anesthesia and sedation were used in 17 (54.8%) patients, and general anesthesia was used in 14 (45.2%) patients. This procedure was guided by tomography in 25 patients and magnetic resonance in 5.

The procedure was considered successful in all cases where a diagnosis was obtained. All biopsy specimens were formalin fixed and analyzed after staining with hematoxylin & eosin (HE), Masson trichrome and immunostaining. The biopsy findings were correlated with the clinical status of the patients.

Atypical brainstem lesions. For these lesions, the image usually shows the following characteristics: (a) T2 hyposignal; (b) diffusion restriction; (c) enhanced prominent contrast; (d) lesions outside the limits of the pons; and (e) cystic components^{3,4,11}. Thus, 11 patients showed enhanced prominent contrast, 5 showed diffusion restriction, 11 showed lesions outside the limits of the pons and 5 showed cystic components.

Impact of histological diagnosis. The histological diagnosis was considered to have had an impact on treatment in cases where diffuse glioma was not found.

Lesion classification. The lesions were classified into the following four groups: (I) diffuse non-contrastenhanced lesion, magnetic resonance imaging (MRI) showing hypointense diffuse lesion in T1, non-contrastenhanced in T1 after contrast injection, and diffuse in T2; (II) diffuse contrast-enhanced lesion, MRI showing hypointense diffuse lesion in T1, contrast-enhanced in T1 after contrast injection, and diffuse in T2; (III) noncontrast-enhanced focal lesion, MRI showing hypointense focal lesion in T1, non-contrast-enhanced in T1 after contrast injection, and focal in T2; and (IV) contrast-enhanced focal lesion, MRI showing hypointense focal lesion in T1, contrast-enhanced in T1 after contrast injection, and focal in T2²¹.

Data analysis and statistical analysis. Data analysis was performed using MedCalc 9.3.0.9 software. We calculated the treatment impact rate, together with the rates of diagnosis, morbidity and mortality related to the biopsy for histological diagnosis. Age, contrast uptake and resonance characteristics were analyzed to identify whether they were associated with the histological diagnosis.

The x^2 test was used to evaluate categorical variables, and analysis of variance was used to compare mean values. A P value < 0.05 was considered statistically significant in all analyses.

Results

Image characteristics. Evaluation of the T1 weighted images of MRI showed that 30 (96.8%) lesions were hypointense and 1 (3.2%) was hypointense and hyperintense. In the contrasted T1 weighted images, 15 (48.4%) showed heterogeneous contrast enhancement, 11 (35.5%) showed homogeneous contrast enhancement and 5 (16.1%) showed no contrast enhancement. In the T2 weighted images, 3 were hypointense, 23 were hyperintense and 4 were hypointense and hyperintense.

Based on the characteristics of the MRI images, the lesions were diffuse contrast-enhanced (Type II) in 15 (48.4%) cases, focal contrast-enhanced (Type IV) in 11 (35.5%) and diffuse non-contrast-enhanced (Type I) in 5 (13.3%). There were no focal noncontrast-enhanced (Type III) lesions.

Success rate and complications. A diagnosis was obtained in 26 (83.9%) of 31 cases; thus, no diagnosis was obtained in 5 (16.1%). Three patients presented complications: one presented bleeding with no clinical repercussions and two showed worsening of neurological deficit, only one (3.2%) of which was definitive. No mortality occurred due to the procedure.

Impact of histological diagnosis. Histological diagnoses of diffuse glioma were obtained in 7 cases (22.6%) (3 cases of diffuse high-grade glioma and 4 of diffuse low-grade glioma), while in 19 (61.3%), the diagnosis did not indicate diffuse glioma, and in 5 (16.1%) cases, the biopsy was inconclusive. Thus, the histological diagnosis had an impact on the treatment of 19 patients (treatment impact rate: 61.3%).

The H3K27M mutation was present in six of seven cases of diffuse brainstem glioma.

We verified a broad range of lesions in patients who had no histological diagnosis of diffuse glioma: pilocytic astrocytoma in 5 (16.1%) cases, B-cell lymphoma in 4 (12.9%), inflammatory infiltrate in 2 (6.5%), germinoma in 2 (6.5%), ependymoma in 1 (3.2%), ganglioglioma in 1 (3.2%), toxoplasmosis in 1 (3.2%), metastasis in 1 (3.2%), actinic lesion in 1 (3.2%) and abscess in 1 (3.2%) (Table 2).

Of the patients with pilocytic astrocytoma, two underwent craniotomy. The patients with lymphoma underwent chemotherapy, and three of them also received radiotherapy. The patient with metastasis underwent radiosurgery. The patients with inflammation underwent corticosteroid pulse therapy and imaging follow-up. The patient with an abscess was treated with antibiotics and toxoplasmosis to treat neurotoxoplasmosis. The patients with ependymoma and germinoma underwent stereotactic radiotherapy. Three patients with pilocytic astrocytoma and one patient with ganglioglioma did not undergo any intervention and were followed by imaging.

Regarding the patients in which the biopsy did not have success, these five patients were followed up by MRI. Of these, three had progression of the lesion, and one was submitted to biopsy by endoscopy, which revealed

Age	Histological diagnosis (N)
Children	2 Diffuse high-grade glioma- 2 Diffuse low-grade glioma 5 Pilocytic astrocytoma 1 Actinic lesion 1 Ependymoma 1 Germinoma 1 Ganglioglioma 1 Inconclusive
Adults	2 Diffuse low-grade glioma 1 Diffuse high-grade glioma 4 B-cell lymphoma 2 Inflammatory infiltrate 1 Metastasis 1 Toxoplasmosis 1 Germinoma 1 Abscess 4 Inconclusive

Table 3. Age and histological diagnosis. N number.

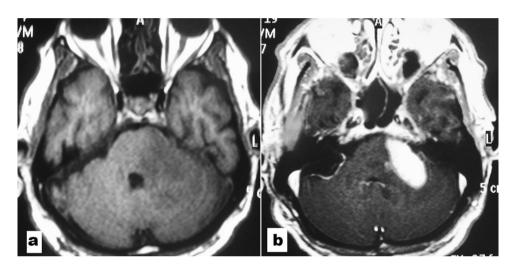

Figure 1. Magnetic resonance imaging appearance of an atypical brainstem tumor. (a) T1-weighted axial image without and (b) with gadolinium demonstrates an enhanced prominent contrast and lesion outside the limits of the pons.

germinoma. Two patients underwent craniotomy, of which one was revealed to have lymphoma and the other was diffuse brainstem glioma. Two patients had no progression of the lesions and maintained only the MRI follow-up.

Factors associated with the impact of histological diagnosis. Regarding age, the mean age was 22.2 years in patients with a diagnosis of diffuse glioma and 30.5 years in those with no diagnosis of diffuse glioma. This difference was not statistically significant (p=0.430). In addition, there was no difference in the impact of biopsy between children and adults, since the diagnosis of diffuse glioma was found in four children and three adults (p>0.05) (Table 3).

Considering only patients for whom the procedure was successful in obtaining a diagnosis (26 patients), of the 19 patients in which diffuse glioma was not diagnosed, 17 presented contrast-enhancing lesions, while among the 7 patients in which diffuse glioma was diagnosed, 6 presented contrast-enhancing lesions (p = 0.67).

Regarding the MRI parameters, we observed that contrast-enhancing focal or type III lesions showed a lower frequency of diffuse glioma diagnosis than the other categories. Of these patients, for the 8 patients in which a diagnosis was obtained, none had diffuse glioma, while among the other 18 patients, diffuse glioma was verified in 7. This difference was not statistically significant (p = 0.062).

Illustrative case. A 72-year-old patient presented with gait instability. Neurologic exam showed dysmetria. MRI scans were performed, and imaging revealed an atypical brainstem tumor (enhanced prominent contrast and lesion outside the limits of the pons) of the pons and left middle cerebellar peduncle (Fig. 1). A stereotaxic biopsy was performed by the frontal approach. The histopathological examination revealed lymphoma by H&E staining (Fig. 2a, b) and strong immunopositivity for CD20 (Fig. 3).

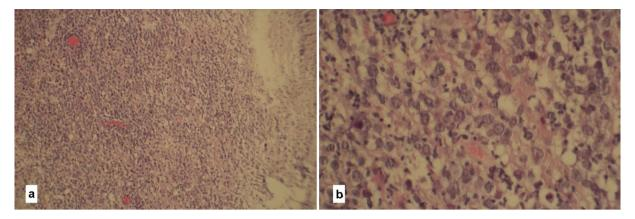

Figure 2. Hematoxylin and eosin (H&E): (**a**) shows increased cellularity with irregular nuclei, scarce cytoplasm and perivascular accumulation of cells. (**b** shows scattered binucleated and multinucleated cells.

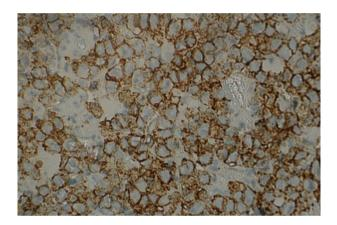

Figure 3. Immunohistochemistry. The histological field (×400 objective) shows strong positivity for CD20.

Discussion

In this study, the biopsy diagnosis rate was 83.9%, and permanent morbidity occurred in only one patient. The literature shows a diagnostic biopsy rate in brainstem lesions ranging from 87 to $100\%^{22}$.

Regarding morbidity, data from the literature show discrepancies. Ogiwara et al. (2013)²³ reported a case of worsening of neurological deficit; however, since their series only involved seven cases, this represents a morbidity rate of 14.2%. In their study involving 30 patients submitted to stereotaxic biopsy, Massager et al. (2000)²⁴ verified only two complications, which was 6.7% of the cases studied. In a systematic review, Hamisch et al.²⁵ reported a morbidity of 6.7%, with 0.6% definitive morbidity and 0.6% mortality. In a review by Kickingereder et al.²² of 1,480 cases, the permanent morbidity rate was 1.7%, and mortality was 0.9%.

A diagnosis of diffuse glioma was only verified in seven cases (22.6%), which is a low frequency compared with that in other studies. This finding can be explained by our evaluation of only those lesions considered "atypical". In the majority of series of brainstem lesion biopsies found in the literature, this subdivision is not considered ^{15,21,22,26-30}.

In their review, Samadani et al.²⁶ analyzed the diagnoses of 203 adults with brainstem lesions, and a histological diagnosis of diffuse glioma was found in 56% of cases. León et al.²⁷ evaluated 50 patients from six months to 15 years old with a cranial CT suggestive of diffuse pontine glioma. A histological diagnosis of diffuse glioma was verified in 86% of the cases. Pincus et al.²⁹ published ten cases of children submitted to stereotaxic biopsy, and only three cases were diagnosed with pathologies different from diffuse glioma; one was a demyelinating lesion, and the other two were tumors of nonglial origin (central neurocytoma and medulloblastoma). Pirotte et al.²⁸ reported a series of 20 children with diffuse brainstem lesions who underwent biopsy using 18F-fluorodeoxyglucose (FDG) PET. In only five cases, the diagnosis was not diffuse glioma (two PNETs, one teratoma and two germinomas).

Regarding the impact of the histological diagnosis on the treatment, in our study, 19 cases presented a diagnosis different from diffuse glioma, that is, histology had an impact on treatment in 61.3% of cases.

In these patients, a wide variety of treatments were performed, ranging from imaging follow-up to tumor resection, chemotherapy, radiosurgery and others. Some studies have also indicated that histological diagnosis has an impact on cases in which diffuse gliomas are not present¹⁵.

Rachinger et al.¹⁵ submitted a sample of 46 adults with brainstem lesions to stereotactic biopsy and verified six nontumor lesions and 13 nonglial tumors (seven metastases and five lymphomas). Thus, the biopsy had an impact on the treatment in 19 (41.3%) of the 46 patients.

Although no significant difference was observed in the focal and contrast-enhancing lesions, the impact of the histological diagnosis was greater in this group of lesions since the diagnosis of non-diffuse glioma was made in all cases. Other studies show similar results, including one that correlated the histological and imaging findings, demonstrating that the biopsy had an impact on treatment, particularly for focal lesions, in which the diagnosis of diffuse glioma was obtained in only 35.7% of cases^{21,30}.

Thus, obtaining a histological diagnosis in atypical lesions has an important impact on treatment due to the broad range of pathologies found and the lower frequency of diffuse gliomas.

Diffuse pontine gliomas and research progress. In most studies, treatment decisions for "typical" diffuse pontine glioma are based on MRI features alone and do not include histopathological diagnosis. Several authors regard biopsy procedures for intrinsic brainstem tumors as being too dangerous and consider imaging methods as sufficiently reliable³⁰.

Recently, the increased safety and feasibility of stereotactic biopsy, together with research developments of clinical significance, command a reexamination of this stance. Current data show that stereotactic biopsy can be performed with minimal morbidity and mortality and is associated with a high pathological and molecular diagnostic yield, making a strong case for carefully executed biopsy in patients with suspected diffuse pontine glioma³¹.

In addition, increased tissue acquisition has allowed for an improved understanding of the molecular biology of diffuse pontine glioma and its increasing number of known variants, opening the door to new prospects in individualized medicine and targeted trials^{30,31}.

For example, epigenetic studies have identified oncogenic transcription targets, including CDK7 blockade and BRD4 inhibition³². Antitumor activity has been demonstrated by inhibiting K27 demethylase JMJD3 via GSKJ4, showing promise in targeting defective transcription mechanisms in diffuse brainstem glioma²⁶.

Study limitations. This study is subject to bias for two reasons: it is a retrospective study of medical records, and a single surgeon performed the series of biopsies. However, despite these limitations, to our knowledge, this is the first study to only consider the MR diagnosis of atypical intrinsic brainstem lesions in the literature, providing important information for brainstem lesion management.

Conclusion

The histological diagnosis of intrinsic brainstem lesions is a safe, efficient procedure with a high diagnosis rate, and as such, it should be considered in the management of patients with atypical lesions who are not candidates for surgical resection.

Received: 9 October 2019; Accepted: 4 June 2020 Published online: 06 July 2020

References

- 1. Recinos, P. F., Sciubba, D. M. & Jallo, G. I. Brainstem tumors: Where are we today?. Pediatr. Neurosurg. 43, 192-201 (2007).
- 2. Ostrom, Q. T. *et al.* CBTRUS statistical report: Primary brain and others central nervous system tumors diagnosed in the United States in 2010–2014. *Neuro Oncol.* **19**, 1–88 (2017).
- Albright, A. L. et al. Magnetic resonance scans should replace biopsies for the diagnosis of diffuse brainstem gliomas. Neurosurgery 33(6), 1026–1030 (1993).
- Frazier, J. *et al.* Treatment of diffuse brainstem gliomas: Failed approaches and futures strategies. *J. Neurosurg.* 3(4), 259–269 (2009).
 Hankinson, T. C., Campagna, E. J., Foreman, N. K. & Handler, M. H. Interpretation of magnetic resonance images in diffuse
- intrinsic pontine glioma: A survey of pediatric neurosurgeons. J. Neurosurg. Pediatr 8(1), 97–102 (2011).
 Dellaretti, M., Reis, B. L. & Touzet, G. Brainstem biopsies in adults: Review of 80 consecutive cases. Arq. Bras. Neurocir. 28(4), 139–142 (2009).
- 7. Dunkel, I. J. & Souweidane, M. M. Pontine gliomas. J. Neurosurg. Pediatr. 3(4), 257-257 (2009).
- 8. Hargrave, D., Bartels, U. & Bouffet, E. Diffuse braistem glioma in children: critical review of clinical trials. *Lancet Oncol.* 7(3), 241-248 (2006).
- 9. Hargrave, D., Chuang, N. & Bouffet, E. Conventional MRI cannot predict survival in childhood diffuse intrinsic pontine glioma. *J. Neurooncol.* **86**, 313–319 (2008).
- 10. Bartels, U. *et al.* Proceedings of the diffuse intrinsic pontine glioma (DIPG) Toronto Think Tank: Advancing basic and translational research and cooperation in DIPG. *J. Neurooncol.* **105**(1), 119–125 (2011).
- 11. Sufit, A. *et al.* Diffuse intrinsic pontine tumors: a study of primitive neuroectodermal tumors versus the more common diffuse intrinsic pontine gliomas. *J. Neurosurg. Pediatr.* **10**(2), 81–88 (2012).
- Abernathey, C. D., Camacho, A. & Kelly, P. J. Stereotaxic suboccipital transcerebellar biopsy of pontine mass lesions. J. Neurosurg. 70(2), 195–200 (1989).
- Nassogne, M. C. *et al.* Unusual presentation of GM2 gangliosidosis mimicking a brain stem tumor in a 3-year-old girl. *Am. J. Neuroradiol.* 24(5), 840–842 (2003).
- 14. Province, P. et al. Pontine ring-enhancing glioblastoma multiforme-like fungal abscess. Arch. Neurol. 68, 1476 (2011).
- Rachinger, W. *et al.* Serial stereotactic biopsy of brainstem lesions in adults improves diagnostic accuracy compared with MRI only. *J. Neurosl. Neurosurg. Psychiatry.* 80(10), 1134–1339 (2009).
- Sanai, N., Wachhorst, S. P., Gupta, N. M. & McDermott, M. W. Transcerebellar stereotactic biopsy for lesions of the brainstem and peduncles under local anesthesia. *Neurosurgery.* 63(3), 460–466 (2008).
- Shad, A., Green, A., Bojanic, S. & Aziz, T. Awake stereotactic biopsy of brain stem lesions: Technique and results. *Acta Neurochir*. 147(1), 47–50 (2005).

- Zagzag, D. *et al.* Primitive neuroectodermal tumors of the brainstem: Investigation of seven cases. *Pediatrics* 106(5), 1045–1053 (2004).
- 19. Giussani, C. *et al.* DTI fiber tracking to differentiate demyelinating diseases from diffuse brain stem glioma. *Neuroimage.* **25**, 213–223 (2010).
- 20. Roujeau, T. et al. Stereotactic biopsy of diffuse pontine lesions in children. J. Neurosurg. 107, 1-4 (2007).
- 21. Dellaretti, M. *et al.* Correlation between magnetic resonance imaging findings and histological diagnosis of intrinsic brainstem lesions in adults. *Neuro Oncol.* 14(3), 381–385 (2012).
- Kickingereder, P., Willeit, P., Simon, T. & Ruge, M. I. Diagnostic value and safety of stereotactic biopsy for brainstem tumors: A systematic review and meta-analysis of 1480 cases. *Neurosurgery*. 72(6), 873–882 (2013).
- Ogiwara, H. & Morota, N. The efficacy of a biopsy of intrinsic brainstem lesions for decision making of treatments. *Childs Nerv.* Syst. 29(5), 833–837 (2013).
- Massager, N. *et al.* Combined magnetic resonance imaging and positron emission tomography-guided stereotactic biopsy in brainstem mass lesions: Diagnostic yield in a series of 30 patients. *J. Neurosurg.* 93(6), 951–957 (2009).
- 25. Hamisch, C. et al. Update on the diagnostic value and safety of stereotactic biopsy for pediatric brainstem tumors: A systematic review and meta-analysis of 735 cases. J. Neurosurg. Pediatr. 20(3), 261–268 (2017).
- 26. Samadani, U. *et al.* Stereotactic biopsy of brain stem masses: Decision analysis and literature review. *Surg. Neurol.* **66**, 484–491 (2006).
- 27. León, C. P. et al. Stereotactically-guided biopsies of brainstem tumors. Childs Nerv. Syst. 19, 305-310 (2003).
- Pirotte, B. J. et al. Results of positron emission tomography guidance and reassessment of the utility of and indications for stereotactic biopsy in children with infiltrative brainstem tumors. J. Neurosurg. 107(5), 392–399 (2007).
- 29. Pincus, D. W. et al. Brainstem stereotactic biopsy sampling in children. J. Neurosurg. 104, 108-114 (2006).
- 30. Dellaretti, M. et al. Diffuse brainstem glioma: Prognostic factors. J. Neurosurg. 117(5), 810-814 (2012).
- Williams, J. R. et al. Progress in diffuse intrinsic pontine glioma: Advocating for stereotactic biopsy in the standard of care. Neurosurg. Focus 48(1), 1–8 (2020).
- 32. Nagaraja, S. et al. Transcriptional dependencies in diffuse intrinsic pontine glioma. Cancer Cell 31, 635–652 (2017).
- Hashizume, R. *et al.* Pharmacologic inhibition of histone demethylation as a therapy for pediatric brainstem glioma. *Nat. Med.* 20, 1394–1396 (2014).

Acknowledgements

RMEA received a research fellowship from Conselho Nacional de Pesquisas (CNPq, Brasil).

Author contributions

M.D. and B.B.A.C. wrote the main manuscript. P.H.P.B.F. prepared the figures. J.B.d.S.J. collected the study data. R.M.E.A. and M.D. reviewed the manuscript and wrote the final version of the manuscript.

Competing interests

The authors declare that they have no conflicts of interest.

Additional information

Correspondence and requests for materials should be addressed to M.D.

Reprints and permissions information is available at www.nature.com/reprints.

Publisher's note Springer Nature remains neutral with regard to jurisdictional claims in published maps and institutional affiliations.

Open Access This article is licensed under a Creative Commons Attribution 4.0 International License, which permits use, sharing, adaptation, distribution and reproduction in any medium or format, as long as you give appropriate credit to the original author(s) and the source, provide a link to the Creative Commons license, and indicate if changes were made. The images or other third party material in this article are included in the article's Creative Commons license, unless indicated otherwise in a credit line to the material. If material is not included in the article's Creative Commons license and your intended use is not permitted by statutory regulation or exceeds the permitted use, you will need to obtain permission directly from the copyright holder. To view a copy of this license, visit http://creativecommons.org/licenses/by/4.0/.

© The Author(s) 2020