

Journal of the Saudi Heart Association

Manuscript 1081

## Giant Ascending Aortic Aneurysm with Painless Dissection in a Patient with Marfan Syndrome

Khaled D. Algarni

Amr A. Arafat

Adam I. Adam

Claudio Pragliola

Follow this and additional works at: https://www.j-saudi-heart.com/jsha

Part of the Cardiology Commons

This work is licensed under a Creative Commons Attribution-Noncommercial-No Derivative Works 4.0 License.

## Giant Ascending Aortic Aneurysm with Painless Dissection in a Patient with Marfan Syndrome

Khaled D. Algarni <sup>a,b,\*</sup>, Amr A. Arafat <sup>b,c</sup>, Adam I. Adam <sup>b</sup>, Claudio Pragliola <sup>b,d</sup>

<sup>a</sup> Department of Cardiac Science- King Saud University, Riyadh, Saudi Arabia

<sup>b</sup> Department of Adult Cardiac Surgery- Prince Sultan Cardiac Center, Riyadh, Saudi Arabia

<sup>c</sup> Department of Cardiothoracic Surgery- Tanta University, Egypt

<sup>d</sup> Department of Cardiac Surgery- Catholic University, Roma, Italy

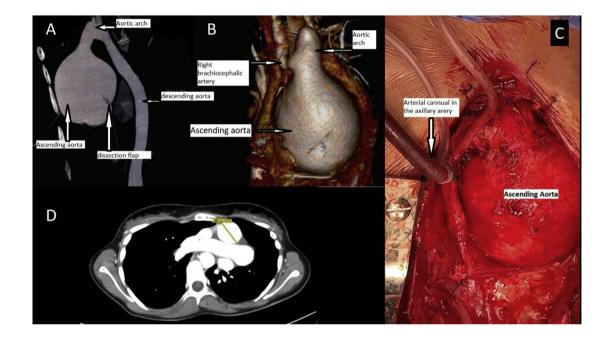

A female patient aged 17 years old presented with dyspnea grade III with no chest pain. The patient has Marfan Syndrome, and there was a history of mitral valve repair six years ago. Echocardiography showed an ejection fraction of 55%, severe aortic regurgitation, dilatation of the ascending aorta, and moderate tricuspid regurgitation. CT scan showed an ascending aortic aneurysm (92 mm in its maximum diameter) with dissection flap (Fig. 1A and B). We performed median sternotomy and axillary cannulation because of the hugely dilated ascending aorta (Fig. 1C). The Bentall procedure was performed, and the postoperative course was complicated with bleeding requiring re-exploration. The patient was discharged with stable hemodynamics after 20 days. The postoperative CT scan showed normal size aorta (Fig. 1D). This case shows that ascending aortic aneurysm in Marfan patients can reach a gigantic size, which is rarely reported in the literature. Additionally, the aneurysms can silently dissect without causing chest pain.

Received 16 May 2020; revised 20 May 2020; accepted 25 May 2020 Available online 22 July 2020

\* Corresponding Author: Khaled D. Algarni, MD, MHSc, FRCSC, Department of Cardiac Sciences, College of Medicine, King Saud University, Department of Adult Cardiac Surgery, Prince Sultan Cardiac Center, Riyadh, Saudi Arabia Telephone: +966/ 11 478 3000 Ext 88395

E-mail address: Khaledga999@hotmail.com (K.D. Algarni).

