### Check for updates

## OPEN ACCESS

EDITED BY Julie Marchant, Queensland University of Technology, Australia

REVIEWED BY Adelaide LIndsay Withers, Perth Children's Hospital, Australia Kosaku Maeda, Kobe University, Japan Claudio Andreetti, Sapienza University of Rome, Italy

\*CORRESPONDENCE Wolfgang Tebbe tebwol53@gmail.com Georg Hülskamp g.huelskamp@alexianer.de

SPECIALTY SECTION

This article was submitted to Pediatric Otolaryngology, a section of the journal Frontiers in Pediatrics

RECEIVED 02 March 2022 ACCEPTED 21 July 2022 PUBLISHED 18 August 2022

#### CITATION

Tebbe W, Wittkowski H, Tebbe J and Hülskamp G (2022) Case report: Idiopathic subglottic stenosis in a girl; successful treatment with macrolides. *Front. Pediatr.* 10:888282. doi: 10.3389/fped.2022.888282

### COPYRIGHT

© 2022 Tebbe, Wittkowski, Tebbe and Hülskamp. This is an open-access article distributed under the terms of the Creative Commons Attribution License (CC BY). The use, distribution or reproduction in other forums is permitted, provided the original author(s) and the copyright owner(s) are credited and that the original publication in this journal is cited, in accordance with accepted academic practice. No use, distribution or reproduction is permitted which does not comply with these terms.

# Case report: Idiopathic subglottic stenosis in a girl; successful treatment with macrolides

# Wolfgang Tebbe<sup>1\*</sup>, Helmut Wittkowski<sup>2</sup>, Johannes Tebbe<sup>3</sup> and Georg Hülskamp<sup>1\*</sup>

<sup>1</sup>Pädiatrische Pneumologie, Klinik für Kinder - und Jugendmedizin, Clemenshospital, Münster, Germany, <sup>2</sup>Pädiatrische Rheumatologie und ImmunologieKlinik für Kinder - und Jugendmedizin, Universitätsklinikum Münster (UKM), Münster, Germany, <sup>3</sup>Allgemeine Pädiatrie, Pädiatrische Pneumologie, Klinik für Kinder- und Jugendmedizin, Universitätsklinikum Münster (UKM), Münster, Germany

An 8-year-old girl presented with treatment-refractory cough and inspiratory stridor. Bronchoscopies showed progressive scarring leading to narrowing of the proximal trachea (Myer-Cotton Grade 2) and epithelial metaplasia of the tracheal and bronchial mucosa. After excluding other causes of congenital and acquired tracheal stenosis, an idiopathic subglottic tracheal stenosis (iSGS) was diagnosed. Because of the patient's young age, a judicious therapeutic approach seemed appropriate. Therapy with azithromycin, followed by roxithromycin, was started. Symptoms almost completely subsided, spirometry normalized, and endoscopic and histologic findings improved considerably. Therapy has been continued for more than 3 years with normal lung function values, and no compromise on physical activities and development. In instances of iSGS, therapy with macrolides is worth considering before more invasive procedures such as dilatation, laser, intralesional injections, or surgical resection are performed.

### KEYWORDS

idiopathic subglottic stenosis, child, review, macrolide, therapy

## Introduction

Idiopathic subglottic stenosis (iSGS) is a rare progressive disease (1, 2) mainly affecting women around the menopause; reports in children are anecdotal. The etiology remains largely unclear. Treatment options include repeated local injection with corticosteroids, mitomycin, tracheal dilatation, laser coagulation, and surgery with plastic reconstruction or resection of the stenosis with end-to-end anastomosis of the trachea (3–5).

## Case report

An 8-year-old girl presented with a persistent, initially purulent, barking cough over the prior 7 months, that occurred predominantly during the night.

Bacterial bronchitis was suspected and a short antibiotic course with erythromycin resulted in slight improvement. Thereafter the non-productive cough worsened again. A coughvariant asthma was suspected. Inhalative steroids and protonpump-inhibitor treatment (PPI) did not improve symptoms. Codeine had little effect. Clinical examination and routine blood chemistry revealed no other abnormalities. Chest Xray and spirometry were unremarkable. Bronchoscopy showed a circular deformed, non-stenotic trachea and a granular appearance of the mucosa. BAL and microbial investigations did not show any relevant pathology. Gastroscopy could not demonstrate a gastro-esophageal reflux disease (GERD) but showed a duodenal mucosal atrophy consistent with celiac disease. Serologic markers confirmed the latter. The uncertainty of the cause of the cough led to a therapeutic trial with amoxicillin-clavulanate and omeprazole; inhalative steroids were continued. 9 months after the onset of symptoms, she developed chronic spontaneous urticaria, which was well-controlled by intermittent administration of cetirizine. Coughing persisted.

After 1 year, bronchoscopy noted irregular mesh-like tissue strands in the trachea, starting 3 cm below the glottis over a length of 2–3 cm, ending 4 cm above the main carina. Biopsies showed mucosal metaplasia with scattered eosinophils.

After 21/2 years of coughing she developed a biphasic resting stridor. The voice remained clear. High-resolution CT of the chest and laboratory testing did not show signs of underlying connective tissue disease (C-ANCA, ANA, lupus anti-ds-DNA, thyroid-antibodies: negative) or Type-1/-3 Allergy (skin-pricktest, sIgE's, precipitating antibodies, BAL-cytology: negative). There were no signs of a chronic inflammatory disease (normal values for: CRP, ESR, Ferritin, Fe, Hb, MCV, amyloid). Spirometry now showed marked inspiratory and expiratory flow limitation. Bronchoscopy revealed progressive scars, constriction of the trachea (Figure 1) as well as chronic mucosal changes of both main and lingula bronchi, with stromal inflammation and epithelial metaplasia, establishing the diagnosis of iSGS. A therapeutic trial with 500 mg p.o. azithromycin (AZT) every day for 1 week, followed by 500 mg every other day was initiated with consent of the parents and the patient. After 2 weeks symptoms diminished considerably, spirometry improved 4 weeks later. Normal spirometry was achieved after 5 months. The patient complained about increasing frontal headache and arthralgia. AZT was reduced to 500 mg 2x/week. After 8 months of therapy, tracheal stenosis had resolved but helically arranged scars were visible. Tracheal mucosa showed ongoing stromal fibrosis and metaplasia with mild chronic inflammation; mucosa of the main and lingula bronchi returned to normal. After discontinuing AZT for 2 weeks without diminishing headache but increasing cough, AZT was started again with 500 mg 2x/week. After 12 months of treatment, histology and endoscopy of the tracheal mucosa

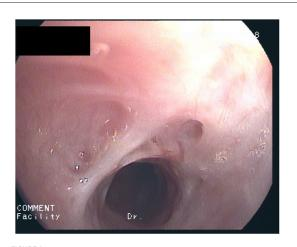

FIGURE 1 Trachea at start of macrolide-therapy: Thick fibrous strands and marked stenosis.

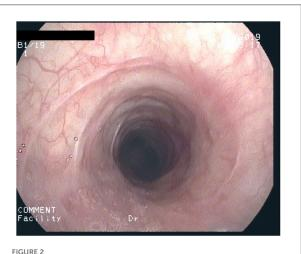

After 1 year of macrolide-therapy: Circular deformed, non-stenotic trachea with considerably diminished scar formation.

showed an increased inflammatory pattern with a normal tracheal diameter (Figure 2). AZT was increased to  $3 \times 500$  mg/week and pantoprazole was added for 4 weeks, again without any positive effect on coughing. AZT was exchanged for roxithromycin 300 mg every other day, because of the probable better anti-inflammatory properties with a lesser dose given. Headache and arthralgia ceased and coughing improved. Laboratory testing showed no signs of inflammation; only discrete blood eosinophilia was noted. After 5 months, roxithromycin was raised to 300 mg/d because of increased coughing. This led to marked and lasting improvement of symptoms. Since macrolide therapy was instituted 3 years ago, spirometry remains normal (Table 1).

Time since begin of symptoms	Therapy	Indication	Duration	Response to treatment	
7 months	Erythromycin	purulent cough	ND	moderate	
	Inhal. steroid	probable asthma	ND	none	
	PPI	probable GERD	ND	none	
	codeine	cough	4 weeks	poor	
8 months	ACA	cough	14 days	none	
	Inhal. steroids	cough	ongoing	none	
	Next 24 months lost				
	to follow-up				
24 months	Inhal. steroid	cough	ongoing	none	
30 months	Diagnosis of iSGS established	1			
	Azithromycine	Antiinflammation			
	500 mg/d	Cough	1 week	Excellent	
	500 mg BID	Cough	4 months	Good	
	500 mg 2x/week	Headache and	4 weeks	None	
		arthralgia			
	STOP	Headache and	2 weeks	None	
		arthralgia			
	500 mg 2x/week	Increased cough	2 weeks	Moderate	
36 months	Azithromycine	Increased tracheal	4 weeks	None	
	500 mg 3x/week	inflammation	4 weeks	None	
	PPI				
37 months	Roxithromycin	Increased cough	2 years ongoing	Excellent	
	300 mg bid				

TABLE 1 Summary of applied therapies in our patient.

ACA, Amoxicillin-Clavulanate; ND, no data; PPI, proton-pump-inhibitor.

## Review

First published 1972 (6), idiopathic subglottic tracheal stenosis (iSGS) is a rare progressive inflammatory fibrosing disease of the subglottic trachea of unknown origin that leads to progressive airway stenosis (2, 7). It is suspected when other causes of tracheal stenosis are excluded such as congenital narrowing of the trachea, sequelae after intubation, granulomatosis with polyangiitis (Wegener), bilateral vocal cord affections, vocal cord dysfunction, gastro-laryngeal reflux disease and especially asthma (2, 4, 7–11). Since spreading into adjacent bronchi can occur (8, 11–13) some authors call this condition idiopathic tracheal stenosis. The differentiation between the two entities is not well-defined. To rule out connective tissue diseases, ANCA should be determined in every suspected case of iSGS (7, 14–16).

The relative frequency of iSGS is roughly 5–15% of all cases of subglottic stenoses (14, 17). Epidemiological studies calculated the incidence of iSGS as 0.2 per 100,000 (95%CI 0.13–0.3) (2, 17, 18). The age range is 20–85 years (2, 14, 19); mean age at diagnosis is about 47–54 years (2, 20–24) with a median of 47–50 years and an interquartile range from 43–58 years (20, 21, 25).

Caucasians represent more than 95% of the observed cases (18, 21, 26, 27). Almost all patients are female (98–100%) (2, 18, 21–23, 28). Familial occurrence is very rare (2, 4, 29, 30). In a recent study of 810 patients, the rate of familial clustering was calculated at 2.5%, and a non-Mendelian inheritance genetic factor was suggested (31). Published cases in children are sporadic. A summary of the characteristics of published pediatric iSGS patients is given in Table 2.

The mean time interval between onset of symptoms and diagnosis is 2–3 years (2, 4, 8, 17, 18, 23). Most common symptoms are dyspnea (2, 10, 18) both in rest and during exertion (8, 23, 40, 41), cough, stridor (18, 42), hoarseness, and wheezing (8, 10, 18, 43, 44). Before establishing diagnosis, patients commonly receive an erroneous diagnosis of chronic obstructive pulmonary disease or asthma (10, 24, 45).

A significant number of cases have associated conditions such as hypertension and diabetes mellitus (2, 21). Thyroid disease such as e.g., Hashimoto thyroiditis, Grave's disease, and especially hypothyroidism was also reported in many affected individuals (18, 38, 46).

Flow-Volume loop spirometry typically reveals a boxshaped pattern. The Empey Index (FEV1(ml) to PEFR(l/min) ratio) (47) can be used as a quick indicator of the presence of

## TABLE 2 Clinical characteristics and treatment in pediatric ISGS cases in the literature.

	Jazbi (32)	Bodart (33)	Dedo (19)	Valdez (34)	Beddow (13)	Beddow (13)	Modgil (35)	Watson (36)	Sanders (37)	Bodini (38)	Hoffman (8)	Szadkowski (39)	Summary
Gender	М	М	F	F	М	F	F	F	М	F	М	М	6M/6F
Age	2,5	9	15	13	11	11	12	8	12	13	11	11	2,5-15Y (P50 = 12Y)
History/		streptococcal				hepatitis B,	started with		TE, AT, atopy	autoimmune	mild epigastric	GERD	(150 = 121)
Comorbidity		arthritis				tracheostomy after severe hemorrhagic	menarche			thyroiditis	pain (probably ibuprofen induced)		
						pneumonia							
Cough/ExIndDyspn/ OSAS/Stridor/		E/S			S/W	S	C/E/S	C/D/S/W	E/S/O?	S/O	S	D/S/W	3 ND 2 C, 4 (E)D 20 88 2W
Wheeze/		4.0						0	4.0				
Diagnosis established after		12 mo			6 y?		2 y	8 mo	18 mo	3 у	2 mo	4 w	1mo-6y P50 = 12mo
													MA 22 mo
Stenosis			$12.25 \text{ mm}^2$	72%		lumen 2 mm	75% lumen	50%	Myer-Cotton		90%	95%	75-95%
diameter							$7 \times 4 \text{ mm}$	4.8 mm	$3^{\circ}$ , pinhole			Grade 3	
Stenosis		upper trachea,	2 cm	7 mm	1/2 length	distal trachea	2 cm	2 cm			subcricoidal 14	-	7–25 mm
length,-local.		cricoid			of trachea 2,5 cm						mm		
Bronchi involved						+			+				2/12
Histology					ulceration	ulceration							4/12 ND
						large lymphoid							
						aggregates							
Inflammation		+		+	+	+		+	+		+	+	8
Epithelial metaplasia		+			+	+							3
Eosinophils/Mastcells	;				E/M	E/M			Е				3
Granulation-tissue		+			+	+							3

Frontiers in Pediatrics

(Continued)

Π	
-	
0	
_	
¥	
-	
(D	
~	
01	
Ξ.	
_	
τ	
Ō	
0	
=	
<u>a</u>	
<u>_</u>	
⊐.	
0	
ŝ	

### TABLE 2 Continued

	<b>Jazbi</b> (32)	Bodart (33)	Dedo (19)	Valdez (34)	Beddow (13)	Beddow (13)	Modgil (35)	Watson (36)	Sanders (37)	Bodini (38)	Hoffman (8)	Szadkowski (39)	Summary
Treatment													
Surgery	+	+			+	+	+						5
Dilatation	+			+		+		+	+		+	+	7
Laser		+					+						2
Inhal Steroid		+					+				+	+	4 i
Local Steroids	+								+		+	+	4 L
Syst. Steroids		+						+	+	+	+	+	6 S
Misc. Therapies	stenting						MIT-C, LABA	amoclav	amoclav,	MTX	AR	AR,	3 AR 2 amoclav
									macrolides,			H2-blocker	
									AR SABA,				
									adr. inhal.				
# of procedures	2	5	17	1	1	2	1	8	3	1	4	2	
# of relapses		5				1	3	3	2				7 ND 1-5
Follow up		24 mo	111 mo	38 mo	10 mo		9 mo		8 mo	1 mo			0–111 mo
													P50 = 10 mo

a tracheal stenosis, with normal values being >7.3-10 (48, 49). Markers, however, show great overlap and variability and do not correlate well-with anatomical grading and the severity of the subglottic stenosis (48, 50–52). Changes in spirometry occur later in the course of the disease when tracheal stenosis exceeds 80% (19, 53).

Flexible and rigid bronchoscopy is the preferred diagnostic tool to demonstrate the extent of tracheo-bronchial involvement, especially the degree of stenosis and macroscopic changes in the trachea. It also allows acquisition of biopsy samples from affected and unaffected areas of the mucosa. The degree of stenosis is usually measured by the Myer-Cotton gradation, which is primarily used for mature, firm and circumferential lesions (5).

Additional information can be acquired through radiologic examinations (44). Plain radiography will typically show the "steeple sign" or an irregular and eccentric stenotic segment. Spiral-CT scans (7, 54) are especially useful for follow-up (55). In children diagnostic radiologic imaging is preferably done by MRI (56). Imaging will usually be considered after endoscopic airway examination.

Histologic evaluation of tracheal tissue biopsies usually shows unspecific acute and chronic active inflammation with epithelial ulceration (5, 13) and subsequent squamous metaplasia (5, 8–10, 13, 44, 57, 58), scattered eosinophilic infiltration (13, 57), normal cartilage (23, 57), and dilatation of mucus glands and ducts (5, 23). Taking biopsies serves mainly to exclude other inflammatory causes of tracheal stenosis (4) as histopathological findings are not pathognomonic in iSGS.

The etiology of iSGS remains largely unclear. GERD is frequently discussed as a leading cause or aggravating factor of iSGS. Reported reflux frequencies range from 11–22% (2, 59) up to 50–71% (59–61). Furthermore, pepsin has been detected in the larynx and trachea in 59% of patients (1). Most GERD patients had no subjective symptoms (3). After surgical tracheal correction no GERD patient required anti-reflux surgery (18). One report shows that anti-reflux therapy greatly lengthened the interval between recurrent interventions (7). Among the few reports in children, one affected boy had an episode of gastritis, probably GERD, prior to presentation (8). A direct causal relationship between iSGS and GERD is questioned by some investigators, who found no difference between history or treatment of reflux in iSGS patients compared to those with granulomatosis-associated tracheal stenosis (12).

In surgically treated iSGS patients, the first tracheal ring was found to be inside the cricoidal lumen. It was hypothesized that this "telescoping" leads to mechanical trauma and, via impairment of circulation, to mucosal ischemia, altogether resulting in inflammation of the subglottic region (14). This hypothesis is probably not always applicable, since in some cases iSGS extends beyond the trachea into the main bronchi. Alternatively, one can speculate that iSGS represents more than one pathologic entity.

As females are predominantly affected, hormonal causes are thought to be involved. A significant proportion of pregnant patients complained about worsening of symptoms (15). Elevated estrogen levels are thought to cause mucosal hyperemia and edema with consequent narrowing of the tracheal lumen (17, 18). Progesterone and estrogen-receptors (ER) have been demonstrated on tracheal fibroblasts in patients with iSGS and in normal controls (17). These findings could not be confirmed in other studies, probably due to a low receptor density or a low sensitivity of the applied techniques (14, 19). Two major subclasses of ER (ER- $\alpha$ , ER- $\beta$ ) have been found in the subglottic epithelium, glands and ducts whose variable expression may be responsible for differences in wound healing between the sexes. Both subclasses of ER showed increased expression in iSGSpatients (20). There seems to be an imbalance between ER- $\alpha$ , ER-ß, and progesterone-receptors (20, 25). Multiple isoforms of these receptors have been found, but their importance is still not very well-understood.

Pro-inflammatory IL-17 is found in lesions of iSGSpatients. Activation of resident fibroblasts, which differentiate from recruited epithelial cells via a program of epithelialmesenchymal transition, is promoted through IL-17A and directly drives scar generation. Activated fibroblasts themselves produce cytokines and chemokines which additionally increase the IL-17A driven inflammatory response (26, 27).

There are no predictive parameters regarding the natural history and extension of iSGS (28). It tends to relapse frequently with no increase between the interval of interventions. The length of stenosis (>10 mm) is a major negative prognostic sign (2, 4). Further risks are airway stents, postoperative edema, mitomycin-C application, and vocal cord involvement (18). In one study, the latter developed in 7 of 22 patients (62).

A multimodal therapeutic approach to the iSGS-patient is required. Since etiology and pathophysiology are still unclear, evaluated therapeutic pathways have not yet been established (4). Recommendations are therefore largely based on general treatment options of tracheal stenoses. There is controversy about the initial therapy (10). The success of various therapies is difficult to compare because of differences between the treated populations, the different therapeutic strategies and the pathways followed.

Intervals between successive surgical interventions in a population with mixed causes of subglottic stenosis were neither influenced by different techniques of endoscopic laryngoplasty nor by the severity of the stenosis (40). The long-term success of surgical interventions in patients with a short and mild stenosis was 72.2% (42). In children with acquired subglottic stenosis, primary endoscopic management was successful in 82% of the cases (43). A recent systematic approach noted a relapse rate from 40 to 100% (weighted mean (WM) 68%). The interval between interventions was 2–21 months (WM 12 months) (24). A study of 810 patients with iSGS showed that, compared with other procedures, endoscopic dilatation was associated with

higher recurrence rates (21). The most frequent complications are mucosal tearing and bleeding. Severe side effects, such as rupture of airways and blood vessels, have been reported (46).

There are some trials of laser therapy in tracheal stenoses of different etiologies. Laser therapy was almost always applied in combination with other interventions. Most frequently, a  $CO_2$  laser was used followed by a Nd:YAG laser (2, 24).  $CO_2$  laser therapy alone had a high recurrence rate (16/50 had more than 10 revision surgeries) and only a moderate success rate (13/50 required tracheotomy) (19). Laser therapy in combination with e.g., mitomycin-C seems to be more effective (63). A trial of pediatric patients with post-intubation stenosis used a holmium laser plus cryotherapy with great success (cure in 15 of 16 children) (64).

Indications for invasive surgical procedures generally are failure of endoscopic approaches (2, 4, 7, 9-11, 61). Several surgical techniques are used, such as single-stage cricotracheal resection according to Grillo (8, 11, 13, 61), cricoplasty with plastic reconstruction of the mucosa, and a combination of resection and enlargement using cartilage grafts from ribs (7, 65). Cricotracheal resection seems to be applicable and safe in children (66, 67), even in infants who weigh < 10 kg (2, 68). The preferred definitive treatment is single-stage laryngotracheal resection (14, 17, 69). The published data report success rates between 88 and 97% with relapses in 4-36% of the cases (2, 18, 19, 28, 61, 69, 70). The length of the resection correlated with more frequent relapses and retreatments (2, 21-24, 71). Surgery should be delayed if there are mucosal ulcerations (21, 72). In comparison with endoscopic resection, cricotracheal resection performed better but had the greater perioperative risk and worse voice outcome (18, 21). Rib cartilage usage can stimulate granulation formation, leading to restenosis (2, 18, 19, 21-23). Common postoperative complications apart from restenosis are local granulation, subcutaneous emphysema, wound infections, and pneumonia (18, 29, 30), damage to the recurrent laryngeal nerve, anastomotic dehiscence, and pneumothorax (31, 73). More complications are expected in cases with any type of airway comorbidity (8, 13, 33, 35, 37, 71).

Local corticosteroid injection was associated with significant improvement in the interval between surgeries and had no side effects (2, 8, 17, 18, 23, 74). Similar success rates and side effects were published in a collective with mixed etiologies of subglottic and tracheal stenosis (2, 10, 18, 75). Intralesional injections supressed the hypothalamo-hypophyseal axis for a few days, and systemic side effects with serial injections were not seen (8, 23, 41, 76). Most common side effects were menstrual irregularities, euphoria, and sleep disturbances (18, 77). There is a report of paratracheal phlegmon following a steroid injection (78). Other studies could not demonstrate that surgical intervals were altered by advanced grade of stenosis, dilation technique, or steroid injection (10, 21, 45). Inhalative steroids are seldom used as adjunct therapy (2, 5, 8, 33, 79). There is doubt about the success of inhalative steroids in the treatment of iSGS, as this disease is regularly mistreated as asthma without success.

Locally applied mitomycin-C is regularly used for its antiproliferative effects. Several studies showed positive effects such as avoidance of tracheotomy (18, 38, 63) and lengthening of intervention intervals (21, 47, 80). In three studies, however, mitomycin-C was associated with a higher incidence of recurrence, postoperative complications, and no difference in the probability of needing additional operations (2, 18, 71). A recent meta-analysis noted complications, such as subcutaneous and mediastinal emphysema in 9% of the cases. The authors conclude that the use of mitomycin-C is an effective and safe option (81).

Methotrexate (MTX) is used as a key agent in Wegener's granulomatosis and other autoimmune disorders (5, 82). In a small retrospective study MTX improved breathing in 3 of 4 patients, yet symptoms worsened after cessation (83). Low dose MTX was used as adjuvant therapy to surgery in 10 tracheostomy-dependent patients with laryngotracheal stenosis. All participants improved, and three patients could later be decannulated (84). Mild side effects included hair thinning, onychomycosis and shingles.

Rituximab is an established therapy in ANCA-associated vasculitis (55, 82). In combination with other therapies, it was used in 25 iSGS patients. Relapse occurred in seven patients (four within the 1st year) (85).

Besides their antimicrobial effect, macrolides are also known for their anti-inflammatory properties. These have been demonstrated in several pulmonary diseases, such as asthma, bronchiectasis, cystic fibrosis, primary ciliary dyskinesia, community acquired pneumonia and bronchiolitis obliterans (5, 13, 86, 87). Macrolides are also used in skin diseases and inflammatory bowel diseases (5, 8-10, 13, 44, 57, 58, 88). Pro-inflammatory cytokines and mediators are decreased by macrolides, such as TNF-a, IFN-y, IL-1ß, IL-4, IL-5, IL-6, IL-8. Macrolides diminish neutrophil numbers and concentration of neutrophil elastase. Especially neutrophil-induced inflammation is down-regulated (13, 57, 89). Apoptosis of neutrophils, lymphocytes and eosinophils is enhanced (23, 57, 90-92). One case report of a 12-year old boy with iSGS showed effectiveness of treatment with a macrolide (AZT) (37). In a mouse model, macrolides show different anti-inflammatory characteristics. Whereas, AZT and clarithromycin exhibit only low anti-inflammatory properties, the anti-inflammatory effect of roxithromycin was like that of a NSAID (93). Influencing the local altered microbiome and thus reducing the inflammation could be an additional explanation of the macrolide action (94, 95).

## Summary

Our patient developed iSGS at a very young age. The disease extended into the main and lingula bronchi. She has autoimmune disorders such as chronic spontaneous urticaria and celiac disease. GERD could not be demonstrated nor was repeated anti-reflux therapy successful. Antibiotic therapy with erythromycin in the very early stage of the disease suggested a possible therapeutic effect of macrolides. Based on the observed response to erythromycin and in agreement with the aforementioned studies (37) we started a trial with azithromycin, later substituted by roxithromycin. As symptoms rapidly diminished and spirometry as well as tracheal lumen normalized, other therapeutic options were no longer considered (Table 1). We expect that iSGS in our patient will likely not be cured by macrolide therapy, so our goal is to postpone interventions, such as repeated interventional bronchoscopies and ultimately crico-tracheal resection, at least until adulthood.

# Conclusion

As iSGS is a rare and potentially long-term debilitating disease, prospective multi-center studies have been initiated to determine the best diagnostic and therapeutic approach (2, 59, 96). This case report highlights that the use of macrolides should be considered as a viable treatment option, especially in pediatric patients.

Written consent of the parents and patient was obtained for potential scientific and educational use of the findings and images pertaining to her disease.

## Data availability statement

The raw data supporting the conclusions of this article will be made available by the authors, without undue reservation.

## Ethics statement

Ethical review and approval was not required for the study on human participants in accordance with the local legislation and institutional requirements. Written informed consent to participate in this study was provided by the participants' legal guardian/next of kin. Written informed consent was obtained from the minor(s)' legal guardian/next of kin for the publication of any potentially identifiable images or data included in this article.

## Author contributions

WT wrote the manuscript. HW and JT contributed to literature and manuscript revision. HW and GH approved the submitted version. All authors contributed to manuscript revision, read, and approved the submitted version.

# **Conflict of interest**

The authors declare that the research was conducted in the absence of any commercial or financial relationships that could be construed as a potential conflict of interest.

## Publisher's note

All claims expressed in this article are solely those of the authors and do not necessarily represent those of their affiliated organizations, or those of the publisher, the editors and the reviewers. Any product that may be evaluated in this article, or claim that may be made by its manufacturer, is not guaranteed or endorsed by the publisher.

# References

1. Blumin JH, Johnston N. Evidence of extraesophageal reflux in idiopathic subglottic stenosis. *Laryngoscope*. (2011) 121:1266–73. doi: 10.1002/lary.21776

2. Aarnæs MT, Sandvik L, Brøndbo K. Idiopathic subglottic stenosis: an epidemiological single-center study. *Eu Arch Oto-Rhino-Laryngol.* (2017) 274:2225–8. doi: 10.1007/s00405-017-4512-0

3. Donahoe L, Keshavjee S. contemporary management of idiopathic laryngotracheal stenosis. *Thorac Surg Clin.* (2018) 28:167–75. doi: 10.1016/j.thorsurg.2018.01.011

4. Sittel C. Idiopathic progressive subglottic stenosis. *Laryngo-Rhino-Otol.* (2014) 93:474–81. doi: 10.1055/s-0034-1377020

5. Aravena C, Almeida F, Mukhopadhyay S, Ghosh S, Lorenz R, Murthy S, et al. Idiopathic subglottic stenosis: a review. *J Thorac Dis.* (2020) 12:1100–11. doi: 10.21037/jtd.2019.11.43

6. Brandenburg JH. Idiopathic subglottic stenosis. *Trans Am Acad Ophthalmol Otolaryngol.* (1972) 76:1402–6.

7. Zaghi S, Alonso J, Orestes M, Kadin N, Hsu W, Berke G. Idiopathic Subglottic Stenosis. *Ann Otol Rhinol Laryngol.* (2016) 125:622–6. doi: 10.1177/0003489494103 00304

8. Hoffman MR, Thompson KM, Van Beek-King J. Idiopathic cervical tracheal stenosis in an 11-year-old male. *Int J Pediatr Otorhinolaryngol.* (2018) 113:72–5. doi: 10.1016/j.ijporl.2018. 05.013

9. Apostolova M, Zeidan B. A case of idiopathic tracheal stenosis. *Respir Med Case Rep.* (2013) 10:15–8. doi: 10.1016/j.rmcr.2013.05.002

10. Karakattu SM, Vijayan K, Haddad I, Abbassi El A. Idiopathic subglottic tracheal stenosis misdiagnosed as vocal cord dysfunction and successfully treated

with laser and controlled radial expansion balloon dilation. *Cureus.* (2020) 12:e7702. doi: 10.7759/cureus.7702

11. Dmello D, Matuschak GM. Idiopathic progressive tracheobronchial stenosis of 20 years' duration: response to anti-inflammatory treatment. *J Bronchology Interv Pulmonol.* (2009) 16:293–5. doi: 10.1097/LBR.0b013e3181b77ef1

12. Taylor SC, Clayburgh DR, Rosenbaum JT, Schindler JS. Clinical manifestations and treatment of idiopathic and Wegener granulomatosis-associated subglottic stenosis. *JAMA Otolaryngol Head Neck Surg.* (2013) 139:76–81. doi: 10.1001/jamaoto.2013.1135

13. Beddow E, Rice AJ, Sheppard MN, Goldstraw P. Idiopathic tracheal and bronchial stenosis in two pediatric patients. *Ann Thorac Surg.* (2004) 77:1829–32. doi: 10.1016/j.athoracsur.2003.05.001

14. Damrose EJ. On the development of idiopathic subglottic stenosis. *Med Hypotheses*. (2008) 71:122–5. doi: 10.1016/j.mehy.2007.12.017

15. McCrary H, Torrecillas V, Conley M, Anderson C, Smith M. Idiopathic subglottic stenosis during pregnancy: a support group survey. *Ann Otol Rhinol Laryngol.* (2020) 36. 7780. doi: 10.1177/0003489420947780

16. Wittekindt C, Lüers JC, Drebber U, Guntinas-Lichius O, Hüttenbrink KB. ANCA-negative subglottic laryngeal stenosis in childhood. *HNO*. (2007) 55:807–11. doi: 10.1007/s00106-006-1457-9

17. Wong BK. Idiopathic subglottic tracheal stenosis, an unusual cause of dyspnea during pregnancy. *Proc UCLA Health*. (2016) 20:1–3.

18. Wang H, Wright CD, Wain JC, Ott HC, Mathisen DJ. Idiopathic subglottic stenosis: factors affecting outcome after single-stage repair. *Ann Thorac Surg.* (2015) 100:1804–11. doi: 10.1016/j.athoracsur.2015.05.079

19. Dedo HH, Catten MD. Idiopathic progressive subglottic stenosis: findings and treatment in 52 patients. *Ann Otol Rhinol Laryngol.* (2001) 110:305–11. doi: 10.1177/000348940111000403

20. Damrose EJ, Campbell RD, Darwish S, Erickson DiRenzo E. Increased expression of estrogen receptor beta in idiopathic progressive subglottic stenosis. *Laryngoscope*. (2020) 130:2186–91. doi: 10.1002/lary.28364

21. Gelbard A, Anderson C, Berry LD, Amin MR, Benninger MS, Blumin JH, et al. Comparative treatment outcomes for patients with idiopathic subglottic stenosis. *jAMA Otolaryngol Head Neck Surg.* (2020) 146:20–9. doi: 10.1001/jamaoto.2019.3022

22. Gelbard A, Donovan DT, Ongkasuwan J, Nouraei SAR, Sandhu G, Benninger MS, et al. Disease homogeneity and treatment heterogeneity in idiopathic subglottic stenosis. *Laryngoscope.* (2015) 126:1390–6. doi: 10.1016/j.ijporl.2008.12.024

23. Meng F, Kradin RL, Mathisen DJ, Matsubara O. Idiopathic tracheal stenosis: a clinicopathologic study of 63 cases and comparison of the pathology with chondromalacia. *Am J Surg Pathol.* (2008) 32:1138–43. doi: 10.1097/PAS.0b013e3181648d4a

24. Lavrysen E, Hens G, Delaere P, Meulemans J. Endoscopic treatment of idiopathic subglottic stenosis: a systematic review. *Front Surg.* (2019) 6:75. doi: 10.3389/fsurg.2019.00075

25. Fiz I, Bittar Z, Piazza C, Koelmel JC, Gatto F, Ferone D, et al. Hormone receptors analysis in idiopathic progressive subglottic stenosis. *Laryngoscope*. (2017) 128:E72–7. doi: 10.3389/fimmu.2015.00568

26. Gelbard A, Katsantonis N-G, Mizuta M, Newcomb D, Rotsinger J, Rousseau B, et al. Idiopathic subglottic stenosis is associated with activation of the inflammatory IL-17A/IL-23 axis. *Laryngoscope*. (2016) 126:E356-61. doi: 10.1002/lary.26098

27. Morrison RJ, Katsantonis N-G, Motz KM, Hillel AT, Garrett CG, Netterville JL, et al. Pathologic fibroblasts in idiopathic subglottic stenosis amplify local inflammatory signals. *Otolaryngol Head Neck Surg.* (2019) 160:107–15. doi: 10.1177/0194599818803584

28. Morcillo A, Wins R, Gómez-Caro A, Paradela M, Molins L, Tarrazona V. Single-staged laryngotracheal reconstruction for idiopathic tracheal stenosis. *Annals Thorac Surg.* (2013) 95:433–9. doi: 10.1016/j.athoracsur.2012.09.093

29. Dumoulin E, Stather DR, Gelfand G, Maranda B, MacEachern P, Tremblay A. Idiopathic subglottic stenosis: a familial predisposition. *Ann Thorac Surg.* (2013) 95:1084–6. doi: 10.1016/j.athoracsur.2012.07.076

30. Abbasi Dezfouli A, Shadmehr MB, Sheikhy K. Idiopathic subglottic tracheal stenosis in identical twin sisters. *Iran J Otorhinolaryngol.* (2019) 31:243–5.

31. Drake VE, Gelbard A, Sobriera N, Wohler E, Berry LL, Hussain LL, Hillel A. Familial aggregation in idiopathic subglottic stenosis. *Otolaryngol Head Neck Surg.* (2020) 2: 5402. doi: 10.1177/0194599820935402

32. Jazbi B, Goodwin C, Tackett D, Faulkner S. Idiopathic subglottic stenosis. Ann Otol Rhinol Laryngol. (1977) 86:644–8. doi: 10.1177/000348947708600519 33. Bodart E, Remacle M, Lawson G, Mayné A, Vandenbossche P. Idiopathic subglottic stenosis in a nine-year-old boy: diagnosis and management. *Pediatr Pulmonol.* (1998) 25:136–8. doi: 10.1002/(sici)1099-0496(199802)25:2<136::aid-ppul12>3.0.co;2-8

34. Valdez TA, Shapshay SM. Idiopathic subglottic stenosis revisited. Ann Otol Rhinol Laryngol. (2002) 111:690–5. doi: 10.1177/000348940211100806

35. Modgil G, Havas T, Mellis C. Idiopathic subglottic stenosis and the relationship to menses in a 12-year-old girl. *J Paediatr Child Health.* (2005) 41:374–6. doi: 10.1111/j.1440-1754.2005.00636.x

36. Watson G, Bhalla RK, Rothera MP. Relapsing diffuse idiopathic tracheal stenosis in a child: Dilemmas in management. *Int J Pediat Otorhinolaryngol Extra*. (2006) 3:1–6. doi: 10.1016/j.pedex.2006.04.001

37. Sanders JG, Jean-Louis MF, A. case of subglottic and diffuse tracheal stenoses appearing responsive to macrolide therapy. *N Z Med J.* (2012) 125:68–73.

38. Bondini A, Zaffanello M, Piazza C, Piacentini G. Alert for upper airway stenosis in a child with fixed obstructive airways pattern at spirometry. *Curr Pediatr Res.* (2018) 22:225–6.

39. Szadkowski A, Hagen S. An adolescent with progressive shortness of breath. *Pediatr Emerg Care.* (2020) 36:e229–32. doi: 10.1097/PEC.00000000002076

40. Feinstein AJ, Goel A, Raghavan G, Long J, Chhetri DK, Berke GS, et al. Endoscopic management of subglottic stenosis. *JAMA Otolaryngol Head Neck Surg.* (2017) 143:500. doi: 10.1001/jamaoto.2016.4131

41. Wang J, Jones SM, Pongracic JA, Song Y, Yang N, Sicherer SH, et al. Safety, clinical, and immunologic efficacy of a Chinese herbal medicine (food allergy herbal formula-2) for food allergy. *J Allergy Clin Immunol.* (2015) 136:962–70. doi: 10.1016/j.jaci.2015.04.029

42. Oh SK, Park KN, Lee SW. Long-term results of endoscopic dilatation for tracheal and subglottic stenosis. *Clin Exp Otorhinolaryngol.* (2014) 7:324–8. doi: 10.3342/ceo.2014.7.4.324

43. Alshammari J, Alkhunaizi AA, Arafat AS. Tertiary center experience with primary endoscopic laryngoplasty in pediatric acquired subglottic stenosis and literature review. *Int J Pediatr Adolesc Med.* (2017) 4:33–7. doi:10.1016/j.ijpam.2016.11.001

44. Bhalla M, Grillo HC, McLoud TC, Shepard JO, Weber AL, Mark EJ. Idiopathic laryngotracheal stenosis: radiologic findings. *AJR Am J Roentgenol.* (1993) 161:515–7. doi: 10.2214/ajr.161.3.8352095

45. Panjwani A, Lodha J. Pulmonary function test in upper airway obstruction: a simple yet effective diagnostic test. *Egypt J Intern Med.* (2019) 31:243–6. doi: 10.4103/ejim.ejim\_100\_18

46. McArdle J, Gildea T, Mehta AC. Balloon Bronchoplasty Its Indications, Benefits, and Complications. J Bronchol. (2005) 12:123–7. doi: 10.21037/amj.2018.11.06

47. Empey DW. Assessment of upper airways obstruction. Br Med J. (1972) 3:503-5. doi: 10.1136/bmj.3.5825.503

48. Abdullah A, Alrabiah A, Habib SS, Aljathlany Y, Aljasser A, Bukhari M, et al. The value of spirometry in subglottic stenosis. *Ear Nose Throat J.* (2019) 98:98–101. doi: 10.1002/lary.24192

49. France JE, Thomas MJC. Clinical use of the Empey index in the emergency department. *Emerg Med J: EMJ.* (2004) 21:642–3. doi: 10.1136/emj.2003.010470

50. Criee CP, Baur X, Berdel D, Bosch D, Gappa M, Haidl P, et al. Leitilinie zur Spirometrie. *Pneumologie*. (2015) 69:147–64. doi: 10.1055/s-0034-1391345

51. Modrykamien AM, Gudavalli R, McCarthy K, Liu X, Stoller JK. Detection of upper airway obstruction with spirometry results and the flow-volume loop: a comparison of quantitative and visual inspection criteria. *Respir Care.* (2009) 54:474–9.

52. Verbanck S, de Keukeleire T, Schuermans D, Meysman M, Vincken W, Thompson B. Detecting upper airway obstruction in patients with tracheal stenosis. *J Appl Physiol.* (2010) 109:47–52. doi: 10.1152/japplphysiol.01103. 2009

53. Costantino CL, Mathisen DJ. Idiopathic laryngotracheal stenosis. J Thorac Dis. (2016) 8:S204–9. doi: 10.3978/j.issn.2072-1439.2016.01.71

54. Müller A. Modern diagnostics of tracheal stenosis. *Laryngo-Rhino-Otol.* (2004) 83:381-6. doi: 10.1055/s-2004-814585

55. Solans-Laqué R. Clinical characteristics and treatment of subglottic stenosis in patients with Wegener's granulomatosis. *Int J Clin Rheumtol.* (2010) 5:475–86. doi: 10.2217/ijr.10.31

56. Vogl TJ, Diebold T, Bergman C, Döhlemann C, Mantel K, Felix R, et al. in pre- and postoperative assessment of tracheal stenosis due to pulmonary artery sling. *J Comput Assist Tomogr.* (1993) 17:878–86. doi: 10.1097/00004728-199311000-00007

57. Hatta C, Terada T, Kakibuchi M, Ogasawara H, Nakasho K, Sakagami M, et al. case of idiopathic tracheal stenosis. *Auris Nasus Larynx.* (2003) 30:435–8. doi: 10.1016/S0385-8146(03)00094-4

58. Aydogmuş Ü, Yuncu G, Türk F, A. Case of idiopathic subglottic and bilateral bronchial stenosis. *Turk Toraks Dergisi*. (2016) 17:28–31. doi: 10.5578/ttj.17.1.005

59. Shabani S, Hoffman MR, Brand WT, Dailey SH. Endoscopic management of idiopathic subglottic stenosis. *Ann Otol Rhinol Laryngol.* (2017) 126:96–102. doi: 10.1177/0003489416675357

60. Fang H, Codipilly DC, Ravi K, Ekbom DC, Kasperbauer JL, Halland M. Gastroesophageal reflux characteristics and patterns in patients with idiopathic subglottic stenosis. *Gastroenterol Res Pract.* (2018) 2018:1–5. doi: 10.1007/s11695-008-9624-6

61. Maronian NC, Waugh P, Azadeh H, Hillel A. Association of laryngopharyngeal reflux disease and subglottic stenosis. *Ann Otol Rhinol Laryngol.* (2016) 110:606–12. doi: 10.1016/S0003-4975(10)63191-8

62. Nouraei SAR, Sandhu GS. Outcome of a multimodality approach to the management of idiopathic subglottic stenosis. *The Laryngoscope*. (2013) 11:1549. doi: 10.1258/0022215053561549

63. Roediger FC, Orloff LA, Courey MS. Adult subglottic stenosis: management with laser incisions and mitomycin-C. *Laryngoscope*. (2008) 118:1542–6. doi: 10.1097/MLG.0b013e318179247a

64. Jiao A, Liu F, Lerner AD, Rao X, Guo Y, Meng C, et al. Effective treatment of post-intubation subglottic stenosis in children with holmium laser therapy and cryotherapy via flexible bronchoscopy. *Pediatr Investig.* (2019) 3:9–16. doi: 10.1002/ped4.12113

65. Hoetzenecker K, Schweiger T, Klepetko W. Idiopathic progressive subglottic stenosis: surgical techniques. *Zentralbl Chir.* (2016) 141 Suppl 1:S12–7. doi: 10.1055/s-0042-110408

66. Okamoto M, Nishijima E, Yokoi A, Nakao M, Bitoh Y, Arai H. Strategy for surgical treatment of congenital subglottic stenosis in children. *Pediatr Surg Int.* (2012) 28:1115–8. doi: 10.1007/s00383-012-3134-2

67. Monnier P. Partial cricotracheal resection and extended cricotracheal resection for pediatric laryngotracheal stenosis. *Thorac Surg Clin.* (2018) 28:177–87. doi: 10.1016/j.thorsurg.2018.01.012

68. Garabedian E-N, Nicollas R, Roger G, Delattre J, Froehlich P, Triglia J-M. Cricotracheal resection in children weighing less than 10 kg. *Arch Otolaryngol Head Neck Surg.* (2005) 131:505–8. doi: 10.1001/archotol.131.6.505

69. Axtell AL, Mathisen DJ. Idiopathic subglottic stenosis: techniques and results. Ann Cardiothorac Surg. (2018) 7:299–305. doi: 10.21037/acs.2018.03.02

70. Menapace DC, Modest MC, Ekbom DC, Moore EJ, Edell ES, Kasperbauer JL. Idiopathic subglottic stenosis: long-term outcomes of open surgical techniques. *Otolaryngol Head Neck Surg.* (2017) 156:906–11. doi: 10.1177/019459981769 1955

71. Fiz I, Koelmel JC, Piazza C, Fiz F, Di Dio D, Bittar Z, et al. Predictors of recurrence after surgical treatment of idiopathic progressive subglottic stenosis. *Acta Otorhinolaryngol Ital.* (2018) 38:417–23. doi: 10.14639/0392-100X-1872

72. Loutsidis A, Zisis C, Lariou K, Bellenis I. Surgical management of idiopathic subglottic tracheal stenosis. *Eur J Cardiothorac Surg.* (2000) 17:488–91. doi: 10.1016/s1010-7940(00)00375-4

73. Ida JB, Guarisco JL, Rodriguez KH, Amedee RG. Obstructive lesions of the pediatric subglottis. *Ochsner J.* (2008) 8:119–28.

74. Pan DR, Rosow DE. Office-based corticosteroid injections as adjuvant therapy for subglottic stenosis. *Laryngoscope Investig Otolaryngol.* (2019) 4:414–9. doi: 10.1002/lio2.284

75. Bertelsen C, Shoffel-Havakuk H, O'Dell K, Johns MM, Reder LS. Serial inoffice intralesional steroid injections in airway stenosis. *JAMA Otolaryngol Head Neck Surg.* (2018) 144:203–10. doi: 10.1001/jamaoto.2017.2800

76. Woliansky J, Phyland D, Paddle P. Systemic safety of serial intralesional steroid injection for subglottic stenosis. *Laryngoscope.* (2019) 129:1634–9. doi: 10.1002/lary.27673

77. Celebi OO, Song SA, Santeerapharp A, Choksawad K, Franco RA. Assessment of side effects after serial intralesional steroid injections for

idiopathic subglottic stenosis. Eu Arch Oto-Rhino-Laryngol. (2020) 3:6371. doi: 10.1007/s00405-020-06371-3

78. Silverman DA, Lin C, Matrka LA. Paratracheal phlegmon following in-office steroid injection for idiopathic subglottic stenosis. *Otolaryngology Case Reports.* (2020) 16:100192. doi: 10.1016/j.xocr.2020.100192

79. Maldonado F, Loiselle A, DePew ZS, Edell ES, Ekbom DC, Malinchoc M, et al. Idiopathic subglottic stenosis: an evolving therapeutic algorithm. *Laryngoscope*. (2014) 124:498–503. doi: 10.1002/lary.24287

80. Reichert LK, Zhao AS, Galati LT, Shapshay SM. The Efficacy of Mitomycin C in the treatment of laryngotracheal stenosis: results and experiences with a difficult disease entity. *ORL J Otorhinolaryngol Relat Spec.* (2015) 77:351–8. doi: 10.1159/000439174

81. Queiroga TLO, Cataneo DC, Martins RHG, Reis TA, Cataneo AJM. Mitomycin C in the endoscopic treatment of laryngotracheal stenosis: systematic review and proportional meta-analysis. *Int Arch Otorhinolaryngol.* (2020) 24:e112–24. doi: 10.1055/s-0039-1700582

 Schirmer JH, Aries PM, de Groot K, Hellmich B, Holle JU, Kneitz C, et al. S1 guidelines diagnostics and treatment of ANCA-associated vasculitis. Z Rheumatol. (2017) 76:77–104. doi: 10.1007/s00393-017-0394-1

83. Fink. Methotrexate therapy for idiopathic subglottic stenosis. Otolaryngol Head Neck Surg. (2010) 143:P217. doi: 10.1016/j.otohns.2010.06.427

84. Rosow DE, Ahmed J. initial experience with low-dose methotrexate as an adjuvant treatment for rapidly recurrent nonvasculitic laryngotracheal stenosis. *JAMA Otolaryngol Head Neck Surg.* (2017) 143:125–30. doi: 10.1001/jamaoto.2016.2895

85. Magri R, Novali M, Bezzi M, Grgorini G. Benefits in combined rituximab and endoscopic treatment for "idiopathic sublottic stenosis". *Rheumatology*. (2019) 58:1–2. doi: 10.1093/rheumatology/kez063.028

86. Amsden GW. Anti-inflammatory effects of macrolides–an underappreciated benefit in the treatment of community-acquired respiratory tract infections and chronic inflammatory pulmonary conditions? *J Antimicrob Chemother.* (2005) 55:10–21. doi: 10.1093/jac/dkh519

87. Kovaleva A, Remmelts HHF, Rijkers GT, Hoepelman AIM, Biesma DH, Oosterheert JJ. Immunomodulatory effects of macrolides during communityacquired pneumonia: a literature review. *J Antimicrob Chemother*. (2012) 67:530–40. doi: 10.1093/jac/dkr520

88. Kwiatkowska B, Maślińska M. Macrolide therapy in chronic inflammatory diseases. *Mediators Inflamm.* (2012) 2012:636157. doi: 10.1155/2012/636157

89. Alzolibani AA, Zedan K. Macrolides in chronic inflammatory skin disorders. *Mediators Inflamm.* (2012) 2012:159354. doi: 10.1155/2012/159354

90. Luisi F, Gandolfi TD, Daudt AD, Sanvitto JPZ, Pitrez PM, Pinto LA. Antiinflammatory effects of macrolides in childhood lung diseases. *J Bras Pneumol.* (2012) 38:786–96. doi: 10.1590/s1806-37132012000600016

91. Sevilla-Sánchez D, Soy-Muner D, Soler-Porcar N. Usefulness of macrolides as anti-inflammatories in respiratory diseases. *Arch Bronconeumol.* (2010) 46:244–54. doi: 10.1016/j.arbres.2009.10.008

92. Zimmermann P, Ziesenitz VC, Curtis N, Ritz N. The immunomodulatory effects of macrolides-a systematic review of the underlying mechanisms. *Front Immunol.* (2018) 9:302. doi: 10.3389/fimmu.2018.00302

93. Scaglione F, Rossoni G. Comparative anti-inflammatory effects of roxithromycin, azithromycin and clarithromycin. J Antimicrob Chemother. (1998) 41(Suppl B):47-50. doi: 10.1093/jac/41.suppl\_2.47

94. Hillel AT, Tang SS, Carlos C, Skarlupka JH, Gowda M, Yin LX, et al. Laryngotracheal microbiota in adult laryngotracheal stenosis. *mSphere*. (2019) 4:211. doi: 10.1128/mSphereDirect.00211-19

95. Gelbard A, Katsantonis N-G, Mizuta M, Newcomb D, Rotsinger J, Rousseau B, et al. Molecular analysis of idiopathic subglottic stenosis for mycobacterium species. *Laryngoscope*. (2017) 127:179-85. doi: 10.1002/lary. 26097

96. Gelbard A, Shyr Y, Berry L, Hillel AT, Ekbom DC, Edell ES, et al. Treatment options in idiopathic subglottic stenosis: protocol for a prospective international multicentre pragmatic trial. *BMJ Open.* (2018) 8:e022243. doi: 10.1136/bmjopen-2018-022243