Indian Heart Journal 74 (2022) 441-449

ELSEVIER

Contents lists available at ScienceDirect

Indian Heart Journal

journal homepage: www.elsevier.com/locate/ihj

Review Article

Suspecting and diagnosing transthyretin amyloid cardiomyopathy (ATTR-CM) in India: An Indian expert consensus



IHJ Indian Heart Journal

Jagdish Chander Mohan ^{a, *}, Jamshed Dalal ^b, Vijay Kumar Chopra ^c, Calambur Narasimhan ^d, Prafulla Kerkar ^e, Abraham Oomman ^f, Saumitra Ray Fcsi ^g, Anshu Rajnish Sharma ^b, Pankaj Dougall ^c, Shelley Simon ^f, Atul Verma Drm ^h, Vivek Radhakrishnan ⁱ

^a Jaipur Golden Hospital, Sector 3, Rohini, Delhi, 110085, India

^b Kokilaben Dhirubhai Ambani Hospital, Rao Saheb Achutrao Patwardhan Marg, Four Bunglows, Andheri West, Mumbai, 400053, India

^c Max Super Speciality Hospital, No. 1, 2, Press Enclave Road, Mandir Marg, Saket Institutional Area, SakCet, New Delhi, Delhi 110017, India

^d AIG Hospitals, 1-66/AIG/2 to 5, Mindspace Road, Gachibowli, Hyderabad, Telangana, 500032, India

^e Asian Heart Institute, G / N Block, Bandra Kurla Complex, Bandra East, Mumbai, 400051, India

^f Apollo Hospitals, 21, Greams Lane, Off Greams Road Chennai, 600 006, India

^g AMRI Hospital, Block-A, Scheme-L11, P-4&5, Gariahat Rd, Dhakuria, Ward Number 90, Kolkata, West Bengal, 700029, India

h Fortis Escorts Heart Institute, Okhla Road, New Delhi, 110025, India

ⁱ Tata Medical Centre, 14, MAR(E-W), DH Block(Newtown), Action Area I, Newtown, Kolkata, West Bengal, 700160, India

ARTICLE INFO

Article history: Received 10 August 2022 Received in revised form 8 November 2022 Accepted 15 November 2022 Available online 21 November 2022

Keywords: Transthyretin cardiac amyloidosis (ATTR-CM) Rare disorder Amyloidosis Cardiac dysfunction

ABSTRACT

Transthyretin cardiac amyloidosis (ATTR-CM) is a rare and under-recognized disorder characterized by the aggregation of transthyretin-derived insoluble amyloid fibrils in the myocardium. Heterogeneity of symptoms at presentation, makes its diagnosis often delayed. An expert panel gathered on a virtual platform across India to conduct a meeting for developing a guiding tool for ATTR-CM diagnosis. The panel recommended younger age (\geq 40 years) for suspecting ATTR-CM and thick-walled non-dilated hypokinetic ventricle was considered as one of the important red flags. Electrocardiogram (ECG) and echocardiography (ECHO) findings were recommended as primary tests to raise the suspicion while nuclear scintigraphy and hematological tests were recommended to confirm the diagnosis and rule out amyloid light-chain (AL) amyloidosis. Cardiac magnetic resonance (CMR) and biopsy were recommended in case of ambiguity in the presence of red flags. Considering the lack of expert guidelines in the Indian scenario, a standardized diagnostic algorithm was also proposed.

© 2022 Published by Elsevier, a division of RELX India, Pvt. Ltd on behalf of Cardiological Society of India. This is an open access article under the CC BY-NC-ND license (http://creativecommons.org/licenses/bync-nd/4.0/).

1. Introduction

Transthyretin amyloid cardiomyopathy (ATTR-CM) is a lifethreatening, progressive and infiltrative cardiomyopathy caused by the myocardial deposition of transthyretin amyloid fibrils and is considered as under-recognized cause of heart failure (HF) in adults.^{1,2} Transthyretin (TTR or TBPA) is a transport protein secreted by liver and found in the serum and cerebrospinal fluid that carries thyroid hormone, thyroxine (T4) and retinol-binding protein bound to retinol. When transthyretin misfolds, it gets deposited in various organs causing amyloid diseases.³ There are >120 known heritable (autosomal dominant) mutations in the *TTR* gene.⁴ Fig. 1 shows the pathogenesis of ATTR-CM.²

ATTR-CM has two subtypes, hereditary ATTR-CM (ATTRv) and wild-type ATTR-CM (ATTRwt).⁵ ATTRwt, also called as senile amyloidosis is typically seen in older patients, while ATTRv can affect younger patients with men and women affected equally and is more aggressive of the two.^{4,6–9} Epidemiology of ATTR-CM is not well characterized in India.¹⁰ However, the available case reports on cardiac amyloidosis reported a different profile of the disease in

https://doi.org/10.1016/j.ihj.2022.11.006

^{*} Corresponding author. Jaipur Golden Hospital, Sector 3, Rohini, Delhi, 110085, India.

E-mail addresses: a51hauzkhas@gmail.com (J. Chander Mohan), jjdalal@hotmail. com (J. Dalal), chopravk@gmail.com (V.K. Chopra), calambur1@gmail.com (C. Narasimhan), prafullakerkar@hotmail.com (P. Kerkar), drabrahamoomman@ gmail.com (A. Oomman), saumitraray64@gmail.com (S. Ray Fcsi), anshurajneesh@ rediffmail.com (A.R. Sharma), pdougall@maxhealthcare.com (P. Dougall), shelleysimon@rediffmail.com (S. Simon), atul.verma@fortishealthcare.com (A. Verma Drm), drvivekradhakrishnan@yahoo.com (V. Radhakrishnan).

^{0019-4832/© 2022} Published by Elsevier, a division of RELX India, Pvt. Ltd on behalf of Cardiological Society of India. This is an open access article under the CC BY-NC-ND license (http://creativecommons.org/licenses/by-nc-nd/4.0/).

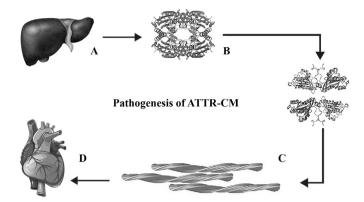

Fig. 1. Pathogenesis of transthyretin cardiac amyloidosis a) Transthyretin is produced in the liver as a tetrameric protein b) The tetramer dissociates into monomer subunits c) The monomers misfolds and reaggregates into toxic dimers and oligomers and insoluble amyloid fibrils d) The amyloid fibrils get deposited extracellularly in the interstitial space of the myocardium.

India than the West, with a higher prevalence in younger patients.^{11,12} With advances in diagnostic techniques, recent studies have reported an exponential increase in the incidence of ATTR-CM, in particular, ATTRwt-CM is now being diagnosed more than twice as frequently as ATTRv-CM.^{2,13} Despite increased recognition, ATTR patients experience poor quality of life, which can be due to the substantial delay in diagnosis.^{13,14} In addition, there is low life expectancy of ~2-5 years once diagnosed which points towards the necessity of early suspicion and accurate diagnosis to forestall disease progression and prevent significant morbidity and mortality. Other major challenge apart from the poor disease awareness and lack of knowledge are indistinct identification of the hallmark features that can raise the suspicion, often leading to delayed and misdiagnosis.^{14,15} Multiple signs and predominant symptoms of cardiomyopathy or progressive polyneuropathy, compounded by the fact that the signs and symptoms are non-specific and seen in many other cardiac conditions that delay the actual treatment.¹⁶

2. Need for guiding tool for ATTR-CM in India

ATTR-CM is not only a complicated and rare disorder but is often diagnosed very late. In India, there are multiple challenges to clearly understand the burden of this disease. There is limited region-specific literature available on ATTR-CM looking at the burden of the disease and there is lack of specific diagnostic guidelines to aid raising suspicion and diagnosis. A battery of specialized tests has to be employed which are available at select specialized centers and there are no uniform recommendations to guide the interpretation. Due to these challenges and looking at the prognosis and drugs being available in the near future, there is an urgent need to develop consensus on how to diagnose ATTR-CM and sensitize the doctors and regulatory bodies to increase the awareness of this rare cardiovascular disorder in India.

To address this, we came up with the recommendations to be used as a guiding tool for the clinicians in diagnosing the patients of ATTR-CM. Additionally, this consensus document focuses on patient journey, the common red flags to raise the suspicion, and the most recommended tools for diagnosis in the Indian context.

3. Methodology

A panel of 12 subject matter experts (SME) participated from India to discuss the global and regional recommendations of ATTR-CM and to develop India specific diagnostic approach protocol to raise the awareness for suspecting and diagnosing ATTR-CM. The multidisciplinary expert panel included SMEs from the domain of cardiology (n = 7), nuclear medicine (n = 4) and hematology (n = 1). Consensus recommendations on ATTR-CM from United States and Europe were reviewed and used as reference documents. Panel discussions were held on the following topics in four sessions: i) patient journey and red flags; ii) tools for suspicion and diagnosis; iii) review of global and regional recommendations for diagnosis and management of ATTR-CM; iv) expert recommendations for development of India specific diagnostic approach protocol. Following every session, a set of questions on each of these topics were addressed by panellists to be incorporated into the India specific diagnostic recommendations. To the best of our knowledge, this is the first time that an expert panel meeting from India explored the adaptation of global guidelines for ATTR-CM, which in turn lead to the development of India specific diagnostic protocol approach.

4. Discussion and recommendations

4.1. Patient journey and when to suspect ATTR-CM

As there is limited information available on ATTR-CM patient journey, there is a strong need towards understanding the difficulties of patients in the journey to diagnosis to promote earlier intervention to not only improve the quality of life but also for better prognosis.¹⁷

"Red flags" or warning signals refer to signs and/or symptoms that support a high degree of suspicion of ATTR-CM, many of which can be identified from an initial physical examination, assessment of patient history and routine investigations.¹⁸ These red flags or warning signals can be grouped into cardiac and extracardiac (Table 1).

4.2. Stepwise diagnostic approach

4.2.1. ATTR presentation

ATTR can present in many ways depending on the organ system involved. When heart is the major organ involved then ATTR may

Table 1	
Red flags	of ATTR-CM.

 Hypotensive or normotensive if previously hypertensive Atrial fibrillation together with conduction system disorders Increased LV wall thickness Arrythmias and conduction defects with HFpEF Infiltration of the atrioventricular and sinoatrial nodes Low-flow and low-gradient aortic stenosis Cardiogenic shock due to diffuse ischemia (although rare) Pseudo infarct pattern with low/ decreased QRS voltage on ECG Soft tissue infiltra purpura (advanced dibilateral carpal tunne syndrome/weakness paresthesia of hands, atraumatic biceps ter rupture, lumbar spina stenosis Nervous system - pe neuropathy and dysautonomia Gastrointestinal the diarrhea and/or constinuation (although rare) 	
Disproportionally elevated NT-proBNP to degree of HF Ophthalmological glaucoma, intravitrea	disease), nel s or s, endon nal beripheral tract - stipation, g, and g to - eal
Persistently elevated troponin levels Increased valve thickness Subendocardial LGE Liver and kidu	oped Inev -

- Subendocardial LGE
- Abnormal gadolinium kinetics
- Increased extracellular volume

hepatomegaly (advanced

disease) and renal disease

(rare)

ECG, electrocardiogram; HF, heart failure; HFpEF, heart failure with preserved ejection fraction; LGE, late gadolinium enhancement; LV, left ventricular; NT-proBNP, N-terminal pro b-type natriuretic peptide.

Key recommendations by panel on patient journey and red flags

Patient journey is lengthy that currently takes many years from the onset of symptoms to diagnosis and is often missed due to overlap of signs and symptoms with multiple other cardiac conditions

- ATTR-CM should be suspected in younger age group (≥40 years) with red flags considering the propensity of Indian people to develop heart conditions earlier as compared to western population.
- HFpEF, left ventricular (LV) thickness (>11mm), global longitudinal strain (GLS), aortic stenosis, arrythmias, cardiac conduction abnormalities should be considered as red flags. "Thick walled non dilated hypokinetic ventricle" should be considered an important red flag.
- Suspect ATTR-CM with pseudo infarct pattern with low/ decreased QRS voltage, increased left ventricular (LV) thickness, atrial fibrillation together with conduction system disorders examined in ECG/ECHO.
- Conditions like carpel tunnel syndrome (CTS), lumbar spinal stenosis (LSS), ophthalmological and neurological manifestations, liver and kidney disorders, edema and swelling should be considered as extracardiac signs to raise suspicion of ATTR amyloidosis.
- ATTR-CM should be actively looked for in HF patient (≥65 years), aortic stenosis, hypotension or normotensive if previously hypertensive, sensory involvement and autonomic dysfunction.
- CMR although should be reserved in case of ambiguity but it can provide important clues to suspect ATTR-CM.

present mimicking conditions such as heart failure with HFpEF (13%) or heart failure with reduced ejection fraction (HFrEF) (11%), left ventricular hypertrophy (LVH)/hypertrophic cardiomyopathy (HCM) 5% of all, aortic stenosis (5% of surgical aortic valve replacement [AVR] and 10–16% of transcatheter AVR) and conduction disturbance (2%).^{19–23}

4.2.2. Criteria for diagnosis

Once the suspicion of ATTR-CM is raised by history, physical examination and findings on investigations like chest X-ray, electrocardiogram (ECG) and echocardiography (ECHO) or cardiac magnetic resonance (CMR), diagnosis can be confirmed using non-invasive or invasive methods which includes cardiac or extracardiac biopsy or fat aspiration biopsy. Although CMR is generally reserved if ECHO findings are ambiguous or inconclusive, but it can also sometimes help raise suspicion of ATTR-CM before confirmation of diagnosis. It has a disadvantage that it cannot distinguish ATTR-CM from amyloid light-chain (AL) amyloidosis.

Nuclear scintigraphy using Tc-99m-DPD (3,3-diphosphono-1,2propanodicarboxylicacid), Tc-99m-HMDP (hydroxy methylene diphosphonate) and Tc-99m-PYP (pyrophosphate) scans have high sensitivity and specificity for the diagnosis of ATTR-CM and is usually relied upon to confirm the diagnosis of ATTR-CM.²⁴ The radiotracer eventually collects in the area of the body being examined, where it gives off energy in the form of gamma rays. Cardiac uptake is visually scored using Perugini grading system, and is categorized as follows: Grade 0 – no cardiac uptake and normal bone uptake: Grade 1 – cardiac uptake which is less intense than the bone signal; Grade 2 - cardiac uptake with intensity similar or greater than bone signal; and Grade 3 – cardiac uptake with much attenuated or absent bone signal.^{25,26} An uptake of Grade 2 and above is considered significant: Grade 2 and Grade 3 scans are reported to have 100% positive predictive value for detecting ATTR with 87% specificity and 97% sensitivity. For Grade 1. the non-invasive diagnosis is not possible and histological confirmation (cardiac or extracardiac) is required. There is a false positive rate of 13% in patients with AL amyloidosis.²⁷ It is also necessary to simultaneously rule out AL amyloidosis which is done by hematological tests such as serum free light chain (FLC) assay, serum (SPIE) and urine (UPIE) protein electrophoresis with immunofixation in combination with nuclear scintigraphy. The combination of serum and urine immunofixation and quantification of serum free light chains has 99% sensitivity for identifying AL amyloidosis.²⁸ (Fig. 2).

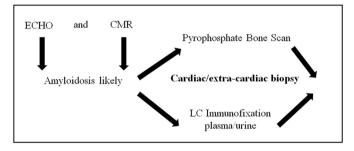

Fig. 2. Simultaneous screening by bone scans, biopsy and immunofixation.

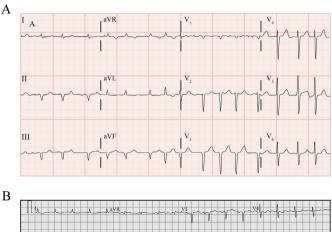

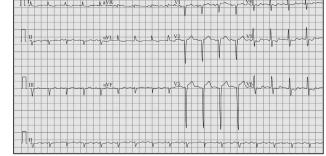

Fig. 3. (a): ECG pattern showing old infarct 3(b): Goldberger triad and RV dysfunction.

J. Chander Mohan, J. Dalal, V.K. Chopra et al.

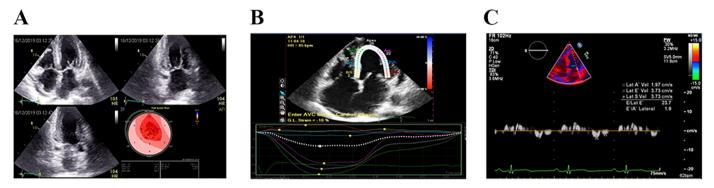

Fig. 4. (a): Thick-walled LV: LVEF/longitudinal strain >4 Apical sparing 4(b): ABS index >3:1 4(c): Tissue doppler 5-5-5 sign.

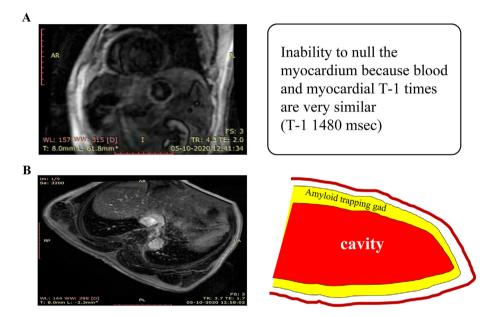

Fig. 5. (a): Amyloidotic HF (male, 65 years) 5(b): Phase-sensitive myocardial delayed enhancement at 20 min after gad injection in 4CV.

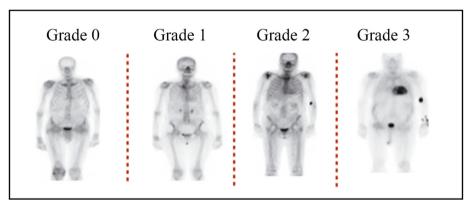

Fig. 6. Bone scintigraphy grades.

Invasive diagnosis of ATTR-CM employs cardiac or extracardiac biopsy. Extra-cardiac biopsies, such as abdominal fat pad, may be preferred as it gives a good diagnostic yield, but the diagnostic accuracy can be particularly low in ATTR amyloidosis. Similarly, for rectal and tongue biopsies, ATTR has lower pick up rate. Although cardiac biopsy provides confirmatory diagnosis, it should be reserved for only those cases where diagnosis could not be made using non-invasive methods or when clinical suspicion is high despite negative non-invasive diagnostic criteria. Histologic confirmation is still needed in cases where both bone scintigraphy and tests for monoclonal protein (suggestive of possible AL amyloidosis) are abnormal/inconclusive, to confirm and type amyloid deposits by immunohistochemistry or mass spectrometry.

Genetic testing should be considered in younger people with high suspicion of HF and in conditions of peripheral neuropathy. The test though should not be a rate limiting step to put the patient on treatment. However, it must be offered for the first-degree family members of the patients with an inheritable form of ATTR-CM, at an early age or as soon as the symptoms compatible with amyloidosis develop.^{18,29,30} It is important to stress that biopsy need not to be included in the diagnostic protocol, however; it should be reserved only in case of ambiguity.^{1,30}

Typical diagnostic features of various invasive and non-invasive tests which may raise the suspicion of ATTR-CM in patients with HF, are summarized in Table 2.

Key recommendations by the panel on tools for diagnosis

- Red flags, ECG and ECHO should be used to raise the suspicion of ATTR-CM and nuclear scintigraphy should be considered to confirm the diagnosis.
- Hematological tests should be done simultaneously with ATTR-CM to rule out AL amyloidosis.
- Nuclear scintigraphy must be performed on suspicion by patient history and ECHO/ECG. It should be preferred over CMR, considering the sensitivity, availability and cost.
- No need of performing biopsy in all patients and should not be part of diagnostic algorithm.
- CMR and biopsy should be utilized to confirm the diagnosis in case of ambiguity.

Table 2

Tools and its characteristics to raise the suspicion of ATTR-CM.

Tests and hallmarks	Presentation
ECG	[Refer Fig. 3A and B]
Pseudo infarct pattern: ECG showing old infarct pattern with low voltage. Commonly seen in ATTRwt (63-65%) and ATTRv (18-69%)	
Diagnostic yield of 60–65%	
LVF without any infarction	
HF with conduction disorders; left BBB, right BBB and first degree AV blocks and other AV blocks	
Goldberger triad (Low QRS voltage in limb leads, normal voltage in precordial leads, poor R wave progression (V1–V3)	
RV dysfunction (R wave in aVR, positive T wave in aVR)	
Isolated AF	
ECHO	[Refer Fig. 4A, B, 4C]
Thick-walled LV, RV, RA	-
RCM or hypokinetic nondilated CM	
Markedly reduced GLS	
LVEF/Longitudinal strain >4	
'Bulls eye pattern' due to apical sparing	
Apical strain/mid basal strain >3:1	
Tissue doppler 5-5-5 sign	
CMR	
T-1> 1400msec	[Refer Fig. 5A and B]
ECV >42%	
Positive global subendocardial LGE	
Thick-walled ventricle and atrium	
Pleural effusion	
DIR is a type of "black blood"	
technique useful for visualizing the walls of the cardiac chambers	
and blood vessels (including the coronary arteries)	
 Abnormal gadolinium kinetics typical for amyloidosis, myocardial nulling prior to blood pool nulling 	
Biochemical marker: persistent increase in the levels of Troponin T > 0.05 ng/mL, NT-proBNP >3000 pg/mL	
Bone scintigraphy	
Semi-quantitative visual Grade of 2 or 3, target to background (LV myocardium to blood pool) ratio >1.5 and retention index >0.030/min.	[Refer Fig. 6]
If cardiac uptake is Grade 1, histological confirmation of amyloid deposits (could be extracardiac) is required as non-invasive diagnosis is not possible.	
Hematology	

Serum free kappa: lambda light chain ratio >3 and free light chain>18 mg/dL is suggestive to go for hematological testing; immunofixation electrophoresis of urine and serum

AF, atrial fibrillation; ATTRv, hereditary ATTR-CM; ATTRwt, wild-type ATTR-CM; AV, atrioventricular; aVR, augmented vector right; BBB, bundle branch block; CM, cardiomyopathy; CMR, cardiac magnetic resonance; DIR, double inversion recovery; ECG, electrocardiogram; ECHO, echocardiography; ECV, extracellular volume; GLS, global longitudinal strain; HF, heart failure; LGE, late gadolinium enhancement; LV, left ventricle; LVEF, left ventricular ejection fraction; LVF, left ventricular failure; NT-proBNP, Nterminal pro B-type natriuretic peptide; RA, right atrium; RV, right ventricle; RCM, restrictive cardiomyopathy.

4.3. Global and regional recommendations for diagnosis and management of ATTR-CM

Expert recommendations are available for diagnosis of ATTR-CM in the United States and Europe.^{18,31} These recommendations were discussed in detail in the meeting and analysed for adaptation to

Table 3

Comparison of global guidelines with panel recommendations.^{16,29}

Indian population for raising early suspicion and diagnosing these patients. The salient features of both recommendations discussed in the meeting are highlighted in Table 3.

Key Points	AHA	ESC	Indian panel recommendations
Aim of position paper s	To help practicing cardiologists focus on diagnosis and management of ATTR-CM	 To help cardiologists and other physicians in suspecting, diagnosing, and treating patients with CA Suspicion: LV wall thickness>12 mm along with presence of at least one red signal Diagnosis: non-invasive (for ATTR-CM) and invasive (all types) Treatment: managing cardiac complications and disease madificient exerct 	To develop India specific diagnostic approach protocol to help cardiologists in India to raise the suspicion and diagnosis of ATTR-CM
When to suspect	Presence of moderate to severe left ventricular (LV) thickening (wall thickness \geq 14 mm) triggers consideration of ATTR-CM especially if there is discordance between wall thickness on ECG and QRS voltage on ECG	and disease modifying agent Presence of LV wall thickness >12 mm along with either heart failure, aortic stenosis, or red flag signs/symptoms, particularly if older than 65 years	Considering propensity of Indians to develop heart conditions at an earlier age, age limit should be kept lower (≥40 years) for suspecting ATTR-CM Thick-walled non-dilated hypokinetic ventricle should be considered as an important red flag HFpEF, LV thickness ≥11 mm), GLS, aortic stenosis, arrythmias, cardiac conduction abnormalities are some of the other common red flags
Non-invasive diagnostic ECG	Recommends ECG in the diagnostic protocol Also important in patients with advanced diseases as <40% of such patients show low voltage on ECG Absence of low voltage does not rule out ATTR-	Recommends ECG at the time of first suspicion and every 6 months	Recommends ECG, chest x-ray and ECHO as the primary and mandatory screening test The tests should also be used for follow up periodically
ECHO	CM Does not recommend it for diagnosis of ATTR- CM since, it cannot distinguish between ATTRv and ATTRwt. However, can identify nonamyloid causes of LV Thickening (HCM, aortic stenosis, and Fabry disease)	 Recommends ECHO under following conditions: Unexplained LV thickness (≥12 mm) plus 1 or 2: 1 Characteristic echocardiography findings (≥2 of a, b, and c have to be present) a) Grade 2 or worse diastolic dysfunction b) reduced tissue Doppler s', e', and a' waves velocities (<5 cm/s) c) decreased global longitudinal LV strain (absolute value < -15%). 2 Multiparametric echocardiographic score ≥8 points: d) relative LV wall thickness (IVS + PWT)/LVEDD >0.6: 3 points e) doppler E wave/e0 wave velocities >11: 1 point f) TAPSE ≤19 mm: 2 points g) LV global longitudinal strain absolute value < -13%: 1 point h) systolic longitudinal strain apex to base ratio >2.9: 3 points 	Recommends ECHO for raising suspicion of ATTR-CM It is recommended as the cornerstone for early diagnosis of all types of cardiau amyloidosis; to identify increased LV thickness, granular sparkling of myocardium, and pericardial effusion. Left ventricular wall thickness (>11 mm), right ventricular wall thickness, free valves of the right atrium, LV longitudinal strain are some of important features seen on ECHO
Nuclear scintigraphy	Scans may be positive even in AL amyloidosis, and a bone scintigraphy scan alone, without concomitant testing for light chains, is neither appropriate nor valid for distinguishing ATTR- CM from AL-CM Assessment of ATTR-CM with bone scintigraphy is accomplished by quantitative approaches comparing heart to rib uptake Grade 0 is no cardiac and normal rib uptake Grade 1 is cardiac less than rib uptake Grade 2 is cardiac equal to rib uptake Grade 3 is cardiac greater than rib uptake with mild/absent rib uptake In the absence of a light chain abnormality, the 99mTc-PYP scintigraphy is diagnostic of ATTR-	 While recommending scintigraphy, SPIE, UPIE and serum FLC, four scenarios should be considered a) Scintigraphy does not show cardiac uptake and assessments for monoclonal proteins are negative – Amyloidosis unlikely b) Scintigraphy shows cardiac uptake and monoclonal proteins are negative – if Grade 2/3 uptake – ATTR-CM; Grade 1 – confirmation by biopsy c) Scintigraphy does not show cardiac uptake and at least one of the monoclonal protein tests is abnormal – CMR to see cardiac involvement followed by biopsy if CMR inconclusive d) Scintigraphy shows cardiac uptake and at least one of the monoclonal protein tests is 	It is considered as a gold standard for confirming the diagnosis of ATTR-CM as it is accurate, cheap, interpretation is simple and has high sensitivity and specificity. Pyrophosphate scans are recommended

Table 3 (continued)

Key Points	АНА	ESC	Indian panel recommendations
	CM if there is Grade 2 to 3 cardiac uptake or a heart/contralateral chest ratio >1.5	abnormal. TTR amyloidosis with concomitant MGUS, AL amyloidosis, or coexistence of both AL and ATTR amyloidosis are possible	
CMR Imaging	Consider CMR as the appropriate test when an infiltrative cardiomyopathy is suspected but ATTR-CM is less likely, as in younger patients or those with findings suggestive of other infiltrative/inflammatory or restrictive cardiomyopathies	 Characteristic CMR findings (a and b have to be present): diffuse subendocardial or transmural LGE abnormal gadolinium kinetics ECV ≥0.40% (strongly supportive, but not essential/diagnostic 	CMR is useful if ECHO findings are inconclusive or ambiguous, recommended as optional (depending on the cost availability and need)
Hematologic consideration	Based on history, ECHO and ECG findings suggestive of amyloidosis Scintigraphy along with serum FLC and serum and urine IFE (Measurement of serum IFE, urine IFE, and serum FLC is >99% sensitive for AL amyloidosis)	Based on clinical, laboratory and ECG suspicion Scintigraphy coupled to assessment for monoclonal proteins by SPIE, UPIE, and quantification of serum FLC is recommended	Based on clinical findings: Combination of SPIE, UPIE and serum FLC to rule out AL amyloidosis, has 99% sensitivity for abnormal pro- amyloidotic precursor in AL amyloidosis
Genetic testing	Recommends genetic testing to distinguish ATTRv and ATTRwt after confirmation of ATTR- CM from bone scintigraphy or EMB	Strongly recommends genetic testing once ATTR-CM is confirmed in order to differentiate between ATTRwt and ATTRv Genetic testing should be performed even in elderly patients, as a significant number of patients can have TTR mutations	Once diagnosis of ATTR-CM is confirmed the first-degree relatives should be offered genetic testing It should not be a rate limiting step in the initiation of treatment Not recommended as a mandatory test
Invasive diagnostic tests			
EMB	 It is mandatory in other 3 scenarios: a positive 99mTc-PYP scan and evidence of a plasma cell dyscrasia by serum/urine IFE or serum free light Chain analysis to exclude AL-CM a negative or equivocal 99mTc-PYP scan despite a high clinical suspicion to confirm ATTR-CM unavailability of 99mTc-PYP scanning. Given its low sensitivity, a fat-pad biopsy is not sufficient to exclude ATTR-CM 	It is recommended to confirm ATTR-CM in case of any discrepancy Demonstrates amyloid deposits after Congo red staining irrespective of the degree of LV wall thickness Diagnosis of CA in case of MGUS (or any hematological disorder that produces FLC), AL amyloidosis, or coexistence of both AL and ATTR amyloidosis require histology with amyloid typing, usually via EMB	Biopsy may not be needed to confirm diagnosis of amyloidosis Fat aspiration biopsy may be positive in 80% of cases of AL and 40% cases of ATTR

AHA, American Heart Association; AL-CM, amyloid light-chain amyloidosis; ATTR-CM, transthyretin amyloid cardiomyopathy; CMR, cardiac magnetic resonance; ECV, extracellular volume fraction; ECG, echocardiogram; ECHO, echocardiography; EMB, endomyocardial biopsy; ESC, European Society of Cardiology; HCM, hypertrophic cardiomyopathy; FLC, free light chain; GLS, global longitudinal strain; HFpEF, heart failure with preserved ejection fraction; IVS, interventricular septum; IFE, immunofixation electrophoresis; LV, left ventricle; LVEDD, left ventricular end diastolic diameter; LGE, late gadolinium enhancement; PWT, posterior wall thickness; 99mTc-PYP, technetium pyrophosphate; TAPSE, tricuspid annular plane systolic excursion; MGUS, monoclonal gammopathy of undetermined significance; SPIE, serum protein electrophoresis with immunofixation.

Key recommendations by the panel on comparison of global ATTR-CM guidelines

- Minor differences exist between AHA and ESC guidelines and the Indian panel recommended a personalized diagnostic approach.
- Lower age limit ≥40 years with red flags should be considered as the cut off limit to suspect ATTR-CM.
- Lab tests like troponins and ECG, ECHO in addition to clinical findings should be used for raising suspicion as screening tests.
- Nuclear scintigraphy may be used after suspicion has been raised based on clinical symptoms and investigations.
- CMR should be used in case of ambiguity or when suspicion is high despite negative tests.
- Genetic testing should be offered for the relatives first degree family members of the patients with an inheritable form of CA.

5. Proposed diagnostic algorithm

A timely, definitive diagnosis should be obtained as patient outcomes depend largely on early initiation of therapy. On the basis of above discussions and key recommendations, a stepwise standardized diagnostic algorithm was proposed which would be used as a guiding tool for diagnosing patients with ATTR-CM across India. Fig. 7 shows the diagnostic algorithm including red flags and recommended tests. It should be noted that this is the first attempt to standardise the suspicion and diagnosis of ATTR-CM in India, however, there are currently no experimental data to support the algorithm.

6. Conclusion

ATTR-CM is a complicated and rare disorder that is often missed or misdiagnosed due to its heterogeneous nature of symptoms mimicking other cardiac conditions such as HF. Though its prevalence is reported all over the world, there is a lack of data from the Asian region, particularly in India. Additionally, there is a need to raise the awareness of this rare disorder among all patients and health care professionals. Guidelines for the diagnosis and management of ATTR-CM are available in the United States and Europe

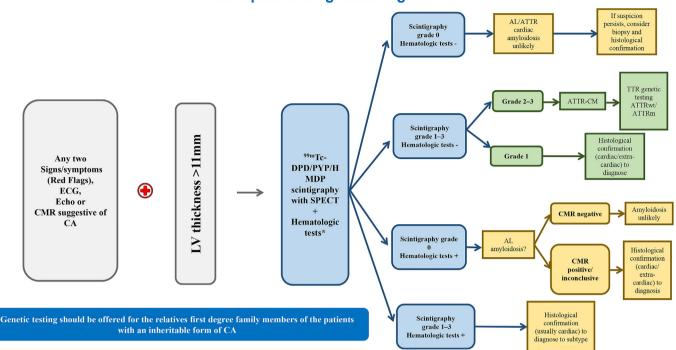

India Specific Diagnostic Algorithm

Fig. 7. India specific diagnostic algorithm for ATTR-CM NOTE: EMB is not recommended for ATTR-CM, though it can be helpful to confirm AL amyloidosis. *Serum free-light chain quantification and serum, and urine immunofixation. AL, light-chain amyloidosis; ATTR-CM, transthyretin amyloid cardiomyopathy; ATTRv, hereditary transthyretin amyloidosis; ATTRwt, wild-type transthyretin amyloidosis; CA, cardiac amyloidosis; CM, cardiomyopathy; CMR, cardiac magnetic resonance; ECG, electrocardiogram; ECHO, echocardiography; EMB, endomyocardial biopsy; LV, left ventricle;; 99mTc-PYP, technetium pyrophosphate; SPECT, single photon emission computed tomography; TTR, transthyretin; 99mTc-DPD/ PYP/HMDP, Technetium 3,3-diphosphono-1,2-propanodicarboxylicacid/pyrophosphate/hydroxy methylene diphosphonate.

while no such recommendations are available from the Asian region. It is expected that this expert opinion effort would bring standardization in the diagnosis of ATTR-CM which in turn would reduce morbidity and mortality with timely treatment.

Declaration of competing interest

None of the authors have any conflicts of interest to declare. All authors have received honorarium from Pfizer for their services as a member of the ATTR-CM Expert Panel Meeting.

Acknowledgements

The authors acknowledge Pfizer India for bringing the issue into notice among all and show keen interest to support them for the further steps to be taken in the respective direction. Pfizer was not involved in designing, writing and conceptualizing, editing, or final approval for publication of this manuscript. Medical writing services were provided by Indegene Pvt. Ltd, Bangalore, India and funded by Pfizer India.

References

- Witteles RM, Bokhari S, Damy T, et al. Screening for transthyretin amyloid cardiomyopathy in everyday practice. JACC Hear Fail. 2019;7(8):709–716. https://doi.org/10.1016/j.jchf.2019.04.010.
- Ruberg FL, Grogan M, Hanna M, Kelly JW, Maurer MS. Transthyretin amyloid cardiomyopathy: JACC state-of-the-art review. J Am Coll Cardiol. 2020;73(22): 2872–2891. https://doi.org/10.1016/j.jacc.2019.04.003 [Transthyretin].
- Zeldenrust SR, Benson MD. Familial and senile amyloidosis caused by transthyretin. Protein Misfolding Dis Curr Emerg Princ Ther. 2010:795–815. https:// doi.org/10.1002/9780470572702.ch36. Published online.

- González-López E, López-Sainz Á, Garcia-Pavia P. Diagnosis and treatment of transthyretin cardiac amyloidosis. Progress and hope. *Rev Española Cardiol.* 2017;70(11):991–1004. https://doi.org/10.1016/j.rec.2017.05.036. English Ed.
- Ruberg FL, Berk JL. Transthyretin (TTR) cardiac amyloidosis. Circulation. 2012;126(10):1286–1300. CIRCULATIONAHA.111.078915.
- Ma G. Hereditary ATTR amyloidosis: burden of illness and diagnostic challenges. Am J Manag Care. 2017;(23):S107–S112.
- Rapezzi C, Quarta CC, Obici L, et al. Disease profile and differential diagnosis of hereditary transthyretin-related amyloidosis with exclusively cardiac phenotype: an Italian perspective. *Eur Heart J.* 2013;34(7):520–528. https://doi.org/ 10.1093/eurhearti/ehs123.
- Arbustini E, Merlini G. Early identification of transthyretin-related hereditary cardiac amyloidosis. JACC Cardiovasc Imaging. 2014;7(5):511–514. https:// doi.org/10.1016/j.jcmg.2014.03.007.
- Donnelly JP, Hanna M. Cardiac amyloidosis: an update on diagnosis and treatment. Cleve Clin J Med. 2017;84:12–26. https://doi.org/10.3949/ CCJM.84.S3.02.
- Hawkins PN, Ando Y, Dispenzeri A, Gonzalez-Duarte A, Adams D, Suhr OB. Evolving landscape in the management of transthyretin amyloidosis. *Ann Med.* 2015;47(8):625–638. https://doi.org/10.3109/07853890.2015.1068949.
- Agarwal H, Ghosh T, Arava S, Ray R, Seth S. Cardiac amyloidosis in India: a clinicopathological study. J Pract Cardiovasc Sci. 2021;7(2):121. https://doi.org/ 10.4103/jpcs.jpcs_35_21.
- Ghosh S, Khanra D, Krishna V, Thakur AK. Wild type transthyretin cardiac amyloidosis in a young individual: a case report. *Medicine (Baltim)*. 2021;100(17), e25462. https://doi.org/10.1097/MD.000000000025462.
- Lane T, Fontana M, Martinez-Naharro A, et al. Natural history, quality of life, and outcome in cardiac transthyretin amyloidosis. *Circulation*. 2019;140(1): 16–26. https://doi.org/10.1161/CIRCULATIONAHA.118.038169.
- Rozenbaum MH, Large S, Bhambri R, et al. Impact of delayed diagnosis and misdiagnosis for patients with transthyretin amyloid cardiomyopathy (ATTR-CM): a targeted literature review. *Cardiol Ther.* 2021;10(1):141–159. https:// doi.org/10.1007/s40119-021-00219-5.
- Ladefoged B, Dybro A, Povlsen JA, Vase H, Clemmensen TS, Poulsen SH. Diagnostic delay in wild type transthyretin cardiac amyloidosis – a clinical challenge. *Int J Cardiol.* 2020;304:138–143. https://doi.org/10.1016/ j.ijcard.2019.12.063.
- Nativi-Nicolau JN, Karam C, Khella S, Maurer MS. Screening for ATTR amyloidosis in the clinic: overlapping disorders, misdiagnosis, and multiorgan

awareness. Heart Fail Rev. 2021. https://doi.org/10.1007/s10741-021-10080-2. Published online.

- Vera-Llonch M, Reddy SR, Chang E, Tarbox MH, Pollock M. The patient journey toward a diagnosis of hereditary transthyretin (ATTRv) amyloidosis. *Orphanet J Rare Dis*, 2021;16(1):1–11. https://doi.org/10.1186/s13023-020-01623-1.
- Garcia-Pavia P, Rapezzi C, Adler Y, et al. Diagnosis and treatment of cardiac amyloidosis: a position statement of the ESC working group on myocardial and pericardial diseases. *Eur Heart J.* 2021;42(16):1554–1568. https://doi.org/ 10.1093/eurheartj/ehab072.
- González-López E, Gallego-Delgado M, Guzzo-Merello G, et al. Wild-type transthyretin amyloidosis as a cause of heart failure with preserved ejection fraction. Eur Heart J. 2015;36(38):2585–2594. https://doi.org/10.1093/ eurheartj/ehv338.
- López-Sainz Á, de Haro-del Moral FJ, Dominguez F, et al. Prevalence of cardiac amyloidosis among elderly patients with systolic heart failure or conduction disorders. *Amyloid*. 2019;26(3):156–163. https://doi.org/10.1080/ 13506129.2019.1625322.
- Damy T, Costes B, Hagège AA, et al. Prevalence and clinical phenotype of hereditary transthyretin amyloid cardiomyopathy in patients with increased left ventricular wall thickness. *Eur Heart J.* 2016;37(23):1826–1834. https:// doi.org/10.1093/eurheartj/ehv583.
- Treibel TA, Fontana M, Gilbertson JA, et al. Occult transthyretin cardiac amyloid in severe calcific aortic stenosis. *Circ Cardiovasc Imaging*. 2016;9(8):1–10. https://doi.org/10.1161/CIRCIMAGING.116.005066.
- Castano A, Narotsky DL, Hamid N, et al. Unveiling transthyretin cardiac amyloidosis and its predictors among elderly patients with severe aortic stenosis undergoing transcatheter aortic valve replacement. *Eur Heart J.* 2017;38(38):2879–2887. https://doi.org/10.1093/eurheartj/ehx350.
- Bokhari S, Castaño A, Pozniakoff T, Deslisle S, Latif FMM. (99m)Tc-pyrophosphate scintigraphy for differentiating light-chain cardiac amyloidosis from the

transthyretin-related familial and senile cardiac amyloidoses. *Circ Cardiovasc Imaging*. 2013 Mar 1;6(2):195–201. https://doi.org/10.1007/978-1-4419-6848-7.5.

- Perugini E, Guidalotti PL, Salvi F, et al. Noninvasive etiologic diagnosis of cardiac amyloidosis using 99mTc-3,3-diphosphono-1,2-propanodicarboxylic acid scintigraphy. J Am Coll Cardiol. 2005;46(6):1076–1084. https://doi.org/ 10.1016/j.jacc.2005.05.073.
- Hutt DF, Fontana M, Burniston M, et al. Prognostic utility of the Perugini grading of 99m Tc-DPD scintigraphy in transthyretin (ATTR) amyloidosis and its relationship with skeletal muscle and soft tissue amyloid. *Eur Heart J Cardiovasc Imaging*. 2017;18(12):1344–1350. https://doi.org/10.1093/ehjci/ jew325.
- Gillmore JD, Maurer MS, Falk RH, et al. Nonbiopsy diagnosis of cardiac transthyretin amyloidosis. *Circulation*. 2016;133(24):2404–2412. https://doi.org/ 10.1161/CIRCULATIONAHA.116.021612.
- Maurer MS, Elliott P, Comenzo R, Semigran MRC. Addressing common questions encountered in the diagnosis and management of cardiac amyloidosis. *Circulation*. 2017;135(14):1357–1377. https://doi.org/10.1161/CIRCU-LATIONAHA.116.024438 [Addressing].
- Conceição I, Coelho T, Rapezzi C, et al. Assessment of patients with hereditary transthyretin amyloidosis-understanding the impact of management and disease progression. *Amyloid.* 2019;26(3):103–111. https://doi.org/10.1080/ 13506129.2019.1627312.
- Maurer MS, Bokhari S, Damy T, et al. Expert consensus recommendations for the suspicion and diagnosis of transthyretin cardiac amyloidosis. *Circ Hear Fail*. 2019;12(9). https://doi.org/10.1161/CIRCHEARTFAILURE.119.006075.
- Kittleson MM, Maurer MS, Ambardekar A V., et al. Cardiac amyloidosis: evolving diagnosis and management: a scientific statement from the American heart association. Circulation. Published online 2020:E7-E22. doi:10.1161/ CIR.000000000000792.