RESEARCH ARTICLE



Chewing through the Miocene: an examination of the feeding musculature in the ground sloth *Hapalops* from South America (Mammalia: Pilosa) [v1; ref status: indexed, http://f1000r.es/2pu]

Virginia L. Naples¹, Robert K. McAfee²

¹Department of Biological Sciences, Northern Illinois University, Illinois, 60115, USA ²Department of Biological & Allied Health Sciences, Ohio Northern University, Ada, Ohio, 45810, USA

First published: 04 Apr 2014, 3:86 (doi: 10.12688/f1000research.3282.1) Latest published: 04 Apr 2014, 3:86 (doi: 10.12688/f1000research.3282.1)

Abstract

Hapalops, a smaller-sized and early sloth of the Megatheroidea, appeared in the middle Miocene Santa Cruz formation of Argentina. This genus is part of the group from which later, larger megatheroids arose, i.e., Nothrotheriops and Megatherium. Many cranial characters support this idea; however Hapalops is not merely a smaller antecedent of the later forms. Specifically, Hapalops retains short anterior caniniform teeth, and a temporomandibular joint elevated above the cheek tooth row; a combination distinct among sloths. An elevated temporomandibular joint occurs in Bradypus, a tree sloth with anterior chisel-shaped teeth instead of caniniforms, and the tree sloth Choloepus, which is aligned with the megalonychids, has anterior caniniforms. Hapalops has an elongated zygomatic ascending process that is reminiscent of that in *Bradypus*; however, the Bradypus skull is extremely foreshortened while that of Hapalops is elongated, as in nothrotheres, but not deepened as in megatheres. Previous work identified many sloth cranial character complexes, and functional limitations on skull feature combinations. The unique Hapalops character patterns indicate a selective feeder with a mediolaterally oriented grinding stroke during mastication.

Article Status Summary

Referee Responses

Referees	1	2
v1 published 04 Apr 2014	report	report

- 1 Jennifer White, East Stroudsberg University USA
- 2 David Burnham, University of Kansas USA, Joshua Schmerge, University of Kansas USA

Latest Comments

No Comments Yet

Corresponding author: Robert K. McAfee (rkmcafee@gmail.com)

How to cite this article: Naples VL and McAfee RK (2014) Chewing through the Miocene: an examination of the feeding musculature in the ground sloth *Hapalops* from South America (Mammalia: Pilosa) [v1; ref status: indexed, http://f1000r.es/2pu] *F1000Research* 2014, 3:86 (doi: 10.12688/f1000research.3282.1)

Copyright: © 2014 Naples VL and McAfee RK. This is an open access article distributed under the terms of the Creative Commons Attribution Licence, which permits unrestricted use, distribution, and reproduction in any medium, provided the original work is properly cited. Data associated with the article are available under the terms of the Creative Commons Zero "No rights reserved" data waiver (CC0 1.0 Public domain dedication).

Grant information: The author(s) declared that no grants were involved in supporting this work.

Competing interests: The authors declare that there are no competing interests for this work.

First published: 04 Apr 2014, **3**:86 (doi: 10.12688/f1000research.3282.1) First indexed: 11 Jun 2014, **3**:86 (doi: 10.12688/f1000research.3282.1)

Introduction

The Xenarthra has two divisions, the Cingulata and the Pilosa. The cingulates have carapaces, i.e., the extinct glyptodonts and giant armadillos, and the living armadillos. Pilosans instead are covered with hair, although some retain bony dermal ossicles. This group contains sloths and anteaters with strikingly different body forms and habits. Four sloth families have extinct representatives, the Mylodontidae, the Megalonychidae, the Megatheriidae and the Nothrotheriidae, and one has only extant members, the Bradypodidae. The anteaters are united in a single family, the Myrmecophagidae (Scott, 1937; Simpson, 1945; McKenna & Bell, 1997).

Many early sloths were small and appeared in the Oligocene already as obligate herbivores, albeit retaining morphologic influences from insectivorous or myrmecophagous antecedents. Myrmecophagy specializations in sloth progenitors have been suggested as restricting later group members from developing a feeding apparatus typical of other herbivores (Winge, 1941; Hirschfeld & Webb, 1968; Patterson & Pascual, 1972; Hirschfeld, 1976; Webb, 1985). Some more unusual herbivore characters inherited by sloths are: (1) narrow, greatly elongated skulls, (2) zygomatic arches missing the anteroposterior jugal-squamosal temporal process connection, (3) decreased numbers and types of teeth, (4) simplified shapes for retained teeth, (5) enamel loss, (6) ever-growing teeth, (7) fewer anterior teeth, and (8) a small buccal opening. All of these characters, advantageous to myrmecophages, are disadvantageous to the typical herbivore condition. Another important character inferred in extinct sloths because of their large hyoid apparatuses (Naples, 1987; Naples, 1989), and by comparison with Recent tree sloths (Naples, 1986) and xenarthran anteaters, are large, long and highly mobile tongues which are also characteristic of insectivorous forms (Owen, 1862; MacAlister, 1875; Reeve, 1940; Montgomery, 1985; Naples, 1999).

Xenarthrans also vary widely in cranial specializations, perhaps reflecting bulk versus selective feeding strategies. Characters typifying bulk feeding, as in *Lestodon* and *Glossotherium*, include a wide a muzzle and predental spout. Sloths considered selective feeders have narrow muzzles and predental spouts longer than wide, such as the scelidotheres (Bargo *et al.*, 2006a; Bargo *et al.*, 2006b). Further specialization for aquatic feeding is noted for *Thalassocnus* (Muizon *et al.*, 2004).

In spite of an odd herbivore morphology, the combined structural and functional features among sloth lineages succeeded sufficiently to permit small sloths to evolve into moderate and large forms. Megatheroids display this tendency most strikingly, with genera ranging from small (sheep-sized) early genera such as *Hapalops*, to moderate (bear-sized) forms such as *Nothrotheriops*, and finally, to the giant (elephant-sized) megatheres such as *Megatherium* and *Eremotherium*. Recent tree sloths are obligate suspensory arboreal folivores, whereas extinct sloths are considered "ground" sloths. The unique inverted tree sloth locomotion pattern has been cited as evidence of a close phylogenetic relationship between these genera (Webb, 1985). However, uniting the tree sloths in Bradypodidae is now viewed as incorrect, with each genus taxonomically distinct at the family level (Patterson & Pascual, 1972; Webb, 1985; Gaudin, 2004). As such, *Bradypus* is retained within Bradypodidae while Choleopus is in Megalonychidae. Extinct sloths have been divided into four families, Megalonychidae, Megatheriidae, Nothrotheriidae and Mylodontidae, although these associations partially assume that all are terrestrial (Gaudin & McDonald, 2008). However, some of the small sized extinct species including Hapalops, may have been at least partially arboreal (White, 1993; Pujos et al., 2007). Larger sloths, such as Nothrotheriops, might have been semiarboreal, or as capable of climbing as are bears. Perhaps the young of even the largest species could climb. The living South American Andean spectacled bear, Tremarctos ornatus, may weigh up to 80 kilograms. It is the most arboreal ursid, living mostly in trees, including building nests and sleeping arboreally (Nowak, 1999). Other authors also suggest that some extinct sloths might have been arboreal (Anthony, 1916; Matthew & Paula Couto, 1959; Romer, 1966; Hirschfeld & Webb, 1968; Paula Couto, 1971; Mayo, 1980; Scillato-Yane, 1980; Coombs, 1983; Sherman, 1984; Hirschfeld, 1985; Webb, 1985; White, 1993; Pujos et al., 2007).

Many mammalian insectivorous or omnivorous basal stocks evolved specialized lineages; therefore, it is unsurprising that at least one xenarthran group gave rise to herbivorous forms (Winge, 1941; Janis *et al.*, 1998). However, fossil record gaps prevent direct observation of such changes, and the four fossil sloth families are distinct from their earliest appearance. Lacking direct evidence, reconstruction of morphologies that allowed sloth divergence may be modeled by study of evolutionary trends in known xenarthran lineages. Goals of this study include identification of related structural characters, their association into functional complexes, and evaluation of the potential feeding habits of *Hapalops*.

Materials and methods

Studies of Hapalops are often hampered by taxonomic issues as over twenty species were historically assigned to the genus (De Iuliis and Pujos, 2006). Many such species were created with little diagnostic description or character explanation (Ameghino 1889; Scott, 1903-1904; Hirschfeld, 1985). Therefore, a contemporary taxonomic revision will likely result in a reduced number of Hapalops species. As review and revision of the systematics of Hapalops and closely related taxa is beyond the scope of this paper, only currently identified generic characters are recognized here. Typical Hapalops species features were grouped to establish an overall generic level character suite. Anatomical reconstructions were also created as a means of studying other extinct sloths (Naples, 1987; Naples, 1989; Naples, 1990; Muizon et al., 2004; Bargo et al., 2006b), especially when complete specimens were unavailable. Additionally, the variability among Hapalops specimens studied here is less than what is considered intraspecific variation among anatomical characters in a single living species.

Specimens examined were skulls and jaws of *Hapalops* from the Field Museum of Natural History, Department of Geology, the Museum of Natural History at the University of Kansas, and the American Museum of Natural History. All specimens (Table 1) were considered "adult", based on partial sutural fusion, cortical bone density, and being in the largest size range (Naples, 1982; Anderson & Handley, 2001). Cranial scars indicating origin and insertion of facial, masticatory, lingual, pharyngeal, cervical, intrinsic and extrinsic back muscles were examined.

Table 1. *Hapalops* **specimens examined for this study.** The names of museums are represented by the following acronyms: American Museum of Natural History (AMNH), Field Museum of Natural History (FMNH) and University of Kansas Natural History Museum (KU).

Museum	Genus and species name	Specimen number	Elements examined
AMNH	Hapalops brachycephalis	9176	Skull
AMNH	Hapalops rectangularis	9222	Mandible
FMNH	Hapalops reutmeyeri	P13141	Skull
FMNH	Hapalops elongatus	P13138	Skull
FMNH	Hapalops elongatus	P13145	Skull
FMNH	Hapalops elongatus	P13133	Skull and mandible
FMNH	Hapalops elongates	P13121	Mandible
FMNH	Hapalops sp.	P13278	Skull
FMNH	Hapalops sp.	P13122	Skull and mandible
FMNH	Hapalops sp.	P13136	Mandible
FMNH	Hapalops reutmeyeri	P13130	Mandible
FMNH	Hapalops longiplatus	P13143	Mandible
KU	Hapalops reutmeyeri	KU 145120	Skull and mandible
YPM	Hapalops longiceps	15523	Skull and mandible

Study of soft tissues of living species allows modeling of patterns in related extinct species, permitting a hypothetical soft tissue reconstruction, and therefore, an estimate of the appearance and function of tissues of fossils. Tree sloth muscles, which show convergent patterns, were identified by tracing innervations during dissection of preserved specimens of Bradypus and Choloepus (Naples, 1985a; Naples, 1985b). As the closest living relatives to extinct sloths, we use them to infer similar muscle arrangement patterns despite their disparate phylogenetic associations (Gaudin, 2004). Terminology agrees with prior studies of tree sloths and fossil sloths (Naples, 1982; Naples, 1986; Naples, 1987; Naples, 1989), as well as the Nomina Anatomica Veterinaria (2005). Muscle and muscle segment names have been homologized with those in the older literature, and references to muscle heads or slips indicate origins and insertions, respectively, for muscles composed of more than one part or belly.

Additionally, dental occlusion, wear and mandibular movement patterns were determined and compared to those of *Bradypus*, *Choloepus*, *Eucholaeops*, *Nothrotheriops* and *Thalassocnus* (Naples, 1982; Naples, 1985a; Naples, 1987; Naples, 1995; Muizon *et al.*, 2004; Bargo *et al.*, 2009). No *Hapalops* crania or mandibles were sufficiently complete or uncrushed to allow articulation, and few cranial and mandibular specimens were unequivocally associated. Therefore, the illustrations have been drawn as composites, approximating cranial feature relationships as they would have been in the intact sloth. All illustrations were drawn by one of the authors (VLN).

Results

Cranial osteology

Sloth crania differ from those of other xenarthrans in having: (1) reduced edentulous premaxillae that may retain unfused sutures

even in aged adults, (2) elongated maxillae, (3) zygomatic arches with elaborated ascending and descending jugal processes, (4) pterygoid bones elongated into flanges or inflated sinuses, (5) fused mandibular symphyses lacking sutural traces, and (6) an elongate predental spout. These characters show different forms, and not all occur in all sloths. Nevertheless, previous sloth cranial studies (Naples, 1982; Naples, 1987; Naples, 1990) showed characters associated into complexes or suites. Although *Hapalops* shows many such sloth synapomorphies, this genus also displays unique character complexes indicative of the transitions necessary to revert to an herbivorous lifestyle.

Dorsal and lateral view characters

Premaxilla-Sloth skulls show great shape diversity, but in the earliest genera, as well as some later forms, they tend to be elongate, as is the case for Hapalops (Figure 1, Figure 2). Premaxillae are rarely preserved and, even if present, generally not in situ, although one Hapalops reutmeyeri specimen (KU 145120) shows intact premaxillae loosely articulated to the maxillae. Dorsally, these bones are narrow, elongate, pointed anteriorly, and perforated by a premaxillary foramen. They widen posteriorly to equal the nasals at the dorsal premaxillary-nasal suture, characterized by a simple, straight abutting joint. Sloths have sometimes been restored with a bony extension forming a nasal ring from the premaxillae dorsally to the nasals (Wible et al., 1993; Bargo et al., 2006b); confirmed in *Mylodon* [=Grypotherium] darwini, a sloth with very large nasal openings (Reinhardt, 1879). No specimen we examined has this area preserved. In Hapalops the anterior ends of the ventral, horizontal portion of the premaxillae are shallow, and curve upward (Figure 1B). They are slightly rugose, indicating the presence of an anterovertical nasal extension and large nasal openings, typical of all sloths and anteaters (Naples, 1982; Naples, 1985a; Naples, 1999). The interpremaxillary sutures remain unfused, even in adults

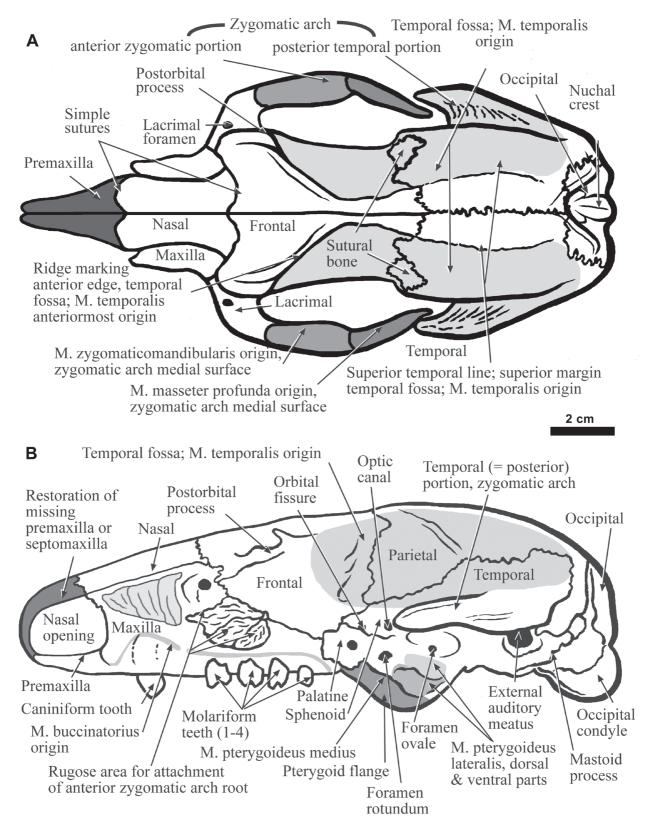

Figure 1. The skull of *Hapalops*, dorsal view (**A**) and lateral view (**B**), with skeletal and dental features discussed in the text labeled. The scars of muscle origin are shown by shaded areas. The anterior portion of the zygomatic arch has been removed from **B** to show the rugosity of the articular surface, and to reveal structures on the side of the skull that would otherwise be hidden.

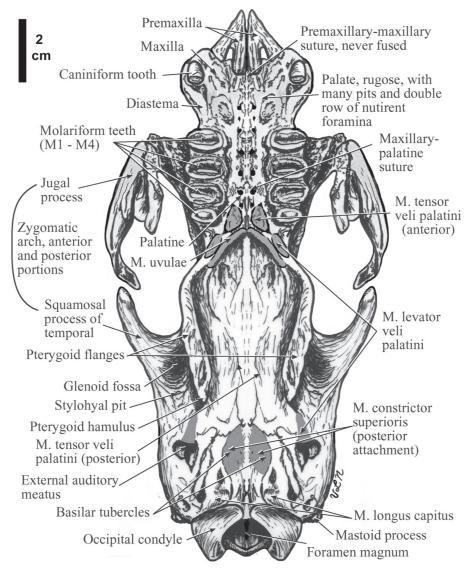

Figure 2. The ventral view of the skull of *Hapalops* is shown with osteolgical and dental features discussed in the text labeled and the scars of origin and insertion of muscles shaded.

where most other sutures are fused, and in some cases, at least partially obliterated. Extreme premaxillar slenderness contributed to distortion of available specimens; therefore, these bones have been idealized in illustrations of the reconstructed skull (Figure 1, Figure 2).

The premaxilla is attached only to the palatal and slightly to the lateral portions of the maxilla, although the missing vertical portion, sometimes also termed a septomaxilla, is represented by a shaded area in Figure 1B (Wible *et al.*, 1993). The skull slopes gently posterodorsally from the nasals, unaltered by the bulges for the anterior zygomatic arch root and the postorbital process. A slight dorsal parietal swelling in some specimens allowed for a larger braincase. The occiput is gently rounded, the occipital condyle profile round, and the condyles almost entirely ventral to the skull.

Nasal—Dorsally (Figure 1A), the nasal is an elongate rectangle, flared slightly posteriorly with the widening of the anterior zygomatic arch root and slightly pointed anteriorly. The anterior edges are roughened, as for attachment of a bony premaxilla and/or septomaxilla. Posteriorly, the nasofrontal suture is curved, simple and convex, and lack the interdigitating complexity that increases surface area in most sutures to allow stronger bone-bone junctions (Herring, 1972; Herring & Teng, 1995). Anteriorly each shows a convex mediolateral curve and slight depression of the internasal suture.

Frontal—This bone approximates a rectangle dorsally (Figure 1A), and the simple, straight interfrontal suture remains unfused and visible in specimens of all ages. Anteriorly, the frontals flare broadly to form the anterior origin for the zygomatic arch. Further posteriorly, a second frontal bulge forms the short, rounded overhanging postorbital process bearing an anteroposteriorly elongated depression housing the large and obvious cranial foramina, including the foramen rotundum, sphenoidal fissure and the optic canal (Figure 1B). In some specimens, a prominent ridge posterior to the postorbital

process makes a broadly curved "V" with the apex pointing posteriorly. This shape forms the anterior margin of the extensively variable M. temporalis origin (Figure 1). In some specimens, the "V" points posteriorly along the parietals, producing an elevated sagittal table. In other specimens, a narrow sagittal crest occurs even though the "V"-shaped ridge does not. Alternately, there is no sagittal crest. These differences reflect the relative degree of development of the anterior limit of the temporal fossa, and therefore, the anterior extent of the M. temporalis. Such differences may result from age or sex differences, or possibly species level differences.

Parietal—This bone curves in a gentle convexity for the laterally bulging braincase, the widest skull region in dorsal view (Figure 1A). The parietal-temporal suture shows a raised ridge, and the typical convoluted mammalian pattern (Figure 1B). Laterally, the bone bulges posterodorsally. Most of the temporal fossa, *i.e.* the M. temporalis origin, is from the outer temporal surface, marking the dorsal boundary of muscle's origin. Animals with a farther lateral superior temporal line are probably younger, even though they may be adult in size and overall skull shape (Naples, 1982; Anderson & Handley, 2001).

Occipital—This bone is visible dorsally, and the parieto-occipital suture is complex and "C"-shaped, with a posterior facing open end. Dorsally, the occipital condyles are invisible (Figure 1A). This bone bears markings for muscles originating on the prominent nuchal crest, *i.e.* those that control the position of the head on the neck.

Maxilla—The bone forms much of the skull anterolaterally, and bears the upper dentition (Figure 1, Figure 2). It has a rounded,

rugose lateral projection with many pits and projections that attach to the jugal bone. The maxillary-frontal suture is complex.

Lacrimal—This bone is a prominent and rounded, rectangular shape on the lateral skull surface, ventral to the nasal and frontal (Figure 1). It has a prominent lateral-facing lacrimal foramen, a feature shared by sloths and anteaters, but not obvious in other xenathrans or other mammalian orders.

Jugal (= Malar, Zygomatic)—This bone forms the anterior part of the zygomatic arch (Figure 1, Figure 3). Many specimens examined here, as is common in fossil sloths, lack the anterior zygomatic arch root. This large and slender projection is vulnerable to breakage during fossilization, and the maxillolacrimal-jugal suture never fuses, even in the oldest and largest adults. Because this connection is weak, the entire jugal is typically lost. In contrast, in most mammals, the maxillolacrimal-jugal suture fuses, and therefore a portion of the anterior root of the zygomatic arch usually remains attached to the skull, even if the middle region is broken, crushed or missing.

The zygomatic arch lacks an anteroposterior bony connection in *Hapalops*, as in the living tree sloths *Bradypus* and *Choloepus*, and some of the smaller extinct genera [(Matthew & Paula Couto, 1959; Paula Couto, 1971; Naples, 1982) Figures 1A; 3]. In living forms, the anterior portion is bound to the posterior (*i.e.*, the anteriorly projecting process of the temporal bone) by a ligamentous sheet; therefore a similar connecting ligament has been restored in *Hapalops*. The jugal in this sloth shows both dorsal and ventral processes. The dorsal process is elongate and posterodorsally oriented,

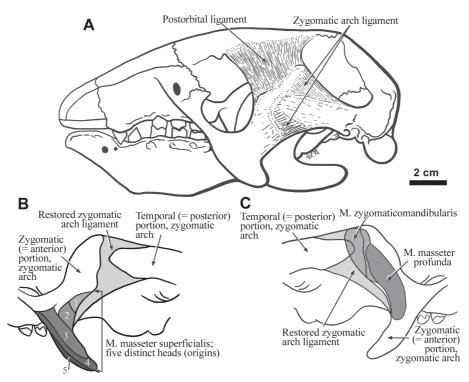

Figure 3. The cranium of *Hapalops* in lateral view showing the restored cranial ligaments (**A**). Enlargements of the lateral (**B**) and medial (**C**) surfaces of both the anterior and posterior portions of the zygomatic arch in *Hapalops* are also shown, along with the zygomatic arch ligament, and the locations of the scars of muscle and muscle head origins that are indicated by differentially shaded areas.

as in *Bradypus*. The ventral process has lateral rugosities and depressions for origin of the M. masseter superficialis heads (Figure 3B). The medial zygomatic surface is rugose, with several depressions, reflecting the origin of the M. masseter profunda and the M. zygomaticomandibularis (Figure 3C). The latter likely also arose, in part, from the anteroposterior connecting ligament, as well as from an anteromedial depression of the anteriorly projecting squamosal process of the temporal. This arrangement allows the zygomatic arch to act as a single functional unit, as in other mammals.

Sphenoid—This bone is often considered to consist of several elements, including orbitosphenoid, alisphenoid, presphenoid and basisphenoid (Wible & Gaudin, 2004). However, in *Hapalops*, all of these fuse, or are indistinguishable in available specimens. In juvenile tree sloths these bones are distinct, with the orbito- and alisphenoid visible laterally, and the pre- and basisphenoid visible ventrally. The composite bone occupies the ventral portion of the lateral skull wall, including the orbit posteriorly and the anterior and ventral portion of the temporal fossa. It meets its opposite at the ventral midline posterior to the choanae. The four major foramina of the orbital region pass through this bone (Figure 1B).

Palatine—This bone forms the anterior portion of a thin flange extending ventrally, which is completed posteriorly by the pterygoid and dorsally by the orbito- and alisphenoid components of the composite sphenoid (Figure 1B, Figure 2). In previously published literature, these projections have been designated as pterygoid flanges, because those bones constitute the greater portion of this feature (Parker, 1885; Naples, 1982; Gaudin, 2004).

Pterygoid—This bone extends ventrally as a thin flange posteriorly from the anterior palatine and alisphenoid portions of the sphenoid (Figure 1B, Figure 2). It serves as the origin for the M. pterygoideus medialis and the M. pterygoideus lateralis, upper and lower slips.

The flanges are elongate, but not inflated in *Hapalops*, as in the tree sloth, *Bradypus* (Naples, 1982).

Temporal—This element has small squamous and large zygomatic portions, with an anterior process forming the posterior zygomatic arch root. The anterior tip, medial and lateral margins of the process are sharp. A lateral triangular concavity renders the process wedgeshaped (Figure 1B). A dorsal triangular concavity also serves as the origin of the most posteroventral fibers of the M. temporalis (Figure 1A). It flares to the widest point at the widest part of the braincase. Ventral to the posterior zygomatic root merging with the braincase is the large, external auditory meatus, which has a large, rounded, laterally facing opening ventral to the posterior zygomatic root origin. The mastoid process is a broad descending projection with a pointed tip, near the posterior aspect of the skull.

Character of cranial sutures in Hapalops

Most mammalian sutures are complex; however, in *Hapalops*, the interpremaxillary, premaxilla-nasal, and the nasal-frontal sutures are simple, abutting approximately linearly. Retaining these open sutures, even in aged adults, appears to be common in sloths. However, not all of the sutures in *Hapalops* are simple in structure. The most anterior suture showing the typical complexity is the frontoparietal. In one specimen (FMNH P13141), bilateral sutural bones occur between the frontals and parietals, further increasing sutural complexity in this area [(Herring, 1972; Herring, 1974; Jaslow, 1989; Jaslow, 1990; Herring & Mucci, 1991; Herring & Teng, 1995; Herring, 1997) Figure 1]. Other, especially more posterior sutures, become increasingly complex.

Ventral view characters

Palate—The anterior premaxillary portion is pointed and narrow, widening greatly at the maxillary suture anterior to the caniniform tooth alveoli (Figure 2, Figure 4A). Posterior to the caniniforms the

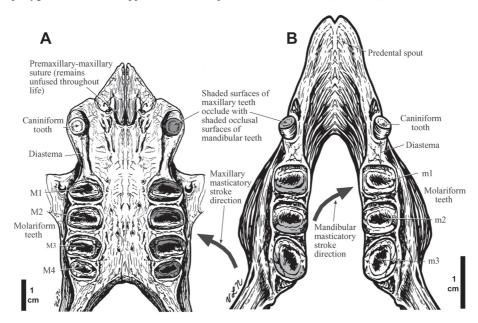

Figure 4. The maxillary (A) and mandibular (B) dentitions of *Hapalops* are shown. The shaded and unshaded surfaces of maxillary teeth occlude with corresponding surfaces of mandibular teeth. Arrows indicate the orientation of the masticatory power stroke which emphasizes the mediolateral component of mandibular movement.

palate constricts, widening again anterior to the molariform toothrow. The hard palate ends at the posterior margin of the last upper molariform. It is rugose, with many pits and nutrient foramina in a double row parallel to the midpalatal suture. In some specimens the medial suture is partially fused, and when so, it is complex. The palate narrows posteriorly, ending in a "C" shape with the open ends posterior at the choanae (Figure 2). The origin scar of M. uvulae is a pair of elongate ridges anterior to the posterior margin of the bones that mark the anterior soft palate edge, which continues farther posteriorly. The pterygoid hamulus is a small tubercle for the anterior origin of M. constrictor superioris, which may continue posteriorly along the ventral margin of the pterygoid flanges, although the continuation of this attachment is indistinct. Space between the palatine and pterygoid flanges is wide for the length of the region. The maxillary-palatine suture is only sometimes discernible. Anterior to the ridges and medially, two elongate depresssions serve as the anterior origins of M. tensor veli palatini. In specimens with wellpreserved interpterygoid regions, a pair of large depressions with anteroposteriorly oriented long axes occurs medial to the palatinepterygoid suture. Posterior to these depressions is a second shallower pair. Farther posteriorly is a pair of raised rounded ridges that are the M. tensor veli palatini origins. A second pair of rugose oval depressions with anteroposterior long axes occurs posterior to the tensor veli palatini ridges where the M. levator veli palatini inserts.

Temporal—The glenoid fossae are smooth, ovate depressions with mediolateral longer axes, and without prominent pre- or postglenoid processes. Anterior to the external auditory meatus is the elongate insertion scar for the posterior slip of M. levator veli palatine (Figure 2).

Basioccipital—On either side of the midline is the roughened raised basilar tubercle that continues posteriorly as a ridge ending immediately anterior to the raised lip of the anterior edge of foramen magnum (Figure 2). This feature is the posterior origin of M. constrictor superioris. Posterolateral to the tubercles and anterior to the occipital condyles is an ovate depression for the M. longis capitis insertion. The foramen magnum is a large oval with a horizontal longer axis. It opens posteroventrally, and is most visible ventrally. There are no tympanic bullae. There is a prominent stylohyal pit, which serves as the stylohyoid bone articulation. The stylohyal pit is far posterior on the skull, anterior to the lateral aspects of the occipital condyles. The prominent mastoid processes are lateral to this feature.

Occipital view characters

The nuchal crest is prominent with deep, triangular scars for insertion of the M. trapezius; a broader, shallower depression is the insertion of the M. splenius capitis, and posteroventrally a sharpedged process is the M. sternocleidomastoideus origin (Figure 5). Ventral to the nuchal crest are roughened scars for insertion of the M. semispinalis capitis, M. rectus dorsalis posterior major et minor, and the M. obliquus capitis cranialis. Scars for the M. rectus capitis lateralis insertion occur lateral to the M. rectus dorsalis posterior major et minor insertions. The posteromedial aspect of the descending ridge, the M. sternocleidomastoideus origin, shows a small oval depression bounded by a roughened ridge; this is the origin of the M. digastricus posterior belly. The occipital condyles are large for the skull size, as is common in long headed sloths. They are widely spaced mediolaterally, with the rounded articular surfaces extending dorsally beyond the vertical, covering about 200 degrees. Condylar convexity in the horizontal plane allows about 150 degrees of mediolateral head movement.

Character of sloth dentition: Maxillary

Sloths have ever-growing teeth. Hapalops has a dental formula reduced compared to other mammals, but with the maximum number of tooth types for sloths; anterior upper and lower caniniform and four upper and three lower molariform teeth (Figure 4). The upper caniniforms are rounded, recurved triangles with a single flat wear facet facing posteriorly (Figure 1B). Sloth teeth lack enamel, but have a harder outer and a softer inner dentine layer, with central tooth basins formed from wear (Naples, 1987). The caniniforms occur at the widest part of the palate, with roots large enough to cause labial bulges in the maxilla. A diastema separates these teeth from the more posterior molariforms. The first molariform is a rounded rectangle, wider labiolingually. The harder outer dentine "shell" is thinner than that of the caniniform, and the central basin is approximately transverse; slightly more anterior lingually (Naples, 1982; Naples, 1987; Naples, 1990). In our specimens, the harder outer dentine was worn through into the softer inner layer, as is true

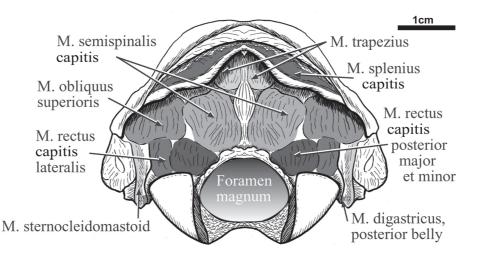

Figure 5. The skull of Hapalops is shown in occipital view. Scars of origin of the suboccipital muscles are indicted by shading.

in all but the youngest sloths (Naples, 1982; Naples, 1987). Flat wear surfaces angled anterodorsally and posterodorsally occur on both anterior and posterior faces of the first three molariforms. The second molariform is also a rounded rectangle, separated from the first by approximately 25% of the anteroposterior length of the first tooth, a spacing also shown between the more posterior molariforms. The second molariform is the largest, approximately rectangular, but with more rounded anterior and labial faces. The third molariform is a more rounded trapezoid than the first two, with the widest face anterior. In several specimens, the central basin is directly transverse rather than slightly anterior labially. The fourth molariform occlusal surface is half the anteroposterior diameter of the third, and about 80% as wide, with a single large anterodorsal wear facet and a smaller posterodorsal one. Even though the molariforms are different in size and labiolingual width, the interdental palatal width is equal anteroposteriorly. Occlusion in Hapalops (Figure 4) resembles that in Choloepus (Naples, 1982).

The mandible: bony features, muscle scars and dentition

Dorsal view characters-The predental spout dorsal edge is sharp, and the outer surface rugose (Figure 4B) with a smooth lingual "U-shaped" depression. The symphysis is broadly fused and anteroposteriorly deep, with no traces of the intermandibular suture. There is a shallow depression anterior to the lower caniniform, to accommodate the tip of the upper caniniform at full dental occlusion. It is a small, triangular-shaped area, with the apex directed anteriorly. There is a flattened rugose area between the caniniform tooth and the first molariform, *i.e.*, the diastema. The dorsal surface of the bone surrounding the molariforms is slightly roughened and more porous than that on the labial or lingual aspects of the mandible. A depression dorsal to the M. buccinator attachment marks the gingival attachment, and parallels the toothrow lateral to the molariform alveoli (Figure 6A). The alveoli are bounded labiolingually by sharp ridges that converge and continue posteriorly as a single, sharpedged ridge, lingual to the coronoid process. The coronoid process is thicker anteriorly, and thins posteriorly. The mandibular condyles are ovoid, with a greater lingual flare and a gentler lingual slope.

Lateral view characters-In profile, the dorsal surface of the predental spout varies from rounded to a sharply pointed anterior tip (Figure 6), and is elevated at an anteriorly directed angle from the dentition. Especially marked in specimens with rounded, blunt anterior predental spout profiles (AMNH 9222 and KU 145120), a shallow "V-shaped" notch occurs on the anterodorsal tip when the mandible is viewed anteriorly. Regardless of shape, a thickened bony border reinforces the dorsal rim (Figure 4B). Ventral to the rim, the spout shows a slight concavity (Figure 4B; Figure 6A), as seen in other sloths with caniniforms laterally displaced from the main axis of the tooth-row (McAfee, 2007). The shallow depression for the upper caniniform is also visible labially. About halfway between the tip of the spout and the caniniform is a large mental foramen; a smaller, additional one sometimes occurs near the tip (Figure 6A). These openings allow passage of one or more large mental nerve branches that innervate a large, flexible lower lip. The ridged, thick dorsal boundary of the spout continues posteriorly the length of the toothrow. Ventral to it is a deep depression between the caniniform and first molariform that ends in a ridge formed by the root of the posterior portion of the first molariform (Figure 4B). This tooth is tilted at 30 degrees anterior to vertical.

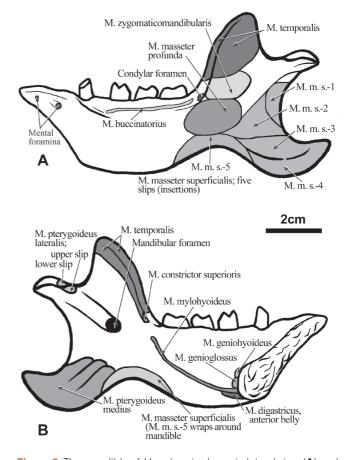

Figure 6. The mandible of Hapalops is shown in lateral view (A) and lingual view (B). The scars of muscle origin and insertion are labeled and shaded.

The posterior ridge border is bounded by a second, smaller depression. A second similarly inclined ridge occurs labial to the bulge of the second molariform, followed by a shallower depression anterior to the third tooth. The ridge labial to the third molariform is less pronounced, and more vertical than previous ones. Grooved ventral borders of the depressions mark the labial attachment of the oral gingiva, underlain by the M. buccinatorius (Figure 6A). Posterior to the posterior end of this scar, at the base of the coronoid process, and posterior to the third tooth, is a large elongate and oval condylar foramen with a labially directed opening (Figure 6A). This character is an autapomorphy for sloths, and among other mammals has only been observed in the platypus, Ornithorynchus aculeatus (personal observation). The coronoid process is large and broad anteroposteriorly, with a convex anterior edge and a rounded apex. The posterior face descends to a broad, shallow condylar notch. A ridge that continues dorsally along the labial surface begins dorsal to the condylar foramen, parallels, and then moves onto the leading edge. A second ridge runs dorsally, parallel to the more anterior one. A third ridge marks the posteroventral boundary of the M. temporalis insertion, from opposite the toothrow level to slightly dorsal to the coronoid notch (Figure 6A).

The mandibular condyle is gently convex, with some articular surface visible labially (Figure 6A). A labial ridge from the posterior edge buttresses the condyle, extending anteroventrally, fading

labially. Depressions and rugosities, separated by ridges, mark labial masticatory muscle insertions. The angular process is large, convex ventrally, and projects posteriorly farther than the condyle. The dorsal aspect is ovate, with the long axis anterolateral to posteromedial. The articular surface with the glenoid fossa is convex, and "C-shaped" with the open arms facing anteriorly.

Lingual view characters-As in other sloths, the mental symphysis in Hapalops is fused (Figure 4B). Nevertheless, fossil sloth mandibles are often represented by a single ramus, with the break at or near the symphysis, perhaps because despite its robustness, it is weaker than the mandibular body housing the large ever-growing molariforms. The symphysis is thick in cross-section, particularly ventrally, thinning dorsally, toward the anterior tip of the spout. The mandibular lingual surface is smooth, although marked by the mylohyoid line, the M. mylohyoideus origin from the posterior symphysis, level with the mental spine. It trends posterodorsally, ending posteriorly ventral to the tubercle where the anterior M. constrictor superioris originates. Posterior to the last molariform, this tubercle may continue anteroposteriorly as a ridge, projecting lingually at the base of the anterior part of the coronoid process (Figure 6B). A third ridge marks the posteroventral boundary of the M. temporalis insertion from opposite the toothrow to slightly dorsal to the coronoid notch. The lingual coronoid surface bears anterior and posterior insertion scars for M. temporalis slips (Figure 6B). The M. pterygoideus medius insertion is large, and occupies most of the angular process. Unusual in comparison to other sloths, in *Hapalops* this region is subdivided by two posteroventrally curving parallel ridges.

Posterior to the coronoid notch, the mandibular condyle is convex. The ventral articular surface, visible lingually, is sculpted by rugose, dorsal and ventral ovoid insertion scars with longer anteroposterior axes; the lower more elongate, for the M. pterygoideus lateralis. In some cases, the lower scar is oriented toward the groove that leads anteriorly to the mandibular foramen. This unusually large foramen is a sloth autapomorphy, and in *Hapalops* a broad, deeply incised groove leads to it, proceeding anteroventrally from the condylar notch dorsally, and the ventral border of the condylar process ventrally.

Ventral view characters—The predental spoutis elongate, slender and pointed, with a sharp midventral ridge (Figure 7A, 7B). The ventral mandibular surface is rugose with oval scars for the M. genioglossus origin on each side of mental spines at the midline. Posterior to this feature is a larger, oval, ridge-bounded rugosity that is the M. geniohyoideus origin. Posteriorly a much larger ridge-bounded roughened rectangle with rounded corners extends distally

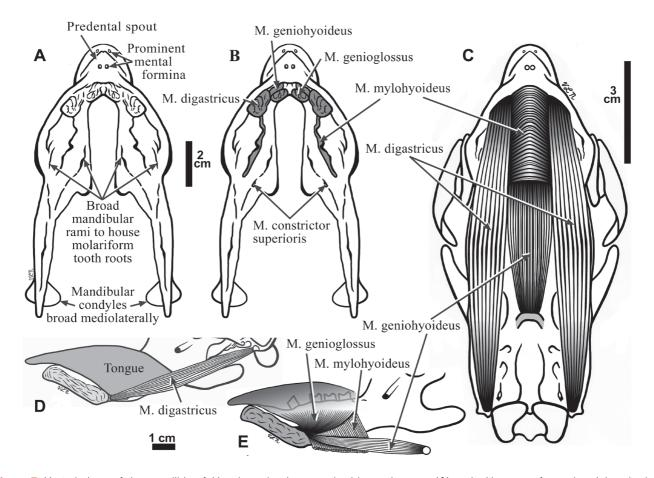

Figure 7. Ventral views of the mandible of *Hapalops* showing suprahyoid muscle scars (A) and with areas of muscle origins shaded (B); 2 cm scale. These muscles are reconstructed in ventral view (C) and lateral view (D, E). In D and E, the tongue position has been estimated to show it relative to that of the oral musculature; 1 cm scale.

as far as the bulge housing the molariform roots in the mandibular body. This scar is for the M. digastricus, anterior belly insertion. It is prominent in *Hapalops*, but smaller than in the tree sloths *Bradypus* and *Choloepus* (Naples, 1985a).

Mandibular dentition—In adult sloths tooth root diameters equal the erupted portions, and extend almost to the ventral aspect of the mandibular body (Naples, 1982; Naples, 1990). They are surrounded by thick alveolar walls, and together cause labially and lingually rounded bulges in the mandibular body, similar to maxillary bulges for the upper caniniforms (Figure 4B). The first lower molariform grows vertically, but the second and third are increasingly oblique, with the occlusal surfaces more lingual. The increasingly oblique orientations toward the posterior aspect of the toothrow, as well as their spacing form the wear-induced dental occlusal surface shapes [(Naples, 1985a) Figure 4]. Oblique tooth orientation allows the toothrow width to remain equal anteroposteriorly, while allowing increased space posteroventrally for housing the tongue base and other soft oropharyngeal tissues.

Each ramus has four teeth, an anterior caniniform and three posterior molariforms (Figure 4B). The caniniforms are rounded triangles, with a single articular facet slanted anteroventrally, separated by a diastema and slightly laterally displaced from the longitudinal toothrow axis. The first and second molariforms are rectangular, with an anterior anterodorsally facing facet and a middle basin, bounded posteriorly by a posterodorsally facing facet. All molariforms are separated by large interdental spaces, an unusual feature in herbivores but common in sloths. The second molariform occlusal surface is slightly larger than the first. The third molariform surface is generally smaller, but more variable, ranging from diamond shaped, with the long axis oblique, labial side more anterior, to rectangular. In a few animals it is larger than the more anterior molariforms.

Tooth occlusion—Occlusion in Hapalops is similar to the pattern in other sloths studied [(Naples, 1982; Naples, 1985; Naples, 1987; Naples, 1989) Figure 4]. Caniniforms occlude with the maxillary tooth anterior to the mandibular, each with a single facet. This is opposite to the canine occlusion pattern in other mammals; hence these teeth are unlikely canine homologues. Molariform tooth homologies are also unknown, as no sloth has a deciduous dentition to allow study of tooth eruption sequences. As with the caniniforms, the upper molariforms occlude half a tooth length anterior to the mandibular molariforms with the anterior faces of the maxillary tooth central basins occluding with the anterior faces of similarly numbered mandibular molariform teeth. The posterior sides of the central basins of the upper molariforms occlude with the anterior faces of the central basins of the corresponding lower molariform. The single anteriorly facing facet of the upper fourth molariform occludes against the posterior face of the lower third molariform. The tooth positions suggest that when the caniniforms are in occlusion, the molariforms are not, as is the case in tree sloths [(Naples, 1982: Figures 4C, 4D) Figures 4; 8].

Reconstruction of cranial ligaments in Hapalops

Other than a few mammals with complete bony postorbital bars, such as primates and a few felids (Romer, 1966; Naples, 1982; Naples & Martin, 2000a; Naples & Martin, 2000b; Kardong, 2005), or a postorbital wall, as in humans and derived barbourofelins

(Naples & Martin, 2000b; Standring *et al.*, 2005), the usual condition is a bony postorbital process partially separating the orbit from the temporal fossa. In sloths, as most other mammals, a ligament connects the posteroventrally projecting bony supraorbital process to a corresponding posterodorsally projecting edge or process of the jugal. In sloths a ligament between the anterior and posterior portions completes the zygomatic arch and serves in lieu of the complete bony arch (Kardong, 2005). There is also a second ligament, the postorbital, as in most mammals, which connects the postorbital process to the jugal bone. The third set of cranial ligaments surrounds the craniomandibular joint, constraining the direction and degrees of freedom of movement of the mandibular condyle in the temporal glenoid fossa.

Zygomatic arch ligament—An unfused zygomatic arch is a derived character that distinguishes pilosans from most other mammals (Naples, 1999), but is plesiomorphic within the group. The form varies among the living and extinct sloths; however, it is partly affected by overall cranial size and proportion. Observations from tree sloth dissections and reconstructions of medium-sized fossil sloths illustrate how skull proportions and zygomatic morphologies differ from Hapalops (Naples, 1982; Naples, 1985a; Naples, 1987; Naples, 1989). Specifically, the ascending jugal process is more vertically oriented than that of all other sloths studied herein, except for Bradypus [(Naples, 1982) Figures 1B; 3A; 8B)]. However, this feature differs from Bradypus because the cranium in Hapalops is elongate, while tree sloth's is the most anteroposteriorly shortened among known sloth lineages. Therefore, both the postorbital ligament and the zygomatic arch ligament in Hapalops are shallower dorsoventrally than in Bradypus; these positions allow a shorter vertical but anteroposteriorly broader area for attachment of the portions of the masseter and temporalis muscles arising from them. These differences in the origins and insertions of these muscle segments do not resemble those of Bradypus, despite similarities of the shape and orientation of the zygomatic arch. These dissimilarities determine some of the biomechanical differences between Hapalops and all other sloths for which these characters have been elucidated (Naples, 1982; Naples, 1987; Naples, 1989).

Postorbital ligament—In *Hapalops*, the postorbital process connects to the anterodorsal edge of the ascending process of the jugal by a ligament. This ligament forms the posterior limit of the orbit and overlies the anteriormost fibers of M. temporalis (Figure 9). Ligament calcification occurs progressively as sloths age, causing the postorbital process of the frontal to lengthen and increase in robustness at the base (Naples, 1982; Naples, 1985a; Naples, 1985b; McAfee, 2007).

Craniomandibular joint ligaments—These ligaments in *Hapalops* can be inferred from rugosities surrounding the glenoid fossa and condylar process neck, and by comparing these features to dissections of *Bradypus* and *Choloepus*. In both tree sloths, the joint is surrounded by a continuous sheet of fibrous connective tissue, interrupted only at the anteromedial "corner" by the tendons of origin of the two portions of the lateral pterygoid muscle.

Reconstruction of cranial musculature in Hapalops

Previous studies (Naples, 1985a) discussed tree sloth cranial musculature, and the details of their anatomy can be used to infer the arrangement of the same muscle groups in *Hapalops*. Muscle-bone attachments leave characteristic marks, such as rugose surfaces bounded by raised ridges. Divisions of individual muscles are also marked by elevated ridges, allowing estimation of the relative surface area of attachment of different muscle segments, as well as of entire muscles. These features are more prominent as animals increase in size, and *Bradypus* and *Choloepus* show the typical masticatory muscle pattern, including the same innervation (Trigeminal nerve, V_3) as in other mammals (Naples, 1985b). The musculature of the tongue, throat and hyoid regions also conforms to the typical mammalian pattern of divisions and innervations, such as discussed in: Sisson & Grossman, 1953; Crouch, 1969; Evans, 1993; Williams *et al.*, 1989; Anderson & Anderson, 1994; De Iuliis & Pulera, 2007;

Schuenke *et al.*, 2007. Nerve branches in *Hapalops* could not be traced; however, the positions of cranial foramina are similar to those of the tree sloths.

Masticatory musculature

The masseter musculature—The masseter muscle in living sloths is complex and uniquely subdivided into five superficial portions, or parts, and a single deep portion, separated by tendons and fascial sheets (Naples, 1985a). Each of these divisions is easily discerned because it arises from a clearly marked region of the ventral process and posterior base of the dorsal process of the jugal and the ligament that connects the jugal and squamosal. A similar arrangement occurred in *Hapalops* (Figure 3, Figure 8, Figure 9), although the

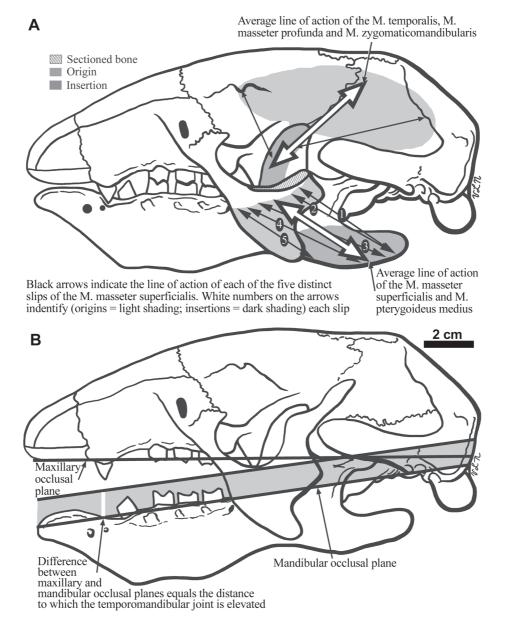

Figure 8. The cranium of *Hapalops* is shown in lateral view (**B**), illustrating the differential height of the craniomandibular joint for the skull and mandible. In **A**, the lines of action of the five individual parts, and a composite line of action of the M. masseter superficialis, and the anterior and posterior as well as a composite line of action for the M. temporalis are illustrated.

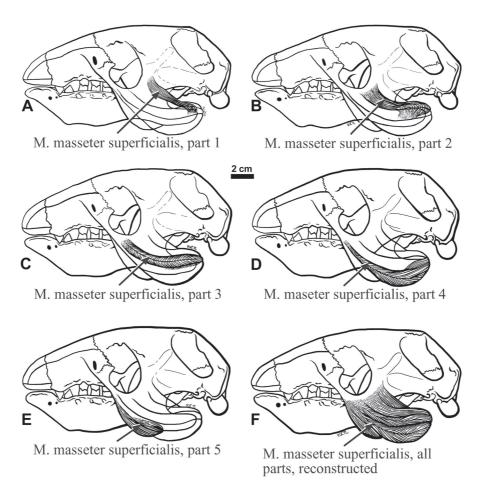

Figure 9. The five distinct parts of the superficial masseter muscle of *Hapalops* are shown in lateral view (**A**–**E**), with a composite muscle restored in **F**. The muscle has been reconstructed based on the scars of origin and insertion, and in relation to those dissected in the tree sloths, *Bradypus* and *Choloepus*.

relative positions and orientations of muscle parts in this sloth differ from those in the tree sloths.

M. masseter superficialis, part 1—This muscle arose from a rectangular depression with rounded edges, oriented approximately 45 degrees posterior to vertical. The fibers trend posteroventrally to insert into a crescent-shaped, lateral depression of the mandibular coronoid process. This superficial masseter muscle segment insertion is the most posterodorsal.

M. masseter superficialis, part 2—This segment originates from a "U-shaped" depression that covers most of the lateral root surface of the ascending jugal process. The muscle inserts into a triangular depression anterior and slightly ventral to that of part 1, and has a similar orientation.

M. masseter superficialis, part 3—This segment's origin encompasses the largest elongated oval depression on the lateral surface of the descending jugal process, from an elongate depression ventral to the horizontal ridge thickening the transverse portion of the jugal passing ventral to the orbit. This muscle's insertion is from the posterior mandibular body edge to the angular process tip, immediately ventral to the part 2insertion, and shows a line of action similar to parts 1 and 2.

M. masseter superficialis, part 4—This portion arises anterior to part 3, continuing distally along the descending jugal process to the tip, which it encompasses. The insertion occupies a crescent-shaped depression immediately ventral to the ridge of attachment for the most ventral tendon bounding part 3, continuing along the ventral mandibular margin. This segment's line of action is more horizontal than the muscle average.

M. masseter superficialis, part 5—The dorsal part of the origin is anterior to parts 3 and 4, continuing distally from an elongate, narrow ovate depression paralleling the anterior descending jugal process edge. The insertion is into a crescentic depression that echoes the concavity between the mandibular body and the angular process, wrapping around the ventral edge. The relative size, orientation and position of these attachments determine the degree to which the mandible can open because this segment is stretched to the greatest extent upon mandibular depression. The line of action of this segment is the most horizontal. Together, the five M. masseter superficialis segments show a wide range of individual lines of action, therefore functioning at different parts of the total range; their average also shows the overall muscle orientation (Figure 10B), which is more horizontal in *Hapalops* than *Bradypus*.

M. masseter profundus—In *Hapalops*, the origin is from an elongate oval depression on the medial aspect of the lower two-thirds of the ascending portion of the jugal and the proximal half of the descending process. It inserts into an oval depression with a longer anteroposterior axis on the mandibular body dorsal to M. masseter superficialis, part 5 (Figure 3B, Figure 10C).

Temporalis musculature

In *Hapalops* the muscle arises from an anteroposteriorly elongated oval fossa on the lateral braincase surface (squamosal and parietal) and the posterior dorsolateral walls of the frontal. The muscle does not meet at the dorsal midline, as is true of other sloths that have been studied; the superior temporal line is clearly marked on the lateral sides of the braincase (Figure 1). It is not possible to determine whether the origin was divided into superficial and deep portions; however, because of the shape of the temporal fossa it is a relatively large muscle. The insertion covers muscle scars on the anterior, lateral and medial portions of the large, prominent coronoid process (Figure 6, Figure 9, Figure 10B). Although the average muscle orientation trends anteroventrally, the great anteroposterior temporal fossa length indicates that there is a range of lines of action, from nearly vertical anteriorly to almost horizontal posteriorly (Figure 9A).

M. zygomaticomandibularis (= M. temporalis, deep portion)— This muscle arises on the deep zygomatic arch face and the ligament uniting it, from an ovate scar which is broader dorsally than ventrally (Figure 3B, Figure 6A, Figure 10D).

Pterygoideus musculature

These muscles are large relative to the pterygoid mass in other mammals, although they show the same pattern of division (Toldt, 1905; Toldt, 1907; Toldt, 1908; Edgeworth, 1935; Turnbull, 1970; Naples, 1985a).

M. pterygoideus medius—This muscle is relatively large and arises from an oval depression on the ventrolateral pterygoid flange (Figure 1B, Figure 6B, Figure 10E). The muscle inserts on the rugose medial surface of the mandibular ramus and the large, posteriorly extended angular process.

M. pterygoideus lateralis—This musclehas dorsal and ventral heads, arising from ovate depressions anterolateral on the pterygoid flange. The upper head originates anterodorsal to the lower. These muscles insert separately onto the medial mandibular surfaces, anteroventral to the mandibular condyle (Naples, 1982). The interruption of the joint capsule, the site of the insertions of the two tendons in *Hapalops*, is marked by a pair of adjacent depressions (Figure 6B). In the tree sloth *Choloepus*, orientation of the M. pterygoideus lateralis heads is posteroventral, as in other mammals, but in *Bradypus* the heads are posterodorsally oriented (Naples, 1985a).

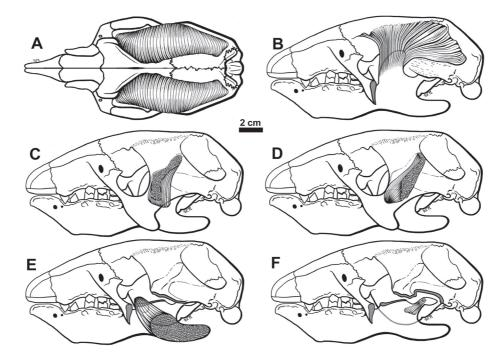

Figure 10. Reconstructions of the M. temporalis in dorsal view (A) and lateral view (B), the M. masseter profunda (C), M. zygomaticomandibularis (D), M. pterygoideus medius (E) and M. pterygoideus lateralis (F). In B the mandibular coronoid process is represented as if the muscle inserting on it was transparent. In C and D, the zygomatic arch and cranial ligaments are shown as if transparent. In E, both the anterior and posterior portions of the zygomatic arch are cut (indicated by shading), as well as the ascending portion of the coronoid process. The mandible is depicted as transparent to show the insertion of the muscle on the medial side. In F the portions of the zygomatic arch are cut as in E, and the shape of the pterygoids flanges are shaded grey. The mandible is also depicted as transparent, with the insertion of the M. pterygoideus lateralis shows attaching to the medial side of the condylar process. This muscle has been restored with two heads as is the case in tree sloths.

This arrangement is similar in *Hapalops* (Figure 1B, Figure 6B, Figure 10F).

Suprahyoid muscles

M. digastricus—In most mammals, this muscle has two bellies; the anterior has a small, ventral, fleshy origin from the mandible, and the posterior arises from the medial aspect of the mastoid process. The two bellies are united by a thick, short tendon. The bellies have different innervations (Mandibular Nerve V₃ for the anterior and Facial Nerve VII for the posterior), confirming that they develop from different branchial arches. The anterior belly is often more robust, and in tree sloths it expands greatly, with a less robust posterior belly (Naples, 1986). In *Hapalops*, the origin scar of the anterior belly is larger and more robust than in most other mammals, occupying a rectangular area on the ventral mandible. The posterior belly origin is from a small tubercle medially on the mastoid process (Figure 5, Figure 7C, 7D), and from a thick tendon.

M. stylohyoideus—This muscle is absent in the tree sloths (Naples, 1986), as is likewise for *Hapalops*. In the sloths studied, a stylohyal pit indicates that the stylohyal bone articulated directly into this basicranial depression on the anteromedial opening for the external auditory meatus (Naples, 1982).

M. mylohyoideus—In most mammals, this muscle forms the oral floor, meeting at a ventral midline raphe. In *Hapalops* this muscle originated from a prominent lingual ridge of the mandibular ramus. The mandible is deep at the mental symphysis, and the anterior scar limit is near the ventral symphyseal surface. The mylohyoid ridge angles posterodorsally along the lingual mandibular body, continuing anteroventrally to the bony prominence of the posterior terminus of the labial ridge where it is joined by the ascending medial ridge on the condylar process (Figure 6B, Figure 7B, 7C, 7E). No *Hapalops* hyoid elements were available for study; therefore the extent of the attachment of this muscle to the basihyal was not possible to determine, and it is assumed that the muscle was united by a midline raphe as in other mammals (Naples, 1986).

M. geniohyoideus—In most mammals, this muscle arises from the mandibular midline dorsal to the mylohyoideus and inserts on the basihyal. It protracts the hyoid with a fixed mandibular symphysis, or assists with mandibular opening if the hyoid is fixed. In *Hapalops*, it originates from a robust, oval scar with a wider mesiodistal axis, lateral to the ventral aspect of the mental symphysis and posterior to the M. genioglossus scar (Figure 6B, Figure 7B, 7E).

Buccolabial musculature

M. buccinatorius—This muscle shows many patterns among mammals; complex, multilayered or simple. In tree sloths, it is simple, single-layered, with dorsoventral fibers from the maxilla labially to the mandible (Naples, 1986). In *Hapalops*, a depression marks the labial maxillary surface anterior to the caniniform, continuing dorsally and then ventrally to pass posteriorly between the ventral aspect of the molariform roots. The muscle scar continues posterior to M4, then trends ventrally toward the maxillary-palatal surface (Figure 1B, Figure 6A). The anterior mandibular attachment begins anterior to the lower caniniform and continues posteriorly to a short distance posterior to m3. The anteroposterior extent of origin and insertion scars suggest *Hapalops* had a long oral cavity, as is corroborated by other features (Figure 2B, Figure 6A).

Suboccipital musculature

In most mammals this muscle group consists of four muscles that primarily extend the head at the atlanto-occipital joint (M. rectus capitis dorsalis major *et* minor), and rotate the head at the atlanto-axial joint (M. obliquus capitis cranialis and caudalis). These muscle scars in *Hapalops* seem relatively larger than in other mammals, and occupy most of the rugose surface of the posterior occiput (Figure 5).

Extrinsic lingual musculature

Muscles of this group originate outside the tongue and insert within it. They control tongue position with respect to the mandible and hyoid apparatus. Of the two muscles of this group, M. styloglossus was unable to be reconstructed.

M. genioglossus—This muscle arises from an oval scar with the main axis mesiodistal, anterior to the larger M. geniohyoideus origin scar (Figure 6B, Figure 7B, 7E).

Laryngopharyngeal musculature

This muscle group supports the hyoid bones and larynx, and forms the pharyngeal tube and esophagus. Muscle scars for M. stylopharyngeus were not discernable for reconstruction.

M. constrictor superioris—In most mammals, this muscle is quadrilateral, originating from the pterygoid hamulus and plate, the pterygomandibular raphe, the posterior end of the mylohyoid line and by an aponeurosis to the pharyngeal basioccipital tubercle. The muscle is a sphincter and provides peristaltic contractions for swallowing. In *Hapalops* a prominent tubercle for the anterior origin occurs at the posterior end of the mylohyoid line (Figure 6B). A pterygoid flange attachment is also possible, but damage to the bone surface in this area in all available specimens precluded observation. Nevertheless, the pterygoid flange shape eliminates the space for either a pterygoid hamulus or pterygomandibular raphe. The posterior origin for this muscle can be restored in *Hapalops*, however, from paired, rounded basioccipital tubercles (Figure 2).

Palatine musculature

This muscle group controls the soft palate position and facilitates. Only muscles for which origin or insertion scars were discernable are discussed. The unrestorable muscles include: M. palatoglossus, M. palatopharyngeus, and M. salpingopharyngeus.

M. tensor veli palatine—In most mammals, this muscle is a sheet originating from the sphenoid bone horizontal plate, posterior to the curved palatine crest and on the anterior aspect of the lateral pterygoid plate (Figure 2). The insertion is into the uvula base, and acts to move the uvula laterally to the same side, or to tense the soft palate when both sides contract simultaneously. In *Hapalops*, a depression marks the anterior palatal attachment posterior to a distinct palatine crest; anterior to the crescent-shaped depression that is the M. uvulae origin. The posterior origin is from the lateral surface of the anterior portion of the pterygoid flanges posterodorsal to the M. pterygoideus medius origin. As in other mammals, this

muscle was a thin sheet trending anteroventrally from the posterior origin, joining with fibers from the palatal origin, to insert into the soft palate and the uvula laterally. The scars marking the origins of the muscle in *Hapalops* are large, suggesting that the soft palate was elongate anteroposteriorly.

M. levator veli palatine—In most mammals, this muscle origin surrounds the carotid canal on the medial, anterior, and lateral surfaces as a crescentric temporal bone scar. It inserts into the soft palate laterally on each side, elevating this structure. In *Hapalops*, the carotid canal is large, round, and has a large triangular, anteromedial scar (Figure 2). This suggests the muscle originating from it was also large, and projected anteroventrally to merge with the soft palate.

M. uvulae—In most mammals, this muscle forms the substance of the uvula, the soft tissue projection arising from the posterior midline of the hard palate and traversing the soft palate posteriorly as a plug to complete the oral seal prior to swallowing. The attachment in *Hapalops* is typical of other mammals, although particularly large (Figure 2).

Discussion

The characters reconstructed suggest that Hapalops was a selective feeding herbivore. The initial movement of the masticatory cycle would be determined by combined masseter and temporalis muscle actions in elevating the mandible until dental occlusion occurred. Once the dentition engaged, the mandible would have completed the stroke mediolaterally. This masticatory cycle is supported by the mediolaterally elongated glenoid fossa and the wear facets of the teeth. It would have been achieved by alternating contractions between the right and left components of the medial and lateral pterygoid muscles. Thus, while the initial movement of the masticatory cycle could produce a degree of crushing force, the greater amount of food processing could be achieved by the secondary half of the cycle provided by the grinding forces. A preliminary and unpublished assessment of bite force ratios for a few small-bodied sloths by one of the authors (RKM) showed the moment arm for M. masseter to have the greatest effect upon mandibular elevation. The greatest ratios for relative bite force were for the posterior dentition, which is common for many herbivores, and indicates a large input of initial force that could be then applied to the mediolaterally oriented grinding stroke.

Divergence of pilosans into anteater and sloth lineages likely occurred in the early Eocene of South America (Delsuc *et al.*, 2004). Eocene habitat and geography suggest that pilosan ancestors were small, arboreal insectivores living in forest canopies (Pascual & Ortiz Jaureguizar, 1990, Marshall & Sempere, 1993). Sloths originated from these ancestors by shifting their ecological niche toward herbivory in conjuction with climatic changes that created opportunities for arboreal and terrestrial browsers. The fossil record, in contrast to the molecular data, that links sloths to anteaters is poor, although sloths show many structural influences retained from myrmecophagous antecedents, such as elongate, tubular heads, small oral openings, long tongues, an anteroposteriorly lengthened oral cavity, unfused zygomatic arch, and large occipital condyles extending posterior to the skull that allow great cranial freedom of movement in all directions.

A challenge facing early megatheroiids would have been food processing, as adaptations for insectivory select for reduced masticatory musculature and dentition, exemplified in early anteaters. An adaptive shift toward herbivory for such animals would be complicated by reduced muscle origins and insertions from the incomplete zygomatic arch. This condition occurs in only a few other terrestrial mammal orders, such as pholidotes and insectivores (Mivart, 1871; Parker, 1885; Nowak, 1999), and the extinct multituberculates (Carroll, 1988); none of which are herbivorous. The remaining dentition is reduced relative to that of buccinator-pilosan ancestors in the simple, enameless dentine structure that is plesiomorphic for xenarthrans. The transitional protosloth ancestor is currently unknown, but the adaptive changes necessary to fill an herbivore niche had been achieved by the time Hapalops and all other sloth families first appeared in the Miocene fossil record of South America. While many conditions in Hapalops are derived beyond those in a hypothetical protosloth, changes relative to increasing masticatory efficiency that differ from anteater lineages can be examined.

Sloth features allowing herbivory include elaboration and elongation of the jugal processes and bridging of the incomplete zygomatic arch. The increased length, dorsoventral and anteroposterior orientations of these flanges initiate masticatory efficiency improvement by increasing surface area for support of a five-part superficial masseter, relatively larger and reoriented deep masseter and zygomaticomandibularis muscles. Correlated changes include ventral pterygoid flange extension for pterygoideus muscle insertion and increased temporal fossa length and depth for temporalis origin. In the mandible, mental symphysis fusion and anterior elongation to form a predental spout as a channel for protrusion of the long, slender tongue was retained from earlier forms. A deep mandibular body provided additional space for ever-growing tooth roots and modification of mandibular condylar elevation relative to the mandibular toothrow affected gape and extent of the oral opening.

In addition to taxonomic relationships, characters in Hapalops provide specific insights concerning potential functional behaviors. Cranial anatomy can be used to infer locomotor capabilities and feeding strategies, which supports the phylogenetic characters associated with the transition toward becoming a unique herbivore, as well as those developed by later megatheroiids. Hapalops has been proposed as able to engage in arboreal or semiarboreal locomotor postures (Scott, 1903; White, 1993), both of which require different structural and functional capabilities than terrestrial postures. Although it should be possible to identify structures correlated with habitat usage and locomotor patterns, the most important and probably earliest adaptations that would allow a change of feeding ecology to herbivory, would occur in the cranial and cervical regions. These changes would be reflected in the position and shapes of cranial bones and soft tissues of the laryngeal and pharyngeal regions; including structures involved in feeding, deglutition and respiration (Reidenberg & Laitman, 1991). Change in feeding habits in Hapalops from ancestral forms likely resulted from evolution of new or different feeding strategies. These correlate

with head and neck movement capabilities, making the anatomy of these regions appropriate indices for denoting change in habitus. Arboreal or semiarboreal animals must orient the vertebral column vertically or nearly so to climb trees, requiring a head and neck that can be held at up to ninety degrees to the body.

Osteological adaptations and correlations-In Hapalops, cranial changes for masticatory muscles in jugal processes, pterygoid flanges and the temporal fossa produced lines of action directing the masticatory stoke labiolingually. Masticatory muscle origins and insertions differed in later sloths, but the labiolingual masticatory stroke orientation was retained. Further changes among sloth lineages in masticatory muscle orientation are variations on the theme of increasing the efficiency of this novel approach to herbivory. The typical mammalian herbivore has a complete zygomatic arch-musculoskeletal complex, whereas sloths adapted an incomplete zygomatic arch into a unique functional complex by regaining the ligament between anterior and posterior portions (Figure 3A). This ligament also serves as the origin, permitting expansion of deep masseter and zygomaticomandibularis muscles in Hapalops (Figure 3). In later, larger sloths a bony connection forms, but remains unfused in all but the largest megatheriids, because the trend toward connection is related to allometric pressures for increased body size (Naples, 1985a; Naples, 1987; Naples, 1989). Smaller, later ground sloths and tree sloths retain separate arch portions.

The anterior sutures between the premaxillae, nasals, frontals, maxillae, and zygomatic bones in Hapalops are simple, and the anterior root of the zygomatic arch never fuses, even in the largest, most rugose and robust specimens. Because sutures between the more posterior skull bones show the typical complex interlocking mammalian pattern, simple anterior sutures indicate greater flexibility in this region, possibly an example of cranial kinesis; a rare phenomenon in mammals. Bones that abut along a straight line allow more "give" than do entirely immobile interdigitating sutures (Badoux, 1966; Buckland-Wright, 1972; Buckland-Wright, 1978; Herring, 1972; Herring, 1974; Herring, 1997; Herring & Mucci, 1991; Herring & Teng, 1995). The presence of simple sutures may be important in distributing twisting forces generated on the elongate anterior face by facial muscles, and contraction of the masseter musculature pulling on the anterior portion of the zygomatic arch (Thomason, 1991).

Mandibular structure in *Hapalops* and other megatheroids is derived when compared to the anatomy of other sloth families and a hypothesized protosloth. These differences include a mandibular condyle elevated above the occlusal plane and a deep ventral bowing of the mandibular body. In contrast, the mandibular condyle level is more even with the mandibular toothrow in mylodontids, and slightly to greatly elevated in megalonychids. Ventral bowing of the mandibular body also occurs in non-megatheroid sloths, but to a lesser degree. These differences, along with the abundant variation in predental spout shape and length, suggest that the mandible was less prone to phylogenetic influences from myrmecophagous ancestors.

In spite of their obligate herbivory, the dentition in all sloths is reduced in tooth number and type, as is true in *Hapalops*. The anterior caniniform teeth are small and project no farther from the occlusal plane than the molariforms. As with other sloths, the relative size, shape, orientation and spacing of the cheek teeth in conjunction with the anteromedially directed masticatory stroke determine the shape of the occlusal wear surfaces.

In many mammals, such as Choleopus and carnviorans, elongate teeth serve as occlusal guides because once the tips engage, mandibular movement is restricted to the direction allowed by dental overlap. Additionally, elongate canine teeth that require precise piercing point alignment are constrained to a path of motion that emphasizes movement in the vertical plane. Such an occlusal path requires the craniomandibular joint level to equal that of the maxillary-mandibular plane (Greaves, 1973; Greaves, 1974; Greaves, 1980; Naples, 1982; Naples, 1985a), but does not allow an increased mechanical advantage for the superficial masseter, the main masticatory muscle of herbivores (Turnbull, 1970; Greaves, 1980). However, the caniniforms in Hapalops are short and have minimal interlock. As such, they are occlusal guides for only a small percentage of the masticatory stroke, allowing greater flexibility in masticatory muscle arrangement, and are unencumbered by the elevated mandibular condyle.

The hard palate in Hapalops is elongated and of constant anteroposterior width, beginning at the pointed anterior premaxillary apex and continuing posteriorly with the maxilla and palatines. The marginal ridge on the posterior edge of the palate and reduced nasal spine are likely origins for M. uvulae and M. tensor veli uccinat. Together, these muscles elevate the uvula and tense the soft palate, sealing the oral cavity during food intake and mastication, and assist in pharyngeal opening during initiation of swallowing. The large origins of these muscles suggest they were of greater importance in *Hapalops* because of the great anteroposterior length of the oral cavity and posterior displacement of the pharyngeal entrance. Further evidence of an elongated oral cavity in Hapalops is demonstrated by the lengthy region between the pterygoid flanges and the paired ovate depressions marking the posterior origins of the superior pharyngeal constrictor muscles. The posterior origin is from the basilar tubercles anterior to foramen magnum; these tubercles in Hapalops and other sloths are apomorphies as this feature is usually single in mammals. Together, these attachments anchor the pharyngeal tube musculature, demonstrating it to be anteroposteriorly lengthened. This morphology indicates there was sufficient space for a long tongue with a great ability to protrude and retract. Elongation of this part of the muscular tube leading to the esophageal and glottal openings also suggests that Hapalops had great freedom of movement to elevate and depress the head; movements helpful for feeding and alteration of body orientation (Reeve, 1940; Naples, 1999).

The scar for gingival attachment in *Hapalops* is more ventral on the labial side of the mandible than in many other animals. This indicates presence of a large buccal pocket labial to the molariforms, allowing the sloth large, flexible cheeks. This permits a large buccal cavity for manipulation of vegetation, as well as sufficient space to house a large, elongate tongue.

The narrow palate and pointed predental spout suggest *Hapalops* was a selective feeder, as opposed to a bulk or grazing feeder as are herbivores with wide muzzles. The anteriorly pointed premaxillae

further suggest a nipping/cropping action as the most likely method for food acquisition. The delicate nature of the premaxillae reduces the likelihood of Hapalops having strong, prehensile lips, but the rugose predental spout could have served as a sort of cutting board for vegetation. Most sloths need a cropping mechanism, as a result of the far posterior placement of the dentition. However, unpublished data determining relative bite force by one of the authors (RKM) indicates that the amount of force generated during the initial masticatory stroke in Hapalops to be much weaker than that of the similarly sized buccinators, Nematherium. With the lack of strong, prehensile lips, this places a greater emphasis on the need for Hapalops to engage in selective feeding, possibly on softer foods. The oblique wear facets between the caniniforms, along with the mandibular depression anterior to the lower caniniforms for the upper caniniforms could indicate an ability to shear more difficult foods if ingested laterally, and could constitute an additional means for cutting food. Shortness of the hard palate posterior to the last upper molariforms also contradicts a bulk feeding strategy. Animals ingesting a larger bolus need an increased palatal region for crushing food before swallowing. Hapalops, with a narrow palate, could only process small food boluses intraorally, although the capacious buccal cavity would have permitted shifting of food transversely during repetitive mediolateral chewing cycles. All of these factors contribute to this animal being a selective browser.

Many mammals have a styloid process, an elongated bony spur, but no direct connection between skull and hyoid bones. *Hapalops* lacks a stylohyoid process, instead showing a pit for articulation of the stylohyoid bone of the hyoid apparatus. This feature is located far posteriorly on the ventral cranial surface, also maximizing possible anteroposterior lingual excursion.

Hapalops possesses relatively large, round occipital condyles positioned farther under the occiput than in many larger sloths. This orientation provides great ability to flex the head on the neck, correlating with upright posture. The articulation is oriented so that the atlas and more posterior cervical vertebrae face posteroventrally, and may indicate that these sloths spent at least some of their time in a semivertical position; a necessity for arboreal or semiarboreal animals. This contrasts with the more dorsoventrally flattened posteriorly projecting occipital condyles in later megatheriids, such as Eremotherium and Megatherium; animals with more horizontal cervical vertebral articulations that were terrestrial. This capability would allow Hapalops to move its head from a position aligned anterior to the neck to nearly ninety degrees. Such head mobility would allow the sloth to feed while walking or standing quadrupedally, as well as while assuming a bipedal stance (Scott, 1937: Figure 408).

Muscular adaptations and correlations—The main sloth masticatory muscles used in cutting vegetation are the superficial masseter and the medial pterygoid, and sloth ancestry explains their unique arrangements, bony attachments and lines of action. Mandibular movements are also effected by deep masseter and temporalis muscles in most herbivores, although generally of lesser importance (Turnbull, 1970). In sloths, the attachments and lines of actions of the latter group have been reoriented to compliment superficial masseter and medial pterygoid movements. Although the superficial masseter is positioned more like that of *Bradypus* than *Choloepus*, because the ascending portion of the jugal is more posteriorly oriented, the line of action is more horizontal as is that of *Choloepus*, and the reconstruction of the same segment in *Paramylodon* (=*Glossotherium harlani* in Naples, 1989) (Naples, 1982; Naples, 1985a; Naples, 1987). The line of action of the medial pterygoid in *Hapalops* is more horizontal than in the tree sloths, *Nothrotheriops*, and *Paramylodon* (=*Glossotherium*) (Naples, 1982; Naples, 1985a; Naples, 1987; Naples, 1989). Specifically, the summed lines of action of superficial masseter and medial pterygoid are approximately 105 degrees to those of deep masseter, temporalis, and zygomaticomandibularis muscles (Figure 8). In contrast, the average line of action in *Bradypus* is approximately 80 degrees, while that of *Choloepus* is approximately 100 degrees (Naples, 1982).

Muscle reorientation turns the elongate cranium in Hapalops into an advantage by allowing a larger temporalis muscle with a greater arc of rotation, albeit with a more horizontal line of action. The significance of a more horizontal line of action for the temporalis, deep masseter, and zygomaticomandibularis muscles is an emphasis on the anteroposterior component of motion. The orientation for the line of action of temporalis is similar to that of Choloepus and *Paramylodon*, but less vertical than in *Bradypus* (Naples, 1982; Naples, 1985a; Naples, 1989). The deep masseter orientation is approximately 45 degrees anterior to vertical, and reminiscent of the orientation in Bradypus and Paramylodon, but is relatively steeper than the more horizontal orientation in Choloepus and opposite to the posteriorly inclined muscle in Nothrotheriops (Naples, 1982; Naples, 1985a; Naples, 1987; Naples, 1989). The zygomaticomandiularis line of action in Hapalops is more vertical than in any of the other sloths studied, but is not anteriorly oriented as in Bradypus (Naples, 1982; Naples, 1985a; Naples, 1987; Naples, 1989). This arrangement sets these muscles in opposition to the increase of the vertical component of the line of action that would increase the mechanical advantage of the superficial masseter and medial pterygoid muscles. Bradypus has an increased the mechanical advantage for these muscles by elevation of the glenoid fossa and lowering of the insertion from the deepening of the mandibular ramus. Both Bradypus and Hapalops show posterior elongation of the mandibular angular process to a greater extent than in many other sloths. This feature and ventral pterygoid flange expansion allow an increased attachment area for the medial pterygoids, despite simultaneously increasing the anteroposterior component of mandibular motion. Such a mandibular motion in Hapalops would have become even greater if the craniomandibular joint remained at the level of the occlusal plane (approaching 120 degrees), but this angle has been reduced because this sloth has only slight craniomandibular elevation (Figure 8A).

As active and balancing side masticatory muscles counteract lateral components of motion, superficial masseter and medial pterygoid muscle contraction with temporalis, deep masseter, and zygomaticomandibularis muscles cancel much of the anteroposterior component of motion. This results in mandibular elevation and allows a primarily mediolaterally oriented masticatory stroke. Mediolateral movements maximize the chewing stroke along the long axes of the teeth in *Hapalops*. Loss of a large anteroposterior component of motion, while decreasing masticatory efficiency, is less critical to *Hapalops* than other herbivores because of the large masticatory muscle mass and the small degree of gape. In *Hapalops* these are compensated during food ingestion by inheritance of a large, elongate tongue. Tongue usage was compensated for by the buccinator muscle, by allowing the mandible to be maintained in a slightly open position, such that the tongue could be rapidly and/or forcefully extended and retracted. The mylohyoid line is located in an unusually low position on the medial mandibular surface, confirming that there was a long and deep intraoral space. A long oral cavity is a liability offset by an elongated buccinator muscle. Large buccal cavities increase masticatory efficiency by accommodating and controlling the mediolateral movement of masses of vegetation during each masticatory cycle. Such an accommodation would also benefit *Hapalops*.

Estimation of gape—The degree to which an animal can gape correlates with the manner of feeding (Herring & Herring, 1974; Herring, 1975). Sloths arose from insectivorous forms, and retain elongate crania and small buccal openings. Other factors that affect the masticatory pattern include the dental occlusal pattern and the shape, position and orientation of the mandibular condyle. Gape in Hapalops was estimated by comparison of the anterior and posterior maxima to which the condyles could rock in the glenoid fossa, and was found to be no more than 45 degrees. A wider opening would cause mandibular dislocation, and the angular processes to bump against neck tissues. Condylar convexity also permits some mediolateral rocking, providing the ability to swing the mandible labiolingually, as would be required to complete the lingual component of the anterolingual masticatory stroke indicated by the wear facet pattern in these sloths (Greaves, 1973; Naples, 1990). The craniomandibular joint in Hapalops is only slightly elevated above the occlusal plane (Figure 10A). This joint arrangement emphasizes movement in the mediolateral plane, as demonstrated by the shape and orientation of the dental occlusal facets (Figure 4).

Given the cranial musculoskeletal arrangement of Hapalops, the initial masticatory cycle movement would have been mandibular elevation until dental occlusion occurred by combined masseter and temporalis muscle action. Because Hapalops only gapes to a small degree, mandibular elevation with a great force would have been possible. This degree of force is supported by an unpublished assessment of bite force ratios for a number of small-bodied sloths, including Hapalops (by RKM), which shows that the moment arm for M. masseter has the greatest effect upon mandibular elevation, and that the greatest bite forces occurred at the posterior dentition. Once the molariform teeth engaged, the mandible would complete the stroke cycle in a mediolateral direction before briefly depressing the jaw and repeating. The mediolaterally elongated glenoid fossa provided the space to allow the mandibular condyle to pivot, in the mediolateral swing provided by pterygoid muscles. Whereas the initial masticatory cycle movement could produce a suitable degree of crushing force, greater food processing would be achieved by grinding forces produced during the second half of the cycle. Because the greatest ratios for relative bite force were at the posterior dentition, as is common in herbivores, large initial forces would then be applied to the mediolaterally oriented grinding stroke.

Conclusions

Adaptive shifts in the proto-sloth lineage from insectivory or myrmecophagy toward obligate herbivory resulted in a masticatory musculature rearrangement in Hapalops that reflects the typical herbivore pattern, although achieved by a unique combination of cranial musculoskeletal features. As the masticatory muscles and their cranial attachments were reduced in sloth ancestors that emphasized tongue-based food ingestion, sloths were free to develop these re-emphasized structures unconstrained by patterns inherited by other herbivores. Thus, in spite of the phylogenetic constraints of myrmecophagous ancestors, pilosans became successful, albeit atypical, herbivores. These features in Hapalops also occur in later megatheriids and other large-bodied sloths, and selective pressures resulting in the diversity of form in sloths are variations upon the theme of increased masticatory efficiency for herbivory. As such, the reconstruction of the cranial morphology and functions of Hapalops presented here can be used as a basis for understanding the selective pressures channeling the evolution of later megatheroids, and the relative contribution of phylogenetic history and functional constraints to the trend toward increased size and possible changes in locomotor habits and habitats.

Reconstruction of cranial osteology and masticatory musculature demonstrates that the appearance of the head of *Hapalops* probably differed significantly from that of other small-bodied sloths. The zygomatic arches flare widely, making sloth heads wider at this location as well as longer than usually depicted (Figure 1A, Figure 2, Figure 11). Likewise, the pointed anterior tips of the

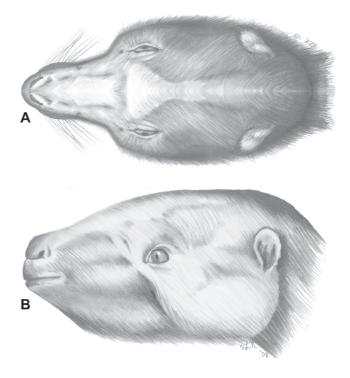

Figure 11. Reconstruction of the appearance of the head of *Hapalops* in dorsal view (**A**), showing the narrowness of the muzzle, and the much greater posterior width of the head, and in lateral view (**B**), showing the greatly elongated anterior portion of the cranium in this animal. This reconstruction results from new anatomical data generated in this study.

premaxilla and predental spout suggest an extreme narrowness of the anterior part of the muzzle, which was not appreciated in previous studies.

Author contributions

Data collected by Naples; manuscript writing and data analysis shared between both authors; figures initially drawn/created by Naples and further tweaked by McAfee.

Competing interests

The authors declare that there are no competing interests for this work.

Grant information

The author(s) declared that no grants were involved in supporting this work.

Acknowledgements

The authors are grateful to the team members of the American Museum of Natural History, Field Museum of Natural History and University of Kansas for all of their help and assistance with accessing those collections housing the specimens used in this study. We would also like to dedicate this to the memory of Dr. Larry D. Martin. The many years of shared friendship and collaboration are deeply missed, as well as the hospitality showed our visits to study specimens at the University of Kansas and write portions of the manuscript.

References

Anderson WD, Anderson BG; Atlas of canine anatomy, Lea and Febinger. Philadelphia, Pennsylvania, 1994; pp. 1230. **Beference Source**

Anderson RP, Handley CO: A new species of three-toed sloth (Mammalia: Xenarthra) from Panama, with a review of the genus Bradypus. Proceedings of the Biological Society of Washington. 2001; 114(1): 1-33. **Reference Source**

Anthony HE: Preliminary report on fossil mammals from Porto Rico, with descriptions of a new genus of ground sloth and two new genera of hystricomorph rodents. Annals of the New York Academy of Science. 1916; 27(1): 193-203

Publisher Full Text

Badoux DM: Framed structures in the mammalian skull. Acta Morphol Neerl Scand. 1966; 6(3): 239-250. PubMed Abstract

Bargo MS, De Iuliis G, Vizcaíno SF: Hypsodonty in Pleistocene ground sloths. Acta Palaeontol Pol. 2006a; 51(1): 53-61 **Reference Source**

Bargo MS, Toledo N, Vizcaíno SF: Muzzle of South American Pleistocene ground sloths (Xenarthra, Tardigrada). J Morphol. 2006b; 267(2): 248-263. PubMed Abstract | Publisher Full Text

Buckland-Wright JC: The shock absorbing effect of cranial sutures in certain mammals. J Dent Res. 1972; 51: 1241.

Buckland-Wright JC: Bone structure and the patterns of force transmission in the cat skull (Felis catus). J Morphol. 1978; 155(1): 35-61. PubMed Abstract | Publisher Full Text

Carroll RL: Vertebrate paleontology and evolution. W.H. Freeman and Co., New York, 1988; pp. 698.

Publisher Full Text

Coombs MC: Large mammalian clawed herbivores: a comparative study Transactions of the American Philosophical Society (Philadelphia). 1983; 73(7): 1-96.

Reference Source

Crouch JE: Text-atlas of cat anatomy. Lea and Febinger, Philadelphia, Pennsylvania, 1969; pp. 416. **Reference Source**

Delsuc F, Vizcaíno SF, Douzery EJ: Influence of Tertiary paleoenvironmental changes on the diversification of South American mammals: A relaxed molecular clock study within xenarthrans. BMC Evol Biol. 2004; 4: 1-11. PubMed Abstract | Publisher Full Text | Free Full Text

De Iuliis G, Pulera D: The dissection of vertebrates: a laboratory manual. 1st ed. Elsevier, Oxford, United Kingdom, 2007; pp. 304.

Reference Source

Edgeworth FH: The cranial muscles of vertebrates. Cambridge University Press, Cambridge, England, 1935; pp. 493. **Reference Source**

Evans HE: Miller's anatomy of the dog, 3rd ed. Saunders, Philadelphia, Pennsylvania, 1993; pp. 1113. **Reference Source**

Gaudin TJ: Phylogenetic relationships among sloths (Mammalia, Xenarthra, Tardigrada): the craniodental evidence. Zool J Linn Soc. 2004; 140(2): 255-305. **Publisher Full Text**

Gaudin TJ, McDonald HG: Morphology-based investigations of the phylogenetic relationships among extant and fossil Xenarthrans. In S. F. Vizcaíno and W. J. Loughry (eds.), The Biology of the Xenarthra. University of Florida Press, Gainesville, Florida, 2008; pp. 24-36.

Greaves WS: The inference of jaw motion from tooth wear facets. J Paleontol. 1973; 47(5): 1000-1001.

Reference Source

Greaves WS: Functional implications of mammalian jaw joint position. Forma et Functio, 1974; 7: 363-376 Reference Source

Greaves WS: The mammalian jaw mechanism - the high glenoid cavity. Am Nat. 1980; 116(3): 432–440. Publisher Full Text

Herring SW: Sutures -- a tool in functional cranial analysis. Acta Anat (Basel). 1972; 83(2): 222-47.

PubMed Abstract | Publisher Full Text

Herring SW: A biometric study of suture fusion and skull growth in peccaries. Anat Embryol (Berl). 1974; 146(2): 167-80. PubMed Abstract | Publisher Full Text

Herring SW: Adaptations for gape in the hippopotamus and its relatives. Forma et Functio, 1975; 82; 85-100, **Reference Source**

Herring SW: Sutures and craniosynostosis. A comparative and functional perspective. In M. M. Cohen Jr. (ed.), Craniosynostosis: diagnosis, evaluation and management. 2nd ed. Oxford University Press, New York, 1997; pp. 3-10.

Herring SW, Herring SE: The superficial masseter and gape in mammals. Am Nat. 1974: 108(962): 561-576. **Publisher Full Text**

Herring SW, Mucci RJ: In vivo strain in cranial sutures: the zygomatic arch. J Morphol. 1991; 207(3): 225-39.

PubMed Abstract | Publisher Full Text | Free Full Text Herring SW, Teng S: Suture strain and suture fusion. Am Zool. 1995; 35: 60A.

Hirschfeld SE: A new fossil anteater (Edentata, Mammalia) from Colombia, S.A., and evolution of the Vermilingua. J Paleontol. 1976; 50: 419-432. **Reference Source**

Hirschfeld SE: Ground sloths from the Friasian La Venta fauna, with additions to the Pre-friasian Coyaima fauna of Columbia, South America. University of California Publications in Geological Science, 1985; 128: 1-91. **Reference Source**

Hirschfeld SE, Webb SD: Plio-Pleistocene megalonychid sloths of North America. Bulletin of the Florida State Museum. 1968; 12(5): 213-296 **Reference Source**

Janis CM, Scott KM, Jacobs LL: Evolution of Tertiary Mammals of North America. Volume 1: Terrestrial Carnivores, Ungulates and Ungulate-like Mammals. Cambridge University Press, Cambridge, United Kingdom, 1998; pp. 708. **Reference Source**

Jaslow CR: Sexual dimorphism of cranial suture complexity in wild sheep (Ovis orientalis). Zool J Linn Soc. 1989; 95(4): 273-284. **Publisher Full Text**

Jaslow CR: Mechanical properties of cranial sutures. J Biomech. 1990; 23(4): 313-321

PubMed Abstract | Publisher Full Text

Kardong KV: Vertebrates: Comparative Anatomy. Function and Evolution. 4th ed, McGraw-Hill Publishers, Boston, Massachusetts, 2005; pp. 800. **Beference Source**

MacAlister A: Report on the anatomy of insectivorous edentates. Transactions of the Royal Irish Academy, 1875; 25: 491-508. **Reference Source**

Marshall LG, Sempere T: Evolution of the Neotropical land mammal fauna in its geochronologic, stratigraphic and tectonic context. In P. Goldbatt (ed.), Biological relationships between Africa and South America. Yale University Press, New Haven, Connecticut, 1993; pp. 329-392. Reference Source

Matthew WD, Paula Couto C: The Cuban edentates. Bulletin of the American Museum of Natural History. 1959; 117: 1-56. **Reference Source**

Mayo N: Nueva especie de Neocnus (Edentata: Megalonychidae de Cuba) y consideraciones sobre la evolución, edad, y paleoecología de las especies de este genero. Actas II Congreso Latinoamericano de Paleontología, Buenos Aires, 1980; 3: 223-236.

McAfee RK: Reassessing the taxonomy and affinities of the Mylodontinae sloths, Glossotherium and Paramylodon (Mammalia: Xenarthra: Tardigrada). Ph.D. dissertation, Northern Illinois University, DeKalb, Illinois, 2007; pp. 177. **Reference Source**

McKenna MC, Bell SK: Classification of Mammals: Above the Species Level. Columbia University Press, New York, 1997; pp. 631. Reference Source

Mivart ST: On Hermicentetes, a new genus of Insectivora, with some additional remarks on the osteology of that order. Proceedings of the Zoological Society of London. 1871; 1871: 58-79. **Reference Source**

Montgomery GG: Movements, foraging and food habits of the four extant species of neotropical vermilinguas (Mammalia: Myrmecophagidae). In G. G. Montgomery (ed.), The Evolution and Ecology of Armadillos, Sloths and Vermilinguas. Smithsonian Institution Press, Washington D.C. 1985; pp. 219–232. **Reference Source**

Naples VL: Cranial osteology and function in the tree sloths, Bradypus and Choloepus. American Museum Novitates. 1982; 2739: 1-41. Reference Source

Naples VL: Form and function of the masticatory musculature in the tree sloths, *Bradypus* and *Choloepus*. *J Morphol.* 1985a; 183(1): 25–50. PubMed Abstract | Publisher Full Text

Naples VL: The superficial facial musculature in the sloths and anteaters. In G. G. Montgomery (ed.), The Evolution and Ecology of Armadillos, Sloths and Vermilinguas. Smithsonian Institution Press, Washington D.C., 1985b; pp. 173-190.

Naples VL: The morphology and function of the hyoid region in the tree sloths, Bradypus and Choloepus. J Mammal. 1986; 67(4): 712–724. nce Source

Naples VL: Reconstruction of cranial morphology and analysis of function in the Pleistocene ground sloth, Nothrotheriops shastense (Mammalia, Megatheriidae). Contributions in Science of the Los Angeles County Museum of Natural History, Los Angeles, 1987; 389: 1-21.

Reference Source

Naples VL: The feeding mechanism in the Pleistocene ground sloth, Glossotherium. Contributions in Science of the Los Angeles County Museum of Natural History, Los Angeles, 1989; 415: 1-23. **Reference Source**

Naples VL: Morphological changes in the facial region and a model of dental growth and wear pattern development in Nothrotheriops shastensis. J Vertebr Paleontol. 1990; 10(3): 372-389. **Publisher Full Text**

Naples VL: Morphology, evolution and function of feeding in the giant anteater (Myrmecophaga tridactyla). J Zool. London. 1999; 249(1): 19-41 Publisher Full Text

Naples VL, Martin L: Evolution of hystricomorphy in the Nimravidae (Carnivora: Barbourofelinae): Evidence of complex character convergence with rodents. Hist Biol. 2000a; 14(3): 169-188. Publisher Full Text

Naples VL, Martin L: Restoration of the superficial facial musculature in Nimravids. Zool J Linn Soc. 2000b; 130(1): 55-81. **Publisher Full Text**

Nowak RM: Walker's Mammals of the World, 6th ed. Johns Hopkins University Press, Baltimore, Maryland, 1999; pp. 1936. **Reference Source**

Owen R: On the anatomy of the great anteater (Myrmecophaga jubata, Linn.). Transactions of the Zoological Society of London, 1862; 4: 117-140. **Reference Source**

Parker WK: On the structure and development of the skull in the Mammalia. Part II. Edentata. Philosophical Transactions of the Royal Society of London. 1885; 176: 1-119.

Publisher Full Text

Pascual R, Ortiz Jaureguizar E: Evolving climates and mammal faunas in

Cenozoic South America. J Hum Evol. 1990; 19(1-2): 23-60. Publisher Full Text

Patterson B, Pascual R: The fossil mammal fauna of South America. In A. Keast, F. C. Erk and B. Glass (eds.), Evolution, Mammals and Southern Continents. State University of New York Press, Albany, New York, 1972; pp. 246-309

Paula Couto C: On two small Pleistocene ground sloths. Anais Acad Bras Cienc. 1971; **43**: 500-513.

Reference Source

Pujos F, De Iullis G, Argot C, et al.: A peculiar climbing Megalonychidae from the Pleistocene of Peru and its implication for sloth history. Zool J Linn Soc. 2007; 149(2): 179-235.

Publisher Full Text

Reeve ECR: Relative growth in the snout of anteaters. A Study in the Application of Quantitative Methods to Systematica. Proceedings of the Zoological Society of London, series A. 1940; **110**(1–2): 47–79. **Publisher Full Text**

Reidenberg JS, Laitman JT: Effect of basicranial flexion on larynx and hyoid position in rats: An experimental study of skull and soft tissue interactions. Anat Rec. 1991; 230(4): 557-569. PubMed Abstract | Publisher Full Text

Reinhardt JT: Beskrivelse af Hovedskallen af et Kaempedovendyr Grypotherium darwinii. Vindenskabelige Selsk Skr 5 Raekke Naturvidensakbelig Og Mathematisk Afd 1879; 12: 351-381.

Reference Source

Romer AS: Vertebrate Paleontology, 3rd ed. University of Chicago Press, Chicago, Illinois, 1966; pp. 468.

Reference Source Schuenke M, Schulte E, Schumacker U: Thieme Atlas of Anatomy: Head and Neuroanatomy. Thieme-Verlag, New York, 2007; pp. 412.

Reference Source Scillato-Yane GJ: Nuevo Megalonychidae (Edentata, tardigrada) del

"Mesopotamiense" (Mioceno tardio-Plioceno) de la Provincia de Entre Rios. Ameghiniana. 1980; 18: 29-34. **Reference Source**

Scott WB: Mammalia of the Santa Cruz Beds. Part 1: Edentata. Reports of the Princeton Expeditions to Patagonia, 1903-1904; 5: 1-364. **Reference Source**

Scott WB: A History of the Land Mammals of the Western Hemisphere. Macmillan Company, New York, 1937; pp. 786. **Reference Source**

Sherman JA: The functional morphology of the forelimb in nothrotheriine sloths (Mammalia: Xenarthra=Edentata). Ph.D. dissertation, University of

Chicago, Chicago, Illinois, 1984; pp. 478. Reference Source

Simpson GG: The principles of classification and a classification of the mammals. Bulletin of the American Museum of Natural History. 1945; 85: 1-350. **Reference Source**

Sisson S, Grossman JD: The Anatomy of the Domestic Animals, 4th ed. Saunders, Philadelphia, Pennsylvania, 1953; pp. 972. **Reference Source**

Standring S, Ellis H, Berkovitz BKB: Gray's anatomy: The anatomical basis of clinical practice, 39th ed. Elsevier Churchill Livingstone, London, United Kingdom, 2005; pp. 1672.

Reference Source

Thomason JJ: Cranial strength in relation to estimated biting forces in some mammals. Can J Zool. 1991; 69(9): 2326-2333.

Publisher Full Text

von Toldt C: Der Winkleforsatz des Unterkiefers bein Menschen und bei den Saugetieren und die Beziehungen der Kaumuskeln zu demselben. Sitzungsberichte der Akademie der Wissenschaften Wien, Mathematischnaturwissenschaftliche Klasse, II Teil. 1905; 114: 315-476. **Reference Source**

von Toldt C, Der vordere Bauch des M: Digastricus mandibulae und seine variationen bein Menchen. Sitzungsberichte der Akademie der Wissenschaften Wien, Mathematisch-naturwissenschaftliche Klasse, 1907; 116: 1–373.

von Toldt C, Der vordere Bauch des M: Digastricus mandibulae und seine variationen bein Menchen. II. Sitzungsberichte der Akademie der Wissenschaften Wien, Mathematisch-naturwissenschaftliche Klasse, 1908; **117**: 229–231. **Reference Source**

Turnbull WD: Mammalian masticatory apparatus. Fieldiana: Geology. 1970; 18(2): 147-356.

Reference Source

Webb SD: The interrelationships of tree sloths and ground sloths. In G.

G. Montgomery (ed.), The Evolution and Ecology of Armadillos, Sloths and Vermilinguas. Smithsonian Institution Press, Washington D.C., 1985; pp. 105-112. **Reference Source**

White JL: Indicators of locomotor habits in xenarthrans: evidence for locomotor heterogeneity among fossil sloths. J Vertebr Paleontol. 1993; 13(2): 230–242. Publisher Full Text

Wible JR, Elsner M, Zeller U: New ontogenetic evidence on the septomaxilla of

Tamandua and Choloepus (Mammalia, Xenaerthra) with a re-evaluation of the homology of the mammalian septomaxilla. *J Mammal Evol.* 1993; 1(1): 31–46. Publisher Full Text

Wible JR, Gaudin TJ: On the cranial osteology of the yellow armadillo Euphractus sexcinctus (Dasypodidae, Xenarthra, Placentalia). Ann Carnegie Museum. 2004; 73(3): 117–196. Reference Source Winge H: Interrelationships of the Mammalian Genera. Vol.I: Monotremata, Marsupialia, Insectivora, Chiroptera, Edentata. C.A. Reitzel, Copenhagen, Denmark, 1941; pp. 418. Reference Source

Williams PL, Warwick R, Dyson M, *et al.*: Gray's Anatomy, 37th ed. C. Livingstone, New York, 1989; **76**(12): 1598. Data Source

Current Referee Status: 🗹 🗹



Referee Responses for Version 1



David Burnham¹, Joshua Schmerge²

¹ Biodiversity Institute, University of Kansas, Lawrence, KS, USA

² Department of Geology, University of Kansas, Lawrence, KS, USA

Approved: 11 June 2014

Referee Report: 11 June 2014 doi:10.5256/f1000research.3522.r4376

This is a very good paper and the science is sound. We suggest some minor technical writing issues that need to be addressed (see below). We think the figures could be much improved by making them less busy. Some suggestions were handled as comments, but overall many of the figures could be improved by shifting words out of the figure and into the captions or supporting text. The first two figures in particular have many words, and we think some of the labelled anatomical structures are either unnecessary to label or could be abbreviated to make the figure appear less busy. That being said, the figures are very good and help considerably in making the arguments outlined in the paper

Specifics:

- Page 2, First Paragraph – The second sentence reads "i.e., the extinct glyptodonts and giant armadillos, and the living armadillos", instead it should read "i.e., the extinct glyptodonts, extinct giant armadillos, and the living armadillos".
- Page 2, Fourth Paragraph The seventh sentence ("Extinct sloths have been divided...") is redundant with the first paragraph of the introduction and should be rewritten.
- Page 2, Fourth Paragraph In the eighth sentence, "small sized" should be "small-sized".
- Page 2, Seventh Paragraph In the first sentence, it is not clear to what institution "Department of Geology" refers. Furthermore, Table 1 contains a reference to YPM that is not explained in this paragraph.
- Page 2, Seventh Paragraph In the second sentence, "adult" does not require quotation marks.
- Page 3, Table 1 see previous comment about no explanation for the abbreviation YPM. It will also need to be added to the table caption.
- Page 4, Figure 1 The label pointing out the zygomatic arch in Fig. 1A may be unnecessary for the intended audience, and removing the label will clean up the diagram. Furthermore, the label "Temporal" in the lower portion of Fig. 1A doesn't seem to refer to anything since it lacks an arrow and it is not contained inside the line drawing.

- Page 7. Figure 4 The sentence in the figure about the shaded surfaces indicating occlusion is also included in the figure caption and can be removed from the figure itself.
- Page 12, Figure 8 I would prefer to read the explanations of the arrows in the figure caption rather than overlaying the figure.
- Page 13, Sixth Paragraph The third sentence reads "*The relative size, orientation and position of these* ..." should read "The relative size, orientation, and position of these...".
- Page 14, Seventh Paragraph In the first sentence, "musclehas" should be "muscle has".
- Page 15, Twelfth Paragraph The first sentence (*"This muscle group controls the soft palate position and facilitates."*) is an incomplete sentence.
- Page 16, Fifth Paragraph The fourth sentence "*The fossil record…*" should be referenced.
- Page 17, First Paragraph The first sentence ends with "*denoting change in habitus*". Is the word "habitus" really the word that was intended? I think the word habit would be preferable.

We have read this submission. We believe that we have an appropriate level of expertise to confirm that it is of an acceptable scientific standard.

Competing Interests: No competing interests were disclosed.



Jennifer White

Biology Department, East Stroudsberg University, East Stroudsburg, PA, USA

Approved: 06 May 2014

Referee Report: 06 May 2014 doi:10.5256/f1000research.3522.r4369

Overall Impression:

Hapalops is an important genus in sloth evolution: as a Miocene sloth it is old enough to have given rise to many later specialized genera of sloths, it exhibits cranial characters associated with both insectivory and herbivory, it is well represented in the fossil record, and there is substantial evidence that this genus was arboreal or semi-arboreal. Therefore, a detailed study of cranial morphology and inferred feeding habits is of great interest. This study parallels and expands upon previous studies by the first author on masticatory anatomy and function of other xenarthrans such as living tree sloths, the extinct sloths *Nothrotheriops* and *Glossotherium*, and living anteaters. The descriptive morphology is thorough, the illustrations are precise, the interpretations appear to be sound, and the conclusions are justified. Although the paper is well written, I have a number of comments and suggestions for minor revision outlined below.

Abstract:

• The phrasing in this sentence is awkward and should be revised: "An elevated temporomandibular joint occurs in Bradypus, a tree sloth with anterior chisel-shaped teeth instead of caniniforms, and the tree sloth Choloepus, which is aligned with the megalonychids, has anterior caniniforms."

Introduction:

• The statement "*Perhaps the young of even the largest species could climb*" is speculative; without evidence from fossil juvenile material why make a statement about it?

• White (1997) and White (2012) also presented evidence of arboreality in extinct sloths: [White, J. L. 2012. Phylogenetic and functional diversity of West Indian sloths. In: R. Borroto-Paez, C. A. Woods, and F. E. Sergile (eds.), *Terrestrial Mammals of the West Indies; Contributions*. Gainesville, FL: Florida Museum of Natural History Press, pp. 317-336.]

[White, J. L. 1997. Locomotor adaptations in Miocene xenarthrans. In: R. F. Kay, R. H. Madden, R. L. Cifelli, J. J. Flynn (eds.), *Vertebrate Paleontology in the Neotropics: The Miocene Fauna of La Venta, Colombia*. Washington: Smithsonian Institution Press, pp. 246-264.]

- Muizon et al. 2004 (cited regarding Thalassocnus) does not appear in the reference list.
- The authors should reference Bargo *et al.* (2009), which provides an analysis of cranial morphology and feeding mechanics of *Eucholaeops*, another Miocene megatherioid sloth.

[Bargo *et al.* 2009. Predominance of orthal masticatory movements in the Early Miocene *Eucholaeops* (Mammalia, Xenarthra, Tardigrada, Megalonychidae) and other megatherioid sloths. *J. Vertebrate Paleontology* 29(3): 870-880.]

Materials and Methods:

- *Bradypus* and *Choloepus* were used to infer muscle position in *Hapalops*. These sloths have very different facial morphologies, so how was it determined which to use for comparison?
- The authors state "*No Hapalops crania or mandibles were sufficiently complete or uncrushed to allow articulation*". Table 1 lists four specimens with both skull and mandible; were these in such poor condition that they could not be articulated?
- An explanation of how the line of action of muscles was determined should be included in Methods.

Results:

- Figure 2: the caption has a spelling error in the word "osteological".
- The statement "Animals with a farther lateral superior temporal line are probably younger, ..." is again speculative; is there other evidence to support a juvenile status, such as suture morphology?

Section on Mandibular Bony Features

- References should be provided for statements about sloth autapomorphies (under lingual and lateral view characters).
- Reiss (1997) discusses plesiomorphic states in the feeding apparatus for xenarthrans, along with derived conditions in myrmecophagids perhaps this paper deserves to be cited.

[Reiss K.Z. 1997. Myology of the feeding apparatus of Myrmecophagid anteaters (Xenarthra: Myrmecophagidae). *J. Mammalian Evolution* 4(2): 87-117.]

- Regarding the section on mandibular lateral view characters: the mental nerve is a branch of the mandibular division of trigeminal (V₃) which supplies motor innervation to muscles of mastication and carries sensory innervation from the lips; motor innervation to muscles of the lips (e.g. M. orbicularis oris, M. depressor labii inferioris) is supplied by the facial nerve.
- Regarding the section on mandibular dentition: a reference is needed for the statement that large interdental spaces are unusual in herbivores, and for the statement that unfused zygomatic arches distinguish pilosans from most other mammals.

Reconstruction of Cranial Musculature

- Figure 8: How is it determined exactly where lines of action of muscles are? Is this simply based on the apparent mid-point of each muscle scar?
- In the discussion of M. temporalis, the last sentence of the first paragraph should refer to Figure 10B (not 9A).
- A reference is needed for the statement about M. buccinatorius having many patterns among mammals.
- Figure 5: Where is the distinction between M. rectus capitis posterior major et minor? Is this muscle called M. rectus capitis *dorsalis* in the text, but *posterior* in the figure?

• Figure 5: Does M. obliquus superioris (as labeled in the figure) represent M. obliquus capitis cranialis and caudalis (as referenced in text)?

• The first sentence under Palatine Musculature is incomplete.

Discussion:

• McAfee (2011) should be cited as the paper discusses characters associated with herbivorous feeding in sloths and derives bite force estimates.

[McAfee, R.K. 2011. Feeding mechanics and dietary implications in *Neocnus* (Mammalia) Xenarthra: Megalonychidae from Haiti. *J. Morphology* 272 (10): 1204-1216.]

- What is the functional significance of pterygoid flange extension?
- White (1997) [see citation above] also proposed arboreality in *Hapalops*.

Section on osteological adaptations and correlations:

- In the phrase "*In many mammals, such as Choloepus and carnviorans,...*", the word carnivorans is misspelled.
- The phrase "...much weaker than that of the similarly sized buccinators, Nematherium" is unclear. What is meant by "buccinators"?

Section on osteological adaptations and correlations:

- I question how accurate the estimate of 105 degrees (summed lines of action of superficial masseter and medial pterygoid) is when it is unclear how the lines of actions of muscles were derived. Also, what is the functional significance of this value for these muscles in *Hapalops* in comparison to those of the living tree sloths?
- It is difficult to evaluate the validity of the bite force estimates in *Hapalops* that are derived from unpublished analyses by McAfee.

I have read this submission. I believe that I have an appropriate level of expertise to confirm that it is of an acceptable scientific standard.

Competing Interests: No competing interests were disclosed.